

World Journal of *Gastrointestinal Endoscopy*

World J Gastrointest Endosc 2018 July 16; 10(7): 125-129





CASE REPORT

- 125 Diagnosis of intraductal papillary mucinous neoplasm using endoscopic ultrasound guided microbiopsies:
A case report

Rift CV, Kovacevic B, Karstensen JG, Plougmann J, Klausen P, Toxværd A, Kalaitzakis E, Hansen CP, Hasselby JP, Vilmann P

Contents

World Journal of Gastrointestinal Endoscopy
Volume 10 Number 7 July 16, 2018

ABOUT COVER

Editorial Board Member of *World Journal of Gastrointestinal Endoscopy*, Mahesh Kumar Goenka, FACP, FASGE, MD, Adjunct Professor, Professor, Institute of Gastrosciences, Apollo Gleneagles Hospital, Kolkata 700054, India

AIM AND SCOPE

World Journal of Gastrointestinal Endoscopy (*World J Gastrointest Endosc*, *WJGE*, online ISSN 1948-5190, DOI: 10.4253) is a peer-reviewed open access (OA) academic journal that aims to guide clinical practice and improve diagnostic and therapeutic skills of clinicians.

WJGE covers topics concerning gastroscopy, intestinal endoscopy, colonoscopy, capsule endoscopy, laparoscopy, interventional diagnosis and therapy, as well as advances in technology. Emphasis is placed on the clinical practice of treating gastrointestinal diseases with or under endoscopy.

We encourage authors to submit their manuscripts to *WJGE*. We will give priority to manuscripts that are supported by major national and international foundations and those that are of great clinical significance.

INDEXING/ABSTRACTING

World Journal of Gastrointestinal Endoscopy is now indexed in Emerging Sources Citation Index (Web of Science), PubMed, and PubMed Central.

EDITORS FOR THIS ISSUE

Responsible Assistant Editor: *Xiang Li*
Responsible Electronic Editor: *Wen-Wen Tan*
Proofing Editor-in-Chief: *Lian-Sheng Ma*

Responsible Science Editor: *Fang-Fang Ji*
Proofing Editorial Office Director: *Jin-Lai Wang*

NAME OF JOURNAL

World Journal of Gastrointestinal Endoscopy

ISSN

ISSN 1948-5190 (online)

LAUNCH DATE

October 15, 2009

FREQUENCY

Monthly

EDITORIAL BOARD MEMBERS

All editorial board members resources online at <http://www.wjgnet.com/1948-5190/editorialboard.htm>

EDITORIAL OFFICE

Jin-Lai Wang, Director
World Journal of Gastrointestinal Endoscopy
Baishideng Publishing Group Inc
7901 Stoneridge Drive, Suite 501, Pleasanton, CA 94588, USA
Telephone: +1-925-2238242

Fax: +1-925-2238243

E-mail: editorialoffice@wjgnet.com

Help Desk: <http://www.fj6publishing.com/helpdesk>

<http://www.wjgnet.com>

PUBLISHER

Baishideng Publishing Group Inc

7901 Stoneridge Drive, Suite 501,

Pleasanton, CA 94588, USA

Telephone: +1-925-2238242

Fax: +1-925-2238243

E-mail: bpgoffice@wjgnet.com

Help Desk: <http://www.fj6publishing.com/helpdesk>

<http://www.wjgnet.com>

PUBLICATION DATE

July 16, 2018

COPYRIGHT

© 2018 Baishideng Publishing Group Inc. Articles

published by this Open-Access journal are distributed under the terms of the Creative Commons Attribution Non-commercial License, which permits use, distribution, and reproduction in any medium, provided the original work is properly cited, the use is non commercial and is otherwise in compliance with the license.

SPECIAL STATEMENT

All articles published in journals owned by the Baishideng Publishing Group (BPG) represent the views and opinions of their authors, and not the views, opinions or policies of the BPG, except where otherwise explicitly indicated.

INSTRUCTIONS TO AUTHORS

<http://www.wjgnet.com/bpg/gerinfo/204>

ONLINE SUBMISSION

<http://www.fj6publishing.com>

Diagnosis of intraductal papillary mucinous neoplasm using endoscopic ultrasound guided microbiopsies: A case report

Charlotte Vestrup Rift, Bojan Kovacevic, John Gásdal Karstensen, Julie Plougmann, Pia Klausen, Anders Toxværd, Evangelos Kalaitzakis, Carsten Palnæs Hansen, Jane Preuss Hasselby, Peter Vilmann

Charlotte Vestrup Rift, Jane Preuss Hasselby, Department of Pathology, Copenhagen University Hospital Rigshospitalet, Copenhagen 2100, Denmark

Bojan Kovacevic, John Gásdal Karstensen, Julie Plougmann, Pia Klausen, Evangelos Kalaitzakis, Peter Vilmann, Gastro Unit, Division of Endoscopy, Copenhagen University Hospital Herlev and Gentofte, Herlev 2730, Denmark

John Gásdal Karstensen, Gastro Unit, Division of Surgery, Copenhagen University Hospital, Hvidovre, 2650 Hvidovre, Denmark

Anders Toxværd, Department of Pathology, Copenhagen University Hospital Herlev and Gentofte, Herlev 2730, Denmark.

Carsten Palnæs Hansen, Department of Gastrointestinal surgery, Copenhagen University Hospital Rigshospitalet, Copenhagen 2100, Denmark

ORCID number: Charlotte Vestrup Rift (0000-0002-0128-1145); Bojan Kovacevic (0000-0003-3941-0544); John Gásdal Karstensen (0000-0001-9333-0399); Julie Plougmann (0000-0001-9333-7830); Pia Klausen (0000-0001-9386-9167); Anders Toxværd (0000-0002-2246-8259); Evangelos Kalaitzakis (0000-0002-9947-8914); Carsten Palnæs Hansen (0000-0002-9256-2240); Jane Preuss Hasselby (0000-0001-9153-0100); Peter Vilmann (0000-0001-7889-1104).

Author contributions: Rift CV performed the microscopic evaluation and NGS-analysis of the tissue, and wrote the manuscript in equal collaboration with Kovacevic B, who also obtained written consent from the patient; Hasselby JP and Toxværd A provided laboratory and facilities as well as assistance in the tissue analysis; Klausen P coordinated and provided the collection of the tissue; Vilmann P performed the EUS and obtained the microbiopsy; Kalaitzakis E, Karstensen JG, Plougmann J and Hansen CP were involved in editing the manuscript.

Informed consent statement: Informed consent was obtained from the patient.

Conflict-of-interest statement: No potential conflicts of interest relevant to this article were reported.

CARE Checklist (2013) statement: The authors have read the

CARE Checklist (2013), and the manuscript was prepared and revised according to the CARE Checklist (2013).

Open-Access: This article is an open-access article which was selected by an in-house editor and fully peer-reviewed by external reviewers. It is distributed in accordance with the Creative Commons Attribution Non Commercial (CC BY-NC 4.0) license, which permits others to distribute, remix, adapt, build upon this work non-commercially, and license their derivative works on different terms, provided the original work is properly cited and the use is non-commercial. See: <http://creativecommons.org/licenses/by-nc/4.0/>

Manuscript Source: Invited Manuscript

Correspondence to: John Gásdal Karstensen, MD, PhD, Doctor, Postdoctoral Fellow, Gastro Unit, Division of Endoscopy, Copenhagen University Hospital Herlev and Gentofte, Herlev Ringvej 75, Herlev 2730, Denmark. john.gasdal.karstensen.01@regionh.dk
Telephone: +45-40-944465
Fax: +45-38-684009

Received: March 22, 2018

Peer-review started: March 23, 2018

First decision: April 13, 2018

Revised: April 27, 2018

Accepted: June 8, 2018

Article in press: June 9, 2018

Published online: July 16, 2018

Abstract

Pancreatic cysts are increasingly diagnosed due to expanding use of cross-sectional imaging, but current diagnostic modalities have limited diagnostic accuracy. Recently, a novel through-the-needle microbiopsy forceps has become available, offering the possibility of obtaining cyst-wall biopsies. We present a case of 41-year-old male with chronic pancreatitis and a 2-cm pancreatic cyst, initially considered a pseudocyst. Subsequently, endoscopic ultrasou-

nd guided microbiopsies were successfully obtained, which surprisingly revealed an intraductal papillary mucinous neoplasm of mixed subtype with low grade dysplasia. In conclusion, obtaining biopsies from the wall of the pancreatic cystic lesions with this novel instrument is feasible and, as demonstrated in this case, can possibly alter the clinical outcome. Microbiopsies offered enough cellular material, allowing supplemental gene mutation analysis, which combined with other modalities could lead to a more individual approach when treating pancreatic cysts. However, prospective studies are warranted before routine clinical implementation.

Key words: Microbiopsy; Pancreatic cyst; Endoscopic ultrasound-fine needle aspiration; Intraductal papillary mucinous neoplasm; Chronic pancreatitis

© The Author(s) 2018. Published by Baishideng Publishing Group Inc. All rights reserved.

Core tip: We present a case of a pancreatic cyst with an initial diagnosis of a pseudocyst altered to an intraductal papillary mucinous neoplasm of mixed type with low grade dysplasia through the use of endoscopic ultrasound guided microbiopsies obtained with a novel through-the-needle microbiopsy forceps, rendering the possibility of microscopic evaluation and genetic analysis of the cyst.

Rift CV, Kovacevic B, Karstensen JG, Plougmann J, Klausen P, Toxværd A, Kalaitzakis E, Hansen CP, Hasselby JP, Vilmann P. Diagnosis of intraductal papillary mucinous neoplasm using endoscopic ultrasound guided microbiopsies: A case report. *World J Gastrointest Endosc* 2018; 10(7): 125-129 Available from: URL: <http://www.wjgnet.com/1948-5190/full/v10/i7/125.htm> DOI: <http://dx.doi.org/10.4253/wjge.v10.i7.125>

INTRODUCTION

Pancreatic cysts are increasingly diagnosed due to expanding use of cross-sectional imaging^[1]. Whereas some of the cysts are completely benign, others are considered malignant or pre-malignant [intraductal papillary mucinous neoplasm (IPMN) and mucinous cystic neoplasia (MCN)]. Endoscopic ultrasound (EUS) represents a cornerstone in preoperative diagnosis of these cysts, but cannot be used as a stand-alone modality^[2]. EUS-guided fine needle aspiration (EUS-FNA) cytology has a relatively high specificity of 90.6%, but low sensitivity (64.8%), which is mainly due to absence of sufficient cellular material in the cyst fluid for a definite diagnosis^[3,4]. A novel through-the-needle microbiopsy forceps (Moray™, US Endoscopy, Mentor, United States) has recently become available, offering a possibility of obtaining cyst-wall biopsies^[5].

CASE REPORT

A 41-year-old male, with substantial alcohol abuse and

chronic pancreatitis, was referred to the gastroenterological department due to long-lasting abdominal pain and a 2 cm cyst located in the body of the pancreas. After an initial EUS and subsequent multi-disciplinary conference, the lesion was classified as a pseudocyst, which was considered asymptomatic due to its small size. Due to persisting symptoms and the fact that the cyst had not decreased in size, another EUS was performed six months later, and the cyst was punctured through the stomach wall with a 19 Gauge needle (Expect-Flex™, Boston Scientific, Marlborough, United States). Subsequently, the Moray™ micro-biopsy forceps was introduced through the needle and two microbiopsies from the cyst wall were obtained (Figure 1). Lastly, the cyst was drained and the fluid was sent for carcinoembryonic antigen (CEA) analysis. The total procedural time was 12 min and no adverse events were observed. Cyst-fluid CEA value was 12 µg/L. The microbiopsies were fixed in formalin and processed for histology and immunohistochemical (IHC) staining for MUC1, MUC2, MUC6, MUC5AC, and CDX2. Surprisingly, the biopsies revealed fragments of mucinous epithelium with goblet cells. The nuclei were found basally oriented with focally distinct nucleoli. No mitoses were present. The epithelial cells were positive for MUC1 and MUC5AC and focally positive for CDX2 and MUC2. The underlying stroma consisted of fibroblasts and collagen tissue without any bleeding. Conclusively, the features seen on the biopsies were consistent with IPMN of mixed type: pancreatobiliary and intestinal subtype. Subsequently, the biopsies were examined by next generation sequencing (NGS) using the Ion AmpliSeq Cancer Hotspot Panel v2 (Life Technologies, Carlsbad, United States). The multigene panel explores selected regions of 50 cancer-associated genes, among others *KRAS*, *GNAS*, *CDKN2A* and *SMAD4* genes. We were able to obtain adequate and fine quality DNA for NGS analysis, which was performed with approximately 2 million mapped reads and a uniformity of about 97%. No mutations were found. The patient was planned for follow-up in 6 mo.

DISCUSSION

Obtaining biopsies from the wall of the pancreatic cystic lesions with the use of a through-the-needle microbiopsy forceps seems feasible. The jaws of the forceps with an opening width of 4.3 mm are easily identified on EUS and as such can be guided to obtain biopsies from different areas of interest (Figure 1). Needle-based confocal laser endomicroscopy (nCLE) is a comparative technique, also used in conjunction with a 19G needle. Several studies have shown that the procedure has a high specificity (close to 100%), but the rather low sensitivity of approximately 60% for predefined epithelial structures^[6,7]. There are currently no data on the efficacy of nCLE to predict dysplasia. On the other hand, acquirement of tissue samples with the use of the microbiopsy forceps enables further diagnostic possibilities (e.g., immunohistochemistry, next-generation sequencing). Conventional EUS-FNA

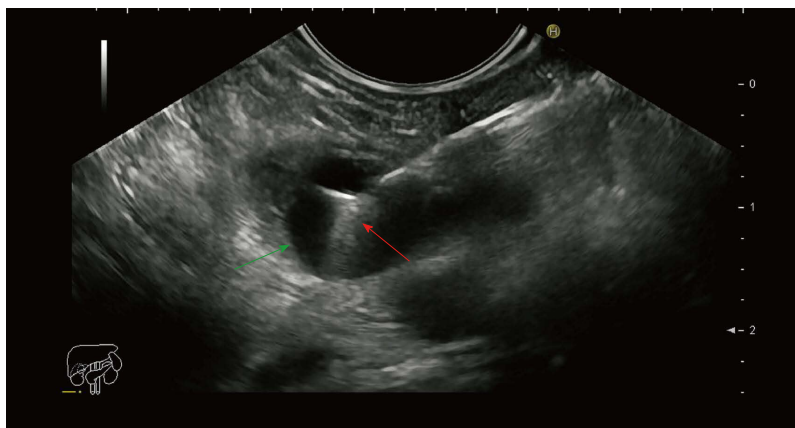

Figure 1 Endoscopic ultrasound image of the pancreatic cyst punctured with a 19 gauge needle with a microbiopsy forceps. Green arrow: Cyst wall; Red arrow: Microbiopsy forceps.

is considered safe with a low associated risk of hemorrhage (0.69%)^[8]. Furthermore, most cases of intracystic hemorrhage resolve spontaneously and do not require further management. Microbiopsy forceps procedure appears safe with no adverse events reported, although the use has been limited^[9,10]. This novel instrument requires the use of a larger 19G needle, which possibly is associated with a higher risk of adverse events^[8]. This should be however seen in the light of an increased diagnostic yield. Obtaining samples from lesions in the head of the pancreas or the uncinate process can be technically challenging with a 19G needle, especially when the forceps is introduced. However, the procedure seems to be associated with rather high technical success rates^[9,10].

In this case, the biopsies offered adequate tissue for histology and IHC staining and secured a diagnosis of IPMN with low grade dysplasia. The lesion was presumably of a mixed type: Pancreatobiliary subtype due to positivity in MUC1 and MUC5AC stains and the intestinal subtype due to positivity in CDX2 and MUC2 stains with the presence of goblet cells (Figure 2). When compared to gastric and oncocytic subtypes, pancreatobiliary and intestinal subtypes are associated with progression to high grade dysplasia and invasive carcinoma^[11]. Previously, surgical series have shown that the clinical behavior of an invasive carcinoma derived from the pancreatobiliary type IPMN has a significantly poorer prognosis than those associated with the intestinal subtype^[12,13]. On the other hand no mutations in genes controlling cell cycle and arrest (*KRAS*, *CDKN2A*, *SMAD4*, *PIK3CA*) or DNA repair (*TP53*) were found, the presence of which would also have rendered a poorer prognosis^[14]. Even though GNAS and concomitant *KRAS* mutations is considered specific of IPMN, the sensitivity is low^[15], as to why a negative result of the NGS analysis does not rule out underlying pathology as seen in this case.

As a new diagnostic tool, the Moray™ microbiopsy forceps offers new diagnostic challenges for both end-

oscopists and pathologists, one of these being the issue of contamination of the tissue obtained by the microbiopsy forceps during the procedure. As EUS-guided FNA-needle either passes through the duodenum or the stomach, contamination with gastric or duodenal epithelium is possible and commonly seen in cytology specimens. In this case the cyst was punctured through the stomach wall, indicating the presence of goblet cells in the microbiopsy is not due to contamination from the duodenum. The endoscopist should therefore always note the location of the echo-endoscope when puncturing the lesion. Nuclear atypia such as high nuclear to cytoplasmic ratio, irregular nuclear membranes, and prominent nucleoli are also helpful characteristics for the pathologist to distinguish contamination from neoplasia in cytology specimens^[16] and is by our experience applicable in the interpretation of microbiopsies.

Although calcification of the pancreas is usually considered to be one of the signs of chronic pancreatitis, it can also be associated with IPMN^[17,18]. The exact pathogenic mechanism is unknown, but it is believed that extensive mucus production causes obstructing pancreatitis and formation of calcifications, the presence of which might lead to diagnostic confusion^[19]. In the case mentioned above, the microbiopsy forceps has not only contributed to additional diagnostic information, but has also altered the initial diagnosis from a benign pseudocyst to a side branch IPMN with low grade dysplasia, causing a significant change in the treatment. Taken the patient's history, EUS characteristics with no dilated pancreatic duct, and low CEA-concentration in the cyst fluid into account, without the microbiopsies, no further follow-up would be instigated. After a multidisciplinary conference, the patient was instead referred for a surveillance program. Even though the use of the microbiopsy forceps seems feasible, at present there is only limited clinical experience with this instrument and further studies are warranted in order to determine its diagnostic value in pancreatic cysts.

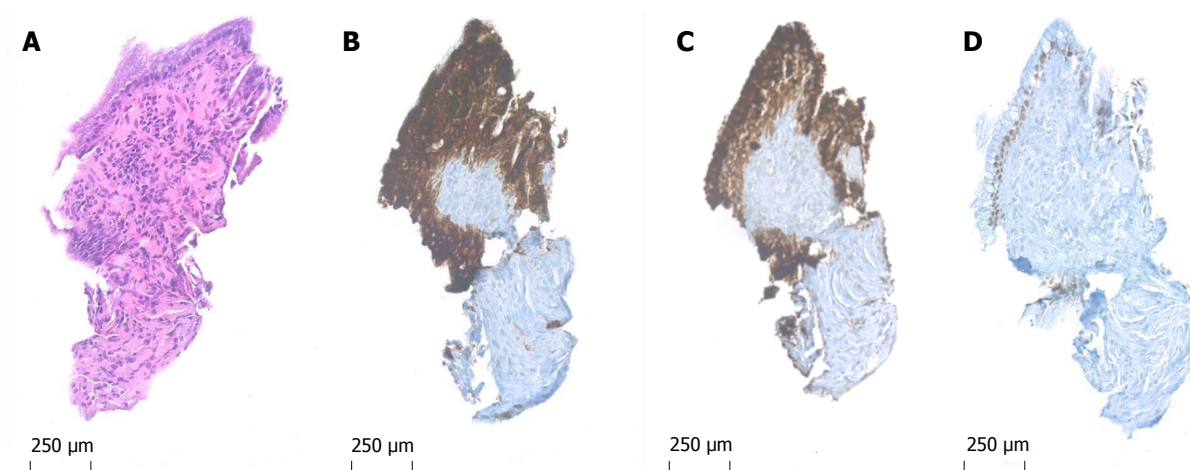

Figure 2 Microbiopsy specimen 20 × original magnification. A: Hematoxylin and eosin stain (A) reveals fragments of mucinous epithelium with goblet cells and basally oriented nuclei; B-D: The epithelial cells are immunohistochemical positive for MUC1 (B), MUC5AC (C) and focal positive for CDX2 (D), indicative of IPMN of mixed type: Pancreatobiliary and intestinal.

ARTICLE HIGHLIGHTS

Case characteristics

A 41-year-old male with chronic pancreatitis and abdominal pain.

Clinical diagnosis

A 2 cm cyst located in the body of the pancreas.

Differential diagnosis

Mucinous cyst.

Laboratory diagnosis

A low level of cyst fluid carcinoembryonic antigen.

Imaging diagnosis

Endoscopic ultrasound suggested a pseudocyst.

Pathological diagnosis

Microbiopsies yielded the diagnosis of an intraductal papillary mucinous neoplasm of mixed type with low grade dysplasia.

Treatment

Clinical follow-up.

Related reports

Pancreatic cysts are increasingly diagnosed due to expanding use of cross-sectional imaging. Endoscopic ultrasound cannot be used as a stand-alone modality.

Term explanation

The wall of a pseudocyst has no epithelial lining, as to why presence of epithelial cells excludes the diagnosis of a pseudocyst.

Experiences and lessons

Obtaining microbiopsies from the wall of a pancreatic cyst and subsequently performing microscopic evaluation as well as NGS-analysis has to our best knowledge not previously been reported. The technique seems feasible and, as demonstrated in this case, can possibly alter the clinical outcome.

REFERENCES

1 Lee KS, Sekhar A, Rofsky NM, Pedrosa I. Prevalence of incident-

al pancreatic cysts in the adult population on MR imaging. *Am J Gastroenterol* 2010; **105**: 2079-2084 [PMID: 20354507 DOI: 10.1038/ajg.2010.122]

2 Suzuki R, Thosani N, Annangi S, Guha S, Bhutani MS. Diagnostic yield of EUS-FNA-based cytology distinguishing malignant and benign IPMNs: a systematic review and meta-analysis. *Pancreatol* 2014; **14**: 380-384 [PMID: 25278308 DOI: 10.1016/j.pan.2014.07.006]

3 Woolf KM, Liang H, Sletten ZJ, Russell DK, Bonfiglio TA, Zhou Z. False-negative rate of endoscopic ultrasound-guided fine-needle aspiration for pancreatic solid and cystic lesions with matched surgical resections as the gold standard: one institution's experience. *Cancer Cytopathol* 2013; **121**: 449-458 [PMID: 23677908 DOI: 10.1002/cncy.21299]

4 Oppong KW, Dawwas MF, Charnley RM, Wadehra V, Elamin K, White S, Nayar M. EUS and EUS-FNA diagnosis of suspected pancreatic cystic neoplasms: Is the sum of the parts greater than the CEA? *Pancreatol* 2015; **15**: 531-537 [PMID: 26375415 DOI: 10.1016/j.pan.2015.08.001]

5 Shakhathreh MH, Naini SR, Brijbassie AA, Grider DJ, Shen P, Yeaton P. Use of a novel through-the-needle biopsy forceps in endoscopic ultrasound. *Endosc Int Open* 2016; **4**: E439-E442 [PMID: 27092324 DOI: 10.1055/s-0042-101941]

6 Konda VJ, Meining A, Jamil LH, Giovannini M, Hwang JH, Wallace MB, Chang KJ, Siddiqui UD, Hart J, Lo SK, Saunders MD, Aslanian HR, Wroblewski K, Waxman I. A pilot study of in vivo identification of pancreatic cystic neoplasms with needle-based confocal laser endomicroscopy under endosonographic guidance. *Endoscopy* 2013; **45**: 1006-1013 [PMID: 24163192 DOI: 10.1055/s-0033-1344714]

7 Kadayifci A, Atar M, Basar O, Forcione DG, Brugge WR. Needle-Based Confocal Laser Endomicroscopy for Evaluation of Cystic Neoplasms of the Pancreas. *Dig Dis Sci* 2017; **62**: 1346-1353 [PMID: 28281172 DOI: 10.1007/s10620-017-4521-2]

8 Zhu H, Jiang F, Zhu J, Du Y, Jin Z, Li Z. Assessment of morbidity and mortality associated with endoscopic ultrasound-guided fine-needle aspiration for pancreatic cystic lesions: A systematic review and meta-analysis. *Dig Endosc* 2017; **29**: 667-675 [PMID: 28218999 DOI: 10.1111/den.12851]

9 Mittal C, Obuch JC, Hammad H, Edmundowicz SA, Wani S, Shah RJ, Brauer BC, Attwell AR, Kaplan JB, Wagh MS. Technical feasibility, diagnostic yield, and safety of microforceps biopsies during EUS evaluation of pancreatic cystic lesions (with video). *Gastrointest Endosc* 2018; **87**: 1263-1269 [PMID: 29309781 DOI: 10.1016/j.gie.2017.12.025]

10 Zhang ML, Arpin RN, Brugge WR, Forcione DG, Basar O, Pitman MB. Moray micro forceps biopsy improves the diagnosis of specific pancreatic cysts. *Cancer Cytopathol* 2018; Epub ahead

- of print [PMID: 29660844 DOI: 10.1002/cncy.21988]
- 11 **Adsay NV**, Merati K, Basturk O, Iacobuzio-Donahue C, Levi E, Cheng JD, Sarkar FH, Hruban RH, Klimstra DS. Pathologically and biologically distinct types of epithelium in intraductal papillary mucinous neoplasms: delineation of an “intestinal” pathway of carcinogenesis in the pancreas. *Am J Surg Pathol* 2004; **28**: 839-848 [PMID: 15223952 DOI: 10.1097/00000478-200407000-00001]
 - 12 **Kim J**, Jang KT, Mo Park S, Lim SW, Kim JH, Lee KH, Lee JK, Heo JS, Choi SH, Choi DW, Rhee JC, Lee KT. Prognostic relevance of pathologic subtypes and minimal invasion in intraductal papillary mucinous neoplasms of the pancreas. *Tumour Biol* 2011; **32**: 535-542 [PMID: 21190101 DOI: 10.1007/s13277-010-0148-z]
 - 13 **Sadakari Y**, Ohuchida K, Nakata K, Ohtsuka T, Aishima S, Takahata S, Nakamura M, Mizumoto K, Tanaka M. Invasive carcinoma derived from the nonintestinal type intraductal papillary mucinous neoplasm of the pancreas has a poorer prognosis than that derived from the intestinal type. *Surgery* 2010; **147**: 812-817 [PMID: 20060146 DOI: 10.1016/j.surg.2009.11.011]
 - 14 **Kuboki Y**, Shimizu K, Hatori T, Yamamoto M, Shibata N, Shiratori K, Furukawa T. Molecular biomarkers for progression of intraductal papillary mucinous neoplasm of the pancreas. *Pancreas* 2015; **44**: 227-235 [PMID: 25423558 DOI: 10.1097/MPA.0000000000000253]
 - 15 **Amato E**, Molin MD, Mafficini A, Yu J, Malleo G, Rusev B, Fassan M, Antonello D, Sadakari Y, Castelli P, Zamboni G, Maitra A, Salvia R, Hruban RH, Bassi C, Capelli P, Lawlor RT, Goggins M, Scarpa A. Targeted next-generation sequencing of cancer genes dissects the molecular profiles of intraductal papillary neoplasms of the pancreas. *J Pathol* 2014; **233**: 217-227 [PMID: 24604757 DOI: 10.1002/path.4344]
 - 16 **Layfield LJ**, Jarboe EA. Cytopathology of the pancreas: neoplastic and nonneoplastic entities. *Ann Diagn Pathol* 2010; **14**: 140-151 [PMID: 20227021 DOI: 10.1016/j.anndiagpath.2009.12.007]
 - 17 **Origuchi N**, Kimura W, Muto T, Esaki Y. Pancreatic mucin-producing adenocarcinoma associated with a pancreatic stone: report of a case. *Surg Today* 1998; **28**: 1261-1265 [PMID: 9872545 DOI: 10.1007/BF02482811]
 - 18 **Zapiach M**, Yadav D, Smyrk TC, Fletcher JG, Pearson RK, Clain JE, Farnell MB, Chari ST. Calcifying obstructive pancreatitis: a study of intraductal papillary mucinous neoplasm associated with pancreatic calcification. *Clin Gastroenterol Hepatol* 2004; **2**: 57-63 [PMID: 15017633 DOI: 10.1016/S1542-3565(03)00292-1]
 - 19 **Kalaitzakis E**, Braden B, Trivedi P, Sharifi Y, Chapman R. Intraductal papillary mucinous neoplasm in chronic calcifying pancreatitis: egg or hen? *World J Gastroenterol* 2009; **15**: 1273-1275 [PMID: 19291831 DOI: 10.3748/wjg.15.1273]

P- Reviewer: Hoff DAL, Krishna SG **S- Editor:** Ji FF
L- Editor: A **E- Editor:** Tan WW





Published by **Baishideng Publishing Group Inc**
7901 Stoneridge Drive, Suite 501, Pleasanton, CA 94588, USA
Telephone: +1-925-223-8242
Fax: +1-925-223-8243
E-mail: bpgoffice@wjgnet.com
Help Desk: <http://www.f6publishing.com/helpdesk>
<http://www.wjgnet.com>

