

World Journal of *Stem Cells*

World J Stem Cells 2020 January 26; 12(1): 1-99





EDITORIAL

- 1 Adipose stromal/stem cells in regenerative medicine: Potentials and limitations
Baptista LS

REVIEW

- 8 Regeneration of the central nervous system-principles from brain regeneration in adult zebrafish
Zambusi A, Ninkovic J
- 25 Inducing human induced pluripotent stem cell differentiation through embryoid bodies: A practical and stable approach
Guo NN, Liu LP, Zheng YW, Li YM

ORIGINAL ARTICLE

Basic Study

- 35 Sphere-forming corneal cells repopulate dystrophic keratoconic stroma: Implications for potential therapy
Wadhwa H, Ismail S, McGhee JJ, Werf BVD, Sherwin T
- 55 Early therapeutic effect of platelet-rich fibrin combined with allogeneic bone marrow-derived stem cells on rats' critical-sized mandibular defects
Awadeen MA, Al-Belasy FA, Ameen LE, Helal ME, Grawish ME
- 70 Generation of induced secretome from adipose-derived stem cells specialized for disease-specific treatment: An experimental mouse model
Kim OH, Hong HE, Seo H, Kwak BJ, Choi HJ, Kim KH, Ahn J, Lee SC, Kim SJ
- 87 HIF-2 α regulates CD44 to promote cancer stem cell activation in triple-negative breast cancer *via* PI3K/AKT/mTOR signaling
Bai J, Chen WB, Zhang XY, Kang XN, Jin LJ, Zhang H, Wang ZY

ABOUT COVER

Editorial Board Member of *World Journal of Stem Cells*, Nicolas Dard, MSc, PhD, Associate Professor, Department Science, Medicine, Human Biology, University Paris 13, Bobigny 93017, France

AIMS AND SCOPE

The primary aim of *World Journal of Stem Cells (WJSC, World J Stem Cells)* is to provide scholars and readers from various fields of stem cells with a platform to publish high-quality basic and clinical research articles and communicate their research findings online.

WJSC publishes articles reporting research results obtained in the field of stem cell biology and regenerative medicine, related to the wide range of stem cells including embryonic stem cells, germline stem cells, tissue-specific stem cells, adult stem cells, mesenchymal stromal cells, induced pluripotent stem cells, embryoid bodies, embryonal carcinoma stem cells, hemangioblasts, hematopoietic stem cells, lymphoid progenitor cells, myeloid progenitor cells, etc.

INDEXING/ABSTRACTING

The *WJSC* is now indexed in PubMed, PubMed Central, Science Citation Index Expanded (also known as SciSearch®), Journal Citation Reports/Science Edition, Biological Abstracts, and BIOSIS Previews. The 2019 Edition of Journal Citation Reports cites the 2018 impact factor for *WJSC* as 3.534 (5-year impact factor: N/A), ranking *WJSC* as 16 among 26 journals in Cell and Tissue Engineering (quartile in category Q3), and 94 among 193 journals in Cell Biology (quartile in category Q2).

RESPONSIBLE EDITORS FOR THIS ISSUE

Responsible Electronic Editor: Yan-Xia Xing

Proofing Production Department Director: Yun-Xiaojuan Wu

NAME OF JOURNAL

World Journal of Stem Cells

ISSN

ISSN 1948-0210 (online)

LAUNCH DATE

December 31, 2009

FREQUENCY

Monthly

EDITORS-IN-CHIEF

Tong Cao, Shengwen Calvin Li, Carlo Ventura

EDITORIAL BOARD MEMBERS

<https://www.wjgnet.com/1948-0210/editorialboard.htm>

EDITORIAL OFFICE

Jin-Lei Wang, Director

PUBLICATION DATE

January 26, 2020

COPYRIGHT

© 2020 Baishideng Publishing Group Inc

INSTRUCTIONS TO AUTHORS

<https://www.wjgnet.com/bpg/gerinfo/204>

GUIDELINES FOR ETHICS DOCUMENTS

<https://www.wjgnet.com/bpg/GerInfo/287>

GUIDELINES FOR NON-NATIVE SPEAKERS OF ENGLISH

<https://www.wjgnet.com/bpg/gerinfo/240>

PUBLICATION MISCONDUCT

<https://www.wjgnet.com/bpg/gerinfo/208>

ARTICLE PROCESSING CHARGE

<https://www.wjgnet.com/bpg/gerinfo/242>

STEPS FOR SUBMITTING MANUSCRIPTS

<https://www.wjgnet.com/bpg/GerInfo/239>

ONLINE SUBMISSION

<https://www.f6publishing.com>



Basic Study

Early therapeutic effect of platelet-rich fibrin combined with allogeneic bone marrow-derived stem cells on rats' critical-sized mandibular defects

Muhammad A Awadeen, Fouad A Al-Belasy, Laila E Ameen, Mohamad E Helal, Mohammed E Grawish

ORCID number: Muhammad A Awadeen (0000-0001-5413-4491); Fouad A Al-Belasy (0000-0001-9857-6873); Laila E Amin (0000-0002-2357-0810); Mohamad E Helal (0000-0002-0434-1529); Mohammed E Grawish (0000-0003-4732-8022).

Author contributions: Awadeen MA generated the figures, tables and wrote the manuscript; Al-Belasy FA, Grawish ME, Ameen LE and Helal ME provided an intellectual contribution to the content, contributed to writing of the manuscript, and made all critical revisions; all authors read, reviewed and approved the final version of the manuscript.

Institutional animal care and use committee statement: All experimental procedures were performed under a protocol approved by the Ethics Committee of the Faculty of Dentistry, Mansoura University, Egypt. The rats were cared for and housed in standard cages by the guidelines of the Faculty of Medicine, Medical Research Centre, Mansoura University, Egypt.

Conflict-of-interest statement: Authors declare no conflict of interests for this article.

Data sharing statement: The datasets supporting the conclusions of this article are included in the article.

ARRIVE guidelines statement: The authors have read the ARRIVE

Muhammad A Awadeen, Mohammed E Grawish, Department of Oral Biology, Faculty of Oral and Dental Medicine, Delta University for Science and Technology, Mansoura 11152, Egypt

Fouad A Al-Belasy, Department of Oral Surgery and Anesthesia, Faculty of Oral and Dental Medicine, Delta University for Science and Technology, Mansoura 11152, Egypt

Laila E Ameen, Mohamad E Helal, Mohammed E Grawish, Department of Oral Biology, Faculty of Dentistry, Mansoura University, Mansoura 35516, Egypt

Corresponding author: Mohammed E Grawish, BDS, MSc, PhD, Professor, Department of Oral Biology, Faculty of Dentistry, Mansoura University, Dakahlia Governorate, Mansoura 35516, Egypt. grawish2005@yahoo.com

Abstract

BACKGROUND

Critically sized bone defects represent a significant challenge to orthopaedic surgeons worldwide. These defects generally result from severe trauma or resection of a whole large tumour. Autologous bone grafts are the current gold standard for the reconstruction of such defects. However, due to increased patient morbidity and the need for a second operative site, other lines of treatment should be introduced. To find alternative unconventional therapies to manage such defects, bone tissue engineering using a combination of suitable bioactive factors, cells, and biocompatible scaffolds offers a promising new approach for bone regeneration.

AIM

To evaluate the healing capacity of platelet-rich fibrin (PRF) membranes seeded with allogeneic mesenchymal bone marrow-derived stem cells (BMSCs) on critically sized mandibular defects in a rat model.

METHODS

Sixty-three Sprague Dawley rats were subjected to bilateral bone defects of critical size in the mandibles created by a 5-mm diameter trephine bur. Rats were allocated to three equal groups of 21 rats each. Group I bone defects were irrigated with normal saline and designed as negative controls. Defects of group II were grafted with PRF membranes and served as positive controls, while defects of group III were grafted with PRF membranes seeded with allogeneic BMSCs. Seven rats from each group were killed at 1, 2 and 4 wk. The mandibles

guidelines, and the manuscript was prepared and revised according to the ARRIVE guidelines.

Open-Access: This article is an open-access article which was selected by an in-house editor and fully peer-reviewed by external reviewers. It is distributed in accordance with the Creative Commons Attribution Non Commercial (CC BY-NC 4.0) license, which permits others to distribute, remix, adapt, build upon this work non-commercially, and license their derivative works on different terms, provided the original work is properly cited and the use is non-commercial. See: <http://creativecommons.org/licenses/by-nc/4.0/>

Manuscript source: Invited Manuscript.

Received: March 7, 2019

Peer-review started: March 8, 2019

First decision: April 16, 2019

Revised: May 13, 2019

Accepted: November 29, 2019

Article in press: November 29, 2019

Published online: January 26, 2020

P-Reviewer: Goebel WS, Jun VM, Miloso M, Li SC

S-Editor: Ma YJ

L-Editor: A

E-Editor: Ma YJ



were dissected and prepared for routine haematoxylin and eosin (HE) staining, Masson's trichrome staining and CD68 immunohistochemical staining.

RESULTS

Four weeks postoperatively, the percentage area of newly formed bone was significantly higher in group III (0.88 ± 0.02) than in groups I (0.02 ± 0.00) and II (0.60 ± 0.02). The amount of granulation tissue formation was lower in group III (0.12 ± 0.02) than in groups I (0.20 ± 0.02) and II (0.40 ± 0.02). The number of inflammatory cells was lower in group III (0.29 ± 0.03) than in groups I (4.82 ± 0.08) and II (3.09 ± 0.07).

CONCLUSION

Bone regenerative quality of critically sized mandibular bone defects in rats was better promoted by PRF membranes seeded with BMSCs than with PRF membranes alone.

Key words: Platelet-rich fibrin membrane; Bone marrow-derived stem cells; Critical-sized mandibular defects; Rats; Histological and immunohistochemical staining

©The Author(s) 2020. Published by Baishideng Publishing Group Inc. All rights reserved.

Core tip: Our findings are derived from a rat model for treating critical-sized mandibular bone defects. Defects were grafted with platelet-rich fibrin (PRF) membranes seeded with allogeneic bone marrow-derived stem cells (BMSCs). Our findings confirm the *in vivo* anti-inflammatory effects of allogeneic BMSCs. In addition, BMSCs seeded on the PRF membranes exhibited beneficial syngeneic effects in promoting and accelerating the healing of critically sized mandibular defects. Routine and specific histological and immunohistochemical staining demonstrated for the first time that experimentally treated critically sized mandibular defects with PRF membrane and BMSC combined therapy increased the amount and the rate of the newly formed bone and decreased the amount of granulation tissue with a reduction in the number of inflammatory cell infiltrates.

Citation: Awadeen MA, Al-Belasy FA, Ameen LE, Helal ME, Grawish ME. Early therapeutic effect of platelet-rich fibrin combined with allogeneic bone marrow-derived stem cells on rats' critical-sized mandibular defects. *World J Stem Cells* 2020; 12(1): 55-69

URL: <https://www.wjgnet.com/1948-0210/full/v12/i1/55.htm>

DOI: <https://dx.doi.org/10.4252/wjsc.v12.i1.55>

INTRODUCTION

Animal models are often considered appropriate analogues to clinical conditions. Such models have been appropriately used to check the reliability of a particular hypothesis to recognize the pathogenesis of new toxicity before clinical settings^[1]. Rodents share many features with humans, and they are suitable for answering many research questions. They have biological, genetic, and behavioural characteristics closely resembling those of humans, and many symptoms of human disorders can be replicated in rats^[2]. One of the major surgical challenges in regenerative medicine is the reconstruction of critically sized bone defects in the craniofacial complex. The treatment of such defects remains debated, particularly defects that are of a critical size caused by removal of a tumour, trauma or congenital malformations and abnormalities. Current treatments depend on the use of autologous bone grafts as a gold standard and consequently have many disadvantages, such as an insufficient amount of bone for prosthetic rehabilitation and donor site morbidity^[3].

The advent of a new era of tissue engineering-based strategies has led to promising techniques for the reconstruction of cranio-maxillofacial defects that are of critical size^[4]. Significant progress has been made in craniofacial surgery with the usage of tissue engineering-based therapies that employ biomaterial scaffolds covered with adult osteogenic cells and/or osteoinductive factors^[5]. Adult mesenchymal stem cells and biomaterials/scaffold-based bone substitutes are a favourable alternative to natural bone grafts^[6]. Tissue-engineered bone alternates are fundamentally intended to reproduce bone autograft performance with the least injury and morbidity to the

patient while achieving the mechanical properties that are mandatory for bone regeneration and reconstruction. Several techniques have been developed that integrate combinations of osteoinductive signals, osteogenic cells and osteoconductive scaffolds or matrices^[7].

Platelet concentrates are used to enhance osseous tissue healing in oral and craniofacial surgery^[8]. They can stimulate bone regeneration with minimum inflammatory response and unwanted complications. The usage of these concentrates was derived from the high content of growth factors that can be liberated from platelets at the time of tissue damage; these growth factors are essential for hard and soft tissue repair mechanisms. Among the advantages of platelet concentrates, their safety as an autologous source helps enhance early stability of grafts^[9]. In recent years, platelet-rich fibrin (PRF) has gained wide attention for its utilization as a biocompatible regenerative material not only in the dental field but also in medical fields^[10].

Mesenchymal stem cells (MSCs) are multipotent, can be isolated from multiple distinctive tissues, and have the ability to differentiate into several cell types of cells, such as osteoblasts and pre-osteogenic chondroblasts^[11]. The use of MSCs in tissue engineering is highly recommended because they have a high osteogenic differentiation capacity^[12]. The integration of MSCs into bone tissue-engineered biomaterials is a widely studied technique for enhancing bone osteointegration and formation in the repair of bony defects. These cells can migrate to sites of injury, they are capable of suppressing the local immune response, and they are available in large quantities from the patients themselves^[13]. Cumulative evidence has proven that bone marrow-derived stem cells (BMSCs) play an efficient role in bone regeneration in a variety of orthopaedic diseases; however, some restrictions still hinder their use in clinical settings. A major obstacle lies in their very low yield, and accordingly, an adequate number of MSCs for successful bone regeneration may be transplanted into defect sites^[14].

Previous studies have reported the use of combined therapy of MSCs with PRF concentrate for the treatment of articular cartilage defects^[15-18], mandibular reconstruction and regeneration^[19,20], alveolar bone defects and clefts^[21,22], tibial bone defects^[23] and bone remodelling^[24]. However, none of these studies performed experiments on a critically sized defect model. We hypothesized that combination therapy of PRF membranes and BMSCs may enable the reconstruction of critically sized mandibular defects in rats. The main purpose of the present study was to assess the possible regenerative capacity of PRF membranes with/without allogeneic BMSCs on critically sized defects in rat mandibles. Our null hypothesis was that PRF membranes, in combination with BMSCs, have no effect on the regenerative capacity of critically sized mandibular defects in rats. The ARRIVE Checklist (<https://www.nc3rs.org.uk/arrive-guidelines>) and the guidelines of the Animal Research: Reporting *In Vivo* Experiments were followed in performing this study.

MATERIALS AND METHODS

Animal selection and ethical approval

G* Power 3.1.9.2 software was used to statistically compute the sample size of this animal study. An *a priori* analysis was performed to compute the required sample size, and ANOVA was then performed to test for fixed effects, special effects, main effects, and interactions. The input parameters were an α error probability of 0.05, an effect size f of 0.40, a power of 0.95 and 3 degrees of freedom, as the predictor variables included 3 examination time points and 3 groups. The estimated sample size was 121. Five additional rats were included to allow division of the total number by 3 without a remainder, and consequently, the sample size was 126 (42 rats/group). The mandibular surgical defects were performed bilaterally (21 rats/group); thus, the sample size was 63 rats.

Sixty-three adult, male, pathogen-free Sprague Dawley rats were selected, housed and cared for in standard cages in accordance with the guiding principles of the Faculty of Medicine, Medical Research Centre, Mansoura University, Egypt. The rats were housed at a temperature under 22 °C and at 65%-70% relative humidity. All rats were maintained in a 12-h light and 12-h dark cycle and were fed a regular diet with water. The Research Randomizer software package (<https://www.randomizer.org/>) was used to randomly assign the rats into 3 equal groups (I, II, and III) of 21 animals each. All experimental steps and protocols were approved by the Ethical Committee of Research Center at Faculty of Dentistry, Mansoura University, Egypt.

PRF preparation technique

Blood samples were collected from the orbital sinus of ten rats under anaesthesia (xylazine + ketamine) through a punctured tube devoid of anticoagulant into 10-mL test tubes, which were rapidly centrifuged (Centrifuge Z 206 A HERMLE Labortechnik GmbH, Germany) for 10 min at 3000 rpm. After centrifugation, three layers formed in the test tube: red blood cells collected at the bottom, a PRF clot formed in the middle and cellular plasma collected at the surface. The PRF clot was easily separated from the tube and then squeezed between two hard objects to transform it into a thin PRF membrane (Figure 1A).

Source of allogeneic BMSCs

Second passage rat allogeneic BMSCs were purchased and obtained through a cryopreserved sub-cultured primary cell line of 10^6 cell density from Nile Center for Experimental Researches, Mansoura, Egypt (Figure 1B). After six months of cryopreservation, cells were thawed under a proper aseptic technique, and work was performed in a laminar flow hood. The lower half of the cryovial containing the frozen cells was rapidly thawed for 60 s in a 37 °C water bath. The cryovial was decontaminated by spraying and wiping the exterior of the vial with 70% ethanol. In a biosafety hood, cells were gently resuspended and transferred to a sterile 15-mL conical tube containing 5 mL DMEM with 10% foetal calf serum (FCS), pre-warmed at 37 °C, using a sterile transfer pipette. The BMSCs were centrifuged for 3 min at 200× g, and the supernatant was aspirated without disturbing the cell pellet. The cell pellet was resuspended in fresh, pre-warmed DMEM and transferred to a T25 flask. The flask was gently rocked and incubated in a humidified incubator specified for tissue culture at 37 °C with 5% CO₂.

Assessment of cell viability

The cell viability was determined by adding 10 µL trypan blue to 10 µL cell suspensions and mixing. Finally, 10 µL of the mixture was placed in a haemocytometer chamber (Cambridge Instruments, Buffalo, NY, United States), and the cell number was determined.

Characterization

Four million BMSCs were trypsinized and harvested. They were washed and then resuspended in phosphate-buffered saline (PBS) enriched with 3% foetal bovine serum that contained a saturating concentration (1:100) of the six subsequent fluorescein isothiocyanate-conjugated monoclonal antibodies anti-CD14, anti-CD19, anti-CD44, anti-CD45, anti-CD105 and anti-CD90 and one phycoerythrin-conjugated monoclonal antibody, anti-CD34. The cells were incubated against isotype controls in the dark for 30 min at room temperature. Normal rat IgG peridinin chlorophyll protein complex was used as an isotype control to differentiate nonspecific background signals from specific antibody signals. Then, the cells were washed using 2 mL PBS and centrifuged for 5 min at 1500 rpm, and the resulting supernatant was discarded. The cells were suspended in 0.2 mL of 0.5% paraformaldehyde in PBS. Fluorescein activated cell sorting [(FACS) Canto, BD, United States)] was used for acquisition and analysis of CD34 and CD45, and the data were analysed with BD CellQuest™ Pro version 6.0 software (dot plot). A BD Accuri C6 flow cytometer was used for the analysis of CD14, CD19, CD44, CD105 and CD90, and the data were analysed with BD Accuri C6 program software (histogram plot). All these steps were carried out at the Genetic Department, Children's Hospital, Mansoura University.

Osteogenic differentiation assay

The *in vitro* differentiation of BMSCs toward an osteogenic lineage was induced using an alizarin red assay with an ELISA reader on the 14th day. The osteogenic differentiation potential of BMSCs was assessed using a protocol described by Saeed *et al*^[25].

Seeding of BMSCs on PRF membranes

Using 48-well plates, BMSCs of passage 3 were seeded on PRF pieces at a density of 5×10^5 cells/well. The cells were cultured on the PRF membrane pieces in 200 µL of DMEM with 5% CO₂ at 37 °C in a humidified atmosphere for 3 d. The cultures were microscopically observed at this stage.

Surgical procedures

Critical-sized bone defects were created in accordance with the method reported by Zhang *et al*^[26]. Briefly, all rats were anaesthetized by an intraperitoneal injection of 75 mg/kg body weight ketamine and 25 mg/kg body weight xylazine. The operative areas of all animals were shaved, and the skin covering these regions was scrubbed

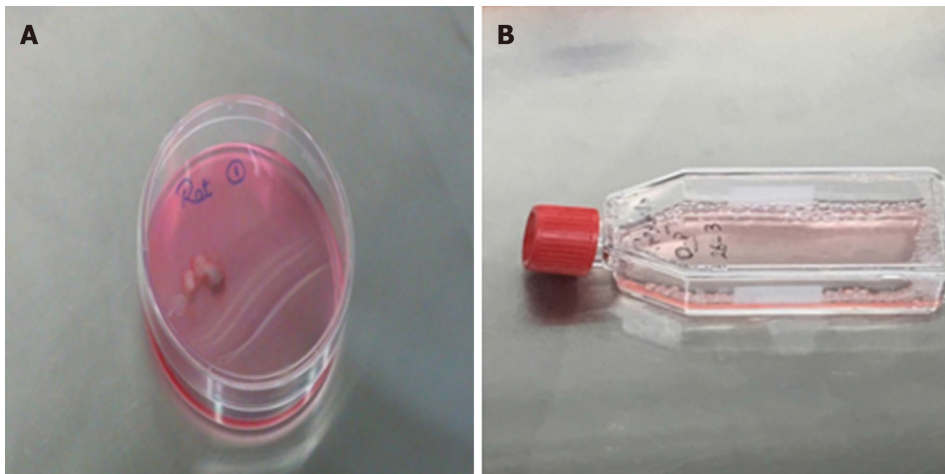

Figure 1 PRF and BMSCs in nutritional media. A: Photographs showing platelet-rich fibrin membrane in nutritional media ready for incubation; B: Photographs showing a T25 flask containing 1×10^6 of bone marrow-derived stem cells in nutritional media.

thoroughly with povidone-iodine (Betadine). A 1-cm incision above and parallel with the mandible was made using Bard-Parker No. 15 blade. The lower boundary of the mandible was exposed by blunt dissection. A bone defect of critical size with a depth of 2 mm was produced using a 5 mm diameter trephine bur, contiguous with the inferior border of the mandible and posterior to the incisor (Figure 2A).

Experimental design

In group I, defects were irrigated with saline solution and left empty to serve as controls. Group II defects were grafted with PRF membrane by which the incubated PRF membrane was sliced into 5 mm pieces and then carefully placed into the defects using sterilized scissors. Group III defects were grafted with PRF membrane seeded with BMSCs. The previously isolated and cultured BMSCs were seeded on PRF membrane that was sliced into 5 mm segments and placed into the defects. The surgical area was washed with normal saline, and the two edges of the skin were sutured using 3/0 silk mounted on a 3/8 half-circle needle. Seven rats from each group were euthanized at time points of 1, 2 and 4 wk.

Histological analysis

The mandibles were removed, fixed in buffered formalin for 4 h, decalcified in ethylenediaminetetraacetic acid solution and embedded in paraffin. Serial sections were cut at 4 μ m thickness. Sections of specimens were processed for routine haematoxylin and eosin (HE) staining, Masson's trichrome staining (for revealing collagen fibres and newly formed bone), and CD68 immunohistochemical staining to detect the number of inflammatory cell infiltrates.

Histomorphometric analysis

Slides stained with Masson's trichrome were investigated using an Olympus microscope with a 1/2 photo adaptor. Digital images were captured by a ToupView digital camera with an objective lens for a magnification of $\times 4$. Seven images with 300 dpi resolution from each group at each time point were digitally analysed with Fiji Image processing software (<https://fiji.sc/>). The parameters assessed were the total tissue area, including unmineralized bone or osteoid area (OA), and granulation tissue (GT)^[27]. To count the number of inflammatory cell infiltrates, VideoTest Morphology[®] software (Russia) on an Intel[®] Core I3[®] based computer was used for staining quantification and area measurements of the resultant immunostained images.

Statistical analysis

Statistical Package for the Social Sciences, version 21.0 (SPSS, IBM Corp., Armonk, NY, United States) was used for statistical evaluation of the tabulated raw data. Normality of the distribution was evaluated using the Shapiro-Wilk statistical test, and homogeneity of variance was tested using Levene's test. OA, GT, and the number of inflammatory cell infiltrates were calculated as descriptive values. Two-way ANOVA was used to determine significant differences between the different groups, followed by Tukey's post hoc statistical test. Student's *t*-test was used to determine significant differences between the two groups. Mean differences were considered

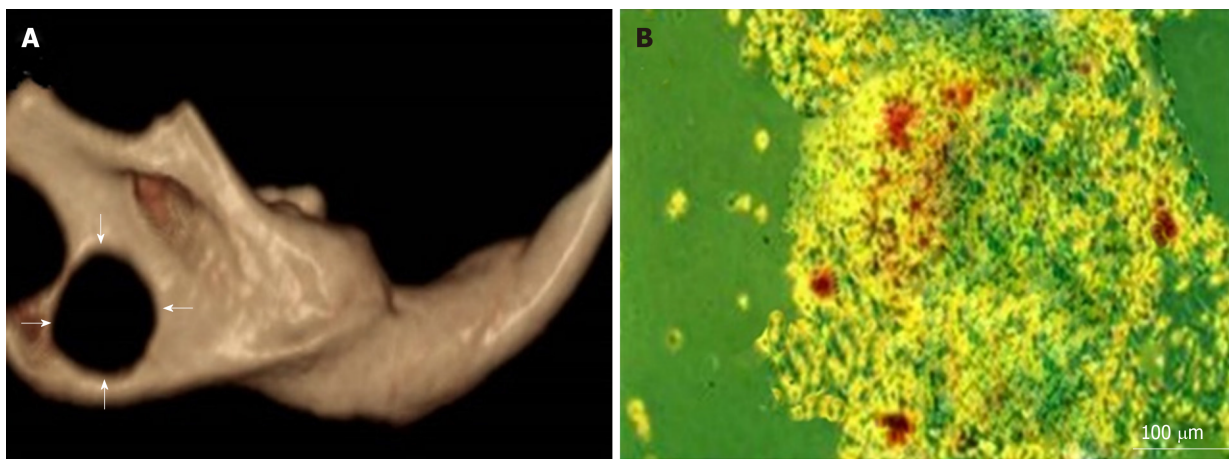

Figure 2 CBCT and inverted microscopic imaging. A: CBCT images of critical-sized defects (arrows) in rats' mandibles; B: An inverted light microscopic image of bone marrow-derived stem cells differentiated in osteogenic medium with mineralized deposits identified by alizarin red staining on the 7th day.

statistically significant at $P < 0.05$.

RESULTS

Clinical results

Rats generally recovered quickly within 2 d after surgery and returned to their routine activities, such as grooming, eating and drinking. The rats showed normal chewing efficiency without any weight loss or postoperative complications at the three experimental time points.

Osteodifferentiation results

Mineralized nodules were formed and stained with alizarin red within all wells (Figure 2B).

Flow cytometric analysis for characterization of BMSCs

The results of flow cytometric analysis revealed that surface markers of the BMSCs were strongly negative for CD34 (6.8%), CD45 (6.8%) and CD19 (2.7%) and moderately negative for CD14 (48.4%), while their surface markers were positive for CD44 (59.1%), CD105 (61.4%) and CD90 (74%) (Figure 3), confirming the immunophenotypic profile of the BMSCs and the adequate collection and isolation of these cells from bone marrow samples.

HE staining results

One week postoperatively, group I empty bone defects that were irrigated only with normal saline showed loose connective tissue containing many inflammatory cells and debris of bone spicules. At 2 wk postoperatively, fibroblast-like cells were increased in number, and the connective tissue became more organized concomitant with a decrease in the number of inflammatory cells. Four weeks postoperatively, the majority of the area of the bone defects remained free of bone and was filled only with dense connective tissue that contained fewer cells and more collagen fibres with a very minute amount of newly formed bone limited to the borders of the defects. After the first postoperative week, the bone defects of group II were filled with connective tissue of high vascularity consisting of proliferating fibroblasts, newly formed capillaries and a residual of inflammatory cells. In addition, thin layers of osteoid were formed at the edges of the defects. At the second postoperative week, newly formed thin projections of interconnected trabecular bone were formed and extended from the lateral walls to the central regions of the defects. The GT at the edges of the defects was markedly decreased. At the fourth postoperative week, the defects showed thin osteoid bone trabeculae oriented perpendicular to the old bone and radiated to the centre of the defects with wide bone marrow spaces. In group III, the bone defects after the first postoperative week showed newly formed thin bone trabeculae lined by osteoblasts at the borders of the defects and osteoid tissue formation intermingled with GT with inflammatory cell infiltration in the central area. At 2 wk postoperatively, there was an increased number of more organized bone trabeculae with narrow bone marrow spaces. At 4 wk postoperatively, the borders of

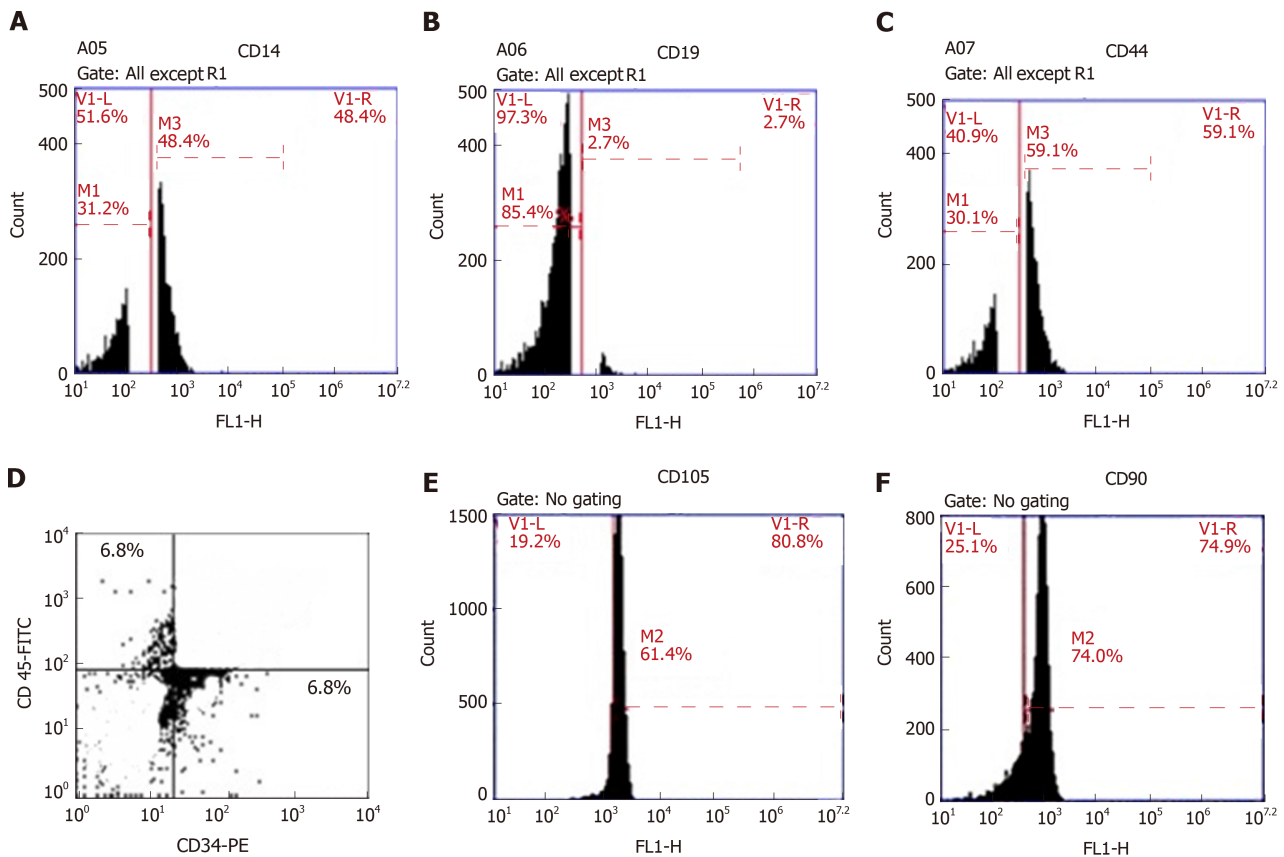

Figure 3 Plots of the flow cytometric analysis of bone marrow-derived stem cells. A: anti-CD14; B: anti-CD19; C: anti-CD44; D: anti-CD34 (FL1-H) and anti-CD45 (FL2-H); E: anti-CD105; F: anti-CD90. A, B, C, E, and F are histograms of the relative fluorescence height (FL1-H) of surface markers against cell count, while D is a dot plot of the relative fluorescence height of the surface marker CD34-PE (FL1-H) against the relative fluorescence height of the surface marker CD45-FITC (FL2-H).

the bone defects became indistinct and were difficult to differentiate from the original surrounding bone (Figure 4).

Masson's trichrome staining results

With Masson's trichrome staining, the cytoplasm and osteoids are coloured red, collagen and mineralized bone are coloured blue, and nuclei are stained black to dark brown. Four weeks postoperatively, the group I bone defects showed a small amount of loose irregular connective tissue without new bone formation throughout the whole defect (Figure 5A-C). Engrafting the defects with PRF membranes in the defects of group II encouraged the formation of bony projections that enlarged to form thin bone tissue strips in the central area of the bony defect. These centrally located bony islands were enclosed by dense connective tissue of blue colour. The bone defects revealed intimate integration of newly formed osteoid tissue with the old mature lamellar bone, characterized by more red-stained newly formed osteoid tissue and deep blue-stained mineralized areas (Figure 5D-F). A marked increase in the amount of new bone formation was observed after the fourth postoperative week in group III, which was treated with both PRF membrane and BMSCs. The development of high-quality lamellar mature bone was clearly observed at 4 wk postoperatively, and the defect was ultimately occupied with bone (Figure 5G-I).

Two-way ANOVA of the mean values of OA (Figure 6) and the amount of GT (Figure 6) revealed significant differences between different time points ($P < 0.05$) and different groups ($P < 0.05$) and a significant interaction of time and group ($P < 0.05$). After weeks 1, 2, and 4, group III exhibited the highest mean values of OA (0.18 ± 0.04 , 0.40 ± 0.02 and 0.88 ± 0.02 , respectively), whereas group I exhibited the lowest mean values at the same time points (0.01 ± 0.00 , 0.02 ± 0.00 and 0.02 ± 0.00 , respectively). The mean values of OA in group II after weeks 1, 2, and 4 were 0.10 ± 0.02 , 0.22 ± 0.04 and 0.60 ± 0.02 , respectively (Table 1). After weeks 1, 2 and 4, the mean values of the amount of GT in group III were 0.88 ± 0.02 , 0.60 ± 0.03 and 0.12 ± 0.02 , respectively, whereas mean values of GT in group I after the same time points were 0.03 ± 0.00 , 0.05 ± 0.00 and 0.20 ± 0.02 , respectively. The mean values of GT after weeks 1, 2 and 4 in group II were 0.90 ± 0.03 and 0.88 ± 0.03 and 0.40 ± 0.02 , respectively (Table 2).

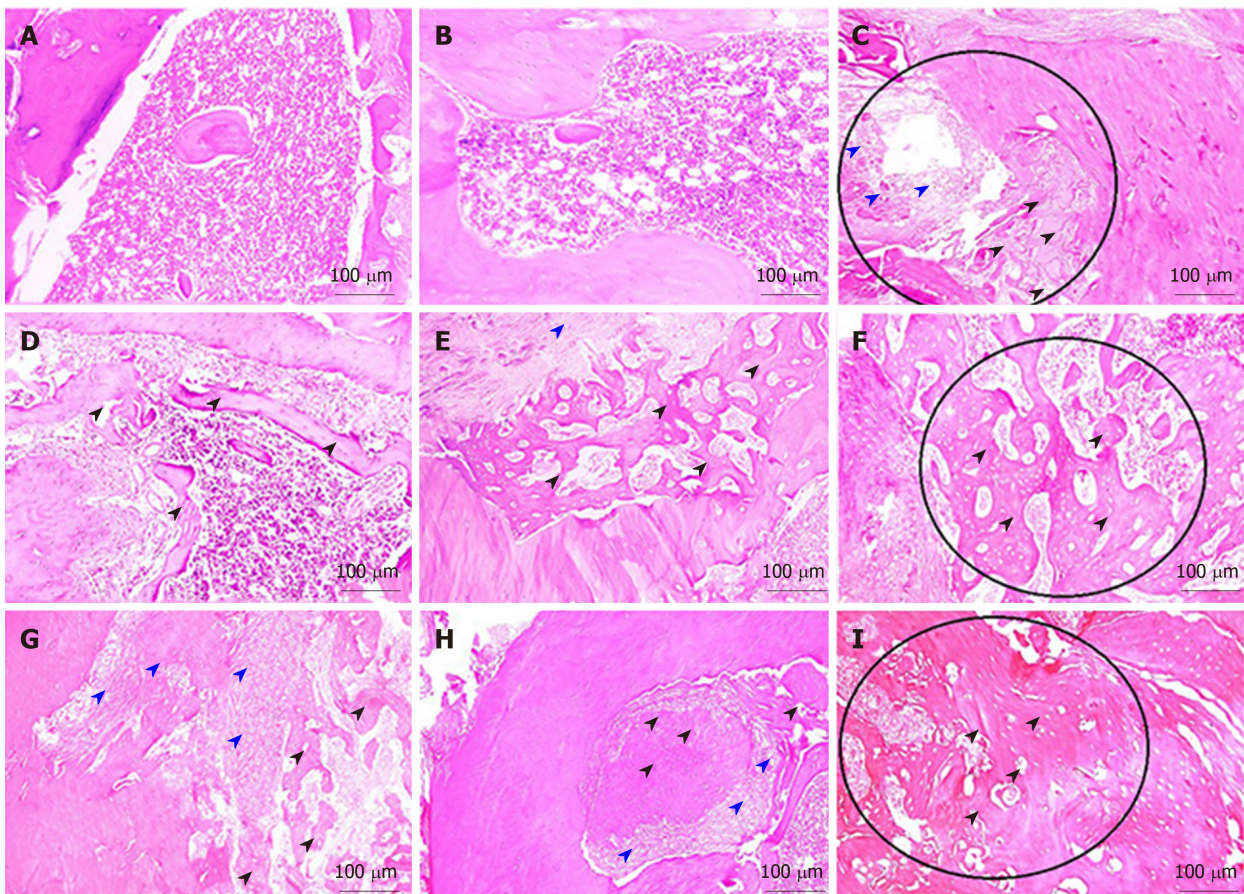

Figure 4 Hematoxylin and eosin staining. A-C: Decalcified 4-µm thick sections showing the empty bone defect area of group I at 1, 2 and 4 wk; D-F: the bone defect area of group II grafted with rich fibrin membrane at 1, 2 and 4 wk; G-I: the bone defect area of group III grafted with platelet-rich fibrin membrane and seeded with bone marrow-derived stem cells at 1, 2 and 4 wk. Black arrowheads (osteoid bone); red arrowheads (granulation tissue).

Tukey's post hoc test revealed significant differences in OA between groups I and II, groups I and III and groups II and III at each examination time point. The statistical test revealed significant differences in the amount of GT between groups I and II, groups I and III and groups II and III at 2 and 4 wk. At the 1-wk examination, no significant difference was found between groups II and III, whereas significant differences were found between groups I and II and groups I and III. Student's *t*-test revealed significant differences in the mean OA between 1 and 2 wk, 1 and 4 wk and 2 and 4 wk for group II and group III but no significant differences between these time points for group I. Significant differences were found in the amount of GT between 1 and 4 wk and 2 and 4 wk for groups I, II and III. No significant differences were found between 1 and 2 wk for groups I and II, while a significant difference was found for group III (Tables 1 and 2).

Immunohistochemical results

According to CD68 immunostaining, the bone defects of group I at the 4th week showed intense positive immune reactivity to CD68. The GT of group II at the 4th week showed moderate immune reactivity to the CD68 antibody. The bone defects of group III at the 4th week showed negativity for the immune reaction after the formation of large bone trabeculae. Two-way ANOVA of the number of inflammatory cell infiltrates (Figure 6) revealed a significant difference between different time points ($P < 0.05$) and groups ($P < 0.05$) and a significant interaction of time and group ($P < 0.05$). The highest mean values of CD68-immunostained inflammatory cells were found in group I, which corresponded to 29.22 ± 2.53 , 15.62 ± 1.09 and 4.82 ± 0.08 at weeks 1, 2, and 4, respectively. The lowest mean values of CD68-immunostained inflammatory cells were found in group III, which were 19.04 ± 0.95 , 8.13 ± 0.13 , and 0.29 ± 0.03 at weeks 1, 2, and 4, respectively. The mean values in group II were 23.57 ± 1.08 , 9.92 ± 1.07 and 3.09 ± 0.07 at weeks 1, 2, and 4, respectively (Table 3, Figure 7). Tukey's *post hoc* test revealed significant differences in CD68-immunostained inflammatory cells between groups I and II, groups I and III and groups II and III at each examination time point. Student's *t*-test for the mean values of CD68

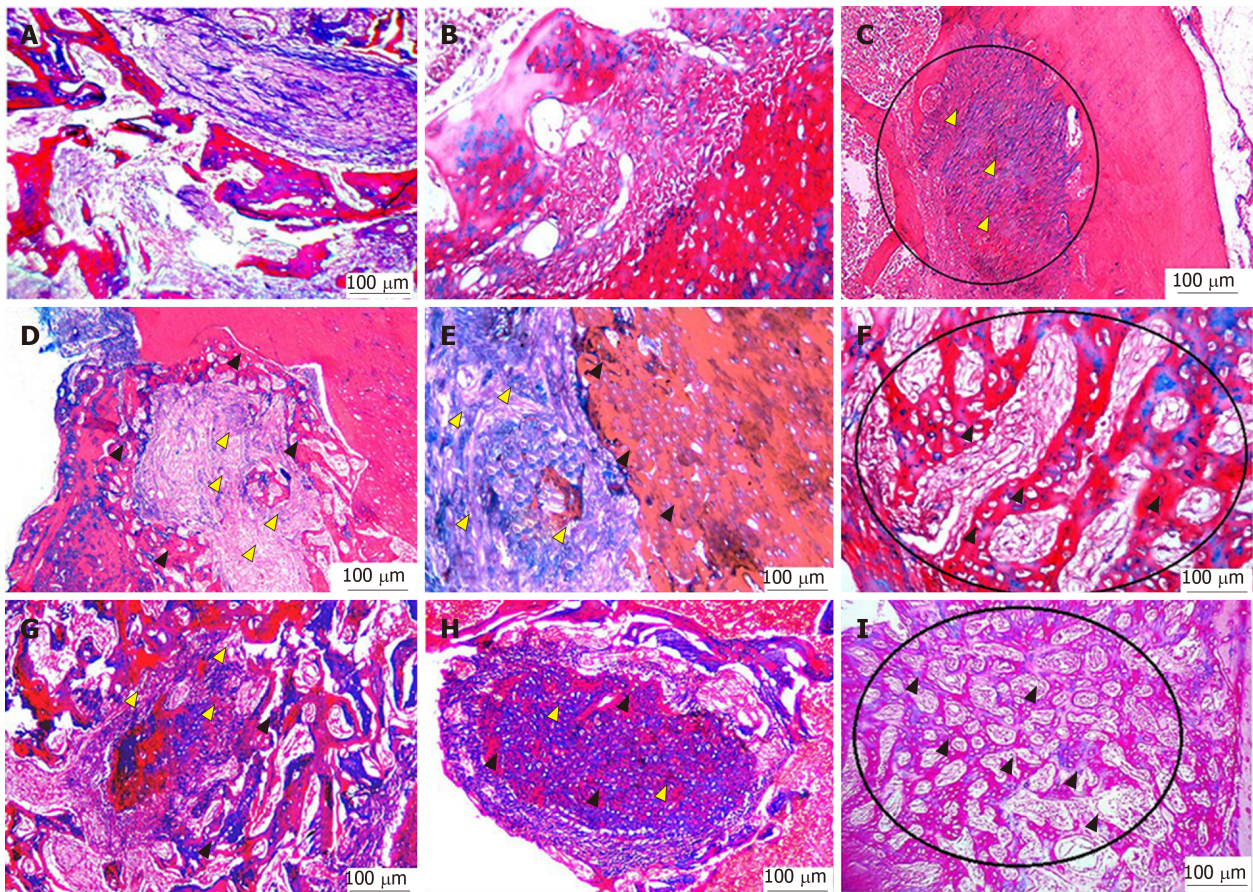

Figure 5 Masson's trichrome staining. A-C: Decalcified 4-µm thick sections showing the empty bone defect area of group I at 1, 2 and 4 wk; D-F: the bone defect area of group II grafted with rich fibrin membrane at 1, 2 and 4 wk; G-I: the bone defect area of group III grafted with platelet-rich fibrin membrane and seeded with bone marrow-derived stem cells at 1, 2 and 4 wk. Green arrowheads (osteoid bone); yellow arrowheads (granulation tissue).

immunostained inflammatory cells revealed significant differences between 1 and 2 wk, 1 and 4 wk and 2 and 4 wk for each group (Table 3).

DISCUSSION

Bone healing depends on the coordinated action of several cell types and a cascade of biological events. Bone healing is an extremely complex process and has been considered a major medical concern^[28]. The current study evaluated the efficacy of BMSCs seeded on PRF membrane in comparison with PRF membrane alone for the treatment of critically sized mandibular defects in a rat model. The HE staining results revealed that the bone defects of group II grafted with PRF membranes exhibited faster GT formation and more newly formed osteoid tissue than the bone defects of group I that were irrigated with normal saline. These results are in accordance with those of He *et al*^[29], who reported that PRF membranes released autologous and multiple growth factors that gradually induced a more durable and stronger effect on the differentiation and proliferation of rat osteoblasts. Usage of the PRF membrane appears to be a highly favourable approach for improving bone healing in a manageable and reasonably long-term effect.

The slow and natural polymerization that occurs during centrifugation of PRF leads to the development of a fibrin network with a consistent 3-dimensional pattern. Massive platelet activation occurs as a consequence of the absence of anticoagulant in the test tube. The structural configuration of PRF with progressive polymerization significantly increases the incorporation of circulating intrinsic cytokines into the fibrin meshes. This configuration implies an increase in the lifespan for these cytokines, as they will be released and used only at the time of initial cicatricial remodelling^[30].

The present study reports that group III, which was treated with a combination of BMSCs and PRF membrane, exhibited faster healing of bone defects than group II, and thus, this combination could be used to repair alveolar bone defects without the

Table 1 Two-way ANOVA for the amount of osteoid area (%) and the significance of comparisons

Groups	mean \pm SD			Student t-test (<i>P</i> value)			Two-way ANOVA (<i>P</i> value)
	Week 1	Week 2	Week 4	1 \times 2	1 \times 4	2 \times 4	
I	0.01 \pm 0.00	0.02 \pm 0.00	0.02 \pm 0.00	<i>P</i> > 0.05	<i>P</i> > 0.05	<i>P</i> > 0.05	<i>P</i> < 0.05
II	0.10 \pm 0.02	0.22 \pm 0.04	0.60 \pm 0.02	<i>P</i> < 0.05	<i>P</i> < 0.05	<i>P</i> < 0.05	
III	0.18 \pm 0.04	0.40 \pm 0.02	0.88 \pm 0.02	<i>P</i> < 0.05	<i>P</i> < 0.05	<i>P</i> < 0.05	
Tukey's test (<i>P</i> value)							
I \times II	<i>P</i> < 0.05	<i>P</i> < 0.05	<i>P</i> < 0.05				
I \times III	<i>P</i> < 0.05	<i>P</i> < 0.05	<i>P</i> < 0.05				
II \times III	<i>P</i> < 0.05	<i>P</i> < 0.05	<i>P</i> < 0.05				

need for exogenous scaffolds or additional growth factors. These results are in accordance with those of Chen *et al.*^[31], who reported that PRF membrane stimulates the proliferation of BMSCs and improves osteogenic capacity *in vivo* and *in vitro* more than PRF membrane alone. In addition, Gassling *et al.*^[32] evaluated the use of PRF membranes as scaffolds for periosteal tissue engineering and compared the *in vitro* biocompatibility and effects of both PRF membranes and collagen membranes on the proliferation of periosteal stem cells. They found that the PRF membrane is preferable to collagen as a scaffold material for human periosteal cell proliferation and is a suitable candidate for the *in vitro* cultivation of periosteal cells for engineering bony tissues.

The seeding of BMSCs on PRF membranes for topical engraftments in bone defects was performed in accordance with the report of Knapen *et al.*^[33], who found that the PRF membrane has no limited effect on the quantity, quality and kinetics of bone regeneration. This result could be attributed to the early engraftment of the PRF membrane at the time of surgery, when neither osteoblast precursors nor connective-vascularized tissue are yet available on site. In addition, the use of autologous PRF membranes seeded with BMSCs in alveolar bone defects is beneficial for organizing formative cells (especially osteoblasts) and promoting neovascularization with more rapid and faster apposition of bone matrix^[34].

These results were supported by the increase in the amount of trabecular bone with more extended trabecular width and cortical width and the greater number of osteoblasts, osteocytes and blood vessels in the bone defects in group III than in group I and group II. These results were in accordance with Simonpieri *et al.*^[35], who explained that the PRF membrane can integrate with the fibrin network and facilitate cellular migration and angiogenesis.

The statistical analysis of the histomorphometric results, namely, the amount of GT and osteoid tissue formation, revealed that the use of PRF membranes seeded with BMSCs not only enhanced new bone formation but also decreased the amount of GT formation. These results are in accordance with those of Yuanzheng *et al.*^[22], who used a combination of PRF membranes and BMSCs to enhance osteointegration of autologous iliac bone grafts in dogs and reported that complete healing was achieved according to histologic and histomorphometric analysis of the specimens.

In the current work, the statistical results of the immunohistochemical analysis of the presence of macrophages in bony defects suggested that the bone defects of group I showed the highest degree of early macrophage presence in the first week, compared with the other two groups. The obvious presence of macrophages in group III decreased markedly by the end of the 4th week, while the other groups showed higher levels of macrophages. Our results were in accordance with those of Andrew *et al.*^[36], who reported that macrophages present in wound sites increase during the early differentiation of osteoblasts and decrease during bone formation. Macrophages are important angiogenic effector cells that produce a number of growth inhibitors, stimulators and proteolytic enzymes that have the capacity to modulate new vessel formation^[37].

Compared with the results of a study performed by Alge *et al.*^[38], flow cytometric analysis of the surface markers used in the present study showed a higher profile in the negativity of CD34 and CD45 and a lower profile in the positivity of CD14, CD19, CD44, CD105, and CD90. These features may be attributed to the differences in medium composition, cell seeding density, and oxygen partial pressure, as these conditions influence cell phenotype.

Within the limitations of the current animal model and the present findings, we reject the null hypothesis and conclude that bone regenerative quality was better

Table 2 Two-way ANOVA for the amount of granulation tissue (%) and the significance of comparisons

Groups	mean \pm SD		Student <i>t</i> -test (<i>P</i> value)			Two-way ANOVA (<i>P</i> value)
	Week 1	Week 2	Week 4	1 \times 2	1 \times 4	2 \times 4
I	0.03 \pm 0.00	0.05 \pm 0.00	0.20 \pm 0.02	<i>P</i> > 0.05	<i>P</i> < 0.05	<i>P</i> < 0.05
II	0.90 \pm 0.03	0.88 \pm 0.03	0.40 \pm 0.02	<i>P</i> > 0.05	<i>P</i> < 0.05	<i>P</i> < 0.05
III	0.88 \pm 0.02	0.60 \pm 0.03	0.12 \pm 0.02	<i>P</i> < 0.05	<i>P</i> < 0.05	<i>P</i> < 0.05
Tukey's test (<i>P</i> value)						
I \times II	<i>P</i> < 0.05	<i>P</i> < 0.05	<i>P</i> < 0.05			
I \times III	<i>P</i> < 0.05	<i>P</i> < 0.05	<i>P</i> < 0.05			
II \times III	<i>P</i> > 0.05	<i>P</i> < 0.05	<i>P</i> < 0.05			

promoted with the use of PRF membranes seeded with BMSCs than with PRF membranes alone in critically sized bone defects in rats. However, further long-term and large-scale *in vivo* studies are necessary to verify our results in terms of determining the most suitable method for PRF membrane application and the adequate number of BMSCs for treating critical-sized mandibular defects. Moreover, more in-depth studies are needed to identify how the presence of BMSCs contributes to more effective bone regeneration in the presence of PRF and whether BMSCs improve growth factor release from the PRF membrane or excrete other factors that synergistically promote bone regeneration.

Table 3 Two-way ANOVA for the number of CD68 positively stained cells and the significance of comparisons

Groups	mean \pm SD			Student <i>t</i> -test (<i>P</i> value)			Two-way ANOVA (<i>P</i> value)
	Week 1	Week 2	Week 4	1 \times 2	1 \times 4	2 \times 4	
I	29.22 \pm 2.53	15.62 \pm 1.09	4.82 \pm 0.08	<i>P</i> < 0.05	<i>P</i> < 0.05	<i>P</i> < 0.05	<i>P</i> < 0.05
II	23.57 \pm 1.08	9.92 \pm 1.07	3.09 \pm 0.07	<i>P</i> < 0.05	<i>P</i> < 0.05	<i>P</i> < 0.05	
III	19.04 \pm 0.95	8.13 \pm 0.13	0.29 \pm 0.03	<i>P</i> < 0.05	<i>P</i> < 0.05	<i>P</i> < 0.05	
Tukey's test (<i>P</i> value)							
I \times II	<i>P</i> < 0.05	<i>P</i> < 0.05	<i>P</i> < 0.05				
I \times III	<i>P</i> < 0.05	<i>P</i> < 0.05	<i>P</i> < 0.05				
II \times III	<i>P</i> < 0.05	<i>P</i> < 0.05	<i>P</i> < 0.05				

A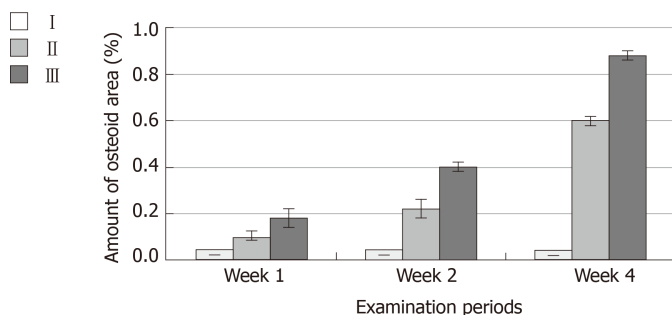 **B**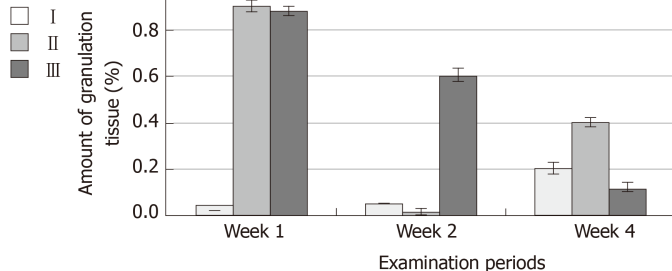 **C**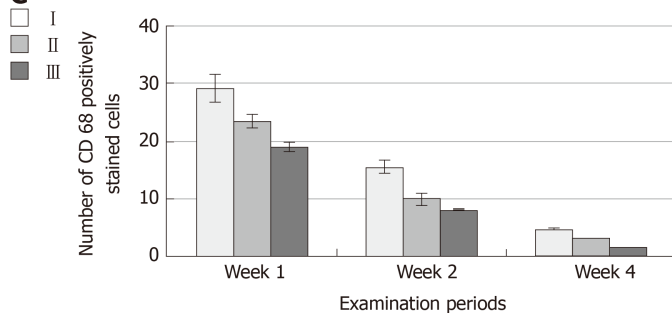 **Figure 6 Mean values of osteoid area, granulation tissue and CD68 positively stained cells.** A: Bar charts of the mean values and standard deviations of osteoid bone; B: Amount of granulation tissue; C: Number of CD68 positively stained cells.

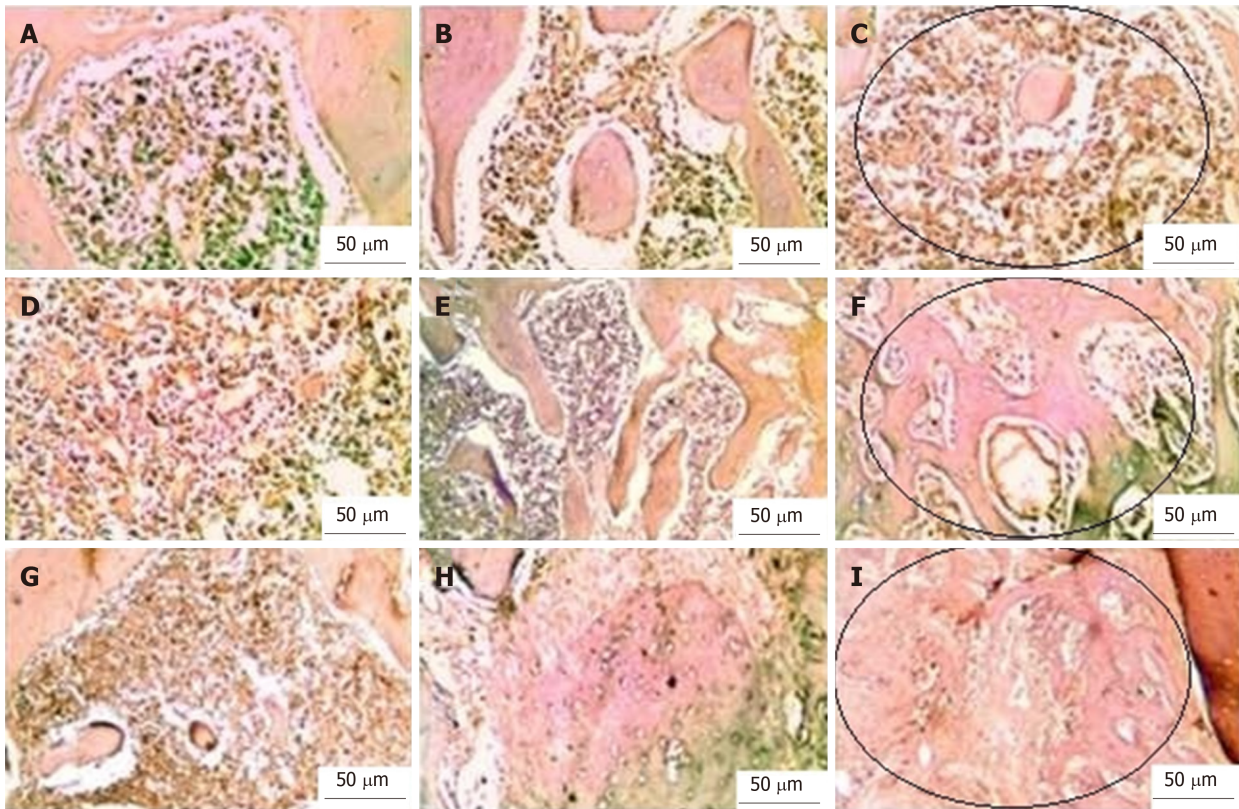

Figure 7 Photomicrograph of bone cavities of different groups at 1, 2 and 4 wk showing different immune reactivity to CD68 antibody. A-C: Group I; D-F: Group II; G-I: Group III.

ARTICLE HIGHLIGHTS

Research background

Regeneration of critical-sized bone defects remains a major clinical problem in the field of orthopaedic surgery, and therefore, novel treatment methods must be developed. Currently, the management of such defects mainly depends on the use of autologous bone grafts. However, complications such as donor site morbidity drive us to find other lines of treatments.

Research motivation

To investigate whether allogenic bone marrow-derived stem cells (BMSCs) seeded on platelet-rich fibrin (PRF) membranes have the ability to regenerate critical-sized mandibular defects in rats and, therefore, whether this combination therapy is a suitable approach for developing a new line of treatment for such bony defects.

Research objectives

The objectives of the present study were to create critical-sized mandibular defects, to seed BMSCs on PRF membranes, to fill these defects with the combination therapy, and finally, to assess the possible regenerative effect of PRF membranes with or without allogeneic BMSCs on such bony defects in rat models.

Research methods

We induced critically sized defects and treated these defects with a combined therapy, followed by performing histological and immunohistochemical analyses. The data of the histomorphometric analysis were statistically analysed.

Research results

The percentage area of newly formed bone was significantly higher in the defects treated with the combined therapy than in the defects treated with the PRF membrane alone and untreated defects. However, the amount of granulation tissue formation and the number of inflammatory cells were lower in the defects treated with the combined therapy than in the defects treated with the PRF membrane alone.

Research conclusions

The combined therapy of BMSCs and PRF membrane showed a regenerative effect in critically sized bone defects and may represent a potential therapeutic alternative for bone regeneration.

Research perspectives

Based on our results, we believe that BMSCs seeded on platelet-rich plasma could be clinically applied for treating critically sized bone defects and promoting wound regeneration in the future.

REFERENCES

- Morgan SJ**, Elangbam CS, Berens S, Janovitz E, Vitsky A, Zabka T, Conour L. Use of animal models of human disease for the nonclinical safety assessment of novel pharmaceuticals. *Toxicol Pathol* 2013; **41**: 508-518 [PMID: [22968286](#) DOI: [10.1177/0192623312457273](#)]
- Vandamme TF**. Use of rodents as models of human diseases. *J Pharm Bioallied Sci* 2014; **6**: 2-9 [PMID: [24459397](#) DOI: [10.4103/0975-7406.124301](#)]
- Shah SR**, Young S, Goldman JL, Jansen JA, Wong ME, Mikos AG. A composite critical-size rabbit mandibular defect for evaluation of craniofacial tissue regeneration. *Nat Protoc* 2016; **11**: 1989-2009 [PMID: [27658014](#) DOI: [10.1038/nprot.2016.122](#)]
- Petrovic V**, Zivkovic P, Petrovic D, Stefanovic V. Craniofacial bone tissue engineering. *Oral Surg Oral Med Oral Pathol Oral Radiol* 2012; **114**: e1-e9 [PMID: [22862985](#) DOI: [10.1016/j.oooo.2012.02.030](#)]
- Khaled EG**, Saleh M, Hindocha S, Griffin M, Khan WS. Tissue engineering for bone production- stem cells, gene therapy, and scaffolds. *Open Orthop J* 2011; **5** Suppl 2: 289-295 [PMID: [21886695](#) DOI: [10.2174/1874325001105010289](#)]
- Wang X**, Xing H, Zhang G, Wu X, Zou X, Feng L, Wang D, Li M, Zhao J, Du J, Lv Y, E L, Liu H. Restoration of a Critical Mandibular Bone Defect Using Human Alveolar Bone-Derived Stem Cells and Porous Nano-HA/Collagen/PLA Scaffold. *Stem Cells Int* 2016; **2016**: 8741641 [PMID: [27118977](#) DOI: [10.1155/2016/8741641](#)]
- Lee SH**, Shin H. Matrices and scaffolds for delivery of bioactive molecules in bone and cartilage tissue engineering. *Adv Drug Deliv Rev* 2007; **59**: 339-359 [PMID: [17499384](#) DOI: [10.1016/j.addr.2007.03.016](#)]
- Daif ET**. Effect of autologous platelet-rich plasma on bone regeneration in mandibular fractures. *Dent Traumatol* 2013; **29**: 399-403 [PMID: [23164343](#) DOI: [10.1111/edt.12021](#)]
- Lee HR**, Park KM, Joung YK, Park KD, Do SH. Platelet-rich plasma loaded hydrogel scaffold enhances chondrogenic differentiation and maturation with up-regulation of CB1 and CB2. *J Control Release* 2012; **159**: 332-337 [PMID: [22366523](#) DOI: [10.1016/j.jconrel.2012.02.008](#)]
- Verma UP**, Yadav RK, Dixit M, Gupta A. Platelet-rich Fibrin: A Paradigm in Periodontal Therapy - A Systematic Review. *J Int Soc Prev Community Dent* 2017; **7**: 227-233 [PMID: [29026693](#) DOI: [10.4103/jispcd.JISPCD_429_16](#)]
- Oryan A**, Kamali A, Moshiri A, Baghaban Eslaminejad M. Role of Mesenchymal Stem Cells in Bone Regenerative Medicine: What Is the Evidence? *Cells Tissues Organs* 2017; **204**: 59-83 [PMID: [28647733](#) DOI: [10.1159/000469704](#)]
- Chen JP**, Chang YS. Preparation and characterization of composite nanofibers of polycaprolactone and nanohydroxyapatite for osteogenic differentiation of mesenchymal stem cells. *Colloids Surf B Biointerfaces* 2011; **86**: 169-175 [PMID: [21514800](#) DOI: [10.1016/j.colsurfb.2011.03.038](#)]
- De Witte TM**, Fratila-Apachitei LE, Zadpoor AA, Peppas NA. Bone tissue engineering via growth factor delivery: from scaffolds to complex matrices. *Regen Biomater* 2018; **5**: 197-211 [PMID: [30094059](#) DOI: [10.1093/rb/rby013](#)]
- Jin YZ**, Lee JH. Mesenchymal Stem Cell Therapy for Bone Regeneration. *Clin Orthop Surg* 2018; **10**: 271-278 [PMID: [30174801](#) DOI: [10.4055/cios.2018.10.3.271](#)]
- Haleem AM**, Singergy AA, Sabry D, Atta HM, Rashed LA, Chu CR, El Shewy MT, Azzam A, Abdel Aziz MT. The Clinical Use of Human Culture-Expanded Autologous Bone Marrow Mesenchymal Stem Cells Transplanted on Platelet-Rich Fibrin Glue in the Treatment of Articular Cartilage Defects: A Pilot Study and Preliminary Results. *Cartilage* 2010; **1**: 253-261 [PMID: [21170288](#) DOI: [10.1177/1947603510366027](#)]
- Kazemi D**, Shams Asenjan K, Dehdilani N, Parsa H. Canine articular cartilage regeneration using mesenchymal stem cells seeded on platelet rich fibrin: Macroscopic and histological assessments. *Bone Joint Res* 2017; **6**: 98-107 [PMID: [28235767](#) DOI: [10.1302/2046-3758.62.BJR-2016-0188.R1](#)]
- Hsu YK**, Sheu SY, Wang CY, Chuang MH, Chung PC, Luo YS, Huang JJ, Ohashi F, Akiyoshi H, Kuo TF. The effect of adipose-derived mesenchymal stem cells and chondrocytes with platelet-rich fibrin releasates augmentation by intra-articular injection on acute osteochondral defects in a rabbit model. *Knee* 2018; **25**: 1181-1191 [PMID: [30420268](#) DOI: [10.1016/j.knee.2018.10.005](#)]
- Xu F**, Yang Y, Yang T, Dai T, Shao X, Xu H, An R, Liu Y, Liu B. The use of allogenic adipose-derived stem cells in combination with platelet-rich fibrin for the treatment of cartilage defects in rabbit ear. *Am J Transl Res* 2018; **10**: 1900-1907 [PMID: [30018729](#)]
- Liao HT**, Chen CT, Chen CH, Chen JP, Tsai JC. Combination of guided osteogenesis with autologous platelet-rich fibrin glue and mesenchymal stem cell for mandibular reconstruction. *J Trauma* 2011; **70**: 228-237 [PMID: [20664370](#) DOI: [10.1097/TA.0b013e3181e12b56](#)]
- Maiborodin IV**, Matveeva VA, Kolesnikov IS, Drovosekov MN, Toder MS, Shevela AI. [Regeneration of the damaged mandibular bone in rat after the injection of autologous mesenchymal stem cells of bone marrow origin adsorbed on the fibrin clot]. *Morfologiya* 2011; **140**: 79-85 [PMID: [22506358](#)]
- Zhou C**, Li S, Wenqiguli N, Yu L, Zhao L, Wu P, Nijjati T. [The expressions of the Notch and Wnt signaling pathways and their significance in the repair process of alveolar bone defects in rabbits with bone marrow stem cells compounded with platelet-rich fibrin]. *Hua Xi Kou Qiang Yi Xue Za Zhi* 2016; **34**: 130-135 [PMID: [27443002](#)]
- Yuanzheng C**, Yan G, Ting L, Yanjie F, Peng W, Nan B. Enhancement of the repair of dog alveolar cleft by an autologous iliac bone, bone marrow-derived mesenchymal stem cell, and platelet-rich fibrin mixture. *Plast Reconstr Surg* 2015; **135**: 1405-1412 [PMID: [25835246](#) DOI: [10.1097/PRS.0000000000001166](#)]
- Rady D**, Mubarak R, Abdel Moneim RA. Healing capacity of bone marrow mesenchymal stem cells versus platelet-rich fibrin in tibial bone defects of albino rats: an *in vivo* study. *F1000Res* 2018; **7**: 1573 [PMID: [30345033](#) DOI: [10.12688/f1000research.15985.1](#)]
- Nugraha AP**, Narmada IB, Ernawati DS, Dinaryanti A, Hendrianto E, Riawan W, Rantam FA. Bone alkaline phosphatase and osteocalcin expression of rat's Gingival mesenchymal stem cells cultured in

- platelet-rich fibrin for bone remodeling (*in vitro* study). *Eur J Dent* 2018; **12**: 566-573 [PMID: 30369804 DOI: 10.4103/ejd.ejd_261_18]
- 25 **Saeed MA**, El-Rahman MA, Helal ME, Zaher AR, Grawish ME. Efficacy of Human Platelet Rich Fibrin Exudate vs Fetal Bovine Serum on Proliferation and Differentiation of Dental Pulp Stem Cells. *Int J Stem Cells* 2017; **10**: 38-47 [PMID: 28215057 DOI: 10.15283/ijsc16067]
- 26 **Zhang J**, Feng Z, Wei J, Yu Y, Luo J, Zhou J, Li Y, Zheng X, Tang W, Liu L, Long J, Li X, Jing W. Repair of Critical-Sized Mandible Defects in Aged Rat Using Hypoxia Preconditioned BMSCs with Up-regulation of Hif-1 α . *Int J Biol Sci* 2018; **14**: 449-460 [PMID: 29725266 DOI: 10.7150/ijbs.24158]
- 27 **Egan KP**, Brennan TA, Pignolo RJ. Bone histomorphometry using free and commonly available software. *Histopathology* 2012; **61**: 1168-1173 [PMID: 22882309 DOI: 10.1111/j.1365-2559.2012.04333.x]
- 28 **Pountos I**, Georgouli T, Blokhuis TJ, Pape HC, Giannoudis PV. Pharmacological agents and impairment of fracture healing: what is the evidence? *Injury* 2008; **39**: 384-394 [PMID: 18316083 DOI: 10.1016/j.injury.2007.10.035]
- 29 **He L**, Lin Y, Hu X, Zhang Y, Wu H. A comparative study of platelet-rich fibrin (PRF) and platelet-rich plasma (PRP) on the effect of proliferation and differentiation of rat osteoblasts in vitro. *Oral Surg Oral Med Oral Pathol Oral Radiol Endod* 2009; **108**: 707-713 [PMID: 19836723 DOI: 10.1016/j.tripleo.2009.06.044]
- 30 **Dohan DM**, Choukroun J, Diss A, Dohan SL, Dohan AJ, Mouhyi J, Gogly B. Platelet-rich fibrin (PRF): a second-generation platelet concentrate. Part II: platelet-related biologic features. *Oral Surg Oral Med Oral Pathol Oral Radiol Endod* 2006; **101**: e45-e50 [PMID: 16504850 DOI: 10.1016/j.tripleo.2005.07.009]
- 31 **Chen B**, Sun HH, Wang HG, Kong H, Chen FM, Yu Q. The effects of human platelet lysate on dental pulp stem cells derived from impacted human third molars. *Biomaterials* 2012; **33**: 5023-5035 [PMID: 22516606 DOI: 10.1016/j.biomaterials.2012.03.057]
- 32 **Gassling V**, Douglas T, Warnke PH, Açil Y, Wiltfang J, Becker ST. Platelet-rich fibrin membranes as scaffolds for periosteal tissue engineering. *Clin Oral Implants Res* 2010; **21**: 543-549 [PMID: 20443805 DOI: 10.1111/j.1600-0501.2009.01900.x]
- 33 **Knapen M**, Gheldof D, Drion P, Layrolle P, Rompen E, Lambert F. Effect of leukocyte- and platelet-rich fibrin (L-PRF) on bone regeneration: a study in rabbits. *Clin Implant Dent Relat Res* 2015; **17** Suppl 1: e143-e152 [PMID: 24004245 DOI: 10.1111/cid.12146]
- 34 **Stübinger S**, Dard M. The rabbit as experimental model for research in implant dentistry and related tissue regeneration. *J Invest Surg* 2013; **26**: 266-282 [PMID: 23617292 DOI: 10.3109/08941939.2013.778922]
- 35 **Simonpiéri A**, Del Corso M, Sammartino G, Dohan Ehrenfest DM. The relevance of Choukroun's platelet-rich fibrin and metronidazole during complex maxillary rehabilitations using bone allograft. Part I: a new grafting protocol. *Implant Dent* 2009; **18**: 102-111 [PMID: 19359860 DOI: 10.1097/ID.0b013e318198cf00]
- 36 **Andrew JG**, Andrew SM, Freemont AJ, Marsh DR. Inflammatory cells in normal human fracture healing. *Acta Orthop Scand* 1994; **65**: 462-466 [PMID: 7976298 DOI: 10.3109/17453679408995493]
- 37 **Polverini PJ**. Role of the macrophage in angiogenesis-dependent diseases. *EXS* 1997; **79**: 11-28 [PMID: 9002218 DOI: 10.1007/978-3-0348-9006-9_2]
- 38 **Alge DL**, Zhou D, Adams LL, Wyss BK, Shadday MD, Woods EJ, Gabriel Chu TM, Goebel WS. Donor-matched comparison of dental pulp stem cells and bone marrow-derived mesenchymal stem cells in a rat model. *J Tissue Eng Regen Med* 2010; **4**: 73-81 [PMID: 19842108 DOI: 10.1002/term.220]



Published By Baishideng Publishing Group Inc
7041 Koll Center Parkway, Suite 160, Pleasanton, CA 94566, USA
Telephone: +1-925-2238242
E-mail: bpgoffice@wjgnet.com
Help Desk: <https://www.f6publishing.com/helpdesk>
<https://www.wjgnet.com>

