



3,980 Results Any time

Persistent Monotypic Plasma Cells with Absence of ...

<https://www.ncbi.nlm.nih.gov/pmc/articles/PMC4290254>

Case Report. A 57-year-old male, known **case of chronic inflammatory demyelinating** polyneuropathy with POEMS Syndrome (Polyneuropathy, organomegaly, endocrinopathy, monoclonal gammopathy and skin changes) presented with generalized weakness. ...

Cited by: 1 **Author:** Smeeta Gajendra, Ritesh Sachdev, Bhawna ...
Publish Year: 2014

Lymphoplasmacytic lymphoma associated with ...

<https://www.sciencedirect.com/science/article/pii/S0755498207000097>

The autopsy found **lymphoplasmacytic lymphoma** in the spleen and infiltrating nerve roots. **Case report** A 77-year-old woman was hospitalized in our unit on May 1, 2000, for livedo racemosa and distal sensory and motor deficiencies of all 4 limbs, all of which had worsened over the preceding month.

Cited by: 1 **Author:** Luc Mouthon, Philippe Guilpain, Antoine M...
Publish Year: 2007

Anti Myelin-Associated-Glycoprotein Antibody Peripheral ...

[https://www.clinical-lymphoma-myeloma-leukemia.com/...](https://www.clinical-lymphoma-myeloma-leukemia.com/)

In this article we describe a **case** of a patient with AMPN associated with **lymphoplasmacytic lymphoma** who had a suboptimal response to rituximab, with a progression-free survival (PFS) of < 6 months, but who had a subsequent excellent clinical and serologic response to the combination of bendamustine-rituximab with a PFS of 1 year to 4 cycles, and an additional > 1 year (ongoing) to 2 ...

Cited by: 4 **Author:** Alexandra Gomez, James E. Hoffman
Publish Year: 2016

(PDF) Life-Threatening Polyneuropathy Heraldng Renal Cell ...

<https://www.researchgate.net/publication/10973673...>

We **report** a 53-year-old male with **demyelinating** polyneuropathy due to a paraneoplastic syndrome from **lymphoplasmacytic lymphoma**. This syndrome is an immune-mediated event via plasma cell dyscrasia.

[PDF] Rheumatoid Arthritis Complicated by Myositis and ...

www.japi.org/june_2019/21_cr_rheumatoid_arthritis.pdf

documented. We here **report** such a presentation from Eastern India. The **Case Report** A **36 year old man**, a known **case of rheumatoid arthritis** for four years, was admitted with progressive painless proximal weakness of both legs over the **last three** months. He was a manual labourer who carried a lot of weight every day. But because of this new

Acute Autonomic Symptoms with Anti-myelin-associated ...

<https://www.ncbi.nlm.nih.gov/pmc/articles/PMC6175202>

Aug 06, 2018 · Acute Autonomic Symptoms with Anti-myelin-associated Glycoprotein Neuropathy as a Presentation of Small B Cell **Lymphoma**: A **Case Report** and Literature Review. ... Only a few cases have reported a small B cell **lymphoma** presenting with **MAN**-associated autonomic symptoms. ... About 33% of the patients with MGUS have associated **peripheral** neuropathy, ...

Cited by: 1 **Author:** Muhammad Umair Jahngir, Raghav Govind...
Publish Year: 2018

Abstract - PubMed Central (PMC)

<https://www.ncbi.nlm.nih.gov/pmc/articles/PMC6849404>

Case Report: We report a case of 19 yr old male patient who presented with sudden **onset headache**, vomiting, multiple episodes of seizures with altered sensorium with **accelerated hypertension**. **MRI brain** and **spinal cord** shows T2/Flair hyperintensities noted asymmetrically in cortical and subcortical areas of parieto –occipital, temporal regions and along with involvement of medulla and **cervical spinal cord** ...

(PDF) A Man with Paraneoplastic Retinopathy plus Small ...

<https://www.researchgate.net/publication/261029945...>

Purpose: To **report** a well-characterized **Waldenström's macroglobulinemia** (WM) **case** that provides insight into the mechanisms of two **paraneoplastic complications** -- **cancer-associated retinopathy** ...

HIV Lumbosacral Radiculoplexus Neuropathy Mimicking ...

<https://www.ncbi.nlm.nih.gov/pmc/articles/PMC2965045>

Case Report. A 57-year-old **man** (EJF) presented with an 8 month history of gradual, symmetric, progressive pain and weakness in his lower limbs. He initially noticed soreness and stabbing pain in his feet, imbalance, and pricking and tingling sensation with contact allodynia (bed sheets rubbing against his feet caused terrible pain).

Cited by: 15 **Author:** Nizar Chahin, Zelalem Temesgen, Paul J. K...
Publish Year: 2009

Paraproteinemic neuropathy: a practical review

<https://www.ncbi.nlm.nih.gov/pmc/articles/PMC4731930>

Jan 28, 2016 · **Chronic inflammatory demyelinating** polyneuropathy (CIDP) –like Axonal sensorimotor **peripheral** neuropathy Approximately 10 % of patients with a chronic sensorimotor neuropathy of unknown origin have an associated serum monoclonal gammopathy, and two-thirds of such cases are initially classified as MGUS [15 , 16].

Cited by: 27 **Author:** Richard A. Rison, Said R. Beydoun
Publish Year: 2016



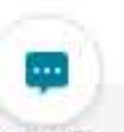

Match Overview

Name of Journal: *World Journal of Clinical Cases*

Manuscript NO: 54699

Manuscript type: CASE REPORT

Demyelinating polyneuropathy and lymphoplasmacytic lymphoma coexisting in 36-year-old man: A case report

Rozlucka L *et al.* Coexistence of polyneuropathy and lymphoplasmacytic lymphoma

Lesia Rozlucka, Elżbieta Semik-Grabarczyk, Marta Pietrukaniec, Agnieszka Żak-Gołąb, Małgorzata Grabarczyk, Sebastian Grosicki, Michał Holecki

There are no matching sources for this report.

Demyelinating polyneuropathy and lymphoplasmacytic l



ALL

IMAGES

VIDEOS

5,790 Results

Any time ▼

Chronic inflammatory demyelinating polyneuropathy ...

<https://www.ncbi.nlm.nih.gov/pmc/articles/PMC3810582>

Also, one **case report** pointed out the successful treatment with rituximab in a 57-year-old patient with **CIDP-DM** who was treated successfully with rituximab. In summation, to sum up, it seems that diabetic patients suffering from **demyelinating** polyneuropathy acquire benefit from treatment with IVIG [Table 1]. In recalcitrant cases, the addition ...

Cited by: 5

Author: Farzad Fatehi, Shahriar Nafissi, Keivan B...

Publish Year: 2013

Chronic dysimmune neuropathies: Beyond chronic ...

<https://www.ncbi.nlm.nih.gov/pmc/articles/PMC3141494>

Case Study: Hodgkin **Lymphoma** with **Demyelinating** Neuropathy. SP, a 33-year-old male patient, presented with tingling numbness of palms and soles of 15 days duration. One week later, he started having calf pains and fatigability followed by difficulty in climbing stairs and getting up from the sitting position. His handgrip also became weak.

Lymphoma-associated dysimmune polyneuropathies - ...



Demyelinating polyneuropathy and lymphoplasmacytic I



YJ



ALL

IMAGES

VIDEOS

5,780 Results

Any time ▾

Chronic inflammatory demyelinating polyneuropathy ...

<https://www.ncbi.nlm.nih.gov/pmc/articles/PMC3810582>

Also, one **case report** pointed out the successful treatment with rituximab in a 57-year-old patient with **CIDP-DM** who was treated successfully with rituximab. In summation, to sum up, it seems that diabetic patients suffering from **demyelinating** polyneuropathy acquire benefit from treatment with IVIG [Table 1]. In recalcitrant cases, the addition ...

Cited by: 5

Author: Farzad Fatehi, Shahriar Nafissi, Keivan B...

Publish Year: 2013

Chronic dysimmune neuropathies: Beyond chronic ...

<https://www.ncbi.nlm.nih.gov/pmc/articles/PMC3141494>

Case Study: Hodgkin **Lymphoma** with **Demyelinating** Neuropathy. SP, a 33-year-old male patient, presented with tingling numbness of palms and soles of 15 days duration. One week later, he started having calf pains and fatigability followed by difficulty in climbing stairs and getting up from the sitting position. His handgrip also became weak.

Lymphoma-associated dysimmune polyneuropathies - ...

<https://www.sciencedirect.com/science/article/pii/S0022510X15003421>

Search Tools

Turn off Hover Translation (关闭取词)