

ALL IMAGES VIDEOS

59,700,000 Results Any time ▾

Chilaiditi's syndrome in children

<https://pubmed.ncbi.nlm.nih.gov/17626607>

Background: [corrected] Chilaiditi's syndrome (CS) is the condition for which radiological evidence of symptomatic colonic interposition between the liver and diaphragm is presented, although the syndrome is infrequently seen. Methods: We reviewed patients with CS in our hospital in the past 15 years (3 patients, from July 1990 to June 2005) and case reports in the literature (10 patients).

Cited by: 8

Author: Wen-Chin Huang, Ching-Shen Teng, Min-...

Publish Year: 2007

Chilaiditi's Syndrome - NORD (National Organization for ...

<https://rarediseases.org/rare-diseases/chilaiditi-syndrome> ▾

Chilaiditi's syndrome is a rare condition in which a portion of the colon is abnormally located (interposed) in between the liver and the diaphragm. The diaphragm is the muscle that separates the chest cavity from the abdomen. Chilaiditi's syndrome can cause a variety of symptoms including abdominal pain, nausea, vomiting, and small bowel obstruction.

Images of Chilaiditi syndrome in Pediatrics Patients

<bing.com/images>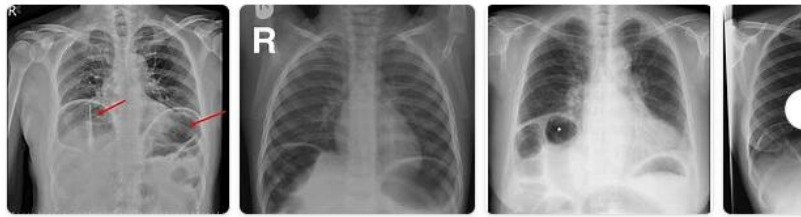 [See all images >](#)

PEOPLE ALSO ASK

What is Chilaiditi syndrome? ▾

国内版国际版

Bing

Chilaiditi syndrome in pediatrics patients - Symptomatic hepatodiap

ALLIMAGESVIDEOS

11,400 ResultsAny time ▾

A rare **syndrome**, **Chilaiditi's syndrome** is **interposition** of the **colon** only or with the small intestine in **hepatodiaphragmatic** area. It may be **asymptomatic**, but it may also present with symptoms, such as abdominal pain, nausea, vomiting, constipation and respiratory distress.

Author: Cevahir Özer, Seda Zenger

Cited by: 4

Publish Year: 2012

[Chilaiditi syndrome in a patient with urological problems ...](#)
www.ncbi.nlm.nih.gov/pmc/articles/PMC3328578/

Was this helpful?

Search

Turn off

Chilaiditi's syndrome in children

<https://pubmed.ncbi.nlm.nih.gov/17626607>

Background: [corrected] **Chilaiditi's syndrome** (CS) is the condition for which radiological evidence of **symptomatic colonic interposition** between the liver and diaphragm is presented, although the **syndrome** is infrequently seen. Methods: We reviewed **patients** with CS in our hospital in the past 15 years (3 **patients**, from July 1990 to June 2005) and case reports in the literature (10 **patients**).

Cited by: 6 **Author:** Wen-Chin Huang, Ching-Shen Teng, ...

Publish Year: 2007

[Chilaiditi's syndrome in children | Request PDF](#)

Name of Journal: *World Journal of Clinical Pediatrics*

Manuscript NO: 62339

Manuscript Type: CASE REPORT

Chilaiditi syndrome in pediatrics patients - Symptomatic hepatodiaphragmatic interposition of colon: A case report and review of literature

Luis Caicedo, Paul Wasuwanich, Andrés Rivera, Maria S Lopez, Wikrom Karnsakul

Abstract

BACKGROUND

Chilaiditi syndrome is a rare disorder characterized by the hepatodiaphragmatic interposition of the intestine.

Match Overview

1	Crossref 77 words J.M. Murphy, "Chilaiditi's syndrome and obesity", <i>Clinical Anatomy</i> , 2000	4%
2	Crossref 16 words Lo, B.M., "Radiographic Look-Alikes: Distinguishing Between Pneumoperitoneum and Pseudopneumoperitoneum", <i>Journal</i>	1%
3	Crossref 14 words Brahmfi T. Adhosa, "Chilaiditi Syndrome Complicated by Cecal Perforation ", <i>Southern Medical Journal</i> , 08/2009	1%
4	Crossref 13 words Uygungul, Evren, Dilset Uygungul, Canset Ayrik, Huseyin Nartci, Seyran Bozkurt, and Ataman Koise, "Chilaiditi sign: why ar...	1%
5	Crossref 13 words Ismael P Flores, Alexandre T Maciel, "Platyneia-orthodeoxia syndrome after open prostatectomy and cystolithotomy: Coin...	1%

国内版 国际版

Chilaiditi syndrome in pediatric patients - Symptomatic hepatodiapl



ALL IMAGES VIDEOS

5,920 Results Any time ▾

[PDF] Chilaiditi's syndrome: correct diagnosis can save the ...

<https://www.alliedacademies.org/articles/...>

Hepatodiaphragmatic interposition of the intestine is known as Chilaiditi sign/syndrome [7]. It has been proposed that the term "Chilaiditi sign" be used in an asymptomatic person and "Chilaiditi syndrome" in symptomatic patients [8,9]. The cause of Chilaiditi's syndrome is ...

Cited by: 1 Author: Taha Abdelkader Ahmed Taha
Publish Year: 2018

Chilaiditi's syndrome: correct diagnosis can save the ...

<https://www.alliedacademies.org/articles/...> ▾

< Introduction Discussion Acknowledgement Conclusion Ref >

Chilaiditi syndrome is a rare condition when pain occurs due to transposition of a loop of large intestine (usually transverse colon) in between the diaphragm and the liver, visible on plain abdominal X-ray or chest X-ray. Normally this causes no symptoms, and this is called Chilaiditi's sign [1]. This finding is a rare anomaly incidentally seen on chest or abdominal radiographs, with an incidence of 0.025 - 0.28% [2]. Abdominal pain, constipation, vomiting, respiratory distress, anorexia, volvulus, and obstruction are pos...

[See more on alliedacademies.org](https://www.alliedacademies.org)

Cited by: 1 Author: Taha Abdelkader Ahmed Taha
Publish Year: 2018

[PDF] Chilaiditi syndrome – a rare case of pneumoperitoneum ...

<https://jmedicalcasereports.biomedcentral.com/track/pdf/10.1186/s13256-018-1804-y>

Keywords: Chilaiditi sign, Chilaiditi syndrome, Hepatodiaphragmatic interposition, Emergency
Background Chilaiditi sign is a rare radiologic finding where colonic interposition occurs between the diaphragm and the liver: hepatodiaphragmatic interposition [1]. The diagnosis is usually found incidentally on images obtained for other diagnostic ...

[PDF] Chilaiditi's syndrome: a case report

https://www.scielo.br/pdf/rb/v44n5/en_14.pdf

Chilaiditi's syndrome associated with transverse colon volvulus: first report in a pediatric patient and review of the literature. Eur J Pediatr Surg. 2002;12:425-8. 2. Kamigashira M, Iba T, Takeuchi