# World Journal of Clinical Cases

World J Clin Cases 2021 August 26; 9(24): 6964-7291





#### **Contents**

Thrice Monthly Volume 9 Number 24 August 26, 2021

# **OPINION REVIEW**

6964 Reconsideration of recurrence and metastasis in colorectal cancer

Wang R, Su O, Yan ZP

#### **MINIREVIEWS**

6969 Multiple immune function impairments in diabetic patients and their effects on COVID-19

Lu ZH, Yu WL, Sun Y

6979 Discontinuation of antiviral therapy in chronic hepatitis B patients

Medas R. Liberal R. Macedo G

#### **ORIGINAL ARTICLE**

#### **Case Control Study**

6987 Textural differences based on apparent diffusion coefficient maps for discriminating pT3 subclasses of rectal adenocarcinoma

Lu ZH, Xia KJ, Jiang H, Jiang JL, Wu M

#### **Retrospective Cohort Study**

6999 Cost-effective screening using a two-antibody panel for detecting mismatch repair deficiency in sporadic colorectal cancer

Kim JB, Kim YI, Yoon YS, Kim J, Park SY, Lee JL, Kim CW, Park IJ, Lim SB, Yu CS, Kim JC

# **Retrospective Study**

7009 Novel model combining contrast-enhanced ultrasound with serology predicts hepatocellular carcinoma recurrence after hepatectomy

Tu HB, Chen LH, Huang YJ, Feng SY, Lin JL, Zeng YY

Influence of volar margin of the lunate fossa fragment fixation on distal radius fracture outcomes: A 7022 retrospective series

Meng H, Yan JZ, Wang B, Ma ZB, Kang WB, Liu BG

7032 Case series of COVID-19 patients from the Qinghai-Tibetan Plateau Area in China

Li JJ, Zhang HQ, Li PJ, Xin ZL, Xi AQ, Zhuo-Ma, Ding YH, Yang ZP, Ma SQ

7043 Patients' awareness about their own breast cancer characteristics

Geng C, Lu GJ, Zhu J, Li YY

7053 Fracture risk assessment in children with benign bone lesions of long bones

Li HB, Ye WS, Shu Q

#### **SYSTEMATIC REVIEWS**

7062 Mothers' experiences of neonatal intensive care: A systematic review and implications for clinical practice Wang LL, Ma JJ, Meng HH, Zhou J

#### **META-ANALYSIS**

7073 Helicobacter pylori infection and peptic ulcer disease in cirrhotic patients: An updated meta-analysis Wei L, Ding HG

#### **CASE REPORT**

- 7085 Tuberous sclerosis complex-lymphangioleiomyomatosis involving several visceral organs: A case report Chen HB, Xu XH, Yu CG, Wan MT, Feng CL, Zhao ZY, Mei DE, Chen JL
- 7092 Long-term survivor of metastatic squamous-cell head and neck carcinoma with occult primary after cetuximab-based chemotherapy: A case report

Große-Thie C, Maletzki C, Junghanss C, Schmidt K

7099 Genetic mutations associated with sensitivity to neoadjuvant chemotherapy in metastatic colon cancer: A case report and review of literature

Zhao L, Wang Q, Zhao SD, Zhou J, Jiang KW, Ye YJ, Wang S, Shen ZL

- 7110 Coexistence of cervical extramedullary plasmacytoma and squamous cell carcinoma: A case report Zhang QY, Li TC, Lin J, He LL, Liu XY
- 7117 Reconstruction of the chest wall after resection of malignant peripheral nerve sheath tumor: A case report Guo X, Wu WM, Wang L, Yang Y
- A rare occurrence of a hereditary Birt-Hogg-Dubé syndrome: A case report 7123 Lu YR, Yuan Q, Liu J, Han X, Liu M, Liu QQ, Wang YG
- Late-onset Leigh syndrome without delayed development in China: A case report 7133 Liang JM, Xin CJ, Wang GL, Wu XM
- 7139 New mechanism of partial duplication and deletion of chromosome 8: A case report Jiang Y, Tang S, He F, Yuan JX, Zhang Z
- 7146 S-1 plus temozolomide as second-line treatment for neuroendocrine carcinoma of the breast: A case report Wang X, Shi YF, Duan JH, Wang C, Tan HY
- 7154 Minimally invasive treatment of hepatic hemangioma by transcatheter arterial embolization combined with microwave ablation: A case report

Wang LZ, Wang KP, Mo JG, Wang GY, Jin C, Jiang H, Feng YF

7163 Progressive disfiguring facial masses with pupillary axis obstruction from Morbihan syndrome: A case report

Π

Zhang L, Yan S, Pan L, Wu SF

#### **Contents**

# Thrice Monthly Volume 9 Number 24 August 26, 2021

- 7169 Idiopathic basal ganglia calcification associated with new MYORG mutation site: A case report Fei BN, Su HZ, Yao XP, Ding J, Wang X
- 7175 Geleophysic dysplasia caused by a mutation in *FBN1*: A case report Tao Y, Wei Q, Chen X, Nong GM
- 7181 Combined laparoscopic-endoscopic approach for gastric glomus tumor: A case report Wang WH, Shen TT, Gao ZX, Zhang X, Zhai ZH, Li YL
- 7189 Aspirin-induced long-term tumor remission in hepatocellular carcinoma with adenomatous polyposis coli stop-gain mutation: A case report

Lin Q, Bai MJ, Wang HF, Wu XY, Huang MS, Li X

7196 Prenatal diagnosis of isolated lateral facial cleft by ultrasonography and three-dimensional printing: A case report

Song WL, Ma HO, Nan Y, Li YJ, Qi N, Zhang LY, Xu X, Wang YY

7205 Therapy-related myeloid leukemia during erlotinib treatment in a non-small cell lung cancer patient: A case report

Koo SM, Kim KU, Kim YK, Uh ST

- 7212 Pediatric schwannoma of the tongue: A case report and review of literature Yun CB, Kim YM, Choi JS, Kim JW
- 7218 Status epilepticus as a complication after COVID-19 mRNA-1273 vaccine: A case report Šín R, Štruncová D
- 7224 Successful outcome of retrograde pancreatojejunostomy for chronic pancreatitis and infected pancreatic cysts: A case report

Kimura K, Adachi E, Toyohara A, Omori S, Ezaki K, Ihara R, Higashi T, Ohgaki K, Ito S, Maehara SI, Nakamura T, Maehara Y

- 7231 Incidentally discovered asymptomatic splenic hamartoma misdiagnosed as an aneurysm: A case report Cao XF, Yang LP, Fan SS, Wei Q, Lin XT, Zhang XY, Kong LQ
- 7237 Secondary peripheral T-cell lymphoma and acute myeloid leukemia after Burkitt lymphoma treatment: A case report

Huang L, Meng C, Liu D, Fu XJ

- 7245 Retroperitoneal bronchogenic cyst in suprarenal region treated by laparoscopic resection: A case report Wu LD, Wen K, Cheng ZR, Alwalid O, Han P
- 7251 Coexistent vestibular schwannoma and meningioma in a patient without neurofibromatosis: A case report and review of literature

Ш

Zhao LY, Jiang YN, Wang YB, Bai Y, Sun Y, Li YQ

Thoracoabdominal duplication with hematochezia as an onset symptom in a baby: A case report 7261 Yang SB, Yang H, Zheng S, Chen G

# World Journal of Clinical Cases

# **Contents**

# Thrice Monthly Volume 9 Number 24 August 26, 2021

- 7269 Dental management of a patient with Moebius syndrome: A case report Chen B, Li LX, Zhou LL
- Epidural gas-containing pseudocyst leading to lumbar radiculopathy: A case report 7279 Chen Y, Yu SD, Lu WZ, Ran JW, Yu KX
- 7285 Regression of intervertebral disc calcification combined with ossification of the posterior longitudinal ligament: A case report

Wang XD, Su XJ, Chen YK, Wang WG

ΙX

#### Contents

# Thrice Monthly Volume 9 Number 24 August 26, 2021

#### **ABOUT COVER**

Editorial Board Member of World Journal of Clinical Cases, Vijaykumar Chava, MD, Professor, Department of Periodontology, Narayana Dental College and Hospital, Nellore 524003, Andhra Pradesh, India. chava7@hotmail.com

#### **AIMS AND SCOPE**

The primary aim of World Journal of Clinical Cases (WJCC, World J Clin Cases) is to provide scholars and readers from various fields of clinical medicine with a platform to publish high-quality clinical research articles and communicate their research findings online.

WJCC mainly publishes articles reporting research results and findings obtained in the field of clinical medicine and covering a wide range of topics, including case control studies, retrospective cohort studies, retrospective studies, clinical trials studies, observational studies, prospective studies, randomized controlled trials, randomized clinical trials, systematic reviews, meta-analysis, and case reports.

#### INDEXING/ABSTRACTING

The WJCC is now indexed in Science Citation Index Expanded (also known as SciSearch®), Journal Citation Reports/Science Edition, Scopus, PubMed, and PubMed Central. The 2021 Edition of Journal Citation Reports® cites the 2020 impact factor (IF) for WJCC as 1.337; IF without journal self cites: 1.301; 5-year IF: 1.742; Journal Citation Indicator: 0.33; Ranking: 119 among 169 journals in medicine, general and internal; and Quartile category: Q3. The WJCC's CiteScore for 2020 is 0.8 and Scopus CiteScore rank 2020: General Medicine is 493/793.

#### **RESPONSIBLE EDITORS FOR THIS ISSUE**

Production Editor: Ji-Hong Liu, Production Department Director: Yu-Jie Ma; Editorial Office Director: Jin-Lei Wang.

#### NAME OF JOURNAL

World Journal of Clinical Cases

#### **ISSN**

ISSN 2307-8960 (online)

#### **LAUNCH DATE**

April 16, 2013

#### **FREOUENCY**

Thrice Monthly

#### **EDITORS-IN-CHIEF**

Dennis A Bloomfield, Sandro Vento, Bao-Gan Peng

#### **EDITORIAL BOARD MEMBERS**

https://www.wignet.com/2307-8960/editorialboard.htm

#### **PUBLICATION DATE**

August 26, 2021

#### **COPYRIGHT**

© 2021 Baishideng Publishing Group Inc

#### **INSTRUCTIONS TO AUTHORS**

https://www.wjgnet.com/bpg/gerinfo/204

#### **GUIDELINES FOR ETHICS DOCUMENTS**

https://www.wjgnet.com/bpg/GerInfo/287

## **GUIDELINES FOR NON-NATIVE SPEAKERS OF ENGLISH**

https://www.wjgnet.com/bpg/gerinfo/240

#### **PUBLICATION ETHICS**

https://www.wjgnet.com/bpg/GerInfo/288

#### **PUBLICATION MISCONDUCT**

https://www.wjgnet.com/bpg/gerinfo/208

#### ARTICLE PROCESSING CHARGE

https://www.wjgnet.com/bpg/gerinfo/242

#### STEPS FOR SUBMITTING MANUSCRIPTS

https://www.wjgnet.com/bpg/GerInfo/239

#### **ONLINE SUBMISSION**

https://www.f6publishing.com

© 2021 Baishideng Publishing Group Inc. All rights reserved. 7041 Koll Center Parkway, Suite 160, Pleasanton, CA 94566, USA E-mail: bpgoffice@wjgnet.com https://www.wjgnet.com



Submit a Manuscript: https://www.f6publishing.com

World J Clin Cases 2021 August 26; 9(24): 6964-6968

DOI: 10.12998/wjcc.v9.i24.6964

ISSN 2307-8960 (online)

OPINION REVIEW

# Reconsideration of recurrence and metastasis in colorectal cancer

Rui Wang, Qi Su, Zhao-Peng Yan

ORCID number: Rui Wang 0000-0003-1728-1868; Qi Su 0000-0002-3774-8755; Zhao-Peng Yan 0000-0003-1247-2067.

Author contributions: Yan ZP contributed to the conception and design of the work; Wang R drafted the work and revised it critically for important intellectual content; Su Q was involved in the acquisition and analysis of the

Supported by the 345 Talent Project of Shengjing Hospital of China Medical University.

Conflict-of-interest statement: The authors have declared that no competing interest exists.

Open-Access: This article is an open-access article that was selected by an in-house editor and fully peer-reviewed by external reviewers. It is distributed in accordance with the Creative Commons Attribution NonCommercial (CC BY-NC 4.0) license, which permits others to distribute, remix, adapt, build upon this work non-commercially, and license their derivative works on different terms, provided the original work is properly cited and the use is non-commercial. See: htt p://creativecommons.org/License s/by-nc/4.0/

Manuscript source: Unsolicited manuscript

Rui Wang, Department of Critical Care Medicine, Shengjing Hospital of China Medical University, Shenyang 110004, Liaoning Province, China

Qi Su, Zhao-Peng Yan, Department of General Surgery, Shengjing Hospital of China Medical University, Shenyang 110004, Liaoning Province, China

Corresponding author: Zhao-Peng Yan, MD, PhD, Associate Chief Physician, Associate Professor, Surgeon, Department of General Surgery, Shengjing Hospital of China Medical University, No. 36 Sanhao Street, Heping District, Shenyang 110004, Liaoning Province, China. yanzpus@outlook.com

#### **Abstract**

To discuss recurrence patterns and their significance in colorectal cancer. Preexisting medical hypotheses and the clinical phenomena of recurrence in colorectal cancer were evaluated and integrated. Colorectal cancer recurrence/ metastasis consists of two types: recurrence from the activation of dormant cancer cells and recurrence from postoperative residual cancer cells. These two recurrences have their own unique mechanisms, biological behaviors, responses to therapy, and prognoses. For type 1 recurrences, surgical resection should be considered. Type 2 recurrences should be managed systematically in addition to surgical resection. The two types of colorectal cancer recurrence should be evaluated and managed separately.

Key Words: Colorectal cancer; Cancer recurrence; Cancer dormancy; Metastasis; Cancer relapse

©The Author(s) 2021. Published by Baishideng Publishing Group Inc. All rights reserved.

Core Tip: In this work, we proposed the recurrence/metastasis of colorectal cancer consists of two types: recurrence from activation of dormant cancer cells and recurrence from proliferation of post-operative residual cancer cells. These two recurrences have their own unique mechanisms, biological behaviors, response to therapy, and prognosis. For type 1 recurrences, surgical resection should be considered. Type 2 recurrences should be managed systematically, in addition to surgical resection. Our theory also suggests that the tumor-node-metastasis staging system should be reevaluated.

Specialty type: Gastroenterology and hepatology

Country/Territory of origin: China

# Peer-review report's scientific quality classification

Grade A (Excellent): 0 Grade B (Very good): B, B Grade C (Good): 0 Grade D (Fair): 0 Grade E (Poor): 0

Received: February 10, 2021 Peer-review started: February 10,

First decision: March 15, 2021 Revised: March 31, 2021 Accepted: July 6, 2021 Article in press: July 6, 2021 Published online: August 26, 2021

P-Reviewer: Ogino S S-Editor: Yan JP L-Editor: Filipodia P-Editor: Wang LYT



Citation: Wang R, Su Q, Yan ZP. Reconsideration of recurrence and metastasis in colorectal

cancer. World J Clin Cases 2021; 9(24): 6964-6968

URL: https://www.wjgnet.com/2307-8960/full/v9/i24/6964.htm

**DOI:** https://dx.doi.org/10.12998/wjcc.v9.i24.6964

#### INTRODUCTION

Cancer recurrence and metastasis are the major causes of death in colorectal cancer (CRC). Metastasis occurs when cancer cells migrate from the primary cancer to another site. Metastasis can exist at the time the cancer is diagnosed (synchronous) or at a later time (metachronous). Cancer recurrence is defined as a previously eliminated cancer appearing again after surgery or chemoradiotherapy; metastasis most commonly accompanies recurrence. The prognosis of patients with a recurrence of CRC is highly variable. At present, no theory can explain the variations in survival after recurrence, but there is much speculation concerning tumor biological behavior.

Here, we propose that there are two types of recurrence in CRC. The first type is recurrence from reactivation of dormant cancer cells, whereas the second type is recurrence from the proliferation of postoperative residual cancer cells or undetectable microcancer lesions present at the time that the CRC is diagnosed. The characteristics of these two types of recurrence are different and they should therefore be evaluated and managed differently.

#### TYPE 1 RECURRENCE

At present, there are many theories to explain the mechanism of cancer recurrence. The tumor dormancy theory holds that at the time the primary cancer is diagnosed, micrometastatic lesions already exist, and these dormant cancer cells can maintain a relatively stable status for months or years. During dormancy, the cancer cells either remain in the G0 stage or their proliferation and apoptosis maintain a balance, so the micrometastatic foci are stable and not large enough to be detected by imaging examinations, so the patient appears to be disease-free. When unknown factors alter the microenvironment or immune surveillance fails to inhibit the dormant cancer cells, the tumors grow. When dormant cancer foci grow large enough to be detected or cause symptoms, cancer recurrence can be confirmed.

## **TYPE 2 RECURRENCE**

In clinical practice, there should be another type of recurrence in CRC, which we named type 2 recurrence. Type 2 recurrence includes two scenarios. Scenario 1: The primary surgery does not achieve complete radical resection; there are residual cancer cells in the surgical bed or adjacent to it. Just after the surgery, there were too few residual cancer cells to be detected. As the residual cancer cells continuously proliferate, they eventually form a recurrent/metastatic lesion that can be detected by imaging or that causes clinical symptoms. Scenario 2: When CRC is diagnosed, micrometastatic lesions already exist but are too tiny to be detected and are considered "no metastasis" when evaluated by imaging. Therefore, the surgery may miss these undetectable micrometastatic lesions. As these pre-existing undetectable micrometastatic lesions grow, they eventually form a recurrent/metastatic lesion that can be detected by imaging or cause clinical symptoms.

Scenario 1 can happen in these conditions. Radical resections could be incomplete for several reasons. Advanced lower rectal cancers are more prone to having positive circumferential resection margins. Total mesentery excision is the standard surgical procedure for rectal cancers, but the range of routine total mesentery excision does not include the lateral lymph nodes or para-aortic lymph nodes. Therefore, cancer cells in the lateral or para-aortic lymph nodes could be left behind if the resection range does not include them.

# THE DIFFERENCES AND SIGNIFICANCE BETWEEN THE TWO TYPES OF RECURRENCES

The key difference between the two types of recurrence is whether recurrent cancer cells experience a dormant stage. In type 1, the cancer cells experience a dormant stage, and the reactivation of the dormant cancer cells is an accidental or random event. This "accident" makes recurrence more likely to be an isolated disorder, so resection of the recurrent lesions is more likely to be curative. In type 2, as nonradical resection of a tumor is more akin to shrinking the tumor, the residual cancer cells in the surgical bed or adjacent tissues continue to proliferate and disseminate, and by the time a recurrent lesion can be detected, it has already become a comprehensive disease. Resection of a type 2 recurrence is not adequate to cure this disorder.

It should be noted that for type 1, cancer recurrence means an altered microenvironment or failure of immune surveillance. In this case, it is possible that sequential recurrent lesions may appear.

# DISCUSSION

Typically, new metastatic lesions 3, 6, or 12 mo after primary surgery are defined as metachronous metastases. We propose that type 1 and type 2 recurrences have a crisscrossing relationship. Here, we evaluated liver metastasis of CRC as an example, as shown in Figure 1. For liver synchronous metastases, hematogenous disseminated cancer cells in liver lesions either experience a dormant stage or not, although they all manifest as intrahepatic lesions. For liver metachronous metastases, it may be that the cancer cells have already migrated to the liver and continuously proliferate, but at the time of imaging examination, the micrometastatic foci are not large enough to be detected; thus, it is considered as no metastasis (a false-negative). As proliferation continues, metastatic lesions appear. Alternatively, cancer cells maintain a dormant stage first, and after months or years, the dormant cancer cells reactivate to form detectable metastatic lesions.

The longer the time interval from no recurrence/metastasis to recurrence/ metastasis, the greater the possibility of a type 1 recurrence. We proposed that type 1 recurrence should have a relatively better prognosis than type 2 recurrence. We conclude that the prognosis of metachronous metastasis should be better than that of synchronous metastasis. It has been reported that the synchronous presence of primary colon cancer and liver metastasis may indicate a more disseminated disease status and is associated with a shorter disease-free survival than metachronous metastasis[1], which is consistent with our theory.

According to the definitions of the two types of recurrence, type 1 recurrence is more likely to be seen in distal organs or in the nonroutine surgical resection range, while type 2 recurrence is more likely to be seen in sites adjacent to the tumor bed, especially in the lymph flow drainage range. Additionally, type 1 recurrence is more likely to have a metachronous pattern, while type 2 recurrence is more likely to have a synchronous metastasis pattern.

The most common metastatic lesions of CRC are in the liver, lungs, and lymph nodes[2]. Less frequently observed metastatic lesions are in the ovaries or retroperitoneal lymph nodes. The different metastatic sites have varying prognoses. Ovary metastasis is a predictor of a poor prognosis, while lung metastasis has a relatively good prognosis. In selected patients, the resection of isolated para-aortic lymph node (IPLN) metastases can achieve a good prognosis.

IPLN metastasis is relatively rare compared with other metastases in CRC. According to our theory, synchronous IPLN metastasis more likely comes from the proliferation and progression of postoperative residual cancer cells, while metachronous IPLN may originate from the reactivation of dormant cancer cells. Hence, metachronous IPLN should have a better prognosis than synchronous IPLN metastasis. This conclusion is consistent with previous literature reports[3]. However, a systematic review reported that 5-year overall survival and disease-free survival appear to be relatively similar in synchronous IPLN and metachronous IPLN[4]. One explanation is that IPLNs are adjacent to the tumor bed; thus, IPLN metastasis and recurrence are a hybrid of type 1 and type 2.

Ovarian metastasis in CRC is a predictor of poor prognosis. It has been reported that this metastasis might occur through retrograde lymphatic spread and that the ovaries are among the first organs involved in this metastasis [5]. It is very likely for surgery to miss the retroperitoneal reticular lymph network and leave behind residual

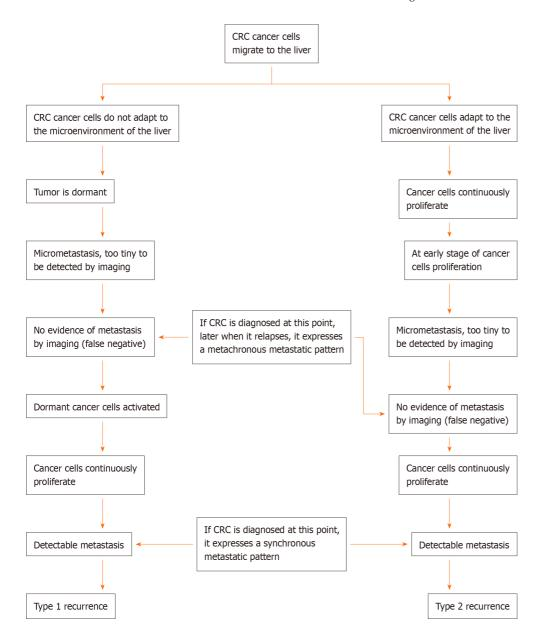

Figure 1 Liver metastasis of colorectal cancer. CRC: Colorectal cancer.

cancer cells. We can conclude that most ovarian recurrence/metastasis is from the proliferation of postoperative residual cancer cells, which is consistent with a poor prognosis.

The lung is an extra-abdominal organ in which the physiological environment is very different from that in the abdomen; therefore, metastatic cancer cells dwelling in the lungs are more likely to maintain a dormant status because of maladaptation to the microenvironment. As a result, lung recurrence/metastasis, according to our theory, is more prone to type 1 recurrence, which should have a relatively better prognosis after the resection of metastatic lesions. It has been reported that for the disease-free interval between primary colorectal surgery and lung metastasectomy, the longer the interval, the better the survival[6]. One explanation is that the longer the interval, the more likely it is to be a type 1 recurrence.

Oligometastasis is a concept proposed in 1995 that holds that cancer metastasis can have intermediate metastatic potential. During this stage, surgical resection of a metastatic lesion results in a relatively good prognosis[7]. According to our theory, type 1 recurrence is an accidental event in which the lesions are relatively few and manifest an oligometastatic phenotype. Type 2 recurrence is a comprehensive process in which cancer cells disseminate by implantation, lymph system spread, or direct invasion, which may result in multifocal metastatic lesions that are not consistent with an oligometastasis pattern. Hence, there is another explanation for oligometastases: the resection of oligometastases has a better prognosis because oligometastases are a form

of type 1 recurrence.

#### CONCLUSION

Our theory presents a challenge to the tumor-node-metastasis (TNM) staging system. Currently, metastases are considered to be M stage, indicating a poor prognosis. However, the TNM system neither distinguishes synchronous or metachronous metastases nor distinguishes different mechanisms of recurrence. We propose that most metachronous metastases and a small portion of synchronous metastases develop from dormant cancer cells and should therefore be considered isolated disorders. In such cases, surgical resection may be the better option.

#### **REFERENCES**

- Tsai MS, Su YH, Ho MC, Liang JT, Chen TP, Lai HS, Lee PH. Clinicopathological features and prognosis in resectable synchronous and metachronous colorectal liver metastasis. Ann Surg Oncol 2007; **14**: 786-794 [PMID: 17103254 DOI: 10.1245/s10434-006-9215-5]
- Arru M, Aldrighetti L, Castoldi R, Di Palo S, Orsenigo E, Stella M, Pulitanò C, Gavazzi F, Ferla G, Di Carlo V, Staudacher C. Analysis of prognostic factors influencing long-term survival after hepatic resection for metastatic colorectal cancer. World J Surg 2008; 32: 93-103 [PMID: 18027020 DOI: 10.1007/s00268-007-9285-y]
- 3 Choi PW, Kim HC, Kim AY, Jung SH, Yu CS, Kim JC. Extensive lymphadenectomy in colorectal cancer with isolated para-aortic lymph node metastasis below the level of renal vessels. J Surg Oncol 2010; **101**: 66-71 [PMID: 19842140 DOI: 10.1002/jso.21421]
- Wong JS, Tan GH, Teo MC. Management of para-aortic lymph node metastasis in colorectal patients: A systemic review. Surg Oncol 2016; 25: 411-418 [PMID: 27916174 DOI: 10.1016/i.suronc.2016.09.0081
- 5 Chang TC, Changchien CC, Tseng CW, Lai CH, Tseng CJ, Lin SE, Wang CS, Huang KJ, Chou HH, Ma YY, Hsueh S, Eng HL, Fan HA. Retrograde lymphatic spread: a likely route for metastatic ovarian cancers of gastrointestinal origin. Gynecol Oncol 1997; 66: 372-377 [PMID: 9299248 DOI: 10.1006/gyno.1997.4793]
- Zabaleta J, Aguinagalde B, Fuentes MG, Bazterargui N, Izquierdo JM, Hernández CJ, Enriquez-Navascués JM, Emparanza JI. Survival after lung metastasectomy for colorectal cancer: importance of previous liver metastasis as a prognostic factor. Eur J Surg Oncol 2011; 37: 786-790 [PMID: 21723689 DOI: 10.1016/j.ejso.2011.05.014]
- 7 Hellman S, Weichselbaum RR. Oligometastases. J Clin Oncol 1995; 13: 8-10 [PMID: 7799047 DOI: 10.1200/JCO.1995.13.1.8]



# Published by Baishideng Publishing Group Inc

7041 Koll Center Parkway, Suite 160, Pleasanton, CA 94566, USA

**Telephone:** +1-925-3991568

E-mail: bpgoffice@wjgnet.com

Help Desk: https://www.f6publishing.com/helpdesk

https://www.wjgnet.com

