



64314_Auto_Edited.docx

Quotes Excluded
Bibliography Excluded5%
SIMILAR

Match Overview

1	Internet 15 words crawled on 11-Feb-2021 www.e-sciencecentral.org	1%
2	Internet 15 words crawled on 05-Jan-2021 www.wjgnet.com	1%
3	Crossref 13 words Jin Won Kim, Seon-Young Park, Jin Ook Chung, Hyun A C... o et al. "Influencing Factors on Lactulose Breath Test Resul	1%
4	Crossref 12 words J.-H. Ko, K. R. Peck, W. J. Lee, J. Y. Lee et al. "Clinical Pres entation and Risk Factors for Cytomegalovirus Colitis in I ...	1%
5	Crossref 12 words Zhi-Ping Pan, Lu-Qiao Huang, Jun-Hui Cui. "Acquired seg mental sigmoid hypoganglioneosis", Medicine, 2020	1%

Name of Journal: *World Journal of Clinical Cases*

Manuscript NO: 64314

Manuscript Type: CASE REPORT

Cytomegalovirus colitis induced segmental colonic hypoganglioneosis in an immunocompetent patient: A case report

CMV colitis induced hypoganglioneosis

Ban Seok Kim, Seon-Young Park, Dong Hyun Kim, Nah Ihm Kim, Jae Hyun Yoon, Jae Kyun Ju, Chang Hwan Park, Hyun Soo Kim, Sung Kyu Choi

激活 Windows
转到“设置”以激活 Windows。

Cytomegalovirus colitis induced segmental colonic hypoganglionosis



Sign in

ALL

IMAGES

VIDEOS

Add the Give with Bing extension >

8,100 Results

Any time ▾

Cytomegalovirus Colitis in Immunocompetent Patients: A ...

https://www.researchgate.net/publication/278143841_Cytomegalovirus_Colitis_in...

Cytomegalovirus (CMV) disease rarely occurs in people with normal immune function, but is more commonly diagnosed in immunosuppressed **patients** (especially those with human **immunodeficienc...**

Cytomegalovirus colitis mimicking rectal carcinoma in an ...

<https://europepmc.org/articles/PMC4885349> ▾

Cited by: 2

Author: Elena Chidlovskii, Alban Deroux, Sylvain ...

Publish Year: 2016

May 10, 2016 · **Cytomegalovirus (CMV) colitis** is uncommon in **immunocompetent patients**, despite a high seroprevalence rate of **CMV** in the general population. **CMV infection** has been described in...

Search Tools

Turn off Hover Translation (关闭取词)

Images of Cytomegalovirus colitis Induced Segmental Coloni...

Cytomegalovirus colitis induced segmental colonic hypoganglionosis



Sign in



ALL

IMAGES

VIDEOS

26,300 Results

Any time ▾

Infectious Colitis - StatPearls - NCBI Bookshelf

<https://www.ncbi.nlm.nih.gov/books/NBK544325>

Sep 27, 2020 · Colonic mucosal biopsies stained with H & E may reveal the typical inclusion associated with **CMV colitis**, "owl eye appearance" inclusion bodies, which are highly specific for **CMV**. However, H & E staining has low sensitivity compared to immunohistochemistry, which is considered the gold standard for diagnosing **CMV colitis**.

Cytomegalovirus colitis mimicking rectal carcinoma in an ...

<https://europepmc.org/articles/PMC4885349>

May 10, 2016 · We report a **case** of **CMV colitis** mimicking rectal carcinoma in an **immunocompetent elderly** woman. The immunosenescence and protein-energy malnutrition increase incidence and severity of infectious diseases in **elderly** individuals.

Cited by: 3

Author: Elena Chidlovskii, Alban Deroux, Sylv...

Publish Year: 2016

PEOPLE ALSO ASK

What is the pathophysiology of colitis?



Crohn's Disease

Medical Condition



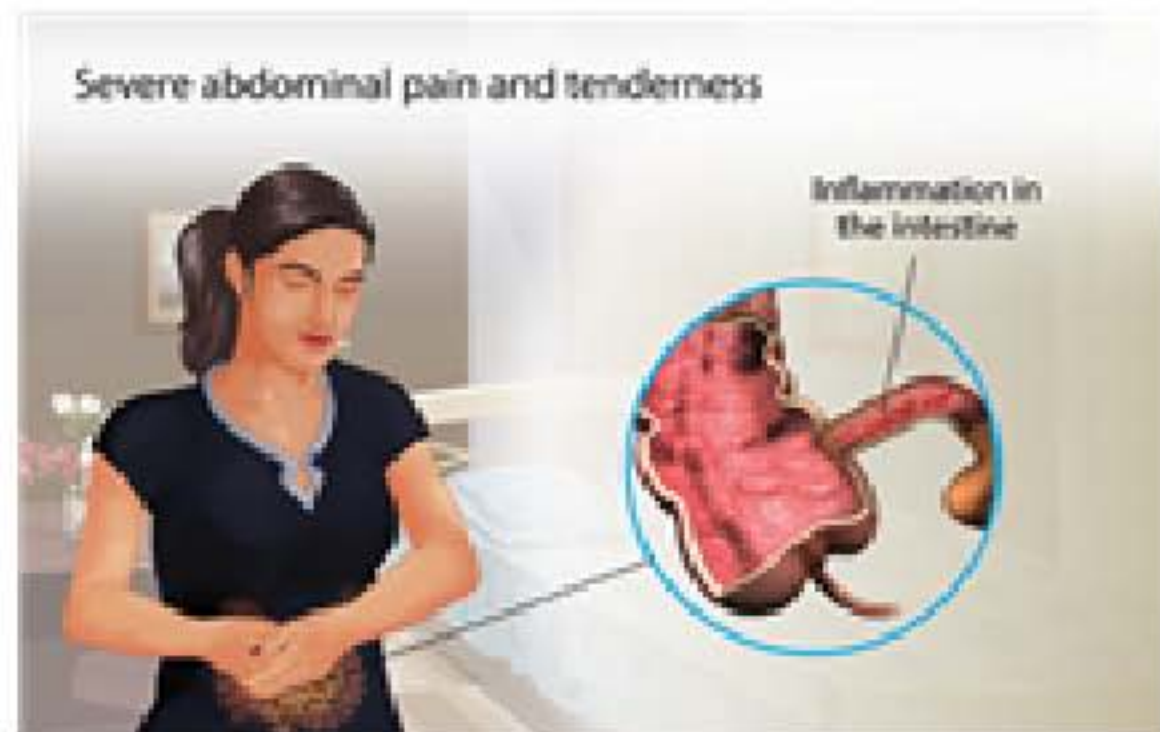

A chronic inflammation of the digestive tract that leads to abdominal pain, severe diarrhea, fatigue, weight loss and malnutrition.

Rare (Fewer than 200 000 cases per year in US)

ALL

IMAGES

VIDEOS

MAPS

NEWS

SHOPPING

31,000 Results

Any time ▾

Cytomegalovirus colitis mimicking rectal carcinoma in an ...

<https://europepmc.org/articles/PMC4885349> ▾

May 10, 2016 · We report a **case** of **CMV colitis** mimicking rectal carcinoma in an **immunocompetent elderly** woman. The immunosenescence and protein-energy malnutrition increase incidence and severit...

Cited by: 3

Author: Elena Chidlovskii, Alban Deroux, Sylvain Be...

Publish Year: 2016

Infectious Colitis - StatPearls - NCBI Bookshelf

<https://www.ncbi.nlm.nih.gov/books/NBK544325>

Sep 27, 2020 · Colonic mucosal biopsies stained with H & E may reveal the typical inclusion associated with **CMV colitis**, "owl eye appearance" inclusion bodies, which are highly specific for **CMV**. However, H ...

People also ask

What is the pathophysiology of colitis? ▾

What is pseudomembranous colitis? ▾

What is immunocompromising pathogenesis? ▾

Feedback

Ileitis: When It Is Not Crohn's Disease

<https://www.ncbi.nlm.nih.gov/pmc/articles/PMC2914216>

Ileal *C. difficile* infection caused by hypervirulent BI/NAP1/027 strains has been reported. **Cases** may occur after colectomy and present with low-grade fevers, abdominal or pelvic pain, and increased...

Cited by: 133

Author: Steven DiLauro, Nancy F. Crum-Cianflone, ...

Publish Year: 2010

Pseudomembranous Colitis

<https://www.ncbi.nlm.nih.gov/pmc/articles/PMC4402243>

Severe cases can present with profound leukocytosis (with reports of **white blood cell** counts up to 100,000/mm³), hypovolemia, hypotension, hypoalbuminemia/protein-losing enteropathy, renal...