

[PDF] Successful treatment of oral itraconazole for infantile ...<https://onlinelibrary.wiley.com/doi/pdf/10.1111/1346-8138.12724>

We report six cases of infantile hemangiomas (IH) which were successfully treated with oral itraconazole (ICZ), a commonly used antifungal agent. This is a promising new option for the treatment of IH. Although itraconazole was found to inhibit angiogenesis in recent antitumor study, the mechanism for action on IH needs further research as it was just discovered in our clinic practice. **CASE REPORT**

Cited by: 12 Author: Yuping Ran, Shuang Chen, Yalin Dai, Daoxia...

Publish Year: 2015

Successful treatment of oral itraconazole for infantile ...<https://onlinelibrary.wiley.com/doi/full/10.1111/1346-8138.12724>

Dec 16, 2014 · We present six cases of infantile hemangiomas successfully treated with oral itraconazole approximately 5 mg/kg per day. In the first month, the red color of the lesions became a little lighter and the growth of the lesions was controlled in all cases.

Cited by: 12 Author: Yuping Ran, Shuang Chen, Yalin Dai, Daoxia...

Publish Year: 2015

(PDF) Successful treatment of oral itraconazole for ...<https://www.researchgate.net/publication/269636694...>

We present six cases of infantile hemangiomas successfully treated with oral itraconazole approximately 5 mg/kg per day. In the first month, the red color of the lesions became a little lighter and...

Successful treatment of oral itraconazole for infantile ...<https://onlinelibrary.wiley.com/doi/10.1111/1346-8138.12724>

We present six cases of infantile hemangiomas successfully treated with oral itraconazole approximately

Microsoft Bing

国内版

国际版

Itraconazole therapy for infant hemangioma: Two case reports

🗨️

📥

🔍

Chat with Bing

Sign in

Add the Give with Bing extension

152,000 Results

Any time

Successful treatment of oral itraconazole for infantile ...

<https://pubmed.ncbi.nlm.nih.gov/25512128>

Compliance with treatment instructions of oral itraconazole in infants was judged to be very good. Side-effects were mild and limited. Although itraconazole can inhibit angiogenesis and tumor growth in vitro and in vivo associated with some cancers, further research is required to understand the pathogenesis of infantile hemangiomas and the ...

Cited by: 13

Author: Yiping Ran, Shuang Chen, Yalin Dai, Da...

Publish Year: 2015

[PDF] Successful treatment of oral itraconazole for infantile ...

<https://onlinelibrary.wiley.com/doi/pdf/10.1111/1346-8138.12724>

treatment of IH. Although itraconazole was found to inhibit angiogenesis in recent antitumor study, the mechanism for action on IH needs further research as it was just discovered in our clinic practice. CASE REPORT The first baby was a 2-month-old girl who presented to our clinic on 23 November 2011 with a 10-day history of an ulcer on a hemangioma, located in the fold between the left buttock and thigh ...

Cited by: 13

Author: Yiping Ran, Shuang Chen, Yalin Dai, Da...

Publish Year: 2015

Successful treatment of oral itraconazole for infantile ...

<https://onlinelibrary.wiley.com/doi/10.1111/1346-8138.12724>

We present six cases of infantile hemangiomas successfully treated with oral itraconazole approximately 5 mg/kg per day. In the first month, the red color of the lesions became a little lighter and the growth of the lesions was controlled in all cases.

Itraconazole

Common brand names: Sporanox, Onmel

Side effects

Warnings

Interactions

Dosage

>

Itraconazole is used to treat a variety of fungal infections

Precautions

📄 Side Effects

🔄 Interactions

⚠️ Warnings

Brand names:

Sporanox

Onmel

Tolsura

Sporanox Pulsepak

Drug classes:

Antifungal

Azole Antifungal

Pregnancy category:

Consult a doctor

Availability:

Prescription needed

May treat:

Histoplasmosis

Aspergillosis

Blastomycosis

Valley Fever

⬆

People also search for

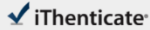
fluconazole

kelcoconazole

14-Jul-2021 04:10PM

2304 words • 0 matches • 0 sources

FAQ

 iThenticate®

68332_Auto_Edited.docx

Quotes Excluded
Bibliography Excluded
0%
similarity

Match Overview

There are no matching sources for this report.

1

2

Name of Journal: *World Journal of Clinical Cases*

Manuscript NO: 68332

Manuscript Type: CASE REPORT

Itraconazole therapy for infant hemangioma: Two case reports

Itraconazole for infant hemangioma

Zhe Liu, Sha Lv, Shuang Wang, Sheng-Ming Qu, Gui-Yun Zhang, Yi-Tong Lin, Lei Yang, Fu-Qiu Li

1

2

1

2

PAGE 1 OF 3

1

2

Text-Only Report

国内版 国际版

Itraconazole therapy for infant hemangioma: Two case reports



ALL IMAGES VIDEOS

1,400,000 Results Any time ▾

Successful treatment of oral itraconazole for infantile ...

<https://pubmed.ncbi.nlm.nih.gov/25512128>

However, the clinical response is not always satisfactory. We present six cases of infantile hemangiomas successfully treated with oral itraconazole approximately 5 mg/kg per day. In the first month, the red color of the lesions became a little lighter and the growth of the lesions was controlled in all cases.

Cited by: 13 Author: Yuping Ran, Shuang Chen, Yalin Dai, Da...
Publish Year: 2015

[PDF] Successful treatment of oral itraconazole for infantile ...

<https://onlinelibrary.wiley.com/doi/pdf/10.1111/1346-8138.12724>

treatment of IH. Although itraconazole was found to inhibit angiogenesis in recent antitumor study, the mechanism for action on IH needs further research as it was just discovered in our clinic practice. CASE REPORT The first baby was a 2-month-old girl who presented to our clinic on 23 November 2011 with a 10-day history of an ulcer on a ...

Cited by: 13 Author: Yuping Ran, Shuang Chen, Yalin Dai, Da...
Publish Year: 2015

PEOPLE ALSO ASK

Is itraconazole used to treat infantile hemangiomas?



How is itraconazole used to treat skin cancer?



How long does it take for itraconazole to work?



What are the chances of survival with itraconazole?



Feedback

Successful treatment of oral itraconazole for infantile ...

<https://onlinelibrary.wiley.com/doi/full/10.1111/1346-8138.12724>

6 rows · Dec 16, 2014 · Case Report. The first baby was a 2-month-old girl who presented to our clinic on 23 ...