

Microsoft Bing

Primary intratracheal neurilemmoma in a ten-year-old girl: A ca

ALLIMAGESVIDEOSMAPSNEWSSHOPPING

Show language tabs

9,140 ResultsAny time ▾

[PDF] Primary intratracheal neurilemmoma in a ten-year-old girl ...  
https://d197for5662m48.cloudfront.net/documents/...  
Primary intratracheal neurilemmoma is rare in children. Here, we reported a case of tracheal neurilemmoma in a 10-year-old girl. She had recurrent cough, dyspnea, and tachypnea. Magnetic...

Primary intratracheal neurilemmoma in children: case ...  
https://www.ncbi.nlm.nih.gov/pubmed/16175598  
Primary intratracheal neurilemmoma in children: case report and literature review ... China. A 9-year-old girl was admitted because of recurrent cough, dyspnea, and tachypnea for over 3 months, which had...  
Cited by: 9Author: Lan Fang Tang, Zhi Min Chen, Chao Chun Z...  
Publish Year: 2005

Primary Intratracheal Neurilemmoma in Children: Case ...  
https://www.onlinelibrary.wiley.com/doi/abs/10.1002/ppul.20279  
Sep 20, 2005 · Case Report. Primary Intratracheal Neurilemmoma in Children: Case Report and Literature Review. Lan Fang Tang MD. ... A 9-year-old girl was admitted because of recurrent cough...  
Cited by: 9Author: Lan Fang Tang, Zhi Min Chen, Chao Chun Z...  
Publish Year: 2005

Primary Intratracheal Neurilemmoma in Children: Case ...  
https://www.deepdyve.com/lp/wiley/primary...  
Dec 01, 2005 · A 9-year-old girl was admitted because of recurrent cough, dyspnea, and tachypnea for over 3 months, which had become worse for the preceding week. A chest X-ray revealed a mass in the...

Primary tracheal schwannoma (neurilemmoma) in a 9-year-old girl  
https://pubmed.ncbi.nlm.nih.gov/15852265  
The authors report a case of primary tracheal schwannoma (neurilemmoma) causing symptoms of airway obstruction in a 9-year-old girl. Computerized tomography scan showed a polypoid intratracheal mass...  
Cited by: 10Author: Masaki Nio, Nobuyuki Sano, Atsushi Kotera...  
Publish Year: 2005

Optimal treatment for primary benign intratracheal ...

See results for

Schwannoma (Usually Benign Nerve Sheath Tumor)  
A schwannoma is a usually benign nerve sheath tumor composed of Schwann cells, which normally produce the insulating myelin sheath cove...

国内版 国际版



Primary intratracheal neurilemmoma in a 10-year-old girl: A case re



ALL IMAGES VIDEOS

3,830 Results Any time ▾ Open links in new tab ☒

[\[PDF\] Primary intratracheal neurilemmoma in a ten-year-old ...](#)  
<https://d197for5662m48.cloudfront.net/documents/...>

Primary intratracheal neurilemmoma is rare in children. Here, we reported a case of tracheal neurilemmoma in a 10-year-old girl. She had recurrent cough, dyspnea, and tachypnea. Magnetic resonance imaging revealed a soft-tissue mass was located on the right lateral posterior wall of the trachea. A multidisciplinary operation was performed.

[Primary intratracheal neurilemmoma in children: case ...](#)  
<https://www.ncbi.nlm.nih.gov/pubmed/16175598>

Primary intratracheal neurilemmoma in children: case report and literature review. ... China. A 9-year-old girl was admitted because of recurrent cough, dyspnea, and tachypnea for over 3 months, which had become worse for the preceding week. ... Clinical symptoms and signs improved after the tumor was removed. Intratracheal neurilemmoma is an ...

Cited by: 9 Author: Lan Fang Tang, Zhi Min Chen, Chao Chun ...  
Publish Year: 2005

[Primary Intratracheal Neurilemmoma in Children: Case ...](#)  
<https://www.onlinelibrary.wiley.com/doi/abs/10.1002/ppul.20279>

Sep 20, 2005 · A 9-year-old girl was admitted because of recurrent cough, dyspnea, and tachypnea for over 3 months, which had become worse for the preceding week. A chest X-ray revealed a ...

Cited by: 9 Author: Lan Fang Tang, Zhi Min Chen, Chao Chun ...  
Publish Year: 2005

[Primary Intratracheal Neurilemmoma in Children: Case ...](#)  
<https://www.deepdyve.com/lp/wiley/primary...>

Dec 01, 2005 · A 9-year-old girl was admitted because of recurrent cough, dyspnea, and tachypnea for over 3 months, which had become worse for the preceding week. A chest X-ray revealed a mass in the



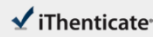

68845\_Auto\_Edited - check.docx

Quotes Excluded  
Bibliography Included7%  
similarity**Name of Journal:** *World Journal of Clinical Cases***Manuscript NO:** 68845**Manuscript Type:** CASE REPORT**Primary intratracheal neurilemmoma in a 10-year-old girl: A case report**Wu L. *et al.* Primary intratracheal neurilemmoma

Lei Wu, Mi-Cun Sha, Xi-Ling Wu, Jing Bi, Zhi-Min Chen, Ying-Shuo Wang

## Match Overview

100%  
similarity

1	<b>Crossref</b> 50 words Lei Wu, Wei Chen, PengCheng Lu, Shuxian Li, Zhenmin Chen. "Case Report: Resection of Giant Endotracheal Hamartoma ..."	3%
2	<b>Crossref</b> 25 words Daniel J. Weiner. "Tracheal schwannoma presenting as status asthmaticus in a sixteen-year-old boy: airway considerations: ..."	1%
3	<b>Crossref</b> 22 words Xiao-Qing Tian, Xiang Chen, Sheng-Liang Chen. "Eosinophilic gastroenteritis with abdominal pain and ascites: A case report ..."	1%
4	<b>Crossref</b> 12 words Mijke van Steekelenburg, Ronald A. de Roo, Pascal Steenvoorde, Jos J. Gessen, Adriaan J. den Outer. "Pneumococcal peritonitis ..."	1%
5	<b>Internet</b> 12 words crawled on 05-Nov-2020 <a href="http://www.wjnet.com">www.wjnet.com</a>	1%

国内版

国际版

Primary intratracheal neurilemmoma in a 10-year-old girl: A case r



ALL

IMAGES

VIDEOS

3,880 Results

Any time ▾

### [PDF] [Primary intratracheal neurilemmoma in a ten-year-old ...](#)

<https://d197for5662m48.cloudfront.net/documents/...>

Primary intratracheal neurilemmoma is rare in children. Here, we reported a case of tracheal neurilemmoma in a 10-year-old girl. She had recurrent cough, dyspnea, and tachypnea. Magnetic resonance imaging revealed a soft-tissue mass was located on the right lateral posterior wall of the trachea. A multidisciplinary operation was performed.

### [Primary intratracheal neurilemmoma in children: case ...](#)

<https://www.ncbi.nlm.nih.gov/pubmed/16175598>

Primary intratracheal neurilemmoma in children: case report and literature review. ... China. A 9-year-old girl was admitted because of recurrent cough, dyspnea, and tachypnea for over 3 months, which had become worse for the preceding week. ... Clinical symptoms and signs improved after the tumor was removed. Intratracheal neurilemmoma is an ...

Cited by: 9

Author: Lan Fang Tang, Zhi Min Chen, Chao Chun...

Publish Year: 2005

### [Primary Intratracheal Neurilemmoma in Children: Case ...](#)

<https://www.onlinelibrary.wiley.com/doi/abs/10.1002/ppul.20279>

Sep 20, 2005 · A 9-year-old girl was admitted because of recurrent cough, dyspnea, and tachypnea for over 3 months, which had become worse for the preceding week. A chest X ...

Cited by: 9

Author: Lan Fang Tang, Zhi Min Chen, Chao Chun...

Publish Year: 2005

### [Primary Intratracheal Neurilemmoma in Children: Case ...](#)

<https://www.researchgate.net/publication/7587545...>

Request PDF | Primary Intratracheal Neurilemmoma in Children: Case Report and Literature Review | A 9-year-old girl was admitted because of recurrent cough, dyspnea, and tachypnea for over 3 ...

Estimated Reading Time: 9 mins

### [Primary Intratracheal Neurilemmoma in Children: Case ...](#)

<https://www.deepdyve.com/lp/wiley/primary...> ▾

Dec 01, 2005 · A 9-year-old girl was admitted because of recurrent cough, dyspnea, and tachypnea for over 3 months, which had become worse for the preceding week. A chest X ray revealed a mass in the