World Journal of Clinical Cases

World J Clin Cases 2022 February 6; 10(4): 1140-1456





Contents

Thrice Monthly Volume 10 Number 4 February 6, 2022

REVIEW

1140 COVID-19: Gastrointestinal manifestations, liver injury and recommendations

Ozkurt Z, Çınar Tanrıverdi E

ORIGINAL ARTICLE

Retrospective Study

Continuous intravenous infusion of recombinant human endostatin using infusion pump plus 1164 chemotherapy in non-small cell lung cancer

Qin ZQ, Yang SF, Chen Y, Hong CJ, Zhao TW, Yuan GR, Yang L, Gao L, Wang X, Lu LQ

1172 Sequential sagittal alignment changes in the cervical spine after occipitocervical fusion

Zhu C, Wang LN, Chen TY, Mao LL, Yang X, Feng GJ, Liu LM, Song YM

1182 Importance of the creation of a short musculofascial tunnel in peritoneal dialysis catheter placement

Lee CY, Tsai MK, Chen YT, Zhan YJ, Wang ML, Chen CC

1190 Clinical effect of methimazole combined with selenium in the treatment of toxic diffuse goiter in children

Zhang XH, Yuan GP, Chen TL

1198 Clinical study on the minimally invasive percutaneous nephrolithotomy treatment of upper urinary calculi

Xu XJ, Zhang J, Li M, Hou JQ

Observational Study

1206 Comparison of diagnostic validity of two autism rating scales for suspected autism in a large Chinese sample

Chu JH, Bian F, Yan RY, Li YL, Cui YH, Li Y

1217 Doctor-led intensive diet education on health-related quality of life in patients with chronic renal failure and hyperphosphatemia

Feng XD, Xie X, He R, Li F, Tang GZ

SYSTEMATIC REVIEWS

1226 What are the self-management experiences of the elderly with diabetes? A systematic review of qualitative research

Li TJ, Zhou J, Ma JJ, Luo HY, Ye XM

META-ANALYSIS

1242 Comparison of the clinical performance of i-gel and Ambu laryngeal masks in anaesthetised paediatric patients: A meta-analysis

Bao D, Yu Y, Xiong W, Wang YX, Liang Y, Li L, Liu B, Jin X



CASE REPORT

Autogenous iliotibial band enhancement combined with tendon lengthening plasty to treat patella baja: A 1255 case report

Tang DZ, Liu Q, Pan JK, Chen YM, Zhu WH

1263 Sintilimab-induced autoimmune diabetes: A case report and review of the literature

Yang J, Wang Y, Tong XM

1278 Unicentric Castleman disease was misdiagnosed as pancreatic mass: A case report

Zhai HY, Zhu XY, Zhou GM, Zhu L, Guo DD, Zhang H

1286 Iguratimod in treatment of primary Sjögren's syndrome concomitant with autoimmune hemolytic anemia: A case report

Zhang J, Wang X, Tian JJ, Zhu R, Duo RX, Huang YC, Shen HL

1291 Primary central nervous system lymphoma presenting as a single choroidal lesion mimicking metastasis: A case report

Jang HR, Lim KH, Lee K

1296 Surgical treatment of acute cholecystitis in patients with confirmed COVID-19: Ten case reports and review of literature

Bozada-Gutiérrez K, Trejo-Avila M, Chávez-Hernández F, Parraguirre-Martínez S, Valenzuela-Salazar C, Herrera-Esquivel J, Moreno-Portillo M

1311 Hydrogen inhalation promotes recovery of a patient in persistent vegetative state from intracerebral hemorrhage: A case report and literature review

Huang Y, Xiao FM, Tang WJ, Qiao J, Wei HF, Xie YY, Wei YZ

1320 Ultrasound-guided needle release plus corticosteroid injection of superficial radial nerve: A case report Zeng Z, Chen CX

1326 Inverted Y ureteral duplication with an ectopic ureter and multiple urinary calculi: A case report Ye WX, Ren LG, Chen L

1333 Multiple miscarriages in a female patient with two-chambered heart and situs inversus totalis: A case

Duan HZ, Liu JJ, Zhang XJ, Zhang J, Yu AY

1341 Chidamide combined with traditional chemotherapy for primary cutaneous aggressive epidermotropic CD8+ cytotoxic T-cell lymphoma: A case report

He ZD, Yang HY, Zhou SS, Wang M, Mo QL, Huang FX, Peng ZG

1349 Fatal rhabdomyolysis and disseminated intravascular coagulation after total knee arthroplasty under spinal anesthesia: A case report

Yun DH, Suk EH, Ju W, Seo EH, Kang H

1357 Left atrial appendage occlusion in a mirror-image dextrocardia: A case report and review of literature Tian B, Ma C, Su JW, Luo J, Sun HX, Su J, Ning ZP

П

World Journal of Clinical Cases

Contents

Thrice Monthly Volume 10 Number 4 February 6, 2022

- 1366 Imaging presentation of biliary adenofibroma: A case report Li SP, Wang P, Deng KX
- 1373 Multiple gouty tophi in the head and neck with normal serum uric acid: A case report and review of

Song Y, Kang ZW, Liu Y

- 1381 Toxic epidermal necrolysis induced by ritodrine in pregnancy: A case report Liu WY, Zhang JR, Xu XM, Ye TY
- 1388 Direct antiglobulin test-negative autoimmune hemolytic anemia in a patient with β -thalassemia minor during pregnancy: A case report

Zhou Y, Ding YL, Zhang LJ, Peng M, Huang J

- 1394 External penetrating laryngeal trauma caused by a metal fragment: A Case Report Qiu ZH, Zeng J, Zuo Q, Liu ZQ
- 1401 Antegrade in situ laser fenestration of aortic stent graft during endovascular aortic repair: A case report Wang ZW, Qiao ZT, Li MX, Bai HL, Liu YF, Bai T
- 1410 Hoffa's fracture in an adolescent treated with an innovative surgical procedure: A case report Jiang ZX, Wang P, Ye SX, Xie XP, Wang CX, Wang Y
- 1417 Hemizygous deletion in the OTC gene results in ornithine transcarbamylase deficiency: A case report Wang LP, Luo HZ, Song M, Yang ZZ, Yang F, Cao YT, Chen J
- 1423 Langerhans cell histiocytosis presenting as an isolated brain tumour: A case report Liang HX, Yang YL, Zhang Q, Xie Z, Liu ET, Wang SX
- 1432 Inflammatory myofibroblastic tumor after breast prosthesis: A case report and literature review Zhou P, Chen YH, Lu JH, Jin CC, Xu XH, Gong XH
- 1441 Eustachian tube involvement in a patient with relapsing polychondritis detected by magnetic resonance imaging: A case report

Yunaiyama D, Aoki A, Kobayashi H, Someya M, Okubo M, Saito K

1447 Endoscopic clipping for the secondary prophylaxis of bleeding gastric varices in a patient with cirrhosis: A case report

Yang GC, Mo YX, Zhang WH, Zhou LB, Huang XM, Cao LM

LETTER TO THE EDITOR

1454 Rituximab as a treatment for human immunodeficiency virus-associated nemaline myopathy: What does the literature have to tell us?

Gonçalves Júnior J, Shinjo SK

Contents

Thrice Monthly Volume 10 Number 4 February 6, 2022

ABOUT COVER

Editorial Board Member of World Journal of Clinical Cases, Nicoleta-Monica Popa-Fotea, MD, PhD, Assistant Professor, Department of Cardio-thoracic, University of Medicine and Pharmacy, Bucharest 050474, Romania. nicoleta.popa-fotea@drd.umfcd.ro

AIMS AND SCOPE

The primary aim of World Journal of Clinical Cases (WJCC, World J Clin Cases) is to provide scholars and readers from various fields of clinical medicine with a platform to publish high-quality clinical research articles and communicate their research findings online.

WJCC mainly publishes articles reporting research results and findings obtained in the field of clinical medicine and covering a wide range of topics, including case control studies, retrospective cohort studies, retrospective studies, clinical trials studies, observational studies, prospective studies, randomized controlled trials, randomized clinical trials, systematic reviews, meta-analysis, and case reports.

INDEXING/ABSTRACTING

The WJCC is now indexed in Science Citation Index Expanded (also known as SciSearch®), Journal Citation Reports/Science Edition, Scopus, PubMed, and PubMed Central. The 2021 Edition of Journal Citation Reports® cites the 2020 impact factor (IF) for WJCC as 1.337; IF without journal self cites: 1.301; 5-year IF: 1.742; Journal Citation Indicator: 0.33; Ranking: 119 among 169 journals in medicine, general and internal; and Quartile category: Q3. The WJCC's CiteScore for 2020 is 0.8 and Scopus CiteScore rank 2020: General Medicine is 493/793.

RESPONSIBLE EDITORS FOR THIS ISSUE

Production Editor: Hua-Ge Yu; Production Department Director: Xu Guo; Editorial Office Director: Jin-Lei Wang.

NAME OF JOURNAL

World Journal of Clinical Cases

ISSN

ISSN 2307-8960 (online)

LAUNCH DATE

April 16, 2013

FREOUENCY

Thrice Monthly

EDITORS-IN-CHIEF

Bao-Gan Peng, Jerzy Tadeusz Chudek, George Kontogeorgos, Maurizio Serati, Ja Hyeon Ku

EDITORIAL BOARD MEMBERS

https://www.wignet.com/2307-8960/editorialboard.htm

PUBLICATION DATE

February 6, 2022

COPYRIGHT

© 2022 Baishideng Publishing Group Inc

INSTRUCTIONS TO AUTHORS

https://www.wjgnet.com/bpg/gerinfo/204

GUIDELINES FOR ETHICS DOCUMENTS

https://www.wjgnet.com/bpg/GerInfo/287

GUIDELINES FOR NON-NATIVE SPEAKERS OF ENGLISH

https://www.wjgnet.com/bpg/gerinfo/240

PUBLICATION ETHICS

https://www.wjgnet.com/bpg/GerInfo/288

PUBLICATION MISCONDUCT

https://www.wjgnet.com/bpg/gerinfo/208

ARTICLE PROCESSING CHARGE

https://www.wjgnet.com/bpg/gerinfo/242

STEPS FOR SUBMITTING MANUSCRIPTS

https://www.wjgnet.com/bpg/GerInfo/239

ONLINE SUBMISSION

https://www.f6publishing.com

© 2022 Baishideng Publishing Group Inc. All rights reserved. 7041 Koll Center Parkway, Suite 160, Pleasanton, CA 94566, USA E-mail: bpgoffice@wjgnet.com https://www.wjgnet.com

ΙX



Submit a Manuscript: https://www.f6publishing.com

World J Clin Cases 2022 February 6; 10(4): 1381-1387

DOI: 10.12998/wjcc.v10.i4.1381

ISSN 2307-8960 (online)

CASE REPORT

Toxic epidermal necrolysis induced by ritodrine in pregnancy: A case report

Wen-Yu Liu, Jia-Rong Zhang, Xian-Ming Xu, Tian-Yi Ye

ORCID number: Wen-Yu Liu 0000-0002-1537-6647; Jia-Rong Zhang 0000-0002-6627-9169; Xian-Ming Xu 0000-0002-6400-9288; Tian-Yi Ye 0000-0001-5276-6209.

Author contributions: Liu WY and Ye TY collected the patient data, contributed to conception of the manuscript, reviewed the literature, and wrote the paper; the surgery was performed by Xu XM and Zhang JR; Xu XM and Zhang JR were responsible for the revision of the manuscript for important intellectual content; all authors read and approved the final manuscript.

Informed consent statement: All study participants or their legal guardian provided informed written consent about personal and medical data collection prior to study enrolment.

Conflict-of-interest statement: The authors declare that they have no competing interests.

CARE Checklist (2016) statement:

The authors have read the CARE Checklist (2016), and the manuscript was prepared and revised according to the CARE Checklist (2016).

Country/Territory of origin: China

Specialty type: Medicine, research

Wen-Yu Liu, Xian-Ming Xu, Tian-Yi Ye, Department of Obstetrics and Gynecology, Shanghai General Hospital, Shanghai Jiao Tong University School of Medicine, Shanghai 201600, China

Jia-Rong Zhang, Department of Obstetrics and Gynecology, Zhongshan Hospital, Fudan University, Shanghai 200032, China

Corresponding author: Tian-Yi Ye, MD, Doctor, Department of Obstetrics and Gynecology, Shanghai General Hospital, Shanghai Jiao Tong University School of Medicine, No. 650 Xinsongjiang Road, Songjiang District, Shanghai 201600, China. yty1119@sina.com

Abstract

BACKGROUND

Preterm birth accounts for about 12% of all pregnancies worldwide and is the leading cause of neonatal morbidity and mortality. In order to avoid premature birth and prolong gestational age, tocolytics are the first and the best choice. Ritodrine is the most commonly used tocolytic medication. However, side effects such as pulmonary edema, hypokalemia, and hyperglycemia are known. Here we report a rare but serious side effect-toxic epidermal necrolysis (TEN)-caused by ritodrine.

CASE SUMMARY

A woman (31 years, gravida 4, para 2) was hospitalized because of premature contractions at 27 + 6 wk of gestation. A skin rash with pruritus appeared at 32 + 3 wk of gestation after administration of ritodrine, indomethacin, and dexamethasone, and it spread throughout the whole body in 3 d, particularly the four limbs. After 11 d' treatment, she was diagnosed with TEN. An emergency cesarean section was performed immediately to deliver the baby and intensive symptomatic treatment was promptly commenced after delivery. She recovered from the severe condition without any sequelae except for slight pigmentation after symptomatic treatment.

CONCLUSION

When a skin rash appears during the administration of ritodrine, we are supposed to consider the risk of TEN.

Key Words: Preterm birth; Ritodrine; Side effect; Tocolytics; Toxic epidermal necrolysis; Case report

and experimental

Provenance and peer review:

Unsolicited article; Externally peer reviewed.

Peer-review model: Single blind

Peer-review report's scientific quality classification

Grade A (Excellent): 0 Grade B (Very good): B, B, B Grade C (Good): 0 Grade D (Fair): 0 Grade E (Poor): 0

Open-Access: This article is an open-access article that was selected by an in-house editor and fully peer-reviewed by external reviewers. It is distributed in accordance with the Creative Commons Attribution NonCommercial (CC BY-NC 4.0) license, which permits others to distribute, remix, adapt, build upon this work non-commercially, and license their derivative works on different terms, provided the original work is properly cited and the use is non-commercial. See: htt ps://creativecommons.org/Licens es/by-nc/4.0/

Received: September 3, 2021 Peer-review started: September 3,

First decision: November 11, 2021 Revised: November 21, 2021 Accepted: December 25, 2021 Article in press: December 25, 2021

Published online: February 6, 2022 P-Reviewer: Khanal UP, Syahputra

DA, Xing HC S-Editor: Fan JR L-Editor: A P-Editor: Fan JR



©The Author(s) 2022. Published by Baishideng Publishing Group Inc. All rights reserved.

Core Tip: Toxic epidermal necrolysis (TEN) is a rare life-threatening cutaneous drug reaction, which may be a threat to the mother and the fetus during pregnancy. In our case, the patient's condition began to improve when the ritodrine was stopped. So ritodrine hydrochloride could be a cause of TEN. If a rash occurs during the use of ritodrine, it is urgent for doctors to consider the side-effect of the drug and to stop its use immediately. The use of tocolytic agents should be individualized and depend on potential adverse events and maternal condition.

Citation: Liu WY, Zhang JR, Xu XM, Ye TY. Toxic epidermal necrolysis induced by ritodrine in pregnancy: A case report. World J Clin Cases 2022; 10(4): 1381-1387

URL: https://www.wjgnet.com/2307-8960/full/v10/i4/1381.htm

DOI: https://dx.doi.org/10.12998/wjcc.v10.i4.1381

INTRODUCTION

Every year, approximately 15 million babies are born prematurely worldwide (< 37 completed weeks of gestation)[1], and 99% of the related morbidity and mortality occurs at < 35 wk of gestation[2]. Tocolytics are essential for the suppression of uterine contractions, but they also bring a series of side effects such as palpitations, pulmonary edema, hypokalemia, and hyperglycemia. In this case, we discuss a rare but fatal side effect-toxic epidermal necrolysis (TEN)-induced by ritodrine in pregnancy. TEN is an often fatal severe mucocutaneous reaction, most commonly triggered by drugs, characterized by extensive necrosis and exfoliation of the epidermis. TEN is a rare disease with an annual incidence of approximately 1.9 cases per million inhabitants [3], while the mortality rate is approximately 30%-35%[4]. Hence, early identification leading to an early diagnosis and the withdrawal of all potential pathogenic drugs is essential for achieving good treatment results. In this case, we present a patient who had diabetes mellitus and threatened premature labor during the second trimester; she got TEN after administration of insulin, dexamethasone, ritodrine hydrochloride and indomethacin.

CASE PRESENTATION

Chief complaints

A 31-year-old Chinese woman was hospitalized because of premature contractions at 27 + 6 wk of gestation.

History of present illness

The patient had conceived spontaneously, her blood pressure during pregnancy was normal but her serum glucose was found high at 24 wk of gestation. She had been controlling her blood sugar by injecting insulin subcutaneously, along with diet and exercise. She came to our hospital because of the frequent contraction at 27 + 6 wk of gestation.

History of past illness

The patient (gravida 4, para 2) had no history of coronary heart disease, hypertension, hepatitis or tuberculosis, or food and drug allergies.

Personal and family history

The patient had no history of drug abuse, smoking, or drinking. There was no family history of genetic disease or cancer.

Physical examination

Body temperature 36.7 °C, pulse rate 86 bpm, blood pressure 121/78 mmHg, respiratory rate 18 per minute, indoor oxygen saturation 99%. Fetal heart rate was 147



bpm.

Laboratory examinations

Laboratory examinations revealed a white blood cell count of 6.34 × 10⁹/1 (70.1% neutrophils), and an elevated C-reactive protein level of 29.3 mg/L. Liver and kidney function, electrolytes, creatinine, and cholestatic liver enzymes were all within normal limits. Extensive serological tests such as Epstein-Barr virus, cytomegalovirus, rubella, and Coxsackie proved to be negative. Tests for hepatitis B, chlamydial antigens and human immunodeficiency virus were negative, as well as the bacterial culture of skin, blood, urine, and genital lesions.

Imaging examinations

Ultrasound: The heart, liver, and kidneys showed no obvious abnormalities.

Fetal ultrasound: Ultrasound examination at 30 wk of gestation showed a single live fetus of 29 wk and the amniotic fluid was normal.

Further diagnostic work-up

Continuous ritodrine (for 5 wk until her skin issues appeared) and indomethacin rectally (6 times) were used to suppress premature labor whereas dexamethasone (twice, 2 d every time) was given to reduce the severity of respiratory distress syndrome and offspring mortality. The patient began to complain of itching and abdominal rash at 32 + 3 wk of gestation, which spread fast to her back and all extremities (Figure 1A). After 3 d, a fine maculopapular rash resembling erythema multiforme cover the whole body but over the face, neck, and chest. Her skin condition was diagnosed as allergic dermatitis; therefore, calamine lotion and mometasone furoate cream were topically applied when she was 32 + 6 wk pregnant. She started taking prednisone (20 mg/d) and was advised to terminate the pregnancy if contractions could not be suppressed when she was 33 + 1 wk pregnant. At 33 + 3 wk of pregnancy, erythema and bullous rashes had spread throughout the body (Figure 1B) and was particularly prominent on the upper limbs, the dorsum of the hands, back, and breech. As the lesions became confluent, hydrocortisone (200 mg/d i.v.) was used. Since starting with the rash, indomethacin and dexamethasone had been no longer used. Due to increased uterine contraction and the patient's refusal to terminate the pregnancy, intravenous ritodrine to prevent preterm delivery was not stopped and the dose of ritodrine had been increased despite the skin rash. At 34 wk of pregnancy, she had been on treatment for 10 d but her condition was progressing; her skin rash on the upper extremities turned dark and gray with small blisters, and the skin of the patient's elbows became broken, blisters enlarged, and the whole body rashes were accompanied by blisters (Figure 1C); several white spots were seen on the tip of the tongue, and there was obvious pain when eating. After a multidisciplinary team discussion, involving a dermatologist, intensivist, pharmacist, obstetrician, nutritionist, and pediatrician, we considered these phenomena likely to be a severe drug eruption. Intravenous methylprednisolone (60 mg) and immunoglobulin were administered immediately. After a comprehensive analysis of the history of medication, clinical symptoms, and auxiliary inspection, we suspected TEN induced by the ritodrine (Symptoms and treatment of the patient during different periods is listed in Table 1).

FINAL DIAGNOSIS

The final diagnosis of the presented case was TEN induced by tocolytics.

TREATMENT

In order to prevent deterioration and save the woman's life, the medical panel decided to immediately stop using ritodrine and terminate the pregnancy. A male infant weighing 2400 g was delivered with Apgar scores of 2 and 7 at 1 and 5 min, respectively. The baby showed neither signs of skin abnormalities nor sequelae caused by the mother's TEN and the prolonged therapy.

Table 1 C	umptome a	ad troatments of	the patient in differen	hariada
I able I 3	viiiptoilis ai	iu treatilients of	the patient in unieren	i perious

Date	Gestational week	Symptoms	Treatments
November 1, 2017	32 + 3 wk	Red skin rash on both lower limbs, accompanied by itching, no pain	None
November 4, 2017	32 + 6 wk	Red skin rash, lumps, and itching all over the body	Calamine lotion until recovery and mometasone furoate cream for 3 d externally
November 6, 2017	33 + 1 wk	Scattered red rash all over the body with itching	Prednisone 60 mg a day for 2 d p.o.
November 8, 2017	33 + 3 wk	Erythematous and bullous rashes spread to the entire body	Hydrocortisone 200 mg a day until delivery i.v.
November 9, 2017	33 + 4 wk	Rash on the right upper arm turned dark gray	Calcium gluconate 10 mL once i.v.
November 11, 2017	33 + 5 wk	Red skin rash, lumps, and itching all over the body, skin tingling	As above
November 12, 2017	34 wk	Skin rash on the upper extremities turned dark and gray with small blisters; the skin of the elbows was broken, the blisters became larger, and the bodywide rashes were accompanied by blisters; several white spots were seen on the tip of the tongue	Methylprednisolone 60 mg i.v.g once + immunoglobulin for 5 d + mupirocin ointment until recovery externally
November 13, 2017	34 + 1 wk	Symmetrical edema of the skin all over the body with dark red patches, unclear, tender, tongue mucosal ulcer	Cesarean section, methylprednisolone 40 mg i.v. twice a day for 1 wk

OUTCOME AND FOLLOW-UP

After the operation, the patient was transferred to the intensive care unit and treated with intravenous fluids, intravenous methylprednisolone (40 mg twice daily) and a massive intravenous dose of immunoglobulin once daily. Furthermore, supportive care was essential, including wound care, fluid and nutritional supplements, pain control, and the prevention or treatment of infections. Bullae on the shoulder, breech, and upper limbs began to rupture, which led to epidermal detachment on postoperative day 3; at this time, the course of immunoglobulin treatment had ended. After active anti-allergic skin care and other symptomatic treatments, part of the patient's skin became loosened, the ulcerated area was covered with Vaseline gauze, the extremities and torso displayed dark red rashes, sloughing of skin was visible, and the new skin appeared healthy (Figure 1D). One week after surgery, methylprednisolone was decreased to 60 mg/d, and was further decreased to 40 mg/d at two week after surgery. Three weeks after surgery, all necrotic skin that had covered large areas of the patient's body had sloughed off; some of the involved parts were pigmented and the new skin appeared healthy (Figure 1E). The patient was administered 20 mg of prednisone twice a day and was discharged from the hospital. A month after surgery, her skin was completely dry and there was no crust or desquamation. Six months later, her skin appeared normal, only a little pigmented, but she had no visible skin disorder, and her child was healthy.

DISCUSSION

As a rare and potentially lethal skin drug reaction, TEN is accompanied by skin and mucous membrane involvement, which is considered to be a pedigree of the same disease. TEN may be a threat to normal delivery during pregnancy. According to the limited data available, mortality rate of pregnancy-related TEN is lower than that of the general population. Fetal manifestation of TEN is rare during pregnancy[5], the worst effect on the unborn fetus is an increased risk of preterm delivery owing to fetal distress[6]. It is unclear whether this increased risk is due to underlying maternal illness, fever, or placental dysfunction. Medications are the main inducement of TEN, and the most commonly associated medications are antiepileptic drugs, allopurinol, nevirapine, antibacterial sulfonamides, and oxicam nonsteroidal anti-inflammatory drugs both in neonates and adults[7]. The risk of TEN seems to be limited to the first 8 wk of treatment and the typical onset time is between 4 d and 4 wk of continuous use [8]. In the current case, the insulin that the patient had been using for a long time was

1384

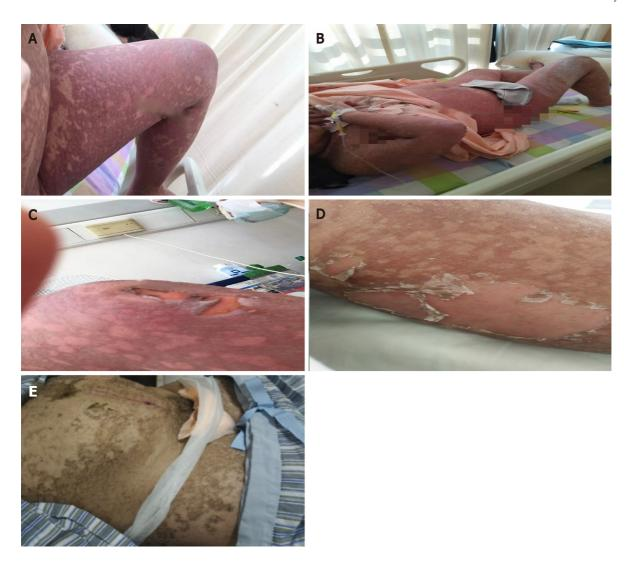

Figure 1 Skin change record. A: Maculopapular rash in the leg; B: Erythematous and bullous rashes spread over the entire body at 33 + 3 wk of gestation; C: The skin of the patient's abdomen became broken; D: The extremities and torso displayed dark red rashes, sloughing of skin was visible; E: The new skin has partial pigmentation and looks healthy.

not considered to be the trigger. Corticosteroids may be a risk factor for developing TEN[9] and there are no randomized clinical trials of corticosteroids in the treatment of TEN. In our current case, systemic corticosteroids were used effectively until recovery and we suggested that this promoted the patient's recovery. So only indomethacin that was administered for 5 consecutive days and ritodrine for 5 wk met the standard. Although drug reactivation is a useful diagnostic test, we cannot test it on individuals because of safety and ethical concerns; therefore, the relationship between eruption and drugs could only be inferred. Indomethacin has been reported to be a cause of TEN[10], but the risk is reported to be low[11]. In the current case, the latest indomethacin was used at 31 wk of gestation and the dermatological signs first appeared at 32 + 3 wk. One criterion to implicate a drug as the cause of the rash is the recovery after stopping using the drug. In our patients, the rash began to appear after discontinuation of the indomethacin for 10 d and the symptoms continued to worsen after 3 wk. We speculate that the rash was nearly impossible to be caused by indomethacin but the reasons were not sufficient. One case of TEN was found in English literature, which indicated that it may be caused by ritodrine hydrochloride[12]. In our case, ritodrine hydrochloride had been used until the day of surgery as she had experienced frequent contractions while her condition worsened with time. In contrast, after surgery, her condition began to improve when the ritodrine was removed. So ritodrine hydrochloride appeared to be the cause of TEN in this case. In addition, consideration should be given to the combined effect of the use of ritodrine and indomethacin as the combined use of two or more tocolytics may increase the occurrence of adverse reactions[13].

1385

In the current case, we adopted a multi-disciplinary treatment strategy. The obstetricians terminated the pregnancy immediately and intensive dermatological treatment was commenced promptly after delivery, which helped the patient recover from the severe condition without any sequela except for mild pigmentation. Because of the high mortality rate and the terrible impact on the mother and fetus, the pregnant patients with TEN requires prompt diagnosis, identification, and blocking of the sensitizing medicines, followed by specialized supportive treatment in the intensive care unit, and consideration of immunomodulatory agents such as high-dose intravenous immunoglobulin[14].

Our study has several limitations. First of all, we were unable to get a definite diagnosis of TEN as we did not perform skin biopsies. Furthermore, it was difficult to consider ritodrine to be a new culprit drug for TEN because it was administered over the same time as indomethacin. It may even be possible that the combination of the two drugs caused TEN. However, since TEN is a life-threatening disease, awareness of the possible association between ritodrine and TEN is warranted. Only a limited yeast solubilizers are available. It is well known that prostaglandin inhibitors are effective in inhibiting uterine contraction and prolonging pregnancy.

What makes us feel shame is that only limited number of tocolytic agents are currently available. It is well known that prostaglandin inhibitors are effective at inhibiting uterine contractions and prolonging gestation[15]. However, they may cause the periventricular leukomalacia, severe intraventricular hemorrhage and necrotizing enterocolitis[16]. Ritodrine may be useful for short-term prolongation of pregnancy, but it has caused increased incidence of palpitation and chest pain. It is also known that it may induce either severe pulmonary edema or rhabdomyolysis[17]. In addition, exposure to ritodrine for a long time is known to desensitize the function of beta 2adrenergic receptor. Atosiban is the only tocolytic that has demonstrated superiority as maintenance therapy in prolonging pregnancy[18] with few side-effects[19] but it is very expensive. As a result, there is a tendency to continue to use ritodrine to prevent preterm delivery even when the side effects are obvious. The use of tocolytics should be individualized and depends on potential adverse events and maternal condition. Moreover, the combined use of tocolytics should be avoided as far as possible.

CONCLUSION

Ritodrine hydrochloride must be considered when TEN is diagnosed. With this in mind, it is essential to re-evaluate the effectiveness and safety of ritodrine when a riskbenefit analysis of the continuous use of tocolytics is conducted. When a patient develop a rash during the use of ritodrine, the doctor must take into account TEN caused by the drug and stop using it immediately.

ACKNOWLEDGEMENTS

We thank the Shanghai General Hospital, School of Medicine, Shanghai Jiao Tong University, and our patient and her family for their extreme cooperation and support.

REFERENCES

- Torchin H, Ancel PY, Jarreau PH, Goffinet F. [Epidemiology of preterm birth: Prevalence, recent trends, short- and long-term outcomes]. J Gynecol Obstet Biol Reprod (Paris) 2015; 44: 723-731 [PMID: 26143095 DOI: 10.1016/j.jgyn.2015.06.010]
- Lamont CD, Jørgensen JS, Lamont RF. The safety of tocolytics used for the inhibition of preterm labour. Expert Opin Drug Saf 2016; 15: 1163-1173 [PMID: 27159501 DOI: 10.1080/14740338.2016.1187128]
- La Grenade L, Lee L, Weaver J, Bonnel R, Karwoski C, Governale L, Brinker A. Comparison of reporting of Stevens-Johnson syndrome and toxic epidermal necrolysis in association with selective COX-2 inhibitors. Drug Saf 2005; 28: 917-924 [PMID: 16180941 DOI: 10.2165/00002018-200528100-00008]
- Ghislain PD, Roujeau JC. Treatment of severe drug reactions: Stevens-Johnson syndrome, toxic epidermal necrolysis and hypersensitivity syndrome. Dermatol Online J 2002; 8: 5 [PMID: 12165215]
- Rodriguez G, Trent JT, Mirzabeigi M, Zaulyanov L, Bruce J, Vincek V. Toxic epidermal necrolysis in a mother and fetus. J Am Acad Dermatol 2006; 55: S96-S98 [PMID: 17052547 DOI:

- 10.1016/j.jaad.2005.09.021]
- Struck MF, Illert T, Liss Y, Bosbach ID, Reichelt B, Steen M. Toxic epidermal necrolysis in pregnancy: case report and review of the literature. J Burn Care Res 2010; 31: 816-821 [PMID: 20671561 DOI: 10.1097/BCR.0b013e3181eed441]
- Mockenhaupt M, Viboud C, Dunant A, Naldi L, Halevy S, Bouwes Bavinck JN, Sidoroff A, Schneck J, Roujeau JC, Flahault A. Stevens-Johnson syndrome and toxic epidermal necrolysis: assessment of medication risks with emphasis on recently marketed drugs. The EuroSCAR-study. J Invest Dermatol 2008; 128: 35-44 [PMID: 17805350 DOI: 10.1038/sj.jid.5701033]
- Harr T, French LE. Toxic epidermal necrolysis and Stevens-Johnson syndrome. Orphanet J Rare Dis 2010; 5: 39 [PMID: 21162721 DOI: 10.1186/1750-1172-5-39]
- Lear JT, English JS. Toxic epidermal necrolysis associated with indomethacin therapy. Postgrad Med J 1996; 72: 186-187 [PMID: 8731717 DOI: 10.1136/pgmj.72.845.186-a]
- Roujeau JC, Guillaume JC, Fabre JP, Penso D, Fléchet ML, Girre JP. Toxic epidermal necrolysis 10 (Lyell syndrome). Incidence and drug etiology in France, 1981-1985. Arch Dermatol 1990; 126: 37-42 [PMID: 2134982 DOI: 10.1001/archderm.126.1.37]
- Roujeau JC, Kelly JP, Naldi L, Rzany B, Stern RS, Anderson T, Auquier A, Bastuji-Garin S, Correia O, Locati F. Medication use and the risk of Stevens-Johnson syndrome or toxic epidermal necrolysis. N Engl J Med 1995; 333: 1600-1607 [PMID: 7477195 DOI: 10.1056/NEJM199512143332404]
- Shiba M, Kido K, Umezawa K, Higaki H, Matsumoto S, Taguchi A, Hayashi T, Higaki Y, Sasamori Y, Shinozuka N, Fuse Y, Kikuchi A, Ayabe T. Erythematous and bullous rash strongly indicating toxic epidermal necrolysis associated with the use of intravenous ritodrine hydrochloride. J Obstet Gynaecol Res 2010; **36**: 676-680 [PMID: 20598056 DOI: 10.1111/j.1447-0756.2010.01173.x]
- Royal College of Obstetricians and Gynecologists. Tocolysis for women in preterm labour, Greentop Guideline No. 1b, London, RCOG [EB/OL]. [cited 10 August 2021]. Available from: https://www.rcog.org.uk/
- Harr T, French LE. Stevens-Johnson syndrome and toxic epidermal necrolysis. Chem Immunol Allergy 2012; 97: 149-166 [PMID: 22613860 DOI: 10.1159/000335627]
- 15 Gyetvai K, Hannah ME, Hodnett ED, Ohlsson A. Tocolytics for preterm labor: a systematic review. Obstet Gynecol 1999; 94: 869-877 [PMID: 10546776 DOI: 10.1016/s0029-7844(99)00329-4]
- Hammers AL, Sanchez-Ramos L, Kaunitz AM. Antenatal exposure to indomethacin increases the risk of severe intraventricular hemorrhage, necrotizing enterocolitis, and periventricular leukomalacia: a systematic review with metaanalysis. Am J Obstet Gynecol 2015; 212: 505.e1-505.13 [PMID: 25448524 DOI: 10.1016/j.ajog.2014.10.1091]
- Yaju Y, Nakayama T. Effectiveness and safety of ritodrine hydrochloride for the treatment of preterm 17 labour: a systematic review. Pharmacoepidemiol Drug Saf 2006; 15: 813-822 [PMID: 16981213 DOI: 10.1002/pds.1317]
- Valenzuela GJ, Sanchez-Ramos L, Romero R, Silver HM, Koltun WD, Millar L, Hobbins J, Rayburn W, Shangold G, Wang J, Smith J, Creasy GW. Maintenance treatment of preterm labor with the oxytocin antagonist atosiban. The Atosiban PTL-098 Study Group. Am J Obstet Gynecol 2000; 182: 1184-1190 [PMID: 10819856 DOI: 10.1067/mob.2000.105816]
- Abou El Seoud Ismail Madkour W, Mohamed Salaheldin Abdelhamid A. Is combination therapy of atosiban and nifedipine more effective in preterm labor than each drug alone? Curr Womens Health Rev 2013; 9: 209-214 [DOI: 10.2174/15734048113099990003]



Published by Baishideng Publishing Group Inc

7041 Koll Center Parkway, Suite 160, Pleasanton, CA 94566, USA

Telephone: +1-925-3991568

E-mail: bpgoffice@wjgnet.com

Help Desk: https://www.f6publishing.com/helpdesk

https://www.wjgnet.com

