

World Journal of *Hepatology*

World J Hepatol 2023 December 27; 15(12): 1253-1343



EDITORIAL

- 1253 From metabolic dysfunction-associated fatty liver disease to metabolic dysfunction-associated steatotic liver disease: Controversy and consensus
Chen L

REVIEW

- 1258 Multifunctional roles of inflammation and its causative factors in primary liver cancer: A literature review
Chen HJ, Huang TX, Jiang YX, Chen X, Wang AF
- 1272 Cell-type specific role of autophagy in the liver and its implications in non-alcoholic fatty liver disease
Raza S, Rajak S, Singh R, Zhou J, Sinha RA, Goel A

MINIREVIEWS

- 1284 Any role for transarterial radioembolization in unresectable intrahepatic cholangiocarcinoma in the era of advanced systemic therapies?
Elvevi A, Laffusa A, Elisei F, Morzenti S, Guerra L, Rovere A, Invernizzi P, Massironi S

ORIGINAL ARTICLE

Clinical and Translational Research

- 1294 Study of liver cirrhosis over twenty consecutive years in adults in Southern China
Wang X, Luo JN, Wu XY, Zhang QX, Wu B

Retrospective Study

- 1307 Peri-operative score for elderly patients with resectable hepatocellular carcinoma
Conticchio M, Inchingolo R, Delvecchio A, Ratti F, Gelli M, Anelli MF, Laurent A, Vitali GC, Magistri P, Assirati G, Felli E, Wakabayashi T, Pessaux P, Piardi T, di Benedetto F, de'Angelis N, Briceño J, Rampoldi A, Adam R, Cherqui D, Aldrighetti LA, Memeo R

Observational Study

- 1315 Serum omentin-1 is correlated with the severity of liver disease in patients with chronic hepatitis C
Peschel G, Weigand K, Grimm J, Müller M, Buechler C

Prospective Study

- 1325 High incidence of periodontitis in patients with ascitic decompensated cirrhosis
Pischke S, Ashouri MM, Peters U, Shiprov A, Schulze Zur Wiesch J, Sterneck M, Fischer F, Huebener P, Mader M, Fischer L, Fründt T, Aarabi G, Beikler T

CASE REPORT

- 1333** Drug induced autoimmune hepatitis: An unfortunate case of herbal toxicity from Skullcap supplement: A case report

Thakral N, Konjeti VR, Salama FW

- 1338** Hepatic pseudotumor associated with *Strongyloides* infection: A case report

Gialanella JP, Steidl T, Korpela K, Grandhi MS, Langan RC, Alexander HR, Hudacko RM, Ecker BL

ABOUT COVER

Editorial Board Member of *World Journal of Hepatology*, Yasuo Tanaka, MD, PhD, Chief Doctor, Department of Gastroenterology, National Center for Global Health and Medicine, Tokyo 162-8655, Japan.
ytanaka@hosp.ncgm.go.jp

AIMS AND SCOPE

The primary aim of *World Journal of Hepatology* (*WJH*, *World J Hepatol*) is to provide scholars and readers from various fields of hepatology with a platform to publish high-quality basic and clinical research articles and communicate their research findings online.

WJH mainly publishes articles reporting research results and findings obtained in the field of hepatology and covering a wide range of topics including chronic cholestatic liver diseases, cirrhosis and its complications, clinical alcoholic liver disease, drug induced liver disease autoimmune, fatty liver disease, genetic and pediatric liver diseases, hepatocellular carcinoma, hepatic stellate cells and fibrosis, liver immunology, liver regeneration, hepatic surgery, liver transplantation, biliary tract pathophysiology, non-invasive markers of liver fibrosis, viral hepatitis.

INDEXING/ABSTRACTING

The *WJH* is now abstracted and indexed in PubMed, PubMed Central, Emerging Sources Citation Index (ESCI), Scopus, Reference Citation Analysis, China Science and Technology Journal Database, and Superstar Journals Database. The 2023 Edition of Journal Citation Reports® cites the 2022 impact factor (IF) for *WJH* as 2.4.

RESPONSIBLE EDITORS FOR THIS ISSUE

Production Editor: Yi-Xuan Cai, Production Department Director: Xiang Li, Editorial Office Director: Xiang Li.

NAME OF JOURNAL

World Journal of Hepatology

ISSN

ISSN 1948-5182 (online)

LAUNCH DATE

October 31, 2009

FREQUENCY

Monthly

EDITORS-IN-CHIEF

Nikolaos Pyrsopoulos, Ke-Qin Hu, Koo Jeong Kang

EXECUTIVE ASSOCIATE EDITORS-IN-CHIEF

Shuang-Suo Dang

EDITORIAL BOARD MEMBERS

<https://www.wjnet.com/1948-5182/editorialboard.htm>

PUBLICATION DATE

December 27, 2023

COPYRIGHT

© 2023 Baishideng Publishing Group Inc

PUBLISHING PARTNER

Department of Infectious Diseases, the Second Affiliated Hospital of Xi'an Jiaotong University

INSTRUCTIONS TO AUTHORS

<https://www.wjnet.com/bpg/gerinfo/204>

GUIDELINES FOR ETHICS DOCUMENTS

<https://www.wjnet.com/bpg/GerInfo/287>

GUIDELINES FOR NON-NATIVE SPEAKERS OF ENGLISH

<https://www.wjnet.com/bpg/gerinfo/240>

PUBLICATION ETHICS

<https://www.wjnet.com/bpg/GerInfo/288>

PUBLICATION MISCONDUCT

<https://www.wjnet.com/bpg/gerinfo/208>

POLICY OF CO-AUTHORS

<WebSite><https://www.wjnet.com/bpg/GerInfo/310/</WebSite>>

ARTICLE PROCESSING CHARGE

<https://www.wjnet.com/bpg/gerinfo/240>

STEPS FOR SUBMITTING MANUSCRIPTS

<https://www.wjnet.com/bpg/GerInfo/239>

ONLINE SUBMISSION

<https://www.f6publishing.com>

PUBLISHING PARTNER'S OFFICIAL WEBSITE

http://2yuan.xjtu.edu.cn/Html/Departments/Main/Index_21148.html



Drug induced autoimmune hepatitis: An unfortunate case of herbal toxicity from Skullcap supplement: A case report

Nimish Thakral, Venkata Rajesh Konjeti, Fady William Salama

Specialty type: Gastroenterology and hepatology

Provenance and peer review: Unsolicited article; Externally peer reviewed.

Peer-review model: Single blind

Peer-review report's scientific quality classification

Grade A (Excellent): 0
Grade B (Very good): B
Grade C (Good): C
Grade D (Fair): 0
Grade E (Poor): 0

P-Reviewer: Esakkimuthu DS, India; Skrypnik I, Ukraine

Received: July 16, 2023

Peer-review started: July 16, 2023

First decision: August 14, 2023

Revised: September 14, 2023

Accepted: November 24, 2023

Article in press: November 24, 2023

Published online: December 27, 2023



Nimish Thakral, Venkata Rajesh Konjeti, Fady William Salama, Department of Digestive Diseases and Nutrition, University of Kentucky, Lexington, KY 40536, United States

Corresponding author: Nimish Thakral, MBBS, MD, Assistant Professor, Department of Digestive Diseases and Nutrition, University of Kentucky, 800 Rose St., Lexington, KY 40536, United States. thakral.nimish@uky.edu

Abstract

BACKGROUND

The surge in traditional herbal dietary supplement (HDS) popularity has led to increased drug-induced liver injuries (DILI). Despite lacking evidence of efficacy and being prohibited from making medical claims, their acceptance has risen over sevenfold in the last two decades, with roughly 25% of United States (US) adults using these supplements monthly. An estimated 23000 emergency room visits annually in the US are linked to HDS side effects. NIH-funded research suggests HDS contribute to 7-20% of DILI cases, with similar trends in Europe—Spain reporting 2% and Iceland up to 16%. Patients with acute liver failure from HDS undergo liver transplantation more frequently than those from prescription medicines. Here we describe a case of drug-induced autoimmune hepatitis due to Skullcap supplements, this association appears to be the first documented instance in literature.

CASE SUMMARY

A middle-aged Caucasian woman, previously healthy, presented with sudden jaundice. Four months earlier, her liver enzymes were normal. She mentioned recent use of Skullcap mushroom supplements. Tests for chronic liver disease were negative. The first liver biopsy indicated severe resolving drug-induced liver injury. Despite treatment, she was readmitted due to worsening jaundice. Follow-up tests raised concerns about autoimmune hepatitis. A subsequent biopsy confirmed this diagnosis. The patient responded as expected to stopping the medication with improvement in liver enzymes.

CONCLUSION

This scenario highlights an uncommon instance of DILI caused by Skullcap supplements. It's crucial for hepatologists to recognize this connection due to the increasing prevalence of herbal supplements.

Key Words: Drug induced liver injury; drug induced autoimmune hepatitis; herbal

supplement; Skullcap; Case report

©The Author(s) 2023. Published by Baishideng Publishing Group Inc. All rights reserved.

Core Tip: This case report highlights a rare presentation of drug induced liver injury from Skullcap supplement usage. While Chinese Skullcap (*Scutellaria baicalensis*) has been associated with a mixed hepatocellular and cholestatic picture of drug-induced liver injuries, the association of North American Skullcap is not as robust. Here we present a case of drug induced autoimmune hepatitis from North American Skullcap supplement use. Hepatologists must be aware of this association of rare histopathological presentation.

Citation: Thakral N, Konjeti VR, Salama FW. Drug induced autoimmune hepatitis: An unfortunate case of herbal toxicity from Skullcap supplement: A case report. *World J Hepatol* 2023; 15(12): 1333-1337

URL: <https://www.wjgnet.com/1948-5182/full/v15/i12/1333.htm>

DOI: <https://dx.doi.org/10.4254/wjh.v15.i12.1333>

INTRODUCTION

The rise in popularity of traditional herbal dietary supplements (HDS) has caused an increase in incidence of drug induced liver injury (DILI). Herbs and botanicals along with their extracts and metabolites fall under the umbrella term “dietary supplements” in the United States[1]. Even though these agents generally lack proof of efficacy and that their manufacturers are not permitted to make medical claims, their acceptance in the society has increased over 7-fold in the last two decades[2]. Approximately, 50% of the adult population in the United States admits to having used a “dietary supplement” in the last month[3]. It is estimated that there are 23000 emergency room visits in the United States each year are secondary to the side effects of HDS[4]. The true incidence of liver injury secondary in the United States to HDS is difficult to estimate. The NIH funded Drug Induced Liver Injury Network estimates that approximately 7%-20% all cases of DILI are secondary to HDS[5]. Which is akin to the data from Europe, with Spain reporting 2% of all DILI cases as secondary to HDS and Iceland reporting the rate as high as 16%[6,7]. In addition, patients presenting with acute liver failure secondary to HDS have been found to undergo liver transplantation more frequently than those with DILI from prescription medicines, (56.1 *vs* 31.9%, $P < 0.005$)[8]. As such, awareness about the side effects of these medications and a comprehensive understanding of their outcomes is paramount. Here we describe a case of drug induced autoimmune hepatitis (DIAIH) resulting from Skullcap supplements. To our understanding, this is the first such association described in literature

CASE PRESENTATION

Chief complaints

New onset Jaundice.

History of present illness

A 62-year-old Caucasian female, with Sjogren’s disease presented with generalized fatigue, arthralgias, pruritus and new onset jaundice. She denied any prior history of liver disease, alcohol intake, intravenous or intranasal drug use, blood transfusions or needlestick injuries. She did however endorse taking Skullcap supplements over for 1-2 months due to long standing history of anxiety and insomnia.

History of past illness

Sjogren’s syndrome; Anxiety; Insomnia.

Personal and family history

Nonsmoker, No alcohol or illicit Drug use. No gastrointestinal (GI) related malignancy or Liver disease in the family.

Physical examination

General: Age appropriate female in no distress. HEENT: Atraumatic, normocephalic; scleral icterus present, moist mucous membranes. Cyclic vomiting syndrome: S1,S2+ RRR. Lungs: Symmetric chest rise seen. Abdomen: Soft, non-distended, non-tender, baroreceptor sensitivity present, no palpable hepatomegaly appreciated. Extremities: No edema or clubbing. Skin: Jaundiced. Neuro: Alert, Awake, oriented $\times 3$. No gross neurological deficits appreciated.

Laboratory examinations

The initial laboratory results on presentation that were pertinent: International normalized ratio (INR) 2.4, Alkaline Phosphatase (Alk Phos) 164 IU/L, aspartate transaminase (AST) 1091 IU/L, alanine transaminase (ALT) 980 IU/L, total bilirubin (T bili) 9.5 mg/dL. The R factor on initial calculation was 20.5, indicative of a primary hepatocellular injury pattern. Immunoglobulin G was elevated at 2573 mg/dL. Testing for Viral Hepatitis including - Hepatitis A, B, and C, cytomegalovirus, Epstein-Barr virus, and herpes simplex virus were all negative including serology and quantitative testing. ANA was positive given her history of Sjogren's disease. Her baseline AST, ALT, Alk phos and bilirubin were within normal range 4 months before presentation.

Imaging examinations

Magnetic resonance cholangiopancreatography done at admission did not show any signs obstruction or primary hepatic pathology.

Case Summary

Given her prior history of autoimmune disease and new onset hypergammaglobulinemia in the context of suspected DILI, a liver biopsy was pursued. Her initial liver biopsy revealed resolving centrilobular necrosis with predominant eosinophilic inflammation. Over the next 72 h, the liver enzymes showed a strong downward trend. As such, the patient was discharged with outpatient follow-up. However, the patient was re-admitted a month later with worsening jaundice, acute kidney injury, and new onset ascites concerning for subacute liver failure. Her LFTs were Alk Phos 619 IU/L, AST 1222 IU/L, ALT 540 IU/L, and T bili 6.6 mg/dL. Infectious workup was unremarkable. In the next few days, the transaminases showed a downtrend. However, the T bili continued to rise, reaching its peak at 11.8 gm/dl. Paracentesis showed a serum ascites albumin gradient of 1.4 which was consistent with portal hypertension. A repeat liver biopsy was pursued which revealed extensive plasma cells consistent with new onset autoimmune hepatitis resulting from previous DILI (Figure 1). Unfortunately, the patient's course was complicated by the development of spontaneous bacterial peritonitis, GI bleed and acute tubular necrosis necessitating dialysis. As such, she was never challenged with steroids. Due to her worsening status, she was listed for a simultaneous liver kidney transplantation. However, the patient finally did improve following a long and protracted course with resolution of jaundice but remained on hemodialysis.

FINAL DIAGNOSIS

DILI causing autoimmune Hepatitis.

TREATMENT

Cessation of culprit drug.

OUTCOME AND FOLLOW-UP

Resolution of Jaundice.

DISCUSSION

The last three decades have heralded an increased use of herbal medicinal products with up to 25% of the adult American population admitting to their use at some point[9]. These products are not regulated by the Food and Drug Administration and their side effect profile remains largely unknown. Skullcap is a plant native to North America (*Scutellaria lateriflora*), which has been used for centuries to treat anxiety, digestive disorders, and menstrual disorders. Skullcap extracts contain large quantities of flavonoids like scutellarin and baicalin which account for its sedative and antispasmodic activities[10]. However, Skullcap has been associated with a mixed hepatocellular and cholestatic pattern of liver injury. Additionally, majority of cases of DILI from Skullcap are attributed to Chinese Skullcap (*Scutellaria baicalensis*), while the association of North American Skullcap with DILI is not as robust[11]. In our case, as is evident from the biopsy and the corresponding serology, the patient did have DIAIH.

Castiella *et al*[12] have postulated a 5-fold classification for drug induced autoimmune liver disease. Type 1, autoimmune hepatitis (AIH) with DILI: Reactivation of pre-existing AIH after the introduction of a new drug. Type 2, Drug induced Autoimmune Hepatitis (DIAIH): New onset AIH resulting from DILI. This results from an immune mediated reaction in a genetically primed individual, resulting in the necessitation of immunosuppressive treatment. Type 3, Immune Mediated DILI (IMDILI): acute or chronic liver injury that resolves upon cessation of the drug. DILI is often accompanied by a myriad of other features including fever, eosinophilia, lymphadenopathy, and rash. Individuals usually respond well to treatment and achieve sustained remission without relapse. Type 4, mixed autoimmune type: Mixed features of DI-AIH and IM-DILI. Individuals exhibit a full response to treatment, but assessing relapse is hindered



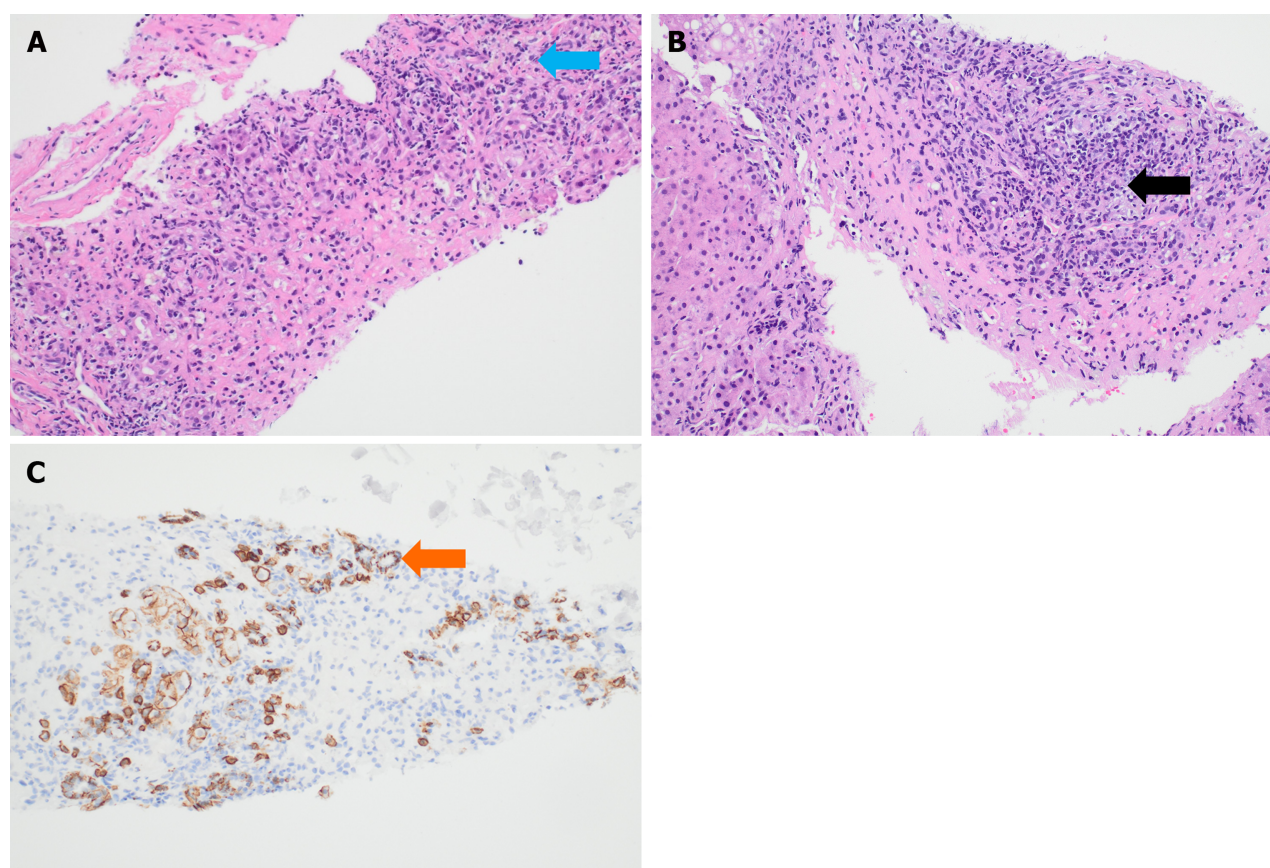

DOI: 10.4254/wjh.v15.i12.1333 Copyright ©The Author(s) 2023.

Figure 1 Histopathology. A: Initial biopsy showing confluent centrilobular necrosis with interspersed eosinophils (blue arrow); B: Resolving centrilobular necrosis with plasma cells (black arrow); C: Immunohistochemical staining of plasma cells with CD 138 (orange arrow).

for non-hepatological reasons. Lastly, type 5 encompasses individuals with DILI and positive autoimmune antibodies. The significance of these antibodies remains uncertain.

CONCLUSION

This case outlines a rare presentation of DILI from Skullcap supplements. Hepatologists must be aware of this association as the popularity of herbal supplements continues to rise.

FOOTNOTES

Author contributions: Thakral N, Konjeti VR, and Salama F were involved in patient care and drafting of the manuscript.

Informed consent statement: Our institution does not require separate consent for case reports.

Conflict-of-interest statement: There are no conflicts of interest associated with our report.

CARE Checklist (2016) statement: The authors have read the CARE Checklist (2016), and the manuscript was prepared and revised according to the CARE Checklist (2016).

Open-Access: This article is an open-access article that was selected by an in-house editor and fully peer-reviewed by external reviewers. It is distributed in accordance with the Creative Commons Attribution Noncommercial (CC BY-NC 4.0) license, which permits others to distribute, remix, adapt, build upon this work non-commercially, and license their derivative works on different terms, provided the original work is properly cited and the use is non-commercial. See: <https://creativecommons.org/licenses/by-nc/4.0/>

Country/Territory of origin: United States

ORCID number: Nimish Thakral 0000-0002-4968-4066.

Corresponding Author's Membership in Professional Societies: American Association for the Study of Liver Diseases; American College of Gastroenterology.

S-Editor: Liu JH

L-Editor: A

P-Editor: Cai YX

REFERENCES

- 1 **US Food and Drug Administration.** Dietary supplement health and education act of 1994. December. 1995; 1
- 2 **Commission on Dietary Supplement Labels.** Report of the Commission on Dietary Supplement Labels. Published online 1997
- 3 **Bailey RL,** Gahche JJ, Lentino CV, Dwyer JT, Engel JS, Thomas PR, Betz JM, Sempos CT, Picciano MF. Dietary supplement use in the United States, 2003-2006. *J Nutr* 2011; **141**: 261-266 [PMID: [21178089](#) DOI: [10.3945/jn.110.133025](#)]
- 4 **Geller AI,** Shehab N, Weidle NJ, Lovegrove MC, Wolpert BJ, Timbo BB, Mozersky RP, Budnitz DS. Emergency Department Visits for Adverse Events Related to Dietary Supplements. *N Engl J Med* 2015; **373**: 1531-1540 [PMID: [26465986](#) DOI: [10.1056/NEJMsa1504267](#)]
- 5 **Navarro VJ,** Barnhart H, Bonkovsky HL, Davern T, Fontana RJ, Grant L, Reddy KR, Seeff LB, Serrano J, Sherker AH, Stolz A, Talwalkar J, Vega M, Vuppalanchi R. Liver injury from herbals and dietary supplements in the U.S. Drug-Induced Liver Injury Network. *Hepatology* 2014; **60**: 1399-1408 [PMID: [25043597](#) DOI: [10.1002/hep.27317](#)]
- 6 **Andrade RJ,** Lucena MI, Fernández MC, Pelaez G, Pachkoria K, García-Ruiz E, García-Muñoz B, González-Grande R, Pizarro A, Durán JA, Jiménez M, Rodrigo L, Romero-Gomez M, Navarro JM, Planas R, Costa J, Borrás A, Soler A, Salmerón J, Martín-Vivaldi R; Spanish Group for the Study of Drug-Induced Liver Disease. Drug-induced liver injury: an analysis of 461 incidences submitted to the Spanish registry over a 10-year period. *Gastroenterology* 2005; **129**: 512-521 [PMID: [16083708](#) DOI: [10.1016/j.gastro.2005.05.006](#)]
- 7 **Björnsson ES,** Bergmann OM, Björnsson HK, Kvaran RB, Olafsson S. Incidence, presentation, and outcomes in patients with drug-induced liver injury in the general population of Iceland. *Gastroenterology* 2013; **144**: 1419-1425, 1425.e1 [PMID: [23419359](#) DOI: [10.1053/j.gastro.2013.02.006](#)]
- 8 **Hillman L,** Gottfried M, Whitsett M, Rakela J, Schilsky M, Lee WM, Ganger D. Clinical Features and Outcomes of Complementary and Alternative Medicine Induced Acute Liver Failure and Injury. *Am J Gastroenterol* 2016; **111**: 958-965 [PMID: [27045922](#) DOI: [10.1038/ajg.2016.114](#)]
- 9 **Strader DB,** Navarro VJ, Seeff LB. Chapter 26 - Hepatotoxicity of Herbal Preparations. In: Boyer TD, Manns MP, Sanyal AJ, eds. Zakim and Boyer's Hepatology (Sixth Edition). W.B. Saunders; 2012: 462-475 [DOI: [10.1016/B978-1-4377-0881-3.00026-7](#)]
- 10 Scutellaria - an overview | ScienceDirect Topics. Accessed July 10, 2023. Available from: <https://www.sciencedirect.com/topics/pharmacology-toxicology-and-pharmaceutical-science/scutellaria>
- 11 **Linnebur SA,** Rapacchietta OC, Vejar M. Hepatotoxicity associated with chinese skullcap contained in Move Free Advanced dietary supplement: two case reports and review of the literature. *Pharmacotherapy* 2010; **30**: 750, 258e-262e [PMID: [20586134](#) DOI: [10.1592/phco.30.7.750](#)]
- 12 **Castiella A,** Zapata E, Lucena MI, Andrade RJ. Drug-induced autoimmune liver disease: A diagnostic dilemma of an increasingly reported disease. *World J Hepatol* 2014; **6**: 160-168 [PMID: [24799984](#) DOI: [10.4254/wjh.v6.i4.160](#)]



Published by **Baishideng Publishing Group Inc**
7041 Koll Center Parkway, Suite 160, Pleasanton, CA 94566, USA

Telephone: +1-925-3991568

E-mail: bpgoffice@wjgnet.com

Help Desk: <https://www.f6publishing.com/helpdesk>

<https://www.wjgnet.com>

