

Name of Journal: *World Journal of Clinical Cases*

Manuscript NO: 51312

Manuscript Type: CASE REPORT

Combining surgery with ¹²⁵I brachytherapy for recurrent mediastinal dedifferentiated liposarcoma: A case report and review of literature

Chen HG *et al.* A case of mediastinal dedifferentiated liposarcoma

Abstract

BACKGROUND

Dedifferentiated liposarcoma in the mediastinum is an extremely rare

Match Overview



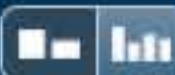

1	Crossref 36 words Jian-Ming Yang, Wei-Hao Zhang, Dan-Dan Yang, Hao Jiang, ... ei Yu, Feng Gao. "Giant low-grade appendiceal mucinous neo	1%
2	Internet 29 words crawled on 13-Mar-2019 journals.sagepub.com	1%
3	Internet 14 words crawled on 06-Feb-2020 www.wjgnet.com	<1%
4	Crossref 13 words Ryuta Fukai. "A dedifferentiated liposarcoma of the anterior r ... ediastinum", International Journal of Clinical Oncology, 04/200	<1%



国内版

国际版

Combining surgery with 125I brachytherapy for recurrent mec



Sign in



ALL

IMAGES

VIDEOS

关闭取词

Add Bing Firefox extension >

6,140 Results

Any time ▾

[PDF] a s t r o Dige Journal of Gastrointestinal & sti f o a ...

<https://www.omicsonline.org/open-access-pdfs/longterm-recurrent-liposarcoma-of-the...>

soft tissue, bone, and brain [4]. We herein **report** an unusual **case** of a **recurrent mediastinal liposarcoma** with distant metastasis to the stomach. **Case Report** A 55-year-old male was admitted to our hospital with first presentation of tarry stool, epigastralgia, anorexia, and loss of ...

Radiation Therapy for Soft-Tissue Sarcomas: A Primer for ...

<https://pubs.rsna.org/doi/full/10.1148/rg.2016150083>

Feb 12, 2016 · Coned-down plain radiograph of the abdomen in a **75-year-old man** with right **psoas dedifferentiated liposarcoma**, after **resection** and placement of **iodine 125 brachytherapy seeds**, demonstrates the seeds at evenly spaced intervals in the **resection** site (arrow).

Cited by: 1 **Author:** Jeremy R. Wortman, Sree Harsha Tiruma...

Publish Year: 2016

Retroperitoneal soft tissue sarcoma - Mendenhall - 2005 ...

<https://onlinelibrary.wiley.com/doi/full/10.1002/cncr.21264>

Retroperitoneal soft tissue sarcoma (RPS) is an uncommon neoplasm that usually is advanced locally when diagnosed. Stoeckle et al. 1 from the French Cancer Center Federation Sarcoma Group observed that 165 of 1382 patients (12%) with soft tissue sarcomas had tumors arising in the retroperitoneum. The median age for patients who present with RPS is in the sixth decade of life with a wide range ...

Cited by: 199 **Author:** William M. Mendenhall, William M. Mend...

Publish Year: 2005

(PDF) Huge Myxoid Liposarcoma of the Esophagus: A Case ...



国内版

国际版



Chat with Bing



Combining surgery with 125I brachytherapy for recurrent med



Sign in



ALL

IMAGES

VIDEOS

关闭取词

Add Bing Firefox extension >

5,970 Results

Any time ▾

(PDF) Huge Myxoid Liposarcoma of the Esophagus: A Case ...

https://www.researchgate.net/publication/51152031_Huge_Myxoid_Liposarcoma_of_the...

We report a case of giant pedunculated **liposarcoma** of the esophagus in a 62-year-old male who underwent cervical excision of this large tumor, and made a full recovery.

Retroperitoneal soft tissue sarcoma - Mendenhall - 2005 ...

<https://onlinelibrary.wiley.com/doi/full/10.1002/cncr.21264>

Retroperitoneal soft tissue sarcoma (RPS) is an uncommon neoplasm that usually is advanced locally when diagnosed. Stoeckle et al. 1 from the French Cancer Center Federation Sarcoma Group observed that 165 of 1382 patients (12%) with soft tissue sarcomas had tumors arising in the retroperitoneum. The median age for patients who present with RPS is in the sixth decade of life with a wide range ...

Cited by: 199

Author: William M. Mendenhall, William M. Mend...

Publish Year: 2005

[PDF] a s t r o Dige Journal of Gastrointestinal & sti f o a ...

<https://www.omicsonline.org/open-access-pdfs/longterm-recurrent-liposarcoma-of-the...>

soft tissue, bone, and brain [4]. We herein report an unusual case of a recurrent mediastinal **liposarcoma** with distant metastasis to the stomach. **Case Report** A 55-year-old male was admitted to