Supplementary material

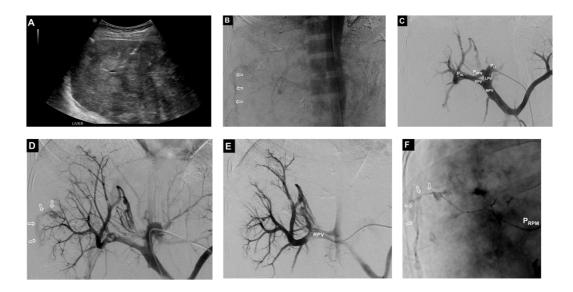

Supplementary Figure 1 Ultrasound-guided liver biopsy, aortography, and digital subtraction portography of an 80-year-old woman who developed a hypovolemic shock after a liver biopsy. A: Ultrasound-guided liver biopsy. The patient's vital signs did not improve after transarterial embolization was performed in hepatic artery territory; B: Extravasation from portal vein (open arrows) is suspected on aortography; C: Digital subtraction portography of the main portal vein (MPV) revealing that the right paramedian portal pedicle (P_{RPM}) shared a trunk with the left lateral portal vein (P_{LL}) and that the right lateral portal pedicle (PRL) independently originated from the MPV; D: Contrast extravasation (open arrows) was found during digital subtraction portography of the MPV; E: However, following superselection into the right portal vein, which was once considered the only portal venous branch that can supply the right hepatic lobe, no extravasation was observed; F: Bleeding point was finally located after the angiocatheter was placed in a branch that originated from the right paramedian portal pedicle, which shared a common trunk with the left lateral portal vein. The bleeding point was then embolized with *n*-butyl cyanoacrylate.

Permission for the Figures 3 and 4:

Is right-sided ligamentum teres hepatis always accompanied by left-sided gallbladder? Case reports and literature review

Author:

Hsuan-Yin Lin et al.

Publication:

Insights into Imaging

Publisher:

Springer Nature

Date:

Nov 19, 2018

Copyright © 2018, *The Author(s)*

_Creative Commons:

This is an open access article distributed under the terms of the <u>Creative</u> <u>Commons CC BY</u> license, which permits unrestricted use, distribution, and reproduction in any medium, provided the original work is properly cited.__

You are not required to obtain permission to reuse this article.

See details in this link:

 $\underline{https://s100.copyright.com/AppDispatchServlet?title=Is\%20right-100.copyright.com/AppDispatchServlet?title=Is\%20right-100.copyright.com/AppDispatchServlet?title=Is\%20right-100.copyright.com/AppDispatchServlet?title=Is\%20right-100.copyright.com/AppDispatchServlet?title=Is\%20right-100.copyright.com/AppDispatchServlet?title=Is\%20right-100.copyright.com/AppDispatchServlet?title=Is\%20right-100.copyright.com/AppDispatchServlet?title=Is\%20right-100.copyright.com/AppDispatchServlet?title=Is\%20right-100.copyright.com/AppDispatchServlet?title=Is\%20right-100.copyright.com/AppDispatchServlet?title=Is\%20right-100.copyright.com/AppDispatchServlet?title=Is\%20right-100.copyright.copyright.copyright-100.cop$

sided%20ligamentum%20teres%20hepatis%20always%20accompanied%20by %20left-

sided % 20 gall bladder % 3 F % 20 Case % 20 reports % 20 and % 20 literature % 20 review

&author=Hsuan-Yin%20Lin%20et%20al&contentID=10.1007%2Fs13244-018-

0671-9©right=The%20Author%28s%29&publication=1869-

4101&publicationDate=2018-11-

19&publisherName=SpringerNature&orderBeanReset=true&oa=CC%20BY