# World Journal of *Gastrointestinal Surgery*

*World J Gastrointest Surg* 2024 January 27; 16(1): 1-259



## Contents

Monthly Volume 16 Number 1 January 27, 2024

## EDITORIAL

- 1 Novel prognostic factors after radical resection of hepatocellular carcinoma: Updating an old issue  
*Bencini L*
- 6 Prospects in the application of ultrasensitive chromosomal aneuploidy detection in precancerous lesions of gastric cancer  
*Qian ST, Xie FF, Zhao HY, Liu QS, Cai DL*

## MINIREVIEWS

- 13 Prognostic value of ultrasound in early arterial complications post liver transplant  
*Zhao NB, Chen Y, Xia R, Tang JB, Zhao D*

## ORIGINAL ARTICLE

## Case Control Study

- 21 Added value of ratio of cross diameters of the appendix in ultrasound diagnosis of acute appendicitis  
*Gu FW, Wu SZ*

## Retrospective Cohort Study

- 29 Oncological features and prognosis of colorectal cancer in human immunodeficiency virus-positive patients: A retrospective study  
*Yang FY, He F, Chen DF, Tang CL, Woraikat S, Li Y, Qian K*

## Retrospective Study

- 40 Laparoscopic *vs* open surgery for gastric cancer: Assessing time, recovery, complications, and markers  
*Lu YY, Li YX, He M, Wang YL*
- 49 Single-incision laparoscopic transabdominal preperitoneal repair in the treatment of adult female patients with inguinal hernia  
*Zhu XJ, Jiao JY, Xue HM, Chen P, Qin CF, Wang P*
- 59 Computerized tomography-guided therapeutic percutaneous puncture catheter drainage-combined with somatostatin for severe acute pancreatitis: An analysis of efficacy and safety  
*Zheng XL, Li WL, Lin YP, Huang TL*
- 67 Impact of open hepatectomy on postoperative bile leakage in patients with biliary tract cancer  
*Wu G, Li WY, Gong YX, Lin F, Sun C*
- 76 Clinical observation of gastrointestinal function recovery in patients after hepatobiliary surgery  
*Zeng HJ, Liu JJ, Yang YC*

- 85** Predictive value of machine learning models for lymph node metastasis in gastric cancer: A two-center study  
*Lu T, Lu M, Wu D, Ding YY, Liu HN, Li TT, Song DQ*
- 95** Post-operative morbidity after neoadjuvant chemotherapy and resection for gallbladder cancer: A national surgical quality improvement program analysis  
*Kim M, Stroeve S, Aploks K, Ostapenko A, Dong XD, Seshadri R*
- 103** Risk factors for recurrence of common bile duct stones after surgical treatment and effect of ursodeoxycholic acid intervention  
*Yuan WH, Zhang Z, Pan Q, Mao BN, Yuan T*
- 113** Clinical efficacy of modified Kamikawa anastomosis in patients with laparoscopic proximal gastrectomy  
*Wu CY, Lin JA, Ye K*
- 124** Clinical effect of laparoscopic radical resection of colorectal cancer based on propensity score matching  
*Liu Y, Wang XX, Li YL, He WT, Li H, Chen H*
- 134** Different timing for abdominal paracentesis catheter placement and drainage in severe acute pancreatitis complicated by intra-abdominal fluid accumulation  
*Chen R, Chen HQ, Li RD, Lu HM*
- 143** Comparison of different preoperative objective nutritional indices for evaluating 30-d mortality and complications after liver transplantation  
*Li C, Chen HX, Lai YH*
- 155** Predictive value of NLR, Fib4, and APRI in the occurrence of liver failure after hepatectomy in patients with hepatocellular carcinoma  
*Kuang TZ, Xiao M, Liu YF*
- 166** Practical effect of different teaching modes in teaching gastrointestinal surgery nursing  
*Rong XJ, Ning Z*

**Observational Study**

- 173** Predictive factors and model validation of post-colon polyp surgery *Helicobacter pylori* infection  
*Zhang ZS*

**Randomized Controlled Trial**

- 186** Micro-power negative pressure wound technique reduces risk of incision infection following loop ileostomy closure  
*Xu DY, Bai BJ, Shan L, Wei HY, Lin DF, Wang Y, Wang D*
- 196** Paravertebral block's effect on analgesia and inflammation in advanced gastric cancer patients undergoing transarterial chemoembolization and microwave ablation  
*Xiong YF, Wei BZ, Wang YF, Li XF, Liu C*

**META-ANALYSIS**

- 205 Unraveling the efficacy network: A network meta-analysis of adjuvant external beam radiation therapy methods after hepatectomy  
*Yang GY, He ZW, Tang YC, Yuan F, Cao MB, Ren YP, Li YX, Su XR, Yao ZC, Deng MH*
- 215 Estimation of Physiologic Ability and Surgical Stress scoring system for predicting complications following abdominal surgery: A meta-analysis spanning 2004 to 2022  
*Pang TS, Cao LP*
- 228 Role of Oncostatin M in the prognosis of inflammatory bowel disease: A meta-analysis  
*Yang Y, Fu KZ, Pan G*

**CASE REPORT**

- 239 Endoscopic treatment of extreme esophageal stenosis complicated with esophagotracheal fistula: A case report  
*Fang JH, Li WM, He CH, Wu JL, Guo Y, Lai ZC, Li GD*
- 248 Intestinal tuberculosis with small bowel stricture and hemorrhage as the predominant manifestation: Three case reports  
*Huang G, Wu KK, Li XN, Kuai JH, Zhang AJ*

**LETTER TO THE EDITOR**

- 257 Sarcopenia in cirrhotic patients: Does frailty matter while waiting for a liver transplant?  
*Li XJ, He K*



**ABOUT COVER**

Editorial Board Member of *World Journal of Gastrointestinal Surgery*, Renato Pietroletti, PhD, Associate Professor, Professor, Department of Applied Clinical and Biotechnological Sciences, University of L'Aquila, L'Aquila 67100, AQ, Italy. [renato.pietroletti@univaq.it](mailto:renato.pietroletti@univaq.it)

**AIMS AND SCOPE**

The primary aim of *World Journal of Gastrointestinal Surgery* (WJGS, *World J Gastrointest Surg*) is to provide scholars and readers from various fields of gastrointestinal surgery with a platform to publish high-quality basic and clinical research articles and communicate their research findings online.

WJGS mainly publishes articles reporting research results and findings obtained in the field of gastrointestinal surgery and covering a wide range of topics including biliary tract surgical procedures, biliopancreatic diversion, colectomy, esophagectomy, esophagostomy, pancreas transplantation, and pancreatectomy, *etc.*

**INDEXING/ABSTRACTING**

The WJGS is now abstracted and indexed in Science Citation Index Expanded (SCIE, also known as SciSearch®), Current Contents/Clinical Medicine, Journal Citation Reports/Science Edition, PubMed, PubMed Central, Reference Citation Analysis, China Science and Technology Journal Database, and Superstar Journals Database. The 2023 Edition of Journal Citation Reports® cites the 2022 impact factor (IF) for WJGS as 2.0; IF without journal self cites: 1.9; 5-year IF: 2.2; Journal Citation Indicator: 0.52; Ranking: 113 among 212 journals in surgery; Quartile category: Q3; Ranking: 81 among 93 journals in gastroenterology and hepatology; and Quartile category: Q4.

**RESPONSIBLE EDITORS FOR THIS ISSUE**

Production Editor: Zi-Hang Xu, Production Department Director: Xiang Li, Editorial Office Director: Jia-Ru Fan.

**NAME OF JOURNAL**

*World Journal of Gastrointestinal Surgery*

**ISSN**

ISSN 1948-9366 (online)

**LAUNCH DATE**

November 30, 2009

**FREQUENCY**

Monthly

**EDITORS-IN-CHIEF**

Peter Schemmer

**POLICY OF CO-AUTHORS****EDITORIAL BOARD MEMBERS**

<https://www.wjgnet.com/1948-9366/editorialboard.htm>

**PUBLICATION DATE**

January 27, 2024

**COPYRIGHT**

© 2024 Baishideng Publishing Group Inc

**INSTRUCTIONS TO AUTHORS**

<https://www.wjgnet.com/bpg/gerinfo/204>

**GUIDELINES FOR ETHICS DOCUMENTS**

<https://www.wjgnet.com/bpg/GerInfo/287>

**GUIDELINES FOR NON-NATIVE SPEAKERS OF ENGLISH**

<https://www.wjgnet.com/bpg/gerinfo/240>

**PUBLICATION ETHICS**

<https://www.wjgnet.com/bpg/GerInfo/288>

**PUBLICATION MISCONDUCT**

<https://www.wjgnet.com/bpg/gerinfo/208>

<https://www.wjgnet.com/bpg/GerInfo/310>

**ARTICLE PROCESSING CHARGE**

<https://www.wjgnet.com/bpg/gerinfo/242>

**STEPS FOR SUBMITTING MANUSCRIPTS**

<https://www.wjgnet.com/bpg/GerInfo/239>

**ONLINE SUBMISSION**

<https://www.f6publishing.com>



## Prognostic value of ultrasound in early arterial complications post liver transplant

Ning-Bo Zhao, Yi Chen, Rui Xia, Jian-Bo Tang, Dong Zhao

**Specialty type:** Gastroenterology and hepatology

**Provenance and peer review:**

Unsolicited article; Externally peer reviewed.

**Peer-review model:** Single blind

**Peer-review report's scientific quality classification**

Grade A (Excellent): 0  
Grade B (Very good): B  
Grade C (Good): 0  
Grade D (Fair): 0  
Grade E (Poor): 0

**P-Reviewer:** Tovikkai C, Thailand

**Received:** November 21, 2023

**Peer-review started:** November 21, 2023

**First decision:** December 11, 2023

**Revised:** December 21, 2023

**Accepted:** January 8, 2024

**Article in press:** January 8, 2024

**Published online:** January 27, 2024



**Ning-Bo Zhao, Yi Chen,** Department of Ultrasound, National Clinical Research Centre for Infectious Disease, Shenzhen Third People's Hospital, The Second Affiliated Hospital of Southern University of Science and Technology, National Clinical Research Center for Infectious Disease, Shenzhen 518112, Guangdong Province, China

**Rui Xia,** Department of Thyroid and Hernia Surgery, The Second Affiliated Hospital, Guangzhou Medical University, Guangzhou 510000, Guangdong Province, China

**Jian-Bo Tang,** Department of Biomedical Engineering, Southern University of Science and Technology, Shenzhen 51800, Guangdong Province, China

**Dong Zhao,** Department of Liver Surgery and Organ Transplantation Center, Shenzhen Third People's Hospital, The Second Affiliated Hospital of Southern University of Science and Technology, National Clinical Research Center for Infectious Disease, Shenzhen 518112, Guangdong Province, China

**Corresponding author:** Dong Zhao, MD, Chief Doctor, Department of Liver Surgery and Organ Transplantation Center, Shenzhen Third People's Hospital, The Second Affiliated Hospital of Southern University of Science and Technology, National Clinical Research Center for Infectious Disease, No. 29 Bulan Road, Longgang District, Shenzhen 518112, Guangdong Province, China. [zdong1233@126.com](mailto:zdong1233@126.com)

### Abstract

Liver transplantation is the primary therapeutic intervention for end-stage liver disease. However, vascular complications, particularly those involving the hepatic artery, pose significant risks to patients. The clinical manifestations associated with early arterial complications following liver transplantation are often non-specific. Without timely intervention, these complications can result in graft failure or patient mortality. Therefore, early diagnosis and the formulation of an optimal treatment plan are imperative. Ultrasound examination remains the predominant imaging modality for detecting complications post liver transplantation. This article comprehensively reviews common causes and clinical presentations of early hepatic artery complications in the post-transplantation period and delineates abnormal sonographic findings for accurate diagnosis of these conditions. Overall, ultrasound offers the advantages of convenience, safety, effectiveness, and non-invasiveness. It enables real-time, dynamic, and precise evaluation, making it the preferred diagnostic method for post-liver transplantation assessments.

**Key Words:** Liver transplantation; Vascular complication; Arterial complication; Ultrasound

©The Author(s) 2024. Published by Baishideng Publishing Group Inc. All rights reserved.

**Core Tip:** The clinical manifestations associated with early arterial complications following liver transplantation are often nonspecific. Without timely intervention, these complications can result in graft failure or patient mortality. Early diagnosis and the formulation of an optimal treatment plan are imperative. Ultrasound examination remains the predominant imaging modality for detecting complications post liver transplantation. And ultrasound has the advantages of convenience, safety, effectiveness, and non-invasiveness, and enables real-time, dynamic, and accurate evaluation, making it the preferred diagnostic method for post-liver transplantation evaluation.

**Citation:** Zhao NB, Chen Y, Xia R, Tang JB, Zhao D. Prognostic value of ultrasound in early arterial complications post liver transplant. *World J Gastrointest Surg* 2024; 16(1): 13-20

**URL:** <https://www.wjgnet.com/1948-9366/full/v16/i1/13.htm>

**DOI:** <https://dx.doi.org/10.4240/wjgs.v16.i1.13>

## INTRODUCTION

Liver transplantation stands as the primary therapeutic approach for end-stage liver disease. Continuous advancements in surgical techniques and the application of novel immunosuppressive agents contribute to ongoing improvements in the success rate and overall survival in patients undergoing liver transplantation procedures. Despite these advancements, vascular complications, particularly those involving the hepatic artery, pose significant risks to patients. During the early stages following liver transplantation (within the first 30 d), proper hepatic artery function is crucial for hepatic arterial blood flow. During later stages, collateral circulation, including arteries such as the phrenic artery, right gastric artery, and gastroduodenal artery, becomes important for maintaining hepatic blood supply. It is now understood that the establishment of effective collateral circulation is pivotal for determining the prognosis of hepatic artery complications. The clinical manifestations of these complications are closely linked to factors such as timing, severity, and the specific type of onset. Insufficient hepatic arterial blood flow can lead to abnormal liver function, hepatic infarction, and the formation of hepatic abscesses. Additionally, since the hepatic artery is the sole blood supply to the biliary tract, hepatic artery-related ischemia may result in biliary stricture, obstruction, and the formation of bile ducts. Ultrasound examination remains the primary imaging modality for diagnosing complications post liver transplantation. This article comprehensively reviews common causes and clinical presentations of early hepatic artery complications in the post-transplantation period and outlines abnormal sonographic findings for accurately diagnosing these conditions.

## NORMAL HEPATIC ARTERY

During the intraoperative phase, an ultrasound examination is typically conducted to evaluate the hepatic artery anastomosis. The normal internal diameter of the hepatic artery typically ranges from 2 to 5 mm. Two strong echo points are typically identified near the anastomosis. To assess blood flow dynamics, peak systolic velocity, end-diastolic velocity, and resistance index are measured at the donor and recipient sides of the anastomosis following angle correction. Anastomotic stenosis presence and severity can be evaluated by comparing the velocity at the anastomotic site with that at the recipient side. Postoperatively, direct visualization of the anastomosis site through gray ultrasound scans is often challenging. The surgical approach has a significant impact on the proper hepatic artery's position, resulting in a lower overall success rate of continuous visualization. Color Doppler ultrasound is primarily employed to trace the artery's path, and spectral measurements are taken at the brightest position of the Color Doppler blood flow signal, primarily used to identify the presence of high-speed turbulence. Hepatic artery spectrum examination plays a crucial role, as a favorable arterial spectral waveform and appropriate hepatic artery flow velocity typically indicate a successful anastomosis, even in cases where the hepatic artery anastomosis cannot be directly visualized by ultrasound. The hepatic artery runs alongside the portal vein, often selected as a reference due to its larger inner diameter. A normal hepatic artery spectrum displays a regular pulsation pattern with a rapid rise in systole and a slow decline in diastole. Parameters for assessing hepatic artery resistance include a resistance index between 0.5 to 0.8 and an artery systolic acceleration of less than 80 ms. Instantaneous increases in the resistance index ( $RI > 0.8$ ) often occur within 2 d after surgery, followed by a subsequent return to normal hepatic arterial parameters. It has been established that the maximum blood flow velocity during systole in the hepatic artery should not exceed 200 cm/s[1].

## HEPATIC ARTERY THROMBOSIS

Hepatic artery thrombosis (HAT) represents a serious complication following liver transplantation, with an incidence rate ranging from 3% to 5%[2,3]. Early risk factors for HAT encompass ABO-blood type incompatibility, prolonged cold ischemia time for the donor's liver, acute rejection reaction, hepatic artery spasm, intimal dissection, perianastomotic hematoma compression, arterial torsion, undersized donor hepatic artery diameter, and mismatched anastomotic size[4, 5]. HAT leads to a reduction in blood supply to the liver, particularly in the early postoperative period, and can result in severe complications, with mortality rates reaching 20%-60%. Clinical presentations of HAT include severe hepatic pain, fever, ascites, abrupt elevation of serum aminotransferases, decreased bile flow, altered bile properties, prolonged prothrombin time, and sepsis. Rapid progression of HAT can lead to biliary complications, graft necrosis, and mortality. Therefore, early diagnosis and timely treatment of HAT are crucial[6].

HAT is characterized by the absence of color Doppler and spectral Doppler signals in the region of the hepatic artery's course. However, blood flow signals may still be detected in some HAT cases due to the development of hepatic arterial collateral circulation, which can occur as early as 2 wk postoperatively. Color Doppler ultrasound can detect blood flow signals in the hepatic artery after the formation of collateral circulation, showing tardus-parvus waveforms with specific features (RI < 0.5 and SAT > 80 ms). It is important to note that the inability to detect hepatic artery blood flow signals using Doppler ultrasound is not a definitive diagnostic criterion for hepatic artery occlusion. Studies indicate that the accuracy of using color Doppler in diagnosing HAT is only 64%, influenced by factors such as operator experience, equipment sensitivity, and the fine caliber of the hepatic artery, leading to a significant number of false-positive cases[7]. Contrast-enhanced ultrasound (CEUS) has significantly improved the visualization of hepatic vessels. In specific imaging modes, CEUS can present hepatic artery images similar to digital subtraction angiography (DSA) in the arterial phase after intravenous ultrasound contrast combined with low mechanical index, thereby enhancing the sensitivity and specificity of HAT diagnosis[8]. With a 100% diagnostic sensitivity for HAT, CEUS emerges as a highly reliable method for detecting this complication[9,10]. Therefore, when color Doppler does not clearly show the hepatic artery after liver transplantation, an immediate CEUS examination is warranted, allowing for accurate diagnosis while avoiding unnecessary invasive angiography[12] (Figure 1).

## HEPATIC ARTERY STENOSIS

Hepatic artery stenosis (HAS) is a relatively common vascular complication after liver transplantation, with a high incidence ranging from 5% to 11%[13]. While not as severe as HAT, significant HAS or progressive stenosis can lead to complications such as bile duct and liver ischemic necrosis and even liver failure. The gold standard for diagnosing HAS is hepatic artery angiography, and the degree of narrowing is classified as mild (< 50%), moderate (50% to 75%), or severe (> 75%). HAS often occurs at the anastomosis site, anastomotic acceptor segment, or donor segment. Various risk factors contribute to the development of HAS, including surgical technique, vascular endothelial damage, rejection, prolonged donor cold ischemia time, small donor artery size, and hypercoagulability. Clinical manifestations of HAS include elevated serum aminotransferase levels, increased bilirubin, liver abscess, ischemic cholangitis, bile duct stenosis, or necrosis. Severe HAS may even present with graft non-function[14].

Direct visualization of the HAS site by ultrasound is typically challenging, relying on the indirect diagnosis of intra-hepatic artery changes. A tardus-parvus waveform in the hepatic artery spectrum is indicative of HAS[15], with the mechanism being the significant narrowing of the proximal artery leading to a drop in perfusion pressure in the distal segment. The specificity of the tardus-parvus waveform for diagnosing HAS is approximately 81.9%[16]. However, it should be borne in mind that a tardus-parvus waveform does not necessarily confirm the presence of HAS, as it can be observed in various conditions such as severe aortic atherosclerosis, arteriovenous fistulas, artery-bile duct fistulas, extensive collateral circulation, large-area hepatic necrosis, or systemic hypotension[17]. A more reliable diagnostic criterion for HAS is the measurement of high-velocity blood flow above 200 cm/s near the hepatic artery anastomosis (Figure 2). CEUS can provide direct visualization of the site of HAS, showing focal stenosis at the anastomosis site, bead-like or segmental intrahepatic or extrahepatic arterial stenosis, and diffuse stenosis. However, the limitations of CEUS, such as difficulty visualizing hepatic artery anastomosis due to gas interference and abdominal wall fat, should be considered[18, 19], and it may have limited diagnostic value for HAS.

## HEPATIC ARTERY ANEURYSM

Hepatic artery aneurysm (HAA) is relatively rare following liver transplantation[20,21]. There are three main types of HAA: Congenital or acquired true HAA caused by factors such as atherosclerosis, fungal infections, necrotizing vasculitis, and polyarteritis; traumatic or iatrogenic hepatic pseudoaneurysm (hepatic artery pseudoaneurysm, HAP)[22]; and hepatic dissection aneurysm (hepatic dissecting aneurysm, HDA)[23] resulting from causes like surgical suture injury or percutaneous hepatic artery angiography. HAA typically remains clinically silent until rupture. When an aneurysm becomes too large and compresses the portal system, symptoms such as jaundice and portal hypertension may occur. Ruptured HAA can lead to life-threatening gastrointestinal bleeding and intra-abdominal bleeding. DSA is the gold standard for diagnosing HAA[24], revealing tumor-feeding arteries. Most HAAs present as sac-like or nodular structures with contrast stasis inside, while arterial damage and extravasation of contrast medium are direct signs for diagnosis. The purpose of ultrasound examination is to diagnose HAA earlier before rupture and provide a more accurate treatment





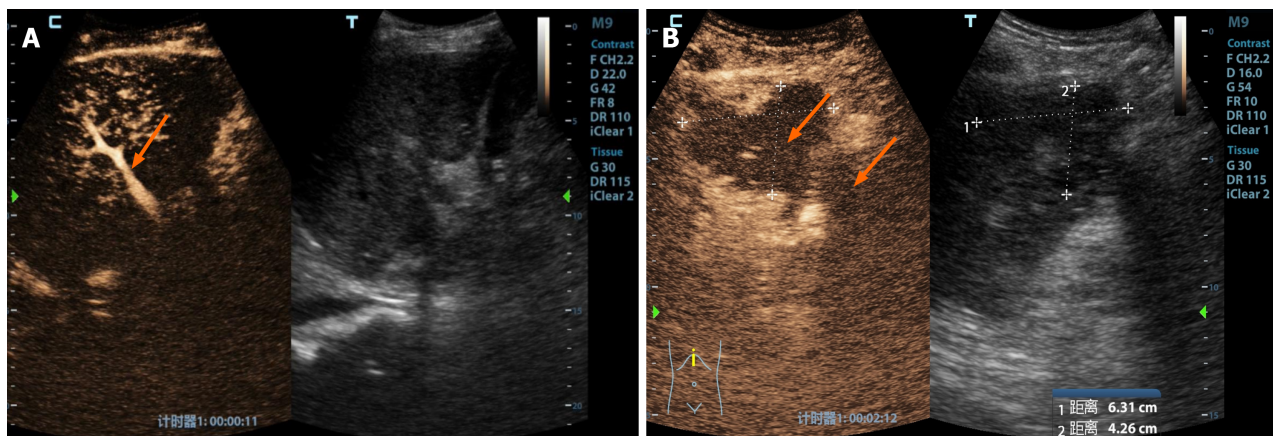

DOI: 10.4240/wjgs.v16.i1.13 Copyright ©The Author(s) 2024.

**Figure 1** A 32-year-old male patient underwent a piggyback liver transplant for decompensated cirrhosis and acute liver failure. A: This assessment occurred 15 d postoperatively. Routine ultrasound imaging had failed to reveal hepatic arteries within both the liver and extrahepatic regions. Contrast-enhanced ultrasound showed that the portal vein was prematurely visible (indicated by the orange arrow), while neither intrahepatic nor extrahepatic arteries displayed any enhancement; B: Furthermore, multiple ischemic lesions within the liver were observed in the arterial (phase I), portal (phase II), and late phases (phase III), indicating a lack of enhancement (as indicated by the orange arrow). Surgical confirmation subsequently identified a diffuse formation of arterial thrombosis within the hepatic artery.



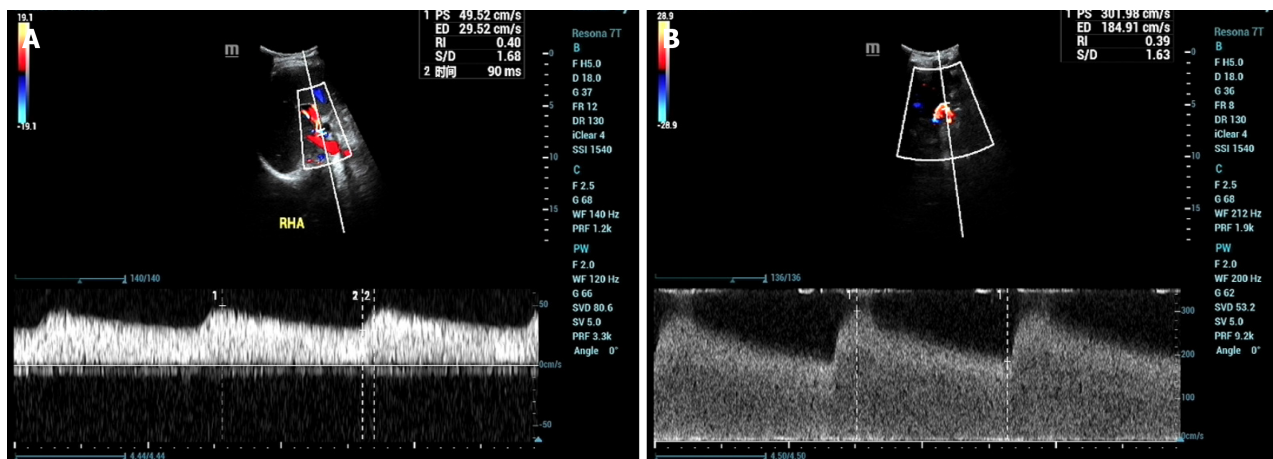

DOI: 10.4240/wjgs.v16.i1.13 Copyright ©The Author(s) 2024.

**Figure 2** A 46-year-old male patient who underwent liver transplantation for liver cancer received an ultrasound examination at 1 year and 4 mo postoperatively, revealing hepatic artery stenosis. A: Ultrasound indicated an intrahepatic artery (right hepatic artery) resistive index of 0.40, with a systolic acceleration time of 90 ms; B: Blood flow near the hepatic artery anastomosis reached 302 cm/s.

plan.

### Hepatic artery pseudoaneurysm

HAP often occurs at the arterial anastomosis site or at the site of intervention or puncture[25]. The peripheral soft tissue wrapping hematoma forms due to the ruptured hemorrhage of the arterial wall[26,27]. Gray-scale ultrasound shows the cystic anechoic area of the hepatic artery with a clear boundary. Color Doppler presents characteristic red and blue alternating blood flow signals, while spectral Doppler displays arterial blood flow signals. CEUS reveals the synchronous development of the tumor body with the hepatic artery during the arterial stage.

### Hepatic dissecting aneurysm

HDA often results from the rupture of the intima and media layers due to various factors, leading to the entry of blood into the medial layer, causing the neoplastic structure to tear, resulting in the stratification of the vessel wall, and dividing the artery into true and false lumens. These lumens may or may not communicate through the rupture site. Ultrasound reveals the following characteristics: (1) Intimal stratification signs, where the separated intima may be fixed or float with the bloodstream. True and false cavities may have inlet and outlet connections or exist as separate structures (Figure 3A); (2) an increase in arterial diameter; (3) blood flow stratification phenomenon, where the separated intima divides arterial blood flow into two layers, representing the blood flow in the true lumen and the false lumen, each with distinct blood flow spectra (Figure 3B); (4) thrombosis in the false lumen; and (5) vascular narrowing in the true lumen.





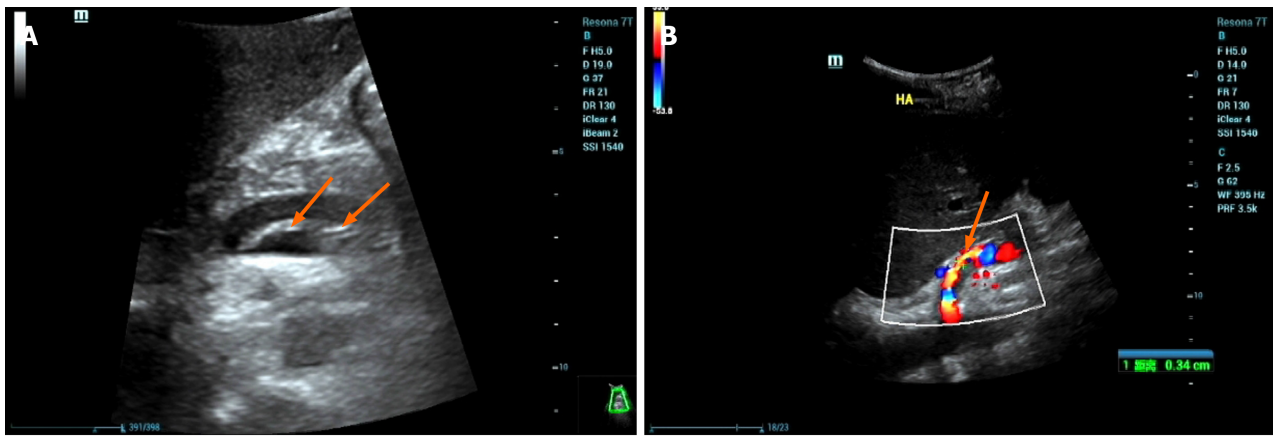

DOI: 10.4240/wjgs.v16.i1.13 Copyright ©The Author(s) 2024.

**Figure 3** A 46-year-old male patient with decompensated cirrhosis due to hepatitis B underwent liver transplantation. On postoperative day 1, ultrasound showed no blood flow signals in the hepatic artery, followed by hepatic artery angiography and thrombosis. A: Ultrasound showed intramural-like echoes floating in the proper hepatic artery (arrow); B: Ultrasound showed blood flow in the true lumen of the proper hepatic artery (arrow), with no obvious blood flow signals in the false lumen. Then, the patient underwent hepatic artery stent graft implantation with satisfactory clinical results.

The following features indicate that urgent intervention is necessary for a dissecting aneurysm: (1) Tardus-parvus waveform observed in the hepatic artery of the liver; (2) an increase in peak contraction velocity at the tumor body ( $> 200$  cm/s); and (3) absence of blood flow signal in the liver[28].

## HEPATIC ARTERY VASOSPASM

Hepatic artery vasospasm (HAV) is characterized by intense constriction of the arterial vessel wall, resulting in rigidity, narrowing, or occlusion of the affected portion or the entire vessel[29]. This common complication during the recipient's surgical process is often secondary to excessive manipulation and suturing. Despite a lack of sufficient data and widely recognized diagnostic criteria, animal and clinical studies suggest that elevated serum norepinephrine levels may influence HAV[30]. High-risk factors include surgical compression, increased hepatic perfusion resistance, exposure of the hepatic artery to bile, and liver resection[31,32]. The impact of HAV on the transplanted liver remains uncertain, as vascular spasms may reduce hepatic artery flow and potentially induce thrombus formation. Richards *et al*[33] emphasize that vascular spasms in vascular reconstruction tissue can compromise tissue perfusion even with a patent hepatic artery anastomosis.

Doppler ultrasound lacks uniform diagnostic criteria for HAV, with manifestations such as arterial shortening, narrowing, absence of focal anastomotic stenosis (resulting in an increased resistance index), and, at times, diastolic flow loss or reversal. Ruling out other causes of increased resistance index is essential. The use of vasodilators can lead to a reduction in the resistance index, and postoperative ultrasound follow-up can support the diagnosis of HAV[31].

## HEPATIC ARTERY DISTORTION

Hepatic artery distortion (HAD) is a common condition in liver transplant surgery, where the recipient's hepatic artery is lengthened to reduce tension at the anastomosis site, resulting in a twisted appearance near the liver hilum. This twisting generally does not affect hepatic blood supply, and color Doppler shows a bright blood flow signal in the distorted segment. Spectral Doppler detects high-velocity blood flow in the region, and there is usually no abnormality in the blood flow velocity in the hepatic artery affected by HAD, with liver function remaining generally normal. In traditional two-dimensional imaging modes, the twisted hepatic arteries can overlap and form angular shapes in images, resembling HAS, making it challenging to distinguish between HAS and HAD. Three-dimensional (3D) CEUS overcomes this limitation by displaying vascular structures in three spatial dimensions. It provides a clear representation of the 3D architecture of the hepatic artery without being restricted by changes in vascular curvature. Dynamic 3D reconstruction of Doppler blood flow combines 3D flow data with anatomical structures, offering a more complete understanding of the hemodynamic characteristics of the examined organs and their relationship to anatomy.

## HEPATIC ARTERY RUPTURE

Hepatic artery rupture (HAR) carries severe consequences, potentially leading to hemorrhagic shock or even death[34]. Immediate intervention through surgical or vascular procedures is essential once the diagnosis is confirmed. Ruptures



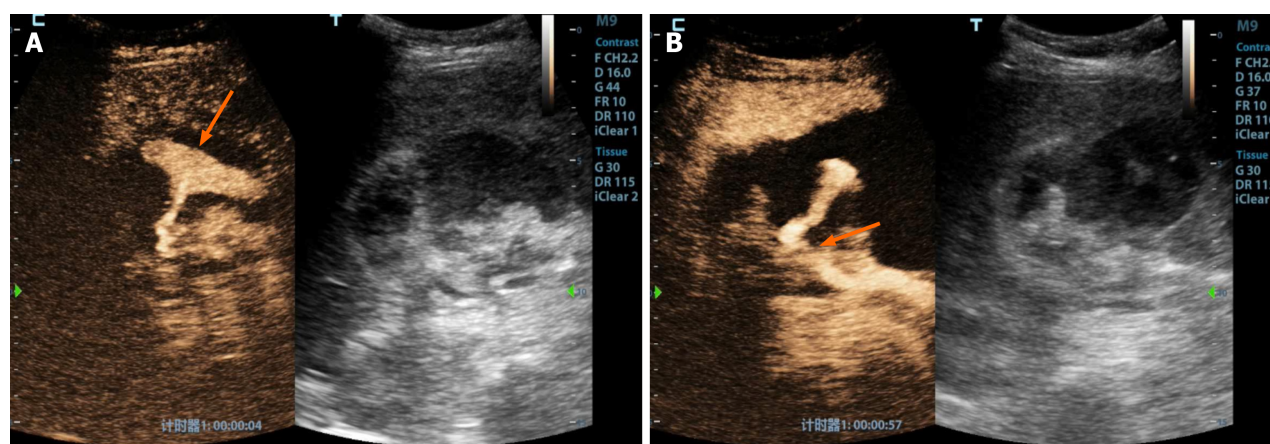

DOI: 10.4240/wjgs.v16.i1.13 Copyright ©The Author(s) 2024.

**Figure 4** A 48-year-old female patient underwent a piggyback liver transplantation procedure due to decompensated cirrhosis resulting from hepatitis B. A: Evaluated 13 d postoperatively, the patient's clinical history revealed a progressive decline in blood pressure and red blood cell count, accompanied by the accumulation of a significant volume of intraperitoneal fluid. Conventional ultrasound examination demonstrated a substantial accumulation of fluid in the porta hepatis region, characterized by hypoechoic features and the presence of numerous fine, low-level echogenic particles suspended within. Contrast-enhanced ultrasound revealed enhanced contrast agent pooling within the intraperitoneal fluid of the porta hepatis, exhibiting a morphology resembling a mushroom cloud (highlighted by the orange arrow); B: Notably, further tracking of the contrast agent leakage within the porta hepatis area (indicated by the orange arrow) indicated that it originated from the hepatic artery anastomosis site.

typically occur near the anastomosis site and can result from various factors, including suture line failure, avascular necrosis of the arterial wall at the anastomosis, arterial wall infection, or aneurysms[35]. Ultrasound findings in cases of HAR include reduced or normal blood flow velocity within the hepatic artery in the liver and a significant accumulation of fluid near the hepatic artery anastomosis site. CEUS is valuable in the diagnosis of HAR, revealing a concentrated area of contrast agent accumulation next to the hepatic artery with consistently higher enhancement levels compared to the surrounding normal liver tissue. This demonstrates continuous extravasation of contrast agents with strong enhancement characteristics (Figure 4).

## CONCLUSION

In conclusion, the clinical presentations associated with early arterial complications after liver transplantation are often nonspecific. Without timely intervention, these complications can lead to graft failure or patient mortality. Early diagnosis and the establishment of the best treatment plan are crucial. Ultrasound, with its advantages of convenience, safety, effectiveness, and non-invasiveness, can be evaluated in real time, providing dynamic and accurate information. As a result, it has become the preferred diagnostic method for post-liver transplantation evaluation.

## FOOTNOTES

**Author contributions:** Zhao D and Zhao NB contributed to study conception and design; Zhao D contributed to administrative support; Zhao D and Zhao NB contributed to provision of the study materials, and collection and assembly of the data; Chen Y, Xia R, and Tang JB contributed to data analysis and interpretation; all authors contributed to the writing and final approval of the manuscript.

**Supported by** the Shenzhen Science and Technology R&D Fund, No. JCYJ20220530163011026; and Shenzhen Third People's Hospital, No. G2022008 and No. G2021008.

**Conflict-of-interest statement:** The authors have no conflicts of interest to declare.

**Open-Access:** This article is an open-access article that was selected by an in-house editor and fully peer-reviewed by external reviewers. It is distributed in accordance with the Creative Commons Attribution NonCommercial (CC BY-NC 4.0) license, which permits others to distribute, remix, adapt, build upon this work non-commercially, and license their derivative works on different terms, provided the original work is properly cited and the use is non-commercial. See: <https://creativecommons.org/licenses/by-nc/4.0/>

**Country/Territory of origin:** China

**ORCID number:** Dong Zhao 0000-0003-3773-721X.

**S-Editor:** Chen YL

L-Editor: Wang TQ

P-Editor: Xu ZH

## REFERENCES

- Kok T, Haagsma EB, Klompmaker IJ, Zwaveling JH, Peeters PM, Bijleveld CM, Meerman L, Slooff MJ. Doppler ultrasound of the hepatic artery and vein performed daily in the first two weeks after orthotopic liver transplantation. Useful for the diagnosis of acute rejection? *Invest Radiol* 1996; **31**: 173-179 [PMID: 8675425 DOI: 10.1097/00004424-199603000-00008]
- Nickel KJ, Morzycki A, Visser L, Bell E, Ladak A. Effect of magnification in pediatric liver transplantation: A systematic review and meta-analysis. *Pediatr Transplant* 2022; **26**: e14223 [PMID: 35001466 DOI: 10.1111/ptr.14223]
- Warner P, Fusai G, Glantzounis GK, Sabin CA, Rolando N, Patch D, Sharma D, Davidson BR, Rolles K, Burroughs AK. Risk factors associated with early hepatic artery thrombosis after orthotopic liver transplantation - univariable and multivariable analysis. *Transpl Int* 2011; **24**: 401-408 [PMID: 21210866 DOI: 10.1111/j.1432-2277.2010.01211.x]
- Vasant Kulkarni S, Rao PP, Naidu CS, Pathak N, Singh AK. Evaluation of implantable Doppler probe continuous monitoring of hepatic artery anastomosis after liver transplantation. *Med J Armed Forces India* 2021; **77**: 349-354 [PMID: 34305290 DOI: 10.1016/j.mjafi.2020.03.012]
- Yang Y, Zhao JC, Yan LN, Ma YK, Huang B, Yuan D, Li B, Wen TF, Wang WT, Xu MQ, Yang JY. Risk factors associated with early and late HAT after adult liver transplantation. *World J Gastroenterol* 2014; **20**: 10545-10552 [PMID: 25132774 DOI: 10.3748/wjg.v20.i30.10545]
- Mine T, Murata S, Ueda T, Takeda M, Onozawa S, Yamaguchi H, Kawano Y, Kumita S. Contribution of extrahepatic collaterals to liver parenchymal circulation after proper hepatic artery embolization. *J Gastroenterol Hepatol* 2014; **29**: 1515-1521 [PMID: 24628501 DOI: 10.1111/jgh.12571]
- Harihara Y, Makuuchi M, Takayama T, Kawarasaki H, Kubota K, Ito M, Tanaka H, Aoyanagi N, Matsukura A, Kita Y, Saiura A, Sakamoto Y, Kobayashi T, Sano K, Hashizume K, Nakatsuka T. Arterial waveforms on Doppler ultrasonography predicting or supporting hepatic arterial thrombosis in liver transplantation. *Transplant Proc* 1998; **30**: 3188-3189 [PMID: 9838409 DOI: 10.1016/s0041-1345(98)00988-9]
- Ren J, Wu T, Zheng BW, Tan YY, Zheng RQ, Chen GH. Application of contrast-enhanced ultrasound after liver transplantation: Current status and perspectives. *World J Gastroenterol* 2016; **22**: 1607-1616 [PMID: 26819526 DOI: 10.3748/wjg.v22.i4.1607]
- Kim JS, Kim KW, Lee J, Kwon HJ, Song GW, Lee SG. Diagnostic Performance for Hepatic Artery Occlusion After Liver Transplantation: Computed Tomography Angiography Versus Contrast-Enhanced Ultrasound. *Liver Transpl* 2019; **25**: 1651-1660 [PMID: 31206222 DOI: 10.1002/lt.25588]
- Lu Q, Zhong XF, Huang ZX, Yu BY, Ma BY, Ling WW, Wu H, Yang JY, Luo Y. Role of contrast-enhanced ultrasound in decision support for diagnosis and treatment of hepatic artery thrombosis after liver transplantation. *Eur J Radiol* 2012; **81**: e338-e343 [PMID: 22153745 DOI: 10.1016/j.ejrad.2011.11.015]
- Kim JS, Kim KW, Choi SH, Jeong SY, Kwon JH, Song GW, Lee SG. Hepatic Artery Occlusion after Liver Transplantation in Patients with Doppler Ultrasound Abnormality: Increasing Sensitivity of Contrast-Enhanced Ultrasound Diagnosis. *Korean J Radiol* 2019; **20**: 459-468 [PMID: 30799577 DOI: 10.3348/kjr.2018.0464]
- Ningbo Z, Yu Z, Rui S, Feng K, Yi C, Nan J, Changfeng D. Multimodal Imaging Technique Value in The diagnosis and treatment of acute hepatic artery occlusion after liver transplantation. *Rare J Dis* 2021; **28**: 62-66 [DOI: 10.4172/2325-9612.1000150]
- Dodd GD 3rd, Memel DS, Zajko AB, Baron RL, Santaguida LA. Hepatic artery stenosis and thrombosis in transplant recipients: Doppler diagnosis with resistive index and systolic acceleration time. *Radiology* 1994; **192**: 657-661 [PMID: 8058930 DOI: 10.1148/radiology.192.3.8058930]
- Amesur NB, Zajko AB. Interventional radiology in liver transplantation. *Liver Transpl* 2006; **12**: 330-351 [PMID: 16498660 DOI: 10.1002/Lt.20731]
- Zhao NB, Feng WX, Deng F, Dong CF, Zhou P, Gong XH. Clinical value of Tardus Parvus waveform and microperfusion after liver transplantation. *Zhongguo Linchuang Jiepouxue Zazhi* 2020; **38**: 723-727 [DOI: 10.13418/j.issn.1001-165x.2020.06.019]
- Bude RO, Rubin JM, Platt JF, Fechner KP, Adler RS. Pulsus tardus: its cause and potential limitations in detection of arterial stenosis. *Radiology* 1994; **190**: 779-784 [PMID: 8115627 DOI: 10.1148/radiology.190.3.8115627]
- Zheng BW, Tan YY, Fu BS, Tong G, Wu T, Wu LL, Meng XC, Zheng RQ, Yi SH, Ren J. Tardus parvus waveforms in Doppler ultrasonography for hepatic artery stenosis after liver transplantation: can a new cut-off value guide the next step? *Abdom Radiol (NY)* 2018; **43**: 1634-1641 [PMID: 29063132 DOI: 10.1007/s00261-017-1358-2]
- Dravid VS, Shapiro MJ, Needleman L, Bonn J, Sullivan KL, Moritz MJ, Gardiner GA Jr. Arterial abnormalities following orthotopic liver transplantation: arteriographic findings and correlation with Doppler sonographic findings. *AJR Am J Roentgenol* 1994; **163**: 585-589 [PMID: 8079850 DOI: 10.2214/ajr.163.3.8079850]
- Gómez Rodríguez R. Contrast-enhanced ultrasonography - An indispensable tool in the hands of any hepatologist. *Rev Esp Enferm Dig* 2019; **111**: 335-337 [PMID: 30917661 DOI: 10.17235/reed.2019.6240/2019]
- Maggi U, Dondossola D, Consonni D, Gatti S, Arnoldi R, Bossi M, Rossi G. Visceral artery aneurysms in liver transplant candidates and in patients after liver transplantation. *PLoS One* 2011; **6**: e29544 [PMID: 22216310 DOI: 10.1371/journal.pone.0029544]
- Leelaudomlipi S, Bramhall SR, Gunson BK, Candinas D, Buckels JA, McMaster P, Mirza DF, Mayer AD. Hepatic-artery aneurysm in adult liver transplantation. *Transpl Int* 2003; **16**: 257-261 [PMID: 12730806 DOI: 10.1007/s00147-003-0551-0]
- Asonuma K, Ohshiro H, Izaki T, Okajima H, Ueno M, Kodera A, Inomata Y. Rescue for rare complications of the hepatic artery in living donor liver transplantation using grafts of autologous inferior mesenteric artery. *Transpl Int* 2004; **17**: 639-642 [PMID: 15502937 DOI: 10.1007/s00147-004-0763-y]
- Shimata K, Sugawara Y, Irie T, Sambommatsu Y, Kadohisa M, Ibuki S, Kawabata S, Isono K, Honda M, Yamamoto H, Hibi T. Asymptomatic hepatic artery dissection early after living-donor liver transplantation with simultaneous splenectomy: two case reports. *BMC Gastroenterol* 2020; **20**: 378 [PMID: 33183260 DOI: 10.1186/s12876-020-01528-0]
- Vignali C, Bargellini I, Cioni R, Petruzzi P, Cicorelli A, Lazzereschi M, Urbani L, Filippini F, Bartolozzi C. Diagnosis and treatment of hepatic artery stenosis after orthotopic liver transplantation. *Transplant Proc* 2004; **36**: 2771-2773 [PMID: 15621145 DOI: 10.1016/j.transproceed.2004.07.001]

- 10.1016/j.transproceed.2004.10.028]
- 25 **Marshall MM**, Muiesan P, Srinivasan P, Kane PA, Rela M, Heaton ND, Karani JB, Sidhu PS. Hepatic artery pseudoaneurysms following liver transplantation: incidence, presenting features and management. *Clin Radiol* 2001; **56**: 579-587 [PMID: [11446757](#) DOI: [10.1053/crad.2001.0650](#)]
- 26 **Jia F**, Xia G, Zhu Q, Yu S, Hu N, Zhang H. Hepatic artery pseudoaneurysm caused by chronic pancreatitis: Case report and literature review. *Medicine (Baltimore)* 2023; **102**: e32834 [PMID: [36749241](#) DOI: [10.1097/MD.00000000000032834](#)]
- 27 **Stephenson K**, Kalkwarf K, Giorgakis E. Application of resuscitative endovascular balloon occlusion in post-transplant mycotic hepatic artery pseudoaneurysm rupture in the setting of *Aspergillus Constellatus* bacteremia. *Ann Hepatobiliary Pancreat Surg* 2021; **25**: 126-131 [PMID: [33649265](#) DOI: [10.14701/ahbps.2021.25.1.126](#)]
- 28 **Breguet R**, Dondero F, Pupulim L, Goossens N, Sepulveda A, Francoz C, Durand F, Terraz S, Vilgrain V, Ronot M. Endovascular Treatment of Arterial Complications After Liver Transplantation: Long-Term Follow-Up Evaluated on Doppler Ultrasound and Magnetic Resonance Cholangiopancreatography. *Cardiovasc Intervent Radiol* 2019; **42**: 381-388 [PMID: [30411152](#) DOI: [10.1007/s00270-018-2108-8](#)]
- 29 **Sakamoto Y**, Harihara Y, Nakatsuka T, Kawarasaki H, Takayama T, Kubota K, Kimura W, Kita Y, Tanaka H, Ito M, Hashizume K, Makuuchi M. Rescue of liver grafts from hepatic artery occlusion in living-related liver transplantation. *Br J Surg* 1999; **86**: 886-889 [PMID: [10417559](#) DOI: [10.1046/j.1365-2168.1999.01166.x](#)]
- 30 **Acosta F**, Diaz J, Sansano T, Palenciano CG, Reche M, Beltran R, Roques V, Robles R, Bueno FS, Ramirez P, Parrilla P. Evolution of the plasma concentration of norepinephrine in cirrhotic patients during liver transplantation. *Transplant Proc* 2000; **32**: 2659-2660 [PMID: [11134749](#) DOI: [10.1016/s0041-1345\(00\)01829-7](#)]
- 31 **Hiraki Y**, Uchida K, Nishida S, Levi DM, Selvaggi G, Tekin A, Fan J, Froud T, Tzakis AG. A Case Report of Severe Hepatic Artery Vasospasm Induced by Hepatic Arterial Buffer Response After Liver Transplantation. *Transplant Proc* 2016; **48**: 3167-3170 [PMID: [27932173](#) DOI: [10.1016/j.transproceed.2016.05.015](#)]
- 32 **Temiz G**, Mezili C, Tiftikçioğlu YÖ, Şirinoğlu H, Çinar M, Kismali E, Nart D, Gürlü T, Alper M. Evaluation of the Effects of Bile on the Arterial Tonus in a Rabbit Model. *Plast Reconstr Surg Glob Open* 2015; **3**: e570 [PMID: [26893995](#) DOI: [10.1097/GOX.0000000000000546](#)]
- 33 **Richards RR**, Seaber AV, Urbaniak JR. Chemically induced vasospasm: the effect of ischemia, vessel occlusion, and adrenergic blockade. *Plast Reconstr Surg* 1985; **75**: 238-244 [PMID: [3969410](#) DOI: [10.1097/00006534-198502000-00016](#)]
- 34 **Golse N**, Spina A, Abdelaal A, Mennesson N, Feugier P, Dumortier J, Boillot O, Adham M. Extra-anatomical hepatic artery reconstruction following post-embolization iatrogenic dissection and arterial anastomotic rupture in two liver transplant recipients. *Gastroenterol Clin Biol* 2010; **34**: 111-114 [PMID: [20071115](#) DOI: [10.1016/j.gcb.2009.11.003](#)]
- 35 **Durkin N**, Deganello A, Sellars ME, Sidhu PS, Davenport M, Makin E. Post-traumatic liver and splenic pseudoaneurysms in children: Diagnosis, management, and follow-up screening using contrast enhanced ultrasound (CEUS). *J Pediatr Surg* 2016; **51**: 289-292 [PMID: [26656617](#) DOI: [10.1016/j.jpedsurg.2015.10.074](#)]



Published by **Baishideng Publishing Group Inc**  
7041 Koll Center Parkway, Suite 160, Pleasanton, CA 94566, USA

**Telephone:** +1-925-3991568

**E-mail:** [office@baishideng.com](mailto:office@baishideng.com)

**Help Desk:** <https://www.f6publishing.com/helpdesk>

<https://www.wjgnet.com>

