



2016 Cirrhosis: Global view

## Magnetic resonance imaging of the cirrhotic liver in the era of gadoxetic acid

Francesco Agnello, Marco Dioguardi Burgio, Dario Picone, Federica Vernuccio, Giuseppe Cabibbo, Lydia Giannitrapani, Adele Taibbi, Antonino Agrusa, Tommaso Vincenzo Bartolotta, Massimo Galia, Roberto Lagalla, Massimo Midiri, Giuseppe Brancatelli

Francesco Agnello, Marco Dioguardi Burgio, Dario Picone, Federica Vernuccio, Adele Taibbi, Tommaso Vincenzo Bartolotta, Massimo Galia, Roberto Lagalla, Massimo Midiri, Giuseppe Brancatelli, Section of Radiological Sciences, DIBIMED, University of Palermo, 90127 Palermo, Italy

Giuseppe Cabibbo, Section of Gastroenterology, DIBIMIS, University of Palermo, 90127 Palermo, Italy

Lydia Giannitrapani, Section of Internal Medicine, DIBIMIS, University of Palermo, 90127 Palermo, Italy

Antonino Agrusa, Department of General Surgery, Urgency, and Organ Transplantation, University of Palermo, 90127 Palermo, Italy

**Author contributions:** Agnello F and Brancatelli G were guarantors of integrity for entire study; Agnello F, Dioguardi Burgio M, Galia M, Midiri M and Brancatelli G wrote and revised the manuscript for important intellectual content; Agnello F, Picone D, Vernuccio F, Giannitrapani L and Taibbi A performed the literature research; Agnello F, Cabibbo G, Agrusa A, Bartolotta TV, Lagalla R and Brancatelli G edited the manuscript; and all authors approve the final version of submitted manuscript.

**Open-Access:** This article is an open-access article which was selected by an in-house editor and fully peer-reviewed by external reviewers. It is distributed in accordance with the Creative Commons Attribution Non Commercial (CC BY-NC 4.0) license, which permits others to distribute, remix, adapt, build upon this work non-commercially, and license their derivative works on different terms, provided the original work is properly cited and the use is non-commercial. See: <http://creativecommons.org/licenses/by-nc/4.0/>

Correspondence to: Giuseppe Brancatelli, MD, Section of Radiological Sciences, DIBIMED, University of Palermo, Via del Vespro 127, 90127 Palermo, Italy. [gbranca@yahoo.com](mailto:gbranca@yahoo.com)  
Telephone: +39-91-6552348  
Fax: +39-91-6552324

Received: May 16, 2015  
Peer-review started: May 20, 2015  
First decision: June 23, 2015  
Revised: July 22, 2015  
Accepted: September 30, 2015  
Article in press: September 30, 2015  
Published online: January 7, 2016

### Abstract

Gadoxetic acid improves detection and characterization of focal liver lesions in cirrhotic patients and can estimate liver function in patients undergoing liver resection. The purpose of this article is to describe the optimal gadoxetic acid study protocol for the liver, the unique characteristics of gadoxetic acid, the differences between gadoxetic acid and extra-cellular gadolinium chelates, and the differences in phases of enhancement between cirrhotic and normal liver using gadoxetic acid. We also discuss how to obtain and recognize an adequate hepatobiliary phase.

**Key words:** Hepatobiliary contrast materials; Gadoxetic acid; Cirrhosis; Magnetic resonance imaging; Liver

© **The Author(s) 2016.** Published by Baishideng Publishing Group Inc. All rights reserved.

**Core tip:** Hepatobiliary contrast materials improve detection and characterization of focal liver lesions in cirrhotic patients and can measure liver function. Familiarity with unique characteristics of gadoxetic acid is crucial to achieve an optimal magnetic resonance examination of the liver. In this review, we discuss the protocol for gadoxetic acid enhanced magnetic resonance imaging of the liver and describe differences

between gadoxetic acid and extra-cellular contrast materials.

Agnello F, Dioguardi Burgio M, Picone D, Vernuccio F, Cabibbo G, Giannitrapani L, Taibbi A, Agrusa A, Bartolotta TV, Galia M, Lagalla R, Midiri M, Brancatelli G. Magnetic resonance imaging of the cirrhotic liver in the era of gadoxetic acid. *World J Gastroenterol* 2016; 22(1): 103-111 Available from: URL: <http://www.wjgnet.com/1007-9327/full/v22/i1/103.htm> DOI: <http://dx.doi.org/10.3748/wjg.v22.i1.103>

## INTRODUCTION

Several studies have demonstrated the added value of hepatobiliary contrast agents in the detection and characterization of focal liver lesions in cirrhotic patients compared with extra-cellular gadolinium chelates and contrast enhanced computed tomography (CT)<sup>[1-4]</sup>. Hepatobiliary contrast agents are first distributed in the extracellular fluid compartment, subsequently taken up by functioning hepatocytes, and then excreted into the biliary system<sup>[5,6]</sup>. Thus, hepatobiliary contrast agents can differentiate lesions that contain functioning hepatocytes, such as regenerative nodules and most dysplastic nodules, from hepatocellular lesions without functioning hepatocytes, such as most hepatocellular carcinomas (HCCs) and nonhepatocellular lesions, such as cyst, hemangioma, cholangiocarcinoma, metastases<sup>[7]</sup>.

There are two commercially available hepatobiliary contrast agents: gadolinium ethoxybenzyl diethylenetriamine pentaacetic acid (gadoxetic acid; Eovist/Primovist; Bayer-Healthcare, Leverkusen, Germany) and gadobenate dimeglumine (Multihance, Bracco, Italy). Both of them allow evaluation of lesion vascularity and hepatobiliary function. However, approximately 50% of the injected dose of gadoxetic acid is eliminated by functioning hepatocytes, while only 3%-5% gadobenate dimeglumine undergoes the same pathway of excretion<sup>[5,6]</sup>. Therefore, using gadoxetic acid, higher hepatobiliary uptake results in greater enhancement of liver parenchyma<sup>[8]</sup>.

Another unique feature of gadoxetic acid is the rapid hepatocellular uptake (starting at approximately 90 s after injection)<sup>[1]</sup>, which results in an overlap between extracellular and hepatobiliary phases (the so-called "transitional phase"). Rapid uptake of gadoxetic acid allows acquisition of the hepatobiliary phase at 20 min after contrast injection<sup>[1]</sup>. Hepatocellular uptake of gadobenate dimeglumine starts no sooner than 40 min after contrast injection<sup>[5]</sup>. Therefore, the extracellular phase of gadobenate dimeglumine is "pure" (it shows no overlap with the hepatobiliary phase, similar to what can be obtained with any extracellular contrast agent), and the hepatobiliary phase is typically acquired 60-180 min after contrast injection<sup>[9]</sup>. Thus, with gadobenate dimeglumine,

dynamic and hepatobiliary images are acquired in two separate sessions, increasing examination time and patient discomfort. For these reasons, gadoxetic acid is generally preferred over gadobenate dimeglumine when acquisition of hepatobiliary phase is deemed necessary for the management of patients. The main disadvantage of liver magnetic resonance imaging (MRI) with gadoxetic acid is the contrast cost: the purchase price of gadoxetic acid is approximately twice that of gadobenate dimeglumine. As MRI reimbursements in the public sector are fixed, many institutions use gadobenate dimeglumine instead of gadoxetic acid for economic reasons.

In this review, we describe the optimal MRI study protocol of the liver and the differences in phases of enhancement between cirrhotic and normal liver using gadoxetic acid. We also illustrate the differences in phases of enhancement between gadoxetic acid and extracellular contrast agents and discuss how to obtain and recognize an adequate hepatobiliary phase.

## WHY GADOXETIC ACID IN THE CIRRHOTIC LIVER

The need for an accurate detection and characterization of HCC represents the main reason for the increasing use of gadoxetic acid in cirrhotic patients<sup>[10-12]</sup>. The ability to detect HCC with gadoxetic acid depends on the differences in hepatocellular contrast uptake between HCC and the surrounding liver<sup>[4]</sup>. On hepatobiliary phase, HCCs are typically hypointense due to the absence of functioning hepatocytes, while the liver parenchyma enhances due to hepatocellular uptake of gadoxetic acid. Consequently, HCC to liver contrast and HCC detection rate are increased<sup>[4]</sup>.

Hepatobiliary phase hypointensity also helps differentiate HCCs from dysplastic and regenerative nodules. Since hepatocellular uptake of gadoxetic acid decreases during hepatocarcinogenesis, hepatobiliary phase hypointensity suggests a diagnosis of HCC over that of dysplastic and regenerative nodules, which are typically iso- or hyperintense<sup>[13-16]</sup>. Typical imaging appearance of HCC includes moderate arterial enhancement and venous wash-out<sup>[17]</sup>. Using these criteria, however, several small HCCs can be missed because of absence of venous wash-out or, more rarely, arterial enhancement<sup>[18]</sup>. The hypointensity on hepatobiliary phase helps to correctly characterize small HCCs<sup>[13-16,19]</sup>. Hepatobiliary phase hypointensity, however, is not specific for the diagnosis of HCC because it can be found in any non-hepatocyte containing lesion (e.g., hemangiomas, cholangiocarcinomas, metastases)<sup>[20]</sup>.

Another application of gadoxetic acid is the pre-operative evaluation of patients scheduled for liver resection<sup>[21,22]</sup>. Recent studies have reported that quantitative analysis of hepatocellular uptake of gadoxetic acid can be used to estimate liver function and to predict the risk of liver failure after major hepatic

resection<sup>[21,22]</sup>. Hepatocellular uptake of gadoteric acid correlates with indocyanine green clearance and uptake of radiopharmaceutical agents<sup>[22,23]</sup>. The advantages of gadoteric acid over traditional methods, such as indocyanine green clearance and hepatic scintigraphy with radiopharmaceutical agents, include anatomic resolution (*i.e.*, liver function can be evaluated at segmental or subsegmental level) and the absence of ionizing radiation<sup>[24]</sup>.

## OPTIMAL STUDY PROTOCOL OF THE LIVER

An ideal MRI liver protocol should evaluate both liver parenchyma and vessels and should aid in detection and characterization of hepatic lesions. Typically, MRI liver protocol includes T2-weighted turbo or fast spin-echo (with and without fat saturation) sequences, gradient-recalled echo (GRE) T1-weighted in- and opposed-phase sequence, diffusion-weighted (DW) sequence, and contrast-enhanced three-dimensional T1-weighted GRE sequence with fat suppression. Field-strength magnets of 1.5 Tesla or greater are recommended to obtain high-quality liver imaging<sup>[25]</sup>. Contrast administration should be performed through a power injector. The use of a saline solution is strongly recommended because it reduces the dose of contrast material remaining in the dead space (*e.g.*, the brachial vein) and shortens the arrival time of contrast material in the hepatic arteries<sup>[10]</sup>. Contrast enhanced images are obtained on vascular, transitional, and hepatobiliary phases<sup>[26]</sup>. Vascular phases include the late hepatic arterial and portal venous phases<sup>[26]</sup>. Late hepatic arterial phase is crucial to detect and characterize hypervascular lesions<sup>[27]</sup>. Demonstration of moderate enhancement of intrahepatic portal veins, slight enhancement of liver parenchyma, and no enhancement of hepatic veins indicate an appropriate timing<sup>[28]</sup>. Achieving an adequate arterial phase with gadoteric acid is more challenging than with conventional extra-cellular contrast materials. Due to the higher T1-relaxivity, gadoteric acid has one-half lower contrast volume and one fourth lower Gd-content per kg than those of conventional extra-cellular contrast materials<sup>[29]</sup>. Thus, gadoteric acid injection duration and time to peak aortic enhancement are shorter than those of conventional extra-cellular contrast materials<sup>[29]</sup>. In addition, the administration of gadoteric acid has been associated with acute self-limited dyspnea, and consequent severe motion artifacts<sup>[30]</sup>. By definition, acute self-limited dyspnea is limited to the hepatic arterial phase images, and respiratory motion artifacts are absent in other sequences<sup>[30]</sup>. The exact cause remains unknown. A relationship between higher gadoteric acid doses and chronic obstructive pulmonary disease has been reported<sup>[31]</sup>. Because the dyspnea is transient (10-20 s), a potential solution in order to overcome the artifacts is to acquire more than one arterial phase image. This

approach is advantageous because: (1) acquisition of a greater number of phases increases the likelihood to obtain at least one diagnostic arterial phase image; and (2) reducing the acquisition time of each phase minimizes the opportunity for motion<sup>[30]</sup>.

There are methods for achieving an optimal an optimal hepatic arterial phase. The most frequently used is a fixed delay (approximately 25-30 s) between the start of contrast injection and data acquisition. This method, however, is often inadequate because it does not take into account injection- or patient-related factors (*e.g.*, cardiac output) that influence circulation time. Indeed, arterial phase images are frequently obtained either too early (*i.e.*, before portal venous enhancement) or too late (*i.e.*, when contrast is already in the hepatic veins)<sup>[32]</sup>. Another option is the test bolus technique, in which a small test bolus (1-2 mL) of contrast material is injected to calculate contrast material arrival time. Although this technique is effective with extra-cellular contrast materials, it is not recommended in gadoteric acid enhanced MRI because hepatocellular uptake of the bolus can increase liver signal intensity, and the removal of bolus volume from the pre-filled syringe can leave insufficient contrast to administer during the dynamic phases of the study. The use of a fluoroscopic system (MR SmartPrep, GE Medical Systems, Milwaukee, WI, United States; CARE Bolus, Siemens Medical Solutions, Erlangen, Germany; Bolus-Track, Philips Medical Systems, Best, The Netherlands) is preferable<sup>[10]</sup>. This technique is based on real-time monitoring of the bolus arrival at the level of the vessel of interest (typically the suprarenal abdominal aorta) with a 2D fluoroscopic sequence. Arterial phase acquisition can be started manually or automatically with a trigger threshold. The optimal scan delay for late hepatic arterial phase is 15-20 s after the peak aortic enhancement, which corresponds to the time necessary to synchronize the arrival of contrast material in the main portal vein with central k-space filling<sup>[26]</sup>.

The injection of contrast material breaks k-space homogeneity and can cause truncation artifacts<sup>[33]</sup>. These artifacts appear as dark or bright lines at interfaces between high and low signal intensity structures (*e.g.*, enhanced arteries and surrounding liver parenchyma) and alter anatomic details of structures<sup>[34]</sup>. Several methods of minimizing truncation artifacts truncation artifacts have been proposed. One option is to use a larger volume of contrast material by diluting gadoteric acid with saline<sup>[33]</sup>. Alternatively, a slow (1 mL/s) injection rate, which results in natural dilution of the contrast in the vascular space, can be used<sup>[35]</sup>. In addition, to increase k-space homogeneity, the larger contrast volume provides a wider temporal window of hepatic arterial phase. Tamada *et al.*<sup>[36]</sup> compared arterial phase images obtained with three different techniques: diluted gadoteric acid administered at conventional rate of 3 mL/s; undiluted gadoteric acid administered at conventional rate of 3



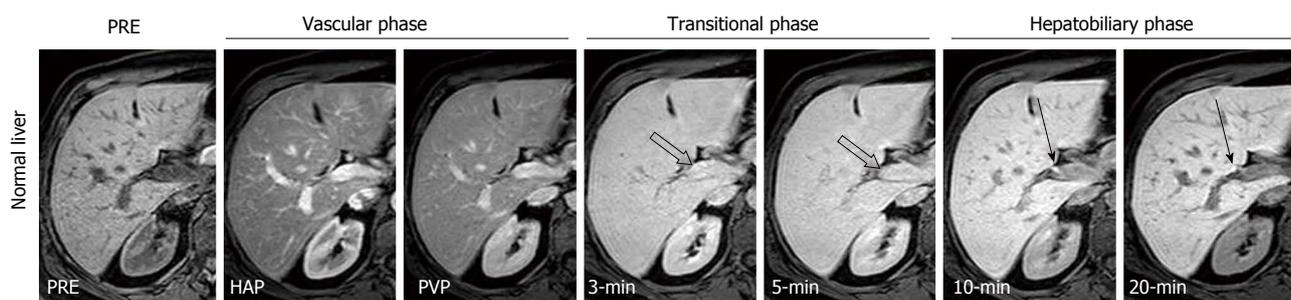

**Figure 1** Gadoxetic acid contrast-enhanced magnetic resonance images obtained in a 46-year-old woman with normal liver. Contrast-enhanced magnetic resonance images show a stepwise intensity increase of the liver parenchyma from the hepatic arterial phase to hepatobiliary phase. On hepatic arterial and portal venous phases (vascular phase), the intrahepatic vessels show intense and homogeneous enhancement. On 3 min late and 5 min late phases (transitional phase), the intrahepatic vessels (open arrows) show isointensity to the liver, indicating the transition of gadoxetic acid from the extra-cellular spaces to the hepatocellular-spaces. On 10 min and 20 min phase (hepatobiliary phase), the intrahepatic vessels show hypointensity to the liver, while the bile ducts (arrows) show hyperintensity; these findings indicate an adequate hepatobiliary phase. Also note kidney hypointensity to the liver, which indicates normal hepatobiliary elimination of gadoxetic acid and adequate hepatobiliary phase. PRE: Precontrast; HAP: Late hepatic arterial phase; PVP: Portal venous phase.



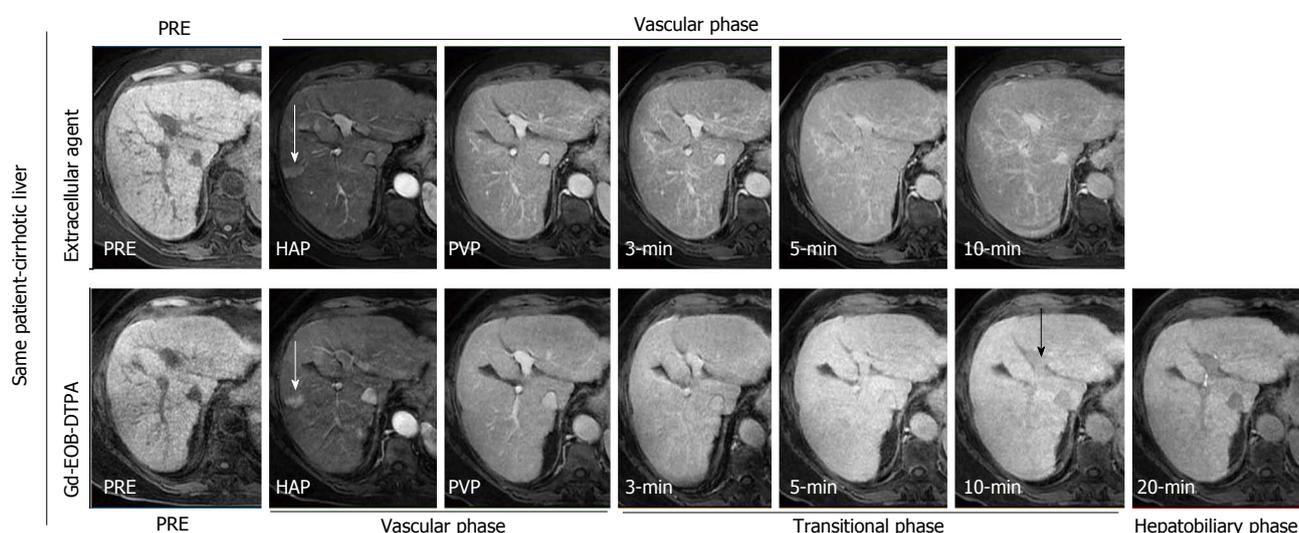

**Figure 2** Intra-individual differences in hepatic enhancement in cirrhotic liver between extra-cellular contrast agent (top row) and gadoxetic acid (bottom row) in a 69-year-old woman with hepatitis C virus-related cirrhosis. On contrast-enhanced magnetic resonance (MR) images obtained with an extra-cellular agent liver enhancement peaks on portal venous phase and then slightly decreases. On contrast-enhanced MR images obtained with gadoxetic acid, liver enhancement shows a stepwise increase from the hepatic arterial phase to the 20 min phase. Vascular enhancement is more prolonged with extra-cellular agent than with gadoxetic acid, indicating a slower vascular elimination. On 10 min, the intrahepatic vessels (black arrow) show slight hypointensity to the liver, and the bile ducts are not opacified. These findings indicate hepatic dysfunction and a prolonged transitional phase. Also, note a wedge shaped enhancing area in the hepatic arterial phase (white arrow), with lack of washout on portal venous phase and isointensity on hepatobiliary phase, due to arterioportal shunt. PRE: Precontrast; HAP: Late hepatic arterial phase; PVP: Portal venous phase.

mL/s; and undiluted gadoxetic acid administered at a rate of 1 mL/s. They concluded that the injection rate of 1 mL/s with undiluted gadoxetic acid was preferable to the other two methods<sup>[37]</sup>. Portal venous phase is acquired 50-70 s after gadoxetic acid injection. On portal venous phase, the liver parenchyma shows intense enhancement, and the portal and hepatic veins are fully and maximally enhanced<sup>[38]</sup>. The interval time (2-5 min after gadoxetic acid injection) between perfusion phase and hepatobiliary phase is termed "transitional phase", and, therefore, should not be confused with or referred to as the equilibrium phase that is typically obtained at the same time delay with extracellular contrast agents<sup>[37]</sup> (Figures 1 and 2). The transitional phase is obtained 3 min after the start of contrast injection<sup>[26]</sup>. Gadoxetic acid shows uptake by

hepatocytes through a canalicular multispecific organic anion transporting polypeptide 1B3 (OATP1B3) as early as 90 s after contrast injection, but this process takes several minutes before all contrast is taken up by hepatocytes. Thus, gadoxetic acid "transitates" from interstitial space to intracellular space. That is why we refer to this phase as the transitional phase, indicating the transition of gadoxetic acid from the extra-cellular space to the hepatocellular space<sup>[37]</sup>. In contrast, extra-cellular contrast materials are equally distributed between vascular spaces and interstitial spaces. Hepatocellular uptake of gadoxetic acid explains higher signal intensity of liver parenchyma with gadoxetic acid than with extracellular contrast materials<sup>[39]</sup>. Earlier elimination of gadoxetic acid from the vessels leads to earlier de-enhancement and, therefore, lower signal

intensity of intrahepatic vessels with gadoteric acid than with extra-cellular contrast materials (Figure 2)<sup>[39]</sup>.

Hepatobiliary phase is acquired 10-20 min after the start of contrast injection. Since the injection of gadoteric acid does not compromise tissue contrast on T2-weighted images and diffusion-weighted images, these sequences can be acquired in the interval between the 3 min phase and the hepatobiliary phase, thus reducing the total examination time<sup>[40-42]</sup>. DW images can help to differentiate hypovascular HCC from high-grade dysplastic nodules and can predict the progression of hypovascular hypointense nodules on hepatobiliary phase into hypervascular HCC<sup>[43,44]</sup>. That is, hyperintensity on high-b-value DW images suggests a diagnosis of HCC and is strongly associated with progression of hypovascular nodules into hypervascular HCC<sup>[43,44]</sup>. The adjunct of DW images, however, does not significantly improve the diagnostic accuracy of MRI with hepatobiliary contrast materials in the detection of HCC<sup>[45,46]</sup>. Most small HCCs are imperceptible on DW images because they have cellular density and microscopic architecture relatively similar to that of surrounding cirrhotic liver<sup>[46]</sup>.

## DIFFERENCES IN PHASES OF ENHANCEMENT BETWEEN GADOTERIC ACID AND EXTRA-CELLULAR CONTRAST MATERIALS

Although gadoteric acid allows dynamic imaging during the hepatic arterial, portal venous, and 3 min phases, some enhancement characteristics are different from those of extracellular contrast materials<sup>[1,39]</sup> (Figure 2). Gadoteric acid shows a biphasic enhancement pattern in the liver<sup>[1]</sup>. The first phase (arterial + portal venous) is due to distribution in the vascular compartment. The second phase is due to hepatocellular uptake of gadoteric acid by the canalicular multispecific OATP1B3 and starts 90 s after injection<sup>[1]</sup>. Extra-cellular contrast materials distribute in the extracellular fluid compartments, and, as the name implies, they are not taken up by the hepatocytes<sup>[1]</sup>. Liver enhancement peaks on portal venous phase and then decreases<sup>[39]</sup>. Vascular enhancement is higher and longer with extracellular contrast materials than with gadoteric acid<sup>[39]</sup>. It has been reported that, on hepatic arterial phase, aorta and liver parenchymal enhancement is weaker<sup>[39]</sup>. Since most HCCs are hypervascular, this can influence their detection and characterization<sup>[1,39]</sup>. On portal venous phase, the signal intensity of liver parenchyma is comparable between gadoteric acid and extra-cellular contrast materials, but the signal intensity of portal vein is lower with gadoteric acid than with extra-cellular contrast materials<sup>[39]</sup>. Thus, the evaluation of portal and hepatic veins can be suboptimal with gadoteric acid<sup>[12]</sup>. Since HCC invasion into portal or hepatic vein and portal vein thrombosis influence treatment options and can preclude surgical

resection and liver transplantation, vascular evaluation can reduce the advantages of gadoteric acid.

## DIFFERENCES IN PHASES OF ENHANCEMENT BETWEEN CIRRHOTIC AND NORMAL LIVER WITH GADOTERIC ACID

Cirrhosis is characterized pathologically by distortion of hepatic architecture due to marked bridging hepatic fibrosis and regenerative nodule formation<sup>[47]</sup>. The number of normal hepatocytes is reduced, and biliary excretion is impaired<sup>[34,48]</sup>. Cirrhosis alters liver perfusion with a reduction in portal inflow and a compensatory increase of arterial inflow<sup>[11]</sup>. Thus, on hepatic arterial phase, liver enhancement is higher in cirrhotic patients than in normal-liver patients<sup>[49]</sup>. On portal venous phase, however, liver enhancement is superimposable in cirrhotic patients and normal-liver patients<sup>[49]</sup>. At 3 min and in the hepatobiliary phases, liver enhancement is higher in normal patients than in cirrhotic patients and shows an inverse correlation with the severity of cirrhosis<sup>[49]</sup>. This is because hepatic fibrosis and the reduction in the number of functioning hepatocytes decrease the hepatocellular uptake of gadoteric acid<sup>[49]</sup>. Pharmacokinetic analysis demonstrated that liver signal intensity shows a stepwise increase from the hepatic arterial phase to the hepatobiliary phase in patients with normal liver and in patients with Child-Pugh class A and B cirrhosis (Figure 1); on the other hand it does not significantly change from portal venous phase to 20 min hepatobiliary phase in patients with Child-Pugh class C cirrhosis<sup>[49]</sup> (Figure 3). The consequence is that oftentimes, at 20 min, the vessels will not be "dark" enough in patients with Child-Pugh class C cirrhosis, resulting in a suboptimal hepatobiliary phase. Thus, in our practice, acquisition of hepatobiliary phase beyond the conventional 20 min delay may be useful in patients with impaired hepatic function in order to allow the hepatocytes more time to take up contrast from the extracellular space<sup>[50,51]</sup>. Conversely, in normal-liver patients, a hepatobiliary delay of 10 min after gadoteric acid injection is sufficient<sup>[52]</sup>. Unlike normal liver, cirrhotic liver can show heterogeneous enhancement on the hepatobiliary phase, which can further complicate the detection and characterization of hepatic nodules<sup>[49]</sup>. The heterogeneity directly correlates with Child-Pugh class<sup>[49]</sup>. Enhancement of biliary tree is delayed in patients with cirrhosis compared with normal-liver patients<sup>[48]</sup>.

Tschirch *et al.*<sup>[52]</sup> compared the visualization of biliary tree between cirrhotic patients and normal-liver patients and found that 16/40 (40%) cirrhotic patients showed sufficient visualization of the biliary tree within 30 min of injection, and 21/40 (53%) cirrhotic patients showed sufficient visualization of the biliary tree within 180 min of injection. In contrast, in their series, all



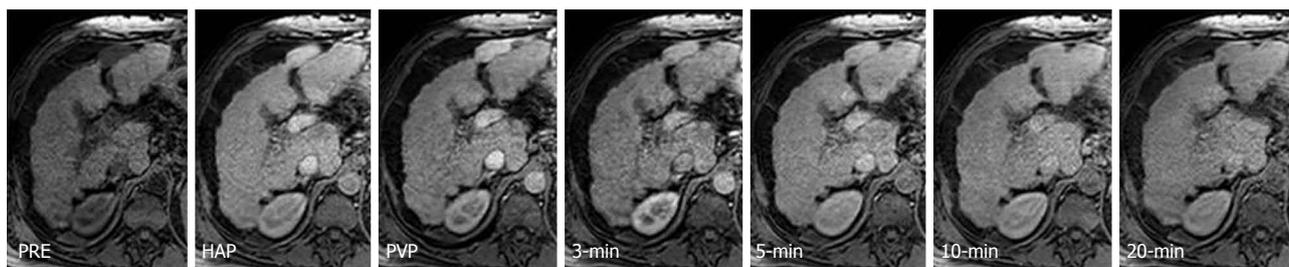

**Figure 3** Gadoteric acid contrast-enhanced magnetic resonance images obtained in a 57-year-old man with Child-Pugh C hepatitis C virus-related cirrhosis. Contrast-enhanced magnetic resonance images show slight decrease of liver enhancement after the portal venous phase. On hepatic arterial and portal venous phases, the intrahepatic vessels show intense and homogeneous enhancement, which persists on 3 min, 5 min, and 10 min phase. On 20 min phase, the intrahepatic vessels show isointensity to the liver. Prolonged retention of the contrast in intrahepatic vessels indicates impaired hepatic function and an inadequate hepatobiliary phase. Twenty minutes phase corresponds in this case to the transitional phase observed in normal liver patient due to prolonged retention of gadoteric acid in intrahepatic vessels. Also, note that the kidney shows isointensity to the liver on 10 min and 20 min phases, indicating a compensatory increase of renal elimination of gadoteric acid and an inadequate hepatobiliary phase. PRE: Precontrast; HAP: Late hepatic arterial phase; PVP: Portal venous phase.



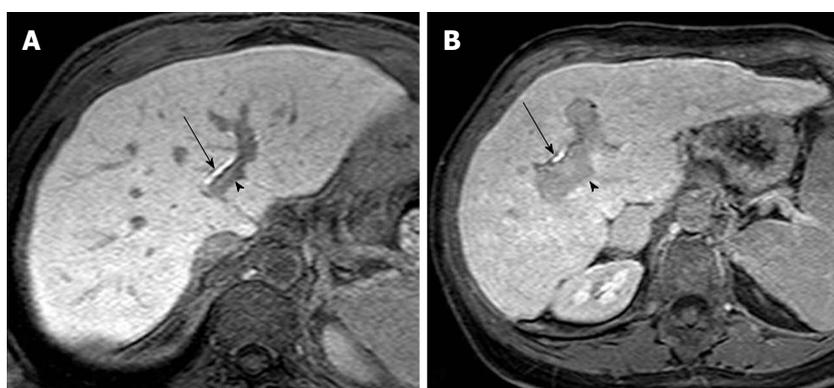

**Figure 4** Twenty-minute hepatobiliary phase gadoteric acid enhanced magnetic resonance imaging obtained in a 67-year-old man with Child-Pugh class A hepatitis C virus-related cirrhosis (A) and in a 67-year-old woman with Child-Pugh class B hepatitis C virus-related cirrhosis (B). A: The liver shows high signal intensity compared with the portal vein (arrowhead), which shows hypointensity; B: The liver shows relative high signal intensity compared with the portal vein (arrowhead), which shows "less" hypointensity if compared with A. Visual comparison of signal intensity of the liver relative to the portal vein can be used to evaluate adequacy of hepatobiliary phase. Enhancement of bile ducts, noted in both A and B (arrows), cannot be used alone to indicate adequacy of hepatobiliary phase.

normal-liver patients showed sufficient visualization of the biliary tree within 30 min of injection<sup>[48]</sup>.

## ADEQUACY OF HEPATOBILIARY PHASE

In patients with normal hepatic function, gadoteric acid is equally eliminated by biliary excretion and glomerular filtration<sup>[6]</sup>. Impaired hepatic function results in a compensatory increase of renal elimination and more prolonged plasma half-life of gadoteric acid in cirrhotic patients than in normal-liver patients<sup>[36]</sup>. The consequence is typically a decrease of contrast between liver parenchyma and portal vein<sup>[53]</sup>. Visual evaluation of the signal intensity of the liver relative to the portal vein or kidney can help radiologists assess adequacy of the hepatobiliary phase<sup>[34,38]</sup>. Specifically, brighter signal intensity of the liver parenchyma compared with the portal vein and kidney indicates an adequate hepatobiliary phase, while persistent contrast within the portal vein and brighter or equal signal intensity of the kidney compared with the liver parenchyma indicates an inadequate hepatobiliary phase<sup>[36,39]</sup> (Figures 3 and 4). Opacification of the biliary tree shows no correlation with the severity

of cirrhosis and cannot be used alone to evaluate adequacy of the hepatobiliary phase<sup>[48]</sup> (Figure 4).

The uptake of gadoteric acid does not depend only on the hepatic function but also on the hepatic blood flow<sup>[33]</sup>. Motosugi *et al.*<sup>[33]</sup> reported that most patients with Child Pugh Class A cirrhosis and inadequate hepatobiliary phase had considerable arterial-portal and portal-systemic shunts. The shunts decrease the hepatic blood flow and hepatic retention of gadoteric acid<sup>[33]</sup>. Other causes of reduced hepatobiliary phase enhancement include severe steatosis (Figure 5), hepatic fibrosis, and iron overload<sup>[54-57]</sup>. An inadequate hepatobiliary phase may impair detection and characterization of focal liver lesions because the contrast between focal liver lesions and the liver parenchyma is reduced<sup>[58]</sup>. These patients should be evaluated with alternative modalities, such as contrast-enhanced CT and contrast-enhanced ultrasound, in order to avoid misdiagnosis. To date, however, no liver function test can predict whether the hepatobiliary phase result will be adequate.

Recent studies have demonstrated that increasing the flip-angle from 10°-15° to 30°-40° can improve detection and conspicuity of focal hepatic lesion,



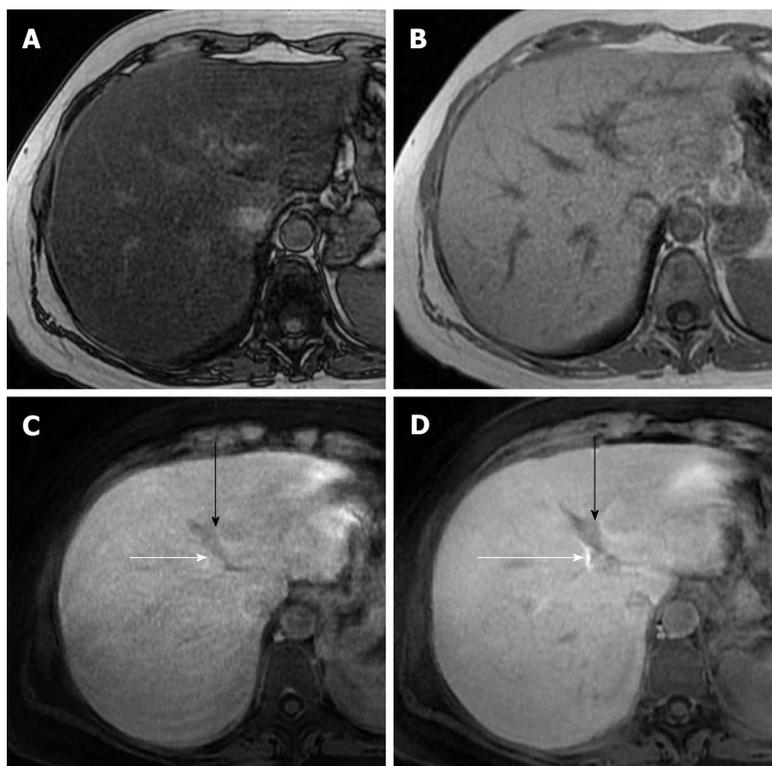

**Figure 5** Reduced hepatobiliary phase enhancement due to severe hepatic steatosis in a 42-year-old woman with hepatitis C virus-related chronic hepatitis. A, B: T1-weighted gradient-echo images show diffuse signal intensity decrease of the liver on out-of-phase (A) image compared with that on the in-phase image (B), indicating severe hepatic steatosis; C: On 10 min hepatobiliary phase, gadoteric acid enhanced magnetic resonance imaging, left portal vein (black arrow) shows iso- to hypointensity to liver parenchyma; D: On 20 min hepatobiliary phase left portal vein shows slight hypointensity to liver parenchyma. Enhancement of bile ducts (white arrows) is less intense on 10 min hepatobiliary phase than that on 20 min hepatobiliary phase, indicating delayed biliary elimination of gadoteric acid.

particularly of small lesions<sup>[44-46]</sup>. Larger flip angle maximizes T1-contrast and results in better differentiation between tissues with short T1-relaxation times, such as liver parenchyma with gadoteric acid uptake and tissues with long T1-relaxation times, such as lesions without functioning hepatocytes<sup>[59-61]</sup>. Larger flip angle, however, increases specific absorption rate (SAR) in patient tissue<sup>[59]</sup>.

## CONCLUSION

Gadoteric acid enhanced liver MRI is emerging as a powerful tool in the diagnostic workup of cirrhotic patients and provides unique information related to lesion vascularity and hepatobiliary function. Use of gadoteric acid improves detection and characterization of focal liver lesions, and hepatocellular uptake can be used as a measure of liver function. Thus, radiologists involved in liver imaging need to be familiar with the state-of-art MRI study protocol of the liver and the unique characteristics of gadoteric acid.

## REFERENCES

- 1 **Vogl TJ**, Kümmel S, Hammerstingl R, Schellenbeck M, Schumacher G, Balzer T, Schwarz W, Müller PK, Bechstein WO, Mack MG, Söllner O, Felix R. Liver tumors: comparison of MR imaging with Gd-EOB-DTPA and Gd-DTPA. *Radiology* 1996; **200**: 59-67 [PMID: 8657946]
- 2 **Di Martino M**, Marin D, Guerrisi A, Baski M, Galati F, Rossi M, Brozzetti S, Masciangelo R, Passariello R, Catalano C. Intraindividual comparison of gadoterate disodium-enhanced MR imaging and 64-section multidetector CT in the Detection of hepatocellular carcinoma in patients with cirrhosis. *Radiology* 2010; **256**: 806-816 [PMID: 20720069 DOI: 10.1148/radiol.10091334]
- 3 **Marin D**, Di Martino M, Guerrisi A, De Filippis G, Rossi M, Ginanni Corradini S, Masciangelo R, Catalano C, Passariello R. Hepatocellular carcinoma in patients with cirrhosis: qualitative comparison of gadobenate dimeglumine-enhanced MR imaging and multiphasic 64-section CT. *Radiology* 2009; **251**: 85-95 [PMID: 19332848 DOI: 10.1148/radiol.2511080400]
- 4 **Huppertz A**, Balzer T, Blakeborough A, Breuer J, Giovagnoni A, Heinz-Peer G, Laniado M, Manfredi RM, Mathieu DG, Mueller D, Reimer P, Robinson PJ, Strotzer M, Taupitz M, Vogl TJ. Improved detection of focal liver lesions at MR imaging: multicenter comparison of gadoteric acid-enhanced MR images with intraoperative findings. *Radiology* 2004; **230**: 266-275 [PMID: 14695400]
- 5 **Spinazzi A**, Lorusso V, Pirovano G, Kirchin M. Safety, tolerance, biodistribution, and MR imaging enhancement of the liver with gadobenate dimeglumine: results of clinical pharmacologic and pilot imaging studies in nonpatient and patient volunteers. *Acad Radiol* 1999; **6**: 282-291 [PMID: 10228617]
- 6 **Hamm B**, Staks T, Mühler A, Bollow M, Taupitz M, Frenzel T, Wolf KJ, Weinmann HJ, Lange L. Phase I clinical evaluation of Gd-EOB-DTPA as a hepatobiliary MR contrast agent: safety, pharmacokinetics, and MR imaging. *Radiology* 1995; **195**: 785-792 [PMID: 7754011]
- 7 **Huppertz A**, Haraida S, Kraus A, Zech CJ, Scheidler J, Breuer J, Helmberger TK, Reiser MF. Enhancement of focal liver lesions at gadoteric acid-enhanced MR imaging: correlation with histopathologic findings and spiral CT-initial observations.

- Radiology* 2005; **234**: 468-478 [PMID: 15591431]
- 8 **Filippone A**, Blakeborough A, Breuer J, Grazioli L, Gschwend S, Hammerstingl R, Heinz-Peer G, Kittner T, Laghi A, Leen E, Lencioni R, Lucidarme O, Rempik P, Robinson PJ, Ruehm SG, Schaefer F, Stoupis C, Tombach B, Valette PJ, Zech CJ, Huppertz A. Enhancement of liver parenchyma after injection of hepatocyte-specific MRI contrast media: a comparison of gadoteric acid and gadobenate dimeglumine. *J Magn Reson Imaging* 2010; **31**: 356-364 [PMID: 20099349 DOI: 10.1002/jmri.22054]
  - 9 **Tanimoto A**, Kuwatsuru R, Kadoya M, Ohtomo K, Hirohashi S, Murakami T, Hiramatsu K, Yoshikawa K, Katayama H. Evaluation of gadobenate dimeglumine in hepatocellular carcinoma: results from phase II and phase III clinical trials in Japan. *J Magn Reson Imaging* 1999; **10**: 450-460 [PMID: 10508308]
  - 10 **Tanimoto A**, Lee JM, Murakami T, Huppertz A, Kudo M, Grazioli L. Consensus report of the 2nd International Forum for Liver MRI. *Eur Radiol* 2009; **19** Suppl 5: S975-S989 [PMID: 19851766 DOI: 10.1007/s00330-009-1624-y]
  - 11 **Malone D**, Zech CJ, Ayuso C. Magnetic resonance imaging of the liver: consensus statement from the 1st International Primovist User Meeting. *European Radiology Supplements* 2008; **18**: 849-864
  - 12 **Zech CJ**, Bartolozzi C, Bioulac-Sage P, Chow PK, Forner A, Grazioli L, Huppertz A, Laumonier H, Min Lee J, Murakami T, Ricke J, Sirlin CB. Consensus report of the Fifth International Forum for Liver MRI. *AJR Am J Roentgenol* 2013; **201**: 97-107 [PMID: 23789662 DOI: 10.2214/AJR.12.9491]
  - 13 **Narita M**, Hatano E, Arizono S, Miyagawa-Hayashino A, Isoda H, Kitamura K, Taura K, Yasuchika K, Nitta T, Ikai I, Uemoto S. Expression of OATP1B3 determines uptake of Gd-EOB-DTPA in hepatocellular carcinoma. *J Gastroenterol* 2009; **44**: 793-798 [PMID: 19404564 DOI: 10.1007/s00535-009-0056-4]
  - 14 **Kitao A**, Matsui O, Yoneda N, Kozaka K, Kobayashi S, Koda W, Gabata T, Yamashita T, Kaneko S, Nakanuma Y, Kita R, Arii S. Hypervascular hepatocellular carcinoma: correlation between biologic features and signal intensity on gadoteric acid-enhanced MR images. *Radiology* 2012; **265**: 780-789 [PMID: 23175543 DOI: 10.1148/radiol.12120226]
  - 15 **Bartolozzi C**, Crocetti L, Lencioni R, Cioni D, Della Pina C, Campani D. Biliary and reticuloendothelial impairment in hepatocarcinogenesis: the diagnostic role of tissue-specific MR contrast media. *Eur Radiol* 2007; **17**: 2519-2530 [PMID: 17429640]
  - 16 **Lee MH**, Kim SH, Park MJ, Park CK, Rhim H. Gadoteric acid-enhanced hepatobiliary phase MRI and high-b-value diffusion-weighted imaging to distinguish well-differentiated hepatocellular carcinomas from benign nodules in patients with chronic liver disease. *AJR Am J Roentgenol* 2011; **197**: W868-W875 [PMID: 22021534 DOI: 10.2214/AJR.10.6237]
  - 17 **Cruite I**, Tang A, Sirlin CB. Imaging-based diagnostic systems for hepatocellular carcinoma. *AJR Am J Roentgenol* 2013; **201**: 41-55 [PMID: 23789657 DOI: 10.2214/AJR.13.10570]
  - 18 **Forner A**, Vilana R, Ayuso C, Bianchi L, Solé M, Ayuso JR, Boix L, Sala M, Varela M, Llovet JM, Brú C, Bruix J. Diagnosis of hepatic nodules 20 mm or smaller in cirrhosis: Prospective validation of the noninvasive diagnostic criteria for hepatocellular carcinoma. *Hepatology* 2008; **47**: 97-104 [PMID: 18069697]
  - 19 **Ahn SS**, Kim MJ, Lim JS, Hong HS, Chung YE, Choi JY. Added value of gadoteric acid-enhanced hepatobiliary phase MR imaging in the diagnosis of hepatocellular carcinoma. *Radiology* 2010; **255**: 459-466 [PMID: 20413759 DOI: 10.1148/radiol.10091388]
  - 20 **Seale MK**, Catalano OA, Saini S, Hahn PF, Sahani DV. Hepatobiliary-specific MR contrast agents: role in imaging the liver and biliary tree. *Radiographics* 2009; **29**: 1725-1748 [PMID: 19959518 DOI: 10.1148/rg.296095515]
  - 21 **Yamada A**, Hara T, Li F, Fujinaga Y, Ueda K, Kadoya M, Doi K. Quantitative evaluation of liver function with use of gadoteric acid-enhanced MR imaging. *Radiology* 2011; **260**: 727-733 [PMID: 21712472 DOI: 10.1148/radiol.11100586]
  - 22 **Cho SH**, Kang UR, Kim JD, Han YS, Choi DL. The value of gadoteric acid-enhanced MR imaging for predicting posthepatectomy liver failure after major hepatic resection: a preliminary study. *Eur J Radiol* 2011; **80**: e195-e200 [PMID: 21908121 DOI: 10.1016/j.ejrad.2011.08.008]
  - 23 **Geisel D**, Lüdemann L, Fröling V, Malinowski M, Stockmann M, Baron A, Gebauer B, Seehofer D, Prasad V, Denecke T. Imaging-based evaluation of liver function: comparison of <sup>99m</sup>Tc-mebrofenin hepatobiliary scintigraphy and Gd-EOB-DTPA-enhanced MRI. *Eur Radiol* 2015; **25**: 1384-1391 [PMID: 25447973 DOI: 10.1007/s00330-014-3536-8]
  - 24 **Van Beers BE**, Pastor CM, Hussain HK. Primovist, Eovist: what to expect? *J Hepatol* 2012; **57**: 421-429 [PMID: 22504332 DOI: 10.1016/j.jhep.2012.01.031]
  - 25 **Wald C**, Russo MW, Heimbach JK, Hussain HK, Pomfret EA, Bruix J. New OPTN/UNOS policy for liver transplant allocation: standardization of liver imaging, diagnosis, classification, and reporting of hepatocellular carcinoma. *Radiology* 2013; **266**: 376-382 [PMID: 23362092 DOI: 10.1148/radiol.12121698]
  - 26 **Ringe KI**, Husarik DB, Sirlin CB, Merkle EM. Gadoteric acid-enhanced MRI of the liver: part 1, protocol optimization and lesion appearance in the noncirrhotic liver. *AJR Am J Roentgenol* 2010; **195**: 13-28 [PMID: 20566794 DOI: 10.2214/AJR.10.4392]
  - 27 **Goshima S**, Kanematsu M, Kondo H, Watanabe H, Kawada H, Moriyama N, Bae KT. Evaluation of optimal scan delay for gadoteric acid-enhanced hepatic arterial phase MRI using MR fluoroscopic triggering and slow injection technique. *AJR Am J Roentgenol* 2013; **201**: 578-582 [PMID: 23971449 DOI: 10.2214/AJR.12.10034]
  - 28 **Goshima S**, Kanematsu M, Kondo H, Shiratori Y, Onozuka M, Moriyama N, Bae KT. Optimal acquisition delay for dynamic contrast-enhanced MRI of hypervascular hepatocellular carcinoma. *AJR Am J Roentgenol* 2009; **192**: 686-692 [PMID: 19234264 DOI: 10.2214/AJR.08.1255]
  - 29 **Rohrer M**, Bauer H, Mintorovitch J, Requardt M, Weinmann HJ. Comparison of magnetic properties of MRI contrast media solutions at different magnetic field strengths. *Invest Radiol* 2005; **40**: 715-724 [PMID: 16230904]
  - 30 **Pietryga JA**, Burke LM, Marin D, Jaffe TA, Bashir MR. Respiratory motion artifact affecting hepatic arterial phase imaging with gadoteric acid: examination recovery with a multiple arterial phase acquisition. *Radiology* 2014; **271**: 426-434 [PMID: 24475864 DOI: 10.1148/radiol.13131988]
  - 31 **Davenport MS**, Bashir MR, Pietryga JA, Weber JT, Khalatbari S, Hussain HK. Dose-toxicity relationship of gadoteric acid and transient severe respiratory motion artifact. *AJR Am J Roentgenol* 2014; **203**: 796-802 [PMID: 25055154 DOI: 10.2214/AJR.13.11587]
  - 32 **Earls JP**, Rofsky NM, DeCorato DR, Krinsky GA, Weinreb JC. Hepatic arterial-phase dynamic gadolinium-enhanced MR imaging: optimization with a test examination and a power injector. *Radiology* 1997; **202**: 268-273 [PMID: 8988222]
  - 33 **Motosugi U**, Ichikawa T, Sou H, Sano K, Ichikawa S, Tominaga L, Araki T. Dilution method of gadolinium ethoxybenzyl diethylenetriaminepentaacetic acid (Gd-EOB-DTPA)-enhanced magnetic resonance imaging (MRI). *J Magn Reson Imaging* 2009; **30**: 849-854 [PMID: 19787734 DOI: 10.1002/jmri.21913]
  - 34 **Czervionke LF**, Czervionke JM, Daniels DL, Haughton VM. Characteristic features of MR truncation artifacts. *AJR Am J Roentgenol* 1988; **151**: 1219-1228 [PMID: 3263776]
  - 35 **Haradome H**, Grazioli L, Tsunoo M, Tinti R, Frittoli B, Gambarini S, Morone M, Motosugi U, Colagrande S. Can MR fluoroscopic triggering technique and slow rate injection provide appropriate arterial phase images with reducing artifacts on gadoteric acid-DTPA (Gd-EOB-DTPA)-enhanced hepatic MR imaging? *J Magn Reson Imaging* 2010; **32**: 334-340 [PMID: 20677259 DOI: 10.1002/jmri.22241]
  - 36 **Tamada T**, Ito K, Sone T, Kanki A, Sato T, Higashi H. Gd-EOB-DTPA enhanced MR imaging: evaluation of biliary and renal excretion in normal and cirrhotic livers. *Eur J Radiol* 2011; **80**:

- e207-e211 [PMID: 20869827 DOI: 10.1016/j.ejrad.2010.08.033]
- 37 **Nakamura Y**, Toyota N, Date S, Oda S, Namimoto T, Yamashita Y, Beppu T, Awai K. Clinical significance of the transitional phase at gadoterate disodium-enhanced hepatic MRI for the diagnosis of hepatocellular carcinoma: preliminary results. *J Comput Assist Tomogr* 2011; **35**: 723-727 [PMID: 22082543 DOI: 10.1097/RCT.0b013e3182372c40]
- 38 LI-RADS algorithm, Atlas, and Lexicon. Available from: URL: [http://www.acr.org/media/ACR/Documents/PDF/QualitySafety/Resources/LIRADS/lirads\\_v20131\\_w\\_note.pdf](http://www.acr.org/media/ACR/Documents/PDF/QualitySafety/Resources/LIRADS/lirads_v20131_w_note.pdf)
- 39 **Tamada T**, Ito K, Sone T, Yamamoto A, Yoshida K, Kakuba K, Tanimoto D, Higashi H, Yamashita T. Dynamic contrast-enhanced magnetic resonance imaging of abdominal solid organ and major vessel: comparison of enhancement effect between Gd-EOB-DTPA and Gd-DTPA. *J Magn Reson Imaging* 2009; **29**: 636-640 [PMID: 19243060 DOI: 10.1002/jmri.21689]
- 40 **Tamada T**, Ito K, Yoshida K, Sone T, Murakami K, Kanki A, Watanabe S, Higashi H, Yamashita T. T2-weighted magnetic resonance imaging of the liver: evaluation of the effect in signal intensity after Gd-EOB-DTPA enhancement. *J Comput Assist Tomogr* 2010; **34**: 182-186 [PMID: 20351500 DOI: 10.1097/RCT.0b013e3181bc961b]
- 41 **Muhi A**, Ichikawa T, Motosugi U, Sou H, Sano K, Araki T. Diffusion- and T2-weighted MR imaging of the liver: effect of intravenous administration of gadoteric acid disodium. *Magn Reson Med Sci* 2012; **11**: 185-191 [PMID: 23037563]
- 42 **Choi JS**, Kim MJ, Choi JY, Park MS, Lim JS, Kim KW. Diffusion-weighted MR imaging of liver on 3.0-Tesla system: effect of intravenous administration of gadoteric acid disodium. *Eur Radiol* 2010; **20**: 1052-1060 [PMID: 19915849 DOI: 10.1007/s00330-009-1651-8]
- 43 **Hwang J**, Kim YK, Jeong WK, Choi D, Rhim H, Lee WJ. Nonhypervascular Hypointense Nodules at Gadoteric Acid-enhanced MR Imaging in Chronic Liver Disease: Diffusion-weighted Imaging for Characterization. *Radiology* 2015; **276**: 137-146 [PMID: 25734551 DOI: 10.1148/radiol.15141350]
- 44 **Kim YK**, Lee WJ, Park MJ, Kim SH, Rhim H, Choi D. Hypovascular hypointense nodules on hepatobiliary phase gadoteric acid-enhanced MR images in patients with cirrhosis: potential of DW imaging in predicting progression to hypervascular HCC. *Radiology* 2012; **265**: 104-114 [PMID: 22891358]
- 45 **Kim YK**, Kim CS, Han YM, Lee YH. Detection of liver malignancy with gadoteric acid-enhanced MRI: is addition of diffusion-weighted MRI beneficial? *Clin Radiol* 2011; **66**: 489-496 [PMID: 21367403 DOI: 10.1016/j.crad.2010.09.007]
- 46 **Di Martino M**, Di Miscio R, De Filippis G, Lombardo CV, Saba L, Geiger D, Catalano C. Detection of small ( $\leq 2$  cm) HCC in cirrhotic patients: added value of diffusion MR-imaging. *Abdom Imaging* 2013; **38**: 1254-1262 [PMID: 23857505 DOI: 10.1007/s00261-013-0009-5]
- 47 **Ishak K**, Baptista A, Bianchi L, Callea F, De Groote J, Gudat F, Denk H, Desmet V, Korb G, MacSween RN. Histological grading and staging of chronic hepatitis. *J Hepatol* 1995; **22**: 696-699 [PMID: 7560864]
- 48 **Annet L**, Materne R, Danse E, Jamart J, Horsmans Y, Van Beers BE. Hepatic flow parameters measured with MR imaging and Doppler US: correlations with degree of cirrhosis and portal hypertension. *Radiology* 2003; **229**: 409-414 [PMID: 12970464]
- 49 **Tamada T**, Ito K, Higaki A, Yoshida K, Kanki A, Sato T, Higashi H, Sone T. Gd-EOB-DTPA-enhanced MR imaging: evaluation of hepatic enhancement effects in normal and cirrhotic livers. *Eur J Radiol* 2011; **80**: e311-e316 [PMID: 21315529]
- 50 **Cruite I**, Schroeder M, Merkle EM, Sirlin CB. Gadoteric acid disodium-enhanced MRI of the liver: part 2, protocol optimization and lesion appearance in the cirrhotic liver. *AJR Am J Roentgenol* 2010; **195**: 29-41 [PMID: 20566795 DOI: 10.2214/AJR.10.4538]
- 51 **van Kessel CS**, Veldhuis WB, van den Bosch MA, van Leeuwen MS. MR liver imaging with Gd-EOB-DTPA: a delay time of 10 minutes is sufficient for lesion characterisation. *Eur Radiol* 2012; **22**: 2153-2160 [PMID: 22645040 DOI: 10.1007/s00330-012-2486-2]
- 52 **Tschirch FT**, Struwe A, Petrowsky H, Kakales I, Marincek B, Weishaupt D. Contrast-enhanced MR cholangiography with Gd-EOB-DTPA in patients with liver cirrhosis: visualization of the biliary ducts in comparison with patients with normal liver parenchyma. *Eur Radiol* 2008; **18**: 1577-1586 [PMID: 18369632]
- 53 **Lee NK**, Kim S, Kim GH, Heo J, Seo HI, Kim TU, Kang DH. Significance of the "delayed hyperintense portal vein sign" in the hepatobiliary phase MRI obtained with Gd-EOB-DTPA. *J Magn Reson Imaging* 2012; **36**: 678-685 [PMID: 22649000 DOI: 10.1002/jmri.23700]
- 54 **Watanabe H**, Kanematsu M, Goshima S, Kondo H, Onozuka M, Moriyama N, Bae KT. Staging hepatic fibrosis: comparison of gadoteric acid disodium-enhanced and diffusion-weighted MR imaging—preliminary observations. *Radiology* 2011; **259**: 142-150 [PMID: 21248234 DOI: 10.1148/radiol.10100621]
- 55 **Feier D**, Balassy C, Bastati N, Stift J, Badaea R, Ba-Ssalamah A. Liver fibrosis: histopathologic and biochemical influences on diagnostic efficacy of hepatobiliary contrast-enhanced MR imaging in staging. *Radiology* 2013; **269**: 460-468 [PMID: 23878281 DOI: 10.1148/radiol.13122482]
- 56 **Onishi H**, Theisen D, Dietrich O, Reiser MF, Zech CJ. Hepatic steatosis: effect on hepatocyte enhancement with gadoteric acid disodium-enhanced liver MR imaging. *J Magn Reson Imaging* 2014; **39**: 42-50 [PMID: 24339365 DOI: 10.1002/jmri.24136]
- 57 **Choi JY**, Lee JM, Sirlin CB. CT and MR imaging diagnosis and staging of hepatocellular carcinoma: part II. Extracellular agents, hepatobiliary agents, and ancillary imaging features. *Radiology* 2014; **273**: 30-50 [PMID: 25247563 DOI: 10.1148/radiol.14132362]
- 58 **Higaki A**, Tamada T, Sone T, Kanki A, Sato T, Tanimoto D, Higashi H, Ito K. Potential clinical factors affecting hepatobiliary enhancement at Gd-EOB-DTPA-enhanced MR imaging. *Magn Reson Imaging* 2012; **30**: 689-693 [PMID: 22459437 DOI: 10.1016/j.mri.2012.01.004]
- 59 **Bashir MR**, Merkle EM. Improved liver lesion conspicuity by increasing the flip angle during hepatocyte phase MR imaging. *Eur Radiol* 2011; **21**: 291-294 [PMID: 20686771 DOI: 10.1007/s00330-010-1917-1]
- 60 **Haradome H**, Grazioli L, Al manea K, Tsunoo M, Motosugi U, Kwee TC, Takaraha T. Gadoteric acid disodium-enhanced hepatocyte phase MRI: can increasing the flip angle improve focal liver lesion detection? *J Magn Reson Imaging* 2012; **35**: 132-139 [PMID: 21960465 DOI: 10.1002/jmri.22805]
- 61 **Cho ES**, Yu JS, Park AY, Woo S, Kim JH, Chung JJ. Feasibility of 5-minute delayed transition phase imaging with 30° flip angle in gadoteric acid-enhanced 3D gradient-echo MRI of liver, compared with 20-minute delayed hepatocyte phase MRI with standard 10° flip angle. *AJR Am J Roentgenol* 2015; **204**: 69-75 [PMID: 25539239 DOI: 10.2214/AJR.13.11903]

**P- Reviewer:** De Robertis R, Sirlin R **S- Editor:** Yu J  
**L- Editor:** Filipodia **E- Editor:** Zhang DN





Published by **Baishideng Publishing Group Inc**

8226 Regency Drive, Pleasanton, CA 94588, USA

Telephone: +1-925-223-8242

Fax: +1-925-223-8243

E-mail: [bpgoffice@wjgnet.com](mailto:bpgoffice@wjgnet.com)

Help Desk: <http://www.wjgnet.com/esps/helpdesk.aspx>

<http://www.wjgnet.com>



ISSN 1007-9327



9 771007 932045