

# World Journal of *Gastrointestinal Surgery*

*World J Gastrointest Surg* 2017 December 27; 9(12): 233-292



### REVIEW

- 233 Advances and challenges in laparoscopic surgery in the management of hepatocellular carcinoma  
*Ziogas IA, Tsoulfas G*
- 246 Role of oral antibiotics for prophylaxis against surgical site infections after elective colorectal surgery  
*Cawich SO, Teelucksingh S, Hassranah S, Naraynsingh V*

### ORIGINAL ARTICLE

#### Retrospective Study

- 256 Hepatocellular carcinoma with child Pugh-A Cirrhosis treated with stereotactic body radiotherapy  
*Hasan S, Thai N, Uemura T, Kudithipudi V, Renz P, Abel S, Kirichenko AV*
- 264 Utility of single-incision totally extraperitoneal inguinal hernia repair with intraperitoneal inspection  
*Yamamoto M, Urushihara T, Itamoto T*

#### Clinical Practice Study

- 270 Risk factors for pancreatic fistula following pancreaticoduodenectomy: A retrospective study in a Thai tertiary center  
*Rungsakulkij N, Mingphruedhi S, Tangtawee P, Krutsri C, Muangkaew P, Suragul W, Tannaphai P, Aeesoa S*

### CASE REPORT

- 281 Surgically treated diaphragmatic perforation after radiofrequency ablation for hepatocellular carcinoma  
*Nagasu S, Okuda K, Kuromatsu R, Nomura Y, Torimura T, Akagi Y*
- 288 Ectopic gastrointestinal variceal bleeding with portal hypertension  
*Minowa K, Komatsu S, Takashina K, Tanaka S, Kumano T, Imura K, Shimomura K, Ikeda J, Taniguchi F, Ueshima Y, Lee T, Ikeda E, Otsuji E, Shioaki Y*

**ABOUT COVER**

Editorial Board Member of *World Journal of Gastrointestinal Surgery*, Jean-Francois Gigot, MD, Professor, Department of Abdominal Surgery and Transplantation, Saint-Luc University Hospital, Brussels 101200, Belgium

**AIM AND SCOPE**

*World Journal of Gastrointestinal Surgery* (*World J Gastrointest Surg*, *WJGS*, online ISSN 1948-9366, DOI: 10.4240) is a peer-reviewed open access academic journal that aims to guide clinical practice and improve diagnostic and therapeutic skills of clinicians.

*WJGS* covers topics concerning micro-invasive surgery; laparoscopy; hepatic, biliary, pancreatic and splenic surgery; surgical nutrition; portal hypertension, as well as associated subjects. The current columns of *WJGS* include editorial, frontier, diagnostic advances, therapeutics advances, field of vision, mini-reviews, review, topic highlight, medical ethics, original articles, case report, clinical case conference (Clinicopathological conference), and autobiography. Priority publication will be given to articles concerning diagnosis and treatment of gastrointestinal surgery diseases. The following aspects are covered: Clinical diagnosis, laboratory diagnosis, differential diagnosis, imaging tests, pathological diagnosis, molecular biological diagnosis, immunological diagnosis, genetic diagnosis, functional diagnostics, and physical diagnosis; and comprehensive therapy, drug therapy, surgical therapy, interventional treatment, minimally invasive therapy, and robot-assisted therapy.

We encourage authors to submit their manuscripts to *WJGS*. We will give priority to manuscripts that are supported by major national and international foundations and those that are of great basic and clinical significance.

**INDEXING/ABSTRACTING**

*World Journal of Gastrointestinal Surgery* is now indexed in Emerging Sources Citation Index (Web of Science), PubMed, and PubMed Central.

**FLYLEAF**

**I-III Editorial Board**

**EDITORS FOR THIS ISSUE**

**Responsible Assistant Editor:** *Xiang Li*  
**Responsible Electronic Editor:** *Ya-Jing Lu*  
**Proofing Editor-in-Chief:** *Lian-Sheng Ma*

**Responsible Science Editor:** *Li-Jun Cui*  
**Proofing Editorial Office Director:** *Xiu-Xia Song*

**NAME OF JOURNAL**  
*World Journal of Gastrointestinal Surgery*

**ISSN**  
 ISSN 1948-9366 (online)

**LAUNCH DATE**  
 November 30, 2009

**FREQUENCY**  
 Monthly

**EDITOR-IN-CHIEF**  
**Timothy M Pawlik, MD, Director, Professor,** Department of Surgery, Johns Hopkins University, School of Medical, Baltimore, MD 21287, United States

**EDITORIAL BOARD MEMBERS**  
 All editorial board members resources online at <http://www.wjgnet.com/1948-9366/editorialboard.htm>

**EDITORIAL OFFICE**  
 Xiu-Xia Song, Director

*World Journal of Gastrointestinal Surgery*  
 Baishideng Publishing Group Inc  
 7901 Stoneridge Drive, Suite 501,  
 Pleasanton, CA 94588, USA  
 Telephone: +1-925-2238242  
 Fax: +1-925-2238243  
 E-mail: [editorialoffice@wjgnet.com](mailto:editorialoffice@wjgnet.com)  
 Help Desk: <http://www.f6publishing.com/helpdesk>  
<http://www.wjgnet.com>

**PUBLISHER**  
 Baishideng Publishing Group Inc  
 7901 Stoneridge Drive, Suite 501,  
 Pleasanton, CA 94588, USA  
 Telephone: +1-925-2238242  
 Fax: +1-925-2238243  
 E-mail: [bpgoffice@wjgnet.com](mailto:bpgoffice@wjgnet.com)  
 Help Desk: <http://www.f6publishing.com/helpdesk>  
<http://www.wjgnet.com>

**PUBLICATION DATE**  
 December 27, 2017

**COPYRIGHT**  
 © 2017 Baishideng Publishing Group Inc. Articles published by this Open-Access journal are distributed under the terms of the Creative Commons Attribution Non-commercial License, which permits use, distribution, and reproduction in any medium, provided the original work is properly cited, the use is non commercial and is otherwise in compliance with the license.

**SPECIAL STATEMENT**  
 All articles published in journals owned by the Baishideng Publishing Group (BPG) represent the views and opinions of their authors, and not the views, opinions or policies of the BPG, except where otherwise explicitly indicated.

**INSTRUCTIONS TO AUTHORS**  
<http://www.wjgnet.com/bpg/gerinfo/204>

**ONLINE SUBMISSION**  
<http://www.f6publishing.com>

## Advances and challenges in laparoscopic surgery in the management of hepatocellular carcinoma

Ioannis A Ziogas, Georgios Tsoulfas

Ioannis A Ziogas, Medical School, Aristotle University of Thessaloniki, Thessaloniki 54453, Greece

Georgios Tsoulfas, Associate Professor of Surgery, 1<sup>st</sup> Department of Surgery, Aristotle University of Thessaloniki, Thessaloniki 54453, Greece

ORCID number: Ioannis A Ziogas (0000-0002-6742-6909); Georgios Tsoulfas (0000-0001-5043-7962).

**Author contributions:** Ziogas IA and Tsoulfas G contributed to all aspects of this work.

**Conflict-of-interest statement:** The authors declare no conflict of interests for this article.

**Open-Access:** This article is an open-access article which was selected by an in-house editor and fully peer-reviewed by external reviewers. It is distributed in accordance with the Creative Commons Attribution Non Commercial (CC BY-NC 4.0) license, which permits others to distribute, remix, adapt, build upon this work non-commercially, and license their derivative works on different terms, provided the original work is properly cited and the use is non-commercial. See: <http://creativecommons.org/licenses/by-nc/4.0/>

**Manuscript source:** Invited Manuscript

**Correspondence to:** Georgios Tsoulfas, MD, PhD, 1<sup>st</sup> Department of Surgery, Aristotle University of Thessaloniki, 66 Tsimiski Street, Thessaloniki 54453, Greece. [tsoulfasg@auth.gr](mailto:tsoulfasg@auth.gr)  
Telephone: +30-69-71895190  
Fax: +30-23-10332022

Received: September 19, 2017

Peer-review started: September 21, 2017

First decision: October 31, 2017

Revised: November 4, 2017

Accepted: December 5, 2017

Article in press: December 5, 2017

Published online: December 27, 2017

### Abstract

Hepatocellular carcinoma is the fifth most common

malignancy and the third most common cause of cancer-related mortality worldwide. From the wide variety of treatment options, surgical resection and liver transplantation are the only therapeutic ones. However, due to shortage of liver grafts, surgical resection is the most common therapeutic modality implemented. Owing to rapid technological development, minimally invasive approaches have been incorporated in liver surgery. Liver laparoscopic resection has been evaluated in comparison to the open technique and has been shown to be superior because of the reported decrease in surgical incision length and trauma, blood loss, operating theatre time, postsurgical pain and complications, R0 resection, length of stay, time to recovery and oral intake. It has been reported that laparoscopic excision is a safe and feasible approach with near zero mortality and oncologic outcomes similar to open resection. Nevertheless, current indications include solid tumors in the periphery < 5 cm, especially in segments II through VI, while according to the consensus laparoscopic major hepatectomy should only be performed by surgeons with high expertise in laparoscopic and hepatobiliary surgery in tertiary centers. It is necessary for a surgeon to surpass the 60-cases learning curve observed in order to accomplish the desirable outcomes and preserve patient safety. In this review, our aim is to thoroughly describe the general principles and current status of laparoscopic liver resection for hepatocellular carcinoma, as well as future prospects.

**Key words:** Hepatocellular carcinoma; Laparoscopic liver resection; Minimally invasive surgery; Laparoscopic hepatectomy; Liver malignant disease; Surgical excision

© **The Author(s) 2017.** Published by Baishideng Publishing Group Inc. All rights reserved.

**Core tip:** Hepatocellular carcinoma is the most common primary malignant tumor of the liver and fifth most common malignancy worldwide. Surgical resection is the therapeutic treatment of choice and its laparoscopic version has come into play since 1992. Several matched comparative studies reported its superiority over open

resection regarding operating theatre time and hospital stay, blood loss, need for transfusion and postsurgical opioid analgesics, postoperative pain, morbidity, R0 resection, time to recuperation, time to oral intake and stress response. The high costs of the procedure are offset by the decrease in the length of the operation and hospital stay, while in experienced hands conversion rates and morbidity are even more diminished. Laparoscopic and robotic liver resection is a continuously evolving field of minimally invasive liver surgery with a very promising future.

Ziogas IA, Tsoulfas G. Advances and challenges in laparoscopic surgery in the management of hepatocellular carcinoma. *World J Gastrointest Surg* 2017; 9(12): 233-245 Available from: URL: <http://www.wjgnet.com/1948-9366/full/v9/i12/233.htm> DOI: <http://dx.doi.org/10.4240/wjgs.v9.i12.233>

## INTRODUCTION

Although research in oncology and surgery has achieved some major milestones, hepatocellular carcinoma (HCC) still represents the fifth most common malignant tumor and the third most common cause of mortality related to cancer in the world<sup>[1]</sup>. In comparison with other malignant cancers, there is a wide variety of treatments in the armamentarium of surgeons, oncologists and radiologists, such as surgical resection, liver transplantation, chemoembolization, microwave and radiofrequency ablation, or even chemotherapy with sorafenib. However, before deciding on which method to choose from, clinicians ought to first define the clinical stage of the patient's HCC, which also defines the prognosis.

Especially for HCC, the three important factors determining the patient's survival are the tumor's characteristics (size, invasion of the vessels, number of nodules), the patient's physiologic reserve (for instance, Eastern Cooperative Oncology Group performance status) and the ability of the liver to function properly (Child-Pugh score)<sup>[2-4]</sup>. In addition, the issue still remains that there is lack of a common language in terms of HCC staging. Histopathology should also be taken into consideration when it comes to staging a type of cancer, and thus a variety of HCC staging systems, such as the Japanese Integrated Staging score, have adopted the American Joint Committee on Cancer TNM staging system<sup>[5]</sup>. One significant limitation of this system is the fact that it cannot incorporate the unresectable HCCs, because when relying primarily on the pathological characteristics of the tumor, it is a prerequisite that a surgical specimen is needed. Moreover, it does not include two of the three major survival factors mentioned above: physiologic reserve and liver function.

The staging system that seems to be the most inclusive, as well as the most widely verified, is the

Barcelona Clinic Liver Cancer (commonly known as BCLC) staging system<sup>[6]</sup>. Based on this system, HCC patients are classified into subgroups based on their malignancy's characteristics, the function of the liver and their health in general, and each subgroup is allocated to a different treatment modality according to the treatment algorithm (Figure 1)<sup>[7]</sup>. On the other hand, a study ranking the different staging systems as to their prognostic value and patient survival, reported the superiority of the Cancer of the Liver Italian Program (commonly known as CLIP) classification and the Chinese University Prognostic Index (commonly known as CUPI)<sup>[8]</sup>. Although these staging systems differ to a great extent, mostly due to the geographical variation and etiologies of the different HCCs, the EASL-EORTC guidelines suggest that the BCLC classification should be followed when it comes to the management of HCC<sup>[9]</sup>.

In this review, our aim is to thoroughly present the current knowledge around laparoscopic hepatectomy, with a special interest on the indications, general principles and technique, as well as its envisioned future.

### **Indications for surgical resection for HCC**

The fact that HCC arises mostly in a cirrhotic liver, means that any type of treatment of the tumor has to account for factors related to hepatic quality and function. Regarding the liver-related factors, both quantity and quality of the future liver remnant (FLR) should be taken into consideration before performing an excision. One way to achieve hepatic hypertrophy, to ensure adequate liver mass posthepatectomy, is portal vein embolization (PVE), which improves the FLR of the side not embolized<sup>[10]</sup>. Another important factor is the preoperative liver function status, which can be evaluated by the Child-Pugh classification system (class A patients are suitable for hepatectomy, while class B or C patients are more prone to major complications after surgery due to liver dysfunction)<sup>[11]</sup>. Nevertheless, a significant contraindication to hepatectomy is high grade portal hypertension, which could be assessed either invasively by measuring hepatic venous pressure gradient (HVPG)<sup>[12,13]</sup> or noninvasively by measuring the platelet count<sup>[14]</sup>.

The mostly studied tumor-related issues that determine the indications for liver surgical resection are tumor size, number of tumors and vascular invasion. Size alone is not a determining factor for patient survival after surgery, as it has been shown that excision of tumors larger than 10 cm may exhibit equal survival to those smaller than 10 cm, provided that the FLR is sufficient and there is insignificant vascular invasion<sup>[15]</sup>. Additionally, the management of multinodular HCC is still under discussion, with tumors arising in the cirrhotic liver due to the "field effect" showing improved survival posthepatectomy, in contrast to intrahepatic metastases, which usually present as a sizeable lesion encircled by satellite minor tumor masses<sup>[16,17]</sup>. Last but not least, it is generally accepted that significant invasion of major vessels remains an important contraindication to surgical



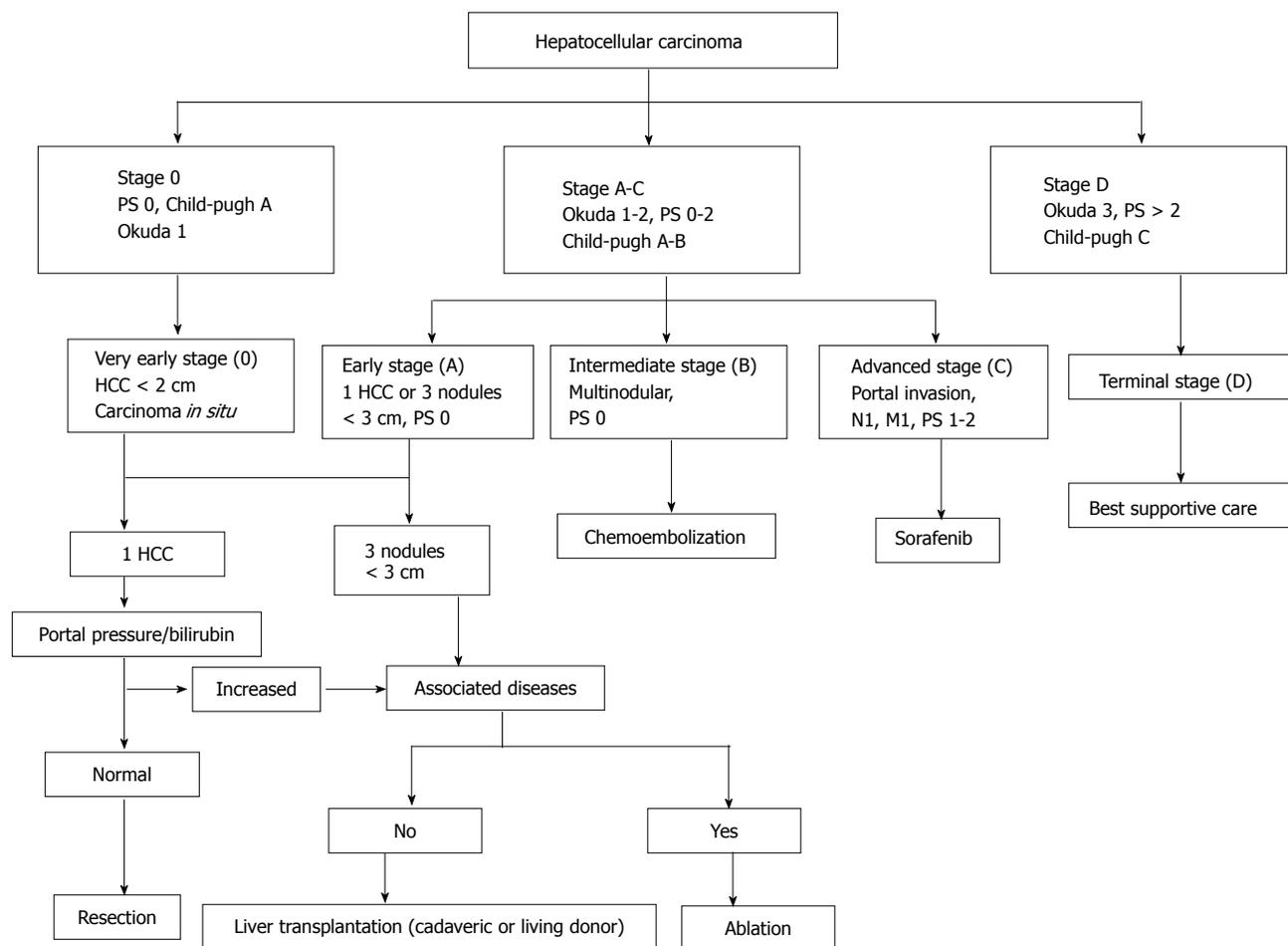

**Figure 1** Barcelona Clinic Liver Cancer staging system and treatment algorithm. M: Metastases; N: Nodules; PS: Performance status; HCC: Hepatocellular carcinoma.

resection owing to worse prognosis and early disease recurrence<sup>[18]</sup>.

**Laparoscopic liver resection in general**

To begin with, there are some challenges in the wider application of laparoscopic surgery. The first one is the loss of tactile sense, such as the margins and staging, but this could be helped by the use of laparoscopic ultrasound and hand-assisted techniques. Another obstacle is that of limited access and instrumentation, which could be solved by hand-assisted maneuvers and improved retractors. The question of bleeding control, while always a significant threat with the liver, can be addressed with devices such as the harmonic scalpel, the vascular stapler and the LigaSure device. In addition, other issues to be addressed include time and money, port side metastases and gas embolism.

Although many studies that compare laparoscopic liver resection (LLR) to open liver resection (OLR) have been carried out to date<sup>[19]</sup>, only one of them was a randomized controlled trial<sup>[20]</sup>. Despite that, there has been an effort to progress over time from benign to malignant lesions, from smaller to bigger and from normal liver over to the cirrhotic one, by carefully selecting suitable candidates.

Currently, peripheral tumors (segments II, III, IV

b, V and VI) are easier to resect laparoscopically<sup>[21]</sup>. Regarding larger and deeper located tumors, or those located superiorly or posteriorly, which are more difficult to excise, despite the fact that LLR can be implemented<sup>[22-24]</sup>, it is advisable that hand-assisted or a hybrid technique (laparoscopic-assisted open) are performed<sup>[25]</sup>. On the whole, LLR is currently indicated, especially for solitary HCCs, 5 cm or less, located in the periphery of the liver, especially in segments II through VI, that allow a wedge excision or a segmentectomy<sup>[19,26]</sup>.

**Current status of laparoscopic liver resection for HCC**

According to Nguyen and Geller from 1992, when the first LLR was performed till 2009, about 2804 LLRs have been carried out. Half of them involved malignant lesions, while 45% were benign and about 1.7% live donor hepatectomies, with the remaining being undetermined<sup>[26]</sup>. Regarding the technique used 75% were completely laparoscopic, 17% were hand-assisted and about 2% were hybrid, while as it pertains to the resected specimen 45% of them were wedge or segment resections, 20% were anatomic left lateral sectionectomies and 9% were right and 7% were left hepatectomies<sup>[26]</sup>.

Significantly, only a small percentage of the laparoscopic procedures were converted to open (4.1%) and to

hand-assisted (0.7%).

### Safety

LLR is generally thought of as a safe and feasible operation<sup>[27,28]</sup>. A previously published world review<sup>[26]</sup> reported a clearly low rate of mortality (0.3%), without any deaths occurring during the procedure. The most common causes of death were liver dysfunction, multiple organ failure, delirium tremens and hemorrhage. Morbidity, on the other hand, was 10.5%, with postoperative bile leak being the most common complication (1.5%), followed by transient liver failure and liver abscess, as well as bleeding, surgical site infection and collection of fluid inside the abdominal cavity. These low rates could possibly be attributed to several factors, though.

It is clear that careful patient selection and high surgical expertise play important roles. Apart from that, the utilization of the hand-assisted method may decrease bleeding more quickly through direct pressure, while laparoscopic sutures could be more safely executed, thus rendering more difficult cases feasible<sup>[29]</sup>. Moreover, although keeping a low pressure pneumoperitoneum reduces the incidence of air embolism, if it is increased it can be efficacious in reducing venous leakage<sup>[29]</sup>.

The positive effects of pneumoperitoneum do not stop there, as it is helpful in achieving optimal visualization and as a result bloodless parenchymal transection, which decreases the risk of major hemorrhage and the requirements of blood transfusion, therefore also avoiding the unspecified immunosuppression which increases morbidity and cancer recurrence<sup>[30]</sup>. In addition, a recent meta-analysis reported lower loss of blood and decreased need for transfusion, rapid recovery and significantly decreased postoperative pain<sup>[31]</sup>. Finally, data suggest that complications are going to decrease more as the surgeon becomes more experienced.

### Operative time

In general, operating time, just as blood loss, is quite challenging to calculate due to the high heterogeneity among the wide range of procedures being performed. Despite this, the world review reported that the operating time may vary from 99 min to 331 min<sup>[26]</sup>, while Soubrane *et al.*<sup>[30]</sup> estimated a median operating time of 3 h. Similarly, Cannon *et al.*<sup>[29]</sup> found that for their first 100 patients, the operative time was also 3 h, but as surgeons gained more experience, the time went down to around 2 h for their most recent 100 patients. On the contrary, a meta-analysis of 26 studies showed a significantly increased procedure time as to the open approach<sup>[32]</sup>.

As a matter of fact, OLR involves a larger incision, which needs extra time to be closed; hence, when surgeons become even more expert in this field of hepatobiliary surgery, LLR is not going to be that much more time-consuming. Another meta-analysis found out no difference between LLR and OLR regarding the operative time<sup>[28]</sup>, suggesting that only a minor variance

exists. Obviously, the critical factor regarding operative time is the learning curve, something which will also change again in the future as these procedures become more established and they move from the level of the attending to the level of the fellow, and potentially even to the senior resident.

### Length of hospital stay

As expected, laparoscopic procedures show a remarkable decrease not only in blood loss and postoperative pain, but also in the length of hospital stay. Specifically, the estimated time for hospital stay is around 2.9 d<sup>[29]</sup>, which is obviously lower than that of the OLR; interestingly, Simillis *et al.*<sup>[28]</sup> reported a decrease of about 2.6 d in patients treated with LLR compared to those undergoing OLR. The world review<sup>[26]</sup> exhibited a range between 1.2 d to 15.3 d for LLR, which again was proven to be lower than that of OLR. This variance, though, may be due to nuances among the healthcare providers and cultural habits, as well as due to the fact that some studies included liver cyst excisions, while others did not. This kind of cultural bias tends to play a key role in determining the length of the hospital stay as it ranges only between 1.9 d to 4 d in the United States, while in Europe it is about 3.5 d to 10 d and in Asia 4 d to 20 d for LLR; even so, a constant decrease of about 50% was observed in LLR when compared to OLR<sup>[33]</sup>.

### Efficiency

At first, there was great concern regarding LLR and the risk of positive margins, potential tumor seeding and port-site metastasis, which impeded its wide implementation. The results reported by Nguyen *et al.*<sup>[26]</sup> state categorically that there is no reason for not adopting LLR, as resection with tumor-free margins can be accomplished, and neither significant tumor seeding nor port-site cancer recurrence have ever been reported. The only exception is a patient whose renal cell carcinoma ruptured before the operation, which clearly had nothing to do with the LLR<sup>[34]</sup>. Moreover, both approaches are equal in terms of oncological survival outcomes<sup>[26]</sup>.

Many studies including patients with HCC or colorectal metastases reported promising survival rates; and, specifically the 5-year survival for colorectal metastases to the liver ranged between 50%-64%, while R0 excision percentages were about the same as those of OLR<sup>[21,35]</sup>. As to HCC, a study showed that 1-, 3- and 5-year survival rates were 95.4%, 67.5% and 56.2%, respectively, after LLR vs 100%, 73.8% and 53.8% after OLR<sup>[36]</sup>. Soubrane *et al.*<sup>[30]</sup> also published a LLR study, in which they achieved R0 marginal resection in 92% of their patients, while 1-, 3- and 5-year overall survival was 90.3%, 70.1% and 65.9%, respectively, and 1-, 3- and 5-year progression-free survival was 85.2%, 55.9% and 40.4%, respectively. In this study, they also proved that LLR fulfills the criteria established by the EASL-EORTC guidelines; hence, it should be used widely for the resection of HCC.

### Conversion

Laparoscopic liver resection can be converted to laparotomy if the anatomy is not clear or so as not to endanger patient safety. Although some studies report a high rate of conversion of 13%-17%<sup>[30,37]</sup>, generally rates tend to be as low as about 4%-7%<sup>[26,38-40]</sup>. Excessive bleeding is the most common cause of conversion, while adhesions, gas embolism, poor visualization and anatomic disorientation or nearby large vessels are some other common causes<sup>[26,37,39,40]</sup>. Resection of postero-superior segments was found to be an independent factor for conversion, as indicated by a multivariate analysis; major hepatectomy was another significant factor for conversion vs minor hepatectomy<sup>[39]</sup>. It would be wrong not to mention the relationship between conversion and learning curve. The considerable learning curve indicates that less experienced surgeons may not be able to deal with the numerous difficulties a LLR involves; hence, it has been observed that only after performing about 60 LLRs will the risk of converting LLR to OLR decrease<sup>[41]</sup>.

It is obvious that when a laparoscopic procedure is converted to open, every advantage of the laparoscopic technique is immediately lost. This does not mean, though, that the surgeon should exceed his/her level of competency in order to avoid a conversion, because if it is delayed in some challenging cases, length of hospital stay may increase and complications may be more numerous and devastating<sup>[42]</sup>. As a result, the hepatobiliary surgeon must first become competent enough in performing LLR, so as to know when to convert or not.

The main reason for conversion, as mentioned previously, has been bleeding. In order to laparoscopically deal with major hemorrhage, the surgeon can intermittently use the Pringle maneuver, compress with gauzes, use clips or staplers or even the hand-assisted approach<sup>[43,44]</sup>. It is generally advisable that in case of acute bleeding, laparoscopic sutures should be placed after snatching the vessel, which can lead to less blood loss during conversion, and then saline solution should be used in the abdominal cavity when the converting incision is made<sup>[39]</sup>. The hand-assisted technique is an "in-between" technique used when there is an urgent need to stop bleeding and the decision to convert or not has not yet been made. The other important cause of conversion, gas embolism, can be managed by shifting the operating table into the Trendelenburg position, which increases central venous pressure in case of a damaged vessel<sup>[45]</sup>. Finally, when resecting a lesion in a postero-superior segment, which represents a higher risk of conversion, robotic-assisted resection is suggested to decrease the risk of conversion<sup>[39]</sup>; however, a systematic review reported a 6.6% rate of conversion for the robotic procedure<sup>[46]</sup> and, thus, more research is necessary.

### Comparison with the open technique

When comparing techniques, it is important to ensure patient similarity between the different groups. Aiming to prove the advantages of a laparoscopic approach,

Ito *et al.*<sup>[47]</sup> matched 65 patients that received LLR to 65 OLR patients from their archive and then compared them. The results, especially for the short-term, were significantly in favor of the laparoscopic approach, showing a decrease in bleeding, need for transfusion, frequency of the Pringle maneuver, postoperative complications, time to recuperation, length of stay in the hospital and cases of surgical site herniation. As far as the oncologic outcomes are concerned, free-marginal resection and lack of surgical site recurrence were accomplished in both groups, while cancer recurrence rates were also similar. Also, the first study comparing the two techniques for a major liver excision showed that they are equal regarding operative time and postoperative complications, but blood loss, length of hospital stay and general morbidity were significantly reduced in the case of LLR<sup>[48]</sup>.

A meta-analysis comparing the two methods, particularly comparing small resections for solitary tumors in the left lateral lobe or right peripheral subcapsular area, reported that LLR is superior to OLR in short-term outcomes (*i.e.*, loss of blood and postsurgical morbidity), while long-term outcomes (*i.e.*, severity of complications) were similar between the two approaches<sup>[49]</sup>. Besides, a comparative study reviewing 12 primary studies observed similar mortality rates between the laparoscopic (0.3%) and the open (0.4%) techniques, while liver failure was the most common cause of death in both groups<sup>[50]</sup>.

Other major advantages of the laparoscopic method have to do with improved patient satisfaction and comfort. It is well known that a laparoscopic technique causes less surgical stress than an open one, and this can lead to decreased postsurgical pain, cosmetic advantages (almost no scar) and shorter length of stay in the hospital<sup>[51]</sup>. Also, time to oral intake and need for opioid analgesics may be reduced<sup>[52]</sup>, the patient may recover faster and get back to his previous activities<sup>[53]</sup>.

A meta-analysis published in 2017 also compared LLR to OLR in terms of short- and long-term outcomes<sup>[31]</sup>. To elaborate this, the open method showed increased rates of blood loss, requirements for blood transfusion and length of hospital stay, while the only insignificant difference was observed regarding the operating time. Free-marginal resection and width of marginal resection were found to be increased in LLR generally. This study also highlighted the decrease in postsurgical morbidity and in 30-d mortality, in favor of the laparoscopic operation.

Concerning long-term outcomes, although 1-year overall survival was significantly increased in LLR, there was no noticeable difference between the two groups in the 3- and 5-year overall survival. Disease-free survivals after 1, 3 and 5 years, as well as cancer recurrence rates, were also similar for the two methods. Unfortunately, except for one randomized controlled trial from China<sup>[20]</sup>, all the studies included in the meta-analysis are non-randomized comparative studies, which are also

characterized as “methodologically adequate”. Although since meta-analysis may over-estimate the effect of sizes in comparison to a meta-analysis of randomized controlled trials<sup>[54]</sup>, the big picture emerges despite the lack of high-quality evidence-based research in LLR. Even though there is a large heterogeneity among the studies regarding surgical expertise, patient selection and tumor-related parameters, this helpful meta-analysis emphasizes the superiority of LLR over OLR for small HCCs.

### Cost

Although at first glance one would expect the LLR to be more expensive, given the use of the laparoscopic instruments, this is not necessarily the case. When addressing the issue of cost analysis, the clinical aspect should be taken into consideration and “cost-effectiveness” should be the key concept. Specifically, although using an endoscopic stapler for liver resection is significantly more expensive than the “finger fracture” technique used in an open procedure, the operating room time saved could potentially make up for the difference. Even though, a study reported that the costs of trocars and staplers did not differ between the two groups<sup>[55]</sup>, another from the United Kingdom showed that the devices and disposables utilized in the LLR group were more costly indeed than those in the OLR group<sup>[56]</sup>.

A Canadian study reported no difference in the operative time between the laparoscopic and the open group, which was around 140 min, but an overall theatre time of more than 200 min was documented and the nonsurgical time was occasionally higher than the operative one<sup>[55]</sup>. Besides, it has been proposed that the theatre usage time is a better indicator of the cost-effectiveness of a procedure than the operative time. This nonsurgical time, though, was similar for the two techniques and was not a result of placing an epidural catheter in the OLR group. However, the aforementioned United Kingdom study<sup>[56]</sup> showed that although the placement of an epidural anesthesia is beneficial to patients receiving the open operation, it does increase the cost of the procedure compared to the laparoscopic one. As a result, if we add the shorter time of anesthesia and the reduced need for a high-dependency unit admission to the faster recovery time, ambulation time and reduced surgical ward stay observed in the laparoscopic group, it can be seen how the cost of LLR could be lower than that of OLR<sup>[56,57]</sup>. Additionally, the patient can return to his previous activities quicker, with reduced morbidity, and go to work sooner<sup>[58]</sup>.

In contrast, this financial benefit is not observed in more complex and difficult cases. Specifically, Cannon *et al.*<sup>[59]</sup> reported that although laparoscopy in general is less expensive than the OLR, when performing a right hepatectomy, which is clearly characterized by higher complexity, the cost-effectiveness of LLR is lost. Nevertheless, segmentectomy and bisegmentectomy clearly emphasize the cost-effectiveness of the laparoscopic

approach, as the total hospital cost was lower by around £2.571 (~\$3.800) compared to the open approach<sup>[56]</sup>. Similarly, Koffron *et al.*<sup>[38]</sup> compared carefully selected and matched patients that received partial and right hemihepatectomy, excluding the outliers, and reported that the overall hospital cost for the laparoscopic group was 98% and 66%, respectively, of that of the open group. Also, they found that the operating room cost for those resections done laparoscopically was 51% and 47% of the overall hospital cost compared to 39% and 36%, respectively, in the case of an open operation.

Vanounou *et al.*<sup>[60]</sup> used the deviation-based cost modeling to clinically and economically compare the two approaches and showed that the weighted-average median cost of LLR was reduced by about \$2.939 in comparison with OLR (\$15.104 vs \$18.043, respectively). They also expanded this comparison to include malignant disease and they proved again that LLR is more cost-effective than OLR, by about \$1.527. On the whole, it is clearly understood that the shorter duration of hospital stay accompanied by the lower morbidity rates, offset the higher intraoperative costs reported in the laparoscopic technique, thus ensuring cost-effectiveness.

---

## SPECIAL SITUATIONS

---

### Patient with cirrhosis

Cirrhosis is seen commonly in patients with HCC, and a different approach may be in order in these patients. The most common postoperative complication observed in cirrhotic patients is ascites, seen even in minor surgeries<sup>[61,62]</sup>. This could be prevented by the utilization of LLR, which also improves the postsurgical status of those patients in general. The reasons for that are: (1) The less traumatic insult to the abdominal wall and the round ligament, which prevents collateral circulation; (2) the protection of visceral organs from exposure to the atmosphere, which decreases the loss of electrolytes and the need for extra fluid administration; and (3) the restricted loss of blood during the operation<sup>[50]</sup>. In addition, LLR does not require the total emptying of ascites in the cirrhotic patient, therefore reducing the risk of postsurgical ascites and fluid and electrolyte disturbances<sup>[48,63]</sup>. Another frequent health issue that patients with cirrhosis usually face is bleeding from intra-abdominal varices. Some experts suggest that such a bleeding incident could be prevented thanks to the pneumoperitoneum produced during a LLR, owing to the tamponade effect<sup>[64]</sup>. Moreover, as we know, liver transplantation is the only therapeutic modality for cirrhosis. In conjunction to this, a study proved that when resecting a hepatic lesion from a potential future liver transplant candidate, LLR should be adopted over OLR, because it can facilitate liver transplantation due to a lesser degree of postoperative adhesions<sup>[65]</sup>.

On the other hand, a LLR in cirrhotic liver has its own challenges. It is necessary that patient selection criteria are established, so that the early learning curve does not cause more harm than good. In other words, some

surgeons suggest that the lesions which are going to be excised should be in the left or anterior right segment of the liver, in order to achieve optimal accessibility, while the lesion's size should not exceed the 5 cm diameter<sup>[64]</sup>. This concept is included in the international consensus conference on LLR, and the laparoscopic approach is advocated for surgeons with appropriate expertise and in the beginning for peripherally located solitary lesions that do not exceed 5 cm in diameter<sup>[66]</sup>.

### **Laparoscopic liver resection, immune system and stress response**

Surgery initiates a complex systemic response involving multiple cytokines, immune cells, messenger molecules and metabolic pathways. All of these start with the abdominal trauma induced by the scalpel, but what if we could minimize this incision-induced stress reaction? This is where minimally invasive surgery and laparoscopy come into play.

The utilization of LLR leads to a smaller abdominal incision and decreased damage to the tissues. The initiated stress response is assessed by several measures, such as tumor necrosis factor alpha (TNF- $\alpha$ ) and interleukins (IL-1 $\beta$ , -2, -6, -8, -10, -12), C-reactive proteins (CRPs), hormones deriving from the adrenals, lymphocytes in the periphery and by the implementation of delayed-type hypersensitivity skin tests<sup>[67,68]</sup>. The early stress response to the surgical wound is thought to be mediated by IL-6 produced by monocytes, macrophages and endothelial cells, while the severity of tissue damage can also be evaluated by high serum levels of IL-6<sup>[69]</sup>. In fact, a study suggested that approaches lowering IL-6 levels, such as laparoscopy, may be more beneficial in the future<sup>[70]</sup>.

LLR, compared to OLR, has shown a decrease in postoperative complications, pain, hospital stay, bleeding and need for blood transfusion, time to oral intake, postoperative need for opioid analgesics and more rapid recovery. All these factors clearly highlight the reduced surgical stress response observed in the laparoscopic group and its superiority over the open method.

### **Diagnostic laparoscopy in HCC patients prior to resection**

Apart from clinical and laboratory examinations, imaging plays a key role in the preoperative work-up and evaluation of HCC. Transabdominal ultrasound, three-phase computerized tomography and magnetic resonance imaging are some of the imaging examinations included in the preoperative work-up. However, as HCC is usually associated with cirrhosis and hepatitis, those may underestimate the level of cirrhosis and the regenerative nodules or peritoneal spread of the tumor, which can be more clearly identified only under direct vision<sup>[71]</sup>. Indeed, Klegar *et al.*<sup>[71]</sup> utilized diagnostic laparoscopy in HCC patients undergoing resection, and it changed the decision made to a significant extent in 9 out of 20 cases (45%). The main reasons for this change were advanced level nodular cirrhosis, incorrect evaluation of intrahepatic

metastases, difficulty in recognizing a HCC, peritoneal carcinomatosis and intolerance to general anesthesia. Consequently, diagnostic laparoscopy may be kept in mind for the preoperative imaging assessment of HCC.

### **Ablation**

In the beginning of our review we stated that candidates for surgical resection need to fulfill some specific criteria. In the case of the patients that are excluded, a non-surgical approach, such as transarterial chemoembolization, percutaneous ethanol injection, percutaneous radiofrequency and microwave ablation, can be used. Unfortunately, some HCC patients are not suitable even for percutaneous ablation due to liver dysfunction or tumor characteristics necessitating a more controlled approach, and as a result the implementation of laparoscopic ablation could be helpful.

Laparoscopic radiofrequency ablation is a safe procedure used as an alternative to the percutaneous method in subcapsular tumors or in those in contact with adjacent organs. A European study confirmed the safety and efficacy of this procedure, as the reported initial complete response percentage was 94%, while the sustained one was 70% after the follow-up period<sup>[72]</sup>. Additionally, overall survival rates at 1, 3 and 5 years were 92.6%, 64.5% and 43%, respectively. Buell *et al.*<sup>[73]</sup> compared laparoscopic radiofrequency ablation to LLR and noticed similar unwanted events and mortality rates (11% vs 16%, respectively and 1.5% vs 1.6%, respectively). Although the rates of overall recurrent disease were equal between the two techniques (24% vs 23%, respectively), local recurrence was more frequently observed in the radiofrequency group (6.3% vs 1.5%, respectively).

An Italian study evaluated the use of laparoscopic microwave ablation in 42 patients and had promising results<sup>[74]</sup>. Specifically, there was 0% mortality, but the morbidity rate was 24%, while survival and recurrence rates after 2 years were 79% and 55%, respectively. After matching 28 of these patients with 28 others receiving laparoscopic radiofrequency ablation, the 2-year recurrence percentages reported were 55% and 77%, respectively.

Microwave thermosphere ablation is a new method utilizing a single antenna so as to ablate spherical areas. Zaidi *et al.*<sup>[75]</sup> evaluated microwave thermosphere ablation laparoscopically in 45 patients and reported a morbidity and mortality rate of 11.3% and 0%, respectively. Significantly, the 99.3% complete tumor ablation percentage and the 0.7% local recurrence rate indicate how promising this new technological advance can be in the future.

### **Learning curve**

The combination of technology and technical challenges make the learning curve a critical part of LLR. He *et al.*<sup>[76]</sup> noticed that the increase in volume of LLRs performed in 2009-2012 vs 2000-2008 may be partially attributed

to the Louisville 2009 Consensus<sup>[66]</sup>. They also observed a decrease in length of hospital stay over time, but no difference regarding morbidity and mortality. Issues that need to be addressed are the qualifications necessary to perform the procedure and the path required to learning it. As expected, the vast majority of LLRs have been performed in liver cancer and liver transplantation centers by experienced surgeons with great knowledge and skills in both laparoscopic and hepatobiliary surgeries. Therefore, Tsinberg *et al.*<sup>[77]</sup> proposed the formation of a dynamic duo, a laparoscopic surgeon and a hepatobiliary surgeon, who could work together and learn from each other. They also suggest that a surgeon with little experience should start from laparoscopically resecting peripherally located lesions (*i.e.*, segments II, III, IVb, V and VI), as well as benefiting from the usage of the hand-assisted technique.

A study assessing the outcomes of LLR in three different groups in three different eras showed that the last group included more complex and demanding cases, as well as more cirrhotic patients, thus indicating the increased comfort and expertise of surgeons performing LLR during a period of time<sup>[29]</sup>. Even though cases gradually became more and more complex, operating time was reduced for about 3/4 of an hour from the first till the last group. Blood loss, 30-d mortality and length of hospital stay were similar among the three groups. Viganò *et al.*<sup>[41]</sup> also evaluated LLRs performed in three different periods of time and concluded that the volume of LLRs increased, rate of conversion, operating time and loss of blood decreased, but most significantly, after adjusting for case-mix, cumulative sum analysis showed that LLRs required a learning curve of 60 patients. On the other hand, a study assessing the LLR learning curve of a single surgeon again in three periods, reported that 50 cases were required, so that a significant reduction in blood loss was observed, while no less than 160 cases were needed so as to perform a wide range of different LLR with safety<sup>[78]</sup>.

There are issues regarding the nature of the learning curve. Even though it is thought of as an "idealized" curve, gradually progressing until reaching a plateau, Villani *et al.*<sup>[79]</sup> could not but notice several improvements and regressions regarding complications, operative time and blood loss, associated partially to the constantly increasing complexity of the procedures attempted. As a consequence, they proposed the model of the "true" learning curve for LLR, which is characterized by a pattern of "ups and downs" until surgeons become experienced, when their performance reaches peak and the beneficial outcomes are constantly seen.

Koffron *et al.*<sup>[38]</sup> commented on the need for randomized controlled trials, saying that patients would hesitate to enroll in these studies due to the fear of having OLR. On the contrary, the authors suggested that LLR may become the technique of choice, just as laparoscopic cholecystectomy, and propose a way to deviously avoid the learning curve of LLR. Thus, an inexperienced surgeon should start with using the hybrid

method, initially for wedge excision of peripherally located lesions, and as time goes by and he/she becomes more comfortable with it, it is advisable to turn to the hand-assisted approaches. When the surgeon reaches a high level of expertise regarding the laparoscopic skills, it is time to gradually move on to the pure laparoscopic method, again initially for peripheral lesions.

## FUTURE PROSPECTS

Nowadays, the swift advances in technology have led to several novel instruments and machines in the everyday surgical routine. Robotic surgery is just one of them. In general, help provided by the robot facilitated a new era for minimally invasive surgery including minor incisions, reduced estimated blood loss, postsurgical pain and length of hospital stay, while concurrently expediting the learning curve for transitioning from the open to minimally invasive approach<sup>[80,81]</sup>. Inevitably, the da Vinci robot (da Vinci Surgical System; Intuitive Surgical, Inc, Sunnyvale, CA, United States) entered the world of hepatobiliary surgery with increasing popularity. LLR is widely adopted, but mostly for left lateral segmentectomy and less for left and right hepatectomies. Thus, the robotic liver resection through its 3D imaging and advanced-mobility instruments may accommodate such resections<sup>[82]</sup> and promises to play a key role in the evolution of LLR. However, a study comparing robotic to laparoscopic left lateral sectionectomy reported in the robotic group more admissions to the intensive care unit and more minor complications, as well as increased length of hospital stay and indirect costs<sup>[83]</sup>.

To our knowledge, up to this time, Giulianotti *et al.*<sup>[84]</sup> have published the largest series for robotic major hepatectomy, consisting of 27 patients (20 right hepatectomies, 5 left hepatectomies and 2 right trisegmentectomies), 74% of which had malignant liver disease. Their median operating time was 313 min, the rate of conversion to open was 4%, while morbidity and mortality rates were 30% and 0%, respectively. Spampinato *et al.*<sup>[85]</sup> published another large study of 25 patients, 68% of which had malignant disease, with a median operative time of 430 min, 4% conversion rate, but reduced transfusion rate, blood loss and morbidity in contrast to Giulianotti *et al.*<sup>[84]</sup>. Both studies had a similar length of hospital stay, of 8 d.

Moreover, the largest study, to the best of our knowledge, regarding robotic minor hepatectomy was from Kingham *et al.*<sup>[86]</sup> in 2016 from the Memorial Sloan Kettering Cancer Center, which included 65 patients (78% with malignant disease). Median operative time was 163 min, conversion rate was 6.3%, morbidity rate was 11% and mortality rate was 2%. Giulianotti *et al.*<sup>[84]</sup> included 43 cases of robotic minor hepatectomy and reported a median operative time of 198 min, conversion rate of 7%, while morbidity and mortality rates were 16% and 0%, respectively. Data suggest that most published series of robotic major or minor hepatectomy achieved a near 100% R0 resection<sup>[87]</sup>.

The interesting approach of robotic-assisted laparo-

scopic anatomic hepatectomy has been reported in a study from China<sup>[88]</sup>. Although this technique was characterized by increased operating time and hospital costs when compared to laparoscopic or open hepatectomy, it was superior in terms of blood loss, transfusion rate and morbidity, hence proving its safety and feasibility over the other two methods. This significant technique is promising because it can overcome the increased surgical trauma, postoperative pain, loss of blood and diminished recovery of the open approach, but simultaneously expand the indications of LLR, therefore representing an efficient combination. The robot's advantages are the elimination of tremor produced by the surgeon, the accurate resemblance of human wrist movements, the scaling of hand motions into micro-motions, as well as the 3D visualization, which further enhances hand-eye coordination<sup>[89,90]</sup>.

Notably, this robotic-assisted laparoscopic technique can be very helpful when performing hilar dissection, transection of hepatic parenchymal tissue and control of liver outflow, and when dealing with posteriorly located hepatic lesions. Also, robotic surgery can more easily manage bleeding during parenchyma transection, the most common cause of laparoscopic to open conversion<sup>[88]</sup>. However, there are also disadvantages. For instance, lack of tactile feedback is prominent due to absence of haptic sensors, but the 3D imaging may offset this problem. Additionally, the robotic cart and arms take a great deal of space in the operating room, which may impede additional non-robotic surgical movements or even make the work of the anesthesiologist inconvenient<sup>[91]</sup>. Robotic surgery is completely different from traditional surgery and many adjustments need to be made, including robotic port placement, development of more advanced surgical instruments and training of table-side surgeons, while hospital costs should always be taken into consideration.

There are other applications of minimally invasive surgery in hepatic surgery. Specifically, the shortage of liver donor grafts is widely known as a major issue in liver transplantation and, thus, many patients resort to live donor liver transplantation, which is a unique procedure given the significant health risk to the living donor; we have to remind ourselves that this is a healthy individual undergoing a high-risk surgery for no benefit to the donor. Consequently, a study compared open to laparoscopic live donor left lateral sectionectomy and reported that the laparoscopic group exhibited a diminished length of hospital stay and time to oral intake, while operative time, estimated blood loss and costs were similar between the two groups with zero mortality observed in both<sup>[92]</sup>. The same surgical team published in 2017 a study of three pure laparoscopic living donor right hepatectomies, which are very rarely performed, and reported zero complications, reduced surgical trauma morbidity and more rapid recuperation<sup>[93]</sup>. In 2017, a Japanese study published was the first one to compare laparoscopic to laparoscopy-assisted donor hepatectomy<sup>[94]</sup>. It showed that although the pure laparoscopic approach may take

longer than the laparoscopy-assisted one, it is associated with decreased loss of blood, better cosmetic outcomes and similar complication rates and acceptable liver allograft results.

On the whole, LLR is a challenging procedure requiring a lot of experience, which is not easy to accomplish. Nevertheless, even experienced surgeons may face difficulties intraoperatively. As a result, improved liver and surgical site visualization is needed so as to achieve optimal outcomes. Thus, a surgical simulation 3D system has been developed in order to facilitate surgeons in recognizing vascular structures and the location of the tumor<sup>[95]</sup>. The aim of this system is to facilitate surgical training, as well as to ultimately provide navigation guidance in real time intra-operatively. Moreover, we have witnessed the evolution of an open liver imaging system to a laparoscopic one, mainly through clinician feedback, which accommodates a high quality intra-operative 3D image, especially useful in LLRs<sup>[96]</sup>. The future seems quite promising for laparoscopic liver surgery, both in terms of surgical technique, as well as in terms of navigation guidance in the operating room.

## CONCLUSION

In conclusion, minimally invasive surgery has made tremendous strides in hepatobiliary surgery, starting with cholecystectomy and ultimately dealing with liver resection. Laparoscopic liver resections have proven to be superior to the traditional open approach in respect to decreased loss of blood, transfusion rate, surgical trauma-induced stress response, postoperative pain and morbidity, time to recovery, time to oral intake, need for postsurgical opioid analgesics, operating theatre time, length of hospital stay, R0 resection and similar mortality and oncologic outcomes, let alone cost-effectiveness.

The majority of the resections are wedge and left lateral segmentectomies, because major (right or left) hepatectomies are more challenging and difficult to perform and are attempted only by highly skilled and experienced surgeons in tertiary centers. Current indications for laparoscopic liver resections involve peripheral solitary tumors not exceeding 5 cm in diameter, particularly in segments II through VI, according to the 2008 Consensus Louisville Conference.

Unfortunately, as indicated by a 2017 meta-analysis, only one randomized controlled trial has been published and thus most data come from matched comparative studies and meta-analyses. Those studies, though, are subject to publication bias, as those with positive and more significant results are more easily published in world class English journals in comparison with the negative results published in local journals, if ever. Selection and attrition bias may also influence the results of meta-analyses. Consequently, we cannot but wait for more high quality and methodologically well-designed studies that will facilitate the adoption of laparoscopic liver resection as the treatment of choice not only for HCC, but also for many other lesions.

## REFERENCES

- 1 **Tejeda-Maldonado J**, García-Juárez I, Aguirre-Valadez J, González-Aguirre A, Vilatobá-Chapa M, Armengol-Alonso A, Escobar-Penagos F, Torre A, Sánchez-Ávila JF, Carrillo-Pérez DL. Diagnosis and treatment of hepatocellular carcinoma: An update. *World J Hepatol* 2015; **7**: 362-376 [PMID: 25848464 DOI: 10.4254/wjh.v7.i3.362]
- 2 **Okuda K**, Ohtsuki T, Obata H, Tomimatsu M, Okazaki N, Hasegawa H, Nakajima Y, Ohnishi K. Natural history of hepatocellular carcinoma and prognosis in relation to treatment. Study of 850 patients. *Cancer* 1985; **56**: 918-928 [PMID: 2990661 DOI: 10.1002/1097-0142(19850815)56:43.0.co;2-e]
- 3 **Llovet JM**, Bustamante J, Castells A, Vilana R, Ayuso Mdel C, Sala M, Brú C, Rodés J, Bruix J. Natural history of untreated nonsurgical hepatocellular carcinoma: rationale for the design and evaluation of therapeutic trials. *Hepatology* 1999; **29**: 62-67 [PMID: 9862851 DOI: 10.1002/hep.510290145]
- 4 **Cabibbo G**, Enea M, Attanasio M, Bruix J, Craxi A, Cammà C. A meta-analysis of survival rates of untreated patients in randomized clinical trials of hepatocellular carcinoma. *Hepatology* 2010; **51**: 1274-1283 [PMID: 20112254 DOI: 10.1002/hep.23485]
- 5 **Kudo M**, Chung H, Osaki Y. Prognostic staging system for hepatocellular carcinoma (CLIP score): its value and limitations, and a proposal for a new staging system, the Japan Integrated Staging Score (JIS score). *J Gastroenterol* 2003; **38**: 207-215 [PMID: 12673442 DOI: 10.1007/s005350300038]
- 6 **Cillo U**, Bassanello M, Vitale A, Grigoletto FA, Burra P, Fagioli S, D'Amico F, Ciarleglio FA, Boccagni P, Brolese A, Zanus G, D'Amico DF. The critical issue of hepatocellular carcinoma prognostic classification: which is the best tool available? *J Hepatol* 2004; **40**: 124-131 [PMID: 14672623 DOI: 10.1016/j.jhep.2003.09.027]
- 7 **Llovet JM**, Brú C, Bruix J. Prognosis of hepatocellular carcinoma: the BCLC staging classification. *Semin Liver Dis* 1999; **19**: 329-338 [PMID: 10518312 DOI: 10.1055/s-2007-1007122]
- 8 **Huitzil-Melendez FD**, Capanu M, O'Reilly EM, Duffy A, Gansukh B, Saltz LL, Abou-Alfa GK. Advanced hepatocellular carcinoma: which staging systems best predict prognosis? *J Clin Oncol* 2010; **28**: 2889-2895 [PMID: 20458042 DOI: 10.1200/JCO.2009.25.9895]
- 9 **European Association For The Study Of The Liver**, European Organisation For Research And Treatment Of Cancer. EASL-EORTC clinical practice guidelines: management of hepatocellular carcinoma. *J Hepatol* 2012; **56**: 908-943 [PMID: 22424438 DOI: 10.1016/j.jhep.2011.12.001]
- 10 **Farges O**, Belghiti J, Kianmanesh R, Regimbeau JM, Santoro R, Vilgrain V, Denys A, Sauvanet A. Portal vein embolization before right hepatectomy: prospective clinical trial. *Ann Surg* 2003; **237**: 208-217 [PMID: 12560779 DOI: 10.1097/01.SLA.0000048447.16651.7B]
- 11 **Mansour A**, Watson W, Shayani V, Pickleman J. Abdominal operations in patients with cirrhosis: still a major surgical challenge. *Surgery* 1997; **122**: 730-735; discussion 735-736 [PMID: 9347849 DOI: 10.1016/S0039-6060(97)90080-5]
- 12 **Bruix J**, Castells A, Bosch J, Feu F, Fuster J, Garcia-Pagan JC, Visa J, Bru C, Rodés J. Surgical resection of hepatocellular carcinoma in cirrhotic patients: prognostic value of preoperative portal pressure. *Gastroenterology* 1996; **111**: 1018-1022 [PMID: 8831597 DOI: 10.1016/S0016-5085(96)70070-7]
- 13 **Boleslawski E**, Petrovai G, Truant S, Dharancy S, Duhamel A, Salleron J, Deltenre P, Lebuffe G, Mathurin P, Pruvot FR. Hepatic venous pressure gradient in the assessment of portal hypertension before liver resection in patients with cirrhosis. *Br J Surg* 2012; **99**: 855-863 [PMID: 22508371 DOI: 10.1002/bjs.8753]
- 14 **Maitzel SK**, Kneuert PJ, Kooby DA, Scoggins CR, Weber SM, Martin RC 2nd, McMasters KM, Cho CS, Winslow ER, Wood WC, Staley CA 3rd. Importance of low preoperative platelet count in selecting patients for resection of hepatocellular carcinoma: a multi-institutional analysis. *J Am Coll Surg* 2011; **212**: 638-648; discussion 648-650 [PMID: 21463803 DOI: 10.1016/j.jamcollsurg.2011.01.004]
- 15 **Liau KH**, Ruo L, Shia J, Padelá A, Gonen M, Jarnagin WR, Fong Y, D'Angelica MI, Blumgart LH, DeMatteo RP. Outcome of partial hepatectomy for large (> 10 cm) hepatocellular carcinoma. *Cancer* 2005; **104**: 1948-1955 [PMID: 16196045 DOI: 10.1002/cncr.21415]
- 16 **Vauthey JN**, Lauwers GY, Esnaola NF, Do KA, Belghiti J, Mirza N, Curley SA, Ellis LM, Regimbeau JM, Rashid A, Cleary KR, Nagorney DM. Simplified staging for hepatocellular carcinoma. *J Clin Oncol* 2002; **20**: 1527-1536 [PMID: 11896101 DOI: 10.1200/JCO.2002.20.6.1527]
- 17 **Ng KK**, Vauthey JN, Pawlik TM, Lauwers GY, Regimbeau JM, Belghiti J, Ikai I, Yamaoka Y, Curley SA, Nagorney DM, Ng IO, Fan ST, Poon RT; International Cooperative Study Group on Hepatocellular Carcinoma. Is hepatic resection for large or multinodular hepatocellular carcinoma justified? Results from a multi-institutional database. *Ann Surg Oncol* 2005; **12**: 364-373 [PMID: 15915370 DOI: 10.1245/ASO.2005.06.004]
- 18 **Pawlik TM**, Poon RT, Abdalla EK, Ikai I, Nagorney DM, Belghiti J, Kianmanesh R, Ng IO, Curley SA, Yamaoka Y, Lauwers GY, Vauthey JN. Hepatectomy for hepatocellular carcinoma with major portal or hepatic vein invasion: results of a multicenter study. *Surgery* 2005; **137**: 403-410 [PMID: 15800485 DOI: 10.1016/j.surg.2004.12.012]
- 19 **Yopp AC**, Singal AG. Laparoscopic liver resection for hepatocellular carcinoma: Indications and role. *Clin Liver Dis* 2012; **1**: 206-208 [DOI: 10.1002/cld.116]
- 20 **Jiang HT**, Cao JY. Impact of Laparoscopic Versus Open Hepatectomy on Perioperative Clinical Outcomes of Patients with Primary Hepatic Carcinoma. *Chin Med Sci J* 2015; **30**: 80-83 [PMID: 26148997 DOI: 10.1016/S1001-9294(15)30016-X]
- 21 **Nguyen KT**, Laurent A, Dagher I, Geller DA, Steel J, Thomas MT, Marvin M, Ravindra KV, Mejia A, Lainas P, Franco D, Cherqui D, Buell JF, Gamblin TC. Minimally invasive liver resection for metastatic colorectal cancer: a multi-institutional, international report of safety, feasibility, and early outcomes. *Ann Surg* 2009; **250**: 842-848 [PMID: 19806058 DOI: 10.1097/SLA.0b013e3181bc789c]
- 22 **Cho JY**, Han HS, Yoon YS, Shin SH. Experiences of laparoscopic liver resection including lesions in the posterosuperior segments of the liver. *Surg Endosc* 2008; **22**: 2344-2349 [PMID: 18528623 DOI: 10.1007/s00464-008-9966-0]
- 23 **Gumbs AA**, Bar-Zakai B, Gayet B. Totally laparoscopic extended left hepatectomy. *J Gastrointest Surg* 2008; **12**: 1152 [PMID: 18202894 DOI: 10.1007/s11605-007-0461-z]
- 24 **Gumbs AA**, Gayet B. Multimedia article. Totally laparoscopic extended right hepatectomy. *Surg Endosc* 2008; **22**: 2076-2077 [PMID: 18553117 DOI: 10.1007/s00464-008-9979-8]
- 25 **Koffron AJ**, Kung RD, Auffenberg GB, Abecassis MM. Laparoscopic liver surgery for everyone: the hybrid method. *Surgery* 2007; **142**: 463-468; discussion 468.e1-e2 [PMID: 17950337 DOI: 10.1016/j.surg.2007.08.006]
- 26 **Nguyen KT**, Geller DA. Laparoscopic liver resection--current update. *Surg Clin North Am* 2010; **90**: 749-760 [PMID: 20637945 DOI: 10.1016/j.suc.2010.04.008]
- 27 **Cai XJ**, Wang YF, Liang YL, Yu H, Liang X. Laparoscopic left hemihepatectomy: a safety and feasibility study of 19 cases. *Surg Endosc* 2009; **23**: 2556-2562 [PMID: 19347401 DOI: 10.1007/s00464-009-0454-y]
- 28 **Simillis C**, Constantinides VA, Tekkis PP, Darzi A, Lovegrove R, Jiao L, Antoniou A. Laparoscopic versus open hepatic resections for benign and malignant neoplasms--a meta-analysis. *Surgery* 2007; **141**: 203-211 [PMID: 17263977 DOI: 10.1016/j.surg.2006.06.035]
- 29 **Cannon RM**, Brock GN, Marvin MR, Buell JF. Laparoscopic liver resection: an examination of our first 300 patients. *J Am Coll Surg* 2011; **213**: 501-507 [PMID: 21624840 DOI: 10.1016/j.jamcollsurg.2011.04.032]
- 30 **Soubbrane O**, Goumard C, Laurent A, Tranchart H, Truant S, Gayet B, Salloum C, Luc G, Dokmak S, Piardi T, Cherqui D, Dagher I, Boleslawski E, Vibert E, Sa Cunha A, Belghiti J, Pessaux P, Boelle PY, Scatton O. Laparoscopic resection of hepatocellular carcinoma: a French survey in 351 patients. *HPB (Oxford)* 2014; **16**: 357-365 [PMID: 23879788 DOI: 10.1111/hpb.12142]
- 31 **Sotiropoulos GC**, Prodromidou A, Kostakis ID, Machairas N. Meta-analysis of laparoscopic vs open liver resection for hepatocellular carcinoma. *Updates Surg* 2017; **69**: 291-311 [PMID: 28220382 DOI: 10.1007/s13304-017-0421-4]

- 32 **Mirnezami R**, Mirnezami AH, Chandrakumar K, Abu Hilal M, Pearce NW, Primrose JN, Sutcliffe RP. Short- and long-term outcomes after laparoscopic and open hepatic resection: systematic review and meta-analysis. *HPB (Oxford)* 2011; **13**: 295-308 [PMID: 21492329 DOI: 10.1111/j.1477-2574.2011.00295.x]
- 33 **Nguyen KT**, Marsh JW, Tsung A, Steel JJ, Gamblin TC, Geller DA. Comparative benefits of laparoscopic vs open hepatic resection: a critical appraisal. *Arch Surg* 2011; **146**: 348-356 [PMID: 21079109 DOI: 10.1001/archsurg.2010.248]
- 34 **Vibert E**, Kouider A, Gayet B. Laparoscopic anatomic liver resection. *HPB (Oxford)* 2004; **6**: 222-229 [PMID: 18333079 DOI: 10.1080/13651820410023996]
- 35 **Castaing D**, Vibert E, Ricca L, Azoulay D, Adam R, Gayet B. Oncologic results of laparoscopic versus open hepatectomy for colorectal liver metastases in two specialized centers. *Ann Surg* 2009; **250**: 849-855 [PMID: 19801934 DOI: 10.1097/SLA.0b013e3181bca6f3]
- 36 **Cai XJ**, Yang J, Yu H, Liang X, Wang YF, Zhu ZY, Peng SY. Clinical study of laparoscopic versus open hepatectomy for malignant liver tumors. *Surg Endosc* 2008; **22**: 2350-2356 [PMID: 18297354 DOI: 10.1007/s00464-008-9789-z]
- 37 **Cai X**, Li Z, Zhang Y, Yu H, Liang X, Jin R, Luo F. Laparoscopic liver resection and the learning curve: a 14-year, single-center experience. *Surg Endosc* 2014; **28**: 1334-1341 [PMID: 24399518 DOI: 10.1007/s00464-013-3333-5]
- 38 **Koffron AJ**, Auffenberg G, Kung R, Abecassis M. Evaluation of 300 minimally invasive liver resections at a single institution: less is more. *Ann Surg* 2007; **246**: 385-392; discussion 392-394 [PMID: 17717442 DOI: 10.1097/SLA.0b013e318146996c]
- 39 **Troisi RI**, Montalti R, Van Limmen JG, Cavaniglia D, Reyntjens K, Rogiers X, De Hemptinne B. Risk factors and management of conversions to an open approach in laparoscopic liver resection: analysis of 265 consecutive cases. *HPB (Oxford)* 2014; **16**: 75-82 [PMID: 23490275 DOI: 10.1111/hpb.12077]
- 40 **Kazaryan AM**, Marangos IP, Røsoek BI, Rosseland AR, Villanger O, Fosse E, Mathisen O, Edwin B. Laparoscopic resection of colorectal liver metastases: surgical and long-term oncologic outcome. *Ann Surg* 2010; **252**: 1005-1012 [PMID: 21107111 DOI: 10.1097/SLA.0b013e3181f66954]
- 41 **Vigano L**, Laurent A, Tayar C, Tomatis M, Ponti A, Cherqui D. The learning curve in laparoscopic liver resection: improved feasibility and reproducibility. *Ann Surg* 2009; **250**: 772-782 [PMID: 19801926 DOI: 10.1097/SLA.0b013e3181bd93b2]
- 42 **Costi R**, Scatton O, Haddad L, Randone B, Andraus W, Massault PP, Soubbrane O. Lessons learned from the first 100 laparoscopic liver resections: not delaying conversion may allow reduced blood loss and operative time. *J Laparoendosc Adv Surg Tech A* 2012; **22**: 425-431 [PMID: 22670635 DOI: 10.1089/lap.2011.0334]
- 43 **Gumbs AA**, Gayet B, Gagner M. Laparoscopic liver resection: when to use the laparoscopic stapler device. *HPB (Oxford)* 2008; **10**: 296-303 [PMID: 18773113 DOI: 10.1080/13651820802166773]
- 44 **Abu Hilal M**, Underwood T, Taylor MG, Hamdan K, Elberm H, Pearce NW. Bleeding and hemostasis in laparoscopic liver surgery. *Surg Endosc* 2010; **24**: 572-577 [PMID: 19609610 DOI: 10.1007/s00464-009-0597-x]
- 45 **Mirski MA**, Lele AV, Fitzsimmons L, Toung TJ. Diagnosis and treatment of vascular air embolism. *Anesthesiology* 2007; **106**: 164-177 [PMID: 17197859 DOI: 10.1097/01.sa.0000267051.82713.77]
- 46 **Pelletier JS**, Gill RS, Shi X, Birch DW, Karmali S. Robotic-assisted hepatic resection: a systematic review. *Int J Med Robot* 2013; **9**: 262-267 [PMID: 23749316 DOI: 10.1002/rcs.1500]
- 47 **Ito K**, Ito H, Are C, Allen PJ, Fong Y, DeMatteo RP, Jarnagin WR, D'Angelica MI. Laparoscopic versus open liver resection: a matched-pair case control study. *J Gastrointest Surg* 2009; **13**: 2276-2283 [PMID: 19727974 DOI: 10.1007/s11605-009-0993-5]
- 48 **Dagher I**, Di Giuro G, Dubrez J, Lainas P, Smadja C, Franco D. Laparoscopic versus open right hepatectomy: a comparative study. *Am J Surg* 2009; **198**: 173-177 [PMID: 19268902 DOI: 10.1016/j.amjsurg.2008.09.015]
- 49 **Yin Z**, Fan X, Ye H, Yin D, Wang J. Short- and long-term outcomes after laparoscopic and open hepatectomy for hepatocellular carcinoma: a global systematic review and meta-analysis. *Ann Surg Oncol* 2013; **20**: 1203-1215 [PMID: 23099728 DOI: 10.1245/s10434-012-2705-8]
- 50 **Pulitanò C**, Aldrighetti L. The current role of laparoscopic liver resection for the treatment of liver tumors. *Nat Clin Pract Gastroenterol Hepatol* 2008; **5**: 648-654 [PMID: 18762794 DOI: 10.1038/ncpgasthep1253]
- 51 **Hartley JE**, Monson JR. The role of laparoscopy in the multimodality treatment of colorectal cancer. *Surg Clin North Am* 2002; **82**: 1019-1033 [PMID: 12507207 DOI: 10.1016/S0039-6109(02)00039-7]
- 52 **Farges O**, Jagot P, Kirstetter P, Marty J, Belghiti J. Prospective assessment of the safety and benefit of laparoscopic liver resections. *J Hepatobiliary Pancreat Surg* 2002; **9**: 242-248 [PMID: 12140614 DOI: 10.1007/s005340200026]
- 53 **Kaneko H**, Takagi S, Otsuka Y, Tsuchiya M, Tamura A, Katagiri T, Maeda T, Shiba T. Laparoscopic liver resection of hepatocellular carcinoma. *Am J Surg* 2005; **189**: 190-194 [PMID: 15720988 DOI: 10.1016/j.amjsurg.2004.09.010]
- 54 **MacLhose RR**, Reeves BC, Harvey IM, Sheldon TA, Russell IT, Black AM. A systematic review of comparisons of effect sizes derived from randomised and non-randomised studies. *Health Technol Assess* 2000; **4**: 1-154 [PMID: 11134917]
- 55 **Rowe AJ**, Meneghetti AT, Schumacher PA, Buczkowski AK, Scudamore CH, Panton ON, Chung SW. Perioperative analysis of laparoscopic versus open liver resection. *Surg Endosc* 2009; **23**: 1198-1203 [PMID: 19263133 DOI: 10.1007/s00464-009-0372-z]
- 56 **Polignano FM**, Quyn AJ, de Figueiredo RS, Henderson NA, Kulli C, Tait IS. Laparoscopic versus open liver segmentectomy: prospective, case-matched, intention-to-treat analysis of clinical outcomes and cost effectiveness. *Surg Endosc* 2008; **22**: 2564-2570 [PMID: 18814007 DOI: 10.1007/s00464-008-0110-y]
- 57 **Abu Hilal M**, Di Fabio F, Syed S, Wiltshire R, Dimovska E, Turner D, Primrose JN, Pearce NW. Assessment of the financial implications for laparoscopic liver surgery: a single-centre UK cost analysis for minor and major hepatectomy. *Surg Endosc* 2013; **27**: 2542-2550 [PMID: 23355170 DOI: 10.1007/s00464-012-2779-1]
- 58 **Janson M**, Björholt I, Carlsson P, Haglind E, Henriksson M, Lindholm E, Anderberg B. Randomized clinical trial of the costs of open and laparoscopic surgery for colonic cancer. *Br J Surg* 2004; **91**: 409-417 [PMID: 15048739 DOI: 10.1002/bjs.4469]
- 59 **Cannon RM**, Scoggins CR, Callender GG, Quillo A, McMasters KM, Martin RC 2nd. Financial comparison of laparoscopic versus open hepatic resection using deviation-based cost modeling. *Ann Surg Oncol* 2013; **20**: 2887-2892 [PMID: 23636514 DOI: 10.1245/s10434-013-2993-7]
- 60 **Vanounou T**, Steel JL, Nguyen KT, Tsung A, Marsh JW, Geller DA, Gamblin TC. Comparing the clinical and economic impact of laparoscopic versus open liver resection. *Ann Surg Oncol* 2010; **17**: 998-1009 [PMID: 20033324 DOI: 10.1245/s10434-009-0839-0]
- 61 **Belli G**, Fantini C, D'Agostino A, Cioffi L, Langella S, Russolillo N, Belli A. Laparoscopic versus open liver resection for hepatocellular carcinoma in patients with histologically proven cirrhosis: short- and middle-term results. *Surg Endosc* 2007; **21**: 2004-2011 [PMID: 17705086 DOI: 10.1007/s00464-007-9503-6]
- 62 **Dagher I**, Lainas P, Carloni A, Caillard C, Champault A, Smadja C, Franco D. Laparoscopic liver resection for hepatocellular carcinoma. *Surg Endosc* 2008; **22**: 372-378 [PMID: 17704878 DOI: 10.1007/s00464-007-9487-2]
- 63 **Sasaki A**, Nitta H, Otsuka K, Takahara T, Nishizuka S, Wakabayashi G. Ten-year experience of totally laparoscopic liver resection in a single institution. *Br J Surg* 2009; **96**: 274-279 [PMID: 19224518 DOI: 10.1002/bjs.6472]
- 64 **Cannon RM**, Saggi B, Buell JF. Evaluation of a laparoscopic liver resection in the setting of cirrhosis. *HPB (Oxford)* 2014; **16**: 164-169 [PMID: 23600851 DOI: 10.1111/hpb.12098]
- 65 **Laurent A**, Tayar C, Andréoletti M, Lauzet JY, Merle JC, Cherqui D. Laparoscopic liver resection facilitates salvage liver transplantation for hepatocellular carcinoma. *J Hepatobiliary Pancreat Surg* 2009; **16**:

- 310-314 [PMID: 19280110 DOI: 10.1007/s00534-009-0063-0]
- 66 **Buell JF**, Cherqui D, Geller DA, O'Rourke N, Iannitti D, Dagher I, Koffron AJ, Thomas M, Gayet B, Han HS, Wakabayashi G, Belli G, Kaneko H, Ker CG, Scatton O, Laurent A, Abdalla EK, Chaudhury P, Dutton E, Gamblin C, D'Angelica M, Nagorney D, Testa G, Labow D, Manas D, Poon RT, Nelson H, Martin R, Clary B, Pinson WC, Martinie J, Vauthey JN, Goldstein R, Roayaie S, Barlet D, Espat J, Abecassis M, Rees M, Fong Y, McMasters KM, Broelsch C, Busuttill R, Belghiti J, Strasberg S, Chari RS; World Consensus Conference on Laparoscopic Surgery. The international position on laparoscopic liver surgery: The Louisville Statement, 2008. *Ann Surg* 2009; **250**: 825-830 [PMID: 19916210 DOI: 10.1097/SLA.0b013e3181b3b2d8]
- 67 **Vittimberga FJ Jr**, Foley DP, Meyers WC, Callery MP. Laparoscopic surgery and the systemic immune response. *Ann Surg* 1998; **227**: 326-334 [PMID: 9527054 DOI: 10.1097/0000658-199803000-00003]
- 68 **Jacobi CA**, Wenger F, Opitz I, Müller JM. Immunologic changes during minimally invasive surgery. *Dig Surg* 2002; **19**: 459-463 [PMID: 12499737 DOI: 10.1159/000067597]
- 69 **Allendorf JD**, Bessler M, Kayton ML, Oesterling SD, Treat MR, Nowygrod R, Whelan RL. Increased tumor establishment and growth after laparotomy vs laparoscopy in a murine model. *Arch Surg* 1995; **130**: 649-653 [PMID: 7763175 DOI: 10.1001/archsurg.1995.01430060087016]
- 70 **Badia JM**, Ayton LC, Evans TJ, Carpenter AJ, Nawfal G, Kinderman H, Zografos G, Uemoto S, Cohen J, Habib NA. Systemic cytokine response to hepatic resections under total vascular exclusion. *Eur J Surg* 1998; **164**: 185-190 [PMID: 9562278 DOI: 10.1080/110241598750004625]
- 71 **Klegar EK**, Marcus SG, Newman E, Hiotis SP. Diagnostic laparoscopy in the evaluation of the viral hepatitis patient with potentially resectable hepatocellular carcinoma. *HPB (Oxford)* 2005; **7**: 204-207 [PMID: 18333191 DOI: 10.1080/13651820510028819]
- 72 **de la Serna S**, Vilana R, Sánchez-Cabús S, Calatayud D, Ferrer J, Molina V, Fondevila C, Bruix J, Fuster J, Garcia-Valdecasas JC. Results of laparoscopic radiofrequency ablation for HCC. Could the location of the tumour influence a complete response to treatment? A single European centre experience. *HPB (Oxford)* 2015; **17**: 387-393 [PMID: 25545319 DOI: 10.1111/hpb.12379]
- 73 **Buell JF**, Thomas MT, Rudich S, Marvin M, Nagubandi R, Ravindra KV, Brock G, McMasters KM. Experience with more than 500 minimally invasive hepatic procedures. *Ann Surg* 2008; **248**: 475-486 [PMID: 18791368 DOI: 10.1097/SLA.0b013e318185e647]
- 74 **Cillo U**, Noaro G, Vitale A, Neri D, D'Amico F, Gringeri E, Farinati F, Vincenzi V, Vigo M, Zanusi G; HePaTIC Study Group. Laparoscopic microwave ablation in patients with hepatocellular carcinoma: a prospective cohort study. *HPB (Oxford)* 2014; **16**: 979-986 [PMID: 24750429 DOI: 10.1111/hpb.12264]
- 75 **Zaidi N**, Okoh A, Yigitbas H, Yazici P, Ali N, Berber E. Laparoscopic microwave thermosphere ablation of malignant liver tumors: An analysis of 53 cases. *J Surg Oncol* 2016; **113**: 130-134 [PMID: 26659827 DOI: 10.1002/jso.24127]
- 76 **He J**, Amini N, Spolverato G, Hirose K, Makary M, Wolfgang CL, Weiss MJ, Pawlik TM. National trends with a laparoscopic liver resection: results from a population-based analysis. *HPB (Oxford)* 2015; **17**: 919-926 [PMID: 26234323 DOI: 10.1111/hpb.12469]
- 77 **Tsinberg M**, Tellioglu G, Simpfendorfer CH, Walsh RM, Vogt D, Fung J, Berber E. Comparison of laparoscopic versus open liver tumor resection: a case-controlled study. *Surg Endosc* 2009; **23**: 847-853 [PMID: 19116739 DOI: 10.1007/s00464-008-0262-9]
- 78 **Tomassini F**, Scuderi V, Colman R, Vivarelli M, Montalti R, Troisi RI. The single surgeon learning curve of laparoscopic liver resection: A continuous evolving process through stepwise difficulties. *Medicine (Baltimore)* 2016; **95**: e5138 [PMID: 27787369 DOI: 10.1097/MD.0000000000005138]
- 79 **Villani V**, Bohnen JD, Torabi R, Sabbatino F, Chang DC, Ferrone CR. "Idealized" vs. "True" learning curves: the case of laparoscopic liver resection. *HPB (Oxford)* 2016; **18**: 504-509 [PMID: 27317954 DOI: 10.1016/j.hpb.2016.03.610]
- 80 **Smith JA Jr**, Herrell SD. Robotic-assisted laparoscopic prostatectomy: do minimally invasive approaches offer significant advantages? *J Clin Oncol* 2005; **23**: 8170-8175 [PMID: 16278469 DOI: 10.1200/JCO.2005.03.1963]
- 81 **Lim PC**, Kang E, Park DH. Learning curve and surgical outcome for robotic-assisted hysterectomy with lymphadenectomy: case-matched controlled comparison with laparoscopy and laparotomy for treatment of endometrial cancer. *J Minim Invasive Gynecol* 2010; **17**: 739-748 [PMID: 20955983 DOI: 10.1016/j.jmig.2010.07.008]
- 82 **Aragon RJ**, Solomon NL. Techniques of hepatic resection. *J Gastrointest Oncol* 2012; **3**: 28-40 [PMID: 22811867 DOI: 10.3978/j.issn.2078-6891.2012.006]
- 83 **Packiam V**, Bartlett DL, Tohme S, Reddy S, Marsh JW, Geller DA, Tsung A. Minimally invasive liver resection: robotic versus laparoscopic left lateral sectionectomy. *J Gastrointest Surg* 2012; **16**: 2233-2238 [PMID: 23054901 DOI: 10.1007/s11605-012-2040-1]
- 84 **Giulianotti PC**, Coratti A, Sbrana F, Addeo P, Bianco FM, Buchs NC, Annechiarico M, Benedetti E. Robotic liver surgery: results for 70 resections. *Surgery* 2011; **149**: 29-39 [PMID: 20570305 DOI: 10.1016/j.surg.2010.04.002]
- 85 **Spampinato MG**, Coratti A, Bianco L, Caniglia F, Laurenzi A, Puleo F, Ettorre GM, Boggi U. Perioperative outcomes of laparoscopic and robot-assisted major hepatectomies: an Italian multi-institutional comparative study. *Surg Endosc* 2014; **28**: 2973-2979 [PMID: 24853851 DOI: 10.1007/s00464-014-3560-4]
- 86 **Kingham TP**, Leung U, Kuk D, Gönen M, D'Angelica MI, Allen PJ, DeMatteo RP, Laudone VP, Jamagin WR, Fong Y. Robotic Liver Resection: A Case-Matched Comparison. *World J Surg* 2016; **40**: 1422-1428 [PMID: 26913732 DOI: 10.1007/s00268-016-3446-9]
- 87 **Gonzalez-Cicarelli LF**, Quadri P, Daskalaki D, Milone L, Gangemi A, Giulianotti PC. [Robotic approach to hepatobiliary surgery. German version]. *Chirurg* 2016; **87**: 651-662 [PMID: 27470057 DOI: 10.1007/s00104-016-0223-0]
- 88 **Ji WB**, Wang HG, Zhao ZM, Duan WD, Lu F, Dong JH. Robotic-assisted laparoscopic anatomic hepatectomy in China: initial experience. *Ann Surg* 2011; **253**: 342-348 [PMID: 21135692 DOI: 10.1097/SLA.0b013e3181ff4601]
- 89 **Ballantyne GH**, Moll F. The da Vinci telerobotic surgical system: the virtual operative field and telepresence surgery. *Surg Clin North Am* 2003; **83**: 1293-1304, vii [PMID: 14712866 DOI: 10.1016/S0039-6109(03)00164-6]
- 90 **Lanfranco AR**, Castellanos AE, Desai JP, Meyers WC. Robotic surgery: a current perspective. *Ann Surg* 2004; **239**: 14-21 [PMID: 14685095 DOI: 10.1097/01.sla.0000103020.19595.7d]
- 91 **Giulianotti PC**, Coratti A, Angelini M, Sbrana F, Cecconi S, Balestracci T, Caravaglios G. Robotics in general surgery: personal experience in a large community hospital. *Arch Surg* 2003; **138**: 777-784 [PMID: 12860761 DOI: 10.1001/archsurg.138.7.777]
- 92 **Kim KH**, Jung DH, Park KM, Lee YJ, Kim DY, Kim KM, Lee SG. Comparison of open and laparoscopic live donor left lateral sectionectomy. *Br J Surg* 2011; **98**: 1302-1308 [PMID: 21717424 DOI: 10.1002/bjs.7601]
- 93 **Kim KH**, Kang SH, Jung DH, Yoon YI, Kim WJ, Shin MH, Lee SG. Initial Outcomes of Pure Laparoscopic Living Donor Right Hepatectomy in an Experienced Adult Living Donor Liver Transplant Center. *Transplantation* 2017; **101**: 1106-1110 [PMID: 28072754 DOI: 10.1097/TP.0000000000001637]
- 94 **Takahara T**, Wakabayashi G, Nitta H, Hasegawa Y, Katagiri H, Umemura A, Takeda D, Makabe K, Otsuka K, Koeda K, Sasaki A. The First Comparative Study of the Perioperative Outcomes Between Pure Laparoscopic Donor Hepatectomy and Laparoscopy-Assisted Donor Hepatectomy in a Single Institution. *Transplantation* 2017; **101**: 1628-1636 [PMID: 28157736 DOI: 10.1097/TP.0000000000001675]
- 95 **Kaibori M**, Chen YW, Matsui K, Ishizaki M, Tsuda T, Nakatake R, Sakaguchi T, Matsushima H, Miyawaki K, Shindo T, Tateyama T, Kwon AH. Novel liver visualization and surgical simulation system. *J Gastrointest Surg* 2013; **17**: 1422-1428 [PMID: 23797885 DOI: 10.1007/s11605-013-2262-x]

96 **Kingham TP**, Jayaraman S, Clements LW, Scherer MA, Stefansic JD, Jamagin WR. Evolution of image-guided liver surgery: transition

from open to laparoscopic procedures. *J Gastrointest Surg* 2013; **17**: 1274-1282 [PMID: 23645420 DOI: 10.1007/s11605-013-2214-5]

**P- Reviewer:** Corrales FJ, Qin JM, Wang K **S- Editor:** Cui LJ  
**L- Editor:** A **E- Editor:** Lu YJ





Published by **Baishideng Publishing Group Inc**  
7901 Stoneridge Drive, Suite 501, Pleasanton, CA 94588, USA  
Telephone: +1-925-223-8242  
Fax: +1-925-223-8243  
E-mail: [bpgoffice@wjgnet.com](mailto:bpgoffice@wjgnet.com)  
Help Desk: <http://www.f6publishing.com/helpdesk>  
<http://www.wjgnet.com>

