

World Journal of *Gastroenterology*

World J Gastroenterol 2018 November 14; 24(42): 4721-4834



**EDITORIAL**

- 4721 Increased susceptibility of aging gastric mucosa to injury and delayed healing: Clinical implications
Tarnawski AS, Ahluwalia A

REVIEW

- 4728 Liver as a target of human immunodeficiency virus infection
Ganesan M, Poluektova LY, Kharbanda KK, Osna NA

MINIREVIEWS

- 4738 CXC family of chemokines as prognostic or predictive biomarkers and possible drug targets in colorectal cancer
Cabrero-de las Heras S, Martínez-Balibrea E
- 4750 Gut microbiota in common elderly diseases affecting activities of daily living
Shimizu Y

ORIGINAL ARTICLE**Basic Study**

- 4759 Yiguanjian decoction enhances fetal liver stem/progenitor cell-mediated repair of liver cirrhosis through regulation of macrophage activation state
Xu Y, Fan WW, Xu W, Jiang SL, Chen GF, Liu C, Chen JM, Zhang H, Liu P, Mu YP
- 4773 Ubiquitin-like modifier activating enzyme 2 promotes cell migration and invasion through Wnt/ β -catenin signaling in gastric cancer
Li J, Sun X, He P, Liu WQ, Zou YB, Wang Q, Meng XW

Case Control Study

- 4787 Mode of delivery by an ulcerative colitis mother in a case of twins: Immunological differences in cord blood and placenta
Dunsmore G, Koleva P, Sutton RT, Ambrosio L, Huang V, Elahi S

Retrospective Cohort Study

- 4798 Increased end-stage renal disease risk in patients with inflammatory bowel disease: A nationwide population-based study
Park S, Chun J, Han KD, Soh H, Choi K, Kim JH, Lee J, Lee C, Im JP, Kim JS

Retrospective Study

- 4809 Prediction of colorectal tumor grade and invasion depth through narrow-band imaging scoring
Maeyama Y, Mitsuyama K, Noda T, Nagata S, Nagata T, Yoshioka S, Yoshida H, Mukasa M, Sumie H, Kawano H, Akiba J, Araki Y, Kakuma T, Tsuruta O, Torimura T

SYSTEMATIC REVIEWS

- 4821 Burden and outcomes for complex perianal fistulas in Crohn's disease: Systematic review
Panes J, Reinisch W, Rupniewska E, Khan S, Fornis J, Khalid JM, Bojic D, Patel H

ABOUT COVER

Editorial board member of *World Journal of Gastroenterology*, Kazuaki Inoue, MD, PhD, Associate Professor, Department of Internal Medicine, Division of Gastroenterology, Showa University Fujigaoka Hospital, Yokohama 227-8501, Japan

AIMS AND SCOPE

World Journal of Gastroenterology (*World J Gastroenterol*, *WJG*, print ISSN 1007-9327, online ISSN 2219-2840, DOI: 10.3748) is a peer-reviewed open access journal. *WJG* was established on October 1, 1995. It is published weekly on the 7th, 14th, 21st, and 28th each month. The *WJG* Editorial Board consists of 642 experts in gastroenterology and hepatology from 59 countries.

The primary task of *WJG* is to rapidly publish high-quality original articles, reviews, and commentaries in the fields of gastroenterology, hepatology, gastrointestinal endoscopy, gastrointestinal surgery, hepatobiliary surgery, gastrointestinal oncology, gastrointestinal radiation oncology, gastrointestinal imaging, gastrointestinal interventional therapy, gastrointestinal infectious diseases, gastrointestinal pharmacology, gastrointestinal pathophysiology, gastrointestinal pathology, evidence-based medicine in gastroenterology, pancreatology, gastrointestinal laboratory medicine, gastrointestinal molecular biology, gastrointestinal immunology, gastrointestinal microbiology, gastrointestinal genetics, gastrointestinal translational medicine, gastrointestinal diagnostics, and gastrointestinal therapeutics. *WJG* is dedicated to become an influential and prestigious journal in gastroenterology and hepatology, to promote the development of above disciplines, and to improve the diagnostic and therapeutic skill and expertise of clinicians.

INDEXING/ABSTRACTING

World Journal of Gastroenterology (*WJG*) is now indexed in Current Contents[®]/Clinical Medicine, Science Citation Index Expanded (also known as SciSearch[®]), Journal Citation Reports[®], Index Medicus, MEDLINE, PubMed, PubMed Central and Directory of Open Access Journals. The 2018 edition of Journal Citation Reports[®] cites the 2017 impact factor for *WJG* as 3.300 (5-year impact factor: 3.387), ranking *WJG* as 35th among 80 journals in gastroenterology and hepatology (quartile in category Q2).

EDITORS FOR THIS ISSUE

Responsible Assistant Editor: Xiang Li
Responsible Electronic Editor: Yan Huang
Proofing Editor-in-Chief: Lian-Sheng Ma

Responsible Science Editor: Rao-Yu Ma
Proofing Editorial Office Director: Ze-Mao Gong

NAME OF JOURNAL
World Journal of Gastroenterology

ISSN
ISSN 1007-9327 (print)
ISSN 2219-2840 (online)

LAUNCH DATE
October 1, 1995

FREQUENCY
Weekly

EDITORS-IN-CHIEF
Andrzej S Tarnawski, MD, PhD, DSc (Med),
Professor of Medicine, Chief Gastroenterology, VA
Long Beach Health Care System, University of California, Irvine, CA, 5901 E. Seventh Str, Long Beach, CA 90822, United States

EDITORIAL BOARD MEMBERS
All editorial board members resources online at <http://www.wjgnet.com/1007-9327/editorialboard.htm>

EDITORIAL OFFICE
Ze-Mao Gong, Director
World Journal of Gastroenterology
Baishideng Publishing Group Inc
7901 Stoneridge Drive, Suite 501,
Pleasanton, CA 94588, USA
Telephone: +1-925-2238242
Fax: +1-925-2238243
E-mail: editorialoffice@wjgnet.com
Help Desk: <http://www.f6publishing.com/helpdesk>
<http://www.wjgnet.com>

PUBLISHER
Baishideng Publishing Group Inc
7901 Stoneridge Drive, Suite 501,
Pleasanton, CA 94588, USA
Telephone: +1-925-2238242
Fax: +1-925-2238243
E-mail: bpgoffice@wjgnet.com
Help Desk: <http://www.f6publishing.com/helpdesk>
<http://www.wjgnet.com>

PUBLICATION DATE
November 14, 2018

COPYRIGHT
© 2018 Baishideng Publishing Group Inc. Articles published by this Open-Access journal are distributed under the terms of the Creative Commons Attribution Non-commercial License, which permits use, distribution, and reproduction in any medium, provided the original work is properly cited, the use is non commercial and is otherwise in compliance with the license.

SPECIAL STATEMENT
All articles published in journals owned by the Baishideng Publishing Group (BPG) represent the views and opinions of their authors, and not the views, opinions or policies of the BPG, except where otherwise explicitly indicated.

INSTRUCTIONS TO AUTHORS
Full instructions are available online at <http://www.wjgnet.com/bpg/gerinfo/204>

ONLINE SUBMISSION
<http://www.f6publishing.com>

Retrospective Study

Prediction of colorectal tumor grade and invasion depth through narrow-band imaging scoring

Yasuhiko Maeyama, Keiichi Mitsuyama, Tetsuhiro Noda, Shiuchiro Nagata, Tsutomu Nagata, Shinichiro Yoshioka, Hikaru Yoshida, Michita Mukasa, Hiroaki Sumie, Hiroshi Kawano, Jun Akiba, Yuko Araki, Tatsuyuki Kakuma, Osamu Tsuruta, Takuji Torimura

Yasuhiko Maeyama, Keiichi Mitsuyama, Tetsuhiro Noda, Shiuchiro Nagata, Tsutomu Nagata, Shinichiro Yoshioka, Hikaru Yoshida, Michita Mukasa, Hiroaki Sumie, Osamu Tsuruta, Takuji Torimura, Division of Gastroenterology, Department of Medicine, Kurume University School of Medicine, Kurume 830-0011, Japan

Hiroshi Kawano, Department of Gastroenterology, St. Mary's Hospital, Kurume 830-8543, Japan

Jun Akiba, Department of Diagnostic Pathology, Kurume University Hospital, Kurume 830-0011, Japan

Yuko Araki, Tatsuyuki Kakuma, Biostatistics Center, Kurume University School of Medicine, Kurume 830-0011, Japan

ORCID number: Yasuhiko Maeyama (0000-0002-5252-7838); Keiichi Mitsuyama (0000-0002-5959-9607); Tetsuhiro Noda (0000-0003-0439-8637); Shiuchiro Nagata (0000-0002-2238-2455); Tsutomu Nagata (0000-0003-2380-1014); Shinichiro Yoshioka (0000-0001-9068-1783); Hikaru Yoshida (0000-0001-5591-9370); Michita Mukasa (0000-0002-7657-1550); Hiroaki Sumie (0000-0003-0608-7218); Hiroshi Kawano (0000-0001-6431-2562); Jun Akiba (0000-0003-2657-8604); Yuko Araki (0000-0002-3596-3793); Tatsuyuki Kakuma (0000-0002-3713-3099); Osamu Tsuruta (0000-0002-8950-6969); Takuji Torimura (0000-0002-4863-4278).

Author contributions: All authors helped to perform the research, read and approved the final manuscript; Maeyama Y, Mitsuyama K, and Tsuruta O contributed to the conception and design of the study. Maeyama Y and Mitsuyama K wrote the manuscript. Maeyama Y, Noda T, Nagata S, Yoshioka S, Yoshida H, Mukasa M, Sumie H, and Kawano H contributed to patient management. Araki Y and Kakuma T analyzed and interpreted the data and performed the statistical analyses. Akiba J and Tsuruta O performed histopathological analysis.

Institutional review board statement: This study was reviewed and approved by the Ethics Committee of the Kurume University

Hospital (Japan).

Informed consent statement: As this is a retrospective study, an informed consent waiver was granted by the Ethics Committee of the Kurume University Hospital (Japan). All samples were anonymized and de-identified prior to analysis in order to preserve patient confidentiality. Patients signed an informed consent to treatment.

Conflict-of-interest statement: The authors declare no conflicts of interest.

Data sharing statement: No additional data are available.

Open-Access: This article is an open-access article which was selected by an in-house editor and fully peer-reviewed by external reviewers. It is distributed in accordance with the Creative Commons Attribution Non Commercial (CC BY-NC 4.0) license, which permits others to distribute, remix, adapt, build upon this work non-commercially, and license their derivative works on different terms, provided the original work is properly cited and the use is non-commercial. See: <http://creativecommons.org/licenses/by-nc/4.0/>

Manuscript source: Unsolicited manuscript

Correspondence to: Keiichi Mitsuyama, MD, PhD, Associate Specialist, Full Professor, Division of Gastroenterology, Department of Medicine, Kurume University School of Medicine, 67 Asahi-machi, Kurume 830-0011, Japan. ibd@med.kurume-u.ac.jp
Telephone: +81-942-317561
Fax: +81-942-342623

Received: July 3, 2018

Peer-review started: July 4, 2018

First decision: August 25, 2018

Revised: October 19, 2018

Accepted: October 26, 2018

Article in press: October 26, 2018

Published online: November 14, 2018

Abstract

AIM

To determine the usefulness of assigning narrow-band imaging (NBI) scores for predicting tumor grade and invasion depth in colorectal tumors.

METHODS

A total of 161 colorectal lesions were analyzed from 138 patients who underwent endoscopic or surgical resection after conventional colonoscopy and magnifying endoscopy with NBI. The relationships between the surface and vascular patterns of the lesions, as visualized with NBI, and the tumor grade and depth of submucosa (SM) invasion were determined histopathologically. Scores were assigned to distinct features of the surface microstructures of tubular and papillary-type lesions. Using a multivariate analysis, a model was developed for predicting the tumor grade and depth of invasion based on NBI-finding scores.

RESULTS

NBI findings that correlated with a high tumor grade were associated with the "regular/irregular" ($P < 0.0001$) surface patterns and the "avascular area" pattern ($P = 0.0600$). The vascular patterns of "disrupted vessels" ($P = 0.0714$) and "thick vessels" ($P = 0.0133$) but none of the surface patterns were associated with a depth of invasion of $\geq 1000 \mu\text{m}$. In our model, a total NBI-finding score ≥ 1 was indicative of a high tumor grade (sensitivity: 0.97; specificity: 0.24), and a total NBI-finding score ≥ 9 (sensitivity: 0.56; specificity: 1.0) was predictive of a SM invasion depth $\geq 1000 \mu\text{m}$. Scores less than these cutoff values signified adenomas and a SM invasion depth $< 1000 \mu\text{m}$, respectively. Associations were also noted between selected NBI findings and tumor tissue architecture and histopathology.

CONCLUSION

Our multivariate statistical model for predicting tumor grades and invasion depths from NBI-finding scores may help standardize the diagnosis of colorectal lesions and inform therapeutic strategies.

Key words: Colorectal cancer; Magnifying narrow-band imaging; Score; Surface pattern; Vascular pattern

© The Author(s) 2018. Published by Baishideng Publishing Group Inc. All rights reserved.

Core tip: While magnifying endoscopy with narrow-band imaging (NBI) has been integrated into diagnostic histopathology, universal standardized criteria for differentiating non-neoplastic lesions, benign adenomas, and malignant neoplasms using NBI are urgently needed. We propose a multivariate statistical model for predicting the tumor grade and invasion depth from NBI finding scores. A total NBI-finding score ≥ 1 is indicative of a high tumor grade (sensitivity: 0.97; specificity: 0.24), while a score ≥ 9 (sensitivity: 0.56; specificity: 1.0) is predictive of a submucosa invasion depth $\geq 1000 \mu\text{m}$. Our model may

help to standardize the diagnosis of colorectal lesions and inform therapeutic strategies.

Maeyama Y, Mitsuyama K, Noda T, Nagata S, Nagata T, Yoshioka S, Yoshida H, Mukasa M, Sumie H, Kawano H, Akiba J, Araki Y, Kakuma T, Tsuruta O, Torimura T. Prediction of colorectal tumor grade and invasion depth through narrow-band imaging scoring. *World J Gastroenterol* 2018; 24(42): 4809-4820 Available from: URL: <http://www.wjgnet.com/1007-9327/full/v24/i42/4809.htm> DOI: <http://dx.doi.org/10.3748/wjg.v24.i42.4809>

INTRODUCTION

Colorectal cancer is one of the leading causes of cancer-related morbidity and mortality worldwide. Early diagnosis and patient stratification can greatly improve disease outcomes^[1,2]. Colonoscopy remains a mainstay in the screening and diagnosis of colorectal cancer and plays an important role in determining the course of treatment^[3]. The majority of colorectal cancers are known to evolve from preexisting adenomas according to the adenoma-carcinoma sequence^[4]. Therefore, when performing a colonoscopy to diagnose colorectal lesions, it is essential to determine whether a given lesion is a non-neoplastic lesion, benign adenoma, or malignant neoplasm^[5]. It is also important to evaluate the depth of tumor invasion into the submucosa (SM), as this factor has been shown to predict the risk of local recurrence and nodal metastasis^[6,7]. Thus, colorectal cancers limited to the mucosa are unlikely to metastasize, whereas those invading the SM are more likely to metastasize to the lymph nodes and adjacent organs. Additionally, cancers with an SM invasion depth of $1000 \mu\text{m}$ rarely metastasize and are amenable to endoscopic resection, whereas those with an SM invasion depth $\geq 1000 \mu\text{m}$ are more likely to metastasize and require surgery^[8-11].

Recent advances in endoscopic techniques, including the development of chromoendoscopy and magnifying endoscopy with narrow-band imaging (NBI), have attempted to overcome the limitations of conventional colonoscopy and thus yield improvements in the detection, diagnosis, and resection of colorectal lesions. Kudo *et al*^[12,13] employed chromoendoscopy to visualize pit patterns on the surfaces of colorectal mucosal lesions and established a classification of this feature as a reliable diagnostic criterion with which to distinguish between non-neoplastic lesions, benign adenomas, and malignant neoplasms and assign tumor grades^[12-14]. Tobaru *et al*^[15] and Kanao *et al*^[16] used magnifying chromoendoscopy to classify lesions with a V1 pit pattern into distinct subtypes with respect to the depth of tumor invasion into the SM layer, thus consolidating the value of classifying pit patterns as a surrogate measure of tumor invasiveness.

The application of an NBI filter set ($415 \pm 30 \text{ nm}$) during endoscopic imaging was shown to markedly enhance the contrast of vascular patterns in the superficial

layer of tissues, compared with images obtained under broadband illumination^[17]. Since this seminal observation, magnifying endoscopy with NBI has been widely integrated into diagnostic histopathology. NBI has several advantages over chromoendoscopy. For example, it allows the acquisition of endoscopic images with a uniform mucosal pattern across images without dye-spraying. Furthermore, it enables enhanced visualization of vascular features on the mucosal surfaces of lesions that would be difficult to observe by chromoendoscopy, thus augmenting the diagnostic accuracy^[18-21]. To date, many reports have highlighted the clinical usefulness, improved diagnostic accuracy, and increased sensitivity of NBI magnification for observing the surface microstructure (*i.e.*, surface pattern) together with the surface microvessels (*i.e.*, vascular pattern) of colorectal lesions, thus enabling the diagnoses of histologic grade and invasion depth^[22-25]. Indeed, NBI magnification was shown to be effective for determining the surface and vascular patterns of small and diminutive colonic polyps (< 10 mm), thus underscoring the potential of this technique for the accurate diagnosis of the invasion depths of early lesions^[20,26]. This is particularly important, given that early detection is key to successful treatment.

Many of the above reports merely described and categorized various endoscopic observations. Several experts in the field have therefore highlighted the need to universally standardize NBI observation criteria and implement a simple system with which to classify NBI findings for the diagnosis of colorectal lesions^[27-29]. However, the multitude of emergent diagnostic classification systems renders it difficult for physicians with insufficient experience to use such reports to inform precise endoscopic diagnosis in a clinical setting and may lead to subjective variability and a lack of standardization in histopathology reporting.

The present study was undertaken to develop a statistical model for predicting the tumor grade and invasion depth using magnifying endoscopy-NBI in patients harboring suspicious colorectal lesions. We devised a novel scoring system to evaluate the surface and vascular patterns in NBI images and assessed the sensitivity and specificity of our model for distinguishing malignant from non-malignant colorectal lesions. Furthermore, we investigated for the first time the association of the NBI findings of a range of colorectal tumors with tumor tissue architecture and histopathology.

MATERIALS AND METHODS

Patients

Between February 2007 and March 2013, 4762 patients diagnosed with colorectal lesions underwent magnifying endoscopy-NBI at Kurume University Hospital (Japan). Of these, 1422 patients were endoscopically or surgically treated. We retrospectively analyzed the postoperative histopathological data and included 161 lesions from 138 patients for whom the preoperative magnifying endoscopy-NBI findings corresponded with the postoperative histopathological findings. Of the 138

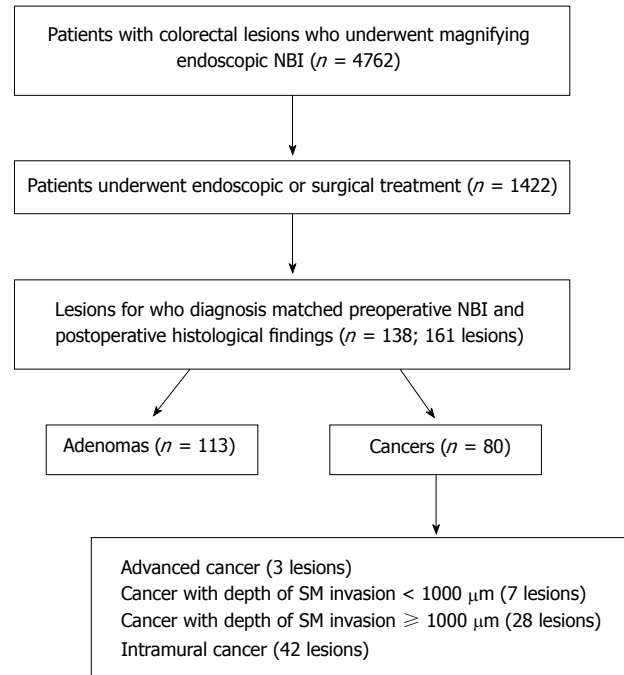

Figure 1 Study design. Schematic of the retrospective study of resected specimens used to develop and validate a novel statistical model based on narrow-band imaging findings for the diagnosis of colorectal lesions. All patients were of Japanese ethnicity and comprised 85 men and 53 women with a mean age of 65.7 ± 10.1 years. NBI: Narrow-band imaging; SM: Submucosa.

patients, 113 underwent endoscopic lesion resection and the remaining 25 underwent surgical resection (Figure 1). The patient population comprised 85 male and 53 female patients with a mean [\pm standard deviation (SD)] age of 65.7 ± 10.1 years. The study protocol was approved by the Ethics Committee of Kurume University Hospital, and an informed consent waiver was granted for the retrospective analysis of endoscopic findings. All samples were anonymized and de-identified prior to analysis to preserve patient confidentiality. All patients had provided informed written consent prior to treatment.

Endoscopic procedure

For bowel preparation prior to the colonoscopy, patients were instructed to ingest 2 L of a polyethylene glycol-electrolyte solution on the morning of the procedure. Unless contraindicated, scopolamine butylbromide (10 mg) was administered via intravenous injection prior to the procedure to minimize bowel spasms during the colonoscopy. Both models of high-resolution video endoscopes (CF-FH260AZI and CF-H260AZI; Olympus Medical Systems Corporation, Tokyo, Japan) used in this study exhibit the capacity to magnify images 75 times. The acquired endoscopic images were evaluated retrospectively and independently by two experienced physicians (Maeyama Y and Tsuruta O) who specialize in endoscopy.

Analysis of endoscopic findings

Based on the NBI findings, colorectal lesions were broadly divided into tubular or papillary types according

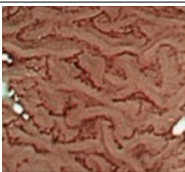
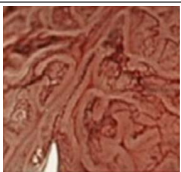
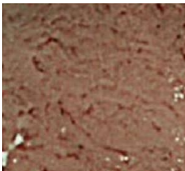
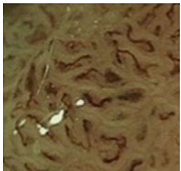
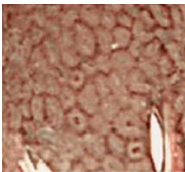

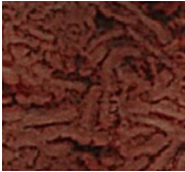
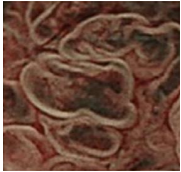
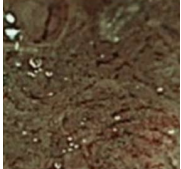
			Tubular type	Papillary type
Visible	Clarity	Clear		
		Unclear		
	Regularity	Regular		
		Irregular		
Invisible				

Figure 2 Classification of surface patterns of colorectal tumors as revealed by narrow-band imaging. Colorectal lesions were broadly classified into tubular or papillary types, based on narrow-band imaging observations of histopathologic appearances and proliferation patterns; this was followed by an evaluation of the microstructure of the superficial layer of each lesion. Regarding the surface pattern, lesions with a clearly visualized surface microstructure were defined as the “clear type,” whereas lesions with a visualized but not readily discerned surface microstructure were defined as the “unclear type.” Lesions with a surface microstructure characterized by uniformly-sized pits in a regularly arranged pattern were defined as the “regular type,” whereas those with an irregular pit size and arrangement were defined as the “irregular type.” Representative images are shown. Magnification: 125 ×.

to their histopathologic appearance and proliferation pattern. The surface and vascular patterns of the lesions were subsequently analyzed as detailed below.

Surface pattern analysis

The surface microstructures of the colorectal lesions were classified as “visible” and “invisible” according to the degree of elevation or flatness of the pit structures on the lesion surface, as well as the relative ease of discerning surface pit patterns. The “visible” types were further subdivided into “clear” and “unclear” subtypes according to clarity, and into “regular” and “irregular” types according to the regularity of glandular structures on the lesion surface. Lesions with a surface microstructure that could be visualized clearly were designated as “clear-type” lesions, whereas those with a visible but poorly-defined surface microstructure were designated as “unclear-type” lesions. Furthermore, lesions in which the surface microstructure exhibited a regular size and arrangement were defined as the “regular” type, whereas those in which the surface microstructure exhibited an irregular

size and arrangement were defined as the “irregular” type. Representative images of the different types of lesions, classified according to their surface pattern as described above, are shown in Figure 2.

Vascular pattern analysis

The vessel microstructures on the surfaces of colorectal lesions were classified as “visible” and “invisible,” and the “visible” type was further subdivided into “disturbed arrangement,” “disrupted vessels,” “varying caliber,” “size irregularity,” “thick vessels,” “avascular area,” and “vessel meandering” (Figure 3). “Disturbed arrangement” was defined as a disturbance in the form, size, and arrangement of the microvessels. “Disrupted vessels” was defined as evident disruption of the microvessels, “varying caliber” was defined as variance in the caliber of the same vessel, “size irregularity” was defined as variance in caliber among different vessels, “thick vessels” was defined as markedly green-colored vessels, “avascular area” was defined as an area with no visible vessels, and “vessel meandering” was defined


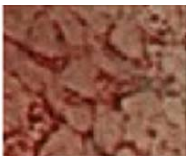
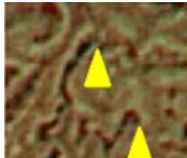
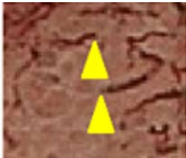
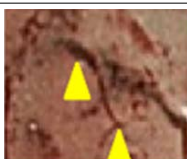









		Tubular type	Papillary type
Visible	Lack of uniformity		
	Disrupted vessels		
	Caliber change		
	Varying caliber		
	Thick vessels		
	Avascular area		
	Vessel meandering		
Invisible			

Figure 3 Vascular patterns of colorectal tumors as revealed by narrow-band imaging endoscopy. Colorectal lesions were broadly classified into tubular or papillary types based on narrow-band imaging observations of the histopathologic appearances and proliferation patterns, followed by an evaluation of the microvessel architecture. "Disturbed arrangement" was defined as a disturbance in the form, size, and arrangement of microvessels; "disrupted vessels" was defined as an evident disruption of the microvessels; "varied caliber" was defined as a variance of caliber in the same vessel; "size irregularity" was defined as variance in caliber among different vessels; "thick vessels" was defined as an area harboring cyan-colored vessels relative to vessels in adjacent areas; "avascular area" was defined as an area with no visible vessels; and "vessel meandering" was defined as evident meandering of the blood vessels along a twisting and winding path. Representative images are shown. The locations of vessels representative of each vascular pattern and classification are denoted by arrowheads. Magnification: 125 ×.

as evident meandering of the blood vessels, whereby tortuous vessels exhibited a twisting and winding path.

Histopathological analysis

Endoscopically or surgically resected specimens were immediately fixed in 40 g/L formaldehyde and subsequently stained with hematoxylin and eosin. All

histopathological specimens were evaluated by an experienced gastrointestinal pathologist who was blinded to the endoscopic diagnosis.

Evaluation of the depth of invasion of tumors: The vertical depth of invasion of each lesion into the SM was measured as described by Kitajima *et al*^[9]. The lesions

were divided into two groups: lesions with a depth of invasion < 1000 μm (SM cancer with < 1000 μm invasion) and those with a depth of invasion \geq 1000 μm (SM cancer with \geq 1000 μm invasion).

Evaluation of the histological architecture of the tumor: Based on a report by Tobaru *et al.*^[15], the tumor tissue architecture was evaluated with respect to the degeneration/prolapse of the epithelial lining, variation in vessel caliber and/or disturbed arrangement of the glandular ducts, histological differentiation grade of the tumor, degree of superficial desmoplastic reaction, degree of loss of the muscularis mucosae (residual muscularis), and presence/absence of granuloma formation.

Development of a model for predicting tumor grade and invasion depth

The associations of the surface and vascular patterns of colorectal lesions, as revealed by NBI, with the tumor grade and depth of invasion were determined through a multivariate analysis based on a logistic regression model. This analysis was followed by a stepwise selection of variables related to the NBI-findings and the determination of scores based on the estimated statistical values.

Statistical analysis

A multivariate analysis (logistic regression) included selected variables from among the explained variables (from endoscopic findings) that were found to correlate with the objective variables (pathological diagnosis, invasion depth) during the univariate analysis. The adjusted value (*z* score or *t* score) was obtained by dividing the partial regression coefficient by the standard error of the mean to yield the maximum possible difference, after which the sums of the extracted endoscopic scores were considered. Receiver operating characteristic (ROC) curve modeling was used to determine approximate cut-off values. All statistical analyses were performed using SAS version 9.3 (SAS Institute Inc., Cary, NC, United States) and R version 3.1.2^[30]. The statistical analyses in this study were performed and reviewed by Yuko Araki and Tatsuyuki Kakuma from the Biostatistics Center of the Kurume University School of Medicine (Kurume, Japan).

RESULTS

Lesions and tumor types

The 161 specimens excised from 138 patients in whom diagnosed colorectal lesions correlated directly with pre-operative NBI findings included 81 adenomas and 80 cancers (intramural cancer, 42 lesions; cancer with a depth of SM invasion < 1000 μm , 7 lesions; cancer with a depth of SM invasion \geq 1000 μm , 28 lesions; advanced cancer infiltrated beyond the muscular layer, 3 lesions; Figure 1).

Diagnosis of the tumor grade and invasion depth based on NBI findings

First, a multivariate analysis was conducted to determine the association of NBI findings with the tumor grade and depth of invasion into the SM (Table 1). NBI findings that correlated with a diagnosis of a high tumor grade were associated with an "irregular" surface pattern, irrespective of whether the lesion was tubular ($P < 0.0001$) or papillary ($P < 0.0001$), as well as an "avascular area" vascular pattern ($P = 0.0600$). Regarding predictions of the depth of invasion, the vascular patterns of "disrupted vessels" ($P = 0.0714$) and "thick vessels" ($P = 0.0133$) were associated with a depth of invasion of \geq 1000 μm , whereas no surface patterns were associated with this parameter.

The scores for each of the above-mentioned NBI findings were assigned based on the estimated statistical values and were followed by the development of a model for independently predicting the tumor grade and depth of invasion (Table 2). In this model, a total tumor grade score of ≥ 1 had a sensitivity of 0.97 and specificity of 0.24 for a diagnosis of cancer (Figure 4A). Similarly, a total depth of tumor invasion score of ≥ 9 had a sensitivity of 0.56 and specificity of 1.0 for tumors with an SM invasion depth \geq 1000 μm (Figure 4B). NBI findings with scores less than these cut-off values were considered adenomas and to have a SM invasion depth < 1000 μm , respectively.

Relationship of NBI findings with tumor tissue architecture

Table 3 shows the relationship of the NBI findings used to predict the tumor grade and invasion depth with the tumor tissue architecture. Of the surface pattern categories, the "regular/irregular" pattern was associated with degeneration/prolapse of the lining epithelium, regularity of glandular duct arrangement, and degree of loss of the muscularis mucosae in both the tubular and papillary types ($P < 0.05$) and with the presence/absence of granuloma formation only in papillary-type lesions.

Of the vascular pattern categories, the presence/absence and extent of the "avascular area" was found to associate with the degree of degeneration/prolapse of the lining epithelium, regularity of glandular duct arrangement, degree of superficial differentiation, presence/absence of a superficial desmoplastic reaction, degree of loss of the muscularis mucosae, and presence/absence of granuloma formation only in tubular-type lesions. The presence or absence of "disrupted vessels" was found to associate with the degree of degeneration or prolapse of the lining epithelium, regularity of glandular duct arrangement, degree of superficial desmoplastic reaction, degree of loss of the muscularis mucosae, and presence/absence of granuloma formation in both tubular- and papillary-type lesions. The "thick vessels" pattern was found to associate with the degree of degeneration or prolapse of lining epithelium in both

Table 1 Relationship of narrow-band imaging findings with tumor grade and invasion depth

	Dependent variable	Independent variable ¹	Univariate analysis		Multivariate analysis	
			Odds ratio (95%CI)	P value	Odds ratio (95%CI)	P value
Tumor grade	Probability of cancer AUC = 0.89	Irregular (tubular type)	0.034 [0.013, 0.088]	< 0.0001	46.81 [14.55, 184.48]	< 0.0001
		Irregular (papillary type)	0.034 [0.013, 0.088]	< 0.0001	47.21 [7.51, 512.05]	< 0.0001
		Avascular area	0.048 [0.006, 0.376]	< 0.0001	16.3 [1.69, 396.35]	0.06
Invasion depth	Probability of SM deep invasive cancer ² AUC = 0.70	Disrupted vessels	0.169 [0.058, 0.488]	0.0004	3.63 [0.98, 17.69]	0.0714
		Thick vessels	0.509 [0.127, 2.037]	0.3325	22.86 [2.55, 537.18]	0.0133

¹Colorectal lesions were classified into tubular and papillary types based on narrow-band imaging observations of the histopathologic appearances and proliferation patterns; ²Submucosa (SM) deep invasive cancer: SM invasion depth ≥ 1000 μm . SM: Submucosa; AUC: Area under the curve.

Table 2 Narrow-band imaging scoring system for predicting tumor grade and invasion depth

	Variable	Value ³	Score ⁴
Tumor grade ¹	Surface pattern = regular/irregular	Irregular (tubular type)	5
		Regular (tubular type)	1
		Irregular (papillary type)	3
		Regular (papillary type)	0
	Vascular pattern = avascular area	Present	1
Invasion depth ²	Vascular pattern = disrupted vessels	Absent	0
		Present	3
	Vascular pattern = thick vessels	Absent	1
		Present	6
		Absent	1

¹Tumor grade: Total score ≥ 1 , suggestive of cancer; total score < 1 , suggestive of adenoma [sensitivity, 0.97; specificity, 0.24; area under the curve (AUC) = 0.89]; ²Invasion depth: Total score ≥ 9 , suggestive of submucosa (SM) invasion depth ≥ 1000 μm ; total score < 9 , suggestive of SM invasion depth < 1000 μm (sensitivity, 0.56; specificity, 1.0; AUC = 0.80); ³Colorectal lesions were classified into tubular and papillary types based on narrow-band imaging observations of the histopathologic appearances and proliferation patterns; ⁴Scores were calculated based on the parameter estimates and standard errors in the multivariate logistic regression model. The adjusted value (z score or t score) was obtained by dividing the partial regression coefficient by the standard error of the mean to yield the maximum possible difference; the sum was subsequently considered. Receiver operating characteristic curve modeling was used to determine a cut-off with approximate values.

tubular- and papillary-type lesions and with the regularity of glandular duct arrangement, presence/absence of superficial desmoplastic reaction, and degree of loss of the muscularis mucosae only in tubular-type lesions.

Relationships of tumor grade and invasion depth with tumor tissue architecture

Table 4 presents the relationships of the tumor grade and depth of invasion with the tissue architecture. The histological findings of degeneration or prolapse of the lining epithelium ($P < 0.001$) and irregular glandular duct size/arrangement ($P < 0.0001$) were significantly associated with a higher tumor grade.

Furthermore, the histological findings of degeneration or prolapse of the lining epithelium ($P = 0.001$), moderate or poor superficial differentiation ($P = 0.027$), superficial desmoplastic reaction ($P < 0.0001$), loss of the muscularis mucosae ($P < 0.0001$), and granuloma formation ($P = 0.002$) were significantly associated with a deeper invasion (≥ 1000 μm), relative to a lesser depth of invasion (< 1000 μm).

DISCUSSION

In this study, we were the first to assign scores to the NBI findings of a series of colorectal lesions with the

intent to correlate the tumor grade and invasion depth with the surface and vascular microarchitectures of polyps imaged using NBI. Based on the estimated statistical values and a multivariate analysis (logistic regression), we developed a model for predicting the tumor grade and depth of invasion from NBI findings and demonstrated the sensitivity and specificity of this model for differentiating non-neoplastic colorectal lesions, benign adenomas, and malignant neoplasms.

The NBI findings of an "irregular" surface pattern and "avascular area" vascular pattern were identified as important predictors of the tumor grade. A recent report described the problems and limitations of predicting the tumor grade based solely on the vascular pattern as revealed through NBI observations^[26]. Indeed, we determined the NBI surface pattern to be superior to the vascular pattern intensity, a measure of microvascular density, for differentiating hyperplastic from other non-neoplastic polyps. We expect that the accuracy of tumor grading based on NBI findings will improve if evaluations are based on both the vascular and surface patterns.

The NBI findings of the "disrupted vessels" and "thick vessels" vascular patterns were found to be useful for diagnosing the depth of tumor invasion, consistent with previous studies^[31]. However, the surface pattern was

Table 3 Relationship of narrow-band imaging findings to colorectal tumor tissue architecture

	Variable	Classification ¹	Tissue architecture					
			Lining epithelium degeneration/prolapse	Glandular duct arrangement	Superficial differentiation	Superficial desmoplastic reaction	Muscularis mucosae	Granuloma formation
Surface pattern	Visible/	Tubular	a	a	a	a	a	a
	Invisible	Papillary	b	c	c	a	a	a
	Clarity	Tubular	a	a	c	c	a	a
		Papillary	a	a	c	n.a.	a	a
	Regular/	Tubular	a	a	b	c	a	b
	Irregular	Papillary	a	a	c	n.a.	a	a
Vascular pattern	Disturbed arrangement	Tubular	a	a	a	a	a	a
		Papillary	a	a	b	c	a	a
	Disrupted vessels	Tubular	a	a	c	a	a	a
		Papillary	a	a	c	a	a	a
	Varying caliber	Tubular	a	a	c	a	a	b
		Papillary	c	c	c	a	b	b
	Size irregularity	Tubular	a	a	a	a	a	a
		Papillary	a	a	b	c	a	a
	Thick vessels	Tubular	a	a	b	a	a	c
		Papillary	a	c	c	c	c	b
	Avascular area	Tubular	a	a	a	a	a	a
		Papillary	c	c	c	b	c	c
	Vessel meandering	Tubular	c	c	c	c	c	c
		Papillary	a	b	c	c	a	a

¹Colorectal lesions were classified into tubular and papillary types based on narrow-band imaging observations of the histopathologic appearances and proliferation patterns. ^a $P < 0.05$; $0.05 < ^bP < 0.1$; ^c $P > 0.1$. n.a.: Not available.

Table 4 Relationships of tumor grade and invasion depth with tissue architecture n (%)

	Variable	Tumor grade			Invasion depth		
		Adenoma ($n = 81$)	Cancer ¹ ($n = 49$)	P value	SM invasion depth $\geq 1000 \mu\text{m}$ ($n = 49$)	SM invasion depth $< 1000 \mu\text{m}$ ($n = 31$)	P value
Lining epithelium degeneration/prolapse	Absent	69 (85.2)	20 (40.8)	< 0.0001	20 (40.8)	1 (3.2)	0.001
	Present	12 (14.8)	29 (59.2)		29 (59.2)	30 (96.8)	
Irregularity in glandular duct size/arrangement	Absent	54 (66.7)	10 (20.4)	< 0.0001	10 (20.4)	1 (3.2)	0.113
	Present	27 (33.3)	39 (79.6)		39 (79.6)	25 (80.6)	
Superficial differentiation	Well-diff.		42 (85.7)		42 (85.7)	20 (64.5)	0.027
	Moderately diff.		7 (14.3)		7 (14.3)	10 (32.3)	
	Poorly diff.		0 (0.0)		0 (0.0)	1 (3.2)	
Superficial desmoplastic reaction	Absent	81 (100)	47 (95.9)	0.273	47 (95.9)	17 (54.8)	< 0.0001
	Present	0 (0.0)	2 (4.1)		2 (4.1)	14 (45.2)	
Loss of muscularis mucosae	Absent	0 (0.0)	3 (6.1)	0.099	3 (6.1)	29 (93.5)	< 0.0001
	Present	81 (100)	46 (93.9)		46 (93.9)	2 (6.5)	
Granuloma formation	Absent	80 (98.8)	44 (89.8)	0.054	44 (89.8)	19 (61.3)	0.002
	Present	1 (1.2)	5 (10.2)		5 (10.2)	2 (38.7)	

¹Intramucosal cancer (confined to the mucosa); diff.: Differentiated; SM: Submucosa.

not shown to be useful for predicting the depth of tumor invasion into the SM in the present study. This finding is likely attributable to the following factors: (1) in elevated lesions, tumors may exhibit deep invasion of the SM layer while maintaining a surface pattern characteristic of an intramucosal lesion; and (2) in superficial lesions (particularly depressed lesions), classification of the surface pattern into a regular or irregular type is more difficult than in elevated lesions. Our findings also agree with those of previous studies. Misawa *et al.*^[32] analyzed the depth of the surface pattern relative to the macroscopic type and reported that the rate of accurate diagnosis was lower for depressed lesions.

The vascular pattern exhibits a high level of contrast, enabling relatively uniform images to be obtained in any setting. In contrast, the surface pattern can undergo changes depending on the angle or magnification scale of observation. Further study is warranted to determine the parameters that would facilitate a precise evaluation of surface patterns.

The clinical usefulness, diagnostic accuracy, sensitivity, and superiority of NBI relative to chromoendoscopy have been well-established^[18-21]. However, many of the existing reports have merely observed many types of different endoscopic findings and classified these into categories according to their surface and/or vascular

ATumor grade
ROC curve

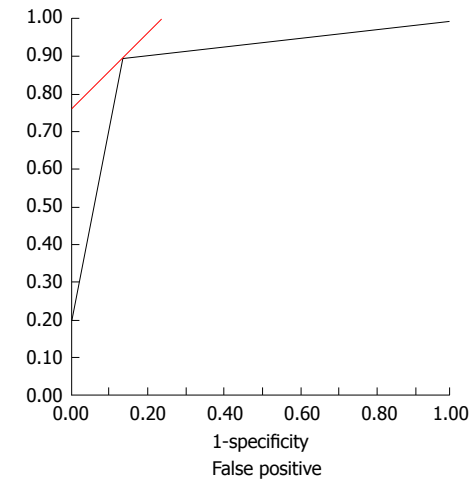

y1 = "Cancer" (positive)

AUC 0.89507

ROC table

X	Probability-specificity	Sensitivity	Sensitivity-(1-specificity)	True positive	True negative	False positive	False negative
		0.0000	0.0000	0	76	0	60
6.000000	0.9501	0.0000	0.2000	12	76	0	48
5.000000	0.8801	0.0921	0.7000	42	69	7	18
3.000000	0.5218	0.1316	0.8833	53	66	10	7
2.000000	0.2961	0.1316	0.9000	54	66	10	6
1.000000	0.1395	0.7632	0.9667	58	18	58	2
0.000000	0.0588	1.0000	1.0000	60	0	76	0
0.000000	0.0588	1.0000	1.0000	60	0	76	0

BInvasion depth
ROC curve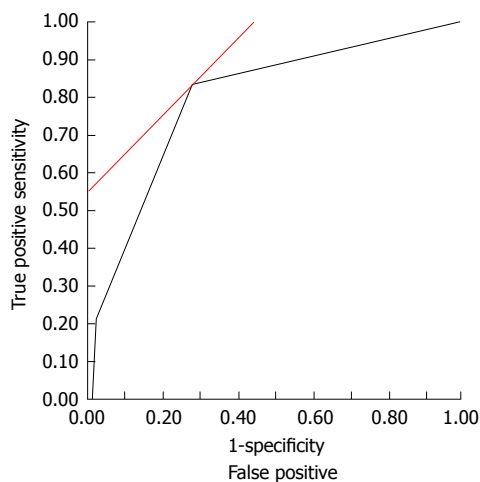 y22 = "SM invasion depth $\geq 1000 \mu\text{m}$ " (positive)

AUC 0.80461

ROC table

X	Probability-specificity	Sensitivity	Sensitivity-(1-specificity)	True positive	True negative	False positive	False negative
		0.0000	0.0000	0	118	0	18
9.000000	0.9520	0.0000	0.0556	1	118	0	17
7.000000	0.7823	0.0169	0.2222	4	116	2	14
4.000000	0.2168	0.2712	0.8333	15	86	32	3
2.000000	0.0477	1.0000	1.0000	18	0	118	0
2.000000	0.0477	1.0000	1.0000	18	0	118	0

Figure 4 Development of a model for predicting the tumor grade and depth of submucosal invasion in colorectal tumors based on narrow-band imaging findings. The associations of surface and vascular patterns [as visualized by narrow-band imaging (NBI)] with the tumor grade (A) and depth of submucosa (SM) invasion (B) were analyzed in a multivariate analysis based on a logistic regression model, followed by the stepwise selection of variables from the NBI findings. A scoring system was established based on the statistical values thus estimated, and a model was developed for predicting the tumor grades and SM invasion depths of colorectal tumors. ROC: Receiver operating characteristic; AUC: Area under the curve.

patterns^[22-25]. In routine clinical practice, a precise endoscopic diagnosis cannot be based easily or reliably on such reports because the diagnostic accuracy may be compromised by subjective interpretations and inter-observer variability. Indeed, multiple expert groups have advocated for a simple classification system and universal standardized diagnostic criteria^[27-29]. NBI-based classification systems have also been proposed. The JNET classification comprises four vessel and surface pattern categories. Specifically, Types 1, 2A, 2B, and 3 correlate with the histopathological findings of hyperplastic polyp/sessile serrated polyp, low-grade intramucosal neoplasia, high-grade intramucosal neoplasia/shallow SM invasive cancer, and deep SM invasive cancer, respectively^[29]. The NICE classification is based on lesion color, microvascular

architecture, and surface pattern and comprises three types. Types 1, 2, and 3 are indices for hyperplastic lesions, adenoma or mucosal carcinoma, and deep SM invasive carcinoma, respectively^[33]. In the present study, we used statistical methods to independently score the surface and vascular patterns visualized by NBI. Subsequently, we developed a statistical model to predict the tumor grade and depth of invasion from these parameters. The sensitivity and specificity of our model for a precise diagnosis were demonstrated in patients with a range of colorectal lesions. Importantly, the sensitivity and specificity of our prediction model can be adjusted by changing the cut-off values for the total score, which enables tailoring to the objectives of the NBI examination in clinical practice. Thus, by using a

ROC curve analysis, endoscopists can ascertain whether changing the cut-off values would improve diagnostic accuracy.

Based on the results obtained to date, we propose an efficient and highly precise endoscopic prediction model for diagnosing malignant colorectal tumors and differentiating these lesions from pre-malignant adenomas. This diagnostic tool will enable clinicians to determine the most appropriate therapeutic strategy and individualize treatment. We propose the following diagnostic strategy, which should be evaluated in future prospective studies. First, clinicians should screen patients suspected of harboring colorectal cancer/lesions using magnifying endoscopy with NBI, and then use our highly sensitive model to analyze the NBI findings and the predict tumor grade. A lesion diagnosed as adenoma would be subjected to endoscopic treatment, whereas a lesion diagnosed as cancer should be subjected to a surgical operation. Following resection, the residual lesions should be examined by chromoendoscopy for a pit pattern diagnosis to determine the real extent of cancer invasion^[34]. Here, endoscopists should use our model to predict the depth of tumor invasion to enhance the specificity of diagnosis and minimize unnecessary surgery.

Additionally, this study evaluated NBI findings in relation to the tumor tissue architecture in colorectal cancers. To the best of our knowledge, no previous study has conducted a direct comparison of this type. Our results suggest that an “irregular” surface pattern, which is associated with a higher tumor grade, may reflect irregularity in the size and arrangement of the glandular ducts.

Our finding that the “avascular area” vascular pattern correlated with a high tumor grade may seem counterintuitive, given that tumor progression is typically accompanied by an increase in the blood vessel density and thickness^[26]. However, as we observed an association of the “avascular area” vascular pattern with the incidence of a desmoplastic reaction, we speculate that this pattern may reflect an amorphous region arising from the resorption of glandular ducts and blood vessels consequent to a desmoplastic reaction at the tumor invasive edge. “Disrupted vessels,” an NBI finding that predicts the depth of tumor invasion, would seem to indirectly reflect degeneration or prolapse of the lining epithelium induced by deep SM invasion of the tumor, with a concomitant loss of the muscularis mucosae. These phenomena may increase the fragility of this type of tumor, leading to the risks of rupture and spillage during surgical resection. Furthermore, “thick vessels” may reflect vascular congestion in the SM layer, which arises as a result of massive tumor invasion and, presumably, neoangiogenesis.

Although our model is both novel and promising, this retrospective study is limited by its nature as a single-center analysis of exclusively Japanese patients. Therefore, the results cannot be generalized directly to

other institutes or ethnic groups. Subsequent studies should evaluate this new technology and scoring model in diverse populations and ethnic groups, determine inter- and intra-observer variability, and conduct prospective studies in patients who have not yet been diagnosed. Additionally, the model should also be validated in other cohorts of patients with colorectal polyps.

In conclusion, the NBI finding-based scoring system proposed in this study demonstrated good specificity and sensitivity for predicting the tumor grade and depth of invasion and, thereby, for determining appropriate therapeutic strategies in patients with colorectal tumors.

ARTICLE HIGHLIGHTS

Research background

Colonoscopy is currently the most useful examination method for finding, diagnosing, and treating colorectal lesions. When a lesion is found by colonoscopy, the surgeon must first determine whether it is nontumorous or tumorous. If it is tumorous, it must be assessed as adenoma or cancer. If it is cancer, it is essential to diagnose its depth. Intramucosal carcinomas are unlikely to metastasize, while carcinomas that invade into the submucosa (SM) are more likely to metastasize to the lymph nodes. Carcinomas with a depth of SM invasion < 1000 μm almost never metastasize, while those with a depth of SM invasion $\geq 1000 \mu\text{m}$ are more likely to metastasize. Accordingly, distinguishing which lesions have a depth of SM invasion < 1000 μm (indicated for endoscopic therapy) is important when selecting a treatment.

Narrow-band imaging (NBI) was recently developed as a novel form of image-enhanced endoscopy that has several advantages over chromoendoscopy. Not only is pigment not used, NBI allows for the acquisition of endoscopic images with a uniform mucosal pattern across images. Further, vascular findings in the mucosal surface, which are difficult to observe with chromoendoscopy, can be enhanced and observed in more detail with NBI. Several studies have reported that using NBI to observe the fine architecture of a lesion's surface (surface pattern) and microvessels (vascular pattern) is useful for diagnosing the grade and depth of colorectal tumors. However, all of these studies placed endoscopic findings into categories expressed as numbers or letters. These can be difficult to use in actual clinical practice, particularly for inexperienced endoscopists. If the important findings observed using NBI can be appropriately selected and quantified, it would enable more precise predictions of colorectal tumor grade and depth, which would be extremely useful in deciding treatment strategies, including for endoscopic resection.

Research motivation

Several NBI-based classification systems have been proposed earlier. However, these systems are difficult to rely upon due to subjectivity and inter-observer variability. There is therefore a need to identify a more objective classification that can be easily interpreted by endoscopists during routine clinical practice.

Research objectives

We therefore wanted to determine a model for predicating tumor grade using NBI scores. We developed a multivariate statistical model for predicting tumor grades and invasion depths from NBI-finding scores. We determined the utility of this model in patients with a range of colorectal lesions and propose an efficient prediction model for diagnosing colorectal lesions and differentiating malignant lesions from pre-malignant adenomas. Such a model would then help clinicians determine the most appropriate therapeutic strategies.

Research methods

This was a retrospective examination of the correlations between NBI findings and histopathological findings at the site of colorectal tumorous lesions that were endoscopically or surgically resected after regular observation with colonoscopy and observation with NBI magnifying endoscopy. NBI findings and the tumor grade and depth of invasion at the site examined with NBI were analyzed using multivariate analysis based on a logistic regression model.

The results were used to create a model for predicting tumor grade and depth. In addition, we performed the first-ever examination of correlations between colorectal tumor NBI findings and histopathological architecture.

Research results

This study demonstrated the usefulness of using statistical methods to score NBI findings to determine tumor grade. Using findings of both the surface pattern and vascular pattern, we created a model for predicting the grade and depth of colorectal tumors. Another novel finding of this study came from the comparison of colorectal tumor NBI findings and tissue architecture. Because clear contrast of vascular patterns can be obtained using NBI, it is possible to obtain relatively uniform images under any conditions. However, when observing surface patterns, the findings that are evaluated changed depending on the angle and rate of magnification. Therefore, further research is required to overcome these issues. This study was limited by only including Japanese subjects and because it was a single-center, retrospective study. Going forward, a prospective study that includes other institutions should be conducted.

Research conclusions

The NBI finding scoring system proposed in this study could be a useful marker for predicting tumor grade and depth of invasion in colorectal tumors, which could also be applied in deciding treatment plans. The sensitivity and specificity of this predictive model can be adjusted by changing the total score to suit the goal of the NBI examination. Previous results have indicated that to efficiently and precisely carry out endoscopic diagnostics and decide treatment plans for colorectal tumors, NBI should be performed first, then the sensitivity of the tumor grade predictive model should be increased to pick up as many carcinomas as possible. Next, the specificity of the depth predictive model should be increased to reduce over-surgery. Finally, chromoendoscopy should be used to observe the remaining lesions to diagnose their pit patterns. The results of this study indicate that "irregularity," an NBI finding useful for diagnosing colorectal tumor grade, may reflect the presence of size disparities and irregular pathways in glandular ducts. An "avascular area" could reflect an amorphous region arising from reduced glandular duct density caused by exposure to a desmoplastic reaction. Further, "disrupted vessels," an NBI finding useful in diagnosing the depth of tumor invasion, may indirectly reflect degeneration or prolapse of the lining epithelium caused by deep invasion of the tumor and consequent loss of the muscularis mucosae, which leads to fragility of the tumor surface. "Thick vessels" may reflect vascular congestion in the SM layer caused by massive tumor invasion.

Research perspectives

It would be helpful to conduct a prospective study that includes more cases using the predictive model proposed in this study.

REFERENCES

- 1 Brenner H, Jansen L, Ulrich A, Chang-Claude J, Hoffmeister M. Survival of patients with symptom- and screening-detected colorectal cancer. *Oncotarget* 2016; **7**: 44695-44704 [PMID: 27213584 DOI: 10.18632/oncotarget.9412]
- 2 Moore JS, Aulet TH. Colorectal Cancer Screening. *Surg Clin North Am* 2017; **97**: 487-502 [PMID: 28501242 DOI: 10.1016/j.suc.2017.01.001]
- 3 Bresalier RS. Management of high-risk colonoscopy patients. *Gastrointest Endosc Clin N Am* 2010; **20**: 629-640 [PMID: 20889068 DOI: 10.1016/j.giec.2010.07.015]
- 4 Vogelstein B, Fearon ER, Hamilton SR, Kern SE, Preisinger AC, Leppert M, Nakamura Y, White R, Smits AM, Bos JL. Genetic alterations during colorectal-tumor development. *N Engl J Med* 1988; **319**: 525-532 [PMID: 2841597 DOI: 10.1056/NEJM198809013190901]
- 5 Kaimakliotis PZ, Chandrasekhara V. Endoscopic mucosal resection and endoscopic submucosal dissection of epithelial neoplasia of the colon. *Expert Rev Gastroenterol Hepatol* 2014; **8**: 521-531 [PMID: 24661135 DOI: 10.1586/17474124.2014.902305]
- 6 Haggitt RC, Glotzbach RE, Soffer EE, Wruble LD. Prognostic factors in colorectal carcinomas arising in adenomas: implications for lesions removed by endoscopic polypectomy. *Gastroenterology* 1985; **89**: 328-336 [PMID: 4007423]
- 7 Nivatvongs S, Rojanasakul A, Reiman HM, Dozois RR, Wolff BG, Pemberton JH, Beart RW Jr, Jacques LF. The risk of lymph node metastasis in colorectal polyps with invasive adenocarcinoma. *Dis Colon Rectum* 1991; **34**: 323-328 [PMID: 1848810]
- 8 Kudo S. Endoscopic mucosal resection of flat and depressed types of early colorectal cancer. *Endoscopy* 1993; **25**: 455-461 [PMID: 8261988 DOI: 10.1055/s-2007-1010367]
- 9 Kitajima K, Fujimori T, Fujii S, Takeda J, Ohkura Y, Kawamata H, Kumamoto T, Ishiguro S, Kato Y, Shimoda T, Iwashita A, Ajioka Y, Watanabe H, Watanabe T, Muto T, Nagasako K. Correlations between lymph node metastasis and depth of submucosal invasion in submucosal invasive colorectal carcinoma: a Japanese collaborative study. *J Gastroenterol* 2004; **39**: 534-543 [PMID: 15235870 DOI: 10.1007/s00535-004-1339-4]
- 10 Yamamoto S, Watanabe M, Hasegawa H, Baba H, Yoshinara K, Shiraishi J, Kitajima M. The risk of lymph node metastasis in T1 colorectal carcinoma. *Hepatogastroenterology* 2004; **51**: 998-1000 [PMID: 15239233]
- 11 Watanabe T, Itabashi M, Shimada Y, Tanaka S, Ito Y, Ajioka Y, Hamaguchi T, Hyodo I, Igarashi M, Ishida H, Ishiguro M, Kanemitsu Y, Kokudo N, Muro K, Ochiai A, Oguchi M, Ohkura Y, Saito Y, Sakai Y, Ueno H, Yoshino T, Fujimori T, Koinuma N, Morita T, Nishimura G, Sakata Y, Takahashi K, Takiuchi H, Tsuruta O, Yamaguchi T, Yoshida M, Yamaguchi N, Kotake K, Sugihara K; Japanese Society for Cancer of the Colon and Rectum. Japanese Society for Cancer of the Colon and Rectum (JSCCR) guidelines 2010 for the treatment of colorectal cancer. *Int J Clin Oncol* 2012; **17**: 1-29 [PMID: 22002491 DOI: 10.1007/s10147-011-0315-2]
- 12 Kudo S, Hirota S, Nakajima T, Hosobe S, Kusaka H, Kobayashi T, Himori M, Yagyu A. Colorectal tumours and pit pattern. *J Clin Pathol* 1994; **47**: 880-885 [PMID: 7962600]
- 13 Kudo S, Tamura S, Nakajima T, Yamano H, Kusaka H, Watanabe H. Diagnosis of colorectal tumorous lesions by magnifying endoscopy. *Gastrointest Endosc* 1996; **44**: 8-14 [PMID: 8836710]
- 14 Saito S, Tajiri H, Ikegami M. Endoscopic features of submucosal deeply invasive colorectal cancer with NBI characteristics : S Saito et al. Endoscopic images of early colorectal cancer. *Clin J Gastroenterol* 2015; **8**: 353-359 [PMID: 26661443 DOI: 10.1007/s12328-015-0616-5]
- 15 Tobaru T, Mitsuyama K, Tsuruta O, Kawano H, Sata M. Subclassification of type VI pit patterns in colorectal tumors: relation to the depth of tumor invasion. *Int J Oncol* 2008; **33**: 503-508 [PMID: 18695879]
- 16 Kanao H, Tanaka S, Oka S, Kaneko I, Yoshida S, Arihiro K, Yoshihara M, Chayama K. Clinical significance of type V(I) pit pattern subclassification in determining the depth of invasion of colorectal neoplasms. *World J Gastroenterol* 2008; **14**: 211-217 [PMID: 18186557 DOI: 10.3748/wjg.14.211]
- 17 Gono K, Obi T, Yamaguchi M, Ohya N, Machida H, Sano Y, Yoshida S, Hamamoto Y, Endo T. Appearance of enhanced tissue features in narrow-band endoscopic imaging. *J Biomed Opt* 2004; **9**: 568-577 [PMID: 15189095 DOI: 10.1117/1.1695563]
- 18 Tischendorf JJ, Wasmuth HE, Koch A, Hecker H, Trautwein C, Winograd R. Value of magnifying chromoendoscopy and narrow band imaging (NBI) in classifying colorectal polyps: a prospective controlled study. *Endoscopy* 2007; **39**: 1092-1096 [PMID: 18072061 DOI: 10.1055/s-2007-966781]
- 19 Katagiri A, Fu KI, Sano Y, Ikematsu H, Horimatsu T, Kaneko K, Muto M, Yoshida S. Narrow band imaging with magnifying colonoscopy as diagnostic tool for predicting histology of early colorectal neoplasia. *Aliment Pharmacol Ther* 2008; **27**: 1269-1274 [PMID: 18284647 DOI: 10.1111/j.1365-2036.2008.03650.x]
- 20 Sano Y, Ikematsu H, Fu KI, Emura F, Katagiri A, Horimatsu T, Kaneko K, Soetikno R, Yoshida S. Meshed capillary vessels by use of narrow-band imaging for differential diagnosis of small colorectal polyps. *Gastrointest Endosc* 2009; **69**: 278-283 [PMID: 18951131 DOI: 10.1016/j.giec.2008.04.066]
- 21 Wada Y, Kudo SE, Misawa M, Ikehara N, Hamatani S. Vascular

- pattern classification of colorectal lesions with narrow band imaging magnifying endoscopy. *Dig Endosc* 2011; **23** Suppl 1: 106-111 [PMID: 21535214 DOI: 10.1111/j.1443-1661.2011.01109.x]
- 22 **Kanao H**, Tanaka S, Oka S, Hirata M, Yoshida S, Chayama K. Narrow-band imaging magnification predicts the histology and invasion depth of colorectal tumors. *Gastrointest Endosc* 2009; **69**: 631-636 [PMID: 19251003 DOI: 10.1016/j.gie.2008.08.028]
 - 23 **Oba S**, Tanaka S, Oka S, Kanao H, Yoshida S, Shimamoto F, Chayama K. Characterization of colorectal tumors using narrow-band imaging magnification: combined diagnosis with both pit pattern and microvessel features. *Scand J Gastroenterol* 2010; **45**: 1084-1092 [PMID: 20350257 DOI: 10.3109/00365521003734166]
 - 24 **Oka S**, Tanaka S, Takata S, Kanao H, Chayama K. Clinical usefulness of narrow band imaging magnifying classification for colorectal tumors based on both surface pattern and microvessel features. *Dig Endosc* 2011; **23** Suppl 1: 101-105 [PMID: 21535213 DOI: 10.1111/j.1443-1661.2011.01108.x]
 - 25 **Hayashi N**, Tanaka S, Kanao H, Oka S, Yoshida S, Chayama K. Relationship between narrow-band imaging magnifying observation and pit pattern diagnosis in colorectal tumors. *Digestion* 2013; **87**: 53-58 [PMID: 23343970 DOI: 10.1159/000343940]
 - 26 **East JE**, Suzuki N, Bassett P, Stavrinidis M, Thomas HJ, Guenther T, Tekkis PP, Saunders BP. Narrow band imaging with magnification for the characterization of small and diminutive colonic polyps: pit pattern and vascular pattern intensity. *Endoscopy* 2008; **40**: 811-817 [PMID: 18828077 DOI: 10.1055/s-2008-1077586]
 - 27 **Oba S**, Tanaka S, Sano Y, Oka S, Chayama K. Current status of narrow-band imaging magnifying colonoscopy for colorectal neoplasia in Japan. *Digestion* 2011; **83**: 167-172 [PMID: 21266811 DOI: 10.1159/000321807]
 - 28 **Tanaka S**, Sano Y. Aim to unify the narrow band imaging (NBI) magnifying classification for colorectal tumors: current status in Japan from a summary of the consensus symposium in the 79th Annual Meeting of the Japan Gastroenterological Endoscopy Society. *Dig Endosc* 2011; **23** Suppl 1: 131-139 [PMID: 21535219 DOI: 10.1111/j.1443-1661.2011.01106.x]
 - 29 **Sano Y**, Tanaka S, Kudo SE, Saito S, Matsuda T, Wada Y, Fujii T, Ikematsu H, Uraoka T, Kobayashi N, Nakamura H, Hotta K, Horimatsu T, Sakamoto N, Fu KI, Tsuruta O, Kawano H, Kashida H, Takeuchi Y, Machida H, Kusaka T, Yoshida N, Hirata I, Terai T, Yamano HO, Kaneko K, Nakajima T, Sakamoto T, Yamaguchi Y, Tamai N, Nakano N, Hayashi N, Oka S, Iwatate M, Ishikawa H, Murakami Y, Yoshida S, Saito Y. Narrow-band imaging (NBI) magnifying endoscopic classification of colorectal tumors proposed by the Japan NBI Expert Team. *Dig Endosc* 2016; **28**: 526-533 [PMID: 26927367 DOI: 10.1111/den.12644]
 - 30 **R Core Team**. R: A language and environment for statistical computing. (2014) R Foundation for Statistical Computing, Vienna, Austria. Available from: URL: <http://www.R-project.org/>
 - 31 **Hirata M**, Tanaka S, Oka S, Kaneko I, Yoshida S, Yoshihara M, Chayama K. Evaluation of microvessels in colorectal tumors by narrow band imaging magnification. *Gastrointest Endosc* 2007; **66**: 945-952 [PMID: 17963882 DOI: 10.1016/j.gie.2007.05.053]
 - 32 **Misawa M**, Kudo SE, Wada Y, Nakamura H, Toyoshima N, Hayashi S, Mori Y, Kudo T, Hayashi T, Wakamura K, Miyachi H, Yamamura F, Hamatani S. Magnifying narrow-band imaging of surface patterns for diagnosing colorectal cancer. *Oncol Rep* 2013; **30**: 350-356 [PMID: 23673484 DOI: 10.3892/or.2013.2471]
 - 33 **Tanaka S**, Hayashi N, Oka S, Chayama K. Endoscopic assessment of colorectal cancer with superficial or deep submucosal invasion using magnifying colonoscopy. *Clin Endosc* 2013; **46**: 138-146 [PMID: 23614123 DOI: 10.5946/ce.2013.46.2.138]
 - 34 **Wada Y**, Kashida H, Kudo SE, Misawa M, Ikehara N, Hamatani S. Diagnostic accuracy of pit pattern and vascular pattern analyses in colorectal lesions. *Dig Endosc* 2010; **22**: 192-199 [PMID: 20642608 DOI: 10.1111/j.1443-1661.2010.00983.x]

P- Reviewer: Fiori E, Kato J, Matsuda A **S- Editor:** Ma RY

L- Editor: A **E- Editor:** Huang Y





Published by **Baishideng Publishing Group Inc**
7901 Stoneridge Drive, Suite 501, Pleasanton, CA 94588, USA
Telephone: +1-925-223-8242
Fax: +1-925-223-8243
E-mail: bpgoffice@wjgnet.com
Help Desk: <http://www.f6publishing.com/helpdesk>
<http://www.wjgnet.com>



ISSN 1007-9327

