

[全部](#)[新闻](#)[图片](#)[视频](#)[更多](#)[设置](#)[工具](#)

找到约 5,250 条结果 (用时 0.52 秒)

Google 学术 : Dentinogenic ghost cell tumor – an unusual case report

... tumour, dentinogenic ghost cell tumour and ghost cell ... - Ledesma-Montes - 被引用次数 : 141

The dentinogenic ghost cell tumor - Tajima - 被引用次数 : 37

... ghost cell tumor: a case report with cytologic findings - Stone - 被引用次数 : 41

Dentinogenic ghost cell tumor—a rare case report with review of ...

<https://www.ncbi.nlm.nih.gov/pmc/articles/PMC5682399/> - 翻译此页

作者 : Y Agrawal - 2017 - 相关文章

2017年3月6日 - Dentinogenic ghost cell tumors (DGCT) are very rare tumors considered as solid variants of calcifying epithelial odontogenic cysts (CEOC).

[Abstract](#) · [Introduction](#) · [Case presentation](#) · [Discussion](#)

Giant dentinogenic ghost cell tumor: A case report. - NCBI

<https://www.ncbi.nlm.nih.gov/pubmed/29753697> - 翻译此页

作者 : CD Soares - 2018 - 相关文章

Giant dentinogenic ghost cell tumor: A case report. ... Dentinogenic ghost cell tumor (DGCT), a rare, benign odontogenic tumor with aggressive behavior, causes ...

Dentinogenic ghost cell tumor - NCBI - NIH

<https://www.ncbi.nlm.nih.gov/pmc/articles/PMC3162870/> ▼ 翻译此页

作者 : SB Singhaniya - 2009 - 被引用次数 : 23 - 相关文章

Dentinogenic ghost cell tumor (DGCT) is a rare tumorous form of calcifying ... The purpose of this article is to report a case of dentinogenic ghost cell tumor in a ...

[Abstract](#) · [INTRODUCTION](#) · [CASE REPORT](#) · [DISCUSSION](#)



Match Overview



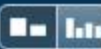

1	Crossref 42 words Konstantakis, Dimitrios, Panagiota Kosyfaki, Harald Ebhardt, Rainer Schmelzeisen, and Pit Jakob Voss. "Intraoss	2%
2	Crossref 19 words Hong, S.P. "Calcifying odontogenic cyst", Oral Surgery, Oral Medicine, Oral Pathology, 199107	1%
3	Internet 19 words crawled on 09-Jun-2017 www.i-scholar.in	1%
4	Crossref 18 words Freedman, P.D.. "Calcifying odontogenic cyst", Oral Surgery, Oral Medicine, Oral Pathology, 197507	1%
5	Internet 18 words crawled on 12-Mar-2016 nepjol.info	1%
6	Crossref 17 words Desai, Rajiv S., Rajesh Sabnis, Bansari A. Bhuta, and Archana Yadav. "Calcifying Cystic Odontogenic Tumor in ...	1%
7	Crossref 14 words Li, B.B.. "Ghost cell odontogenic carcinoma transformed from a dentinogenic ghost cell tumor of maxilla after mu ...	1%
8	Internet 14 words crawled on 14-May-2016 www.iarc.fr	1%
9	Crossref 14 words R. Rojo, J.C. Prados-Frutos, I. Gutierrez Lázaro, J.A. H... guedas Alonso. "Calcifying odontogenic cysts", Journal o	1%
10	Internet 14 words crawled on 03-Dec-2014 www.ncbi.nlm.nih.gov	1%

Name of Journal: *World Journal of Clinical Cases*

Manuscript NO: 41366

Manuscript Type: CASE REPORT

Dentinogenic ghost cell tumor: A case report

Patankar SR et al. Dentinogenic ghost cell tumor

Sangeeta R Patankar, Palak Khetan, Sheetal K Choudhari, Harshal Suryavanshi

Abstract

BACKGROUND

Dentinogenic ghost cell tumor (DGCT) is an uncommon locally invasive



Dentinogenic ghost cell tumor: A case report



全部

图片

新闻

视频

购物

更多

设置

工具

找到约 9,050 条结果 (用时 0.33 秒)

Google 学术 : Dentinogenic ghost cell tumor: A case report

... tumour, dentinogenic ghost cell tumour and ghost cell ... - Ledesma-Montes - 被引用次数 : 148

The dentinogenic ghost cell tumor - Tajima - 被引用次数 : 41

... and treatment of dentinogenic ghost cell tumor - Sun - 被引用次数 : 40

Dentinogenic ghost cell tumor—a rare case report with review of ...

<https://www.ncbi.nlm.nih.gov/pmc/articles/PMC5682399/> - 翻译此页

作者 : Y Agrawal - 2017 - 相关文章

Dentinogenic ghost cell tumor (DGCT), also known as odontogenic ghost cell tumor, is considered as a rare neoplastic variant of calcifying odontogenic cyst (COC). COC constitute 1–2% of all odontogenic tumors and 2–14% of COC are mainly solid tumors (1).

Abstract · Introduction · Case presentation · Discussion

Giant dentinogenic ghost cell tumor: A case report. - NCBI

<https://www.ncbi.nlm.nih.gov/pubmed/29753697> - 翻译此页

作者 : CD Soares - 2018 - 相关文章

1. Oral Surg Oral Med Oral Pathol Oral Radiol. 2018 Oct;126(4):e215-e219. doi: 10.1016/j.oooo.2018.04.003. Epub 2018 Apr 18.

Dentinogenic ghost cell tumor: a case report and review of the literature.

<https://www.ncbi.nlm.nih.gov/pubmed/19426902> - 翻译此页

作者 : M Juneja - 2009 - 被引用次数 : 25 - 相关文章

Oral Surg Oral Med Oral Pathol Oral Radiol Endod. 2009 May;107(5):e17-22. doi: 10.1016/j.tripleo.2009.01.033. Dentinogenic ghost cell tumor: a case report ...

[国内版](#)[国际版](#)[Chat with Bing](#)

Dentinogenic ghost cell tumor: A case report



Sign in

All

Images

Videos

翻译成中文

关闭取词

Make Bing your search engine >

53,600 Results

Any time ▾

Dentinogenic ghost cell tumor (DGCT) is a rare tumorous form of calcifying odontogenic cyst and only a small number of cases have been described. It is a locally invasive neoplasm that is characterized by ameloblastoma-like epithelial islands, ghost cells and dentinoid.

[Dentinogenic ghost cell tumor - PubMed Central \(PMC\)](#)

www.ncbi.nlm.nih.gov/pmc/articles/PMC3162870/

Is this answer helpful?

[Dentinogenic ghost cell tumor - PubMed Central \(PMC\)](#)

www.ncbi.nlm.nih.gov › ... › v.13(2); Jul-Dec 2009

Dentinogenic ghost cell tumor (DGCT) is a rare tumorous form of calcifying odontogenic cyst and only a small number of cases have been described. It is a locally invasive neoplasm that is characterized by ameloblastoma-like epithelial islands, **ghost cells** and dentinoid. The present **report** describes ...

[A peripheral dentinogenic ghost cell tumor: A case report ...](#)

<https://www.sciencedirect.com/science/article/pii/S2212555817300327>

Dentinogenic ghost cell tumors (DGCTs) are extremely rare, accounting for less than 0.5% of all odontogenic tumors. DGCTs were described initially as solid neoplasms of ...

Author: Masanobu Yamatoji, Mari Igarashi, Sh... Publish Year: 2017

[Dentinogenic ghost cell tumor - PubMed Central \(PMC\)](#)

www.ncbi.nlm.nih.gov › ... › v.20(1); Jan-Apr 2016

Dentinogenic ghost cell tumor (DGCT) is a rare, odontogenic neoplasm which is considered to be a solid variant of calcifying odontogenic cyst (COC) with locally aggressive behavior.