

[全部](#)[新闻](#)[图片](#)[视频](#)[购物](#)[更多](#)[设置](#)[工具](#)

找到约 63,200 条结果 (用时 0.64 秒)

Transcatheter aortic valve implantation in a heart transplant recipient ...

<https://www.ncbi.nlm.nih.gov/pubmed/21168756> ▼ [翻译此页](#)作者: M Seiffert - 2010 - 被引用次数: 10 - [相关文章](#)

Transcatheter aortic valve implantation in a heart transplant recipient: a case ... (1)Department of Cardiovascular Surgery, University Heart Center Hamburg, ... Symptomatic severe aortic stenosis occasionally occurs in the allograft long after heart ... We report a first case of successful transapical TAVI in a heart transplant ...

缺少字词: Minimal 19

Transcatheter Aortic Valve Replacement in a Nonagenarian - NCBI - NIH

<https://www.ncbi.nlm.nih.gov/pmc/articles/PMC3649784/> ▼ [翻译此页](#)作者: A Kneitz - 2013 - 被引用次数: 1 - [相关文章](#)

This result suggests that transcatheter aortic valve implantation can enable ... implantation; patient selection; surgical procedures, minimally invasive ... Case Report ... Today, we are able to offer a new approach to valvular repair that has been ... There has even been a report of successful implantation in a 101-year-old ...

缺少字词: allograft recipient 19 transplantation-

Cardiac Surgery After Heart Transplantation: Elective Opera ...

https://journals.lww.com/transplantationdirect/.../Cardiac_Surgery_After_Hea... - [翻译此页](#)作者: J Goekler - 2017 - 被引用次数: 1 - [相关文章](#)

There are only case reports on mitral and aortic valve surgery showing that it seems ... Retransplantation remains the last therapeutic option for cardiac allograft failure ... HTx recipients with cardiac surgery after HTx other than retransplantation ... mitral stenosis (MS) 10 years after HTx and was successfully operated with a ...

Cover Story: Fifteen Years of TAVR; Where Are We Now? - American ...

<https://www.acc.org/latest-in.../19/.../fifteen-years-of-tavr-where-are-we-now> ▼ [翻译此页](#)

2017年7月20日 - Transcatheter aortic valve replacement (TAVR), first performed in 2002, "has ... prospective, non-randomized, ADVANCE study of patients with symptomatic, ... (AHA)/ACC Focused Update on valvular heart disease gave a Class I ... via transfemoral access and SAVR.³ With the transthoracic approach, ...

缺少字词: Case Minimal allograft recipient transplantation-

Match Overview



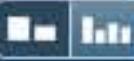

There are no matching sources for this report.

1

Name of Journal: *World Journal of Clinical Cases***Manuscript NO:** 45523**Manuscript Type:** CASE REPORT**Successful minimal approach transcatheter aortic valve replacement in an allograft heart recipient 19 years post transplantation for severe aortic stenosis: A case report**Avula S *et al.* Transcatheter Aortic Valve Replacement in transplant heart

Sravani Avula, Sudhir Mungee, Marco A Barzallo

Abstract**BACKGROUND**

Aortic stenosis is one of the rare valvular complications in a transplanted heart. Over the



All

Images

Videos

翻译成中文

关闭取词

26,100 Results

Any time ▾

Transcatheter Aortic Valve Implantation in a Heart ...

<https://www.sciencedirect.com/science/article/pii/S0041134510015824>

Transcatheter aortic valve implantation (TAVI) has evolved into a feasible therapeutic option for the management of selected patients with **severe aortic stenosis** and high or prohibitive risk for standard surgery. **Symptomatic severe aortic stenosis** occasionally occurs in the **allograft** long after **heart transplantation**.

Cited by: 8

Author: M. Seiffert, S. Meyer, O. Franzen, L. Con...

Publish Year: 2010

Transcatheter Aortic Valve Implantation After Heart ...

[https://www.annalsthoracicsurgery.org/article/S0003-4975\(10\)01871-0/fulltext](https://www.annalsthoracicsurgery.org/article/S0003-4975(10)01871-0/fulltext)

Conventional cardiac surgical procedures after orthotopic **heart transplantation** are generally uncommon. We **report** the **case** of a 67-year-old man who had **severe** symptomatic **aortic stenosis** develop 9 **years** after **heart transplantation**. After joint evaluation of the cardiovascular team, **transcatheter aortic valve** implantation was preferred due to patient medical conditions.

Cited by: 6

Author: Giuseppe Bruschi, Federico De Marco, J...

Publish Year: 2010

Successful cerebral thrombectomy for a nonagenarian with ...

[surgicalneurologyint.com/surgicalint-articles/successful-cerebral-thrombectomy-for-a...](https://www.surgicalneurologyint.com/surgicalint-articles/successful-cerebral-thrombectomy-for-a...) ▾

Background:Thromboembolic events are infrequent but serious complications of **transcatheter aortic valve** implantation (TAVI), occurring in 2.3–10% of the patients.However, the cause of **post-TAVI** stroke is unclear. **Case Description:**A 90-year-old female underwent transfemoral-TAVI for **severe aortic stenosis**.Ten days later, she presented with an ischemic stroke of the left middle cerebral artery ...

Transcatheter Aortic Valve Implantation in a Heart ...

https://www.researchgate.net/publication/49693466_Transcatheter_Aortic_Valve...

We report a case of **successful transfemoral transcatheter aortic valve** replacement in a lung transplant recipient with a symptomatic severe aortic stenosis, severe left ventricular dysfunction ...