

World Journal of *Nephrology*

World J Nephrol 2019 June 28; 8(3): 44-74





MINIREVIEWS

- 44 Point of care renal ultrasonography for the busy nephrologist: A pictorial review
Koratala A, Bhattacharya D, Kazory A

ORIGINAL ARTICLE

Observational Study

- 59 Static pressures, intra-access blood flow and dynamic Kt/V profiles in the prediction of dialysis access function
Koratala A, Dass B, Alquadan KF, Sharma S, Singhania G, Ejaz AA

CASE REPORT

- 67 A rare presentation of spontaneous atheroembolic renal disease: A case report
Piranavan P, Rajan A, Jindal V, Verma A

ABOUT COVER

Editorial Board Member of *World Journal of Nephrology*, Sebastian Dolf, MD, PhD, Doctor, Department of Nephrology, University Hospital Essen, Essen 45122, Netherlands

AIMS AND SCOPE

World Journal of Nephrology (*World J Nephrol*, *WJN*, online ISSN 2220-6124, DOI: 10.5527) is a peer-reviewed open access academic journal that aims to guide clinical practice and improve diagnostic and therapeutic skills of clinicians.

The *WJN* covers topics concerning kidney development, renal regeneration, kidney tumors, therapy of renal disease, hemodialysis, peritoneal dialysis, kidney transplantation, diagnostic imaging, evidence-based medicine, epidemiology and nursing. Priority publication will be given to articles concerning diagnosis and treatment of nephrology diseases. The following aspects are covered: Clinical diagnosis, laboratory diagnosis, differential diagnosis, imaging tests, pathological diagnosis, molecular biological diagnosis, immunological diagnosis, etc.

We encourage authors to submit their manuscripts to *WJN*. We will give priority to manuscripts that are supported by major national and international foundations and those that are of great basic and clinical significance.

INDEXING/ABSTRACTING

The *WJN* is now abstracted and indexed in PubMed, PubMed Central, China National Knowledge Infrastructure (CNKI), China Science and Technology Journal Database (CSTJ), and Superstar Journals Database.

RESPONSIBLE EDITORS FOR THIS ISSUE

Responsible Electronic Editor: Jie Wang

Proofing Production Department Director: Yun-Xiaojian Wu

NAME OF JOURNAL

World Journal of Nephrology

ISSN

ISSN 2220-6124 (online)

LAUNCH DATE

February 6, 2012

FREQUENCY

Irregular

EDITORS-IN-CHIEF**EDITORIAL BOARD MEMBERS**

<https://www.wjnet.com/2220-6124/editorialboard.htm>

EDITORIAL OFFICE

Jin-Lei Wang, Director

PUBLICATION DATE

June 28, 2019

COPYRIGHT

© 2019 Baishideng Publishing Group Inc

INSTRUCTIONS TO AUTHORS

<https://www.wjnet.com/bpg/gerinfo/204>

GUIDELINES FOR ETHICS DOCUMENTS

<https://www.wjnet.com/bpg/GerInfo/287>

GUIDELINES FOR NON-NATIVE SPEAKERS OF ENGLISH

<https://www.wjnet.com/bpg/gerinfo/240>

PUBLICATION MISCONDUCT

<https://www.wjnet.com/bpg/gerinfo/208>

ARTICLE PROCESSING CHARGE

<https://www.wjnet.com/bpg/gerinfo/242>

STEPS FOR SUBMITTING MANUSCRIPTS

<https://www.wjnet.com/bpg/GerInfo/239>

ONLINE SUBMISSION

<https://www.f6publishing.com>

A rare presentation of spontaneous atheroembolic renal disease: A case report

Paramarajan Piranavan, Ashna Rajan, Vishal Jindal, Ashish Verma

ORCID number: Paramarajan Piranavan (0000-0003-2323-7206); Ashna Rajan (0000-0002-3818-500X); Vishal Jindal (0000-0001-9265-0251); Ashish Verma (0000-0002-0606-7084).

Author contributions: Piranavan P, Rajan A, and Verma A provided direct patient care, collected data, and performed follow-up. Piranavan P and Rajan A performed the literature review and wrote the manuscript. Verma A and Vishal Jindal helped locate the relevant literature and draft the manuscript. All authors read and approved the final manuscript.

Informed consent statement: Informed written consent was obtained from the patient for publication of this case report and any accompanying histological images. A copy of the written consent is available for the review of the journal's editor-in-chief.

Conflict-of-interest statement: The authors declare that they have no competing interests or relevant financial relationships with either individuals or organizations.

CARE Checklist (2016) statement: The manuscript was checked according to the CARE Checklist (2016).

Open-Access: This article is an open-access article which was selected by an in-house editor and fully peer-reviewed by external reviewers. It is distributed in accordance with the Creative Commons Attribution Non Commercial (CC BY-NC 4.0) license, which permits others to

Paramarajan Piranavan, Ashna Rajan, Vishal Jindal, Department of Medicine, Saint Vincent Hospital, Worcester, MA 01608, United States

Ashish Verma, Division of Nephrology, Saint Vincent Hospital, Worcester, MA 01608, United States

Corresponding author: Paramarajan Piranavan, MD, Doctor, Resident (PGY3), Department of Medicine, Saint Vincent Hospital, 123, Summer Street, Worcester, MA 01608, United States.

paramaraja.piranavan@stvincenthospital.com

Telephone: +1-508-3635000

Fax: +1-508-3639798

Abstract

BACKGROUND

Atheroembolic renal disease (AERD) is caused by occlusion of the small renal arteries from embolized cholesterol crystals arising from ulcerated atherosclerotic plaques. This usually manifests as isolated renal disease or involvement from systemic atheroembolic disease. Here we report a case of AERD that responded well to steroid therapy.

CASE SUMMARY

A 62-year-old woman with a history of hypertension and stage IIIa chronic kidney disease was referred for rapidly worsening renal function over a 4-month period. She complained of swollen legs, dyspnea on exertion, and two episodes of epistaxis about a month prior to admission. She reported no history of invasive vascular procedures, use of radio contrast agents, or treatment with anticoagulants or thrombolytic agents. Urinalysis showed a few red blood cells and granular casts. Serology was positive for cytoplasmic antineutrophil cytoplasmic antibodies (c-ANCA). Non-contrast-enhanced computed tomography of the chest, abdomen, and pelvis showed diffuse atherosclerotic changes in the aortic arch. Thus, c-ANCA-associated vasculitis was suspected, and the patient was started on pulse intravenous methylprednisolone. Her renal biopsy showed evidence of AERD. She was discharged with oral prednisone, and her renal function continued to improve during the initial follow-up.

CONCLUSION

In cases of non-vasculitis-associated ANCA, a high degree of clinical suspicion is required to pursue the diagnosis of spontaneous AERD in patients with clinical or radiological evidence of atherosclerotic burden. Although no specific treatment is available, the potential role of statins and steroids requires

distribute, remix, adapt, build upon this work non-commercially, and license their derivative works on different terms, provided the original work is properly cited and the use is non-commercial. See: <http://creativecommons.org/licenses/by-nc/4.0/>

Manuscript source: Unsolicited manuscript

Received: February 8, 2019

Peer-review started: February 12, 2019

First decision: March 15, 2019

Revised: April 1, 2019

Accepted: April 8, 2019

Article in press: April 8, 2019

Published online: June 28, 2019

P-Reviewer: Al-Haggar M, Tanaka H, Yorioka N, Trimarchi H, Markic D

S-Editor: Dou Y

L-Editor: A

E-Editor: Wang J



exploration.

Key words: Atheroembolic renal disease; Antineutrophil cytoplasmic antibodies associated vasculitis; Chronic kidney disease; Case report

©The Author(s) 2019. Published by Baishideng Publishing Group Inc. All rights reserved.

Core tip: Spontaneous atheroembolic renal disease (AERD) is a rare clinical entity. The role of antineutrophil cytoplasmic antibodies (ANCA) in atheroembolic diseases remains to be elucidated. Here, we report a case of rapidly progressive renal failure initially managed as cytoplasmic-ANCA associated renal disease but subsequently diagnosed as AERD with renal biopsy that responded surprisingly well to steroid therapy in a 62-year-old female patient. The patient was discharged with oral prednisone, and her renal function continued to improve during the initial follow-up. Although no specific treatment is available, the potential role of steroids requires exploration.

Citation: Piranavan P, Rajan A, Jindal V, Verma A. A rare presentation of spontaneous atheroembolic renal disease: A case report. *World J Nephrol* 2019; 8(3): 67-74

URL: <https://www.wjnet.com/2220-6124/full/v8/i3/67.htm>

DOI: <https://dx.doi.org/10.5527/wjn.v8.i3.67>

INTRODUCTION

Atheroembolic renal disease (AERD) is an important yet underdiagnosed kidney disease that remains in need of further research. It can manifest as isolated renal disease or as a part of systemic atheroembolic disease^[1]. AERD is caused by occlusion of the small arteries in the kidneys due to embolizing cholesterol crystals arising from ulcerated atherosclerotic plaques^[2]. AERD generally occurs in patients aged > 60 years and generally complicates widespread atherosclerosis^[3]. Increased invasive procedures, awareness, and patient longevity with atherosclerotic vascular disease as well as routine use of thrombolytic and anticoagulants in clinical practice are some of the main reasons behind the increase in incidence of AERD^[4,5].

Although 60%-80% of cases occur following invasive procedures like angiography or vascular surgery, spontaneous cases are not uncommon^[3,6]. Studies have shown poor renal outcomes and patient survival rates associated with AERD^[3]. The dialysis requirement in AERD is variable per several studies as 37%-61%^[2,7]. Moreover, the 1-year reported mortality rate associated with AERD is very high and variable at 13%-81%^[8,9]. Here we report a case of rapidly progressive renal failure initially managed as cytoplasmic antineutrophil cytoplasmic antibodies (c-ANCA) associated renal disease but subsequently diagnosed as AERD that responded surprisingly well to steroid therapy.

CASE PRESENTATION

Chief complaints

A 62-year-old woman with a history of stage IIIa chronic kidney disease (CKD) was referred to our hospital for rapidly worsening renal function with hyperkalemia and metabolic acidosis. Her baseline creatinine level was 1.5 mg/dL but had increased to 5.62 mg/dL over a period of 4 mo.

History of present illness

She has noticed bilateral lower-extremity edema and dyspnea on exertion 2 wk prior to the presentation. She denied any hemoptysis, chest pain, nausea, or vomiting. She had two episodes of epistaxis about a month prior to admission. She had two admissions over the prior 6 mo for hypertensive encephalopathy and influenza pneumonia with hypoxemic respiratory failure. There was no history of any invasive vascular procedures, use of radio-contrast agents, or treatment with anticoagulants or thrombolytic agents.

History of past illness

Her relevant medical history included poorly controlled hypertension, hyperlipidemia, transient ischemic attack (TIA), diastolic heart failure, reactive airway disease, nephrolithiasis status post-lithotripsy, and osteoarthritis with nonsteroidal anti-inflammatory drug usage.

Personal and family history

She reported no family history of renal disease or thrombosis. She was a non-smoker and not a current alcohol user.

Physical examination upon admission

Her vitals were within normal limits and physical exam was normal except for bilateral lower-extremity edema and diminished breath sounds at the lung bases.

Laboratory examinations

Laboratory examination revealed normocytic normochromic anemia, serum eosinophilia (10%), hyperkalemia, metabolic acidosis, elevated creatinine (5.2 mg/dL), and elevated blood urea nitrogen (69 mg/dL). Urinalysis showed few red blood cells (RBCs), granular casts, and microalbuminuria and was negative for eosinophil and red cell casts. Serology was positive for antineutrophil antibody, anti-cardiolipin IgM antibody, and c-ANCA; 1:320.

Liver function tests, troponins, creatinine kinase, serum magnesium, calcium, HbA1c, complement levels (C3, C4), serum immunoglobulin levels, coagulation studies including prothrombin time, protein C, S levels/activity, antithrombin III activity, and lupus anticoagulant were within normal limits. Additionally, D-dimer was positive, and factor V Leiden mutation was negative.

Her perinuclear ANCA, atypical pANCA, anti-histone antibodies, anti-double-stranded DNA antibodies, anti-glomerular basement membrane antibodies, myeloma panel (serum and urine protein electrophoresis and immunofluorescence), viral panel (hepatitis B, C; HIV serology), and urine toxicology tests were negative.

Imaging examinations

A retroperitoneal ultrasound showed diffuse cortical thinning suggestive of medical renal disease but negative for obstructive uropathy. Non-contrast-enhanced computed tomography of the chest, abdomen, and pelvis was unremarkable except for diffuse atherosclerotic changes in the aortic arch. An electrocardiogram showed normal sinus rhythm, without any significant ischemic changes. A transthoracic echocardiogram showed a normal ejection fraction and was negative for atrial myxoma, vegetation, or intracardiac thrombi.

Initial management

She was clinically volume overloaded and had no oliguria. She responded well with good urine output to intravenous diuretics. Hyperkalemia and metabolic acidosis were improved upon initial medical management. In the background of rapidly worsening renal function with a positive titer of ANCA and history of epistaxis, ANCA-associated vasculitis was suspected; thus, she was started on pulse therapy of IV methylprednisolone 1 g/d. A renal biopsy was postponed to day 4 after admission due to relative contraindications such as aspirin usage, poorly controlled hypertension, and the patient's inability to assume a prone position due to body habitus. Once she was medically optimized, an interventional radiologist performed the renal biopsy under anesthesia. She was discharged with prednisone 60 mg because the biopsy report was not yet available at the time of discharge.

FINAL DIAGNOSIS

AERD. The biopsy showed major pathology of atheroembolic kidney with minimal acute tubular necrosis (ATN) that was negative for glomerulonephritis (Figure 1-4).

TREATMENT

There is no specific treatment for AERD; rather, care is generally supportive. The aspirin and statin that she was on for risk factor control for prior TIA were continued upon discharge. Due to her steroid responsiveness as shown in isolated case reports in the past, prednisone 40 mg was continued with the intention of a slow taper.

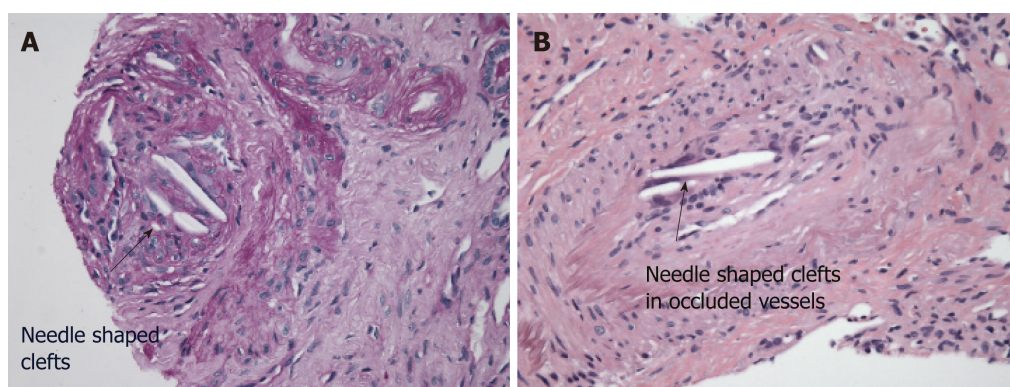

Figure 1 Atheroembolic disease of the kidney. A, B: Several small arteries and arterioles are affected and show needle-shaped clefts in occluded and recanalized vessels (see arrow).

OUTCOME AND FOLLOW-UP

Her renal function continued to improve, and the serum creatinine level had declined to 2.9 mg/dL at the 1-mo follow up. An ANCA test repeated twice after her 1-mo follow-up visit was negative.

DISCUSSION

Rapidly worsening renal function in a patient with pre-existing CKD can be challenging, especially when the differentials are broad. In our patient, the differentials were broad, initially including all pre-, intra-, and post-renal causes. The normal retroperitoneal ultrasound excluded post-renal obstructive uropathies. She had a recent hospital admission within the previous few months for pneumonia, but there were no documented hypotensive, sepsis, or cardiorenal episodes to suggest a pre-renal cause. Intra-renal etiologies include glomerular disease, tubular disease, interstitial pathologies, and vascular disease including medium-vessel vasculitis and thrombotic microangiopathies. History and physical exam findings were not strongly supportive of any of the above.

Although ANA tested positive, she had no other manifestations of lupus including renal biopsy evidence. She had a positive c-ANCA titer with a history of recurrent hematemesis but no significant hematuria, proteinuria, or dysmorphic RBCs; urinalysis revealed bland sediments. However, based on a high degree of clinical suspicion of ANCA-associated vasculitis, she was started on steroid pulse therapy. The biopsy confirmed predominant AERD pathology, and the presence of serum eosinophilia supported the above findings. In addition, computed tomography scans showed a significant atherosclerotic burden from the aortic arch to the abdominal aorta. However, she had no history of invasive vascular procedures, anticoagulation, or hemodynamic instability prior to the initial presentation.

Although the impact of technology upon health care is immense, diagnosing AERD remains challenging^[9,10]. The association between atheroembolism and ANCA positivity is exceedingly rare^[11]. A recent literature review performed by Zhang *et al*^[11] mentioned 12 cases (3 with c-ANCA, 6 with p-ANCA, 1 with both, 2 positive for ANCA by early indirect immunofluorescence) of cholesterol embolism with ANCA positivity. Of those 12 patients, the mean age was 69 years; 10 were males with multiple medical comorbidities^[11]. One-third of the patients had spontaneous atheroembolism like our patient^[11]. The role of ANCA in atheroembolic diseases remains to be elucidated. A positive c-ANCA result without any systemic evidence of vasculitis at the time of testing was reported previously in the literature attributed to various reasons like cross-reactivity, non-specific neutrophil-activating properties, and analytical false values^[12].

Two forms of AERD have been reported^[1]. Acute or sub-acute AERD manifests from a single episode or recurrent episodes of massive showering of cholesterol emboli from ruptured unstable plaques^[1]. Conversely, the slow erosion of atherosclerotic plaques leads to chronic AERD^[13]. Although aortic atherosclerosis is essential for diagnosis, few patients with aortic atherosclerosis develop AERD^[14,15]. Invasive angiography and vascular surgeries are the usual triggering factors for iatrogenic AERD^[3,9]. Hemodynamic instability and anticoagulation contribute to spontaneous cases of AERD^[6,16]. Anticoagulation leads to bleeding inside the plaque and

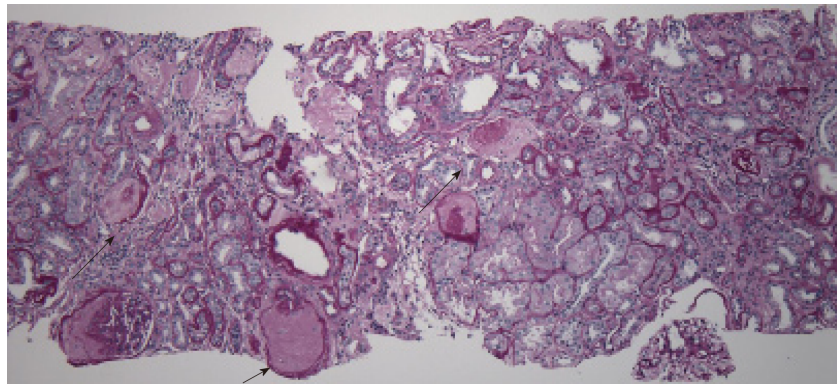

Figure 2 Focal global and segmental glomerulosclerosis (50% of glomeruli). Arrow: Acute tubular injury, mild.

subsequent rupture^[5,17]. Mechanical trauma plays a key role, while angiography, particularly coronary angiography, is the most common iatrogenic cause^[1,16]. In a good proportion (4%-13%) of cases, the disease remains idiopathic^[4].

Cholesterol crystal embolization affects the skin, gastrointestinal system, kidneys, retina, lower-extremity skeletal muscles, and brain^[18-20]. Two large renal biopsy studies^[21,22] revealed an AERD frequency of 1%, while other studies based on autopsies of elderly patients who died after aortography or aortic surgery reported a frequency of 12%-77%^[15]. Risk factors include older age, male, diabetes, hypertension, hyperlipidemia, and smoking^[4]. It is generally associated with other atherosclerotic diseases. Contrast-induced nephropathy (CIN) and ATN are associated with AERD^[2]. In CIN, renal function declines 1-2 d after contrast exposure^[23]. Conversely, in AERD, the decline in renal function is delayed, varying from days to weeks, except in a few rare cases of massive large showers of emboli^[23]. Serum eosinophilia is noted up to 80% of patients with atheroembolic disease^[24]. It is very challenging to differentiate atheroembolic disease from vasculitis, particularly with multi-organ involvement including skin manifestations like livedo reticularis and purple toe syndrome^[2]. Chronic forms are confused with ischemic nephropathy and hypertensive nephropathy^[2].

When the clinical triad of a precipitating event, acute or subacute renal failure, and typical skin findings is present, a biopsy is not required^[9]. The presence of eosinophilia generally supports the diagnosis of AERD^[1]. Histopathology usually reveals cholesterol crystal emboli as biconvex needle-shaped empty clefts identified in the lumen of arcuate and interlobular arteries^[1,2]. These cells are referred to as ghost cells since they dissolve during processing^[15]. Ischemic and inflammatory changes are observed in the lesions distal to the embolization^[15].

Treatment is usually supportive and aims to restrict ischemic damage and prevent recurrent embolization^[2]. Preventive management aims to avoid further precipitating factors, while medical intervention includes the aggressive treatment of hypertension, cardiac, renal failure, or optimal dialysis type^[2]. No randomized controlled clinical trials of AERD treatment have been performed^[2]. Belenfant and co-workers showed improvement in symptoms and nutritional intake with a low-dose steroid (0.3 mg/kg) in 18 patients with relapsing disease^[25]. Dahlberg *et al*^[26] and a few other studies showed the role of high-dose steroids^[26]. Conversely, a prospective study of 354 patients with AERD showed no improvement in renal or patient outcomes^[1]. Thus, steroid usage could play a role and may feature multi-system involvement, recurrent and progressive disease, and systemic inflammation^[2]. Statins were justified with favorable outcomes in a few studies^[3], and isolated reports have shown success with iloprost, pentoxifylline, and low-density lipoprotein apheresis^[2]. Antiplatelet agents and low molecular weight dextran have not shown a benefit^[16].

Although the role of steroids is controversial, we decided to continue the steroids at a lower dose since our patient's renal function showed significant improvement. One could argue alternative explanations like spontaneous resolution of the disease in the setting of ATN (especially when her repeat ANCA was negative at the 1-month follow-up), but further studies are needed to confirm this in the future. The high-intensity statin was continued. We have limited data regarding the sequelae of AERD and renal outcome, requirements for dialysis, and survival rates^[2]. Future research is needed regarding the potential benefits of steroids and statins^[2].

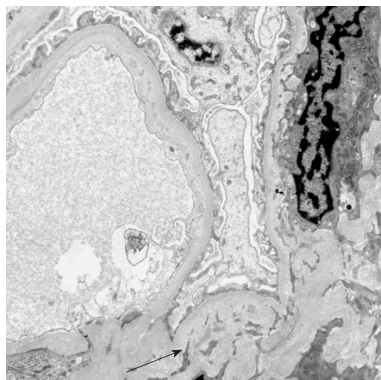

Figure 3 Electron microscopy showing sparsely distributed mesangial and glomerular capillary wall deposits (electron dense) (see arrow).

CONCLUSION

In summary, AERD has become a recognizable cause of acute or chronic renal failure. In cases like the above in which non-vasculitis was associated with ANCA tests, a high degree of clinical suspicion is required to pursue the diagnosis of spontaneous AERD in patients with clinical or radiological evidence of the atherosclerotic burden. No specific treatment is available, and the potential role of statins and steroids requires exploration.

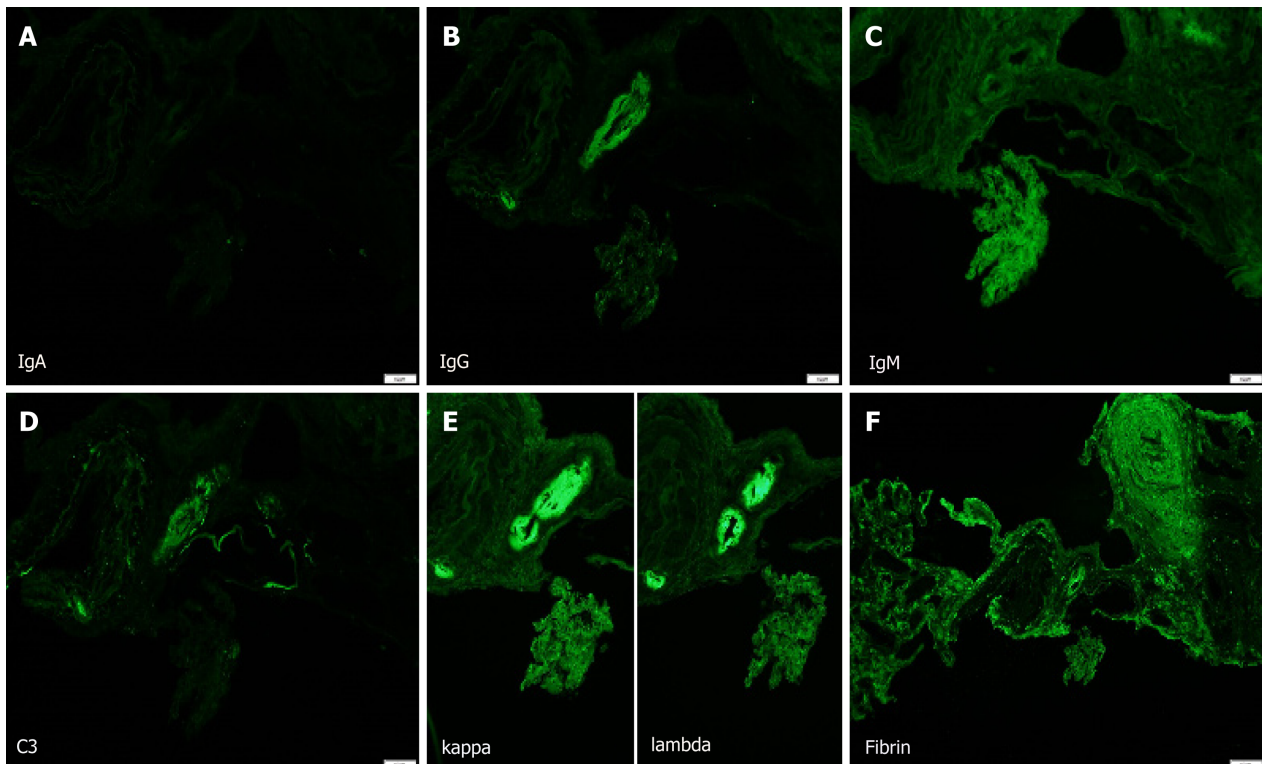

Figure 4 Ultra structural features suggestive of a mild and currently quiescent or inactive IgA nephropathy or sequelae of an IgA-dominant infection-associated glomerulonephritis. There are sparsely distributed mesangial and glomerular capillary wall deposits reactive for IgA, IgM, C3, and with equal expression of kappa and lambda light chains. There are no signs of a currently active glomerulitis. A: Mild IgA deposition; B: IgG deposition; C: IgM deposition; D: C3 deposition; E: Kappa and lambda chain deposition; F: Fibrin deposition.

ACKNOWLEDGEMENTS

We thank Dr Helmut G Rennke (Brigham and Woman's Head of Pathology) for providing the histopathology slides.

REFERENCES

- 1 Scolari F, Ravani P, Gaggi R, Santostefano M, Rollino C, Stabellini N, Colla L, Viola BF, Maiorca P, Venturelli C, Bonardelli S, Faggiano P, Barrett BJ. The challenge of diagnosing atheroembolic renal disease: clinical features and prognostic factors. *Circulation* 2007; **116**: 298-304 [PMID: 17606842 DOI: 10.1161/circulationaha.106.680991]
- 2 Scolari F, Ravani P. Atheroembolic renal disease. *Lancet* 2010; **375**: 1650-1660 [PMID: 20381857 DOI: 10.1016/S0140-6736(09)62073-0]
- 3 Scolari F, Ravani P, Pola A, Guerini S, Zubani R, Movilli E, Savoldi S, Malberti F, Maiorca R. Predictors of renal and patient outcomes in atheroembolic renal disease: a prospective study. *J Am Soc Nephrol* 2003; **14**: 1584-1590 [PMID: 12761259 DOI: 10.1097/01.ASN.0000069220.60954.F1]
- 4 Modi KS, Rao VK. Atheroembolic renal disease. *J Am Soc Nephrol* 2001; **12**: 1781-1787 [PMID: 11461954]
- 5 Pasupala U, Soare M, Dianne S, Paixao R, Fromkin B, Berho M, Braun M. Atheroembolic Renal Disease and Anticoagulants use: A Case Report and Literature Review. *World J Nephrol Urol* 2012; **1**: 115-117 [DOI: 10.4021/wjnu37w]
- 6 Mittal BV, Alexander MP, Rennke HG, Singh AK. Atheroembolic renal disease: a silent masquerader. *Kidney Int* 2008; **73**: 126-130 [PMID: 17667989 DOI: 10.1038/sj.ki.5002433]
- 7 Ravani P, Gaggi R, Rollino C, Santostefano M, Stabellini N, Colla L, Dallera N, Ravera S, Bove S, Faggiano P, Scolari F. Lack of association between dialysis modality and outcomes in atheroembolic renal disease. *Clin J Am Soc Nephrol* 2010; **5**: 454-459 [PMID: 20019115 DOI: 10.2215/CJN.06590909]
- 8 Lye WC, Cheah JS, Sinniah R. Renal cholesterol embolic disease. Case report and review of the literature. *Am J Nephrol* 1993; **13**: 489-493 [PMID: 8141186 DOI: 10.1159/000168669]
- 9 Fine MJ, Kapoor W, Falanga V. Cholesterol crystal embolization: a review of 221 cases in the English literature. *Angiology* 1987; **38**: 769-784 [PMID: 3310742 DOI: 10.1177/000331978703801007]
- 10 Scoble JE, O'Donnell PJ. Renal atheroembolic disease: the Cinderella of nephrology? *Nephrol Dial Transplant* 1996; **11**: 1516-1517 [PMID: 8856200 DOI: 10.1093/ndt/11.8.1516]
- 11 Zhang J, Zhang HY, Chen SZ, Huang JY. Anti-neutrophil cytoplasmic antibodies in cholesterol embolism: A case report and literature review. *Exp Ther Med* 2016; **12**: 1012-1018 [PMID: 27446313 DOI: 10.3892/etm.2016.3349]
- 12 Knight A, Ekblom A, Brandt L, Askling J. What is the significance in routine care of c-ANCA/PR3-

- ANCA in the absence of systemic vasculitis? A case series. *Clin Exp Rheumatol* 2008; **26**: S53-S56 [PMID: 18799054]
- 13 **Polu KR**, Wolf M. Clinical problem-solving. Needle in a haystack. *N Engl J Med* 2006; **354**: 68-73 [PMID: 16394304 DOI: 10.1056/NEJMcps051939]
- 14 **Flory CM**. Arterial Occlusions Produced by Emboli from Eroded Aortic Atheromatous Plaques. *Am J Pathol* 1945; **21**: 549-565 [PMID: 19970827]
- 15 **Thurlbeck WM**, Castleman B. Atheromatous emboli to the kidneys after aortic surgery. *N Engl J Med* 1957; **257**: 442-447 [PMID: 13464955 DOI: 10.1056/NEJM195709052571002]
- 16 **Meyrier A**. Cholesterol crystal embolism: diagnosis and treatment. *Kidney Int* 2006; **69**: 1308-1312 [PMID: 16614719 DOI: 10.1038/sj.ki.5000263]
- 17 **Arroyo LH**, Lee RT. Mechanisms of plaque rupture: mechanical and biologic interactions. *Cardiovasc Res* 1999; **41**: 369-375 [PMID: 10341836 DOI: 10.1016/S0008-6363(98)00308-3]
- 18 **Donohue KG**, Saap L, Falanga V. Cholesterol crystal embolization: an atherosclerotic disease with frequent and varied cutaneous manifestations. *J Eur Acad Dermatol Venereol* 2003; **17**: 504-511 [PMID: 12941082 DOI: 10.1046/j.1468-3083.2003.00710.x]
- 19 **Jucgla A**, Moreso F, Muniesa C, Moreno A, Vidaller A. Cholesterol embolism: still an unrecognized entity with a high mortality rate. *J Am Acad Dermatol* 2006; **55**: 786-793 [PMID: 17052483 DOI: 10.1016/j.jaad.2006.05.012]
- 20 **Liew YP**, Bartholomew JR. Atheromatous embolization. *Vasc Med* 2005; **10**: 309-326 [PMID: 16444859 DOI: 10.1191/1358863x05vm640ra]
- 21 **Jones DB**, Iannaccone PM. Atheromatous emboli in renal biopsies. An ultrastructural study. *Am J Pathol* 1975; **78**: 261-276 [PMID: 1115220]
- 22 **Lie JT**. Cholesterol atheromatous embolism. The great masquerader revisited. *Pathol Annu* 1992; **27 Pt 2**: 17-50 [PMID: 1584626]
- 23 **Stratta P**, Bozzola C, Quaglia M. Pitfall in nephrology: contrast nephropathy has to be differentiated from renal damage due to atheroembolic disease. *J Nephrol* 2012; **25**: 282-289 [PMID: 22419233 DOI: 10.5301/jn.5000093]
- 24 **Kasinath BS**, Corwin HL, Bidani AK, Korbet SM, Schwartz MM, Lewis EJ. Eosinophilia in the diagnosis of atheroembolic renal disease. *Am J Nephrol* 1987; **7**: 173-177 [PMID: 3631147 DOI: 10.1159/000167459]
- 25 **Belenfant X**, Meyrier A, Jacquot C. Supportive treatment improves survival in multivisceral cholesterol crystal embolism. *Am J Kidney Dis* 1999; **33**: 840-850 [PMID: 10213638 DOI: 10.1016/S0272-6386(99)70415-4]
- 26 **Dahlberg PJ**, Frecentese DF, Cogbill TH. Cholesterol embolism: experience with 22 histologically proven cases. *Surgery* 1989; **105**: 737-746 [PMID: 2727901]



Published By Baishideng Publishing Group Inc
7041 Koll Center Parkway, Suite 160, Pleasanton, CA 94566, USA
Telephone: +1-925-2238242
Fax: +1-925-2238243
E-mail: bpgoffice@wjgnet.com
Help Desk: <https://www.f6publishing.com/helpdesk>
<https://www.wjgnet.com>

