



Primary intestinal extranodal natural killer/T-cell lymphoma, n...



All

Images

Videos

关闭取词

633,000 Results

Any time ▾

Primary Intestinal Extranodal Natural Killer/T-Cell ...

<https://www.ncbi.nlm.nih.gov/pmc/articles/PMC5001693>

Aug 26, 2016 · Extranodal natural killer (NK)/T-cell lymphoma, nasal type (ENKTCL), a rare distinct malignancy that comprises 3–8% of all lymphomas, is most prevalent in Asian and Central and South American populations .

Cited by: 5

Author: Bao Hua Yu, Ruo Hong Shui, Wei Qi She...

Publish Year: 2016

Primary extranodal natural killer/T-cell lymphoma of ...

onlinelibrary.wiley.com/doi/10.1111/1759-7714.12254/full

We present a case of a 53-year-old man with **primary extranodal NK/T-cell lymphoma of the bronchus and lung**, presented progressive dyspnea caused by right lower lung ...

Published in: Thoracic Cancer · 2016

Authors: Chuchun Chien · Hengsheng Lee · Minhsi Lin · Pinpen Hsieh

About: Lymphoma · Natural killer T cell · Text mining · Bioinformatics

Primary Central Nervous System Extranodal Natural Killer/T ...

<https://www.sciencedirect.com/science/article/pii/S1878875018318485>

In this case report, we provide the first documentation of a collision tumor consisting of **primary CNS extranodal natural killer/T-cell lymphoma (ENKTCL)**, nasal type and meningioma. Case Description A 50-year-old man presented with a 1-year history of progressive memory decline and 2 weeks of drowsiness, bradykinesia, and aphasia.

Author: Jiaqi Yan, Weiping Liu, Xichuan Wang... Publish Year: 2018

Primary extranodal natural killer/T-cell lymphoma of ...

<https://www.ncbi.nlm.nih.gov/pmc/articles/PMC4718123>

Mar 19, 2015 · Almost all cases of **primary pulmonary NHL** originate from B-cell lineage. We present a case of a 53-year-old man with **primary extranodal NK/T-cell lymphoma of the bronchus and lung**, presented progressive dyspnea caused by right lower lung consolidation, and pleural effusion.

Cited by: 7

Author: Chu-Chun Chien, Heng-Sheng Lee, Min-...

Publish Year: 2016

[PDF] Extranodal natural killer T-cell lymphoma, nasal type ...

https://www.idoriums.com/edpanel/media/Z09_Journal of Case Reports and Images in...

Extranodal NK T-cell Lymphoma (ENKTL), nasal type is a rare and aggressive malignancy most

Match Overview



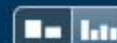

1	Crossref 30 words Li Yang, Xuefeng Tang, Xue Peng, Dan Qian, Qiaonan Guo, Hong Guo. "Clinical characteristics of primary intestinal N...	1%
2	Internet 23 words crawled on 06-Dec-2017 www.j3.jstage.jst.go.jp	1%
3	Internet 20 words crawled on 12-Mar-2019 journals.plos.org	1%
4	Internet 16 words crawled on 28-Dec-2016 office.wjgnet.com	1%
5	Internet 15 words crawled on 07-Nov-2017 www.jcancer.org	1%
6	Internet 13 words crawled on 24-Oct-2018 www.spandidos-publications.com	1%
7	Crossref 13 words Kawasaki, Hideya, Kazuyuki Shigeno, Kazunori Ohnishi, Takashi Tsuchida, Katsutoshi Miura, Tomoyuki Kato, Isao Kos	1%
8	Internet 13 words crawled on 06-Oct-2019 f6publishing.blob.core.windows.net	1%

8
Name of Journal: *World Journal of Clinical case*

Manuscript NO: 52210

Manuscript Type: *CASE REPORT*

5
Primary intestinal extranodal natural killer/T-cell lymphoma, nasal type: A case report and review of literature

Bao-Long Dong, Xiao-Hua Dong, Hui-Qi Zhao, Peng Gao, Xiao-Jun Yang

Abstract

BACKGROUND



All

Images

Videos

关闭取词

632,000 Results

Any time ▾

Primary Intestinal Extranodal Natural Killer/T-Cell ...

<https://www.ncbi.nlm.nih.gov/pmc/articles/PMC5001693>

Aug 26, 2016 · **Extranodal natural killer (NK)/T-cell lymphoma, nasal type (ENKTCL)**, a rare distinct malignancy that comprises 3–8% of all lymphomas, is most prevalent in Asian and Central and South American populations .

Cited by: 5

Author: Bao Hua Yu, Ruo Hong Shui, Wei Qi She...

Publish Year: 2016

Primary extranodal natural killer/T-cell lymphoma of ...

onlinelibrary.wiley.com/doi/10.1111/1759-7714.12254/full

We present a case of a 53-year-old man with **primary extranodal NK/T-cell lymphoma of the bronchus and lung**, presented progressive dyspnea caused by right lower lung ...

Published in: Thoracic Cancer · 2016

Authors: Chuchun Chien · Hengsheng Lee · Minhsi Lin · Pinpen Hsieh

About: Lymphoma · Natural killer T cell · Text mining · Bioinformatics

Primary extranodal natural killer/T-cell lymphoma of ...

<https://www.ncbi.nlm.nih.gov/pmc/articles/PMC4718123>

Mar 19, 2015 · Almost all cases of **primary pulmonary NHL** originate from B-cell lineage. We present a case of a 53-year-old man with **primary extranodal NK/T-cell lymphoma of the bronchus and lung**, presented progressive dyspnea caused by right lower lung consolidation, and pleural effusion.

Cited by: 7

Author: Chu-Chun Chien, Heng-Sheng Lee, Min-...

Publish Year: 2016

Primary Central Nervous System Extranodal Natural Killer/T ...

<https://www.sciencedirect.com/science/article/pii/S1878875018318485>

To our knowledge, there have been no reports to date of intracranial collision tumors involving **natural killer (NK)/T-cell lymphomas**. In this case report, we provide the first documentation of a collision tumor consisting of **primary CNS extranodal natural killer/T-cell lymphoma (ENKTCL), nasal ...**

Author: Jiaqi Yan, Weiping Liu, Xichuan Wang... Publish Year: 2018

Primary gastric extranodal natural killer/T-cell lymphoma ...

<https://jcp.bmj.com/content/68/11/943> ▾