



2
Name of Journal: *World Journal of Gastroenterology*
Manuscript NO: 53034
Manuscript Type: CASE REPORT

Small intestinal hemolymphangioma treated with enteroscopic injection sclerotherapy: A case report and review of literature

Nian-Jun Xiao, Shou-Bin Ning, Teng Li, Bai-Rong Li, Tao Sun

Abstract

BACKGROUND

Hemolymphangiomas are rare malformations composed of both lymphatic and vascular vessels, these diseases can locate at pancreas, spleen, mediastinum, and etcetera. Small intestinal hemolymphangioma is extremely rare (less than 1% of all lymphangiomas), which often present as obscure gastrointestinal bleeding (OGIB) and can hardly be diagnosed correctly before

Match Overview

1	Internet 48 words crawled on 12-Jul-2019 www.wjgnet.com	3%
2	Internet 12 words crawled on 15-Feb-2020 f6publishing.blob.core.windows.net	1%
3	Crossref 10 words Kim, Woo Tae, Seung Woo Lee, and Jung Uee Lee. "Bleedi... gastric hemolymphangioma: Endoscopic therapy is feasible",	1%





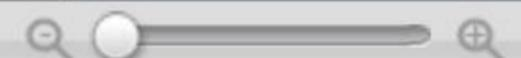

Small intestinal hemolymphangioma treated with entero:



YJ



ALL

IMAGES

VIDEOS

26,200 Results

Any time ▾

Including results for small intestinal hemolymphangioma treated with **endoscopic injection sclerotherapy** a case report and review of literature.

Do you want results only for Small intestinal hemolymphangioma treated with enteroscopic injection sclerotherapy: A case report and review of literature ?

Small intestinal hemangioma: Endoscopic or surgical ...

<https://www.ncbi.nlm.nih.gov/pmc/articles/PMC6304305>

Dec 15, 2018 · Thus, **endoscopic treatment** of **intestinal** hemangioma should be prudent. It is likely suitable for multiple, relatively **small** lesions. In conclusion, we present a **case** of **small** bowel hemangioma that was preoperatively diagnosed by CE and BAE and **treated** by laparoscopy.

Author: Ping-Fang Hu, Han Chen, Xiao-Hang ... **Publish Year:** 2018

Small intestinal hemangioma: Endoscopic or surgical ...

<https://www.wjgnet.com/1948-5204/full/v10/i12/516.htm> ▾

Small intestinal hemangioma: **Endoscopic** or surgical intervention? **A case report and review of literature ... A case report and review of literature. Small intestinal** hemangioma: **Endoscopic** or surgical intervention? **A case report and review of literature ...** With the advent of CE and BAE, the diagnosis of lesions in the **small intestine** has been ...

Author: Ping-Fang Hu, Han Chen, Xiao-Hang ... **Publish Year:** 2018



Small intestinal hemolymphangioma treated with entero:



YJ



ALL

IMAGES

VIDEOS

26,200 Results

Any time ▾

Including results for small intestinal hemolymphangioma treated with **endoscopic injection sclerotherapy** a case report and review of literature.

Do you want results only for Small intestinal hemolymphangioma treated with enteroscopic injection sclerotherapy: A case report and review of literature ?

Small intestinal hemangioma: Endoscopic or surgical ...

<https://www.ncbi.nlm.nih.gov/pmc/articles/PMC6304305>

Dec 15, 2018 · Thus, **endoscopic treatment** of **intestinal** hemangioma should be prudent. It is likely suitable for multiple, relatively **small** lesions. In conclusion, we present a **case** of **small** bowel hemangioma that was preoperatively diagnosed by CE and BAE and **treated** by laparoscopy.

Author: Ping-Fang Hu, Han Chen, Xiao-Hang ... **Publish Year:** 2018

Small intestinal hemangioma: Endoscopic or surgical ...

<https://www.wjgnet.com/1948-5204/full/v10/i12/516.htm> ▾

Small intestinal hemangioma: **Endoscopic** or surgical intervention? **A case report and review of literature** ... **A case report and review of literature**. **Small intestinal** hemangioma: **Endoscopic** or surgical intervention? **A case report and review of literature** ... With the advent of CE and BAE, the diagnosis of lesions in the **small intestine** has been ...

Author: Ping-Fang Hu, Han Chen, Xiao-Hang ... **Publish Year:** 2018