

Ovarian endometrioid carcinoma resembling sex cord-st



ALL

IMAGES

VIDEOS

27,200 Results

Any time ▼

## Uncommon ovarian epithelial tumours - sciencedirect.com

<https://www.sciencedirect.com/science/article/pii/S1756231720300414>

Apr 08, 2020 · Epithelial **ovarian** tumours represent the most common type of **ovarian** tumour. Most of malignant cases represent high-grade serous, clear cell and endom...

## [PDF] Estrogen producing ovarian fibrosarcoma: A case report

[https://www.med.nagoya-u.ac.jp/medlib/nagoya\\_j\\_med\\_sci/811/17\\_Miura.pdf](https://www.med.nagoya-u.ac.jp/medlib/nagoya_j_med_sci/811/17_Miura.pdf)

6 Katoh T, Yasuda M, Hasegawa K, et al. Estrogen-producing **endometrioid** adenocarcinoma **resembling sex** cord-stromal tumor of the ovary: a review of four postmenopausal cases. Diagn Pathol. 2012;7:164. 7 Grauso F, Messalli EM. **Ovarian** fibrosarcoma: **case report** and latest trends in diagnostic and therapeutic management.

## Ovarian Steroid Cell Tumor (Not Otherwise Specified): A ...

<https://www.hindawi.com/journals/crionm/2020/6970823> ▼

Steroid cell **tumors** (SCTs) (not otherwise specified (NOS)) are **rare sex** cord-stromal **tumors** of the ovary. These are associated with hormonal disturbances resulting in menstrual bleeding patterns and androgenic effects. We **report the case** of a 36-year-old female presented with hirsutism, signs of

## Match Overview



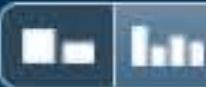

There are no matching sources for this report.

**Name of Journal:** *World Journal of Clinical Cases*

**Manuscript NO:** 54541

**Manuscript Type:** CASE REPORT

**Ovarian endometrioid carcinoma resembling sex cord-stromal tumor: A case report**

Wei XX *et al.* Ovarian endometrioid carcinoma resembling sex cord-stromal tumor

Xiao-Xia Wei, Yan-Mei He, Wei Jiang, Lei Li



Ovarian endometrioid carcinoma resembling sex cord-st



ALL

IMAGES

VIDEOS

28,500 Results

Any time ▾

The 4 present **cases** with **endometrioid adenocarcinoma** (EMA) of the **ovary** were characterized by estrogen overproduction and **resemblance** to **sex cord-stromal tumor** (SCST). The patients were all postmenopausal, at ages ranging from 60 to 79 years (av. 67.5), who complained of abdominal discomfort or distention and also atypical genital bleeding.

Estrogen-producing endometrioid adenocarcinoma resembling ...

■ [diagnosticpathology.biomedcentral.com/articles/10.1186/1746-1596-7-164](https://diagnosticpathology.biomedcentral.com/articles/10.1186/1746-1596-7-164)

Was this helpful?  

Uterine tumors resembling ovarian sex cord tumors: A case ...

<https://www.ncbi.nlm.nih.gov/pmc/articles/PMC4734254>

Jan 07, 2016 · **Uterine tumors resembling ovarian sex cord tumors** (UTROSCTs) are a rare type of **stromal tumor**, initially reported in 1945 by Morehead and Bowman, which demonstrate **sex cord-like** differentiation (1–3). In a study performed by Clement and Scully , **uterine tumors** with **sex cord-like** elements were divided into two groups. Group I **tumors** exhibit a **tumor histology** similar to that of





Ovarian endometrioid carcinoma resembling sex cord-st



YJ



ALL

IMAGES

VIDEOS

28,400 Results

Any time ▾

**Uterine tumors** resembling ovarian sex cord tumors (UTROSCTs) are a rare type of stromal tumor, initially reported in 1945 by Morehead and Bowman, which demonstrate sex cord-like differentiation (1 – 3). In a study performed by Clement and Scully (4), uterine tumors with sex cord-like elements were divided into two groups.

Uterine tumors resembling ovarian sex cord tumors: A case ...

[www.ncbi.nlm.nih.gov/pmc/articles/PMC4734254/](https://www.ncbi.nlm.nih.gov/pmc/articles/PMC4734254/)

Was this helpful?

Uterine tumors resembling ovarian sex cord tumors: A case ...

<https://www.ncbi.nlm.nih.gov/pmc/articles/PMC4734254>

Jan 07, 2016 · **Uterine tumors resembling ovarian sex cord tumors (UTROSCTs)** are a rare type of **stromal tumor**, initially reported in 1945 by Morehead and Bowman, which demonstrate **sex cord-like** differentiation (1–3). In a study performed by Clement and Scully (4), **uterine tumors** with **sex cord-like elements** were divided into two groups.

Cited by: 3

Author: Nilufer Cetinkaya, Sevda Bas, Zeliha Fira...

Search Tools

Turn off Hover Translation (关闭取词)