

1 **Name of Journal:** *World Journal of Gastrointestinal Oncology*

Manuscript NO: 55301

Manuscript Type: CASE REPORT

1 **Achievement of complete response to nivolumab in a patient with advanced sarcomatoid hepatocellular carcinoma: A case report**

Zhu SG *et al*. Nivolumab treatment for advanced SHC

Shu-Guang Zhu, Hai-Bo Li, Ze-Nan Yuan, Wei Liu, Qing Yang, Ying Cheng, Wen-Jing Wang, Guo-Ying Wang, Hua Li

Abstract

BACKGROUND

Sarcomatoid hepatocellular carcinoma (SHC) is a highly aggressive and poorly understood

Match Overview

1	Internet 57 words crawled on 09-Jul-2019 f6publishing.blob.core.windows.net	3%
2	Internet 29 words crawled on 22-Apr-2020 atm.amegroups.com	1%
3	Internet 22 words crawled on 03-Dec-2017 link.springer.com	1%
4	Internet 10 words crawled on 31-Aug-2020 ascopubs.org	<1%

Achievement of complete response to nivolumab in a pa



ALL

IMAGES

VIDEOS

19,600 Results

Any time ▾

Near complete response after single dose of nivolumab in ...

<https://www.ncbi.nlm.nih.gov/pmc/articles/PMC4678465>

In this report, we describe a patient with advanced KRAS mutant heavily pretreated pulmonary adenocarcinoma who developed an excellent response after a single-dose of nivolumab. Pre-treatment tumor was found to have moderate CD3 and PD-L1 positivity by immunohistochemical staining.

Cited by: 16

Author: Diwakar Davar, Mark A. Socinski, Sanja ...

Publish Year: 2015

Combination of Regorafenib and Nivolumab in Unresectable ...

<https://clinicaltrials.gov/ct2/show/NCT04310709> ▾

Patients with a history of malignancy other than HCC within 3 years prior to screening, with the exception of malignancies with a negligible risk of metastasis or death (e.g., 5-year OS rate > 90%), such as adequately treated carcinoma in situ of the cervix, non-melanoma skin carcinoma, localized prostate cancer, ductal carcinoma in situ, and ...

Images of Achievement of Complete Response To Nivoluma...

<bing.com/images>





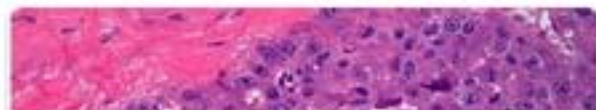

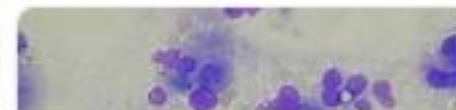

Achievement of complete response to nivolumab in a patient with a



ALL

IMAGES

VIDEOS

21,700 Results

Any time ▾

Near complete response after single dose of nivolumab in ...

<https://www.ncbi.nlm.nih.gov/pmc/articles/PMC4678465>

In this **report**, we describe a **patient with advanced** KRAS mutant heavily pretreated pulmonary adenocarcinoma who developed an excellent **response** after a single-dose of **nivolumab**. Pre-treatment tumor was found to have moderate CD3 and PD-L1 positivity by immunohistochemical staining.

Cited by: 18

Author: Diwakar Davar, Mark A. Socinski, Sanja Dac...

Publish Year: 2015

Search Tools

[Turn off Hover Translation \(关闭取词\)](#)

Post-registration experience of nivolumab in advanced ...

<https://jitc.bmj.com/content/8/2/e001033> ▾

Background **Nivolumab** is Food and Drug Administration approved in sorafenib-experienced, **advanced hepatocellular carcinoma** (HCC). Post-registration data of treatment in a real-world setting is lacking.

Patients and methods We performed an international, multicenter observational study to confirm safety and efficacy of **nivolumab** in 233 **patients** treated outside clinical trials from eight centers ...

FDA Approves Nivolumab Plus Ipilimumab in Advanced ...

<https://www.targetedonc.com/view/fda-approves...> ▾

Mar 11, 2020 · The FDA has granted an accelerated approval to the combination of **nivolumab** (Opdivo) and ipilimumab (Yervoy) for the treatment of **patients with advanced hepatocellular carcinoma** (HCC) previously treated with sorafenib (Nexavar), Bristol Myers Squibb announced in a press release. 1 “The approval of **nivolumab** and ipilimumab in the second-line treatment of **advanced** HCC means we will ...



Achievement of complete response to nivolumab in a patient with a



ALL

IMAGES

VIDEOS

MAPS

NEWS

SHOPPING

21,900 Results

Any time ▾

[Near complete response after single dose of nivolumab in ...](#)

<https://www.ncbi.nlm.nih.gov/pmc/articles/PMC4678465>

In this **report**, we describe a **patient with advanced** KRAS mutant heavily pretreated pulmonary adenocarcinoma who developed an excellent **response** after a single-dose of **nivolumab**. Pre-treatment tumor was found to have moderate CD3 and PD-L1 positivity by immunohistochemical staining.

Cited by: 18

Author: Diwakar Davar, Mark A. Socinski, Sanja ...

Publish Year: 2015

[Post-registration experience of nivolumab in advanced ...](#)

<https://jitc.bmj.com/content/8/2/e001033> ▾

Background **Nivolumab** is Food and Drug Administration approved in sorafenib-experienced, **advanced hepatocellular carcinoma** (HCC). Post-registration data of treatment in a real-world setting is lacking. **Patients** and methods We performed an international, multicenter observational study to confirm safety and efficacy of **nivolumab** in 233 **patients** treated outside clinical trials from eight centers ...

[FDA Approves Nivolumab Plus Ipilimumab in Advanced ...](#)

<https://www.targetedonc.com/view/fda-approves...> ▾

Mar 11, 2020 · The FDA has granted an accelerated approval to the combination of **nivolumab** (Opdivo) and ipilimumab (Yervoy) for the treatment of **patients with advanced hepatocellular carcinoma** (HCC) previously treated with sorafenib (Nexavar), Bristol Myers Squibb announced in a press release. 1 “The approval of **nivolumab** and ipilimumab in the second-line treatment of **advanced** HCC means we will ...

[FDA Approves Nivolumab Plus Ipilimumab in Advanced ...](#)

<https://www.mednetnews.com/2020/03/11/fda-approves...> ▾

Mar 11, 2020 · The FDA granted approval to the combination of **nivolumab** (Opdivo) and ipilimumab (Yervoy) for the treatment of **patients with advanced hepatocellular carcinoma** (HCC) previously treated with sorafenib (Nexavar), Bristol Myers Squibb announced in a press release. 1 “The approval of the **nivolumab** and ipilimumab in the second line treatment of **advanced** HCC means we will have a ...

[Efficacy of Cabozantinib and Nivolumab in Treating ...](#)

<https://theoncologist.onlinelibrary.wiley.com/doi/full/10.1634/theoncologist.2019-0563>

Herein, we **report** on a **patient** with metastatic HCC with RET amplification, copy number of 5, high