

## Supplementary Figure 1



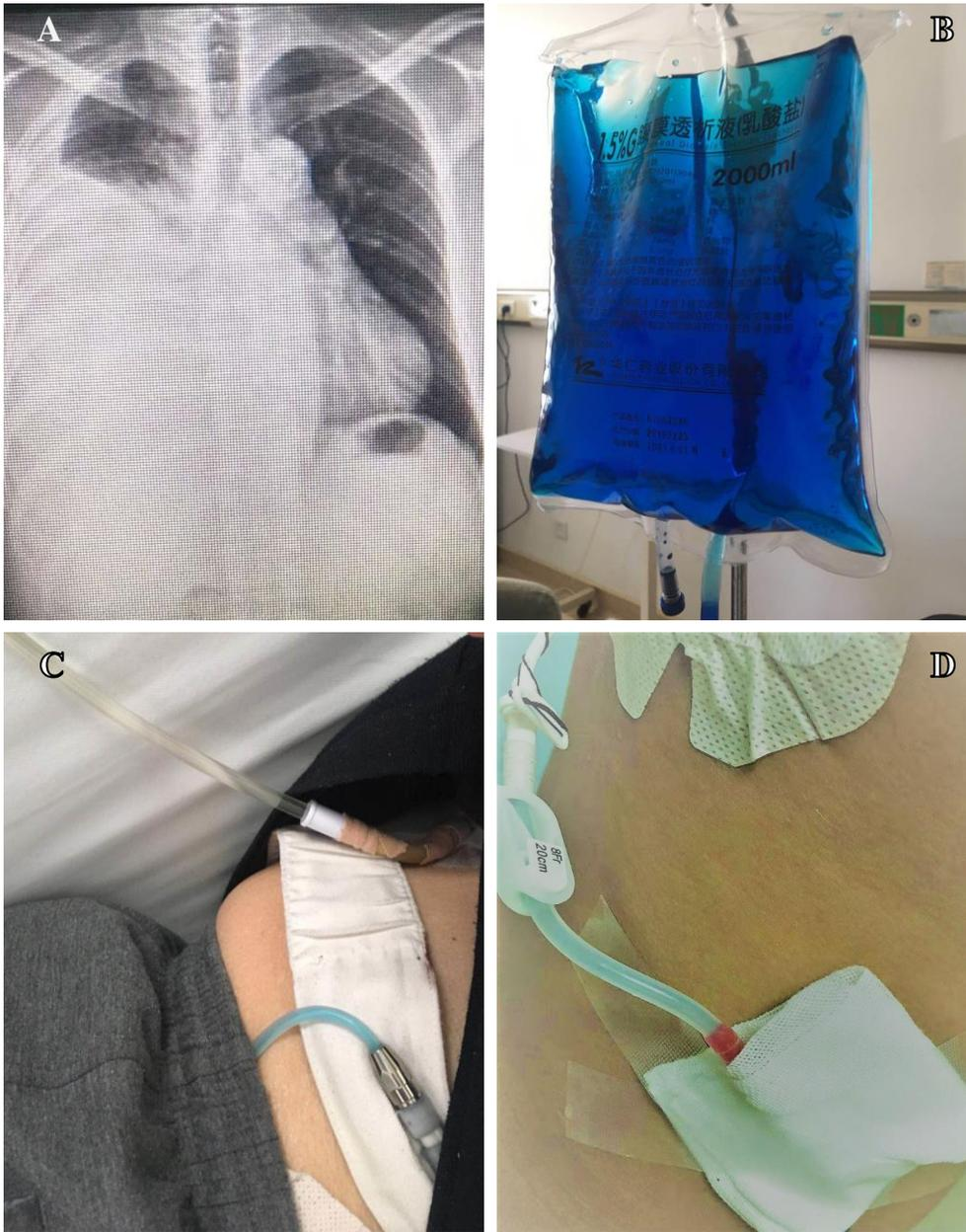

**Supplementary Figure 1** In another patient on maintenance peritoneal dialysis, there was massive right-sided pleural effusion (A), dialysate with the addition of methylene blue (B), infusion of the dialysate (C) and colored pleural drainage (D).