

Tenosynovial Giant Cell Tumor of the Cervical Spine: Case ...

<https://europepmc.org/article/PMC/PMC7821702> ▾

Dec 23, 2020 · Tenosynovial giant cell tumor (TGCT) is a rare entity that is not well described in the neurosurgical literature. We present a case of a 37-year-old woman with a diffuse subtype TGCT of the cervical spine, affecting the left cervical 6-7 facet joint, with co-incidental cervical trauma.

Tenosynovial giant cell tumor of the cervical spine: a ...

<https://www.nature.com/articles/s41394-019-0172-1>

Tenosynovial giant cell tumor (TSGCT) is a fibrohistiocytic tumor arising from the tendon sheath, synovium, or bursa and is pathologically characterized by proliferation of mononuclear...

Cited by: 3

Author: Ryogo Furuhashi, Akio Iwanami, Osahiko ...

Publish Year: 2019

PEOPLE ALSO ASK

What are the symptoms of tenosynovial giant cell tumors? ▾

What is the prognosis for giant cell tendon cancer? ▾

Are bursae tumors cancerous? ▾

What is a giant cell tumor? ▾

Feedback

Tenosynovial Giant Cell Tumor of the Cervical Spine: Case ...

<https://www.cureus.com/articles/42660-tenosynovial...> ▾

Tenosynovial giant cell tumor (TGCT) is a rare entity that is not well described in the neurosurgical literature. We present a case of a 37-year-old woman with a diffuse subtype TGCT of the cervical spine, affecting the left cervical 6-7 facet joint, with co-incidental cervical trauma. Initial management consisted of subtotal resection and cervical stabilization with cervical 6 to 7 laminectomy, and cervical 4 to ...

Author: Meena Thatikunta, Mohammed Nuru, ... Publish Year: 2020

Microsoft Bing

国内版

国际版

Tenosynovial giant cell tumors involving the cervical spine: A case r

Sign in

ALLIMAGESVIDEOS

53,300 ResultsAny time

A case of tenosynovial giant-cell tumor affecting the cervical spine is reported. **The lesion** is seen primarily in the fingers, knee, or ankle, and there are no previous reports of it occurring in the spine. The histological and radiological features of this tumor are discussed along with a brief description of the disease entity.

Author: Asim Mahmood, Dario V. Caccamo, Jay K. Morgan

Cited by: 21

Publish Year: 1992

Tenosynovial giant-cell tumor of the cervical spine in: Journal of ...

thejns.org/view/journals/j-neurosurg/77/6/article-p952.xml

Was this helpful?

Search Tools

Turn off Hover Translation (关闭翻译)

Tenosynovial giant cell tumor of the cervical spine: a case report

https://pubmed.ncbi.nlm.nih.gov/31240119

Introduction: Tenosynovial giant cell tumors (TSGCTs) generally occur in the limb joints, and only rarely in the spine. This case report describes a patient with TSGCT of the spine at C1-C2, which was treated surgically and diagnosed as TSGCT. Case presentation: A 32-year-old woman with a 4-month history of neck pain and numbness in both upper extremities was referred to our ...

Cited by: 4

Author: Ryogo Furuhashi, Akio Iwanami, Osahiko...

Publish Year: 2019

Tenosynovial giant cell tumor of the cervical spine: a case report | ...

https://www.nature.com/articles/s41394-019-0172-1

Feb 25, 2019 - Tenosynovial giant cell tumors (TSGCTs) generally occur in the limb joints, and only rarely in the spine. This case report describes a patient with TSGCT of the spine at C1-C2, which was treated...

Cited by: 4

Author: Ryogo Furuhashi, Akio Iwanami, Osahiko...

Publish Year: 2019

Tenosynovial Giant Cell Tumor of the Cervical Spine: A Case Report

https://pubmed.ncbi.nlm.nih.gov/32094332

Introduction: Tenosynovial giant cell tumors (TSGCTs) generally occur in the limb joints, and only rarely in the spine. This case report describes a patient with TSGCT of the spine at C1-C2, which was treated surgically and diagnosed as TSGCT. Case presentation: A 32-year-old woman with a 4-month history of neck pain and numbness in both upper extremities was referred to our ...

Cited by: 4

Author: Ryogo Furuhashi, Akio Iwanami, Osahiko...

Publish Year: 2019

Tenosynovial giant cell tumor of the cervical spine: a case report.

https://www.ncbi.nlm.nih.gov/pubmed/31240119

Feb 25, 2019 - Introduction: Tenosynovial giant cell tumors (TSGCTs) generally occur in the limb joints, and only rarely in the spine. This case report describes a patient with TSGCT of the spine at C1-C2, which was treated surgically and diagnosed as TSGCT. Case presentation: A 32-year-old woman with a 4-month history of neck pain and numbness in both upper extremities was ...

Cited by: 4

Author: Ryogo Furuhashi, Akio Iwanami, Osahiko...

Publish Year: 2019

(PDF) Tenosynovial giant cell tumor of the cervical spine: a case ...

https://www.researchgate.net/publication/331334225...

Introduction: Tenosynovial giant cell tumors (TSGCTs) generally occur in the limb joints, and only rarely in the spine. This case report describes a patient with TSGCT of the spine at C1-C2, which...

Tenosynovial Giant Cell Tumor of the Cervical Spine: Case Report ...

https://europepmc.org/article/PMC/PMC7821702

Dec 23, 2020 - Tenosynovial giant cell tumor (TGCT) is a rare entity that is not well described in the neurosurgical literature. We present a case of a 37-year-old woman with a diffuse subtype TGCT of the cervical spine, affecting the left cervical 6-7 facet joint, with co-incidental cervical trauma. Initial management consisted of subtotal resection and cervical stabilization with cervical 6 to 7 laminectomy, and cervical ...

(PDF) Tenosynovial Giant Cell Tumor of the Cervical Spine: Case ...

https://www.researchgate.net/publication/347922494...

Tenosynovial giant cell tumor (TGT) rarely arises from the posterior column of the cervical spine. Most lesions of TGT involve the tendon sheath and joint lining of the small joints of the ...

Tenosynovial giant cell tumor of the cervical spine: a case report ...

https://keto.pure.elsevier.com/en/publications/...

Introduction: Tenosynovial giant cell tumors (TSGCTs) generally occur in the limb joints, and only rarely in the spine. This case report describes a patient with TSGCT of the spine at C1-C2, which was treated surgically and diagnosed as TSGCT.

Cited by: 4

Author: Ryogo Furuhashi, Akio Iwanami, Osahiko...

Publish Year: 2019

12345>

增值电信业务经营许可证: 合字B2-20090007京ICP备10036305号-7京公网安备11010802022657号

Privacy and CookiesLegalAdvertise


© 2021 Microsoft

HelpFeedback

24 Feb 2021 04:10 PM

3219 words • 25 matches • 11 sources

FAQ

 iThenticate®

60928_Auto_EditedC.docx

Quoted Included
Bibliography Included

9%
SIMILAR

Name of Journal: *World Journal of Clinical Cases*

Manuscript NO: 60928

Manuscript Type: CASE REPORT

Tenosynovial giant cell tumors involving the cervical spine: A case report

Zhu JH *et al.* TGCTs involving the cervical spine

Jing-Hui Zhu, Miao Li, Yan Liang, Jian-Huang Wu

Abstract




BACKGROUND

Tenosynovial giant cell tumors (TGCTs) are a frequent benign proliferative disease originating from the synovial membrane. However, TGCTs rarely occur in the spine. The purpose of this study is to report a case of TGCT occurring in the cervical spine. Although the disease is rare, it is essential to consider the possibility of TGCT in axial skeletal lesions. Awareness of spinal TGCTs is important because their characteristics

Match Overview

1	Internet 125 words crawled on 14-Jun-2020 www.nature.com	4%
2	Internet 35 words crawled on 12-Jan-2021 www.vjgnet.com	1%
3	Crossref 31 words Mehna Thakurta, Mohammed Nuru, Ashley E. Mathew, Thomas Altstadt. "Tenosynovial Giant Cell Tumor of the C...	1%
4	Crossref 18 words Ryogo Furukata, Aiko Iwanami, Osahiko Tsuji, Narihito Goshi et al. "Tenosynovial giant cell tumor of the cervical s	1%
5	Internet 17 words crawled on 29-Jul-2020 worldwide-science.org	1%
6	Crossref 14 words Sidiang Yang, Daolong Yang, Lei Ma, Hui Wang, Wenyuan Ding. "Clinical efficacy of laminectomy with instrumented f	<1%
7	Crossref 13 words Ergun, T. "Acute Spinal Cord Compression From an Extraosseous Vertebral Hemangioma With Hemorrhagic Co...	<1%
8	Internet 11 words crawled on 28-Feb-2011 ethesis.helsinki.fi	<1%

PAGE: 1 OF 11

Text Only Report

国内版 国际版

Tenosynovial giant cell tumors involving the cervical spine: A case re



ALL IMAGES VIDEOS

52,800 Results

Any time ▾

ABSTRACT ✓ A case of tenosynovial giant-cell tumor affecting the cervical spine is reported. The lesion is seen primarily in the fingers, knee, or ankle, and there are no previous **reports** of it occurring in the **spine**. The histological and radiological features of this **tumor** are discussed along with a brief description of the disease entity.

Author: Asim Mahmood, Dario V. Caccamo, Jay K. Morgan

Cited by: 21

Publish Year: 1992

[Tenosynovial giant-cell tumor of the cervical spine in ...](#)

thejns.org/view/journals/j-neurosurg/77/6/article-p952.xml

Was this helpful?

PEOPLE ALSO ASK

What are the symptoms of tenosynovial giant cell tumors? ▾

What is the prognosis for giant cell tendon cancer? ▾

What is cervical spinal involvement? ▾

What is the genetic information of a tenosynovial cell? ▾

Feedback

[Tenosynovial giant cell tumor of the cervical spine: a ...](#)

<https://www.nature.com/articles/s41394-019-0172-1>



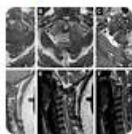

Feb 25, 2019 · Tenosynovial giant cell tumors (TSGCTs) generally occur in the limb joints, and only rarely in the spine. This case report describes a patient with TSGCT of the spine ...

Cited by: 4

Author: Ryogo Furuhashi, Akio Iwanami, O...

Publish Year: 2019