

Match Overview

1

Internet 13 words
crawled on 08-Oct-2020
f6publishing.blob.core.windows.net

1%

1 **Name of Journal:** *World Journal of Clinical Pediatrics*

Manuscript NO: 62150

Manuscript Type: CASE REPORT

Glans ischemia after circumcision in children: Personal experience with two consecutive cases: A case report

Daniela Codrich, Alessandro Boscarelli, Alessia Cerrina, Maria-Grazia Scarpa, Marianna Iaquinto, Damiana Olenik, Edoardo Guida, Jurgen Schleef



ALL

IMAGES

VIDEOS

Add the Give with Bing extension >

13,900 Results

Any time ▾

[Ischemic glans penis after circumcision | Request PDF](#)

<https://www.researchgate.net/publication/8552397...>

We describe a four-year-old boy developing **ischemia** of the **glans penis** 48 h **after circumcision**. The **ischemia** completely resolved following treatment with iv pentoxifylline (PTX) for six days, and ...

Estimated Reading Time: 10 mins

[\(PDF\) Ischemia of the glans penis following circumcision ...](#)

<https://www.researchgate.net/publication/274644515...>

Case description:: We describe the case of a 33-year-old patient who underwent **circumcision** at our institution and, 24 h **after** the procedure, developed an acute **ischemia** of the **glans**; a re ...

Estimated Reading Time: 5 mins

[Successful Treatment With Enoxaparin of Glans Ischemia Due ...](#)

[https://www.researchgate.net/publication/234134448 Successful Treatment With...](https://www.researchgate.net/publication/234134448_Successful_Treatment_With...)



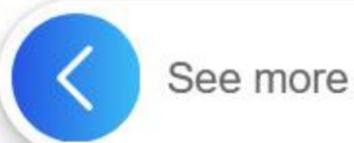

Glans ischemia after circumcision in children: Personal experience w



ALL

IMAGES

VIDEOS

54,400 Results

Any time ▾

Successful Medical Treatment of Glans Ischemia after ...

<https://www.sciencedirect.com/science/article/pii/S1743609515301855>

Nov 01, 2013 · Glans ischemia is rare and can be of various origins. However, the major cause described in the literature is necrosis after child circumcision, as a complication of either the electrocoagulation of...

Cited by: 2

Author: François Brecheteau, Pierre Grison, Pierr...

Publish Year: 2013

Glans amputation during routine neonatal circumcision ...

<https://www.sciencedirect.com/science/article/pii/S1477513112002355>

Dec 01, 2013 · **Two** patients were seen soon **after** the procedure with the portion of amputated **glans** properly stored in normal saline, allowing for timely reimplantation (Fig. 1a–d). Examination of one of the...

Cited by: 19

Author: Joao L. Pippi Salle, Lisieux E. Jesus, Arm...

Publish Year: 2013

Ch. 5: Post-Operative Complications of Circumcision (DOC ...

<https://www.i2researchhub.org/articles/ch-5-post-operative-complications-of...> ▾

Jun 14, 2008 · The connection between **circumcision** and these iatrogenic pathologies has been known

ALL

IMAGES

VIDEOS

MAPS

NEWS

SHOPPING

36,200 Results

Any time ▾

[An unexpected complication: glans ischemia after ...

<https://pubmed.ncbi.nlm.nih.gov/28393509>

There are few **cases reported** in the literature. We **report** the management and treatment of **post-circumcision penile ischemia (PCI)**. **Case report:** A 10 years old patient who underwent circumcision an...

Author: M Á Cárdenas Elías, F Vázquez Rueda, ... **Publish Year:** 2016

[PDF] Glans Ischemia after Circumcision in a 16-Year- OldBoy ...

<https://www.thieme-connect.com/products/ejournals/...>

Glans ischemia is an extremely rare complication **after circumcision**. In most **cases**, the etiology remains unclear. Apart from hematoma, tight suture lines, or excessive use of Fig. 1 Glans with severe ischemia...

[An unexpected complication: glans ischemia after ...

<https://www.ncbi.nlm.nih.gov/pubmed/28393509>

Jul 10, 2016 · **CASE REPORT:** A 10 years old patient who underwent **circumcision** and a dorsal penile nerve block DPNB presents signs of penile **ischemia two** hours **after** surgery without any other...

Author: M Á Cárdenas Elías, F Vázquez Rueda, ... **Publish Year:** 2016

Glans Ischemia after Circumcision in a 16-Year-Old Boy ...

<https://www.ncbi.nlm.nih.gov/pubmed/30276065>

Circumcision is one of the most frequent procedures performed by pediatric surgeons. A dorsal penile nerve block (DPNB) is commonly used for perioperative analgesia. We report the case of a 16-year-old...

Author: Richard Gnatzy, Jochen Fuchs, Manuela... **Publish Year:** 2018

Glans ischemia after circumcision and dorsal penile nerve ...

<https://pubmed.ncbi.nlm.nih.gov/26692685>

After 7 days of treatment, local signs of **ischemia** and severe pain disappeared, without adverse events related to treatment. Although the **ischemia** or necrosis of the **glans after circumcision** are rare, we may...

Cited by: 4 **Author:** Pablo Garrido-Abad, Carlos Suarez-Fonseca

Publish Year: 2015

Acute glans ischemia after circumcision successfully ...

<https://journals.lww.com/md-journal/Fulltext/2020/...>