

Microsoft Bing

国内版

国际版

Case Report: Idiopathic basal ganglia calcification associated with n

Sign in

ALLIMAGESVIDEOS

Add the Give with Bing extension

12,200 ResultsAny time

(PDF) Idiopathic basal ganglia calcification associated with ...

https://www.researchgate.net/publication/324571964_Idiopathic_basal_ganglia...

A brain CT scan demonstrated abnormal calcification in the bilateral basal ganglia, thalami and cerebellum. An MRI study at this point revealed glioblastoma, and the patient died 6 months later.

Idiopathic basal ganglia calcification associated with ...

<https://bmneurol.biomedcentral.com/articles/10.1186/s12883-018-1048-x>

Cited by: 1Author: Takuma Nishimoto, Fumiaki Oka, Hideyu...

Publish Year: 2018

Apr 17, 2018 - Idiopathic basal ganglia calcification (IBGC) is a rare neurodegenerative disorder characterized by symmetric intracranial calcium deposition. We report a patient with IBGC associated...

Search Tools

Turn off Hover Translation (关闭单词)

PEOPLE ALSO ASK

Microsoft Bing

国内版

国际版

Idiopathic basal ganglia calcification associated with new MYORG m

×

Fan

Add the Clive with Bing extension

ALL

IMAGES

VIDEOS

There are no results for Idiopathic basal ganglia calcification associated with new MYORG mutation site: A case report

Check your spelling or try different keywords

Ref A: ETECF7EC06254F799B4879C0D72B0870 Ref B: BJ1EDGE0814 Ref C: 2021-06-28T06:18:16Z

Search Tools

Turn off Hover Translation (关闭取词)

增值电信业务经营许可证：京字B2-20090007

京ICP备10036305号-7

京公网安备11010802022657号

Privacy and Cookies

Legal

Advertise

Help

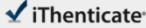
Feedback

© 2021 Microsoft

29-Jun-2021 02:27PM

1186 words • 2 matches • 1 source

FAQ

 iThenticate®

62413-Manuscript-File-revision.docx

Quotes Excluded
Bibliography Excluded

5%
(1093.0%)

Match Overview

1

Crossref 27 words

Xiang-Ping Yao, Xuewen Cheng, Chong Wang, Miao Zhao et al...
1. "Biallelic Mutations in MYORG Cause Autosomal Recessive

2%

Name of Journal: World Journal of Clinical Cases

Manuscript NO: 62413

Manuscript Type: CASE REPORT

Idiopathic basal ganglia calcification associated with new MYORG
mutation site: A case report

Fei et al. IBGC with new MYORG mutation site

Page: 1 of 2

Text Only Report

Microsoft Bing

国内版

国际版

Idiopathic basal ganglia calcification associated with new MYORG m

×

🗨

📄

🔍

Fan

🔔

☰

Add the Olive with Bing extension

ALL

IMAGES

VIDEOS

There are no results for Idiopathic basal ganglia calcification associated with new MYORG mutation site: A case report

Check your spelling or try different keywords

Ref A: ETECF7EC06254F799B4879C0D72B0870 Ref B: BJ1EDGE0814 Ref C: 2021-06-28T06:18:16Z

Search Tools

Turn off Hover Translation (关闭取词)

增值电信业务经营许可证：京字B2-20090007 京ICP备10036305号-7 京公网安备11010802022657号

Privacy and Cookies

Legal

Advertise

Help

Feedback

© 2021 Microsoft