

World Journal of *Gastroenterology*

World J Gastroenterol 2022 May 28; 28(20): 2152-2250



MINIREVIEWS

- 2152 Artificial intelligence: Emerging player in the diagnosis and treatment of digestive disease
Chen HY, Ge P, Liu JY, Qu JL, Bao F, Xu CM, Chen HL, Shang D, Zhang GX
- 2163 Advances in medical treatment for pancreatic neuroendocrine neoplasms
Li YL, Cheng ZX, Yu FH, Tian C, Tan HY
- 2176 Radiomics for the detection of microvascular invasion in hepatocellular carcinoma
Ly K, Cao X, Du P, Fu JY, Geng DY, Zhang J

ORIGINAL ARTICLE

Basic Study

- 2184 Long noncoding RNA TNFRSF10A-AS1 promotes colorectal cancer through upregulation of HuR
Wang DD, Sun DL, Yang SP, Song J, Wu MY, Niu WW, Song M, Zhang XL

Retrospective Cohort Study

- 2201 Digital single-operator video cholangioscopy improves endoscopic management in patients with primary sclerosing cholangitis-a retrospective observational study
Bokemeyer A, Lenze F, Stoica V, Sensoy TS, Kabar I, Schmidt H, Ullerich H

Retrospective Study

- 2214 Gadolinium-ethoxybenzyl-diethylenetriamine penta-acetic acid-enhanced magnetic resonance imaging for evaluating fibrosis regression in chronic hepatitis C patients after direct-acting antiviral
Li XH, Huang R, Yang M, Wang J, Gao YH, Jin Q, Ma DL, Wei L, Rao HY

Observational Study

- 2227 First prospective European study for the feasibility and safety of magnetically controlled capsule endoscopy in gastric mucosal abnormalities
Szalai M, Helle K, Lovász BD, Finta Á, Rosztóczy A, Oczella L, Madácsy L

CASE REPORT

- 2243 Endoscopic management of intramural spontaneous duodenal hematoma: A case report
Valerii G, Ormando VM, Cellini C, Sacco L, Barbera C

LETTER TO THE EDITOR

- 2248 Future prospect of "Gut microbiome composition can predict the response to nivolumab in advanced hepatocellular carcinoma patients"
Kang YB, Cai Y

ABOUT COVER

Editorial Board Member of *World Journal of Gastroenterology*, Donatella Barisani, MD, MSc, Associate Professor, School of Medicine and Surgery, University of Milano Bicocca, Via Cadore 48, Monza 20900, Italy.
donatella.barisani@unimib.it

AIMS AND SCOPE

The primary aim of *World Journal of Gastroenterology* (WJG, *World J Gastroenterol*) is to provide scholars and readers from various fields of gastroenterology and hepatology with a platform to publish high-quality basic and clinical research articles and communicate their research findings online. WJG mainly publishes articles reporting research results and findings obtained in the field of gastroenterology and hepatology and covering a wide range of topics including gastroenterology, hepatology, gastrointestinal endoscopy, gastrointestinal surgery, gastrointestinal oncology, and pediatric gastroenterology.

INDEXING/ABSTRACTING

The WJG is now indexed in Current Contents®/Clinical Medicine, Science Citation Index Expanded (also known as SciSearch®), Journal Citation Reports®, Index Medicus, MEDLINE, PubMed, PubMed Central, and Scopus. The 2021 edition of Journal Citation Report® cites the 2020 impact factor (IF) for WJG as 5.742; Journal Citation Indicator: 0.79; IF without journal self cites: 5.590; 5-year IF: 5.044; Ranking: 28 among 92 journals in gastroenterology and hepatology; and Quartile category: Q2. The WJG's CiteScore for 2020 is 6.9 and Scopus CiteScore rank 2020: Gastroenterology is 19/136.

RESPONSIBLE EDITORS FOR THIS ISSUE

Production Editor: *Yun-Xi Chen*; Production Department Director: *Xu Guo*; Editorial Office Director: *Ze-Mao Gong*.

NAME OF JOURNAL

World Journal of Gastroenterology

ISSN

ISSN 1007-9327 (print) ISSN 2219-2840 (online)

LAUNCH DATE

October 1, 1995

FREQUENCY

Weekly

EDITORS-IN-CHIEF

Andrzej S Tarnawski

EDITORIAL BOARD MEMBERS

<http://www.wjgnet.com/1007-9327/editorialboard.htm>

PUBLICATION DATE

May 28, 2022

COPYRIGHT

© 2022 Baishideng Publishing Group Inc

INSTRUCTIONS TO AUTHORS

<https://www.wjgnet.com/bpg/gerinfo/204>

GUIDELINES FOR ETHICS DOCUMENTS

<https://www.wjgnet.com/bpg/GerInfo/287>

GUIDELINES FOR NON-NATIVE SPEAKERS OF ENGLISH

<https://www.wjgnet.com/bpg/gerinfo/240>

PUBLICATION ETHICS

<https://www.wjgnet.com/bpg/GerInfo/288>

PUBLICATION MISCONDUCT

<https://www.wjgnet.com/bpg/gerinfo/208>

ARTICLE PROCESSING CHARGE

<https://www.wjgnet.com/bpg/gerinfo/242>

STEPS FOR SUBMITTING MANUSCRIPTS

<https://www.wjgnet.com/bpg/GerInfo/239>

ONLINE SUBMISSION

<https://www.f6publishing.com>



Endoscopic management of intramural spontaneous duodenal hematoma: A case report

Giorgio Valerii, Vittorio Maria Ormando, Carlo Cellini, Luca Sacco, Carmelo Barbera

Specialty type: Gastroenterology and hepatology

Provenance and peer review: Unsolicited article; Externally peer reviewed.

Peer-review model: Single blind

Peer-review report's scientific quality classification

Grade A (Excellent): 0
Grade B (Very good): B
Grade C (Good): C
Grade D (Fair): 0
Grade E (Poor): 0

P-Reviewer: Kumar R, India; Tanpowpong P, Thailand

Received: November 28, 2021

Peer-review started: November 28, 2021

First decision: January 8, 2022

Revised: January 12, 2022

Accepted: April 21, 2022

Article in press: April 21, 2022

Published online: May 28, 2022



Giorgio Valerii, Carlo Cellini, Carmelo Barbera, Gastroenterology and Endoscopy Unit, Ospedale G. Mazzini, Teramo 64100, Italy

Vittorio Maria Ormando, Gastroenterology and Endoscopy Unit, AORN San Giuseppe Moscati, Avellino 83100, Italy

Luca Sacco, Surgery Unit, Ospedale G. Mazzini, Teramo 64100, Italy

Corresponding author: Giorgio Valerii, MD, PhD, Doctor, Gastroenterology and Endoscopy Unit, Ospedale G. Mazzini, Piazza Italia, 1, Teramo 64100, Italy. gioval83@hotmail.it

Abstract

BACKGROUND

Intramural duodenal hematoma is a rare condition described for the first time in 1838. This condition is usually associated with blunt abdominal trauma in children. Other non-traumatic risk factors for spontaneous duodenal haematoma include several pancreatic diseases, coagulation disorders, malignancy, collagenosis, peptic ulcers, vasculitis and upper endoscopy procedures. In adults the most common risk factor reported is anticoagulation therapy. The clinical presentation may vary from mild abdominal pain to acute abdomen and intestinal obstruction or gastrointestinal bleeding.

CASE SUMMARY

The aim of this case summary is to show a case of intramural spontaneous hematoma with symptoms of intestinal obstruction that was properly drained endoscopically by an innovative system lumen-apposing metal stent Hot AXIOS™ stent (Boston Scientific Corp., Marlborough, MA, United States).

CONCLUSION

Endoscopic lumen-apposing metal stent Hot AXIOS™ stent is a safe and feasible treatment of duodenal intramural hematoma in our case.

Key Words: Duodenal hematoma; Several pancreatic diseases; Endoscopy complication; AXIOS™ stent; Case report

©The Author(s) 2022. Published by Baishideng Publishing Group Inc. All rights reserved.

Core Tip: The present case explored the feasibility, safety and efficacy of endoscopic ultrasound-guided drainage of spontaneous duodenal hematoma. The new lumen-apposing self-expandable metallic stent Hot AXIOS™ could be considered a valid alternative to conventional endoscopic incision of the hematoma by using a needle-knife, a biopsy forceps or surgical drainage and percutaneous drainage to relieve pain and a persistent duodenal ulcer.

Citation: Valerii G, Ormando VM, Cellini C, Sacco L, Barbera C. Endoscopic management of intramural spontaneous duodenal hematoma: A case report. *World J Gastroenterol* 2022; 28(20): 2243-2247

URL: <https://www.wjgnet.com/1007-9327/full/v28/i20/2243.htm>

DOI: <https://dx.doi.org/10.3748/wjg.v28.i20.2243>

INTRODUCTION

Intramural duodenal hematoma (IDH) is a rare intestinal condition described for the first time at autopsy in 1838[1], and the first source in the PubMed database accessing the MEDLINE database (<http://www.ncbi.nlm.nih.gov/pubmed/>) dates from 1952[2].

This condition is usually associated with blunt abdominal trauma in children[3] and upper endoscopy procedures (duodenal biopsy or injection therapy for bleeding peptic ulcers) or various non-traumatic conditions in adults (> 70% of cases). These include several pancreatic diseases even if the association remains unclear, such as certain coagulation disorders (anticoagulant therapy, haemophilia, Von Willebrand disease, Henoch-Schönlein purpura), malignancy, collagenosis, peptic ulcers and vasculitis[4-7].

Clinical symptoms for IDH may vary from vague abdominal pain to acute abdomen, intestinal obstruction or gastrointestinal bleeding[3,8], and diagnosis is subsequently confirmed by magnetic resonance imaging or computed tomography (CT) and upper gastrointestinal endoscopy (UGIE).

Most IDH cases resolve spontaneously or with correction of abnormal coagulation. Percutaneous drainage or surgery may be needed in some refractory IDH cases, malignancy, perforation and intestinal tract obstruction.

Here we present the use of the innovative lumen apposing metal stent catheter (LAMS) Hot AXIOS™ (Boston Scientific Corp., Marlborough, MA, United States) in the case of spontaneous IDH with intestinal substenosis, which was non-responsive to conservative management, in a patient without risk factors. This innovative device, with a lumen apposing self-expandable metal stent fitted onto an electrocautery-enhanced tip catheter, is safe and feasible in gallbladder drainage, choledochoduodenostomy and drainage of pancreatic fluid collections. In recent years, Hot AXIOS™ has also been used for off-label indications including gastrojejunostomy, gastro-gastrostomy and drainage of postsurgical collections. Herein we report the use of Hot AXIOS™ in the rare digestive disorder spontaneous IDH.

CASE PRESENTATION

Chief complaints

A 51-year-old man was admitted to the hospital with abdominal pain, bloating and vomiting.

History of present illness

The clinical data suggested a diagnosis of intestinal obstruction.

History of past illness

The patient did not report comorbidities or recent abdominal trauma without relevant previous medical history and in particular without having taken anti-platelet medication.

Personal and family history

He did not have relevant family history.

Physical examination

Physical examination on admission revealed slight tenderness over the epigastric region and right flank.

Laboratory examinations

Initial biochemical analysis indicated neutrophilic leukocytosis ($13.07 \times 10^9/L$) and an increased level of C-reactive protein without alterations of serum haemoglobin, D-dimer, platelet function and

coagulation parameters.

Imaging examinations

A contrast-enhanced abdominal CT scan revealed an IDH (Figure 1A). On admission UGIE and then endoscopic ultrasound (EUS) confirmed submucosal swelling of the second part of the duodenum that measured approximately 90 mm along the long axis with substenosis of the duodenal lumen (Figure 1B).

MULTIDISCIPLINARY EXPERT CONSULTATION

A conservative approach was attempted with clinical observation and empirical antibiotic therapy. The patient was discharged in good clinical condition after 8 d of intravenous antibiotic therapy.

FINAL DIAGNOSIS

Intramural spontaneous duodenal hematoma.

TREATMENT

After 48 h the patient was readmitted to the hospital due to clinical relapse. Biochemical analysis indicated a significant increase of both leukocytosis and C-reactive protein, and the radiological evaluation confirmed the previous diagnosis. After 10 d a multidisciplinary evaluation was performed, and minimally invasive endoscopic treatment was proposed.

EUS-guided drainage was performed with the Hot AXIOS™ system. A direct LAMS 15 mm × 10 mm was inserted into the submucosa lumen with an electrocautery-enhanced tip catheter and released under complete EUS control after the second flange was deployed in the duodenal lumen (Figure 2A). UGIE control confirmed the correct LAMS placement, and hematinic material associated with slightly purulent drainage was observed (Figure 2B).

OUTCOME AND FOLLOW-UP

A control CT scan demonstrated the presence of LAMS and the complete drainage of the intramural collection (Figure 2C). The patient was discharged in good clinical condition after 7 d. After an additional 2 wk he repeated UGIE, which revealed a complete resolution of the duodenal bulging, and the LAMS was contextually removed with complete closure of the mucosal defect with a clip. At the 30-d follow-up the patient was completely asymptomatic.

DISCUSSION

IDH is a rare condition usually caused by trauma, anticoagulant therapy, rupture of a duodenal aneurysm or biopsy[4-7,9]. Rare cases of IDH have also been described as a consequence of acute pancreatitis[3] or after endoscopic retrograde cholangiopancreatography procedures[10].

CT and magnetic resonance imaging represent the most sensitive diagnostic exams for IDH. Radiological exams have a role both for diagnosis as well as follow-up of small bowel hematoma within 2 wk[11,12]. Once IDH is confirmed, conservative management with fasting and total parenteral nutrition should be given[13]. Traditionally, in the case of persistent IDH, surgical drainage[14,15] and percutaneous drainage were performed[16], both causing great trauma for the patient. The indications for surgical intervention are not well clarified, certainly in the case of occlusive symptoms over 7-10 d or where there is evidence of perforation with a generalized peritonitis[17].

To date there are few described cases of endoscopic drainage of duodenal hematoma. This consists of endoscopic incision of the hematoma using a needle-knife or a biopsy forceps in order to obtain rapid submucosal decompression[18,19] with improvement of abnormal laboratory findings and abdominal pain in up to 1 wk. The persistence of duodenal ulcer at the site of endoscopic incision has also been described with a complete resolution only after 1 mo[18].

In our case we had a patient with an unremarkable previous medical history, with no risk factors for IDH who presented with intestinal pseudo-obstruction symptoms and leukocytosis without evidence of pancreatitis. We first attempted a conservative approach according to the existing data, but after recurrence of symptoms an endoscopic approach was proposed.



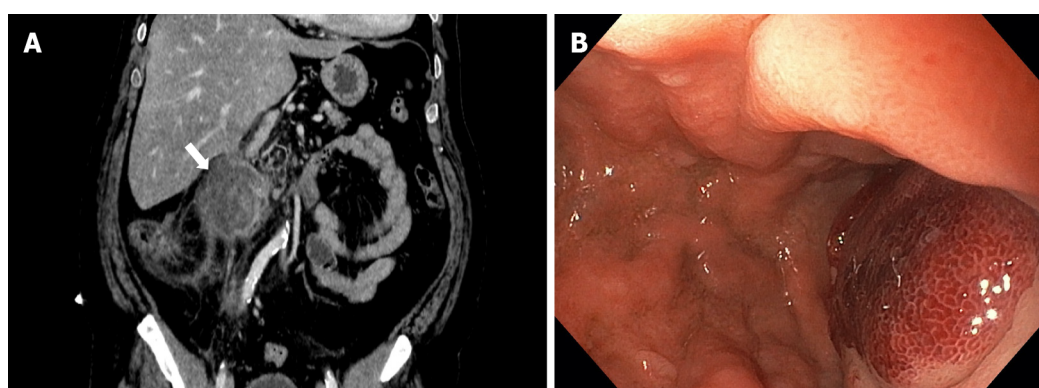

DOI: 10.3748/wjg.v28.i20.2243 Copyright © The Author(s) 2022.

Figure 1 Intramural duodenal hematoma. A: Contrast-enhanced abdominal computed tomography in coronal section; B: Endoscopic visualization with substenosis of duodenal lumen.



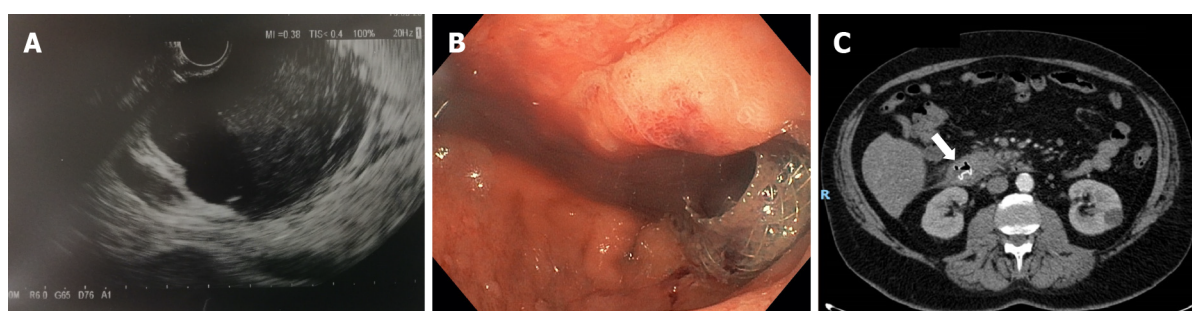

DOI: 10.3748/wjg.v28.i20.2243 Copyright © The Author(s) 2022.

Figure 2 Intramural duodenal hematoma after endoscopic treatment. A: Endoscopic ultrasonography (EUS) image showed deployment of the distal flange of a cautery-tipped lumen apposing metal stent (LAMS) in the intramural duodenal hematoma under EUS guidance; B: Endoscopic views showed the proximal flange of the LAMS; C: Control abdominal computed tomography confirmed the correct position of the LAMS.

The Hot AXIOS™ lumen-apposing stent is a novel double-flanged covered, self-expanding metal stent, safe and effective in gallbladder drainage, choledochoduodenostomy and drainage of pancreatic fluid collections. In the recent years, Hot AXIOS™ stents have also been used for off-label indications including gastrojejunostomy, gastro-gastrostomy and drainage of postsurgical collections.

Here we present the use of Hot AXIOS™ in a rare but possible digestive disorder with a rapid and complete resolution of this insidious clinical entity, as confirmed by CT scan and with only 7 d length of stay without abnormal laboratory findings and abdominal pain after the procedure.

CONCLUSION

In our experience Hot AXIOS™ is a safe and effective endoscopic procedure for the treatment of IDH, reserved for patients who are not responsive to conservative management. However, it should be performed by expert endoscopists trained in EUS and radiological procedures. To reduce the rate of postoperative complications and improve clinical outcome a previous careful clinical evaluation focusing on coagulopathies is mandatory.

FOOTNOTES

Author contributions: All authors contributed to writing this case report.

Informed consent statement: Informed written consent was obtained from the patient for publication of this report and any accompanying images.

Conflict-of-interest statement: All authors declare no conflict of interest for this case report.

CARE Checklist (2016) statement: The authors have read the CARE Checklist (2016), and the manuscript was

prepared and revised according to the CARE Checklist (2016).

Open-Access: This article is an open-access article that was selected by an in-house editor and fully peer-reviewed by external reviewers. It is distributed in accordance with the Creative Commons Attribution NonCommercial (CC BY-NC 4.0) license, which permits others to distribute, remix, adapt, build upon this work non-commercially, and license their derivative works on different terms, provided the original work is properly cited and the use is non-commercial. See: <https://creativecommons.org/licenses/by-nc/4.0/>

Country/Territory of origin: Italy

ORCID number: Giorgio Valerii 0000-0001-8268-2022; Vittorio Maria Ormando 0000-0003-4481-755X; Carlo Cellini 0000-0001-7210-0439; Luca Sacco 0000-0003-1007-9894; Carmelo Barbera 0000-0002-4051-4976.

S-Editor: Yan JP

L-Editor: Filipodia

P-Editor: Yan JP

REFERENCES

- 1 **McLauchlan J.** False aneurysm tumour occupying nearly the whole of the duodenum. *Lancet* 1838; 2243-2247 [DOI: [10.1016/S0140-6736\(02\)95675-8](https://doi.org/10.1016/S0140-6736(02)95675-8)]
- 2 **Dey DL.** Acute duodenal obstruction due to an intramural haematoma. *Med J Aust* 1952; **1**: 708 [PMID: [14940187](https://pubmed.ncbi.nlm.nih.gov/14940187/) DOI: [10.5694/j.1326-5377.1952.tb84095.x](https://doi.org/10.5694/j.1326-5377.1952.tb84095.x)]
- 3 **Kumar R, Athwal PSS, Kumar M, Devi K, Kahlon S.** Spontaneous Intramural Duodenal Hematoma: A Rare Complication of Pancreatitis. *Cureus* 2020; **12**: e8491 [PMID: [32656009](https://pubmed.ncbi.nlm.nih.gov/32656009/) DOI: [10.7759/cureus.8491](https://doi.org/10.7759/cureus.8491)]
- 4 **Chang CM, Huang HH, How CK.** Acute pancreatitis with an intramural duodenal hematoma. *Intern Med* 2015; **54**: 755-757 [PMID: [25832937](https://pubmed.ncbi.nlm.nih.gov/25832937/) DOI: [10.2169/internalmedicine.54.3147](https://doi.org/10.2169/internalmedicine.54.3147)]
- 5 **Eichele DD, Ross M, Tang P, Hutchins GF, Mailliard M.** Spontaneous intramural duodenal hematoma in type 2B von Willebrand disease. *World J Gastroenterol* 2013; **19**: 7205-7208 [PMID: [24222967](https://pubmed.ncbi.nlm.nih.gov/24222967/) DOI: [10.3748/wjg.v19.i41.7205](https://doi.org/10.3748/wjg.v19.i41.7205)]
- 6 **Frostick SP, Collin J, Daar AS, Kettlewell M, Nolan DJ.** Non-traumatic intramural haematoma: an unusual cause of duodenal obstruction. *Br J Surg* 1984; **71**: 313-314 [PMID: [6608393](https://pubmed.ncbi.nlm.nih.gov/6608393/) DOI: [10.1002/bjs.1800710421](https://doi.org/10.1002/bjs.1800710421)]
- 7 **Tseng CY, Fan JS, Yang SC, Huang HH, Chen JD, Yen DH, Huang CI.** Anticoagulant-induced intramural intestinal hemorrhage. *Am J Emerg Med* 2010; **28**: 937-940 [PMID: [20887911](https://pubmed.ncbi.nlm.nih.gov/20887911/) DOI: [10.1016/j.ajem.2009.08.002](https://doi.org/10.1016/j.ajem.2009.08.002)]
- 8 **Kang EA, Han SJ, Chun J, Lee HJ, Chung H, Im JP, Kim SG, Kim JS, Yoon H, Shin CM, Park YS, Kim N, Lee DH, Jung HC.** Clinical features and outcomes in spontaneous intramural small bowel hematoma: Cohort study and literature review. *Intest Res* 2019; **17**: 135-143 [PMID: [30301344](https://pubmed.ncbi.nlm.nih.gov/30301344/) DOI: [10.5217/ir.2018.00085](https://doi.org/10.5217/ir.2018.00085)]
- 9 **Iuchtman M, Steiner T, Faierman T, Breitgand A, Bartal G.** Post-traumatic intramural duodenal hematoma in children. *Isr Med Assoc J* 2006; **8**: 95-97 [PMID: [16544730](https://pubmed.ncbi.nlm.nih.gov/16544730/)]
- 10 **Pan YM, Wang TT, Wu J, Hu B.** Endoscopic drainage for duodenal hematoma following endoscopic retrograde cholangiopancreatography: a case report. *World J Gastroenterol* 2013; **19**: 2118-2121 [PMID: [23599635](https://pubmed.ncbi.nlm.nih.gov/23599635/) DOI: [10.3748/wjg.v19.i13.2118](https://doi.org/10.3748/wjg.v19.i13.2118)]
- 11 **Abbas MA, Collins JM, Olden KW, Kelly KA.** Spontaneous intramural small-bowel hematoma: clinical presentation and long-term outcome. *Arch Surg* 2002; **137**: 306-310 [PMID: [11888455](https://pubmed.ncbi.nlm.nih.gov/11888455/) DOI: [10.1001/archsurg.137.3.306](https://doi.org/10.1001/archsurg.137.3.306)]
- 12 **Zhou H, Ma X, Sheng M, Lai C, Fu J.** Evolution of intramural duodenal hematomas on magnetic resonance imaging. *Pediatr Radiol* 2018; **48**: 1593-1599 [PMID: [30109380](https://pubmed.ncbi.nlm.nih.gov/30109380/) DOI: [10.1007/s00247-018-4178-9](https://doi.org/10.1007/s00247-018-4178-9)]
- 13 **Eurboonyanun C, Somsap K, Ruangwannasak S, Sripanaskul A.** Spontaneous Intramural Duodenal Hematoma: Pancreatitis, Obstructive Jaundice, and Upper Intestinal Obstruction. *Case Rep Surg* 2016; **2016**: 5321081 [PMID: [27891286](https://pubmed.ncbi.nlm.nih.gov/27891286/) DOI: [10.1155/2016/5321081](https://doi.org/10.1155/2016/5321081)]
- 14 **Banieghbal B, Vermaak C, Beale P.** Laparoscopic drainage of a post-traumatic intramural duodenal hematoma in a child. *J Laparoendosc Adv Surg Tech A* 2008; **18**: 469-472 [PMID: [18503387](https://pubmed.ncbi.nlm.nih.gov/18503387/) DOI: [10.1089/lap.2007.0147](https://doi.org/10.1089/lap.2007.0147)]
- 15 **Chirkov RN, Abakumov MM, Blokhin VN.** [Diagnostics and surgical treatment of traumatic intramural duodenal haematomas]. *Khirurgiia (Mosk)* 2008; 33-36 [PMID: [18577968](https://pubmed.ncbi.nlm.nih.gov/18577968/)]
- 16 **Kwon CI, Choi KH, Ko EH, Lee JH, Song YJ, Ko KH, Hong SP, Park PW.** [A case of duodenal intramural hematoma treated by percutaneous external drainage]. *Korean J Gastroenterol* 2007; **49**: 45-49 [PMID: [18167434](https://pubmed.ncbi.nlm.nih.gov/18167434/)]
- 17 **Jewett TC Jr, Caldarola V, Karp MP, Allen JE, Cooney DR.** Intramural hematoma of the duodenum. *Arch Surg* 1988; **123**: 54-58 [PMID: [3257385](https://pubmed.ncbi.nlm.nih.gov/3257385/) DOI: [10.1001/archsurg.1988.01400250064011](https://doi.org/10.1001/archsurg.1988.01400250064011)]
- 18 **Kwon CI, Ko KH, Kim HY, Hong SP, Hwang SG, Park PW, Rim KS.** Bowel obstruction caused by an intramural duodenal hematoma: a case report of endoscopic incision and drainage. *J Korean Med Sci* 2009; **24**: 179-183 [PMID: [19270837](https://pubmed.ncbi.nlm.nih.gov/19270837/) DOI: [10.3346/jkms.2009.24.1.179](https://doi.org/10.3346/jkms.2009.24.1.179)]
- 19 **Lee JY, Chung JS, Kim TH.** Successful endoscopic decompression for intramural duodenal hematoma with gastric outlet obstruction complicating acute pancreatitis. *Clin Endosc* 2012; **45**: 202-204 [PMID: [22977802](https://pubmed.ncbi.nlm.nih.gov/22977802/) DOI: [10.5946/ce.2012.45.3.202](https://doi.org/10.5946/ce.2012.45.3.202)]



Published by **Baishideng Publishing Group Inc**
7041 Koll Center Parkway, Suite 160, Pleasanton, CA 94566, USA

Telephone: +1-925-3991568

E-mail: bpgoffice@wjgnet.com

Help Desk: <https://www.f6publishing.com/helpdesk>

<https://www.wjgnet.com>

