

World Journal of *Clinical Cases*

World J Clin Cases 2022 June 16; 10(17): 5518-5933



MINIREVIEWS

- 5518 Occult hepatitis B – the result of the host immune response interaction with different genomic expressions of the virus
Gherlan GS
- 5531 Pulmonary complications of portal hypertension: The overlooked decompensation
Craciun R, Mocan T, Procopet B, Nemes A, Tefas C, Sparchez M, Mocan LP, Sparchez Z
- 5541 Ethical review of off-label drugs during the COVID-19 pandemic
Li QY, Lv Y, An ZY, Dai NN, Hong X, Zhang Y, Liang LJ

ORIGINAL ARTICLE**Case Control Study**

- 5551 Gut peptide changes in patients with obstructive jaundice undergoing biliary drainage: A prospective case control study
Pavić T, Pelajić S, Blažević N, Kralj D, Milošević M, Mikolasevic I, Lerotic I, Hrabar D

Retrospective Cohort Study

- 5566 Longitudinal assessment of liver stiffness by transient elastography for chronic hepatitis C patients
Mezina A, Krishnan A, Woreta TA, Rubenstein KB, Watson E, Chen PH, Rodriguez-Watson C

Retrospective Study

- 5577 Clinical evaluation of prone position ventilation in the treatment of acute respiratory distress syndrome induced by sepsis
Xia WH, Yang CL, Chen Z, Ouyang CH, Ouyang GQ, Li QG
- 5586 Three-dimensional arterial spin labeling and diffusion kurtosis imaging in evaluating perfusion and infarct area size in acute cerebral ischemia
Jiang YY, Zhong ZL, Zuo M
- 5595 Intrathecal methotrexate in combination with systemic chemotherapy in glioblastoma patients with leptomeningeal dissemination: A retrospective analysis
Kang X, Chen F, Yang SB, Wang YL, Qian ZH, Li Y, Lin H, Li P, Peng YC, Wang XM, Li WB
- 5606 Hepatic epithelioid hemangioendothelioma: Clinical characteristics, diagnosis, treatment, and prognosis
Zhao M, Yin F
- 5620 Difference between type 2 gastroesophageal varices and isolated fundic varices in clinical profiles and portosystemic collaterals
Song YH, Xiang HY, Si KK, Wang ZH, Zhang Y, Liu C, Xu KS, Li X

- 5634** Assessment of incidental focal colorectal uptake by analysis of fluorine-18 fluorodeoxyglucose positron emission tomography parameters

Lee H, Hwang KH, Kwon KA

Observational Study

- 5646** "Zero ischemia" laparoscopic partial nephrectomy by high-power GreenLight laser enucleation for renal carcinoma: A single-center experience

Zhang XM, Xu JD, Lv JM, Pan XW, Cao JW, Chu J, Cui XG

- 5655** High Eckardt score and previous treatment were associated with poor postperoral endoscopic myotomy pain control: A retrospective study

Chen WN, Xu YL, Zhang XG

- 5667** Higher volume growth rate is associated with development of worrisome features in patients with branch duct-intraductal papillary mucinous neoplasms

Innocenti T, Danti G, Lynch EN, Dragoni G, Gottin M, Fedeli F, Palatresi D, Biagini MR, Milani S, Miele V, Galli A

Prospective Study

- 5680** Application of a new anatomic hook-rod-pedicle screw system in young patients with lumbar spondylolysis: A pilot study

Li DM, Li YC, Jiang W, Peng BG

META-ANALYSIS

- 5690** Systematic review of Yougui pills combined with levothyroxine sodium in the treatment of hypothyroidism

Liu XP, Zhou YN, Tan CE

CASE REPORT

- 5702** Allogeneic stem cell transplantation-A curative treatment for paroxysmal nocturnal hemoglobinuria with PIGT mutation: A case report

Schenone L, Notarantonio AB, Latger-Cannard V, Fremeaux-Bacchi V, De Carvalho-Bittencourt M, Rubio MT, Muller M, D'Aveni M

- 5708** Gray zone lymphoma effectively treated with cyclophosphamide, doxorubicin, vincristine, prednisolone, and rituximab chemotherapy: A case report

Hojo N, Nagasaki M, Mihara Y

- 5717** Diagnosis of spontaneous isolated superior mesenteric artery dissection with ultrasound: A case report

Zhang Y, Zhou JY, Liu J, Bai C

- 5723** Adrenocorticotrophic hormone-secreting pancreatic neuroendocrine carcinoma with multiple organ infections and widespread thrombosis: A case report

Yoshihara A, Nishihama K, Inoue C, Okano Y, Eguchi K, Tanaka S, Maki K, Fridman D'Alessandro V, Takeshita A, Yasuma T, Uemura M, Suzuki T, Gabazza EC, Yano Y

- 5732** Management of the palato-radicular groove with a periodontal regenerative procedure and prosthodontic treatment: A case report

Ling DH, Shi WP, Wang YH, Lai DP, Zhang YZ

- 5741** Combined thoracic paravertebral block and interscalene brachial plexus block for modified radical mastectomy: A case report
Hu ZT, Sun G, Wang ST, Li K
- 5748** Chondromyxoid fibroma of the cervical spine: A case report
Li C, Li S, Hu W
- 5756** Preterm neonate with a large congenital hemangioma on maxillofacial site causing thrombocytopenia and heart failure: A case report
Ren N, Jin CS, Zhao XQ, Gao WH, Gao YX, Wang Y, Zhang YF
- 5764** Simultaneous multiple primary malignancies diagnosed by endoscopic ultrasound-guided fine-needle aspiration: A case report
Yang J, Zeng Y, Zhang JW
- 5770** Neuroendocrine tumour of the descending part of the duodenum complicated with schwannoma: A case report
Zhang L, Zhang C, Feng SY, Ma PP, Zhang S, Wang QQ
- 5776** Massive hemothorax following internal jugular vein catheterization under ultrasound guidance: A case report
Kang H, Cho SY, Suk EH, Ju W, Choi JY
- 5783** Unilateral adrenal tuberculosis whose computed tomography imaging characteristics mimic a malignant tumor: A case report
Liu H, Tang TJ, An ZM, Yu YR
- 5789** Modified membrane fixation technique in a severe continuous horizontal bone defect: A case report
Wang LH, Ruan Y, Zhao WY, Chen JP, Yang F
- 5798** Surgical repair of an emergent giant hepatic aneurysm with an abdominal aortic dissection: A case report
Wen X, Yao ZY, Zhang Q, Wei W, Chen XY, Huang B
- 5805** Heterotopic ossification beneath the upper abdominal incision after radical gastrectomy: Two case reports
Zhang X, Xia PT, Ma YC, Dai Y, Wang YL
- 5810** Non-alcoholic Wernicke encephalopathy in an esophageal cancer patient receiving radiotherapy: A case report
Zhang Y, Wang L, Jiang J, Chen WY
- 5816** New approach for the treatment of vertical root fracture of teeth: A case report and review of literature
Zhong X, Yan P, Fan W
- 5825** Ultrasound-guided microwave ablation as a palliative treatment for mycosis fungoides eyelid involvement: A case report
Chen YW, Yang HZ, Zhao SS, Zhang Z, Chen ZM, Feng HH, An MH, Wang KK, Duan R, Chen BD
- 5833** Pulp revascularization on an adult mandibular right second premolar: A case report
Yang YQ, Wu BL, Zeng JK, Jiang C, Chen M

- 5841** Barrett's esophagus in a patient with bulimia nervosa: A case report
Gouda A, El-Kassas M
- 5846** Spontaneous gallbladder perforation and colon fistula in hypertriglyceridemia-related severe acute pancreatitis: A case report
Wang QP, Chen YJ, Sun MX, Dai JY, Cao J, Xu Q, Zhang GN, Zhang SY
- 5854** Beware of gastric tube in esophagectomy after gastric radiotherapy: A case report
Yurttas C, Wichmann D, Gani C, Bongers MN, Singer S, Thiel C, Koehngrainer A, Thiel K
- 5861** Transition from minimal change disease to focal segmental glomerulosclerosis related to occupational exposure: A case report
Tang L, Cai Z, Wang SX, Zhao WJ
- 5869** Lung adenocarcinoma metastasis to paranasal sinus: A case report
Li WJ, Xue HX, You JQ, Chao CJ
- 5877** Follicular lymphoma presenting like marginal zone lymphoma: A case report
Peng HY, Xiu YJ, Chen WH, Gu QL, Du X
- 5884** Primary renal small cell carcinoma: A case report
Xie K, Li XY, Liao BJ, Wu SC, Chen WM
- 5893** Gitelman syndrome: A case report
Chen SY, Jie N
- 5899** High-frame-rate contrast-enhanced ultrasound findings of liver metastasis of duodenal gastrointestinal stromal tumor: A case report and literature review
Chen JH, Huang Y
- 5910** Tumor-like disorder of the brachial plexus region in a patient with hemophilia: A case report
Guo EQ, Yang XD, Lu HR
- 5916** Response to dacomitinib in advanced non-small-cell lung cancer harboring the rare delE709_T710insD mutation: A case report
Xu F, Xia ML, Pan HY, Pan JW, Shen YH
- 5923** Loss of human epidermal receptor-2 in human epidermal receptor-2+ breast cancer after neoadjuvant treatment: A case report
Yu J, Li NL

LETTER TO THE EDITOR

- 5929** Repetitive transcranial magnetic stimulation for post-traumatic stress disorder: Lights and shadows
Concerto C, Lanza G, Fisticaro F, Pennisi M, Rodolico A, Torrisi G, Bella R, Aguglia E

ABOUT COVER

Editorial Board Member of *World Journal of Clinical Cases*, Raden Andri Primadhi, MD, PhD, Assistant Professor, Surgeon, Department of Orthopaedics and Traumatology, Universitas Padjadjaran Medical School, Hasan Sadikin Hospital, Bandung 40161, Indonesia. randri@unpad.ac.id

AIMS AND SCOPE

The primary aim of *World Journal of Clinical Cases* (*WJCC*, *World J Clin Cases*) is to provide scholars and readers from various fields of clinical medicine with a platform to publish high-quality clinical research articles and communicate their research findings online.

WJCC mainly publishes articles reporting research results and findings obtained in the field of clinical medicine and covering a wide range of topics, including case control studies, retrospective cohort studies, retrospective studies, clinical trials studies, observational studies, prospective studies, randomized controlled trials, randomized clinical trials, systematic reviews, meta-analysis, and case reports.

INDEXING/ABSTRACTING

The *WJCC* is now indexed in Science Citation Index Expanded (also known as SciSearch®), Journal Citation Reports/Science Edition, Scopus, PubMed, and PubMed Central. The 2021 Edition of Journal Citation Reports® cites the 2020 impact factor (IF) for *WJCC* as 1.337; IF without journal self cites: 1.301; 5-year IF: 1.742; Journal Citation Indicator: 0.33; Ranking: 119 among 169 journals in medicine, general and internal; and Quartile category: Q3. The *WJCC*'s CiteScore for 2020 is 0.8 and Scopus CiteScore rank 2020: General Medicine is 493/793.

RESPONSIBLE EDITORS FOR THIS ISSUE

Production Editor: *Hua-Ge Yan*; Production Department Director: *Xiang Li*; Editorial Office Director: *Jim-Lai Wang*.

NAME OF JOURNAL

World Journal of Clinical Cases

ISSN

ISSN 2307-8960 (online)

LAUNCH DATE

April 16, 2013

FREQUENCY

Thrice Monthly

EDITORS-IN-CHIEF

Bao-Gan Peng, Jerzy Tadeusz Chudek, George Kontogeorgos, Maurizio Serati, Ja Hyeon Ku

EDITORIAL BOARD MEMBERS

<https://www.wjgnet.com/2307-8960/editorialboard.htm>

PUBLICATION DATE

June 16, 2022

COPYRIGHT

© 2022 Baishideng Publishing Group Inc

INSTRUCTIONS TO AUTHORS

<https://www.wjgnet.com/bpg/gerinfo/204>

GUIDELINES FOR ETHICS DOCUMENTS

<https://www.wjgnet.com/bpg/GerInfo/287>

GUIDELINES FOR NON-NATIVE SPEAKERS OF ENGLISH

<https://www.wjgnet.com/bpg/gerinfo/240>

PUBLICATION ETHICS

<https://www.wjgnet.com/bpg/GerInfo/288>

PUBLICATION MISCONDUCT

<https://www.wjgnet.com/bpg/gerinfo/208>

ARTICLE PROCESSING CHARGE

<https://www.wjgnet.com/bpg/gerinfo/242>

STEPS FOR SUBMITTING MANUSCRIPTS

<https://www.wjgnet.com/bpg/GerInfo/239>

ONLINE SUBMISSION

<https://www.f6publishing.com>

Pulmonary complications of portal hypertension: The overlooked decompensation

Rares Craciun, Tudor Mocan, Bogdan Procopet, Andrada Nemes, Cristian Tefas, Mihaela Sparchez, Lavinia-Patricia Mocan, Zeno Sparchez

Specialty type: Medicine, research and experimental

Provenance and peer review:

Invited article; Externally peer reviewed.

Peer-review model: Single blind

Peer-review report's scientific quality classification

Grade A (Excellent): 0
Grade B (Very good): B, B
Grade C (Good): C
Grade D (Fair): 0
Grade E (Poor): 0

P-Reviewer: Chen J, China; Elshimi E, Egypt; Xing HC, China

Received: January 16, 2022

Peer-review started: January 16, 2022

First decision: February 7, 2022

Revised: February 22, 2022

Accepted: April 9, 2022

Article in press: April 9, 2022

Published online: June 16, 2022



Rares Craciun, Tudor Mocan, Bogdan Procopet, Cristian Tefas, Zeno Sparchez, 3rd Medical Clinic, Department of Internal Medicine, "Iuliu Hatieganu" University of Medicine and Pharmacy, Cluj-Napoca 400162, Romania

Rares Craciun, Tudor Mocan, Bogdan Procopet, Cristian Tefas, Zeno Sparchez, Gastroenterology Clinic, "Prof. Dr. O. Fodor" Regional Institute of Gastroenterology and Hepatology, Cluj-Napoca 400162, Romania

Andrada Nemes, Intensiv Care Unit I, Cluj County Emergency Hospital, Cluj-Napoca 400006, Romania

Mihaela Sparchez, 2nd Paediatric Clinic, "Iuliu Hatieganu" University of Medicine and Pharmacy, Cluj-Napoca 400126, Please enter the state or province, Romania

Lavinia-Patricia Mocan, Department of Histology, "Iuliu Hatieganu" University of Medicine and Pharmacy, Cluj-Napoca 400349, Romania

Corresponding author: Tudor Mocan, MD, PhD, Doctor, Senior Researcher, 3rd Medical Clinic, Department of Internal Medicine, "Iuliu Hatieganu" University of Medicine and Pharmacy, 19-21 Croitorilor Street, Cluj-Napoca 400162, Romania. mocan_tudor@yahoo.com

Abstract

The systemic nature of cirrhosis and portal hypertension has long been recognized, and the amount of data characterizing the interplay between each system is becoming ever so complex. Lung involvement was among the first described associated entities in cirrhosis, with reports dating back to the late nineteenth century. However, it appears that throughout the years, interest in the pulmonary complications of portal hypertension has generally faded, especially in contrast to other decompensating events, as expertise in this field has primarily been concentrated in highly experienced tertiary care facilities and liver transplantation centers. Despite affecting up to 10%-15% of patients with advanced liver disease and having a proven prognostic impact, hepato-pulmonary syndrome, porto-pulmonary hypertension, and hepatic hydrothorax are frequently misdiagnosed, mistreated, or misinterpreted. This lack of precision might adversely impact patient care, referral to expert centers, and, ultimately, liver disease-related mortality and successful transplantation odds. The present minireview aims to increase awareness of the pulmonary complications of chronic liver disease by providing a brief overview of each of the three entities. The paper

focuses on the essential theoretical aspects, addressing the most critical knowledge gaps on the one hand and, on the other hand, critically discussing one key issue for each complication.

Key Words: Hepato-pulmonary syndrome; Porto-pulmonary hypertension; Hepatic hydrothorax; Cirrhosis; Portal hypertension; Advanced liver disease

©The Author(s) 2022. Published by Baishideng Publishing Group Inc. All rights reserved.

Core Tip: There is an increasing interest in the systemic involvement associated with chronic liver disease and portal hypertension. There are three main pulmonary complications of chronic liver disease: Hepato-pulmonary syndrome, porto-pulmonary hypertension, and hepatic hydrothorax. Despite being recognized for over a century, these entities are relatively understudied, forming a niche that typically becomes the appanage of tertiary care facilities and liver transplantation centers. This minireview aims to shed light on one hot topic for each entity with direct implications for day-to-day clinical practice.

Citation: Craciun R, Mocan T, Procopet B, Nemes A, Tefas C, Sparchez M, Mocan LP, Sparchez Z. Pulmonary complications of portal hypertension: The overlooked decompensation. *World J Clin Cases* 2022; 10(17): 5531-5540

URL: <https://www.wjgnet.com/2307-8960/full/v10/i17/5531.htm>

DOI: <https://dx.doi.org/10.12998/wjcc.v10.i17.5531>

INTRODUCTION

The systemic nature of cirrhosis is becoming increasingly evident, expanding well beyond liver function and direct Newtonian complications of portal hypertension (PHT). Disease severity ranges from advanced chronic liver disease (ACLD) with mild portal hypertension, to decompensated disease and a late decompensation stage, with significant, progressive hemodynamic impairment[1]. Systemic involvement includes individual organ dysfunctions accompanying classical events (such as the hepato-renal syndrome in ascites or hepatic encephalopathy in variceal bleeding), longstanding slowly progressive entities (sarcopenia), or the ultimate multi organic storm: acute-on-chronic liver failure.

The kidneys, brain, heart, and lungs are closely intertwined with liver function and consecutive vascular alterations. However, while kidney dysfunction and hepatic encephalopathy represent common clinical issues that are regularly recognized, treated, and studied by hepatologists across the board, pulmonary involvement is typically overlooked and examined only in expert settings and liver transplantation units, despite their relatively high prevalence. Lung involvement in liver disease consists of three major entities: Hepato-pulmonary syndrome (HPS), porto-pulmonary hypertension (PoPH), and hepatic hydrothorax (HH). All three conditions have distinct pathophysiology, which is in close correlation to the adapted homeostasis of ACLD. The current minireview aims to shed light on the three complications in a structured manner, from definitions to summarizing the main research themes, and, ultimately to expand on one under-discussed clinical issue for each entity.

HEPATOPULMONARY SYNDROME - THE UNRECOGNIZED DECOMPENSATION

Definition and diagnostic criteria

Hepatopulmonary syndrome is defined by the presence of two key elements encountered in a patient with cirrhosis, portal hypertension, or congenital portosystemic shunts: abnormal arterial oxygenation and the presence of intrapulmonary vascular dilations (IPVDs) in the absence of underlying lung disease. The complete diagnostic criteria are depicted in [Figure 1](#).

Context and a brief history

Lung involvement in cirrhosis has long been recognized, as cyanosis and finger clubbing were among the earliest clinical signs associated with longstanding liver disease, with reports dating back to the late 19th century by Austrian physician and researcher M. Fluckinger[2]. Yet, almost one hundred years had passed before the term "Hepatopulmonary Syndrome" was first coined by Timothy Kennedy and Ronald Knudson in 1977 in an illustrative case report and literature review[3]. In their paper, the authors attempt to crayon the basic clinical profile of "a syndrome characterized by hypoxemia aggravated by exercise, orthodeoxia, hypocapnia, and evidence of hyperdynamic circulation" in patients with cirrhosis and no underlying pulmonary disease. They suggest that HPS might be

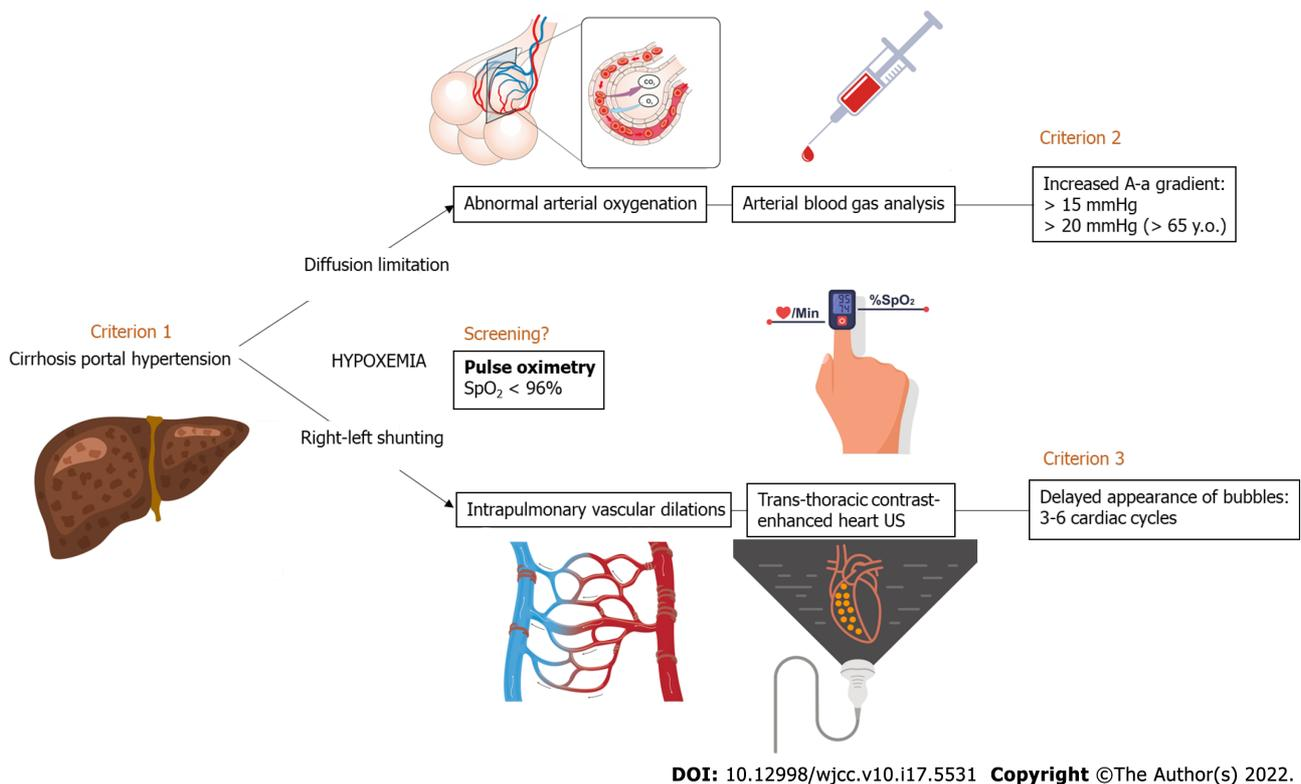

Figure 1 Pathophysiology and diagnostic criteria of the hepatopulmonary syndrome. A-a: Alveolo-arterial; US: Ultrasonography.

determined by the “presence of a shunt or shunt-like mechanism consisting of low-resistance vascular communication within the lung,” suggesting a common pathophysiological pathway with hepatorenal syndrome. In the subsequent years, along with the emergence of liver transplantation (LT) as a definite curative solution for patients with cirrhosis and the lack of therapeutic solutions for HPS, research has begun on the impact of HPS on pre-and post-LT outcomes. Initially regarded as an absolute contraindication, evidence has shown the resolution of HPS post-LT. In 1997, Michael J. Krowka and his Mayo Clinic team suggested that HPS might even be considered as a primary indication for LT[4], paving the way towards MELD exceptions in 2006[5], with favorable outcomes recently reported both in the United States[6] and Europe[7]. Since, most of the research has been split between basic science (typically on portal hypertension animal models) and LT, disregarding the largest proportion of patients with ACLD not on LT waitlist.

Current treatment strategies

According to the most recent guidelines on the diagnosis and management of HPS and PoPH, the therapeutic options for HPS are extremely limited[8]. Currently, there is no effective pharmacological therapy approved for HPS, although there have been some tentative attempts with methylene blue, somatostatin, pentoxifylline, propranolol, antibiotics, sorafenib, or garlic with modest or null effects[9]. Although the evidence is primarily anecdotal, there appears to be little or no benefit in alleviating portal pressure by transjugular intrahepatic portosystemic shunt (TIPS) placement[10,11]. Therefore, the only valid strategies are supportive oxygen therapy to maintain O₂ saturations above 88% and consideration for LT as the sole definite curative solution with excellent long-term results[7,8].

The (non)diagnostic challenge

HPS is theoretically encountered in up to one-third of the patients listed for LT, according to current estimates. The reported prevalence of HPS is highly heterogeneous, ranging between 5 and 32%, depending on the diagnostic criteria[12]. However, these estimates raise some concerns. All the figures are reported on LT candidates, theoretically skewing the estimates towards the more severe liver disease spectrum. On the other hand, it appears that the presence of HPS does not correlate with liver disease severity[13], which should support the presumption that HPS is also frequently encountered in patients not currently enlisted for LT. Yet, there seems to be little to no evidence of HPS in the literature beyond the realm of LT. Still, the main issue is not the inexact prevalence of HPS among patients with ACLD, but rather its implications of being under- or misdiagnosed. HPS appears to double the risk for waitlist mortality compared to non-HPS candidates[13], which might bear increasing relevance given the scarcity of therapeutic options.

In this light, one key question arises: Is HPS hiding in plain sight? The available evidence seems to point towards an affirmative response. A US-based study group has evaluated the rate of HPS diagnosis in a sizeable cirrhotic cohort, which included over 40000 patients from 28 medical centers, of which only two were LT centers. Moreover, using the available medical records, the authors have also analyzed whether the patients were correctly diagnosed, having both contrast-enhanced trans-thoracic heart ultrasonography with evidence of delayed shunting and abnormal arterial oxygenation (A-a gradient exceeding 15 mmHg). The results were in stark contrast with prior estimates. Of the 42749 unique patients, only 194 (0.45%) had a diagnosis of HPS. Furthermore, few met the current diagnostic criteria among these patients, as only 54% of them had evidence of delayed shunting, and 26% had documented abnormal oxygenation. Thus, only 41 patients ultimately fulfilled the criteria of HPS (22.5% of the patients initially diagnosed, and less than 0.1% of the entire cohort)[14]. The findings support the conclusion that HPS is grossly underdiagnosed outside LT centers, and, even when suspected, the diagnostic workup tends to be incomplete. This reflects a critical knowledge gap between transplantation hepatologists and their peers who work in non-LT centers and might provide sufficient ground to increase the visibility, education, and, not least, active screening for HPS.

Screening for HPS using pulse oximetry is highly convenient, as it takes less than 10 s to perform and is typically included within the regular clinical examination. However, screening for HPS appears to be less straightforward. In theory, the direct result of shunting is hypoxemia, which should be easily diagnosed using pulse oximetry and the current practice guidelines recommend a cut-off value of SpO₂ < 96% for further testing[8]. Yet, recent evidence suggests that the area under the receiving operating characteristic (AUROC) curve is only 0.59, which is sub-par for a screening method. Moreover, SpO₂ had a very low sensitivity (28%)[15]. Therefore, the path towards a more accurate HPS diagnosis using an efficient and easy-to-use screening method might face a serious roadblock, and its disentanglement should provide the basis for further research, as both contrast-enhanced heart ultrasonography and arterial blood gas analysis are less than ideal screening tools.

Summing up, our opinion is that beyond exact cut-offs and perfect diagnostic criteria, one must think of HPS each time when facing a patient with portal hypertension, as the silent clinical appearance of this entity is not detached from its proven prognostic significance.

PORTO-PULMONARY HYPERTENSION - THE UNTREATED DECOMPENSATION

Definition and diagnostic criteria

Porto-pulmonary hypertension is a pulmonary vascular complication defined by the presence of pulmonary arterial hypertension (PAH) as a direct consequence of PHT in a patient with no underlying pulmonary disease or left ventricular failure[9]. The gold standard for PoPH diagnosis is cardio-pulmonary hemodynamic assessment *via* right heart catheterization (RHC). The hemodynamic diagnostic triad for PoPH consists of increased mean pulmonary artery pressure (mPAP), due to increased pulmonary vascular resistance (PVR), in the setting of a normal pulmonary artery wedged pressure (PAWP)[8]. The hemodynamic criteria for POPH are depicted in [Figure 2](#).

Given that RHC is an invasive diagnostic method, transthoracic Doppler heart ultrasonography is recommended as a less invasive surrogate method to provide the grounds for further testing[8]. However, its effectiveness as a screening method is disputable, being more accurate at ruling out rather than ruling in PAH[16].

Context and a brief history

The concept of PoPH gained traction in hepatology in the early 1990s, prior reports being few and far between[17]. In the largest available series of patients with PHT and RHC, the reported prevalence of PoPH was 2%[18], although higher figures were reported in patients evaluated for LT, even up to 8.5% [19]. Similar to HPS, clinical research in PoPH is closely tied to LT. In contrast to HPS, though, the relationship between PoPH and LT is multifaceted. On the one hand, an mPAP < 35 mmHg appears to pose no additional risk for LT outcomes and, along with patients with mPAP > 35 mmHg who respond adequately to PAH-specific treatment, can benefit from MELD exceptions. On the other hand, severe PoPH, with mPAP exceeding 45-50 mmHg, is associated with severe postoperative complications and thus, is regarded as an absolute contraindication to LT[8]. Therefore, LT patients with PoPH walk on a tightrope between favorable LT odds if PAH is mild or adequately controlled and extremely low LT probability if PAH is unstable or progressive.

Therapeutic options - the role of PAH-specific treatment

The outcome of patients with PoPH is highly dependent on the therapeutic approach: patients with PoPH and no medical treatment had a dismal 14% 5-year survival[20], while data from the US Registry to Evaluate Early and Long-term Pulmonary Arterial Hypertension Disease Management (REVEAL) has shown that patients with pharmacological-only treatment, who did not benefit from LT had a 40% 5-year survival[21]. The statistics vastly improve for patients who benefited from both medical therapy and liver transplantation, with 5-year survival rates of 81% according to recent data from the large-scale

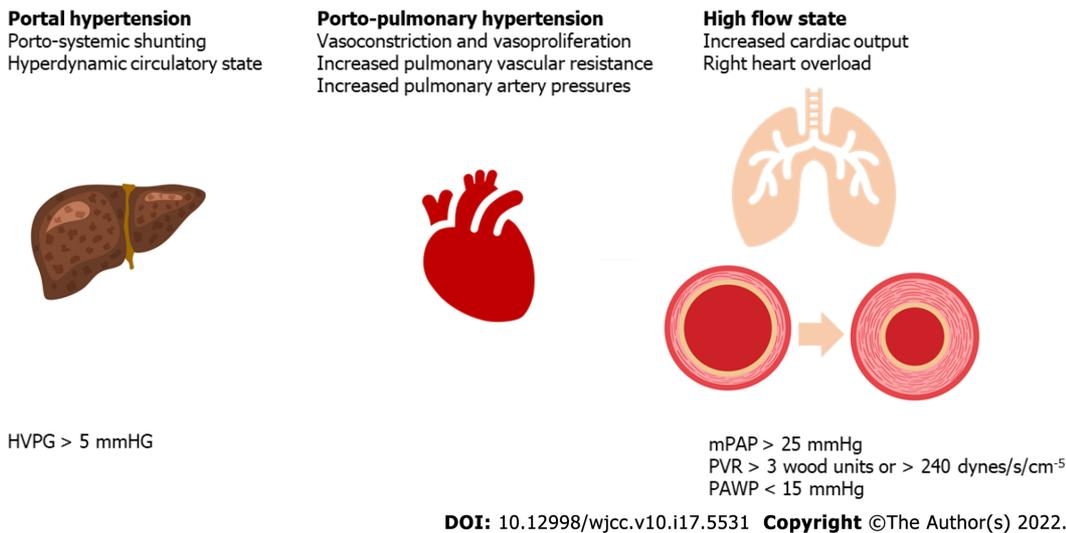

Figure 2 Hemodynamic definition criteria for porto-pulmonary hypertension. HVPg: Hepatic venous pressure gradient; mPAP: Mean pulmonary artery pressure; PVR: Pulmonary vascular resistance; PAWP: Pulmonary artery wedged pressure.

French PoPH registry[22].

The staples of PoPH pharmacological treatment are phosphodiesterase 5-inhibitors (sildenafil), endothelin receptor antagonists (bosentan, ambrisentan, and macitentan), and prostanoids (epoprostenol, treprostinil, and inhaled iloprost). However, most of their therapeutic prowess is extrapolated from studies on PAH, with available data on PoPH barely exceeding a pooled 100 patients for each drug class, mostly comprised of small, non-controlled studies, typically including patients on LT waiting lists[9]. Yet when and how to treat patients with PoPH remains poorly defined and is largely up to the latitude of the LT center in which the patient is followed.

To this point, the PORTICO study is the only randomized controlled trial published on the pharmacological treatment of PoPH[23]. In this multicentric study, 85 patients were enrolled and randomly assigned to receive either macitentan or placebo. Following a 12-week treatment course, patients receiving macitentan had a 35% decline in PVR, a significant reduction in mPAP (-6.4 mmHg *vs* +0.4 mmHg in the placebo arm), and an improved cardiac index. The rate of adverse events was slightly higher in the active arm (84% *vs* 79% in the placebo arm), but event severity was low, with less than 10% of patients requiring treatment interruption. The second consistent batch of data comes from the French Pulmonary Hypertension Registry[22]. While the prospective design was not controlled and treatment selection was deliberate (non-random), the study's strength resides in the long-term follow-up (up to 10 years), a large number of patients included ($n = 637$), and the focus on mortality as a major outcome. Most patients were initially treated with oral monotherapy with phosphodiesterase 5-inhibitors (sildenafil or tadalafil) or endothelin receptor antagonists (bosentan, ambrisentan, or macitentan), while some were on double or, exceptionally ($n = 5$) triple therapy. Regardless of therapeutic regimens, all patients had significant improvements after 4.5 mo in PVR, mPAP, cardiac output, and functional capacity. In most variables, gains were augmented in dual therapy. Overall survival rates at 1, 3, and 5 years were significantly higher for patients who also benefited LT (92% *vs* 84%, 83% *vs* 69%, and 81% *vs* 51%, respectively).

The un/mistreated complication

The evidence appears to be relatively straightforward regarding the efficacy of PAH-specific therapy in PoPH. However, translation to clinical practice seems far from ideal despite proven benefits. Krowka *et al.* have analyzed the PoPH-related data from the REVEAL registry and found that even though patients with PoPH had a worse outcome than PAH etiologies, they were less likely to be on pharmacological therapy. This fact is even more striking given that patients with PoPH were in a worse cardiac functional class and, consequently, had a higher symptom burden[21]. Moreover, a recent prognostic analysis, REVEAL 2.0, designed to redefine the prior risk score, has attributed an additional risk point for patients with PoPH. This marks PoPH as the single most important predictor for high-risk PAH[24]. Another critical aspect is defining the optimal timing for PAH-therapy commencement. Analyzing recently published data from the Spanish REHAP registry, patients with PoPH appear to have a better hemodynamic profile than other patients with PAH, yet have a worse outcome, even when strictly considering PAH-related deaths. Therefore, an educated guess would suggest that the indication for pharmacological treatment commencement should start at a lower PVR or mPAP threshold. Furthermore, data from REHAP further reinforce the significant discrepancy in treatment between POPH and other cases of PAH, as patients with PoPH were both less likely to be treated and more likely

to be on monotherapy rather than combination therapy[25]. A potential explanation might reside in hepatologists' lack of awareness and familiarity with PAH and its corresponding therapeutic options outside large LT centers and a lack of pulmonologist referrals for patients with PHT to provide an adequate, personalized, multidisciplinary approach to care.

HEPATIC HYDROTHORAX - THE HIDDEN LATE DECOMPENSATION

Definition and diagnostic criteria

HH is an uncommon, understudied complication of cirrhosis and portal hypertension, occurring in 5%-15% of patients[26]. It is defined as a transudative pleural effusion, usually larger than 500 mL occurring in a cirrhotic patient in the absence of underlying cardiac, pulmonary, or pleural disease.

Context and a brief history

Morrow first coined the term hepatic hydrothorax in 1958 in an illustrative case report aimed to acknowledge the relationship between the occurrence of a pleural transudate and advanced liver disease[27]. In the subsequent decades, the relatively few papers published in the field have focused on epidemiological data. Yet, some notable attempts to characterize the pathophysiology using radioiodinated albumin and India ink in select cases were published[28]. The exact mechanism through which HH develops is not yet fully known. However, it seems to stem from an imbalance between hydrostatic and osmotic pressures. During inspiration, the negative intrathoracic pressure allows the fluid to pass from the abdomen to the pleural space through minor parietal defects of less than 1 cm, situated in the tendinous part of the diaphragm, more common on the right side[9]. Consequently, 85% of patients develop HH on the right side, while only 2% of cases are bilateral[29].

As opposed to patients with ascites, who can tolerate large volumes of fluid with only mild symptoms, HH can become symptomatic at a buildup of only 500 mL. Clinical manifestations may include cough, shortness of breath, pleuritic chest pain, hypoxemia, and respiratory failure. Most patients have progressive dyspnea and a reduced tolerance for physical effort.

The diagnosis is based on the presence of liver cirrhosis and lack of any primary pleural, cardiac, or pulmonary disease that could account for the buildup of fluid. HH can be complicated by spontaneous bacterial empyema (SBEM), the infection of a preexisting HH that can appear in approximately 15% of patients and should be evaluated through fluid analysis[29]. The work-up includes serum and fluid protein, albumin, lactate dehydrogenase levels, cell count, Gram stain, and culture. Other tests may be required depending on the clinical setting. Pharmacological treatment of HH closely resembles the treatment of ascites. Sodium restriction and diuretics, with a combination of furosemide 40 mg and spironolactone 100 mg daily, are the cornerstones for therapy. If there is a lack of response, the doses may be doubled stepwise every three to five days up to a maximum of 160 mg furosemide and 400 mg spironolactone daily. In uncomplicated HH, the polymorphonuclear cell (PMN) count is low (< 250 cells/mm³). In contrast, in the setting of SBEM, the PMN count is elevated, with a diagnostic cutoff of > 250 cells/mm³ if cultures are positive or > 500 cells/mm³ if cultures are negative. The etiologic agents in most cases are *Escherichia coli*, *Streptococcus*, *Enterococcus*, *Klebsiella*, or *Pseudomonas*, which typically respond well to a 7 d to 10 d course of third-generation cephalosporins.

Treatment strategies - evidence beyond diuretics

Akin to patients with other decompensating events, there is a stepwise approach to treating HH beyond diuretics and salt restriction. However, in contrast to other, more established complications of cirrhosis, the quality of evidence is typically low, consisting of single-center, low-volume, and non-controlled data.

Therapeutic thoracentesis is the next logical step in patients with severe symptoms that diuretics cannot control. However, it appears that the need for repeat thoracentesis is associated with higher rates of acute-on-chronic liver failure and inpatient mortality compared to patients without HH, possibly related to a higher rate of nosocomial infections[30]. Patients who require thoracentesis every two to three weeks should be considered for alternative treatments. They are at increased risk of having adverse events such as pneumothorax, pleural empyema, purulent soft tissue infection of the chest wall, and air embolism. In addition, large-volume thoracentesis may increase microvascular permeability and cause re-expansion pulmonary edema. The complication rates appear to be significantly higher compared to patients with ascites and repeated paracenteses[31].

Chest tubes should not be placed for HH treatment, as this can result in massive protein and electrolyte depletion, infection, renal failure, and bleeding[32-34].

Local therapeutic options for patients who are refractory to the treatments mentioned above include pleurodesis and thoracoscopic surgery for diaphragmatic repair. However, it should be noted that although control of symptoms and resolution of effusion can be achieved in up to 75% of patients, recurrence rates are high, and a significantly increased prevalence of procedure-related morbidity and mortality hinders this procedure's routine application[35-37].

Another therapeutic option is TIPS placement. Several studies have reported a beneficial effect in patients with HH, with an overall response rate of up to 80%, an average 30 d mortality rate of 18%, and a 1-year survival rate of 52% [33,38-43]. However, TIPS should be avoided in patients older than 60 years, as this seems to correlate inversely with survival rates [38]. Of note, most of the data is relatively old and precedes the covered stent era, which drastically improved shunt patency rates. However, considering the data, it appears sensible that HH is a viable indication for TIPS, especially in patients with concurrent decompensating events, such as ascites or a single episode of variceal bleeding.

Liver transplantation is an excellent definitive therapeutic option for cirrhotic patients with HH and end-stage liver disease. The need for thoracenteses decreases post-transplantation, and the presence of preoperative HH does not seem to have a significant negative influence on postoperative outcomes, with similar long-term survival as in other indications for LT [44,45].

Is hepatic hydrothorax an indicator for late decompensation?

Hepatic hydrothorax is more frequent in patients with higher Child-Pugh scores, potentially serving as a marker of decreased liver function (8%, 26%, and 65% in Child-Pugh class A, B, and C, respectively) [46]. HH seems to be more frequent in patients with cirrhosis and ascites with a recurrent need for paracentesis, higher bilirubin, diabetes, and lack of NSBB therapy [47]. While the MELD score doesn't seem to predict the risk of HH more accurately than the Child-Pugh score, one might consider HH a prognostic indicator itself, akin to other decompensation events such as ascites or variceal bleeding. As previously shown in a study by our group, patients with HH have a significantly higher long-term mortality rate when compared to patients without HH. Their underlying liver disease is more advanced, based on markers of liver function, decompensation, and prognostic scores. Yet, even after matching patients for age and liver function, HH appears to be an independent mortality predictor [48]. HH tends to develop later in the disease course and increases mortality up to four times, especially in patients with MELD scores higher than 16 [47,48]. These data are further reinforced by a study that included 3487 patients. Pleural effusion was associated with 30 d, 90 d, 1-year, and 3-year mortalities of 20.1%, 40.2%, 59.1%, and 75.9%, respectively [49]. Considering this, HH might be viewed as an independent risk factor for disease progression. Therefore, it should be taken into account when selecting patients for tertiary care referral or more expensive and less available procedures, such as TIPS or LT, especially in limited-resource settings. Regarding LT, evidence suggests that it can significantly improve survival rates and should be considered whenever possible. Sersté demonstrated a similar time frame of HH resolution and no significant difference in duration of postoperative mechanical ventilation, providing sufficient ground for a similar post LT survival, compared to other indications [45]. Yet, given that patients with HH are typically in a worse shape compared to non-HH patients with otherwise similar characteristics, the question should be raised whether recurrent HH despite optimal therapy could be considered on an individual basis for a non-standard MELD exception [50], similar to HPS and PoPH.

CONCLUSION

All evidence suggests that the pulmonary complications of cirrhosis and portal hypertension are associated with a worse outcome. These conditions might be hiding in the clinical background throughout the ACLD disease course, sometimes requiring an active diagnostic process. Their pathophysiology and therapeutic options often reside outside the interests of most hepatologists, as it appears that the lungs and the liver are separated by a barrier thicker than the diaphragm. Consequently, research and clinical practice barriers should be faced by paying closer attention to these entities in study protocols and day-to-day care, aiming to improve diagnosis, therapy, and, ultimately, patient care.

FOOTNOTES

Author contributions: Craciun R, Mocan T, Nemes A, and Tefas C performed the majority of the writing; Mocan LP and Sparchez M prepared the figures; Craciun R and Nemes A performed data acquisition and writing; Sparchez Z and Procopet B provided the input in writing the paper; Craciun R, Sparchez Z, and Procopet B designed the outline and coordinated the writing of the paper.

Conflict-of-interest statement: The authors declare no conflict of interest regarding the contents of the current manuscript.

Open-Access: This article is an open-access article that was selected by an in-house editor and fully peer-reviewed by external reviewers. It is distributed in accordance with the Creative Commons Attribution NonCommercial (CC BY-NC 4.0) license, which permits others to distribute, remix, adapt, build upon this work non-commercially, and license their derivative works on different terms, provided the original work is properly cited and the use is non-commercial. See: <https://creativecommons.org/licenses/by-nc/4.0/>

Country/Territory of origin: Romania

ORCID number: Rares Craciun [0000-0002-5872-8630](https://orcid.org/0000-0002-5872-8630); Tudor Mocan [0000-0001-7785-6403](https://orcid.org/0000-0001-7785-6403); Bogdan Procopet [0000-0001-8118-1760](https://orcid.org/0000-0001-8118-1760); Andrada Nemes [0000-0002-0600-6097](https://orcid.org/0000-0002-0600-6097); Cristian Tefas [0000-0002-8263-7923](https://orcid.org/0000-0002-8263-7923); Mihaela Sparchez [0000-0001-8620-9160](https://orcid.org/0000-0001-8620-9160); Lavinia-Patricia Mocan [0000-0003-4957-4390](https://orcid.org/0000-0003-4957-4390); Zeno Sparchez [0000-0002-3813-1677](https://orcid.org/0000-0002-3813-1677).

S-Editor: Wang LL

L-Editor: A

P-Editor: Wang LL

REFERENCES

- 1 **Amico GD**, Morabito A, Amico MD, Pasta L. New concepts on the clinical course and stratification of compensated and decompensated cirrhosis. *Hepatol Int* 2018; **12**: 34-43 [PMID: [28681347](https://pubmed.ncbi.nlm.nih.gov/28681347/) DOI: [10.1007/s12072-017-9808-z](https://doi.org/10.1007/s12072-017-9808-z)]
- 2 **Fluckinger M**. Vorkommen von trommelschlagelformigen finger- endphalangen ohne chronische veriinderungen an den lungen oder am herzen. *Wiener Medizinische Wochenschrift* 1884; **49**: 1457-1458
- 3 **Kennedy TC**, Knudson RJ. Exercise-aggravated hypoxemia and orthodeoxia in cirrhosis. *Chest* 1977; **72**: 305-309 [PMID: [891282](https://pubmed.ncbi.nlm.nih.gov/891282/) DOI: [10.1378/chest.72.3.305](https://doi.org/10.1378/chest.72.3.305)]
- 4 **Krowka MJ**, Porayko MK, Plevak DJ, Pappas SC, Steers JL, Krom RA, Wiesner RH. Hepatopulmonary syndrome with progressive hypoxemia as an indication for liver transplantation: case reports and literature review. *Mayo Clin Proc* 1997; **72**: 44-53 [PMID: [9005286](https://pubmed.ncbi.nlm.nih.gov/9005286/) DOI: [10.4065/72.1.44](https://doi.org/10.4065/72.1.44)]
- 5 **Fallon MB**, Mulligan DC, Gish RG, Krowka MJ. Model for end-stage liver disease (MELD) exception for hepatopulmonary syndrome. *Liver Transpl* 2006; **12**: S105-S107 [PMID: [17123282](https://pubmed.ncbi.nlm.nih.gov/17123282/) DOI: [10.1002/Lt.20971](https://doi.org/10.1002/Lt.20971)]
- 6 **Goldberg DS**, Krok K, Batra S, Trotter JF, Kawut SM, Fallon MB. Impact of the hepatopulmonary syndrome MELD exception policy on outcomes of patients after liver transplantation: an analysis of the UNOS database. *Gastroenterology* 2014; **146**: 1256-65.e1 [PMID: [24412528](https://pubmed.ncbi.nlm.nih.gov/24412528/) DOI: [10.1053/j.gastro.2014.01.005](https://doi.org/10.1053/j.gastro.2014.01.005)]
- 7 **Raevens S**, Rogiers X, Geerts A, Verhelst X, Samuel U, van Rosmalen M, Berlakovich G, Delwaide J, Detry O, Lehner F, Mittler J, Nadalin S, Nevens F, Pirenne J, Saner F, Schneeberger S, Stippel D, Turk JM, Zoltan M, Troisi RI, Van Vlierberghe H, Colle I. Outcome of liver transplantation for hepatopulmonary syndrome: a Eurotransplant experience. *Eur Respir J* 2019; **53** [PMID: [30487203](https://pubmed.ncbi.nlm.nih.gov/30487203/) DOI: [10.1183/13993003.01096-2018](https://doi.org/10.1183/13993003.01096-2018)]
- 8 **Krowka MJ**, Fallon MB, Kawut SM, Fuhrmann V, Heimbach JK, Ramsay MAE, Sitbon O, Sokol RJ. International liver transplant society practice guidelines: Diagnosis and management of hepatopulmonary syndrome and portopulmonary hypertension. *Transplantation* 2016; **100**: 1440-1452 [PMID: [27326810](https://pubmed.ncbi.nlm.nih.gov/27326810/) DOI: [10.1097/tp.0000000000001229](https://doi.org/10.1097/tp.0000000000001229)]
- 9 **Cartin-Ceba R**, Krowka MJ. Pulmonary Complications of Portal Hypertension. *Clin Liver Dis* 2019; **23**: 683-711 [PMID: [31563218](https://pubmed.ncbi.nlm.nih.gov/31563218/) DOI: [10.1016/j.cld.2019.06.003](https://doi.org/10.1016/j.cld.2019.06.003)]
- 10 **Riegler JL**, Lang KA, Johnson SP, Westerman JH. Transjugular intrahepatic portosystemic shunt improves oxygenation in hepatopulmonary syndrome. *Gastroenterology* 1995; **109**: 978-983 [PMID: [7657128](https://pubmed.ncbi.nlm.nih.gov/7657128/) DOI: [10.1016/0016-5085\(95\)90409-3](https://doi.org/10.1016/0016-5085(95)90409-3)]
- 11 **Corley DA**, Scharshmidt B, Bass N, Sonnenberg K, Gold W, Riegler JL, Lang KA. Lack of efficacy of TIPS for hepatopulmonary syndrome. *Gastroenterology* 1997; **113**: 728-30 [PMID: [9247498](https://pubmed.ncbi.nlm.nih.gov/9247498/) DOI: [10.1053/gast.1997.v113.agast971130728](https://doi.org/10.1053/gast.1997.v113.agast971130728)]
- 12 **Rodríguez-Roisin R**, Krowka MJ. Hepatopulmonary syndrome--a liver-induced lung vascular disorder. *N Engl J Med* 2008; **358**: 2378-2387 [PMID: [18509123](https://pubmed.ncbi.nlm.nih.gov/18509123/) DOI: [10.1056/NEJMra0707185](https://doi.org/10.1056/NEJMra0707185)]
- 13 **Fallon MB**, Krowka MJ, Brown RS, Trotter JF, Zacks S, Roberts KE, Shah VH, Kaplowitz N, Forman L, Wille K, Kawut SM; Pulmonary Vascular Complications of Liver Disease Study Group. Impact of hepatopulmonary syndrome on quality of life and survival in liver transplant candidates. *Gastroenterology* 2008; **135**: 1168-1175 [PMID: [18644373](https://pubmed.ncbi.nlm.nih.gov/18644373/) DOI: [10.1053/j.gastro.2008.06.038](https://doi.org/10.1053/j.gastro.2008.06.038)]
- 14 **Bommenna S**, Gerkin RD, Agarwal S, Raevens S, Glassberg MK, Fallon MB. Diagnosis of Hepatopulmonary Syndrome in a Large Integrated Health System. *Clin Gastroenterol Hepatol* 2021; **19**: 2370-8 [PMID: [33007510](https://pubmed.ncbi.nlm.nih.gov/33007510/) DOI: [10.1016/j.cgh.2020.09.050](https://doi.org/10.1016/j.cgh.2020.09.050)]
- 15 **Forde KA**, Fallon MB, Krowka MJ, Sprys M, Goldberg DS, Krok KL, Patel M, Lin G, Oh JK, Mottram CD, Scanlon PD, Kawut SM. Pulse Oximetry is Insensitive for Detection of Hepatopulmonary Syndrome in Patients evaluated for Liver Transplantation. *Hepatology* 2019; **69**: 270-81 [PMID: [30070715](https://pubmed.ncbi.nlm.nih.gov/30070715/) DOI: [10.1002/hep.30139](https://doi.org/10.1002/hep.30139)]
- 16 **Raevens S**, Colle I, Reyntjens K, Geerts A, Berrevoet F, Rogiers X, Troisi RI, Van Vlierberghe H, De Pauw M. Echocardiography for the detection of portopulmonary hypertension in liver transplant candidates: an analysis of cutoff values. *Liver Transpl* 2013; **19**: 602-610 [PMID: [23584902](https://pubmed.ncbi.nlm.nih.gov/23584902/) DOI: [10.1002/Lt.23649](https://doi.org/10.1002/Lt.23649)]
- 17 **Krowka MJ**. Hepatopulmonary Syndrome and Portopulmonary Hypertension: The Pulmonary Vascular Enigmas of Liver Disease. *Clin Liver Dis (Hoboken)* 2020; **15**: S13-S24 [PMID: [32140210](https://pubmed.ncbi.nlm.nih.gov/32140210/) DOI: [10.1002/cld.846](https://doi.org/10.1002/cld.846)]
- 18 **Hadengue A**, Benhayoun MK, Lebec D, Benhamou JP. Pulmonary hypertension complicating portal hypertension: prevalence and relation to splanchnic hemodynamics. *Gastroenterology* 1991; **100**: 520-528 [PMID: [1985048](https://pubmed.ncbi.nlm.nih.gov/1985048/) DOI: [10.1016/0016-5085\(91\)90225-a](https://doi.org/10.1016/0016-5085(91)90225-a)]
- 19 **Ramsay MAE**, Simpson BR, Nguyen AT, Ramsay KJ, East C, Klintmalm GB. Severe pulmonary hypertension in liver transplant candidates. *Liver Transplant Surg* 1997; **3**: 494-500 [PMID: [9346791](https://pubmed.ncbi.nlm.nih.gov/9346791/) DOI: [10.1002/Lt.500030503](https://doi.org/10.1002/Lt.500030503)]
- 20 **Swanson KL**, Wiesner RH, Krowka MJ. Natural history of hepatopulmonary syndrome: Impact of liver transplantation. *Hepatology* 2005; **41**: 1122-1129 [PMID: [15828054](https://pubmed.ncbi.nlm.nih.gov/15828054/) DOI: [10.1002/hep.20658](https://doi.org/10.1002/hep.20658)]
- 21 **Krowka MJ**, Miller DP, Barst RJ, Taichman D, Dweik RA, Badesch DB, McGoon MD. Portopulmonary hypertension: a

- report from the US-based REVEAL Registry. *Chest* 2012; **141**: 906-915 [PMID: 21778257 DOI: 10.1378/chest.11-0160]
- 22 **Savale L**, Guimas M, Ebstein N, Fertin M, Jevnikar M, Renard S, Horeau-Langlard D, Tromeur C, Chabanne C, Prevot G, Chaouat A, Mocerri P, Artaud-Macari É, Degano B, Tresorier R, Boissin C, Bouvaist H, Simon AC, Riou M, Favrolt N, Palat S, Bourlier D, Magro P, Cottin V, Bergot E, Lamblin N, Jais X, Coilly A, Durand F, Francoz C, Conti F, Hervé P, Simonneau G, Montani D, Duclos-Vallée JC, Samuel D, Humbert M, De Groote P, Sitbon O. Portopulmonary hypertension in the current era of pulmonary hypertension management. *J Hepatol* 2020; **73**: 130-139 [PMID: 32145258 DOI: 10.1016/j.jhep.2020.02.021]
 - 23 **Sitbon O**, Bosch J, Cottreel E, Csonka D, de Groote P, Hoepfer MM, Kim NH, Martin N, Savale L, Krowka M. Macitentan for the treatment of portopulmonary hypertension (PORTICO): a multicentre, randomised, double-blind, placebo-controlled, phase 4 trial. *Lancet Respir Med* 2019; **7**: 594-604 [PMID: 31178422 DOI: 10.1016/S2213-2600(19)30091-8]
 - 24 **Benza RL**, Gomberg-Maitland M, Elliott CG, Farber HW, Foreman AJ, Frost AE, McGoon MD, Pasta DJ, Selej M, Burger CD, Frantz RP. Predicting Survival in Patients With Pulmonary Arterial Hypertension: The REVEAL Risk Score Calculator 2.0 and Comparison With ESC/ERS-Based Risk Assessment Strategies. *Chest* 2019; **156**: 323-337 [PMID: 30772387 DOI: 10.1016/j.chest.2019.02.004]
 - 25 **Lazaro Salvador M**, Quezada Loaiza CA, Rodríguez Padial L, Barberá JA, López-Meseguer M, López-Reyes R, Sala-Llinas E, Alcolea S, Blanco I, Escribano-Subías P; REHAP Investigators. Portopulmonary hypertension: prognosis and management in the current treatment era - results from the REHAP registry. *Intern Med J* 2021; **51**: 355-365 [PMID: 31943676 DOI: 10.1111/imj.14751]
 - 26 **Banini BA**, Alwatari Y, Stovall M, Oden N, Gershman E, Shah RD, Strife BJ, Shojae S, Sterling RK. Multidisciplinary Management of Hepatic Hydrothorax in 2020: An Evidence-Based Review and Guidance. *Hepatology* 2020; **72**: 1851-1863 [PMID: 32585037 DOI: 10.1002/hep.31434]
 - 27 **Morrow CS**, Kantor M, Armen RN. Hepatic hydrothorax. *Ann Intern Med* 1958; **49**: 193-203 [PMID: 13545745 DOI: 10.7326/0003-4819-49-1-193]
 - 28 **Johnston RF**, Loo RV. Hepatic Hydrothorax: Studies to determine the source of the fluid and report on thirteen cases. *Ann Intern Med* 1964; **61**: 385-401 [PMID: 14218925 DOI: 10.7326/0003-4819-61-3-385]
 - 29 **Lv Y**, Han G, Fan D. Hepatic Hydrothorax. *Ann Hepatol* 2018; **17**: 33-46 [PMID: 29311408 DOI: 10.5604/01.3001.0010.7533]
 - 30 **O'Leary JG**, Rajender Reddy K, Tandon P, Biggins SW, Wong F, Kamath PS, Garcia-Tsao G, Maliakkal B, Lai JC, Fallon M, Vargas HE, Thuluvath P, Subramanian R, Thacker LR, Bajaj JS. Increased Risk of ACLF and Inpatient Mortality in Hospitalized Patients with Cirrhosis and Hepatic Hydrothorax. *Dig Dis Sci* 2021; **66**: 3612-3618 [PMID: 33185787 DOI: 10.1007/s10620-020-06677-6]
 - 31 **Garbuzenko DV**, Arefyev NO. Hepatic hydrothorax: An update and review of the literature. *World J Hepatol* 2017; **9**: 1197-1204 [PMID: 29152039 DOI: 10.4254/wjh.v9.i31.1197]
 - 32 **Gurung P**, Goldblatt M, Huggins JT, Doelken P, Nietert PJ, Sahn SA. Pleural fluid analysis and radiographic, sonographic, and echocardiographic characteristics of hepatic hydrothorax. *Chest* 2011; **140**: 448-453 [PMID: 21273292 DOI: 10.1378/chest.10-2134]
 - 33 **Singh A**, Bajwa A, Shujaat A. Evidence-based review of the management of hepatic hydrothorax. *Respiration* 2013; **86**: 155-173 [PMID: 23571767 DOI: 10.1159/000346996]
 - 34 **Covington MF**, Choudhary G, Avery RJ, Kuo PH. Pitfalls in the Performance and Interpretation of Scintigraphic Imaging for Pleuroperitoneal Shunt. *Clin Nucl Med* 2016; **41**: 858-861 [PMID: 27488430 DOI: 10.1097/RLU.0000000000001326]
 - 35 **Helmy N**, Akl Y, Kaddah S, El Hafiz HA, El Makhzangy H. A case series: Egyptian experience in using chemical pleurodesis as an alternative management in refractory hepatic hydrothorax. *Arch Med Sci* 2010; **6**: 336-42 [PMID: 2231768 DOI: 10.5114/aoms.2010.14252]
 - 36 **Ferrante D**, Arguedas MR, Cerfolio RJ, Collins BG, van Leeuwen DJ. Video-assisted thoracoscopic surgery with talc pleurodesis in the management of symptomatic hepatic hydrothorax. *Am J Gastroenterol* 2002; **97**: 3172-3175 [PMID: 12492206 DOI: 10.1111/j.1572-0241.2002.07126.x]
 - 37 **Lee WJ**, Kim HJ, Park JH, Park D II, Cho YK, Sohn C II, Jeon WK, Kim BI. Chemical pleurodesis for the management of refractory hepatic hydrothorax in patients with decompensated liver cirrhosis. *Korean J Hepatol* 2011; **17**: 292-298 [DOI: 10.3350/kjhep.2011.17.4.292]
 - 38 **Siegerstetter V**, Deibert P, Ochs A, Olschewski M, Blum HE, Ro M. Treatment of refractory hepatic hydrothorax with transjugular intrahepatic portosystemic shunt: long-term results in 40 patients. *Eur J Gastroenterol Hepatol* 2001; **13**: 529-34 [PMID: 11396532 DOI: 10.1097/00042737-200105000-00011]
 - 39 **Gordon FD**, Anastopoulos HT, Crenshaw W, Gilchrist B, McEniff N, Falchuk KR, LoCicero J 3rd, Lewis WD, Jenkins RL, Trey C. The successful treatment of symptomatic, refractory hepatic hydrothorax with transjugular intrahepatic portosystemic shunt. *Hepatology* 1997; **25**: 1366-1369 [PMID: 9185754 DOI: 10.1002/hep.510250611]
 - 40 **Jeffries MA**, Kazanjian S, Wilson M, Punch J, Fontana RJ. Transjugular intrahepatic portosystemic shunts and liver transplantation in patients with refractory hepatic hydrothorax. *Liver Transpl Surg* 1998; **4**: 416-423 [PMID: 9724480 DOI: 10.1002/Lt.500040506]
 - 41 **Chalasanani N**, Clark WS, Martin LG, Kamean J, Khan MA, Patel NH, Boyer TD. Determinants of mortality in patients with advanced cirrhosis after transjugular intrahepatic portosystemic shunting. *Gastroenterology* 2000; **118**: 138-144 [PMID: 10611162 DOI: 10.1016/S0016-5085(00)70422-7]
 - 42 **Dhanasekaran R**, West JK, Gonzales PC, Subramanian R, Parekh S, Spivey JR, Martin LG, Kim HS. Transjugular intrahepatic portosystemic shunt for symptomatic refractory hepatic hydrothorax in patients with cirrhosis. *Am J Gastroenterol* 2010; **105**: 635-641 [PMID: 19904245 DOI: 10.1038/ajg.2009.634]
 - 43 **Brooke Spencer E**, Cohen DT, Darcy MD. Safety and efficacy of transjugular intrahepatic portosystemic shunt creation for the treatment of hepatic hydrothorax. *J Vasc Interv Radiol* 2002; **13**: 385-90 [PMID: 11932369 DOI: 10.1016/S1051-0443(07)61741-2]
 - 44 **Xiol X**, Tremosa G, Castellote J, Gornals J, Lama C, Lopez C, Figueras J. Liver transplantation in patients with hepatic hydrothorax. *Transpl Int* 2005; **18**: 672-675 [PMID: 15910292 DOI: 10.1111/j.1432-2277.2005.00116.x]

- 45 **Sersté T**, Moreno C, Francoz C, Razek WA, Paugham C, Belghitti J, Valla D, Moreau R, Durand F. The impact of preoperative hepatic hydrothorax on the outcome of adult liver transplantation. *Eur J Gastroenterol Hepatol* 2010; **22**: 207-212 [PMID: 19779352 DOI: 10.1097/MEG.0b013e3283311140]
- 46 **Abbasi A**, Bhutto AR, Alam MT, Aurangzaib M, Masroor M. Frequency of Hepatic Hydrothorax and its Association with Child Pugh Class in Liver Cirrhosis Patients. *J Coll Physicians Surg* 2016; **26**: 566-569 [PMID: 27504545 DOI: 10.37575/b/med/0038]
- 47 **Deleuran T**, Watson H, Vilstrup H, Jepsen P. Risk Factors for Hepatic Hydrothorax in Cirrhosis Patients with Ascites - A Clinical Cohort Study. *Dig Dis Sci* 2021 [PMID: 34191185 DOI: 10.1007/s10620-021-07134-8]
- 48 **Matei D**, Craciun R, Crisan D, Procopet B, Mocan T, Pasca S, Zaharie R, Popovici B, Sparchez Z. Hepatic Hydrothorax- An Independent Decompensating Event Associated with Long-Term Mortality in Patients with Cirrhosis. *J Clin Med* 2021; **10** [PMID: 34441984 DOI: 10.3390/jcm10163688]
- 49 **Hung TH**, Tseng CW, Tsai CC, Tseng KC, Hsieh YH. The long-term outcomes of cirrhotic patients with pleural effusion. *Saudi J Gastroenterol* 2018; **24**: 46-51 [PMID: 29451184 DOI: 10.4103/sjg.SJG_336_17]
- 50 **Raevens S**, Boret M, De Pauw M, Fallon MB, Van Vlierberghe H. Pulmonary Abnormalities in Liver Disease: Relevance to Transplantation and Outcome. *Hepatology* 2021; **74**: 1674-1686 [PMID: 33636019 DOI: 10.1002/hep.31770]



Published by **Baishideng Publishing Group Inc**
7041 Koll Center Parkway, Suite 160, Pleasanton, CA 94566, USA
Telephone: +1-925-3991568
E-mail: bpgoffice@wjgnet.com
Help Desk: <https://www.f6publishing.com/helpdesk>
<https://www.wjgnet.com>

