World Journal of *Clinical Cases*

World J Clin Cases 2022 August 26; 10(24): 8432-8807





Published by Baishideng Publishing Group Inc

W J C C World Journal of Clinical Cases

Contents

Thrice Monthly Volume 10 Number 24 August 26, 2022

EDITORIAL

8432 Evolution of World Journal of Clinical Cases over the past 5 years

Muthu S

OPINION REVIEW

8436 NF-KB: A novel therapeutic pathway for gastroesophageal reflux disease?

Zhang ML, Ran LQ, Wu MJ, Jia QC, Qin ZM, Peng YG

MINIREVIEWS

8443 Obligate aerobic, gram-positive, weak acid-fast, nonmotile bacilli, Tsukamurella tyrosinosolvens: Minireview of a rare opportunistic pathogen

Usuda D, Tanaka R, Suzuki M, Shimozawa S, Takano H, Hotchi Y, Tokunaga S, Osugi I, Katou R, Ito S, Mishima K, Kondo A, Mizuno K, Takami H, Komatsu T, Oba J, Nomura T, Sugita M

8450 Diffusion tensor imaging pipeline measures of cerebral white matter integrity: An overview of recent advances and prospects

Safri AA, Nassir CMNCM, Iman IN, Mohd Taib NH, Achuthan A, Mustapha M

- 8463 Graft choices for anterolateral ligament knee reconstruction surgery: Current concepts Chalidis B, Pitsilos C, Kitridis D, Givissis P
- 8474 Overview of the anterolateral complex of the knee

Garcia-Mansilla I, Zicaro JP, Martinez EF, Astoul J, Yacuzzi C, Costa-Paz M

8482 Complication of lengthening and the role of post-operative care, physical and psychological rehabilitation among fibula hemimelia

Salimi M, Sarallah R, Javanshir S, Mirghaderi SP, Salimi A, Khanzadeh S

ORIGINAL ARTICLE

Clinical and Translational Research

8490 Pyroptosis-related genes play a significant role in the prognosis of gastric cancer Guan SH, Wang XY, Shang P, Du QC, Li MZ, Xing X, Yan B

Retrospective Study

8506 Effects of propofol combined with lidocaine on hemodynamics, serum adrenocorticotropic hormone, interleukin-6, and cortisol in children

Shi S, Gan L, Jin CN, Liu RF

8514 Correlation analysis of national elite Chinese male table tennis players' shoulder proprioception and muscle strength

Shang XD, Zhang EM, Chen ZL, Zhang L, Qian JH



Ι

Contor	World Journal of Clinical Cases	
Contents Thrice Monthly Volume 10 Number 24 Augu		
8525	Clinical value of contrast-enhanced ultrasound in early diagnosis of small hepatocellular carcinoma (≤ 2 cm)	
	Mei Q, Yu M, Chen Q	
8535	Identification of predictive factors for post-transarterial chemoembolization liver failure in hepatocellular carcinoma patients: A retrospective study	
	Yuan M, Chen TY, Chen XR, Lu YF, Shi J, Zhang WS, Ye C, Tang BZ, Yang ZG	
8547	Clinical significance of half-hepatic blood flow occlusion technology in patients with hepatocellular carcinoma with cirrhosis	
	Liu D, Fang JM, Chen XQ	
8556	Which octogenarian patients are at higher risk after cholecystectomy for symptomatic gallstone disease? A single center cohort study	
	D'Acapito F, Solaini L, Di Pietrantonio D, Tauceri F, Mirarchi MT, Antelmi E, Flamini F, Amato A, Framarini M, Ercolani G	
	Clinical Trials Study	
8568	Computed tomography combined with gastroscopy for assessment of pancreatic segmental portal hypertension	
	Wang YL, Zhang HW, Lin F	
	Observational Study	
8578	Psychological needs of parents of children with complicated congenital heart disease after admitting to pediatric intensive care unit: A questionnaire study	
	Zhu JH, Jin CD, Tang XM	
	Prospective Study	
8587	Quantitative differentiation of malignant and benign thyroid nodules with multi-parameter diffusion- weighted imaging	
	Zhu X, Wang J, Wang YC, Zhu ZF, Tang J, Wen XW, Fang Y, Han J	
	Randomized Controlled Trial	
8599	Application of unified protocol as a transdiagnostic treatment for emotional disorders during COVID-19: An internet-delivered randomized controlled trial	
	Yan K, Yusufi MH, Nazari N	
8615	High-flow nasal cannula oxygen therapy during anesthesia recovery for older orthopedic surgery patients: A prospective randomized controlled trial	
	Li XN, Zhou CC, Lin ZQ, Jia B, Li XY, Zhao GF, Ye F	
	SYSTEMATIC REVIEWS	
8625	Assessment tools for differential diagnosis of neglect: Focusing on egocentric neglect and allocentric neglect	

Lee SH, Lim BC, Jeong CY, Kim JH, Jang WH



Contents

Thrice Monthly Volume 10 Number 24 August 26, 2022

CASE REPORT

8634	Exome analysis for Cronkhite-Canada syndrome: A case report
	Li ZD, Rong L, He YJ, Ji YZ, Li X, Song FZ, Li XA
8641	Discrepancy between non-invasive prenatal testing result and fetal karyotype caused by rare confined
	placental mosaicism: A case report
	Li Z, Lai GR
8648	Paroxysmal speech disorder as the initial symptom in a young adult with anti-N-methyl-D-aspartate receptor encephalitis: A case report
	Hu CC, Pan XL, Zhang MX, Chen HF
8656	Anesthetics management of a renal angiomyolipoma using pulse pressure variation and non-invasive cardiac output monitoring: A case report
	Jeon WJ, Shin WJ, Yoon YJ, Park CW, Shim JH, Cho SY
0.(()	
8662	Traumatic giant cell tumor of rib: A case report
	Chen YS, Kao HW, Huang HY, Huang TW
8667	Analysis of two naval pilots' ejection injuries: Two case reports
	Zeng J, Liu XP, Yi JC, Lu X, Liu DD, Jiang YQ, Liu YB, Tian JQ
0.470	
8673	Beware of the DeBakey type I aortic dissection hidden by ischemic stroke: Two case reports
	Chen SQ, Luo WL, Liu W, Wang LZ
8679	Unilateral lichen planus with Blaschko line distribution: A case report
	Dong S, Zhu WJ, Xu M, Zhao XQ, Mou Y
9797	Clinical (actives and any energy of its hands anothilis with high (atalities Course and any energy)
8686	Clinical features and progress of ischemic gastritis with high fatalities: Seven case reports
	Shionoya K, Sasaki A, Moriya H, Kimura K, Nishino T, Kubota J, Sumida C, Tasaki J, Ichita C, Makazu M, Masuda S, Koizumi K, Kawachi J, Tsukiyama T, Kako M
8695	Retinoblastoma in an older child with secondary glaucoma as the first clinical presenting symptom: A case
	report
	Zhang Y, Tang L
8703	Recurrent herpes zoster in a rheumatoid arthritis patient treated with tofacitinib: A case report and review of the literature
	Lin QX, Meng HJ, Pang YY, Qu Y
8709	Intra-abdominal ectopic bronchogenic cyst with a mucinous neoplasm harboring a <i>GNAS</i> mutation: A case report
	Murakami T, Shimizu H, Yamazaki K, Nojima H, Usui A, Kosugi C, Shuto K, Obi S, Sato T, Yamazaki M, Koda K
8718	Effects of intravascular photobiomodulation on motor deficits and brain perfusion images in intractable myasthenia gravis: A case report
	Lan CH, Wu YC, Chiang CC, Chang ST



World Journal of Clinical Cases		
Contents Thrice Monthly Volume 10 Number 24 August 26,		
8728	Spontaneous acute epidural hematoma secondary to skull and dural metastasis of hepatocellular carcinoma: A case report	
	Lv GZ, Li GC, Tang WT, Zhou D, Yang Y	
8735	Malignant melanotic nerve sheath tumors in the spinal canal of psammomatous and non-psammomatous type: Two case reports	
	Yeom JA, Song YS, Lee IS, Han IH, Choi KU	
8742	When should endovascular gastrointestinal anastomosis transection Glissonean pedicle not be used in hepatectomy? A case report	
	Zhao J, Dang YL	
8749	VARS2 gene mutation leading to overall developmental delay in a child with epilepsy: A case report	
	Wu XH, Lin SZ, Zhou YQ, Wang WQ, Li JY, Chen QD	
8755	Junctional bradycardia in a patient with COVID-19: A case report	
	Aedh AI	
8761	Application of 3 dimension-printed injection-molded polyether ether ketone lunate prosthesis in the treatment of stage III Kienböck's disease: A case report	
	Yuan CS, Tang Y, Xie HQ, Liang TT, Li HT, Tang KL	
8768	High scored thyroid storm after stomach cancer perforation: A case report	
	Baik SM, Pae Y, Lee JM	
8775	Cholecystitis-an uncommon complication following thoracic duct embolization for chylothorax: A case report	
	Dung LV, Hien MM, Tra My TT, Luu DT, Linh LT, Duc NM	
8782	Endometrial squamous cell carcinoma originating from the cervix: A case report	
	Shu XY, Dai Z, Zhang S, Yang HX, Bi H	
8788	Type 2 autoimmune pancreatitis associated with severe ulcerative colitis: Three case reports	
	Ghali M, Bensted K, Williams DB, Ghaly S	
8797	Diffuse uterine leiomyomatosis: A case report and review of literature	
	Ren HM, Wang QZ, Wang JN, Hong GJ, Zhou S, Zhu JY, Li SJ	
	LETTER TO THE EDITOR	

Comment on "Posterior reversible encephalopathy syndrome in a patient with metastatic breast cancer: A case report" 8805

Kunić S, Ibrahimagić OĆ, Kojić B, Džananović D



Contents

Thrice Monthly Volume 10 Number 24 August 26, 2022

ABOUT COVER

Editorial Board Member of World Journal of Clinical Cases, Ahmed Mohamed Ahmed Al-Emam, PhD, Associate Professor, Department of Pathology, King Khalid University, Abha 62521, Saudi Arabia. amalemam@kku.edu.sa

AIMS AND SCOPE

The primary aim of World Journal of Clinical Cases (WJCC, World J Clin Cases) is to provide scholars and readers from various fields of clinical medicine with a platform to publish high-quality clinical research articles and communicate their research findings online.

WJCC mainly publishes articles reporting research results and findings obtained in the field of clinical medicine and covering a wide range of topics, including case control studies, retrospective cohort studies, retrospective studies, clinical trials studies, observational studies, prospective studies, randomized controlled trials, randomized clinical trials, systematic reviews, meta-analysis, and case reports.

INDEXING/ABSTRACTING

The WJCC is now abstracted and indexed in Science Citation Index Expanded (SCIE, also known as SciSearch®), Journal Citation Reports/Science Edition, Current Contents®/Clinical Medicine, PubMed, PubMed Central, Scopus, Reference Citation Analysis, China National Knowledge Infrastructure, China Science and Technology Journal Database, and Superstar Journals Database. The 2022 Edition of Journal Citation Reports® cites the 2021 impact factor (IF) for WJCC as 1.534; IF without journal self cites: 1.491; 5-year IF: 1.599; Journal Citation Indicator: 0.28; Ranking: 135 among 172 journals in medicine, general and internal; and Quartile category: Q4. The WJCC's CiteScore for 2021 is 1.2 and Scopus CiteScore rank 2021: General Medicine is 443/826.

RESPONSIBLE EDITORS FOR THIS ISSUE

Production Editor: Ying-Yi Yuan; Production Department Director: Xu Guo; Editorial Office Director: Jin-Lei Wang.

NAME OF JOURNAL World Journal of Clinical Cases	INSTRUCTIONS TO AUTHORS https://www.wjgnet.com/bpg/gerinfo/204
ISSN	GUIDELINES FOR ETHICS DOCUMENTS
ISSN 2307-8960 (online)	https://www.wjgnet.com/bpg/GerInfo/287
LAUNCH DATE	GUIDELINES FOR NON-NATIVE SPEAKERS OF ENGLISH
April 16, 2013	https://www.wjgnet.com/bpg/gerinfo/240
FREQUENCY	PUBLICATION ETHICS
Thrice Monthly	https://www.wjgnet.com/bpg/GerInfo/288
EDITORS-IN-CHIEF	PUBLICATION MISCONDUCT
Bao-Gan Peng, Jerzy Tadeusz Chudek, George Kontogeorgos, Maurizio Serati, Ja Hyeon Ku	https://www.wjgnet.com/bpg/gerinfo/208
EDITORIAL BOARD MEMBERS	ARTICLE PROCESSING CHARGE
https://www.wjgnet.com/2307-8960/editorialboard.htm	https://www.wjgnet.com/bpg/gerinfo/242
PUBLICATION DATE	STEPS FOR SUBMITTING MANUSCRIPTS
August 26, 2022	https://www.wjgnet.com/bpg/GerInfo/239
COPYRIGHT	ONLINE SUBMISSION
© 2022 Baishideng Publishing Group Inc	https://www.f6publishing.com

© 2022 Baishideng Publishing Group Inc. All rights reserved. 7041 Koll Center Parkway, Suite 160, Pleasanton, CA 94566, USA E-mail: bpgoffice@wjgnet.com https://www.wjgnet.com



W J C C World Journal of Clinical Cases

Submit a Manuscript: https://www.f6publishing.com

World J Clin Cases 2022 August 26; 10(24): 8436-8442

DOI: 10.12998/wjcc.v10.i24.8436

ISSN 2307-8960 (online)

OPINION REVIEW

NF-kB: A novel therapeutic pathway for gastroesophageal reflux disease?

Mao-Lin Zhang, Long-Qing Ran, Meng-Jun Wu, Qin-Chen Jia, Zhi-Ming Qin, Yong G Peng

Specialty type: Gastroenterology and hepatology

Provenance and peer review: Unsolicited article; Externally peer reviewed.

Peer-review model: Single blind

Peer-review report's scientific quality classification

Grade A (Excellent): 0 Grade B (Very good): 0 Grade C (Good): C, C Grade D (Fair): 0 Grade E (Poor): 0

P-Reviewer: Buchaim RL, Brazil; Sumi K, Japan

Received: April 1, 2022 Peer-review started: April 1, 2022 First decision: June 7, 2022 Revised: June 16, 2022 Accepted: July 16, 2022 Article in press: July 16, 2022 Published online: August 26, 2022



Mao-Lin Zhang, Zhi-Ming Qin, Department of Thoracic and Cardiovascular Surgery, The First Affiliated Hospital of Chongqing Medical University, Chongqing 400042, China

Long-Qing Ran, Meng-Jun Wu, Department of Anesthesia, Chengdu Women's and Children's Central Hospital, School of Medicine, University of Electronic Science and Technology of China, Chengdu 610019, China

Qin-Chen Jia, Thoracic and Cardiovascular Surgery, The First Affiliated Hospital of Chongqing Medical University, Chongqing 400042, China

Yong G Peng, Department of Anesthesiology, University of Florida College of Medicine, Gainesville, FL 32610, United States

Corresponding author: Zhi-Ming Qin, MS, Assistant Professor, Department of Thoracic and Cardiovascular Surgery, The First Affiliated Hospital of Chongqing Medical University, No. 1 Youyi Road, Yuzhong District, Chongqing, China, Chongqing 400042, China. Qzm201596@163.com

Abstract

Although gastroesophageal reflux disease (GERD), a common chronic disease in clinical practice, has been widely studied, its potential adverse impact on patients is still a significant clinical concern. It is necessary to understand the pathogenesis of the disease and choose appropriate treatment according to its mechanism. The pathogenesis of GERD is diverse and complex. As the traditional treatment methods are expensive and ineffective in alleviating symptoms in some patients, new treatment options need to be explored. Our previous study suggested that the activation of nuclear factor-kappa beta (NF-κB) in esophageal mucosa may be related to the injury of epithelial barrier function caused by reflux. Based on the literature and our previous study results, it is speculated that inhibition of NF-KB activation may block the insult of GERD on the esophageal mucosal barrier. NF- κB may play an important role in the development of GERD. This article reviews the pathogenesis of GERD and the relationship between NF- κ B and GERD, in order to provide new strategies for the treatment of GERD.

Key Words: Gastroesophageal reflux disease; NF-kB; Pathogenesis; Mechanism; Inflammatory injury; Esophageal epithelial barrier

©The Author(s) 2022. Published by Baishideng Publishing Group Inc. All rights reserved.



WJCC https://www.wjgnet.com

Core Tip: Gastroesophageal reflux disease (GERD) is one of the most common chronic diseases. Current treatments, including drugs and surgery, have significant side effects and some patients do not respond to treatment. This article reviews the pathogenesis of GERD, especially the relationship between the NF- κ B pathway and GERD. We also assessed the latest studies on the effects of drugs inhibiting the NF-κB pathway in GERD, providing new possibilities for the treatment of GERD.

Citation: Zhang ML, Ran LQ, Wu MJ, Jia QC, Qin ZM, Peng YG. NF-KB: A novel therapeutic pathway for gastroesophageal reflux disease? World J Clin Cases 2022; 10(24): 8436-8442 URL: https://www.wjgnet.com/2307-8960/full/v10/i24/8436.htm DOI: https://dx.doi.org/10.12998/wjcc.v10.i24.8436

INTRODUCTION

Gastroesophageal reflux disease (GERD) is a common clinical disorder in western countries[1]. Symptomatic GERD affects 10%-20% of the population in the western world and 5% of the population in Asia including China. GERD is a serious complication in patients who undergo esophagectomy and gastric tube reconstruction due to cancer. Approximately 50% of patients with esophageal cancer have GERD symptoms after surgery, including burning sensations in the pharynx and neck, obstruction when eating, cervical heartburn, belching, acid reflux, and retrosternal pain[2,3]. When reflux invades the mouth, this can cause soft tissue damage, erosive dental lesions^[4], and exposure of dentin often causes painful symptoms^[5]. GERD occurs not only after surgery, but also in the non-surgical population.

A large number of previous studies have confirmed that gastroesophageal reflux leads to the destruction of esophageal epithelial barrier function; however, the specific mechanism is still not completely clear. Gastroesophageal reflux leads to the destruction of esophageal epithelial barrier function by regulating the expression and distribution of tight junction proteins (such as Occludin, Cldn1, Cldn3 and Cldn4), reducing the number of desmosomes, and the direct hydrolysis of adhesive junction proteins (such as E-cadherin). This is manifested by the widening of intercellular spaces (ICS) and the reduction of trans-epithelial electrical resistance (TEER)[6-11]. In addition, this is accompanied by an inflammatory response in the mucosal epithelium^[12].

Nuclear factor-kappa beta (NF-κB) is an important transcription factor associated with inflammation, which regulates apoptosis, viral replication, tumor formation and autoimmunity in addition to the inflammatory response. Reflux can directly stimulate the esophageal epithelium to recruit a large number of inflammatory cells, activate NF- κ B and release inflammatory chemokines (such as interleukin (IL)-1β, IL-6 and IL-8). The up-regulated inflammatory factors and inflammatory cells in turn further activate NF-KB expression in esophageal epithelium[13]. Several clinical studies have shown that NF- κ B and related inflammatory factors IL-1 β and IL-8 are up-regulated in GERD esophageal mucosa [14-18]. Compared with traditional medications and surgical intervention, targeting NF-KB-mediated esophageal epithelial barrier injury may be a more effective treatment for GERD. It can not only effectively relieve symptoms, but also significantly reduce the side effects caused by medications. Unfortunately, there are few reports on this issue.

Our previous study suggested that the activation of NF-KB in esophageal mucosa may be responsible for the interruption of epithelial barrier function caused by reflux. NF-κB can be activated by different stimuli and is considered to be part of the systemic stress response. Based on the literature and our previous study results[19-28], it can be hypothesized that inhibition of NF-KB activation may block the damage to the esophageal mucosal barrier caused by GERD. To prove this theory, we plan in conjunction with *in vitro* experiments and an animal study to further elucidate the role of NF-κB in the mechanism of reflux-induced esophageal epithelial barrier dysfunction, and explore the effectiveness of specific inhibition of NF-KB activity on reflux-induced esophageal epithelial barrier dysfunction. This alternative therapeutic approach may be a superior intervention for GERD than traditional treatment. The completion of this study will not only further reveal the molecular pathogenesis of esophageal mucosal injury caused by GERD, but also provide a theoretical and experimental basis for the establishment of new treatment methods for GERD.

LITERATURE SEARCH

We conducted a descriptive review of the mechanism associated with GERD in relation to NF- κ B. PubMed was searched for articles published from July 1966 to February 2022, using the following MeSH or free-text key words: GERD, NF-KB, pathogenesis, mechanism, inflammatory injury, and esophageal epithelial barrier. The search was limited to papers written in English, with no restrictions on the type of



article.

PATHOGENESIS OF ESOPHAGEAL MUCOSAL INJURY CAUSED BY GASTROESOPHAGEAL REFLUX DISEASE

GERD is a disorder caused by the retrograde flow of reflux into the esophagus. The pathogenesis of GERD involves the interaction of chemical, mechanical, psychological and neural mechanisms (Figure 1).

REFLUX MECHANISM

The reflux insult to esophageal mucosa is the most important pathophysiological mechanism of GERD [29]. However, the components of refluxate are diverse, and include gastric acid, bile acid, and pepsin [30]. Each component has its unique destructive mechanism on the esophageal defense system and consequential impact. GERD is often thought of as acid reflux, where acid refers to hydrochloric acid (HCl)[30], which is a very destructive substance. At the cellular level, the damage caused by HCl to esophageal mucosa is partly due to its influence on the potential difference of esophageal mucosa, which leads to the loss of integrity of epithelial cells and degeneration and necrosis of these cells[31]. In the presence of an acid pocket and hiatal hernia, this increases the exposure time of the esophagus to acidic conditions and is more likely to lead to GERD[32]. However, some patients were found to have a transient elevation in pH up to 7.0 when esophageal pH was tested, indicating the possible presence of alkalinizing agents[33]. Some studies have shown that there is a correlation between bile acid concentration and elevated pH[34]. Under the action of acids, bile acids become lipophilic and can dissolve cell membranes, thus destroying the integrity of the cell after passing through the membrane. It has also been shown to increase the absorption of hydrogen ions in esophageal tissue[35], and the higher the bile concentration, the more esophageal epithelial cells are exposed to this environment, and severe injury can be expected [36]. Bile acid stimulates the release of various inflammatory factors, suggesting that it may have a direct insult on the esophagus [36]. Pepsin, as a peptidase, has a wide range of proteinsubstrate properties and its release into the esophagus and adjacent structures can cause injury to the surrounding tissues. Unlike the gastrointestinal tract, the esophagus lacks a layer of mucus to protect itself from pepsin digestion and cannot prevent digestion by raising its pH[37]. Thus, pepsin can be activated in the esophagus, leading to cell injury either directly or indirectly [38,39].

MECHANISM OF ESOPHAGEAL CLEARANCE REDUCTION

When the refluxate enters the esophagus, the esophageal mucosa cannot create the necessary biochemical environment to neutralize the reflux due to the lack of mucous secreting cells and bicarbonate production. In order to reduce the exposure time of the esophageal mucosa to reflux, the clearance mechanism is particularly important. Therefore, it can be speculated that a reduction in esophageal clearance rate will lead to GERD, which is supported by previous literature[40]. The factors affecting esophageal clearance include chemical and mechanical mechanisms, such as glandular secretion and esophageal motility pattern. Salivary secretion can affect esophageal clearance through neutralization of acid. It has been suggested in the literature that reduced salivary gland secretion due to other factors is associated with the development of GERD. The relationship between esophageal dysmotility and GERD is a bidirectional influence. Esophageal motor dysfunction and lower esophageal sphincter (LES) relaxation lead to prolonged indwelling of reflux in the esophagus and reduced clearance rate[41,42], subsequently leading to GERD.

GRADIENT MECHANISM OF GASTROESOPHAGEAL REFLUX

Based on anatomy, the major portion of the esophagus is located in the thoracic cavity, and the pressure in the thoracic cavity is lower than that in the abdominal cavity. The maintenance of tension in the LES plays a crucial role in preventing reflux from entering the esophagus. The LES no longer maintains its tension due to external causes such as obesity, hiatal hernia, low tension in the LES itself, or elevated pressure in the abdominal cavity, resulting in reflux into the esophagus and the development of GERD [43,44]. As a related factor, shorter abdominal cavity length was found to cause more reflux[45], which may also be related to the formation of a pressure gradient.

Zaisbideng® WJCC | https://www.wjgnet.com

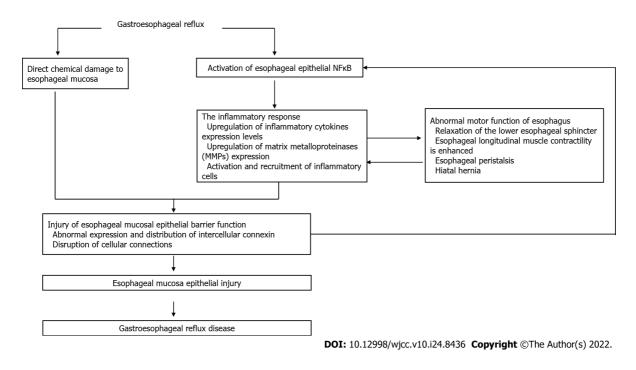

Figure 1 Mechanisms of gastroesophageal reflux.

CORRELATION BETWEEN GERD AND NF-KB

The esophageal mucosal barrier is mainly composed of esophageal mucosal epithelial cells. The defensive barrier structure of esophageal epithelium is mainly composed of the apical junctional complexes (AJCs) of esophageal keratinocytes and epithelial cell membrane, which is responsible for preventing luminal ions (mainly hydrogen ions) and small molecules from entering the submucosa[46]. The cell AJCs consist of tight junctions, adherent junctions and desmosomes[47,48]. The esophageal epithelial barrier function mainly involves TEER, the permeability of mucosal epithelium to neutral small molecules and the ICS. A lower TEER value of the same type of epithelial tissue in the same area indicates that the mucosal permeability to ions is stronger, and the mucosal defense barrier function is weaker. GERD activates inflammation when the epithelial barrier is disrupted, and NF-KB is an important transcription factor associated with inflammation [49,50]. Reflux can directly stimulate the esophageal epithelium to produce inflammatory cytokines, up-regulate NF-kB expression, and release inflammatory chemokines such as IL-1β, IL-6 and IL-8. Changes in the microenvironment in turn activate NF-KB to form a positive feedback[11]. As previously discussed, a large number of clinical studies have shown that GERD esophageal epithelium NF-KB and related inflammatory factors are upregulated. NF-kB can directly regulate tight junction protein expression and impair epithelial barrier function by relaxing tight junctions[51-53]. Previous animal studies have also shown that NF-KB pathway inhibitors can significantly prevent destruction of the reflux-induced esophageal mucosal barrier [44]. During reflux, TEER decreases, which can be offset by the use of inhibitors. Similarly, IL-1 β and IL-6 were significantly reduced after the use of NF-KB inhibitors. In another animal model of GERD, a specific inhibitor of NF- κ B was also used[20]. Compared with the control group, the inhibitor increased the pH of the distal esophagus, alleviated esophageal mucosal tissue injury and inhibited the inflammatory response, suggesting that NF-KB is a potential therapeutic target for GERD. In addition, in several animal studies using drugs that inhibit the NF-κB pathway, mucosal damage was significantly reduced compared with the control group, and the release of inflammatory factors was reduced as well as oxidation[21-24]. In an in vitro study, lipopolysaccharide (LPS)-induced inflammatory responses in RAW 264.7 cells were also found to be alleviated after treatment with drugs that inhibited the NF-κB pathway[25-28]. These studies suggest that drugs which inhibit the NF-KB pathway can relieve esophageal mucosal injury caused by GERD and down-regulate related inflammatory factors.

In our previous study, we established a mouse model of gastroesophageal reflux and found that injury of the epithelial barrier of reflux esophageal mucosa was associated with NF-KB-mediated inflammation. However, an esophageal perfusion model in rabbits (acid/bile salt was directly injected into the rabbit esophageal cavity through a catheter) suggested that damage to the epithelial barrier function of esophageal mucosa was related to direct chemical injury by reflux. Also, by comparing the above two studies, it was found that acid reflux did not cause obvious injury and inflammation to the esophageal mucous membrane epithelium in mice, but caused obvious damage and inflammation to the esophageal mucosa in rabbits[31]. These differences may be due to the fact that the esophageal mucosa of rodents (*e.g.*, mice and rats) is coated with hyper-keratinized laminated squamous epithelium, which is highly



resistant to acid. The esophageal mucosa of rabbit is similar to that of humans, and is covered with incomplete keratinized lamellar squamous epithelium and has poor resistance to acid. In conclusion, we propose that the reduction of esophageal mucosal barrier function induced by gastroesophageal reflux may be the result of a combination of direct chemical destruction and a NF-KB-mediated inflammation process.

The treatment of GERD has many challenges. First, the pathogenesis of GERD has not been completely clarified [54,55]. Although research has made progress in recent years, consensus results have not been established in the literature. However, the incidence of GERD is high and the impact on patients' quality of life is significant. Second, as mentioned above, traditional therapies are flawed and there is a lack of effective targets for treatment. Third, although the relationship between GERD and NFκB is well documented and NF-κB inhibitors have only been shown to be effective in animal studies, more investigations are warranted to improve their clinical application.

CONCLUSION

As one of the most common chronic disorders, the symptoms of GERD can be variable, and include non-cardiogenic chest pain, chronic cough, hoarseness, globular and throat irritation[56]. NF-xB activation plays an important role in the development of GERD. However, there is limited information on the treatment of GERD via this pathway. NF-κB is a well-known transcription factor involved in inflammation and cell proliferation. If research is able to demonstrate the benefit of altering NF-KB level in the development of GERD, it would have an enormous impact on GERD treatment in clinical practice.

FOOTNOTES

Author contributions: Zhang ML and Ran LQ contributed equally to this work, They edited the article together; Wu MJ provided writing guidance for this paper; Jia QC collected and organized the articles; Yong GP polished the language of the article; Qin ZM determined the propositional direction of the article; all authors have read and approved the final manuscript.

Conflict-of-interest statement: There is no conflict of interest in this article.

Open-Access: This article is an open-access article that was selected by an in-house editor and fully peer-reviewed by external reviewers. It is distributed in accordance with the Creative Commons Attribution NonCommercial (CC BY-NC 4.0) license, which permits others to distribute, remix, adapt, build upon this work non-commercially, and license their derivative works on different terms, provided the original work is properly cited and the use is noncommercial. See: https://creativecommons.org/Licenses/by-nc/4.0/

Country/Territory of origin: China

ORCID number: Mao-Lin Zhang 0000-0003-3366-4156; Mengjun Wu 0000-0002-6899-4318; Zhiming Qin 0000-0002-7538-5596.

S-Editor: Ma YI L-Editor: Webster JR P-Editor: Ma Y

REFERENCES

- 1 El-Serag HB. Time trends of gastroesophageal reflux disease: a systematic review. Clin Gastroenterol Hepatol 2007; 5: 17-26 [PMID: 17142109 DOI: 10.1016/j.cgh.2006.09.016]
- 2 Aly A, Jamieson GG. Reflux after oesophagectomy. Br J Surg 2004; 91: 137-141 [PMID: 14760658 DOI: 10.1002/bjs.4508
- 3 Poghosyan T, Gaujoux S, Chirica M, Munoz-Bongrand N, Sarfati E, Cattan P. Functional disorders and quality of life after esophagectomy and gastric tube reconstruction for cancer. J Visc Surg 2011; 148: e327-e335 [PMID: 22019835 DOI: 10.1016/j.jviscsurg.2011.09.001
- 4 Ortiz AC, Fideles SOM, Pomini KT, Buchaim RL. Updates in association of gastroesophageal reflux disease and dental erosion: systematic review. Expert Rev Gastroenterol Hepatol 2021; 15: 1037-1046 [PMID: 33571021 DOI: 10.1080/17474124.2021.1890030]
- 5 Lussi A, Schlueter N, Rakhmatullina E, Ganss C. Dental erosion--an overview with emphasis on chemical and histopathological aspects. Caries Res 2011; 45 Suppl 1: 2-12 [PMID: 21625128 DOI: 10.1159/000325915]
- Tobey NA, Carson JL, Alkiek RA, Orlando RC. Dilated intercellular spaces: a morphological feature of acid reflux-damaged human esophageal epithelium. Gastroenterology 1996; 111: 1200-1205 [PMID: 8898633 DOI:



10.1053/gast.1996.v111.pm8898633]

- 7 Jovov B, Que J, Tobey NA, Djukic Z, Hogan BL, Orlando RC. Role of E-cadherin in the pathogenesis of gastroesophageal reflux disease. Am J Gastroenterol 2011; 106: 1039-1047 [PMID: 21448147 DOI: 10.1038/ajg.2011.102]
- Oshima T, Koseki J, Chen X, Matsumoto T, Miwa H. Acid modulates the squamous epithelial barrier function by modulating the localization of claudins in the superficial layers. Lab Invest 2012; 92: 22-31 [PMID: 21912379 DOI: 10.1038/labinvest.2011.139]
- 9 Chen X, Oshima T, Shan J, Fukui H, Watari J, Miwa H. Bile salts disrupt human esophageal squamous epithelial barrier function by modulating tight junction proteins. Am J Physiol Gastrointest Liver Physiol 2012; 303: G199-G208 [PMID: 22575221 DOI: 10.1152/ajpgi.00454.2011]
- 10 Asaoka D, Miwa H, Hirai S, Ohkawa A, Kurosawa A, Kawabe M, Hojo M, Nagahara A, Minoo T, Ohkura R, Ohkusa T, Sato N. Altered localization and expression of tight-junction proteins in a rat model with chronic acid reflux esophagitis. J Gastroenterol 2005; 40: 781-790 [PMID: 16143882 DOI: 10.1007/s00535-005-1628-6]
- Oguro M, Koike M, Ueno T, Asaoka D, Mori H, Nagahara A, Uchiyama Y, Watanabe S. Dissociation and dispersion of 11 claudin-3 from the tight junction could be one of the most sensitive indicators of reflux esophagitis in a rat model of the disease. J Gastroenterol 2011; 46: 629-638 [PMID: 21373849 DOI: 10.1007/s00535-011-0390-1]
- 12 Yoshida N. Inflammation and oxidative stress in gastroesophageal reflux disease. J Clin Biochem Nutr 2007; 40: 13-23 [PMID: 18437209 DOI: 10.3164/jcbn.40.13]
- Korkaya H, Liu S, Wicha MS. Regulation of cancer stem cells by cytokine networks: attacking cancer's inflammatory 13 roots. Clin Cancer Res 2011; 17: 6125-6129 [PMID: 21685479 DOI: 10.1158/1078-0432.CCR-10-2743]
- 14 Isomoto H, Nishi Y, Kohno S. CXC receptor 1 is overexpressed in endoscopy-negative gastroesophageal reflux disease. Scand J Gastroenterol 2005; 40: 231-232 [PMID: 15764156 DOI: 10.1080/00365520510012073]
- Isomoto H, Saenko VA, Kanazawa Y, Nishi Y, Ohtsuru A, Inoue K, Akazawa Y, Takeshima F, Omagari K, Miyazaki M, 15 Mizuta Y, Murata I, Yamashita S, Kohno S. Enhanced expression of interleukin-8 and activation of nuclear factor kappa-B in endoscopy-negative gastroesophageal reflux disease. Am J Gastroenterol 2004; 99: 589-597 [PMID: 15089887 DOI: 10.1111/j.1572-0241.2004.04110.x
- 16 Fitzgerald RC, Onwuegbusi BA, Bajaj-Elliott M, Saeed IT, Burnham WR, Farthing MJ. Diversity in the oesophageal phenotypic response to gastro-oesophageal reflux: immunological determinants. Gut 2002; 50: 451-459 [PMID: 11889061 DOI: 10.1136/gut.50.4.451]
- O'Riordan JM, Abdel-latif MM, Ravi N, McNamara D, Byrne PJ, McDonald GS, Keeling PW, Kelleher D, Reynolds JV. 17 Proinflammatory cytokine and nuclear factor kappa-B expression along the inflammation-metaplasia-dysplasiaadenocarcinoma sequence in the esophagus. Am J Gastroenterol 2005; 100(6): 1257-1264 [PMID: 15929754 DOI: 10.1111/j.1572-0241.2005.41338.x
- Oh TY, Lee JS, Ahn BO, Cho H, Kim WB, Kim YB, Surh YJ, Cho SW, Hahm KB. Oxidative damages are critical in 18 pathogenesis of reflux esophagitis: implication of antioxidants in its treatment. Free Radic Biol Med 2001; 30: 905-915 [PMID: 11295533 DOI: 10.1016/s0891-5849(01)00472-5]
- Fang Y, Chen H, Hu Y, Djukic Z, Tevebaugh W, Shaheen NJ, Orlando RC, Hu J, Chen X. Gastroesophageal reflux activates the NF-KB pathway and impairs esophageal barrier function in mice. Am J Physiol Gastrointest Liver Physiol 2013; 305: G58-G65 [PMID: 23639809 DOI: 10.1152/ajpgi.00438.2012]
- $\textbf{Yu}~\textbf{HX}, Wang~XL, Zhang~LN, Zhang~J, Zhao~W. Involvement of the~TLR4/NF-\kappa B~Signaling Pathway in the Repair of$ 20 Esophageal Mucosa Injury in Rats with Gastroesophageal Reflux Disease. Cell Physiol Biochem 2018; 51: 1645-1657 [PMID: 30497076 DOI: 10.1159/000495652]
- Shin MR, Seo BI, Son CG, Roh SS, An HJ. Banhasasim-Tang Treatment Reduces the Severity of Esophageal Mucosal Ulcer on Chronic Acid Reflux Esophagitis in Rats. Biomed Res Int 2017; 2017: 7157212 [PMID: 28349065 DOI: 10.1155/2017/7157212
- 22 Huo X, Zhang X, Yu C, Zhang Q, Cheng E, Wang DH, Pham TH, Spechler SJ, Souza RF. In oesophageal squamous cells exposed to acidic bile salt medium, omeprazole inhibits IL-8 expression through effects on nuclear factor-KB and activator protein-1. Gut 2014; 63: 1042-1052 [PMID: 24048734 DOI: 10.1136/gutjnl-2013-305533]
- 23 Liu G, Jiang C, Li D, Yao L, Lin Y, Wang B, Qiu J, Wang W. Isorhamnetin alleviates esophageal mucosal injury in a chronic model of reflux esophagitis. Eur J Pharmacol 2019; 864: 172720 [PMID: 31586635 DOI: 10.1016/j.ejphar.2019.172720]
- Lee JA, Shin MR, Kim MJ, Lee JH, Park HJ, Roh SS. Protective Effects of Inflammation of Curcumae Longae Rhizoma 24 30% EtOH Extract on Acute Reflux Esophagitis Rats. Biomed Res Int 2021; 2021: 8854945 [PMID: 33532497 DOI: 10.1155/2021/8854945
- Nam HH, Nan L, Choo BK. Dichloromethane Extracts of Geranium Koreanum Kom. Alleviates Esophagus Damage in 25 Acute Reflux Esophagitis-Induced Rats by Anti-Inflammatory Activities. Int J Mol Sci 2018; 19 [PMID: 30453554 DOI: 10.3390/ijms19113622
- Nan L, Nam HH, Park BY, Kim BT, Choo BK. Ameliorative effects of Magnolia sieboldii buds hexane extract on 26 experimental reflux esophagitis. Phytother Res 2020; 34: 2385-2396 [PMID: 32255235 DOI: 10.1002/ptr.6689]
- 27 Nan L, Nam HH, Choo BK, Park JC, Kim DG, Lee JH, Moon KH. An Ethanolic Extract of Allium hookeri Root Alleviates Reflux Esophagitis and Modulates NF-xB Signaling. Evid Based Complement Alternat Med 2018; 2018: 1834681 [PMID: 30402117 DOI: 10.1155/2018/1834681]
- 28 Nam HH, Nan L, Choo BK. Anti-Inflammation and Protective Effects of Anethum graveolens L. (Dill Seeds) on Esophageal Mucosa Damages in Reflux Esophagitis-Induced Rats. Foods 2021; 10 [PMID: 34681549 DOI: 10.3390/foods10102500
- 29 Sharma P, Yadlapati R. Pathophysiology and treatment options for gastroesophageal reflux disease: looking beyond acid. Ann N Y Acad Sci 2021; 1486: 3-14 [PMID: 33015827 DOI: 10.1111/nyas.14501]
- 30 Tack J, Pandolfino JE. Pathophysiology of Gastroesophageal Reflux Disease. Gastroenterology 2018; 154: 277-288 [PMID: 29037470 DOI: 10.1053/j.gastro.2017.09.047]
- 31 Orlando RC, Powell DW, Carney CN. Pathophysiology of acute acid injury in rabbit esophageal epithelium. J Clin Invest



1981; 68: 286-293 [PMID: 6788804 DOI: 10.1172/jci110246]

- 32 Mitchell DR, Derakhshan MH, Robertson EV, McColl KE. The Role of the Acid Pocket in Gastroesophageal Reflux Disease. J Clin Gastroenterol 2016; 50: 111-119 [PMID: 26535479 DOI: 10.1097/MCG.0000000000439]
- 33 Lin KM, Ueda RK, Hinder RA, Stein HJ, DeMeester TR. Etiology and importance of alkaline esophageal reflux. Am J Surg 1991; 162: 553-557 [PMID: 1670223 DOI: 10.1016/0002-9610(91)90107-0]
- 34 Stein HJ, Feussner H, Kauer W, DeMeester TR, Siewert JR. Alkaline gastroesophageal reflux: assessment by ambulatory esophageal aspiration and pH monitoring. Am J Surg 1994; 167: 163-168 [PMID: 8311128 DOI: 10.1016/0002-9610(94)90068-x
- Siddiqui A, Rodriguez-Stanley S, Zubaidi S, Miner PB Jr. Esophageal visceral sensitivity to bile salts in patients with 35 functional heartburn and in healthy control subjects. Dig Dis Sci 2005; 50: 81-85 [PMID: 15712642 DOI: 10.1007/s10620-005-1282-0]
- Nehra D, Howell P, Williams CP, Pye JK, Beynon J. Toxic bile acids in gastro-oesophageal reflux disease: influence of 36 gastric acidity. Gut 1999; 44: 598-602 [PMID: 10205192 DOI: 10.1136/gut.44.5.598]
- Vaezi MF, Richter JE. Role of acid and duodenogastroesophageal reflux in gastroesophageal reflux disease. 37 Gastroenterology 1996; 111: 1192-1199 [PMID: 8898632 DOI: 10.1053/gast.1996.v111.pm8898632]
- Johnston N, Knight J, Dettmar PW, Lively MO, Koufman J. Pepsin and carbonic anhydrase isoenzyme III as diagnostic 38 markers for laryngopharyngeal reflux disease. Laryngoscope 2004; 114: 2129-2134 [PMID: 15564833 DOI: 10.1097/01.mlg.0000149445.07146.03]
- Tobey NA, Hosseini SS, Caymaz-Bor C, Wyatt HR, Orlando GS, Orlando RC. The role of pepsin in acid injury to 39 esophageal epithelium. Am J Gastroenterol 2001; 96: 3062-3070 [PMID: 11721751 DOI: 10.1111/j.1572-0241.2001.05260.x
- 40 Johnston N, Dettmar PW, Lively MO, Postma GN, Belafsky PC, Birchall M, Koufman JA. Effect of pepsin on laryngeal stress protein (Sep70, Sep53, and Hsp70) response: role in laryngopharyngeal reflux disease. Ann Otol Rhinol Laryngol 2006; 115: 47-58 [PMID: 16466100 DOI: 10.1177/000348940611500108]
- 41 Jones MP, Sloan SS, Jovanovic B, Kahrilas PJ. Impaired egress rather than increased access: an important independent predictor of erosive oesophagitis. Neurogastroenterol Motil 2002; 14: 625-631 [PMID: 12464084 DOI: 10.1046/j.1365-2982.2002.00362.x
- 42 Chrysos E, Prokopakis G, Athanasakis E, Pechlivanides G, Tsiaoussis J, Mantides A, Xynos E. Factors affecting esophageal motility in gastroesophageal reflux disease. Arch Surg 2003; 138: 241-246 [PMID: 12611566 DOI: 10.1001/archsurg.138.3.241]
- 43 Fuchs KH, Meining A. Current Insights in the Pathophysiology of Gastroesophageal Reflux Disease. Chirurgia (Bucur) 2021; 116: 515-523 [PMID: 34749847 DOI: 10.21614/chirurgia.116.5.515]
- Wang YK, Hsu WH, Wang SS, Lu CY, Kuo FC, Su YC, Yang SF, Chen CY, Wu DC, Kuo CH. Current pharmacological 44 management of gastroesophageal reflux disease. Gastroenterol Res Pract 2013; 2013: 983653 [PMID: 23878534 DOI: 10.1155/2013/983653
- DeMeester TR, Wernly JA, Bryant GH, Little AG, Skinner DB. Clinical and in vitro analysis of determinants of gastroesophageal competence. A study of the principles of antireflux surgery. Am J Surg 1979; 137: 39-46 [PMID: 31808 DOI: 10.1016/0002-9610(79)90008-4]
- 46 Orlando RC. The integrity of the esophageal mucosa. Balance between offensive and defensive mechanisms. Best Pract Res Clin Gastroenterol 2010; 24: 873-882 [PMID: 21126700 DOI: 10.1016/j.bpg.2010.08.008]
- 47 Anderson JM, Van Itallie CM. Physiology and function of the tight junction. Cold Spring Harb Perspect Biol 2009; 1: a002584 [PMID: 20066090 DOI: 10.1101/cshperspect.a002584]
- Rodgers LS, Fanning AS. Regulation of epithelial permeability by the actin cytoskeleton. Cytoskeleton (Hoboken) 2011; 68: 653-660 [PMID: 22083950 DOI: 10.1002/cm.20547]
- 49 Shaw DE, Sousa AR, Fowler SJ, Fleming LJ, Roberts G, Corfield J, Pandis I, Bansal AT, Bel EH, Auffray C, Compton CH, Bisgaard H, Bucchioni E, Caruso M, Chanez P, Dahlén B, Dahlen SE, Dyson K, Frey U, Geiser T, Gerhardsson de Verdier M, Gibeon D, Guo YK, Hashimoto S, Hedlin G, Jeyasingham E, Hekking PP, Higenbottam T, Horváth I, Knox AJ, Krug N, Erpenbeck VJ, Larsson LX, Lazarinis N, Matthews JG, Middelveld R, Montuschi P, Musial J, Myles D, Pahus L, Sandström T, Seibold W, Singer F, Strandberg K, Vestbo J, Vissing N, von Garnier C, Adcock IM, Wagers S, Rowe A, Howarth P, Wagener AH, Djukanovic R, Sterk PJ, Chung KF; U-BIOPRED Study Group. Clinical and inflammatory characteristics of the European U-BIOPRED adult severe asthma cohort. Eur Respir J 2015; 46: 1308-1321 [PMID: 26357963 DOI: 10.1183/13993003.00779-2015]
- 50 Rayet B, Gélinas C. Aberrant rel/nfkb genes and activity in human cancer. Oncogene 1999; 18: 6938-6947 [PMID: 10602468 DOI: 10.1038/sj.onc.1203221]
- 51 Al-Sadi R, Ye D, Dokladny K, Ma TY. Mechanism of IL-1beta-induced increase in intestinal epithelial tight junction permeability. J Immunol 2008; 180: 5653-5661 [PMID: 18390750 DOI: 10.4049/jimmunol.180.8.5653]
- 52 Al-Sadi R, Ye D, Said HM, Ma TY. IL-1beta-induced increase in intestinal epithelial tight junction permeability is mediated by MEKK-1 activation of canonical NF-kappaB pathway. Am J Pathol 2010; 177: 2310-2322 [PMID: 21048223] DOI: 10.2353/ajpath.2010.100371]
- 53 Al-Sadi RM, Ma TY. IL-1beta causes an increase in intestinal epithelial tight junction permeability. J Immunol 2007; 178: 4641-4649 [PMID: 17372023 DOI: 10.4049/jimmunol.178.7.4641]
- Richter JE. The many manifestations of gastroesophageal reflux disease: presentation, evaluation, and treatment. 54 Gastroenterol Clin North Am 2007; 36: 577-599, viii [PMID: 17950439 DOI: 10.1016/j.gtc.2007.07.014]
- Herregods TV, Bredenoord AJ, Smout AJ. Pathophysiology of gastroesophageal reflux disease: new understanding in a new era. Neurogastroenterol Motil 2015; 27: 1202-1213 [PMID: 26053301 DOI: 10.1111/nmo.12611]
- 56 Patcharatrakul T, Gonlachanvit S. Gastroesophageal reflux symptoms in typical and atypical GERD: roles of gastroesophageal acid refluxes and esophageal motility. J Gastroenterol Hepatol 2014; 29: 284-290 [PMID: 23926926 DOI: 10.1111/jgh.12347]





Published by Baishideng Publishing Group Inc 7041 Koll Center Parkway, Suite 160, Pleasanton, CA 94566, USA Telephone: +1-925-3991568 E-mail: bpgoffice@wjgnet.com Help Desk: https://www.f6publishing.com/helpdesk https://www.wjgnet.com

