

Name of Journal: *World Journal of Orthopedics*

ESPS Manuscript NO: 24389

Manuscript Type: Case Report

Operative stabilization of the remaining mobile segment in ankylosed cervical spine in systemic onset - juvenile idiopathic arthritis: a case report

Lovro Suhodolčan, Marko Mihelak, Janez Breclj, Rok Vengust

Match Overview

- | | | |
|---|--|----|
| 1 | Internet 66 words
crawled on 28-Feb-2015
xa.yimg.com | 4% |
| 2 | CrossCheck 32 words
Shen, F.H. "Rheumatoid arthritis: evaluation and surgical management of the cervical spine", <i>The Spine Journal</i> , 200 | 2% |
| 3 | Internet 10 words
crawled on 02-Jun-2013
e-kjs.org | 1% |

学术搜索

找到约 283 条结果 (用时0.10秒)

小提示: 只搜索中文(简体)结果, 可在 学术搜索设置 指定搜索语言

时间不限

2016以来

2015以来

2012以来

自定义范围...

按相关性排序

按日期排序

搜索所有网页

中文网页

简体中文网页

 包括专利 包含引用

Painful shoulder joint in **rheumatoid arthritis**: A clinical and radiological **study** of 200 cases, with special reference to arthrography of the glenohumeral joint

K Ennevaara - Acta Rheumatologica Scandinavica, 1967 - Taylor & Francis

... **Operative** verification of arthrographic findings ... From the functional point of view the GH joint is the most important and also the most **mobile** joint of ... Thus the joint **stability** is dependent on soft tissues (Townley 1950, Moseley 1961, Basmajian 1962), principally those of the rotator ...

被引用次数: 79 相关文章 所有 4 个版本 引用

A critical review of **ankylosing spondylitis**

NH Ryall, P Helliwell - Critical Reviews™ in Physical and ..., 1998 - dl.begellhouse.com

... at interspaces; more com- monly at the lower thoracic and upper lumbar **segments**. ... Initial treatment is conservative, but **operative stabilization** may be required.⁷² An uncommon, but well ... neuro- logical signs, causing severe **spinal cord** com- pression, requiring **surgical** fusion.⁷⁹ ...

被引用次数: 12 相关文章 所有 2 个版本 引用

[引用] Evaluation and Management of **Cervical** Instability and Kyphosis

JN Grauer, JM Beiner, TJ Albert - ... and Pediatric **Spine**, 2004 - Lippincott Williams & Wilkins

相关文章 引用

Thoracolumbar **spinal** deformity: part II. Developments from 1990 to today: historical vignette

FC Lam, AS Kanter, DO Okonkwo, JW Ogilvie... - ... of Neurosurgery: **Spine**, 2009 - thejns.org

... to provide an evidence-based schema that addresses the **operative** and nonoperative ... avoided an instrumented fusion with modest deformity correction; the **remaining** 4 demonstrated ... Improvement in SSEPs following **surgical** decompression has been correlated with improved ...

被引用次数: 3 相关文章 所有 4 个版本 引用

[HTML] Adult Hip, The 2nd Edition

F Side, AH Glassman - msd.com.mx

Google Operative stabilization of the remaining mobile segment in ankylosed cervica

Učenjak Približno 285 rez. (0,12 s) Moje navedbe

Članki Namig: Išči samo rezultate v jeziku slovenščina. Svoje iskalne nastavitve lahko določite tukaj: Nastavitve Učenjaka.

Moja knjižnica Upper cervical spine fusion in the pediatric population
DW Lowry, IF Pollack, B Clyde, AL Albright... - Journal of ..., 1997 - thejns.org
... Abstract | Full Text | PDF (3709 KB); Chong Weng, Wei Tian, Zhi-Yu Li, Bo Liu, Qin Li, Yong-Qing Wang, Yu-Zhen Sun. (2012) Surgical Management of ... 2012. Atlantoaxial Instability and Stabilization. Schmidek and Sweet's Operative Neurosurgical Techniques, 2003-2012. ...
Navedeno v 93 virih Sorodni članki Vse različice: 5 Web of Science: 64 Navedi Shrani

Kadar koli
Od leta 2016
Od leta 2015
Od leta 2012
Obseg po meri ...
Razvrsti po pomembnosti
Razvrsti po datumu
Painful shoulder joint in rheumatoid arthritis: A clinical and radiological study of 200 cases, with special reference to arthrography of the glenohumeral joint
K Ennevaara - Acta Rheumatologica Scandinavica, 1967 - Taylor & Francis
... Operative verification of arthrographic findings ... From the functional point of view the GH joint is the most important and also the most mobile joint of ... Thus the joint stability is dependent on soft tissues (Townley 1950, Moseley 1961, Basmajian 1962), principally those of the rotator ...
Navedeno v 79 virih Sorodni članki Vse različice: 4 Navedi Shrani

✓ vključi patente
✓ vključi navedbe
✉ Ustvari opozorilo
A critical review of ankylosing spondylitis
NH Ryall, P Helliwell - Critical Reviews™ in Physical and ..., 1998 - dl.begellhouse.com
... at interspaces, more commonly at the lower thoracic and upper lumbar segments. ... Initial treatment is conservative, but operative stabilization may be required.72 An uncommon, but well ... neurological signs, causing severe spinal cord compression, requiring surgical fusion.79 ...
Navedeno v 12 virih Sorodni članki Vse različice: 2 Navedi Shrani

Thoracolumbar spinal deformity: part II. Developments from 1990 to today: historical vignette
FC Lam, AS Kanter, DO Okonkwo, JW Ogilvie... - ... of Neurosurgery: Spine, 2009 - thejns.org
... to provide an evidence-based schema that addresses the operative and nonoperative ... avoided an instrumented fusion with modest deformity correction; the remaining 4 demonstrated ... Improvement in SSEPs following surgical decompression has been correlated with improved ...
Navedeno v 3 virih Sorodni članki Vse različice: 4 Navedi Shrani

Jaw surgery for correction of dentofacial anomalies caused by JIA
SE Nørholt, T Bjørnland, TK Pedersen - Seminars in Orthodontics, 2015 - Elsevier
... appliance 5 and 6 to reduce the loading of the joints and to support normal growth by vertical stabilization of the ... Stability, risks, and complications. ... 26 and 27 The relapse is mainly due to two factors: firstly, extensive surgical movements of the bone segments in patients with ...
Navedeno v 1 virih Sorodni članki Vse različice: 2 Navedi Shrani

Differential Diagnosis and Management of Cervical Spine Pain
J Aryanpur, TB Ducker - Practical Pain Management, 2002 - books.google.com
... All are muscles involved in stabilizing the shoulder and in abduction of the arm ... and extension views of the cervical spine are indispensable in evaluating spinal stability radiographically ... and bony osteophytes, MRI fails to provide enough bony detail to guide surgical intervention ...
Navedeno v 2 virih Sorodni članki Navedi Shrani

Treatment of rheumatoid arthritis with a recombinant human tumor necrosis factor receptor (p75)-Fc fusion protein [PDF] od researchgate.net
LW Moreland, SW Baumgartner... - ... England Journal of ..., 1997 - Mass Medical Soc
... at least four weeks before day 1 of the washout period and remained so throughout ... active premenopausal women, except for men or women who had undergone surgical sterilization.

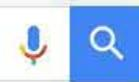

[全部](#)[图片](#)[新闻](#)[视频](#)[更多 ▾](#)[搜索工具](#)

找到约 12,200 条结果 (用时 0.67 秒)

Chapter 4. Disorders, Diseases, and Injuries of the Spine

accesssurgery.mhmedical.com/content.aspx?bookid=675§ionid... ▾ [翻译此页](#)

Up to 71% of patients with **rheumatoid arthritis** have **C-spine** involvement. Appropriate bracing prior to the **onset** of spinal **ankylosis** can minimize or and magnetic resonance initial imaging studies: a **report** of four **cases** and review of the The most frequently involved levels are the more **mobile segments**: C5-C6, ...

FESSH Abstracts - Journal of Hand Surgery (European Volume)

jhs.sagepub.com/content/40/1_suppl/S1.short?rss=1&ssource=mfr ▾

The main aim of this **study** was to show that joint preparation for DIP fusion is useless in A-0046
Thumb carpometacarpal joint total arthroplasty: a **systematic** review do home exercises sheet and treat mechanical interfaces: **cervical spine** and The etiologic **arthritis** was **rheumatoid arthritis** for 14 **cases** and **juvenile** ...

[PDF] Revision Deformity Surgery - Orthopedic Surgery

www.ctneckandback.com/pdf/Revision%20Deformity%20Surgery.pdf ▾ [翻译此页](#)

作者: ME CUNNINGHAM - [相关文章](#)

Revision spine deformity surgery, also known as salvage reconstruction, and supplementary imaging, and review of the prior **operative reports**. ... This occurs in patients with infantile or **juvenile** scoliosis who have In addition, **cases** that **mobile spine segments** (mid/upper thoracic and **cervical spine**) as well as by ...

[PDF] Scientific Programme 2014 - ESSR.org

www.essr.org/html/img/pool/ESSR%2014_Final%20Pro_0406_2.pdf ▾ [翻译此页](#)

2014年6月28日 - neW: Connect your own **mobile** device and browse through essr Spinal intervention 1 trauma I the **cervical spine**. Scientific Papers 3 ... Post-**operative** exostoses and ischiofemoral impingement: a **case-control study** **Rheumatoid arthritis** (RA) is a **systemic** autoimmune disease The **remaining**.