

World Journal of *Hepatology*

World J Hepatol 2023 May 27; 15(5): 585-724



REVIEW

- 585** Current and novel modalities for management of chronic hepatitis B infection
Salama II, Sami SM, Salama SI, Abdel-Latif GA, Shaaban FA, Fouad WA, Abdelmohsen AM, Raslan HM
- 609** Noninvasive biomarkers in pediatric nonalcoholic fatty liver disease
Jayasekera D, Hartmann P

MINIREVIEWS

- 641** Hypothyroidism and non-alcoholic fatty liver disease: A coincidence or a causal relationship?
Janota B, Szczepańska E, Adamek B, Janczewska E
- 649** Sarcopenia in chronic viral hepatitis: From concept to clinical relevance
Coelho MPP, de Castro PASV, de Vries TP, Colosimo EA, Bezerra JMT, Rocha GA, Silva LD
- 666** Fatty liver and celiac disease: Why worry?
Narciso-Schiavon JL, Schiavon LL
- 675** Current guidelines for diagnosis and management of hepatic involvement in hereditary hemorrhagic teleangiectasia
Ielasi L, Tonnini M, Piscaglia F, Serio I

ORIGINAL ARTICLE

Clinical Trials Study

- 688** Respiratory muscle training with electronic devices in the postoperative period of hepatectomy: A randomized study
Pereira MG, Silva AMO, Galhardo FDM, Almeida BDM, Lopes RL, Boin IFSF

Observational Study

- 699** Liver steatosis in patients with rheumatoid arthritis treated with methotrexate is associated with body mass index
Castiella A, Lopez-Dominguez L, Sanchez-Iturri MJ, Urreta I, De Diego A, Belzunegui J, Zapata E

CASE REPORT

- 707** Giant cavernous hemangioma of the liver with satellite nodules: Aspects on tumour/tissue interface: A case report
Fischer AK, Beckurts KTE, Büttner R, Drebber U
- 715** Cerebrospinal fluid liver pseudocyst: A bizarre long-term complication of ventriculoperitoneal shunt: A case report
Yousaf MN, Naqvi HA, Kane S, Chaudhary FS, Hawksworth J, Nayar VV, Faust TW

ABOUT COVER

Editorial Board Member of *World Journal of Hepatology*, Maria Jesus Citores, BSc, PhD, Research Scientist, Teaching Assistant, Laboratory of Internal Medicine, Hospital Universitario Puerta de Hierro Majadahonda, Majadahonda 28222, Madrid, Spain. mariajesus.citores@salud.madrid.org

AIMS AND SCOPE

The primary aim of *World Journal of Hepatology* (*WJH*, *World J Hepatol*) is to provide scholars and readers from various fields of hepatology with a platform to publish high-quality basic and clinical research articles and communicate their research findings online.

WJH mainly publishes articles reporting research results and findings obtained in the field of hepatology and covering a wide range of topics including chronic cholestatic liver diseases, cirrhosis and its complications, clinical alcoholic liver disease, drug induced liver disease autoimmune, fatty liver disease, genetic and pediatric liver diseases, hepatocellular carcinoma, hepatic stellate cells and fibrosis, liver immunology, liver regeneration, hepatic surgery, liver transplantation, biliary tract pathophysiology, non-invasive markers of liver fibrosis, viral hepatitis.

INDEXING/ABSTRACTING

The *WJH* is now abstracted and indexed in PubMed, PubMed Central, Emerging Sources Citation Index (Web of Science), Scopus, Reference Citation Analysis, China National Knowledge Infrastructure, China Science and Technology Journal Database, and Superstar Journals Database. The 2022 edition of Journal Citation Reports® cites the 2021 Journal Citation Indicator (JCI) for *WJH* as 0.52. The *WJH*'s CiteScore for 2021 is 3.6 and Scopus CiteScore rank 2021: Hepatology is 42/70.

RESPONSIBLE EDITORS FOR THIS ISSUE

Production Editor: Yi-Xuan Cai; Production Department Director: Xiang Li; Editorial Office Director: Xiang Li.

NAME OF JOURNAL

World Journal of Hepatology

ISSN

ISSN 1948-5182 (online)

LAUNCH DATE

October 31, 2009

FREQUENCY

Monthly

EDITORS-IN-CHIEF

Nikolaos Pylsopoulos, Ke-Qin Hu, Koo Jeong Kang

EDITORIAL BOARD MEMBERS

<https://www.wjnet.com/1948-5182/editorialboard.htm>

PUBLICATION DATE

May 27, 2023

COPYRIGHT

© 2023 Baishideng Publishing Group Inc

INSTRUCTIONS TO AUTHORS

<https://www.wjnet.com/bpg/gerinfo/204>

GUIDELINES FOR ETHICS DOCUMENTS

<https://www.wjnet.com/bpg/GerInfo/287>

GUIDELINES FOR NON-NATIVE SPEAKERS OF ENGLISH

<https://www.wjnet.com/bpg/gerinfo/240>

PUBLICATION ETHICS

<https://www.wjnet.com/bpg/GerInfo/288>

PUBLICATION MISCONDUCT

<https://www.wjnet.com/bpg/gerinfo/208>

ARTICLE PROCESSING CHARGE

<https://www.wjnet.com/bpg/gerinfo/242>

STEPS FOR SUBMITTING MANUSCRIPTS

<https://www.wjnet.com/bpg/GerInfo/239>

ONLINE SUBMISSION

<https://www.f6publishing.com>



Current guidelines for diagnosis and management of hepatic involvement in hereditary hemorrhagic teleangiectasia

Luca Ielasi, Matteo Tonnini, Fabio Piscaglia, Ilaria Serio

Specialty type: Gastroenterology and hepatology

Provenance and peer review: Invited article; Externally peer reviewed.

Peer-review model: Single blind

Peer-review report's scientific quality classification

Grade A (Excellent): 0
Grade B (Very good): B, B
Grade C (Good): 0
Grade D (Fair): 0
Grade E (Poor): 0

P-Reviewer: Baysal M, Turkey; Naganuma H, Japan

Received: February 7, 2023

Peer-review started: February 7, 2023

First decision: March 22, 2023

Revised: April 4, 2023

Accepted: April 12, 2023

Article in press: April 12, 2023

Published online: May 27, 2023



Luca Ielasi, Matteo Tonnini, Fabio Piscaglia, Department of Medical and Surgical Sciences, University of Bologna, Bologna 40138, Italy

Luca Ielasi, Department of Internal Medicine, Ospedale per gli Infermi di Faenza, Faenza 48018, Italy

Matteo Tonnini, Fabio Piscaglia, Ilaria Serio, Division of Internal Medicine, Hepatobiliary and Immunoallergic Diseases, IRCCS Azienda Ospedaliero-Universitaria di Bologna, Bologna 40138, Italy

Corresponding author: Luca Ielasi, MD, Doctor, Department of Medical and Surgical Sciences, University of Bologna, Via Albertoni, 15, Bologna 40138, Italy. luca.ielasi.kr@gmail.com

Abstract

Hereditary hemorrhagic teleangiectasia (HHT), also known as Rendu-Osler-Weber syndrome, is the most common cause of hepatic vascular malformations in adults. Different vascular shunts (arteriovenous, arterioportal or portovenous) lead to different clinical manifestations. Even though no hepatic-related symptoms are reported in the majority of cases, the severity of liver disease could lead to refractory medical conditions, in some cases requiring liver transplantation. The aim of this manuscript is to provide an updated overview of the current evidence regarding the diagnosis and treatment of HHT liver involvement and liver-related complications.

Key Words: Hereditary hemorrhagic teleangiectasia; Rendu-Osler-Weber syndrome; Hepatic vascular malformations; Liver

©The Author(s) 2023. Published by Baishideng Publishing Group Inc. All rights reserved.

Core Tip: Hereditary hemorrhagic teleangiectasia (HHT) is the most common cause of hepatic vascular malformation in adults. Although liver involvement is common in HHT, most patients do not present any hepatic-related symptoms. Unfortunately, some patients have severe forms of disease with refractory medical conditions related to the hepatic vascular malformations. For those patients the only definitive treatment available at present is liver transplantation.

Citation: Ielasi L, Tonnini M, Piscaglia F, Serio I. Current guidelines for diagnosis and management of hepatic involvement in hereditary hemorrhagic teleangiectasia. *World J Hepatol* 2023; 15(5): 675-687

URL: <https://www.wjgnet.com/1948-5182/full/v15/i5/675.htm>

DOI: <https://dx.doi.org/10.4254/wjh.v15.i5.675>

INTRODUCTION

Hereditary hemorrhagic teleangiectasia (HHT) or Rendu-Osler-Weber syndrome is a rare autosomal dominant disorder characterized by mucocutaneous teleangiectases and systemic vascular malformations (VMs). HHT can be ruled in by using the Curaçao criteria (recurrent epistaxis, multiple mucosal/cutaneous teleangiectases, visceral VMs and first-degree relative with HHT); if at least 3 of these criteria are met, the diagnosis of HHT is considered to be definite (Table 1)[1,2].

Molecular genetic test is useful in order to detect gene mutations. Endoglin (ENG, on chromosome 9) and activin A receptor type II-like 1 (ACVRL1, on chromosome 12) genes are involved in approximately 90% of cases and are responsible of HHT1 and HHT2, respectively. In addition to these two genes, mutation of SMAD4 has been identified in patients with the association of juvenile polyposis and HHT (PJ-HHT syndrome, approximately 2% of cases) in which anemia is the predominant symptom due to gastrointestinal bleeding. Mutations of GDF2 and RASA-1 genes have also been described but they are extremely rare (Table 2)[3,4].

Loss of function mutations in ENG and ACVRL1 cause anomalous angiogenesis leading to VMs development[2]. One of the primary mechanisms underlying aberrant vascular endothelial growth factor (VEGF)-related angiogenesis in HHT patients appears to be the overactivation of phosphatidylinositol 3-kinase (PI3K) signaling in endothelial cells[5]. High VEGF levels drive VMs development in mouse models and its normalization suppresses progression of these anomalous vascular structures[6,7].

HHT1 is more frequent in Mediterranean countries and it is characterized by a higher incidence of pulmonary and brain VMs, while HHT2 is more frequent in Northern Europe and North America with a higher incidence of hepatic VMs[8]. No significant difference was found in age at debut of symptoms and the severity of epistaxis between patients with HHT1 and HHT2. On the other hand gastrointestinal bleeding was reported to be more common in patients with HHT1[9]. HHT2 is associated to a higher risk of symptomatic liver disease[10].

HHT represents the most common cause of congenital hepatic vascular malformations in adults, and liver involvement is a commonly observed feature in the disease (Table 2)[11-13]; the mean age at diagnosis is 48 years[14].

Whilst more than 90% of cases do not present any hepatic-related symptoms, patients affected by HHT are susceptible to developing a range of clinical condition with varying presentations depending on the type of hepatic VM[15]. In some cases, the severity of clinical conditions requires liver transplantation. Women seems to have a more frequent (female prevalence 4.5 fold higher than males) and more severe liver involvement in both HHT1 and HHT2[16].

In the following paragraphs we will discuss the diagnostic and therapeutic approach for liver involvement in HHT patients.

HEPATIC VMS CLASSIFICATION AND CLINICAL MANIFESTATIONS

Three types of hepatic VMs have been described based on liver vascular anatomy: arteriovenous (the most frequent, between hepatic artery and hepatic vein), arterioportal (between hepatic artery and portal vein) and portovenous (between portal vein and hepatic vein)[15]. These different subtypes of hepatic vascular shunting usually coexist and affect the liver diffusely[17]. HHT liver involvement is a continuous process from small teleangiectases to very large VMs; size change during follow up has been observed in 21% of patients[10].

Arteriovenous shunts could cause high output cardiac failure (HOCF), ischemic cholangitis and mesenteric ischemia. Arterioportal shunts could cause portal hypertension, but also biliary ischemia. Portovenous shunts could cause HOCF, but also portosystemic encephalopathy[15]. Generally, one of them predominates functionally, but fluctuation from a clinical condition to another is common.

HOCF is the most common complication of HHT liver involvement and it generally starts being clinically significant when intrahepatic shunt output is > 20% of cardiac output[18]. HOCF is associated to an increased risk of atrial fibrillation and the associated increased pulmonary blood flow secondary to liver VMs may lead to the development of post-capillary pulmonary arterial hypertension. Less frequently, HHT patients may develop a pre-capillary pulmonary arterial hypertension that seems to be related to the remodeling of small pulmonary arteries caused by ENG and ACVRL1 gene mutations with histologic features broadly similar to those observed in idiopathic pulmonary arterial

Table 1 Curaçao diagnostic criteria of hereditary hemorrhagic telangiectasia

Curaçao criteria	Description
Epistaxis	Spontaneous and recurrent
Teleangiectases	Multiple, at characteristic sites: Lips, oral cavity, fingers, nose
Visceral lesions	GI telangiectasia, pulmonary, hepatic, cerebral or spinal AVMs
Family history	A first degree relative with HHT
Number of criteria	HHT diagnosis
3-4	Definite
2	Possible
0-1	Unlikely

AVMs: Arteriovenous malformations; HHT: Hereditary hemorrhagic telangiectasia.

Table 2 Genes responsible for hereditary hemorrhagic telangiectasia, phenotypes and liver involvement prevalence

Gene	Protein	Location	Phenotype	Liver involvement prevalence
ENG	Endoglin	9q34.11	HHT1	7.6%-43.0%
ACVLR1	ALK1	12q13.13	HHT2	40.6%-57.6%
MADH4	Smad4	18q21.1	PJ-HHT	33.3%
GDF2	BMP9	10q11.22	HHT-like	Unknown
RASA-1	p120-RasGAP	5q14.3	CM-AVM	Unknown

ACVLR1: Activin A receptor type II-like 1; ALK1: Activin-like receptor kinase 1; BMP9: Bone morphogenetic protein 9; CM-AVM: Capillary malformation–arteriovenous malformation syndrome; GDF2: Growth differentiation factor 2; ENG: Endoglin; MADH4: Mothers against decapentaplegic homolog 4; p120-RasGAP: p120-Ras GTPase activating protein; PJ: Juvenile polyposis; RASA-1: Ras p21 protein activator 1; Smad4: Small mother against decapentaplegic.

hypertension. Right heart catheterization is essential to differentiate between the two forms[19].

Arteriovenous shunting can cause a blood steal with secondary bile ducts ischemia; this phenomenon is facilitated by the vascular anatomy of the biliary system, which derives its blood supply solely from the hepatic artery *via* the peribiliary plexus. Biliary ischemia can subsequently evolve in biliary strictures and dilations (secondary sclerosing cholangitis), secondary infection of the biliary system (infectious cholangitis), bilomas or biliary cysts (mimicking Caroli's disease), and elevation of serum alkaline phosphatase and gamma glutamyl transpeptidase. In the more severe forms, ischemia also affects hepatocytes causing hepatocellular necrosis leading to hepatic hemorrhage and bile leak[18,20].

Modification of normal liver perfusion may increase hepatocytes regenerative activity leading to development of focal nodular hyperplasia (FNH), 100 times more frequent in HHT patients than in general population, or nodular regenerative hyperplasia (NRH). In NRH the liver parenchyma undergoes a diffuse transformation into multiple regenerative nodules with hepatocytes arranged in plates, without fibrosis separating nodules.

Therefore, portal hypertension in HHT patients may be pre-hepatic, due to the increased blood flow from arterioportal VMs, or pre-sinusoidal, due to NRH (a well-known cause of non-cirrhotic intra-hepatic portal hypertension).

Hepatocellular regeneration nodules may be associated with minimal perisinusoidal and portal fibrosis which can mimic cirrhosis on imaging and lead to being diagnosed incorrectly[18,21].

This appearance is commonly defined “pseudocirrhosis” since there is no significant liver fibrosis, liver function tests are generally normal and the risk of hepatocellular carcinoma is not as increased as for liver cirrhosis[22].

Xu *et al*[23] reported that hepatic involvement in HHT and Budd-Chiari syndrome (BCS) may be linked, suggesting a shared pathogenetic mechanism characterized by vascular dysplasia and a thrombophilic condition induced by HHT that would eventually lead to BCS[24]. Nonetheless further studies are needed to evaluate the possible relationship between these two diseases.

Several disease progression predictors have been identified. Singh *et al*[25] proposed a clinical scoring system for the estimation of the probability of clinically significant liver disease in HHT patients. This score uses readily available information such as patient gender, age, hemoglobin and alkaline

phosphatase at presentation, but is currently not widely recognized and still need to be validated (Table 3).

IMAGING SCREENING AND STADIATION

Screening for liver VMs should be offered to adults with a definite or suspected diagnosis of HHT[26] and the imaging test of choice for screening is Doppler ultrasound[27] for its accuracy in detecting hepatic VMs[28], its availability, repeatability, low cost and interobserver agreement[29-31]. In addition, Doppler ultrasound allows to establish the grade of severity of liver involvement and therefore correlates with patient outcomes and predictors of clinical outcomes[27].

Regarding the follow-up of hepatic VMs there are no standardized protocols nor consensus; ultrasound is usually repeated every 1 or 2 years according to the severity of liver involvement and is generally determined case by case.

Caseltz *et al*[28] defined major and minor criteria required for the diagnosis of liver VMs in HHT by Doppler ultrasound: A dilated common hepatic artery (> 7 mm) and intrahepatic arterial hypervascularization are the two major criteria; minor criteria are either Vmax in hepatic artery > 110 cm/s, low resistivity index (RI) of the proper hepatic artery (*i.e.* < 0.60), Vmax of portal vein > 25 cm/s and/or a tortuous course of extrahepatic hepatic artery. Presence of liver VMs in HHT is defined by two major criteria or one major criterion and two minor criteria[28]. According to Buscarini *et al*[27] severity grading ranges from 0.5 to 4 (Table 4)[32].

Hepatic artery dilation > 4 mm is a very sensitive parameter to differentiate HHT patients with or without liver involvement from the very early stages (Figure 1A)[32]; despite cirrhosis and hypervascular liver tumors may cause a dilation of hepatic artery, this rarely exceeds the upper normal limit as in HHT patients.

Peripheral subcapsular spots (identified by color Doppler) with high-velocity arterial blood flow and low RI are suggestive of small peripheral VMs, which are usually found from early stage in HHT patients with liver involvement (Figure 1B)[27].

Common hepatic artery dilation is also a predictor of HOCF development in patients with liver VMs [33]. A high velocity flow with low RI in intrahepatic branches of hepatic artery is highly suggestive of intrahepatic arterioportal shunt; furthermore, hepatic artery to portal vein shunts commonly cause pulsatility of portal flow with phasic or continuous reversal (Figure 1C). Arteriovenous shunts, on the other hand, usually result in a change in the Doppler waveform of hepatic veins (from triphasic to biphasic or even continuous patterns in severe involvements)[27,32].

FNH is common in HHT patients with liver involvement, and it generally appears as an isoechoic nodular lesion in liver parenchyma.

In those cases where the liver involvement is more severe, common findings are nodular and irregular liver surface with a coarse echo-pattern, previously known as pseudocirrhosis[34], as well as portal vein and hepatic vein dilation[27,32].

Multiphase contrast-enhanced abdominal computed tomography (CT) has an excellent yield and accuracy in defining liver vascular malformations and it is easily reproducible across different centers (Figure 2), however, it does not correlate with liver VMs severity and clinical presentations and is therefore recommended only if the expertise in detecting liver VMs using Doppler US is unavailable[17, 35]. Nonetheless, it is widely used in complicated liver vascular malformation which are considered for liver transplantation[14] as it has the advantage of great accuracy in detecting biliary complications (*i.e.* necrotizing cholangitis with formation of bilomas)[32]; it is able to characterize the complexity of hepatic vascular alterations, the different types of shunts and parenchymal perfusion disorders[36,37] and it has great accuracy in differentiation between FNH from regenerative nodules[38].

Magnetic resonance imaging (MRI) of the liver shows great accuracy in characterizing focal liver lesions and in detecting liver VMs (they are better depicted on MRI angiograms and dynamic MRI images outlining a map of anomalous vessels)[39]. MRI is as accurate as multirow CT scan, with the advantage of the absence of ionizing radiations; nonetheless due its high cost and low availability it is recommended for diagnosis and follow-up of liver AVMs only when expertise in Doppler US is lacking [26,36].

The role of contrast-enhanced ultrasound (CEUS) with sulfur hexafluoride-filled microbubbles has been recently investigated in a cohort of 18 patients with HHT regarding macro and micro-circulation showing a higher percentage of hepatic VMs (especially of arterioportal shunts) than what is reported in literature[40]. However, CEUS seems to add no further information to Doppler US evaluation that still has great accuracy and sensitivity. It should also be noted that the use of sulfur hexafluoride-filled microbubbles is contraindicated in patients with right-to-left shunts and may result in an unjustified risk considering the high percentage of pulmonary VMs in HHT patients[32].

Liver biopsy is generally not necessary for diagnosis of hepatic VMs due to the increased bleeding risk related to a percutaneous procedure. Therefore, hepatic nodules in HHT patients should be characterized non-invasively when possible. If a biopsy is needed, always consider the increased risk of bleeding in HHT patients[14,26].

Table 3 Clinical Scoring Index for clinical probability of significant liver disease in hereditary hemorrhagic telangiectasia patients[25]

Criteria	Points
Age at presentation (yr)	> 47 ≤ 47
Sex	Female Male
Hb at presentation (g/dL)	< 8 8-12 12-16 > 16
ALP at presentation (IU/L)	> 300 225-300 150-224 75-149 > 75
Clinical Scoring Index	Clinical probability of significant liver disease
≤ 2	Low (0.4%-3.2%)
3-6	Intermediate (8.2%-64.1%)
≥ 7	High (82.9%-93.0%)

ALP: Alkaline phosphatase; Hb: Hemoglobin.

Table 4 Doppler ultrasound grading of hepatic vascular malformations in hereditary hemorrhagic telangiectasia patients[24]

VMs grade	Doppler US findings
0.5	HA diameter 5-6 mm and/or PFV > 80 cm/sec and/or HA RI < 0.55 and/or Peripheral hepatic hypervascularization
1	HA dilation > 6 mm (only extrahepatic) and PFV > 80 cm/sec and/or HA RI < 0.55 and/or
2	HA dilation intra- and extrahepatic and PFV > 80 cm/sec Possible flow abnormality in portal and/or hepatic veins
3	Complex changes in HA and its branches with marked flow abnormalities Flow abnormality in portal and/or hepatic veins
4	Decompensation of arteriovenous shunt with dilatation of portal and/or hepatic vein and marked flow abnormalities in both arteries and vein/s

HA: Hepatic artery; PFV: Peak flow velocity; RI: Resistivity index; US: Ultrasound; VMs: Vascular malformations.

LIVER TRANSPLANTATION

The first case of liver transplantation (LT) for HHT was reported in 1995[41]. Nowadays, LT is the recommended surgical option for severe hepatic involvement in HHT patients[26]. The main indication for LT are refractory HOCF and ischemic cholangitis (67.5% and 39.7% of cases, respectively)[42].



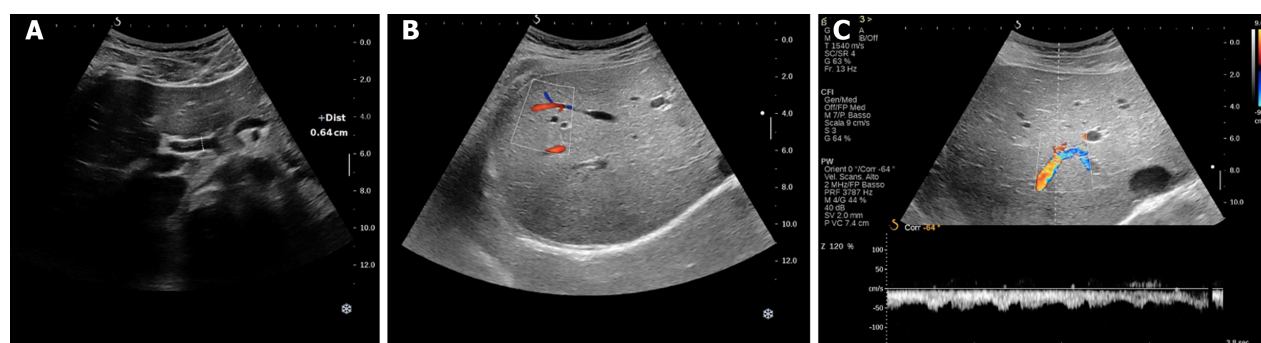

DOI: 10.4254/wjh.v15.i5.675 Copyright ©The Author(s) 2023.

Figure 1 Ultrasound findings in hereditary hemorrhagic teleangiectasia. A: Hepatic artery dilation; B: Peripheral hepatic hypervascularization; C: Pulsatile flow in right portal branch related to arteriovenous malformation.



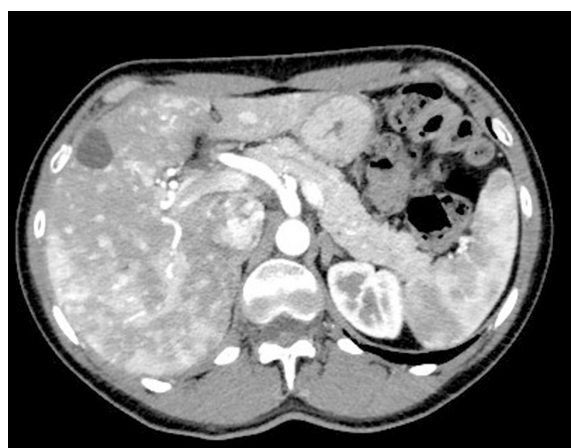

DOI: 10.4254/wjh.v15.i5.675 Copyright ©The Author(s) 2023.

Figure 2 Multiple arteriovenous malformations and enlarged hepatic artery in contrast-enhanced computed tomography scan.

A recent systematic review by Riera-Mestre *et al*[42], reported 83 cases of LT for HHT worldwide. Perioperative complications within 30 days were described in 33.7% of patients (mainly bleeding complications) and a survival rate of 88% at six years has been reported.

While ischemic cholangitis is considered an urgent indication to LT, the best timing for transplantation in a patient with HOCF has not been defined yet.

MELD score was designed for cirrhotic patients and is widely used in defining the LT waitlist priority; HHT patients are exempt from being scored and should be included and prioritized in LT waitlist regardless of MELD score[43]. Right heart catheterization should always be performed in patients with HHT being evaluated for LT, to exclude severe pulmonary hypertension; LT can be undertaken if pulmonary vascular resistance is $< 240 \text{ dynes} \cdot \text{sec} \cdot \text{cm}^{-5}$ (< 3 Woods units)[14].

LT for HHT patients constitutes a more complex surgical procedure compared to other indications for LT and is characterized by higher blood transfusion requirement and more perioperative complications.

The hepatic artery in HHT patients may be dilated, tortuous and/or aneurysmatic and arterial graft anastomosis could be more challenging. Moreover, there is a high incidence of hepatic artery thrombosis after LT (about 7% of cases) that could result in need for re-transplantation. The presence of high-flow extrahepatic arterial teleangiectases may cause an arterial steal, so an attentive stadiation of disease before transplantation and an intraoperatively ultrasound arterial flow measurement through the anastomosis are strongly suggested[42,44].

The hyperdynamic state following recipient hepatic artery dissection constitutes a potential risk of bleeding in any extrahepatic site of VMs. Fatal pulmonary bleeding has been described in two patients, so embolization of pulmonary VMs should be considered before LT[45,46].

Intrahepatic relapse of HHT lesions is a late but common event after LT. The median recurrence time is 127 mo and can occur up to 19 years after LT; the estimated cumulative risk of recurrence at 5, 10, 15 and 20 years is 0%, 16.7%, 47.9% and 87%, respectively[42,47-49]. For this reason, these patients require a life-long follow-up.

The pathophysiology of recurrence in the transplanted liver is still unclear. Presence of endothelial cells of recipient origin in the transplanted liver has been recently described[48]. Microchimerism after LT is a well-known phenomenon, but in this case the liver graft repopulation by patient endothelial cells

may lead to an aberrant angiogenesis causing the recurrence of the disease[50].

An mTOR inhibitor-based immunosuppressive regimen after LT may reduce hepatic VMs recurrence by blocking the PI3K signaling pathway[51].

ENDOVASCULAR AND SURGICAL TREATMENTS

Hepatic VMs are generally considered not suitable for endovascular or surgical approach due to the high morbidity and mortality rates.

Transarterial embolization is generally used for treating HOCF and portal hypertension. This procedure is performed in multiple stages (one to five sessions); among the several protocols proposed, the most used one consists in an initial embolization of vascular bed with a mixture of polyvinyl alcohol followed by embolization with microcoils. Arterial branches of right and left lobe have to be embolized in different sessions[52].

A peri-procedural infusion of analgesics, anti-emetics and steroids is generally advised; some authors also consider a peri- and post-procedural prophylactic antibiotic coverage[53].

The most common complications are biliary or hepatic necrosis that occur in 20%-60% of cases[53]; need for emergent LT and death is reported in up to 10% of cases[54].

Regarding the high risk of ischemic hepatic damage, transarterial embolization is generally contraindicated in patients with signs of biliary involvement[14].

There have been very few published accounts of transjugular intrahepatic portosystemic shunt (TIPS) as portal decompressive intervention. The high risk of worsening the cardiac output and the high bleeding risk related to the puncture lead to consider this treatment largely unsuccessful and so not recommended[55,56].

Hepatic artery banding and/or ligation are other potential approaches for managing HOCF due to hepatic VMs. Banding consists in the diameter reduction by one third to a half of the pre-operative diameter of common hepatic artery and potentially lobar arteries; ligation consists in closure of feeding arteries of the lobe predominantly involved by VMs.

The diameter reduction achieved with arterial banding should be sufficient to reduce liver hyperperfusion, without causing ischemic hepatobiliary damage. Banding should be guided by color Doppler ultrasound with a desired hepatic artery flow of 330 ± 80 mL/min[57]; another indirect parameter of sufficient arterial banding is the return of arterialized areas of liver surface to normal red color[58].

CT angiography is always recommended before surgery in order to investigate extra-hepatic vascular anatomy. If appropriate, collateral circulation arising from superior mesenteric or left gastric arteries could also be ligated and enlarged gastroduodenal artery banding may also be considered[58].

Based on the risk of hepatic necrosis, these procedures are contraindicated in case of significant portovenous shunting[59].

For a long time, hepatic artery ligation or banding has been used in limited number of cases due to the high rate of ischemic cholangitis and undefined long-term survival[57,60,61]. Lui *et al*[58] recently reported a series of 13 patients treated with hepatic artery ligation/banding with a low rate of peri- and post-operative complications (only two patients experienced cholangitis, who were treated conservatively), improvement of symptoms and good survival outcome (only one patient died in a median follow-up of 50 mo). Authors advise against dissecting malformed and tortuous vessels around extrahepatic biliary tract in order to reduce the risk of ischemic damage and against dividing perihepatic ligaments in order to preserve arterial flow to the liver.

Conventional hepatic surgery, like segmental resection or hemi-hepatectomy, is anecdotal[62] or reported for hepatic shunting in non-HHT patients[63] and for non VM indications in HHT patients[64, 65]. This approach could be considered in very selected patients with symptomatic disease and very large VMs localized in a single segment/lobe, but such kind of indication should be given with caution.

Considering the high complication and mortality rates, together with their palliative role, endovascular and surgical treatments are still generally not recommended and should be proposed only in severely symptomatic patients that are not transplant candidates and have failed medical therapy; these approaches should be deliberated by a multidisciplinary team and should be performed only by expert physicians in referral centers[14].

MEDICAL TREATMENTS

First-line medical treatment, such as management of anemia with iron replacement therapy or management of mild bleedings with antifibrinolytics, concerns almost all HHT patients but it is not the aim of this paper, so it will not be discussed further. At the same time, first-line medical treatment for hepatic VM-related HOCF should be evaluated and managed by physicians with expertise in that field (such as cardiologists) and it goes beyond the purpose of this paper.

Management of portal hypertension follows the same principles as in patients without HHT[66,67], but non-selective beta-blockers should be used with caution in patients with HOCF, although they still are the drugs of choice[26].

Similarly, the management of portosystemic encephalopathy follows the same principles as in cirrhotic patients without HHT (*i.e.* lactulose and rifaximin)[26,68].

Infectious complications, such as cholangitis and hepatic abscesses, generally require antibiotic therapy. Large biliary duct obstruction is uncommon in HHT patients, and endoscopic retrograde cholangiopancreatography with stenting is not indicated[26], because it seems to increase the risk of infection in ischemic ducts and the risk of hemobilia[69,70].

Over the last few decades, research has primarily focused on utilizing antiangiogenic drugs with the aim of targeting the aberrant angiogenesis causing VM formation and endothelial frailty. Several molecules have been investigated and multiple clinical trials are ongoing (such as thalidomide[71,72], tacrolimus[73], sorafenib[74], pazopanib[75,76], doxycycline[77,78] and others) with interesting results on nasal and gastrointestinal bleeding control, but the only molecule that has been studied for HOCF related to hepatic VMs is bevacizumab.

Bevacizumab is a humanized monoclonal antibody which exerts its antiangiogenic activity by inhibiting the VEGF. In 2012, its efficacy has been prospectively investigated in HHT patients with HOCF related to liver VMs resulting in a decrease cardiac output[79]; a reduced or delayed need for transplantation has also been described[80]. Bevacizumab has also demonstrated a reduction in nasal and gastrointestinal bleedings resulting in an improvement of anemia, decrease of blood transfusion need and better quality of life[81,82].

Numerous dosing schedules have been investigated, but the most common dose for initiation was 5 mg/kg every 2 wk for a total of 6 injections; infusion duration should be of at least 30 min (first administration should be given in at least 60 min to assess patient drug tolerance)[79]. Despite a high inter-patient bleeding-free interval, almost all patients relapse after a year of discontinuation of bevacizumab and they may require maintenance therapy or may repeat a new administration cycle that could become lifelong[83]. To date, there are no prospective studies concerning maintenance therapy; the dosing schedule should therefore be determined based on patient response and tolerance[81,83].

Similarly, the safety of long-term bevacizumab administration has not been prospectively evaluated. However, it could be inferred indirectly from prolonged administration of the drug for other indication.

The most frequent adverse events are generally mild and infusion-related, such as headache, nausea and vomiting, asthenia, abdominal pain, muscle pain, diarrhea and rash[79].

A major concern among drug-related adverse events is addressed to arterial hypertension, venous thrombosis and hemoptysis from pulmonary VMs[81,84]. Therefore, it is crucial to assess patients prothrombotic conditions prior to starting therapy with bevacizumab, and pulmonary VMs screening and treatment should be performed according to guidelines as for every HHT patient. Other potentially serious adverse events are gastrointestinal perforation and proteinuria[84]. Since a delay in wound healing has been reported during antiangiogenic treatment, it is recommended to stop bevacizumab 6-8 wk before surgery and to restart it only if wounds are totally healed.

Bevacizumab is contraindicated in patients with severe arteriopathy, a history of ischemic complications, recent deep vein thrombosis (< 6 mo) or recent severe infection (< 1 mo) and should be used with caution in patients with non-post-capillary pulmonary hypertension[85]. It is also contraindicated in pregnancy, so effective contraceptive measures should be adopted by women in childbearing age during treatment and for six months after discontinuation[85].

A recent international expert consensus paper suggests a monitoring protocol for HHT patients treated with bevacizumab which consists in regular clinical examination (blood pressure measurement, epistaxis monitoring, blood transfusion require recording, adverse events collection) laboratory (blood cell count, liver and kidney function, ferritin, proteinuria) and scheduled echocardiography with cardiac index measurement[85].

To date, there is not sufficient available evidence from randomized control trials and bevacizumab is not market-authorized for HHT, but international expert consensus recommends considering intravenous bevacizumab for severe and refractory nasal and/or gastrointestinal bleeding and for HOCF secondary to hepatic VMs not sufficiently responder to first-line medical therapy[26,85,86]. Based on the rates of minimal or partial response to bevacizumab and the recurrence after drug discontinuation, intravenous bevacizumab should be considered as a potential “bridge” therapy to LT.

CONCLUSION

Liver involvement is very common in HHT patients and hepatologists should be aware of this condition and the available diagnostic and prognostic tools. Fortunately, clinically significant liver disease is uncommon, but its management could be challenging. Liver transplantation remains the only curative treatment for these patients. Endovascular and surgical approaches should be avoided in patients with liver VMs. Bevacizumab has shown promising results, but it should be used with caution and only in referral centers.

FOOTNOTES

Author contributions: Ielasi L and Tonnini M conceived the manuscript, reviewed the literature and wrote the original draft; Serio I reviewed and edited the manuscript; Piscaglia F supervised; all authors read and agreed to the published version of the manuscript.

Conflict-of-interest statement: All authors declare no conflict of interest.

Open-Access: This article is an open-access article that was selected by an in-house editor and fully peer-reviewed by external reviewers. It is distributed in accordance with the Creative Commons Attribution NonCommercial (CC BY-NC 4.0) license, which permits others to distribute, remix, adapt, build upon this work non-commercially, and license their derivative works on different terms, provided the original work is properly cited and the use is non-commercial. See: <https://creativecommons.org/licenses/by-nc/4.0/>

Country/Territory of origin: Italy

ORCID number: Luca Ielasi 0000-0003-4162-2319; Fabio Piscaglia 0000-0001-8264-1845; Ilaria Serio 0000-0002-6676-4148.

S-Editor: Ma YJ

L-Editor: A

P-Editor: Cai YX

REFERENCES

- 1 Shovlin CL, Guttmacher AE, Buscarini E, Faughnan ME, Hyland RH, Westermann CJ, Kjeldsen AD, Plauchu H. Diagnostic criteria for hereditary hemorrhagic telangiectasia (Rendu-Osler-Weber syndrome). *Am J Med Genet* 2000; **91**: 66-67 [PMID: 10751092 DOI: 10.1002/(sici)1096-8628(20000306)91:1<66::aid-ajmg12>3.0.co;2-p]
- 2 McDonald J, Woercherchak-Donahue W, VanSant Webb C, Whitehead K, Stevenson DA, Bayrak-Toydemir P. Hereditary hemorrhagic telangiectasia: genetics and molecular diagnostics in a new era. *Front Genet* 2015; **6**: 1 [PMID: 25674101 DOI: 10.3389/fgene.2015.00001]
- 3 Hernandez F, Huether R, Carter L, Johnston T, Thompson J, Gossage JR, Chao E, Elliott AM. Mutations in RASA1 and GDF2 identified in patients with clinical features of hereditary hemorrhagic telangiectasia. *Hum Genome Var* 2015; **2**: 15040 [PMID: 27081547 DOI: 10.1038/hgv.2015.40]
- 4 Viteri-Noël A, González-García A, Patier JL, Fabregate M, Bara-Ledesma N, López-Rodríguez M, Gómez Del Olmo V, Manzano L. Hereditary Hemorrhagic Telangiectasia: Genetics, Pathophysiology, Diagnosis, and Management. *J Clin Med* 2022; **11** [PMID: 36079173 DOI: 10.3390/jcm11175245]
- 5 Iriarte A, Figueras A, Cerdà P, Mora JM, Jucglà A, Penín R, Viñals F, Riera-Mestre A. PI3K (Phosphatidylinositol 3-Kinase) Activation and Endothelial Cell Proliferation in Patients with Hemorrhagic Hereditary Telangiectasia Type 1. *Cells* 2019; **8** [PMID: 31450639 DOI: 10.3390/cells8090971]
- 6 Thalagott JH, Dos-Santos-Luis D, Hosman AE, Martin S, Lamandé N, Bracquart D, Srun S, Galaris G, de Boer HC, Tual-Chalot S, Kroon S, Arthur HM, Cao Y, Snijder RJ, Disch F, Mager JJ, Rabelink TJ, Mummery CL, Raymond K, Lebrin F. Decreased Expression of Vascular Endothelial Growth Factor Receptor 1 Contributes to the Pathogenesis of Hereditary Hemorrhagic Telangiectasia Type 2. *Circulation* 2018; **138**: 2698-2712 [PMID: 30571259 DOI: 10.1161/CIRCULATIONAHA.117.033062]
- 7 Han C, Choe SW, Kim YH, Acharya AP, Keselowsky BG, Sorg BS, Lee YJ, Oh SP. VEGF neutralization can prevent and normalize arteriovenous malformations in an animal model for hereditary hemorrhagic telangiectasia 2. *Angiogenesis* 2014; **17**: 823-830 [PMID: 24957885 DOI: 10.1007/s10456-014-9436-3]
- 8 Sánchez-Martínez R, Iriarte A, Mora-Luján JM, Patier JL, López-Wolf D, Ojeda A, Torralba MA, Juyol MC, Gil R, Añón S, Salazar-Mendiguchía J, Riera-Mestre A; RiHHTa Investigators of the Rare Diseases Working Group from the Spanish Society of Internal Medicine. Current HHT genetic overview in Spain and its phenotypic correlation: data from RiHHTa registry. *Orphanet J Rare Dis* 2020; **15**: 138 [PMID: 32503579 DOI: 10.1186/s13023-020-01422-8]
- 9 Kjeldsen AD, Møller TR, Brusgaard K, Vase P, Andersen PE. Clinical symptoms according to genotype amongst patients with hereditary haemorrhagic telangiectasia. *J Intern Med* 2005; **258**: 349-355 [PMID: 16164574 DOI: 10.1111/j.1365-2796.2005.01555.x]
- 10 Buscarini E, Leandro G, Conte D, Danesino C, Daina E, Manfredi G, Lupinacci G, Brambilla G, Menozzi F, De Grazia F, Gazzaniga P, Inama G, Bonardi R, Blotta P, Forner P, Olivieri C, Perna A, Grosso M, Pongiglione G, Boccardi E, Pagella F, Rossi G, Zambelli A. Natural history and outcome of hepatic vascular malformations in a large cohort of patients with hereditary hemorrhagic telangiectasia. *Dig Dis Sci* 2011; **56**: 2166-2178 [PMID: 21290179 DOI: 10.1007/s10620-011-1585-2]
- 11 Letteboer TG, Mager JJ, Snijder RJ, Koeleman BP, Lindhout D, Ploos van Amstel JK, Westermann CJ. Genotype-phenotype relationship in hereditary haemorrhagic telangiectasia. *J Med Genet* 2006; **43**: 371-377 [PMID: 16155196 DOI: 10.1136/jmg.2005.035451]
- 12 Lesca G, Olivieri C, Burnichon N, Pagella F, Carette MF, Gilbert-Dussardier B, Goizet C, Roume J, Rabilloud M, Saurin JC, Cottin V, Honnorat J, Coulet F, Giraud S, Calender A, Danesino C, Buscarini E, Plauchu H; French-Italian-Rendu-HHT network. Genotype-phenotype correlations in hereditary hemorrhagic telangiectasia: data from the French-Italian HHT network. *Genet Med* 2007; **9**: 14-22 [PMID: 17224686 DOI: 10.1097/gim.0b013e31802d8373]
- 13 Jelsig AM, Kjeldsen A, Christensen LL, Bertelsen B, Karstensen JG, Brusgaard K, Torring PM. Hereditary haemorrhagic

- telangiectasia in Danish patients with pathogenic variants in SMAD4: a nationwide study. *J Med Genet* 2022 [PMID: 36038259 DOI: 10.1136/jmg-2022-108766]
- 14 **European Association for the Study of the Liver.** EASL Clinical Practice Guidelines: Vascular diseases of the liver. *J Hepatol* 2016; **64**: 179-202 [PMID: 26516032 DOI: 10.1016/j.jhep.2015.07.040]
 - 15 **Khalid SK, Garcia-Tsao G.** Hepatic vascular malformations in hereditary hemorrhagic telangiectasia. *Semin Liver Dis* 2008; **28**: 247-258 [PMID: 18814078 DOI: 10.1055/s-0028-1085093]
 - 16 **Mora-Luján JM, Iriarte A, Alba E, Sánchez-Corral MA, Cerdà P, Cruellas F, Ordi Q, Corbella X, Ribas J, Castellote J, Riera-Mestre A.** Gender differences in hereditary hemorrhagic telangiectasia severity. *Orphanet J Rare Dis* 2020; **15**: 63 [PMID: 32122373 DOI: 10.1186/s13023-020-1337-5]
 - 17 **Wu JS, Saluja S, Garcia-Tsao G, Chong A, Henderson KJ, White RI Jr.** Liver involvement in hereditary hemorrhagic telangiectasia: CT and clinical findings do not correlate in symptomatic patients. *AJR Am J Roentgenol* 2006; **187**: W399-W405 [PMID: 16985112 DOI: 10.2214/AJR.05.1068]
 - 18 **Buscarini E, Plauchu H, Garcia Tsao G, White RI Jr, Sabbà C, Miller F, Saurin JC, Pelage JP, Lesca G, Marion MJ, Perna A, Faughnan ME.** Liver involvement in hereditary hemorrhagic telangiectasia: consensus recommendations. *Liver Int* 2006; **26**: 1040-1046 [PMID: 17032403 DOI: 10.1111/j.1478-3231.2006.01340.x]
 - 19 **Vorselaars VM, Velthuis S, Snijder RJ, Vos JA, Mager JJ, Post MC.** Pulmonary hypertension in hereditary haemorrhagic telangiectasia. *World J Cardiol* 2015; **7**: 230-237 [PMID: 26015855 DOI: 10.4330/wjc.v7.i5.230]
 - 20 **Garcia-Tsao G.** Liver involvement in hereditary hemorrhagic telangiectasia (HHT). *J Hepatol* 2007; **46**: 499-507 [PMID: 17239481 DOI: 10.1016/j.jhep.2006.12.008]
 - 21 **Buscarini E, Danesino C, Plauchu H, de Fazio C, Olivieri C, Brambilla G, Menozzi F, Reduzzi L, Blotta P, Gazzaniga P, Pagella F, Grosso M, Pongiglione G, Cappiello J, Zambelli A.** High prevalence of hepatic focal nodular hyperplasia in subjects with hereditary hemorrhagic telangiectasia. *Ultrasound Med Biol* 2004; **30**: 1089-1097 [PMID: 15550313 DOI: 10.1016/j.ultrasmedbio.2004.08.004]
 - 22 **Cooney T, Sweeney EC, Coll R, Grealley M.** 'Pseudocirrhosis' in hereditary haemorrhagic telangiectasia. *J Clin Pathol* 1977; **30**: 1134-1141 [PMID: 203609 DOI: 10.1136/jcp.30.12.1134]
 - 23 **Xu BG, Liang J, Jia KF, Han T.** Liver cirrhosis in a patient with hepatic hereditary hemorrhagic telangiectasia and Budd-Chiari syndrome: a case report. *BMC Gastroenterol* 2020; **20**: 169 [PMID: 32493237 DOI: 10.1186/s12876-020-01311-1]
 - 24 **Shovlin CL, Sulaiman NL, Govani FS, Jackson JE, Begbie ME.** Elevated factor VIII in hereditary haemorrhagic telangiectasia (HHT): association with venous thromboembolism. *Thromb Haemost* 2007; **98**: 1031-1039 [PMID: 18000608]
 - 25 **Singh S, Swanson KL, Hathcock MA, Kremers WK, Pallanch JF, Krowka MJ, Kamath PS.** Identifying the presence of clinically significant hepatic involvement in hereditary haemorrhagic telangiectasia using a simple clinical scoring index. *J Hepatol* 2014; **61**: 124-131 [PMID: 24607625 DOI: 10.1016/j.jhep.2014.02.028]
 - 26 **Faughnan ME, Mager JJ, Hetts SW, Palda VA, Lang-Robertson K, Buscarini E, Deslandres E, Kasthuri RS, Lausman A, Poetker D, Ratjen F, Chesnutt MS, Clancy M, Whitehead KJ, Al-Samkari H, Chakinala M, Conrad M, Cortes D, Crocione C, Darling J, de Gussem E, Derksen C, Dupuis-Girod S, Foy P, Geisthoff U, Gossage JR, Hammill A, Heimdal K, Henderson K, Iyer VN, Kjeldsen AD, Komiyama M, Korenblatt K, McDonald J, McMahon J, McWilliams J, Meek ME, Mei-Zahav M, Olitsky S, Palmer S, Pantalone R, Piccirillo JF, Plahn B, Porteous MEM, Post MC, Radovanovic I, Rochon PJ, Rodriguez-Lopez J, Sabba C, Serra M, Shovlin C, Sprecher D, White AJ, Winship I, Zarrabeitia R.** Second International Guidelines for the Diagnosis and Management of Hereditary Hemorrhagic Telangiectasia. *Ann Intern Med* 2020; **173**: 989-1001 [PMID: 32894695 DOI: 10.7326/M20-1443]
 - 27 **Buscarini E, Danesino C, Olivieri C, Lupinacci G, De Grazia F, Reduzzi L, Blotta P, Gazzaniga P, Pagella F, Grosso M, Pongiglione G, Buscarini L, Plauchu H, Zambelli A.** Doppler ultrasonographic grading of hepatic vascular malformations in hereditary hemorrhagic telangiectasia -- results of extensive screening. *Ultraschall Med* 2004; **25**: 348-355 [PMID: 15368138 DOI: 10.1055/s-2004-813549]
 - 28 **Caseltz M, Bahr MJ, Bleck JS, Chavan A, Manns MP, Wagner S, Gebel M.** Sonographic criteria for the diagnosis of hepatic involvement in hereditary hemorrhagic telangiectasia (HHT). *Hepatology* 2003; **37**: 1139-1146 [PMID: 12717395 DOI: 10.1053/jhep.2003.50197]
 - 29 **Buscarini E, Buscarini L, Danesino C, Piantanida M, Civardi G, Quaretti P, Rossi S, Di Stasi M, Silva M.** Hepatic vascular malformations in hereditary hemorrhagic telangiectasia: Doppler sonographic screening in a large family. *J Hepatol* 1997; **26**: 111-118 [PMID: 9148001 DOI: 10.1016/s0168-8278(97)80017-7]
 - 30 **Naganuma H, Ishida H, Niizawa M, Igarashi K, Shioya T, Masamune O.** Hepatic involvement in Osler-Weber-Rendu disease: findings on pulsed and color Doppler sonography. *AJR Am J Roentgenol* 1995; **165**: 1421-1425 [PMID: 7484577 DOI: 10.2214/ajr.165.6.7484577]
 - 31 **Buscarini E, Gebel M, Ocran K, Manfredi G, Del Vecchio Blanco G, Stefanov R, Olivieri C, Danesino C, Zambelli A.** Interobserver agreement in diagnosing liver involvement in hereditary hemorrhagic telangiectasia by Doppler ultrasound. *Ultrasound Med Biol* 2008; **34**: 718-725 [PMID: 18207308 DOI: 10.1016/j.ultrasmedbio.2007.11.007]
 - 32 **Buscarini E, Gandolfi S, Alicante S, Londoni C, Manfredi G.** Liver involvement in hereditary hemorrhagic telangiectasia. *Abdom Radiol (NY)* 2018; **43**: 1920-1930 [PMID: 29987403 DOI: 10.1007/s00261-018-1671-4]
 - 33 **Cusumano LR, Tesoriero JA, Wilsen CB, Sayre J, Quirk M, McWilliams JP.** Predictors of heart failure symptoms in hereditary hemorrhagic telangiectasia patients with hepatic arteriovenous malformations. *Orphanet J Rare Dis* 2021; **16**: 478 [PMID: 34794458 DOI: 10.1186/s13023-021-02109-4]
 - 34 **Sharma VK, Howden CW.** Gastrointestinal and hepatic manifestations of hereditary hemorrhagic telangiectasia. *Dig Dis* 1998; **16**: 169-174 [PMID: 9618136 DOI: 10.1159/000016861]
 - 35 **Cavel A, Bleuzen A, Bertrand P, Patat F, Cottier JP.** Comparison between Doppler ultrasonography and multiphase multidetector-row computed tomography in the detection of liver involvement in Rendu-Osler disease: An analysis of 62 patients. *Diagn Interv Imaging* 2016; **97**: 451-459 [PMID: 26972282 DOI: 10.1016/j.diii.2014.01.023]
 - 36 **Scardapane A, Stabile Ianora A, Sabbà C, Moschetta M, Suppressa P, Castorani L, Angelelli G.** Dynamic 4D MR

- angiography vs multislice CT angiography in the evaluation of vascular hepatic involvement in hereditary haemorrhagic telangiectasia. *Radiol Med* 2012; **117**: 29-45 [PMID: 21643641 DOI: 10.1007/s11547-011-0688-3]
- 37 **Memeo M**, Stabile Ianora AA, Scardapane A, Buonamico P, Sabbà C, Angelelli G. Hepatic involvement in hereditary hemorrhagic telangiectasia: CT findings. *Abdom Imaging* 2004; **29**: 211-220 [PMID: 15290948 DOI: 10.1007/s00261-003-0101-3]
 - 38 **Dioguardi Burgio M**, Ronot M, Salvaggio G, Vilgrain V, Brancatelli G. Imaging of Hepatic Focal Nodular Hyperplasia: Pictorial Review and Diagnostic Strategy. *Semin Ultrasound CT MR* 2016; **37**: 511-524 [PMID: 27986170 DOI: 10.1053/j.sult.2016.08.001]
 - 39 **Milot L**, Kamaoui I, Gautier G, Pilleul F. Hereditary-hemorrhagic telangiectasia: one-step magnetic resonance examination in evaluation of liver involvement. *Gastroenterol Clin Biol* 2008; **32**: 677-685 [PMID: 18757148 DOI: 10.1016/j.gcb.2008.04.033]
 - 40 **Schelker RC**, Barreiros AP, Hart C, Herr W, Jung EM. Macro- and microcirculation patterns of intrahepatic blood flow changes in patients with hereditary hemorrhagic telangiectasia. *World J Gastroenterol* 2017; **23**: 486-495 [PMID: 28210085 DOI: 10.3748/wjg.v23.i3.486]
 - 41 **Bauer T**, Britton P, Lomas D, Wight DG, Friend PJ, Alexander GJ. Liver transplantation for hepatic arteriovenous malformation in hereditary haemorrhagic telangiectasia. *J Hepatol* 1995; **22**: 586-590 [PMID: 7650340 DOI: 10.1016/0168-8278(95)80455-2]
 - 42 **Riera-Mestre A**, Cerdà P, Guzmán YC, Iriarte A, Torroella A, Mora-Luján JM, Castellote J, Hessheimer A, Fondevila C, Lladó L. Perioperative Complications and Long-Term Follow-Up of Liver Transplantation in Hemorrhagic Hereditary Telangiectasia: Report of Three Cases and Systematic Review. *J Clin Med* 2022; **11** [PMID: 36233492 DOI: 10.3390/jcm11195624]
 - 43 **Garcia-Tsao G**, Gish RG, Punch J. Model for end-stage liver disease (MELD) exception for hereditary hemorrhagic telangiectasia. *Liver Transpl* 2006; **12**: S108-S109 [PMID: 17123286 DOI: 10.1002/Lt.20978]
 - 44 **Maggi U**, Conte G, Nita G, Gatti S, Paone G, Caccamo L, Lauro R, Dondossola D, Buscarini E, Rossi G. Arterial anastomosis in liver transplantation for Rendu-Osler-Weber disease: two case reports. *Transplant Proc* 2013; **45**: 2689-2691 [PMID: 24034025 DOI: 10.1016/j.transproceed.2013.07.018]
 - 45 **Giacomoni A**, De Carlis L, Sammartino C, Lauterio A, Osio C, Slim A, Rondinara G, Forti D. Right hemiliver transplants from living donors: report of 10 cases. *Transplant Proc* 2004; **36**: 516-517 [PMID: 15110576 DOI: 10.1016/j.transproceed.2004.02.018]
 - 46 **Aseni P**, Vertemati M, Minola E, Bonacina E. Massive haemoptysis after living donor liver transplantation. *J Clin Pathol* 2003; **56**: 876-878 [PMID: 14600139 DOI: 10.1136/jcp.56.11.876]
 - 47 **Dupuis-Girod S**, Chesnais AL, Ginon I, Dumortier J, Saurin JC, Finet G, Decullier E, Marion D, Plauchu H, Boillot O. Long-term outcome of patients with hereditary hemorrhagic telangiectasia and severe hepatic involvement after orthotopic liver transplantation: a single-center study. *Liver Transpl* 2010; **16**: 340-347 [PMID: 20209594 DOI: 10.1002/Lt.21990]
 - 48 **Dumortier J**, Dupuis-Girod S, Valette PJ, Valent A, Guillaud O, Saurin JC, Hervieu V, Robinson P, Plauchu H, Paliard P, Boillot O, Scoazec JY. Recurrence of Hereditary Hemorrhagic Telangiectasia After Liver Transplantation: Clinical Implications and Physiopathological Insights. *Hepatology* 2019; **69**: 2232-2240 [PMID: 30549294 DOI: 10.1002/hep.30424]
 - 49 **Sabbà C**, Gallitelli M, Longo A, Cariati M, Angelelli G. Orthotopic liver transplantation and hereditary hemorrhagic telangiectasia: do hepatic vascular malformations relapse? *J Hepatol* 2004; **41**: 687-689 [PMID: 15464255 DOI: 10.1016/j.jhep.2004.06.007]
 - 50 **Hove WR**, van Hoek B, Bajema IM, Ringers J, van Krieken JH, Lagaij EL. Extensive chimerism in liver transplants: vascular endothelium, bile duct epithelium, and hepatocytes. *Liver Transpl* 2003; **9**: 552-556 [PMID: 12783394 DOI: 10.1053/jlts.2003.50116]
 - 51 **Castellote J**, Mora Luján JM, Riera-Mestre A. Letter to the Editor: mTOR-Inhibitor-Based Immunosuppression Following Liver Transplantation for Hereditary Hemorrhagic Telangiectasia. *Hepatology* 2020; **71**: 762-763 [PMID: 31330053 DOI: 10.1002/hep.30870]
 - 52 **Chavan A**, Galanski M, Wagner S, Caselitz M, Schlitt HJ, Gratz KF, Manns M. Hereditary hemorrhagic telangiectasia: effective protocol for embolization of hepatic vascular malformations--experience in five patients. *Radiology* 1998; **209**: 735-739 [PMID: 9844667 DOI: 10.1148/radiology.209.3.9844667]
 - 53 **Chavan A**, Luthe L, Gebel M, Barg-Hock H, Seifert H, Raab R, Kirchhoff T, Schmuck B. Complications and clinical outcome of hepatic artery embolisation in patients with hereditary haemorrhagic telangiectasia. *Eur Radiol* 2013; **23**: 951-957 [PMID: 23111819 DOI: 10.1007/s00330-012-2694-9]
 - 54 **Whiting JH Jr**, Korzenik JR, Miller FJ Jr, Pollack JS, White RI Jr. Fatal outcome after embolotherapy for hepatic arteriovenous malformations of the liver in two patients with hereditary hemorrhagic telangiectasia. *J Vasc Interv Radiol* 2000; **11**: 855-858 [PMID: 10928521 DOI: 10.1016/s1051-0443(07)61800-4]
 - 55 **Lee JY**, Korzenik JR, DeMasi R, Lih-Brody L, White RI Jr. Transjugular intrahepatic portosystemic shunts in patients with hereditary hemorrhagic telangiectasia: failure to palliate gastrointestinal bleeding. *J Vasc Interv Radiol* 1998; **9**: 994-997 [PMID: 9840048 DOI: 10.1016/s1051-0443(98)70439-7]
 - 56 **Cura MA**, Postoak D, Speeg KV, Vasan R. Transjugular intrahepatic portosystemic shunt for variceal hemorrhage due to recurrent of hereditary hemorrhagic telangiectasia in a liver transplant. *J Vasc Interv Radiol* 2010; **21**: 135-139 [PMID: 19926494 DOI: 10.1016/j.jvir.2009.09.009]
 - 57 **Koscielny A**, Willinek WA, Hirner A, Wolff M. Treatment of high output cardiac failure by flow-adapted hepatic artery banding (FHAB) in patients with hereditary hemorrhagic telangiectasia. *J Gastrointest Surg* 2008; **12**: 872-876 [PMID: 18027057 DOI: 10.1007/s11605-007-0411-9]
 - 58 **Liu ZC**, Lu XF, Yang H, Liu HD, Song X, Ning SL, Xu YF, Chen YX. Clinical Outcomes of Patients with Severe Hepatic Hereditary Hemorrhagic Telangiectasia After Banding of the Hepatic Artery and Banding/Ligation of Branches of the Hepatic Artery. *Eur J Vasc Endovasc Surg* 2016; **51**: 594-601 [PMID: 26WJH-15-6750 DOI: 10.1016/j.ejvs.2015.12.020]
 - 59 **Garcia-Tsao G**, Korzenik JR, Young L, Henderson KJ, Jain D, Byrd B, Pollak JS, White RI Jr. Liver disease in patients

- with hereditary hemorrhagic telangiectasia. *N Engl J Med* 2000; **343**: 931-936 [PMID: [11006369](#) DOI: [10.1056/NEJM200009283431305](#)]
- 60 **Song X**, Chen HQ, Chen YX, Cheng Y, Qu CQ, Liu EY, Guo S, Xu KS, Niu J, Shou NH. Individualized management of hepatic diseases in hereditary hemorrhagic telangiectasia. *Am Surg* 2011; **77**: 281-285 [PMID: [21375837](#)]
 - 61 **Zieren J**, Büttemeyer R, Müller JM. [Adjustable "banding" of the hepatic artery in treatment of shunt-induced heart failure in Osler-Rendu-Weber disease]. *Chirurg* 1998; **69**: 639-641 [PMID: [9676367](#) DOI: [10.1007/s001040050468](#)]
 - 62 **Xiang J**, Xie W, Zhang C, Wang H. Right hemihepatectomy combined with ligation of the common hepatic artery and gastroduodenal artery for the treatment of intrahepatic HHT: A case report. *Front Surg* 2022; **9**: 900297 [PMID: [36017509](#) DOI: [10.3389/fsurg.2022.900297](#)]
 - 63 **Schmalz MJ**, Radhakrishnan K. Vascular anomalies associated with hepatic shunting. *World J Gastroenterol* 2020; **26**: 6582-6598 [PMID: [33268948](#) DOI: [10.3748/wjg.v26.i42.6582](#)]
 - 64 **Petrovic I**, Pavlek G, Romic M, Grgic D, Romic I. Rupture of suppurated liver hematoma into the anterior abdominal wall in a patient with Rendu-Osler-Weber syndrome. *Cir Cir* 2020; **88**: 66-70 [PMID: [33284276](#) DOI: [10.24875/CIRU.20000342](#)]
 - 65 **Gaujoux S**, Bucau M, Ronot M, Paradis V, Vilgrain V, Belghiti J. Liver resection in patients with hepatic hereditary hemorrhagic telangiectasia. *Dig Surg* 2013; **30**: 410-414 [PMID: [24217369](#) DOI: [10.1159/000351446](#)]
 - 66 **European Association for the Study of the Liver**. EASL Clinical Practice Guidelines for the management of patients with decompensated cirrhosis. *J Hepatol* 2018; **69**: 406-460 [PMID: [29653741](#) DOI: [10.1016/j.jhep.2018.03.024](#)]
 - 67 **de Franchis R**, Bosch J, Garcia-Tsao G, Reiberger T, Ripoll C; Baveno VII Faculty. Baveno VII - Renewing consensus in portal hypertension. *J Hepatol* 2022; **76**: 959-974 [PMID: [35120736](#) DOI: [10.1016/j.jhep.2021.12.022](#)]
 - 68 **European Association for the Study of the Liver**. EASL Clinical Practice Guidelines on the management of hepatic encephalopathy. *J Hepatol* 2022; **77**: 807-824 [PMID: [35724930](#) DOI: [10.1016/j.jhep.2022.06.001](#)]
 - 69 **Costa Macedo T**, Maldonado R, Valente A, Palma R, Raimundo M, Liberato M, Távora I, Alexandrino P, Carneiro de Moura M. Hemobilia in hereditary hemorrhagic telangiectasia: an unusual complication of endoscopic retrograde cholangiopancreatography. *Endoscopy* 2003; **35**: 531-533 [PMID: [12783354](#) DOI: [10.1055/s-2003-39659](#)]
 - 70 **Hayashi S**, Baba Y, Ueno K, Nakajo M. Small arteriovenous malformation of the common bile duct causing hemobilia in a patient with hereditary hemorrhagic telangiectasia. *Cardiovasc Intervent Radiol* 2008; **31** Suppl 2: S131-S134 [PMID: [18027022](#) DOI: [10.1007/s00270-007-9098-2](#)]
 - 71 **Invernizzi R**, Quaglia F, Klersy C, Pagella F, Ornati F, Chu F, Matti E, Spinozzi G, Plumitallo S, Grignani P, Olivieri C, Bastia R, Bellistri F, Danesino C, Benazzo M, Balduini CL. Efficacy and safety of thalidomide for the treatment of severe recurrent epistaxis in hereditary haemorrhagic telangiectasia: results of a non-randomised, single-centre, phase 2 study. *Lancet Haematol* 2015; **2**: e465-e473 [PMID: [26686256](#) DOI: [10.1016/S2352-3026\(15\)00195-7](#)]
 - 72 **Baysal M**, Ümit EG, Kırkızlar HO, Özdöver AC, Demir AM. Thalidomide for the Management of Bleeding Episodes in Patients with Hereditary Hemorrhagic Telangiectasia: Effects on Epistaxis Severity Score and Quality of Life. *Türk J Haematol* 2019; **36**: 43-47 [PMID: [29880465](#) DOI: [10.4274/tjh.galenos.2018.2018.0190](#)]
 - 73 **Hessels J**, Kroon S, Boerman S, Nelissen RC, Grutters JC, Snijder RJ, Lebrin F, Post MC, Mummery CL, Mager JJ. Efficacy and Safety of Tacrolimus as Treatment for Bleeding Caused by Hereditary Hemorrhagic Telangiectasia: An Open-Label, Pilot Study. *J Clin Med* 2022; **11** [PMID: [36142926](#) DOI: [10.3390/jcm11185280](#)]
 - 74 **Kim YH**, Kim MJ, Choe SW, Sprecher D, Lee YJ, P Oh S. Selective effects of oral antiangiogenic tyrosine kinase inhibitors on an animal model of hereditary hemorrhagic telangiectasia. *J Thromb Haemost* 2017; **15**: 1095-1102 [PMID: [28339142](#) DOI: [10.1111/jth.13683](#)]
 - 75 **Faughnan ME**, Gossage JR, Chakinala MM, Oh SP, Kasthuri R, Hughes CCW, McWilliams JP, Parambil JG, Vozoris N, Donaldson J, Paul G, Berry P, Sprecher DL. Pazopanib may reduce bleeding in hereditary hemorrhagic telangiectasia. *Angiogenesis* 2019; **22**: 145-155 [PMID: [30191360](#) DOI: [10.1007/s10456-018-9646-1](#)]
 - 76 **Parambil JG**, Gossage JR, McCrae KR, Woodard TD, Menon KVN, Timmerman KL, Pederson DP, Sprecher DL, Al-Samkari H. Pazopanib for severe bleeding and transfusion-dependent anemia in hereditary hemorrhagic telangiectasia. *Angiogenesis* 2022; **25**: 87-97 [PMID: [34292451](#) DOI: [10.1007/s10456-021-09807-4](#)]
 - 77 **McWilliams JP**, Majumdar S, Kim GH, Lee J, Seals K, Tangchaiburana S, Gilbert S, Duckwiler GR. North American Study for the Treatment of Recurrent Epistaxis with Doxycycline: The NOSTRIL trial. *J Thromb Haemost* 2022; **20**: 1115-1125 [PMID: [35108451](#) DOI: [10.1111/jth.15662](#)]
 - 78 **Thompson KP**, Sykes J, Chandakkar P, Marambaud P, Vozoris NT, Marchuk DA, Faughnan ME. Randomized, double-blind, placebo-controlled, crossover trial of oral doxycycline for epistaxis in hereditary hemorrhagic telangiectasia. *Orphanet J Rare Dis* 2022; **17**: 405 [PMID: [36344987](#) DOI: [10.1186/s13023-022-02539-8](#)]
 - 79 **Dupuis-Girod S**, Ginon I, Saurin JC, Marion D, Guillot E, Decullier E, Roux A, Carette MF, Gilbert-Dussardier B, Hatron PY, Lacombe P, Lorcerie B, Rivière S, Corre R, Giraud S, Bailly S, Pintaud G, Ternant D, Valette PJ, Plauchu H, Faure F. Bevacizumab in patients with hereditary hemorrhagic telangiectasia and severe hepatic vascular malformations and high cardiac output. *JAMA* 2012; **307**: 948-955 [PMID: [22396517](#) DOI: [10.1001/jama.2012.250](#)]
 - 80 **Mitchell A**, Adams LA, MacQuillan G, Tibballs J, vanden Driesen R, Delriviere L. Bevacizumab reverses need for liver transplantation in hereditary hemorrhagic telangiectasia. *Liver Transpl* 2008; **14**: 210-213 [PMID: [18236396](#) DOI: [10.1002/lt.21417](#)]
 - 81 **Al-Samkari H**, Kasthuri RS, Parambil JG, Albitar HA, Almodallal YA, Vázquez C, Serra MM, Dupuis-Girod S, Wilsen CB, McWilliams JP, Fountain EH, Gossage JR, Weiss CR, Latif MA, Issachar A, Mei-Zahav M, Meek ME, Conrad M, Rodriguez-Lopez J, Kuter DJ, Iyer VN. An international, multicenter study of intravenous bevacizumab for bleeding in hereditary hemorrhagic telangiectasia: the InHIBIT-Bleed study. *Haematologica* 2021; **106**: 2161-2169 [PMID: [32675221](#) DOI: [10.3324/haematol.2020.261859](#)]
 - 82 **Al-Samkari H**. Hereditary hemorrhagic telangiectasia: systemic therapies, guidelines, and an evolving standard of care. *Blood* 2021; **137**: 888-895 [PMID: [33171488](#) DOI: [10.1182/blood.2020008739](#)]
 - 83 **Albitar HAH**, Almodallal Y, Gallo De Moraes A, O'Brien E, Choby GW, Pruthi RK, Stokken JK, Kamath PS, Cajigas HR, DuBrock HM, Krowka MJ, Iyer VN. Intravenous Bevacizumab in Hereditary Hemorrhagic Telangiectasia-Related

- Bleeding and High-Output Cardiac Failure: Significant Inter-Individual Variability in the Need for Maintenance Therapy. *Mayo Clin Proc* 2020; **95**: 1604-1612 [PMID: [32753135](#) DOI: [10.1016/j.mayocp.2020.03.001](#)]
- 84 **Buscarini E**, Botella LM, Geisthoff U, Kjeldsen AD, Mager HJ, Pagella F, Suppressa P, Zarrabeitia R, Dupuis-Girod S, Shovlin CL; VASCERN-HHT. Safety of thalidomide and bevacizumab in patients with hereditary hemorrhagic telangiectasia. *Orphanet J Rare Dis* 2019; **14**: 28 [PMID: [30717761](#) DOI: [10.1186/s13023-018-0982-4](#)]
- 85 **Dupuis-Girod S**, Shovlin CL, Kjeldsen AD, Mager HJ, Sabba C, Droegge F, Fargeton AE, Fialla AD, Gandolfi S, Hermann R, Lenato GM, Manfredi G, Post MC, Rennie C, Suppressa P, Sure U; ePag group, Buscarini E. European Reference Network for Rare Vascular Diseases (VASCERN): When and how to use intravenous bevacizumab in Hereditary Haemorrhagic Telangiectasia (HHT)? *Eur J Med Genet* 2022; **65**: 104575 [PMID: [35940549](#) DOI: [10.1016/j.ejmg.2022.104575](#)]
- 86 **Stillo F**, Mattassi R, Diociaiuti A, Neri I, Baraldini V, Dalmonte P, Amato B, Ametrano O, Amico G, Bianchini G, Campisi C, Cattaneo E, Causin F, Cavalli R, Colletti G, Corbeddu M, Coppo P, DE Fiores A, DI Giuseppe P, El Hachem M, Esposito F, Fulcheri E, Gandolfo C, Grussu F, Guglielmo A, Leuzzi M, Manunza F, Moneghini L, Monzani N, Nicodemi E, Occella C, Orso M, Pagella F, Paolantonio G, Pasetti F, Rollo M, Ruggiero F, Santecchia L, Spaccini L, Taurino M, Vaghi M, Vercellio G, Zama M, Zocca A, Aguglia M, Castronovo EL, DE Lorenzi E, Fontana E, Gusson E, Lanza J, Lizzio R, Mancardi MM, Rosina E. Guidelines for Vascular Anomalies by the Italian Society for the study of Vascular Anomalies (SISAV). *Int Angiol* 2022; **41**: 1-130 [PMID: [35546136](#) DOI: [10.23736/S0392-9590.22.04902-1](#)]



Published by **Baishideng Publishing Group Inc**
7041 Koll Center Parkway, Suite 160, Pleasanton, CA 94566, USA

Telephone: +1-925-3991568

E-mail: bpgoffice@wjgnet.com

Help Desk: <https://www.f6publishing.com/helpdesk>

<https://www.wjgnet.com>

