

World Journal of *Clinical Cases*

World J Clin Cases 2021 June 6; 9(16): 3796-4115



REVIEW

- 3796 COVID-19 and the digestive system: A comprehensive review
Wang MK, Yue HY, Cai J, Zhai YJ, Peng JH, Hui JF, Hou DY, Li WP, Yang JS

MINIREVIEWS

- 3814 COVID-19 impact on the liver
Baroiu L, Dumitru C, Iancu A, Leşe AC, Drăgănescu M, Baroiu N, Anghel L
- 3826 Xenogeneic stem cell transplantation: Research progress and clinical prospects
Jiang LL, Li H, Liu L

ORIGINAL ARTICLE**Case Control Study**

- 3838 Histopathological classification and follow-up analysis of chronic atrophic gastritis
Wang YK, Shen L, Yun T, Yang BF, Zhu CY, Wang SN

Retrospective Study

- 3848 Effectiveness of sharp recanalization of superior vena cava-right atrium junction occlusion
Wu XW, Zhao XY, Li X, Li JX, Liu ZY, Huang Z, Zhang L, Sima CY, Huang Y, Chen L, Zhou S
- 3858 Management and outcomes of surgical patients with intestinal Behçet's disease and Crohn's disease in southwest China
Zeng L, Meng WJ, Wen ZH, Chen YL, Wang YF, Tang CW
- 3869 Clinical and radiological outcomes of dynamic cervical implant arthroplasty: A 5-year follow-up
Zou L, Rong X, Liu XJ, Liu H

Observational Study

- 3880 Differential analysis revealing APOC1 to be a diagnostic and prognostic marker for liver metastases of colorectal cancer
Shen HY, Wei FZ, Liu Q

Randomized Clinical Trial

- 3895 Comparison of white-light endoscopy, optical-enhanced and acetic-acid magnifying endoscopy for detecting gastric intestinal metaplasia: A randomized trial
Song YH, Xu LD, Xing MX, Li KK, Xiao XG, Zhang Y, Li L, Xiao YJ, Qu YL, Wu HL

CASE REPORT

- 3908** Snapping wrist due to bony prominence and tenosynovitis of the first extensor compartment: A case report
Hu CJ, Chow PC, Tzeng IS
- 3914** Massive retroperitoneal hematoma as an acute complication of retrograde intrarenal surgery: A case report
Choi T, Choi J, Min GE, Lee DG
- 3919** Internal fixation and unicompartamental knee arthroplasty for an elderly patient with patellar fracture and anteromedial osteoarthritis: A case report
Nan SK, Li HF, Zhang D, Lin JN, Hou LS
- 3927** Haemangiomas in the urinary bladder: Two case reports
Zhao GC, Ke CX
- 3936** Endoscopic diagnosis and treatment of an appendiceal mucocele: A case report
Wang TT, He JJ, Zhou PH, Chen WW, Chen CW, Liu J
- 3943** Diagnosis and spontaneous healing of asymptomatic renal allograft extra-renal pseudo-aneurysm: A case report
Xu RF, He EH, Yi ZX, Li L, Lin J, Qian LX
- 3951** Rehabilitation and pharmacotherapy of neuromyelitis optica spectrum disorder: A case report
Wang XJ, Xia P, Yang T, Cheng K, Chen AL, Li XP
- 3960** Undifferentiated intimal sarcoma of the pulmonary artery: A case report
Li X, Hong L, Huo XY
- 3966** Chest pain in a heart transplant recipient: A case report
Chen YJ, Tsai CS, Huang TW
- 3971** Successful management of therapy-refractory pseudoachalasia after Ivor Lewis esophagectomy by bypassing colonic pull-up: A case report
Flemming S, Lock JF, Hankir M, Reimer S, Petritsch B, Germer CT, Seyfried F
- 3979** Old unreduced obturator dislocation of the hip: A case report
Li WZ, Wang JJ, Ni JD, Song DY, Ding ML, Huang J, He GX
- 3988** Laterally spreading tumor-like primary rectal mucosa-associated lymphoid tissue lymphoma: A case report
Wei YL, Min CC, Ren LL, Xu S, Chen YQ, Zhang Q, Zhao WJ, Zhang CP, Yin XY
- 3996** Coronary artery aneurysm combined with myocardial bridge: A case report
Ye Z, Dong XF, Yan YM, Luo YK
- 4001** Thoracoscopic diagnosis of traumatic pericardial rupture with cardiac hernia: A case report
Wu YY, He ZL, Lu ZY

- 4007** Delayed diagnosis and comprehensive treatment of cutaneous tuberculosis: A case report
Gao LJ, Huang ZH, Jin QY, Zhang GY, Gao MX, Qian JY, Zhu SX, Yu Y
- 4016** Rapidly progressing primary pulmonary lymphoma masquerading as lung infectious disease: A case report and review of the literature
Jiang JH, Zhang CL, Wu QL, Liu YH, Wang XQ, Wang XL, Fang BM
- 4024** Asymptomatic carbon dioxide embolism during transoral vestibular thyroidectomy: A case report
Tang JX, Wang L, Nian WQ, Tang WY, Xiao JY, Tang XX, Liu HL
- 4032** Transient immune hepatitis as post-coronavirus disease complication: A case report
Drăgănescu AC, Săndulescu O, Bilașco A, Kouris C, Streinu-Cercel A, Luminos M, Streinu-Cercel A
- 4040** Acute inferior myocardial infarction in a young man with testicular seminoma: A case report
Scafa-Udriste A, Popa-Fotea NM, Bataila V, Calmac L, Dorobantu M
- 4046** Asymptomatic traumatic rupture of an intracranial dermoid cyst: A case report
Zhang MH, Feng Q, Zhu HL, Lu H, Ding ZX, Feng B
- 4052** Parotid mammary analogue secretory carcinoma: A case report and review of literature
Min FH, Li J, Tao BQ, Liu HM, Yang ZJ, Chang L, Li YY, Liu YK, Qin YW, Liu WW
- 4062** Liver injury associated with the use of selective androgen receptor modulators and post-cycle therapy: Two case reports and literature review
Koller T, Vrbova P, Meciarova I, Molcan P, Smitka M, Adamcova Selcanova S, Skladany L
- 4072** Spinal epidural abscess due to coinfection of bacteria and tuberculosis: A case report
Kim C, Lee S, Kim J
- 4081** Rare complication of inflammatory bowel disease-like colitis from glycogen storage disease type 1b and its surgical management: A case report
Lui FCW, Lo OSH
- 4090** Thymosin as a possible therapeutic drug for COVID-19: A case report
Zheng QN, Xu MY, Gan FM, Ye SS, Zhao H
- 4095** Arrhythmogenic right ventricular cardiomyopathy characterized by recurrent syncope during exercise: A case report
Wu HY, Cao YW, Gao TJ, Fu JL, Liang L
- 4104** Delayed pseudoaneurysm formation of the carotid artery following the oral cavity injury in a child: A case report
Chung BH, Lee MR, Yang JD, Yu HC, Hong YT, Hwang HP
- 4110** Atezolizumab-induced anaphylactic shock in a patient with hepatocellular carcinoma undergoing immunotherapy: A case report
Bian LF, Zheng C, Shi XL

ABOUT COVER

Editorial Board Member of *World Journal of Clinical Cases*, Gwo-Ping Jong, FCCP, MD, MHSc, PhD, Associate Professor, Department of Public Health, Chung Shan Medical University, Taichung 40201, Taiwan. cgp8009@yahoo.com.tw

AIMS AND SCOPE

The primary aim of *World Journal of Clinical Cases (WJCC, World J Clin Cases)* is to provide scholars and readers from various fields of clinical medicine with a platform to publish high-quality clinical research articles and communicate their research findings online.

WJCC mainly publishes articles reporting research results and findings obtained in the field of clinical medicine and covering a wide range of topics, including case control studies, retrospective cohort studies, retrospective studies, clinical trials studies, observational studies, prospective studies, randomized controlled trials, randomized clinical trials, systematic reviews, meta-analysis, and case reports.

INDEXING/ABSTRACTING

The *WJCC* is now indexed in Science Citation Index Expanded (also known as SciSearch®), Journal Citation Reports/Science Edition, Scopus, PubMed, and PubMed Central. The 2020 Edition of Journal Citation Reports® cites the 2019 impact factor (IF) for *WJCC* as 1.013; IF without journal self cites: 0.991; Ranking: 120 among 165 journals in medicine, general and internal; and Quartile category: Q3. The *WJCC*'s CiteScore for 2019 is 0.3 and Scopus CiteScore rank 2019: General Medicine is 394/529.

RESPONSIBLE EDITORS FOR THIS ISSUE

Production Editor: Yan-Xia Xing, Production Department Director: Yun-Xiaoqian Wu, Editorial Office Director: Jin-Lai Wang.

NAME OF JOURNAL

World Journal of Clinical Cases

ISSN

ISSN 2307-8960 (online)

LAUNCH DATE

April 16, 2013

FREQUENCY

Thrice Monthly

EDITORS-IN-CHIEF

Dennis A Bloomfield, Sandro Vento, Bao-Gan Peng

EDITORIAL BOARD MEMBERS

<https://www.wjgnet.com/2307-8960/editorialboard.htm>

PUBLICATION DATE

June 6, 2021

COPYRIGHT

© 2021 Baishideng Publishing Group Inc

INSTRUCTIONS TO AUTHORS

<https://www.wjgnet.com/bpg/gerinfo/204>

GUIDELINES FOR ETHICS DOCUMENTS

<https://www.wjgnet.com/bpg/GerInfo/287>

GUIDELINES FOR NON-NATIVE SPEAKERS OF ENGLISH

<https://www.wjgnet.com/bpg/gerinfo/240>

PUBLICATION ETHICS

<https://www.wjgnet.com/bpg/GerInfo/288>

PUBLICATION MISCONDUCT

<https://www.wjgnet.com/bpg/gerinfo/208>

ARTICLE PROCESSING CHARGE

<https://www.wjgnet.com/bpg/gerinfo/242>

STEPS FOR SUBMITTING MANUSCRIPTS

<https://www.wjgnet.com/bpg/GerInfo/239>

ONLINE SUBMISSION

<https://www.f6publishing.com>

Parotid mammary analogue secretory carcinoma: A case report and review of literature

Feng-He Min, Jia Li, Bo-Qiang Tao, Hui-Min Liu, Zhi-Jing Yang, Lu Chang, Yu-Yang Li, Ying-Kun Liu, Yi-Wen Qin, Wei-Wei Liu

ORCID number: Feng-He Min 0000-0002-8115-3302; Jia Li 0000-0003-1561-3793; Bo-Qiang Tao 0000-0002-6172-3267; Hui-Min Liu 0000-0002-7100-0484; Zhi-Jing Yang 0000-0001-6271-9043; Lu Chang 0000-0002-8233-6776; Yu-Yang Li 0000-0001-6622-5032; Ying-Kun Liu 0000-0001-9640-1228; Yi-Wen Qin 0000-0002-5024-0323; Wei-Wei Liu 0000-0001-5082-8963.

Author contributions: Min FH and Li J contributed equally to this work; Tao BQ, Liu HM, Yang ZJ, Chang L, Li YY, Liu YK, and Qin YW collected and analyzed the data; Min FH and Li J prepared the manuscript; Liu WW, Min FH, and Li J revised and drafted this manuscript; Liu WW provided the funding support in the study; All authors read and approved the final manuscript.

Supported by International Science and Technology Cooperation Project of Jilin Province Science and Technology Department, China, No. 20200801077GH; Science and Technology Project of Jilin Provincial Department of Finance, China, No. JCSZ2019378-8; Jilin Provincial Development and Reform Commission Project, China, No. 2019C051-5.

Informed consent statement:
Informed written consent was

Feng-He Min, Jia Li, Bo-Qiang Tao, Hui-Min Liu, Zhi-Jing Yang, Lu Chang, Ying-Kun Liu, Wei-Wei Liu, Department of Oral and Maxillofacial Surgery, Hospital of Stomatology, Jilin University, Changchun 130021, Jilin Province, China

Feng-He Min, Bo-Qiang Tao, Hui-Min Liu, Zhi-Jing Yang, Lu Chang, Yu-Yang Li, Ying-Kun Liu, Wei-Wei Liu, Jilin Provincial Key Laboratory of Tooth Development and Bone Remodeling, Changchun 130021, Jilin Province, China

Yu-Yang Li, Department of Oral Implant, Hospital of Stomatology, Jilin University, Changchun 130021, Jilin Province, China

Yi-Wen Qin, Department of Stomatology, Chongqing Medical University, Chongqing 400016, China

Corresponding author: Wei-Wei Liu, PhD, Chief Physician, Professor, Department of Oral and Maxillofacial Surgery, Hospital of Stomatology, Jilin University, No. 1500 Qinghua Road, Changchun 130021, Jilin Province, China. liuweiw@jlu.edu.cn

Abstract

BACKGROUND

Mammary analogue secretory carcinoma (MASC) is a rare low-grade malignant salivary gland tumor. The morphological and immunohistochemical features of MASC closely resemble those of breast secretory carcinoma. The key characteristics of the lesion are a lack of pain and slow growth. There is no obvious specificity in the clinical manifestations and imaging features. The diagnosis of the disease mainly depends on the detection of the MASC-specific *ETV6-NTRK3* fusion gene.

CASE SUMMARY

This report describes a rare case of a 32-year-old male patient who presented with a gradually growing lesion that was initially diagnosed as breast-like secretory carcinoma of the right parotid gland. Imaging and histological investigations were used to overcome the diagnostic difficulties. The lesion was managed with right parotidectomy, facial nerve preservation, biological patch implantation to restore the resulting defect, and postoperative radiotherapy. On postoperative follow-up, the patient reported a mild facial deformity with no complications, signs of facial paralysis, or Frey's syndrome.

obtained from the patient to publish this report and any accompanying images.

Conflict-of-interest statement: The authors declare that they have no conflicts of interest.

CARE Checklist (2016) statement:

The authors have read the CARE Checklist (2016), and the manuscript was prepared and revised according to the CARE Checklist (2016).

Open-Access: This article is an open-access article that was selected by an in-house editor and fully peer-reviewed by external reviewers. It is distributed in accordance with the Creative Commons Attribution NonCommercial (CC BY-NC 4.0) license, which permits others to distribute, remix, adapt, build upon this work non-commercially, and license their derivative works on different terms, provided the original work is properly cited and the use is non-commercial. See: <http://creativecommons.org/licenses/by-nc/4.0/>

Manuscript source: Unsolicited manuscript

Specialty type: Medicine, research and experimental

Country/Territory of origin: China

Peer-review report's scientific quality classification

Grade A (Excellent): 0
Grade B (Very good): B, B
Grade C (Good): 0
Grade D (Fair): 0
Grade E (Poor): 0

Received: January 18, 2021

Peer-review started: January 18, 2021

First decision: February 11, 2021

Revised: February 17, 2021

Accepted: March 13, 2021

Article in press: March 13, 2021

Published online: June 6, 2021

P-Reviewer: Grawish ME

S-Editor: Fan JR

L-Editor: Filipodia

P-Editor: Wu YXJ

CONCLUSION

The imaging and histological diagnostic challenges for MASC are discussed.

Key Words: Mammary analogue secretory carcinoma; Salivary gland; Immunohistochemistry; Total lobectomy of right parotid gland; Case report

©The Author(s) 2021. Published by Baishideng Publishing Group Inc. All rights reserved.

Core Tip: Mammary analogue secretory carcinoma is a rare low-grade malignant salivary gland tumor. The morphological and immunohistochemical features of mammary analogue secretory carcinoma closely resemble those of breast secretory carcinoma. The key characteristics of the lesion are a lack of pain and slow growth. There is no obvious specificity in the clinical manifestations and imaging features. The diagnosis of this disease is particularly difficult. This report describes a rare case of a 32-year-old male patient who presented with a gradually growing lesion that was initially diagnosed as breast-like secretory carcinoma of the right parotid gland. Imaging and histological investigations were used to overcome the diagnostic difficulties.

Citation: Min FH, Li J, Tao BQ, Liu HM, Yang ZJ, Chang L, Li YY, Liu YK, Qin YW, Liu WW. Parotid mammary analogue secretory carcinoma: A case report and review of literature. *World J Clin Cases* 2021; 9(16): 4052-4062

URL: <https://www.wjgnet.com/2307-8960/full/v9/i16/4052.htm>

DOI: <https://dx.doi.org/10.12998/wjcc.v9.i16.4052>

INTRODUCTION

Mammary analogue secretory carcinoma (MASC) is a rare malignant tumor of the salivary glands that mainly occurs in the parotid gland, followed by the submandibular gland, minor salivary gland, and accessory parotid gland[1,2]. The clinical manifestations of MASC are a lack of pain and a slowly growing solid mass. The clinical features and imaging specificities are relatively weak; therefore, the tumor may be misdiagnosed[3,4]. Skálová *et al*[5] investigated various salivary gland tumors and reported that although MASC has similarities to acinar cell carcinoma (AciCC), the two are separate entities with dissimilar histological characteristics. In addition, the diagnosis of the disease depends on the detection of the MASC-specific *ETV6-NTRK3* fusion gene[6]. Currently, the pathogenesis of MASC is unclear. Chiose *et al*[7] reported discontinuous p63-positive cells, which are non-neoplastic basal cells, around the tumor cells and cysts, suggesting that MASC may originate from the ductal epithelium. On the other hand, Connor *et al*[8] reported an occasional local involvement of medium-sized ducts in some tumors, indicating that MASC is more likely to originate from striated ducts. Mariano *et al*[9] believed that MASC is a lipid-rich tumor containing large lipid droplets encapsulated by adipophilin or adipocyte differentiation-related protein, suggesting that MASC may have lactation-like characteristics. In this article, we report a rare case of a 32-year-old male patient who presented with a gradually growing lesion that was initially diagnosed as breast-like secretory carcinoma of the right parotid gland. Imaging and histological investigations were used to overcome the diagnostic difficulties. The lesion was managed with right parotidectomy, facial nerve preservation, restoration of the defect, and postoperative radiotherapy.

CASE PRESENTATION

Chief complaints

Two-year history of a painless mass under his right ear.



History of present illness

The 32-year-old male patient visited the Department of Oral and Maxillofacial Surgery, Hospital of Stomatology, Jilin University, China with a 2-year history of a painless mass under his right ear. The lesion had gradually increased in size. The patient reported no pain, facial paralysis, or posture-related issues.

History of past illness

The patient had no history of hypertension, heart disease, diabetes, smoking, or drinking. He denied a history of surgery.

Personal and family history

The patient denied a relevant family history.

Physical examination

The clinical examination revealed a mobile and palpable mass (2.0 cm × 1.5 cm) in the right subauricular area with the superior and inferior boundaries extending 1.5 cm under the zygomatic arch and 2 cm above the superior margin of the mandibular angle, respectively.

Laboratory examinations

Laboratory examination showed no obvious abnormality.

Imaging examinations

Ultrasonography revealed the right parotid gland had a physiological shape and size (2.0 cm × 4.0 cm × 1.5 cm), and a heterogeneous mixed-echo light mass approximately 2.0 cm × 1.2 cm was observed in the lower pole. The boundary was clear, showing strong echoes with strips and dots (Figure 1A).

Magnetic resonance imaging (MRI) showed a circular abnormal signal for the right parotid gland, with an iso-low signal for T1-weighted image. In addition, T2 fat compression, diffusion-weighted imaging, and apparent diffusion coefficient images resulted in high signals. The edge of the focus was smooth, and the largest slice was 1.34 cm. The initial MRI results suggested a cystic or benign tumor of the parotid gland (Figures 1B and C).

FINAL DIAGNOSIS

The patient was diagnosed with MASC of the right parotid gland.

TREATMENT

The tumor section was solid and brownish red in color with an obvious cystic component and yellowish green fluid (Video 1). The capsule was incomplete, with an unclear boundary. There was no obvious adhesion to the surrounding tissues, and the tumor was clearly separate from the facial nerve branches. Histopathological analysis confirmed the cystic nature of the lesion.

The cystic wall epithelium showed scattered papillary hyperplasia and epithelial nests. The cell volume was small and microcapsules could be observed between cells (Figure 2). Further immunohistochemical staining showed: S-100 (+), Mammaglobin (MMG) (+), Cytokeratin (CK) 5/6 (+), CK7 (+), CK8 (+), Vimentin (Vim) (+), smooth muscle actin (SMA) (-), scattered p63 (+), discovered on gastrointestinal stromal tumor-1 (DOG-1) (-), calponin (-), and a Ki-67 positive rate of 2%. The histopathological analysis confirmed the diagnosis of a breast-like secreting malignancy of the parotid gland (Figures 3 and 4).

According to the treatment principles for salivary gland tumors^[10,11], ipsilateral parotidectomy was performed. We chose the maxillofacial approach, drawing lines along the tragus, bypassing the earlobe downward to the tip of the mastoid, parallel to the posterior edge of the ascending branch to the mandibular angle, 2.0 cm forward parallel to the inferior edge of the mandible, as for the preangular level (Figure 5A), incision of the skin, subcutaneous, platysma muscle, complete resection of the superficial and deep lobes of the parotid gland, and preservation of the facial nerve (Figure 5B). Because the facial nerve was not closely associated with the tumor, the

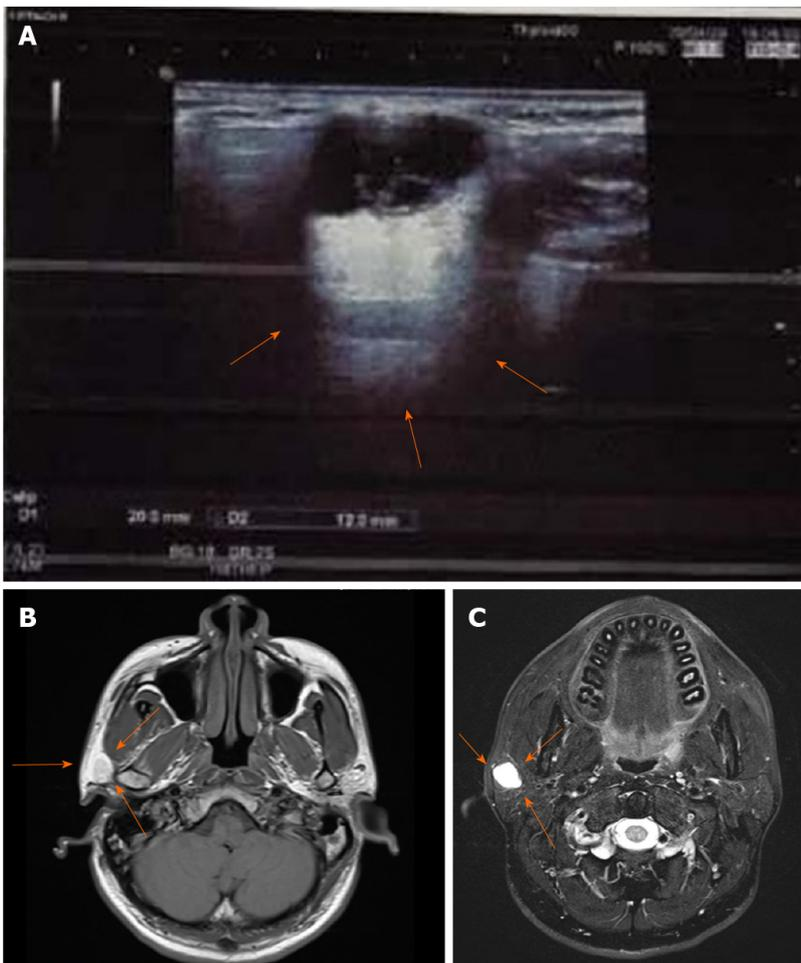

Figure 1 Radiological results for the lesion. A: Ultrasonic examination showing a clear boundary with strong echoes of strips and dots (arrows); B: Magnetic resonance imaging results for the lesion showing iso-low signals for T1; C: High signals for the T2 fat compression.

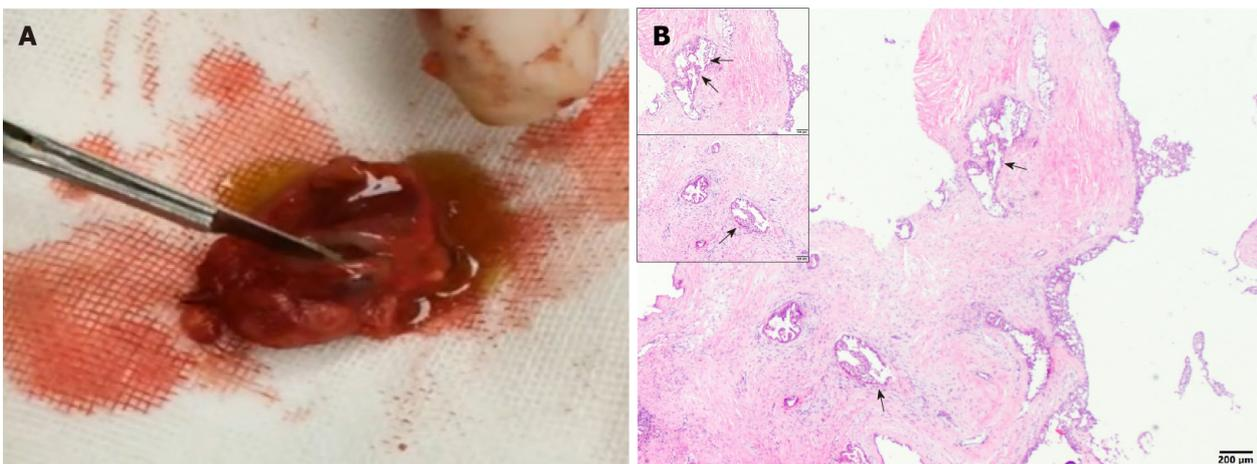

Figure 2 Clinical and histological examinations of the tumor tissues. A: A section of the tumor, showing a solid, brownish red, cystic, mass with yellowish green liquid; B: The histological examination of the lesion showing the cystic components, areas of the cyst wall epithelium, and papillary hyperplasia to the cyst cavity (indicated using black arrows).

nerve was preserved. A biological patch (ZH-BIO, Ltd, Yantai, China) was implanted at the surgical site to restore the local sunken deformity and prevent the development of Frey's syndrome. The patient was followed up and received postoperative radiotherapy to prevent recurrence (Figures 5C).

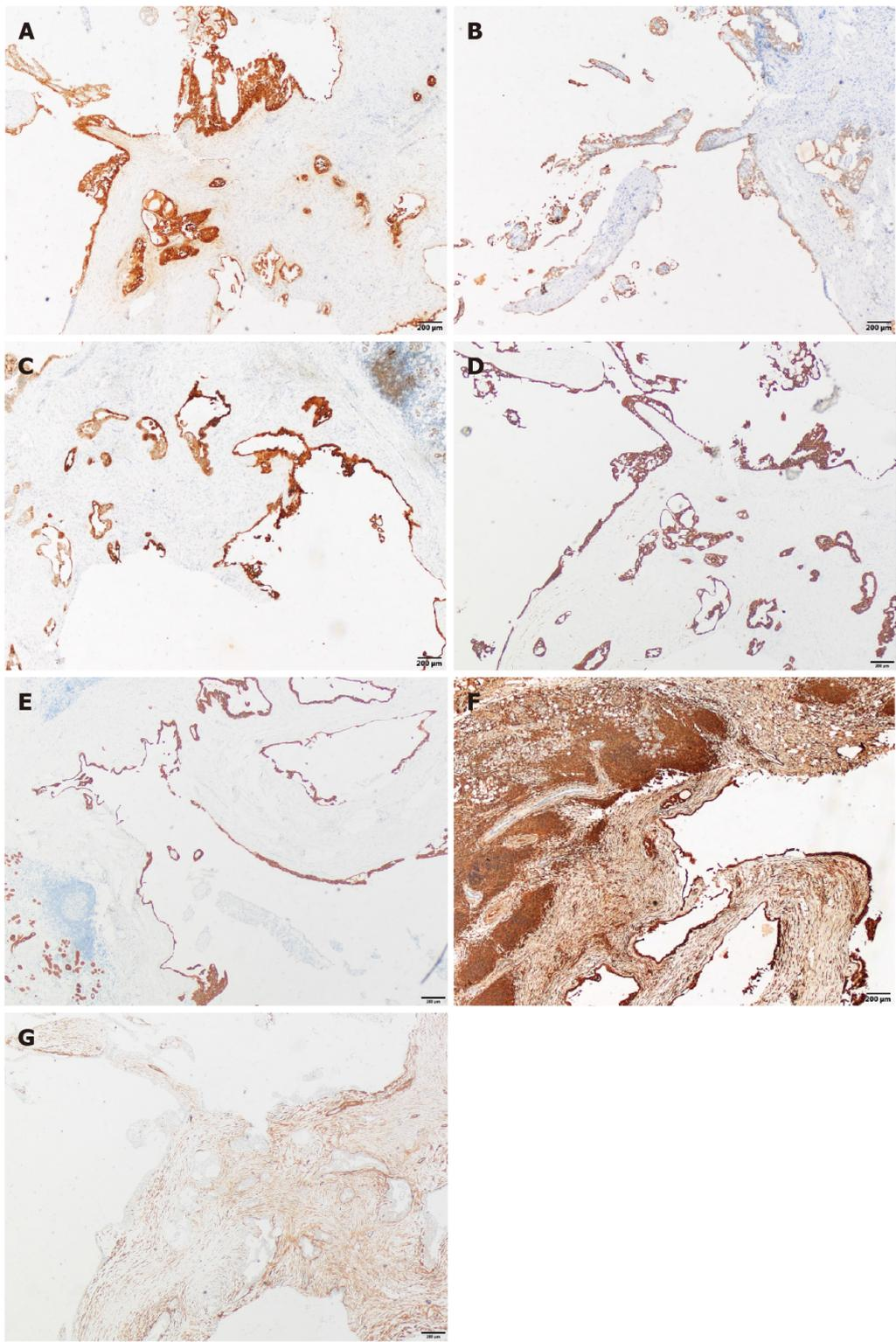

Figure 3 Immunohistochemical staining (×40). A: Immunostaining for S-100; B: Immunostaining for Mammaglobin; C: Immunostaining for Cytokeratin (CK) 5/6; D: Immunostaining for CK7; E: CK8 (+); F: Vimentin (+); G: Immunostaining for Smooth Muscle Actin.

OUTCOME AND FOLLOW-UP

The patient fully recovered and reported no complications or the development of Frey's syndrome. All the incisions healed properly without affecting the secretion of the left parotid gland. The right side of the patient's face was slightly sunken compared to the left side. The facial and auriculotemporal nerves were well preserved, and there were no symptoms of facial paralysis. At the 6 mo postoperative follow-up, the clinical examination revealed no signs or symptoms of recurrence.

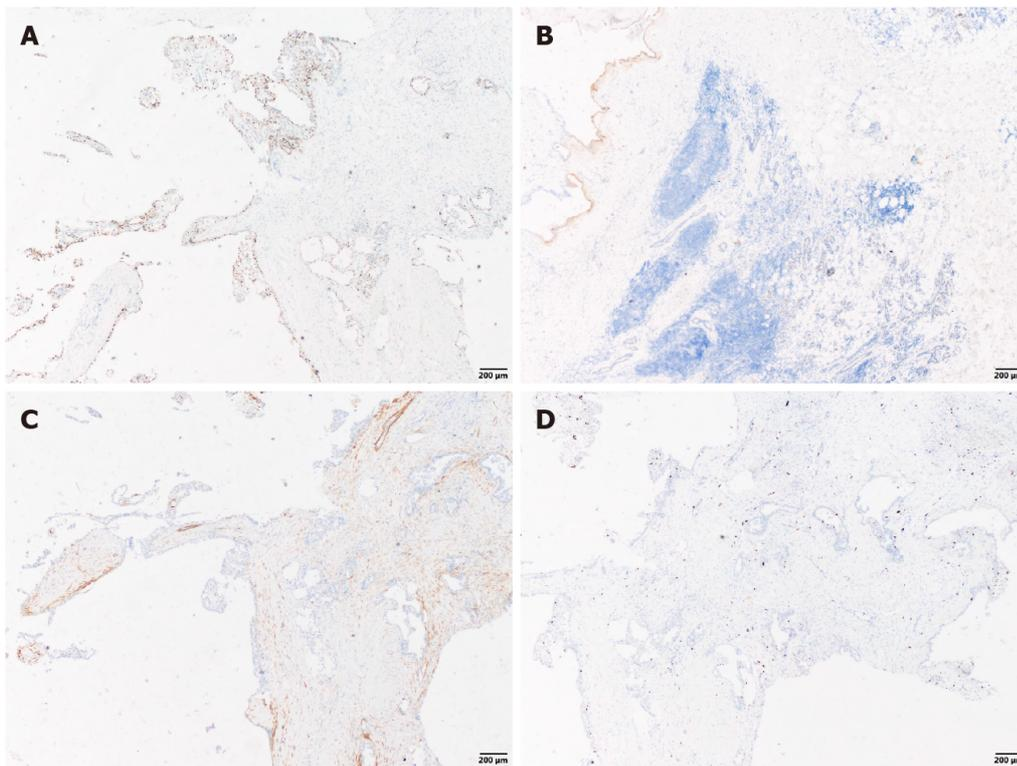

Figure 4 Immunohistochemical staining (×40). A: Immunostaining for scattered P63; B: Immunostaining for discovered on Gastrointestinal Stromal tumor-1; C: Immunostaining for Calponin; D: Immunostaining for Ki-67.

DISCUSSION

This article reports a rare case of a gradually growing MASC associated with the right parotid. Due to the unclear pathogenesis and a lack of decisive clinical and imaging features, the definitive diagnosis of MASC is challenging. The patient in this report received right parotidectomy, restoration of the defect, and postoperative radiotherapy. The patient recovered fully and reported no postoperative complications (such as facial paralysis or Frey's syndrome) or recurrence. Clinically, MASC is typically a painless slow-growing mass that often occurs in the parotid gland and is equally prevalent in men and women[3]. There is no specific age of onset, and the course of the disease may be as long as 30 years. In general, MASC is a low-grade malignant lesion that has good prognosis with a low recurrence rate and rarely metastasizes to local lymph nodes and distant tissues. Although malignant manifestations of MASC (such as pain, facial paralysis, peripheral tissue adhesion) are relatively rare[12], MASC may transform into a high-grade malignant tumor.

In contrast to the low signal intensity on ultrasound, the MRI results for MASC show a high signal intensity relative to muscle on T1 images and low signal intensity relative to the parotid gland on T2 images[13]. In addition, MASC generally has a clear boundary and therefore may be misdiagnosed as a cystic mass or hemangioma. MASC lesions show heterogeneity in ultrasound and MRI, which is of clinical significance[3,14]. Kuwabara *et al*[14] reported hemorrhage and ferritin deposition in most MRI T2 weighted images. Although ferritin deposition is usually associated with neurological diseases, it remains unclear whether there is any association between the development of salivary mammary gland carcinoma and the nervous system[15].

Histologically, MASC has a lobulated appearance with a tubular arrangement and papillary cystic, microcapsule tissue[16]. Some tumor cells may have variable configurations simultaneously. Most MASC lesions are comprised of multiple cell types, but a few tumor cells are rich in cytoplasm, vesicles, or vacuoles. In contrast, no MASC cells contain zymogen granules, which is a typical characteristic of AcicCC[17]. A certain number of tumor cells appear transparent due to the presence of mucous components as the lumen, microcapsule, and large capsules are filled with eosinophilic homogeneous or vesicular secretions[18].

Cell atypia is uncommon, with medium to low degrees of oval vesicular nuclei that have clear nuclear membranes, a centrally located nucleolus, and rare cellular mitosis[3,6].

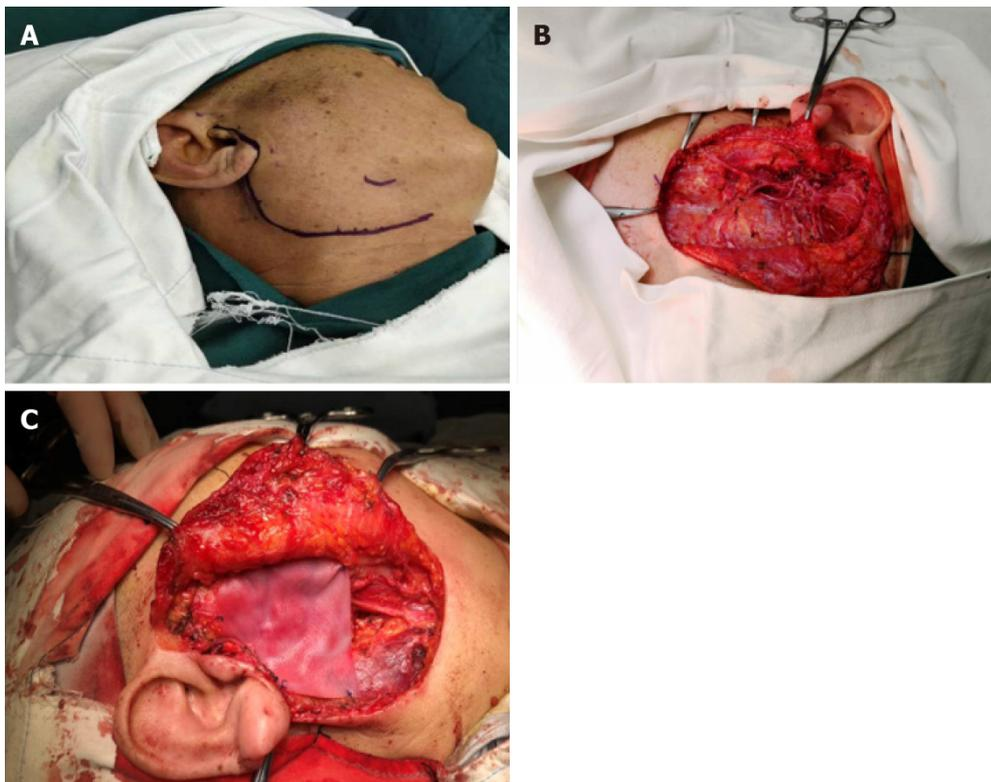

Figure 5 Surgical management of the patient. A: Design of incision before total lobectomy of the right parotid gland; B: Total lobectomy of the right parotid gland and preservation of facial nerve; C: Implantation of a biological patch to restore the sunken deformity and prevent Frey's syndrome.

Immunohistochemistry plays an important role in the diagnosis of MASC. MASC cells are strongly positive for the calcium-binding S100 protein, MMG, and Vim, and negative for DOG-1. In addition, the cells are mainly positive for broad-spectrum cytokeratins (AE1-AE3, CAM5.2, CK7, CK8, CK18, CK19), gross cystic disease fluid protein 15, and Sox10, but negative for SMA, calponin, and p63[19,20]. The tumor proliferating antigen for MASC (Ki-67) is generally low (< 5%) in the cells[8,21].

The cytoplasm of MASC cells is vacuolar and does not contain the probasophilic granules peculiar to AcicCC tumor cells, which is the main difference between the two lesions[18]. In addition, the immunohistochemical features of AcicCC lack a strong positive expression of Smur100, MMG, and Vim, and the majority of cells are positive for DOG-1[7]. Similarly, MASC can be distinguished from mucoepidermoid carcinoma based on p63 (-) and Smur100. In addition, more than 50% of mucoepidermoid carcinomas have characteristic methods of gene translocation and form cyclic adenylate response elements bound to *CRTC1-MAML2* or *CRTC3-MAML2* fusion genes. The fusion gene for MASC is *ETV6-NTRK3*[8,22]. In salivary ductal carcinoma, there is an obvious nucleolus and mitotic activity is common. A dilated duct-like structure is occasionally present, but apocrine secretion associated with the epithelial lining of salivary ductal carcinoma can be observed, distinguishing it from MASC[22].

The *ETV6-NTRK3* fusion gene is associated with MASC and can be detected with either fluorescent *in situ* hybridization for auxiliary diagnosis or reverse transcription polymerase chain reaction[14,23]. Kuwabara *et al*[14] reported that the *ETV6-NTRK3* gene may cause MASC tissue bleeding because the product of the fusion gene induces angiogenesis through vascular endothelial growth factor. The overexpression of vascular endothelial growth factor can induce tumor-related cyst formation, peritumoral edema, and bleeding[15]. In addition, neovascularization is more abundant in MASC than in AcicCC. The process of angiogenesis may be crucial in MASC. The interstitial components of the nipple are abundant in MASC[24]. In certain tumors, such as Dabska's tumor, retiform hemangioendothelioma, and angiosarcoma, nipple formation is related to angiogenesis. Molecular diagnosis is regarded as the gold standard for the identification of MASC; however, a recent study implicated the *ETV6-NTRK3* fusion gene in certain salivary gland malignant tumors including AcicCC[25]. Therefore, the diagnostic approach for MASC identification should be comprehensive[17].

MASC is a low-grade malignant salivary gland tumor with a low likelihood of distant metastases. According to the Ki-67 standard, the degree of malignancy for MASC is weaker than that of AciCC. According to the principles of salivary gland treatment, total parotidectomy should be performed for the treatment of MASC[8]. If the tumor is closely related to the facial nerve, the nerve should not be retained during surgical resection. If the distance from the facial nerve is sufficient, the facial nerve should be preserved when possible and surgery should be supplemented with postoperative radiotherapy to ensure a low recurrence rate and maximize the quality of life for patients after the operation[26]. Cervical lymph node dissection can be considered if the tumor has a potential for high-grade transformation or cervical lymph node metastasis[27,28].

Genetic targeted therapy has demonstrated promising potential in the management of oral cancers. The anti-tumor activity of tropomyosin receptor kinase (TRK) inhibitors has been demonstrated in patients with neurotropic TRK rearranged malignancies. Specifically, larotrectinib and entrectinib have been shown to be potent, safe, and promising TRK inhibitors. Targeting netrin proteins has the potential to be a useful treatment option, particularly for patients with unresectable MASC[6,29-31].

CONCLUSION

We report a patient with a right parotid tumor (MASC) who underwent total parotidectomy and postoperative radiotherapy. At the 6-mo postoperative follow up, the patient reported being in good health with no sign of recurrence. However, long-term follow-up is needed to monitor the prognosis. MASC cases are rare with poor specificity. There are no unified diagnostic criteria for MASC; therefore, it is often misdiagnosed as AciCC during preliminary examinations. This case suggests the significance of good differential diagnosis and critical analysis of atypical examination results. In addition, it is necessary to ensure that primary malignant lesions are completely removed, followed by functional preservation surgery to improve the patients' quality of life postoperatively. The present study highlights the diagnostic difficulties for MASC and reviews the clinical and histological manifestations.

ACKNOWLEDGEMENTS

We appreciate the contributions of all members involved in the operation, treatment, and study of this case.

REFERENCES

- 1 **Khalele BA.** Systematic review of mammary analog secretory carcinoma of salivary glands at 7 years after description. *Head Neck* 2017; **39**: 1243-1248 [PMID: [28370824](#) DOI: [10.1002/hed.24755](#)]
- 2 **Hindocha N,** Wilson MH, Pring M, Hughes CW, Thomas SJ. Mammary analogue secretory carcinoma of the salivary glands: a diagnostic dilemma. *Br J Oral Maxillofac Surg* 2017; **55**: 290-292 [PMID: [27527989](#) DOI: [10.1016/j.bjoms.2016.07.029](#)]
- 3 **Skalova A,** Michal M, Simpson RH. Newly described salivary gland tumors. *Mod Pathol* 2017; **30**: S27-S43 [PMID: [28060365](#) DOI: [10.1038/modpathol.2016.167](#)]
- 4 **Levine P,** Fried K, Krevitt LD, Wang B, Wenig BM. Aspiration biopsy of mammary analogue secretory carcinoma of accessory parotid gland: another diagnostic dilemma in matrix-containing tumors of the salivary glands. *Diagn Cytopathol* 2014; **42**: 49-53 [PMID: [22807408](#) DOI: [10.1002/dc.22886](#)]
- 5 **Skálová A,** Vanecek T, Sima R, Laco J, Weinreb I, Perez-Ordóñez B, Starek I, Geierova M, Simpson RH, Passador-Santos F, Ryska A, Leivo I, Kinkor Z, Michal M. Mammary analogue secretory carcinoma of salivary glands, containing the ETV6-NTRK3 fusion gene: a hitherto undescribed salivary gland tumor entity. *Am J Surg Pathol* 2010; **34**: 599-608 [PMID: [20410810](#) DOI: [10.1097/PAS.0b013e3181d9efcc](#)]
- 6 **Damjanov I,** Skenderi F, Vranic S. Mammary Analogue Secretory Carcinoma (MASC) of the salivary gland: A new tumor entity. *Bosn J Basic Med Sci* 2016; **16**: 237-238 [PMID: [27131022](#) DOI: [10.17305/bjbm.2016.1321](#)]
- 7 **Chiosea SI,** Griffith C, Assaad A, Seethala RR. Clinicopathological characterization of mammary analogue secretory carcinoma of salivary glands. *Histopathology* 2012; **61**: 387-394 [PMID: [22372712](#) DOI: [10.1111/j.1365-2559.2012.04232.x](#)]
- 8 **Connor A,** Perez-Ordóñez B, Shago M, Skálová A, Weinreb I. Mammary analog secretory carcinoma

- of salivary gland origin with the ETV6 gene rearrangement by FISH: expanded morphologic and immunohistochemical spectrum of a recently described entity. *Am J Surg Pathol* 2012; **36**: 27-34 [PMID: 21989350 DOI: 10.1097/PAS.0b013e318231542a]
- 9 **Mariano FV**, dos Santos HT, Azañero WD, da Cunha IW, Coutinho-Camilo CM, de Almeida OP, Kowalski LP, Altemani A. Mammary analogue secretory carcinoma of salivary glands is a lipid-rich tumour, and adipophilin can be valuable in its identification. *Histopathology* 2013; **63**: 558-567 [PMID: 23931576 DOI: 10.1111/his.12192]
 - 10 **Seifert G**, Brocheriou C, Cardesa A, Eveson JW. WHO International Histological Classification of Tumours. Tentative Histological Classification of Salivary Gland Tumours. *Pathol Res Pract* 1990; **186**: 555-581 [PMID: 1962854 DOI: 10.1016/S0344-0338(11)80220-7]
 - 11 **Lee DH**, Kim JH, Yoon TM, Lee JK, Lim SC. Outcomes of treatment of mammary analogue secretory carcinoma of the parotid gland. *Br J Oral Maxillofac Surg* 2020; **58**: 158-162 [PMID: 31859109 DOI: 10.1016/j.bjoms.2019.11.003]
 - 12 **Albus J**, Batanian J, Wenig BM, Vidal CI. A unique case of a cutaneous lesion resembling mammary analog secretory carcinoma: a case report and review of the literature. *Am J Dermatopathol* 2015; **37**: e41-e44 [PMID: 25140660 DOI: 10.1097/DAD.000000000000098]
 - 13 **Oza N**, Sanghvi K, Shet T, Patil A, Menon S, Ramadwar M, Kane S. Mammary analogue secretory carcinoma of parotid: Is preoperative cytological diagnosis possible? *Diagn Cytopathol* 2016; **44**: 519-525 [PMID: 26945684 DOI: 10.1002/dc.23459]
 - 14 **Kuwabara H**, Yamamoto K, Terada T, Kawata R, Nagao T, Hirose Y. Hemorrhage of MRI and Immunohistochemical Panels Distinguish Secretory Carcinoma From Acinic Cell Carcinoma. *Laryngoscope Investig Otolaryngol* 2018; **3**: 268-274 [PMID: 30186957 DOI: 10.1002/lio2.169]
 - 15 **Ni H**, Zhang XP, Wang XT, Xia QY, Lv JH, Wang X, Shi SS, Li R, Zhou XJ, Rao Q. Extended immunologic and genetic lineage of mammary analogue secretory carcinoma of salivary glands. *Hum Pathol* 2016; **58**: 97-104 [PMID: 27658560 DOI: 10.1016/j.humpath.2016.09.001]
 - 16 **Helmy D**, Chang J, Bishop JW, Vong A, Raslan O, Ozturk A. MR imaging findings of a rare pediatric parotid tumor: Mammary analogue secretory carcinoma. *Radiol Case Rep* 2020; **15**: 1460-1463 [PMID: 32642018 DOI: 10.1016/j.radcr.2020.05.035]
 - 17 **Terada T**, Kawata R, Noro K, Higashino M, Nishikawa S, Haginomori SI, Kurisu Y, Kuwabara H, Hirose Y. Clinical characteristics of acinic cell carcinoma and secretory carcinoma of the parotid gland. *Eur Arch Otorhinolaryngol* 2019; **276**: 3461-3466 [PMID: 31440815 DOI: 10.1007/s00405-019-05604-4]
 - 18 **Laco J**, Švajdler M Jr, Andrejs J, Hrubala D, Hácová M, Vanček T, Skálová A, Ryška A. Mammary analog secretory carcinoma of salivary glands: a report of 2 cases with expression of basal/myoepithelial markers (calponin, CD10 and p63 protein). *Pathol Res Pract* 2013; **209**: 167-172 [PMID: 23357688 DOI: 10.1016/j.prp.2012.12.005]
 - 19 **Boon E**, Valstar MH, van der Graaf WTA, Bloemena E, Willems SM, Meeuwis CA, Sloopweg PJ, Smit LA, Merkx MAW, Takes RP, Kaanders JHAM, Groenen PJTA, Flucke UE, van Herpen CML. Clinicopathological characteristics and outcome of 31 patients with ETV6-NTRK3 fusion gene confirmed (mammary analogue) secretory carcinoma of salivary glands. *Oral Oncol* 2018; **82**: 29-33 [PMID: 29909898 DOI: 10.1016/j.oraloncology.2018.04.022]
 - 20 **Ngouajio AL**, Drejet SM, Phillips DR, Summerlin DJ, Dahl JP. A systematic review including an additional pediatric case report: Pediatric cases of mammary analogue secretory carcinoma. *Int J Pediatr Otorhinolaryngol* 2017; **100**: 187-193 [PMID: 28802370 DOI: 10.1016/j.ijporl.2017.07.004]
 - 21 **Griffith CC**, Stelow EB, Saqi A, Khalbuss WE, Schneider F, Chiosea SI, Seethala RR. The cytological features of mammary analogue secretory carcinoma: a series of 6 molecularly confirmed cases. *Cancer Cytopathol* 2013; **121**: 234-241 [PMID: 23225548 DOI: 10.1002/ency.21249]
 - 22 **Díaz-Flores L**, Gutiérrez R, García MDP, Sáez FJ, Díaz-Flores L Jr, Madrid JF. Piecemeal Mechanism Combining Sprouting and Intussusceptive Angiogenesis in Intravenous Papillary Formation Induced by PGE2 and Glycerol. *Anat Rec (Hoboken)* 2017; **300**: 1781-1792 [PMID: 28340517 DOI: 10.1002/ar.23599]
 - 23 **Bourgeois JM**, Knezevich SR, Mathers JA, Sorensen PH. Molecular detection of the ETV6-NTRK3 gene fusion differentiates congenital fibrosarcoma from other childhood spindle cell tumors. *Am J Surg Pathol* 2000; **24**: 937-946 [PMID: 10895816 DOI: 10.1097/0000478-200007000-00005]
 - 24 **Ayre G**, Hycza M, Wu J, Berthelet E, Skálová A, Thomson T. Secretory carcinoma of the major salivary gland: Provincial population-based analysis of clinical behavior and outcomes. *Head Neck* 2019; **41**: 1227-1236 [PMID: 30592355 DOI: 10.1002/hed.25536]
 - 25 **Baghai F**, Yazdani F, Etebarian A, Garajei A, Skalova A. Clinicopathologic and molecular characterization of mammary analogue secretory carcinoma of salivary gland origin. *Pathol Res Pract* 2017; **213**: 1112-1118 [PMID: 28781197 DOI: 10.1016/j.prp.2017.07.017]
 - 26 **Gonzalez MF**, Akhtar I, Manucha V. Additional diagnostic features of mammary analogue secretory carcinoma on cytology. *Cytopathology* 2018; **29**: 100-103 [PMID: 28929545 DOI: 10.1111/cyt.12465]
 - 27 **Suzuki K**, Yagi M, Kanda A, Kobayashi Y, Konishi M, Miyasaka C, Tashiro T, Iwai H. Mammary Analogue Secretory Carcinoma Presenting as a Cervical Lymph Node Metastasis of Unknown Primary Site: A Case Report. *Case Rep Oncol* 2017; **10**: 192-198 [PMID: 28413396 DOI: 10.1159/000457949]
 - 28 **Siddique N**, Raza H, Ahmed S, Khurshid Z, Zafar MS. Gene Therapy: A Paradigm Shift in Dentistry. *Genes (Basel)* 2016; **7** [PMID: 27834914 DOI: 10.3390/genes7110098]

- 29 **Kheder ES**, Hong DS. Emerging Targeted Therapy for Tumors with *NTRK* Fusion Proteins. *Clin Cancer Res* 2018; **24**: 5807-5814 [PMID: [29986850](#) DOI: [10.1158/1078-0432.CCR-18-1156](#)]
- 30 **Drilon A**, Li G, Dogan S, Gounder M, Shen R, Arcila M, Wang L, Hyman DM, Hechtman J, Wei G, Cam NR, Christiansen J, Luo D, Maneval EC, Bauer T, Patel M, Liu SV, Ou SH, Farago A, Shaw A, Shoemaker RF, Lim J, Hornby Z, Multani P, Ladanyi M, Berger M, Katabi N, Ghossein R, Ho AL. What hides behind the MASC: clinical response and acquired resistance to entrectinib after ETV6-NTRK3 identification in a mammary analogue secretory carcinoma (MASC). *Ann Oncol* 2016; **27**: 920-926 [PMID: [26884591](#) DOI: [10.1093/annonc/mdw042](#)]
- 31 **Drilon A**, Siena S, Ou SI, Patel M, Ahn MJ, Lee J, Bauer TM, Farago AF, Wheler JJ, Liu SV, Doebele R, Giannetta L, Cerea G, Marrapese G, Schirru M, Amatu A, Bencardino K, Palmeri L, Sartore-Bianchi A, Vanzulli A, Cresta S, Damian S, Duca M, Ardini E, Li G, Christiansen J, Kowalski K, Johnson AD, Patel R, Luo D, Chow-Maneval E, Hornby Z, Multani PS, Shaw AT, De Braud FG. Safety and Antitumor Activity of the Multitargeted Pan-TRK, ROS1, and ALK Inhibitor Entrectinib: Combined Results from Two Phase I Trials (ALKA-372-001 and STARTRK-1). *Cancer Discov* 2017; **7**: 400-409 [PMID: [28183697](#) DOI: [10.1158/2159-8290.CD-16-1237](#)]



Published by **Baishideng Publishing Group Inc**
7041 Koll Center Parkway, Suite 160, Pleasanton, CA 94566, USA
Telephone: +1-925-3991568
E-mail: bpgoffice@wjgnet.com
Help Desk: <https://www.f6publishing.com/helpdesk>
<https://www.wjgnet.com>

