

# World Journal of *Translational Medicine*

*World J Transl Med* 2023 August 31; 11(1): 1-8



**CASE REPORT**

- 1 Duodenal neuroendocrine tumor-tertiary care centre experience: A case report  
*Malladi UD, Chimata SK, Bhashyakarla RK, Lingampally SR, Venkannagari VR, Mohammed ZA, Vargiya RV*

**ABOUT COVER**

Editorial Board Member of *World Journal of Translational Medicine*, Cheng-Tang Chiu, MD, Professor, Department of Gastroenterology and Hepatology, Chang Gung Memorial Hospital, Linkou Branch, Taoyuan 333, Taiwan. ctchiu@adm.cgmh.org.tw

**AIMS AND SCOPE**

The primary aim of *World Journal of Translational Medicine (WJTM, World J Transl Med)* is to provide scholars and readers from various fields of translational medicine with a platform to publish high-quality basic and clinical research articles and communicate their research findings online.

*WJTM* mainly publishes articles reporting research results and findings obtained in the field of translational medicine and covering a wide range of topics including immunology, physiopathology, cell biology, pharmacology, medical genetics, pharmacology of Chinese herbs, clinical diagnosis, laboratory diagnosis, differential diagnosis, imaging tests, pathological diagnosis, molecular biological diagnosis, immunological diagnosis, genetic diagnosis, functional diagnostics, physical diagnosis; comprehensive therapy, drug therapy, surgical therapy, interventional treatment, minimally invasive therapy, and robot-assisted therapy.

**INDEXING/ABSTRACTING**

The *WJTM* is now abstracted and indexed in Reference Citation Analysis, China National Knowledge Infrastructure, China Science and Technology Journal Database, and Superstar Journals Database.

**RESPONSIBLE EDITORS FOR THIS ISSUE**

Production Editor: *Ying-Yi Yuan*; Production Department Director: *Xiang Li*; Editorial Office Director: *Li-Li Wang*.

**NAME OF JOURNAL**

*World Journal of Translational Medicine*

**ISSN**

ISSN 2220-6132 (online)

**LAUNCH DATE**

June 12, 2012

**FREQUENCY**

Continuous Publication

**EDITORS-IN-CHIEF**

Nelson Shu-Sang Yee, Xiao-Long Liu

**EDITORIAL BOARD MEMBERS**

<https://www.wjgnet.com/2220-6132/editorialboard.htm>

**PUBLICATION DATE**

August 31, 2023

**COPYRIGHT**

© 2023 Baishideng Publishing Group Inc

**INSTRUCTIONS TO AUTHORS**

<https://www.wjgnet.com/bpg/gerinfo/204>

**GUIDELINES FOR ETHICS DOCUMENTS**

<https://www.wjgnet.com/bpg/GerInfo/287>

**GUIDELINES FOR NON-NATIVE SPEAKERS OF ENGLISH**

<https://www.wjgnet.com/bpg/gerinfo/240>

**PUBLICATION ETHICS**

<https://www.wjgnet.com/bpg/GerInfo/288>

**PUBLICATION MISCONDUCT**

<https://www.wjgnet.com/bpg/gerinfo/208>

**ARTICLE PROCESSING CHARGE**

<https://www.wjgnet.com/bpg/gerinfo/242>

**STEPS FOR SUBMITTING MANUSCRIPTS**

<https://www.wjgnet.com/bpg/GerInfo/239>

**ONLINE SUBMISSION**

<https://www.f6publishing.com>

## Duodenal neuroendocrine tumor-tertiary care centre experience: A case report

Uma Devi Malladi, Suraj Kumar Chimata, Ramesh Kumar Bhashyakarla, Sahitya Reddy Lingampally, Vikas Reddy Venkannagari, Zeeshan Ali Mohammed, Rahul Vijay Vargiya

**Specialty type:** Medicine, research and experimental

**Provenance and peer review:**

Unsolicited article; Externally peer reviewed.

**Peer-review model:** Single blind

**Peer-review report's scientific quality classification**

Grade A (Excellent): 0  
Grade B (Very good): B  
Grade C (Good): C, C  
Grade D (Fair): 0  
Grade E (Poor): 0

**P-Reviewer:** Bredt LC, Brazil;  
Martino A, Italy

**Received:** April 23, 2023

**Peer-review started:** April 23, 2023

**First decision:** June 19, 2023

**Revised:** July 5, 2023

**Accepted:** August 17, 2023

**Article in press:** August 17, 2023

**Published online:** August 31, 2023



Uma Devi Malladi, Suraj Kumar Chimata, Ramesh Kumar Bhashyakarla, Sahitya Reddy Lingampally, Vikas Reddy Venkannagari, Zeeshan Ali Mohammed, Rahul Vijay Vargiya, Department of Medical Gastroenterology, Osmania General Hospital, Telangana, Hyderabad 500012, India

**Corresponding author:** Uma Devi Malladi, MD, Professor, Department of Medical Gastroenterology, Osmania General Hospital, No. 504 Liver care unit-First floor, Telangana, Hyderabad 500012, India. [umadevimalladi\\_66@yahoo.co.in](mailto:umadevimalladi_66@yahoo.co.in)

### Abstract

#### BACKGROUND

Neuroendocrine neoplasms (NENs) are a heterogeneous group of neoplasms arising from neuroendocrine cells, which contribute a small fraction of gastrointestinal malignancies. Duodenal neuroendocrine tumors (dNETs) represent 2% of all gastroenteropancreatic NENs. NENs are heterogeneous in terms of clinical symptoms, location, and prognosis. Non-functional NETs are mostly asymptomatic and need a high degree of clinical suspicion. Diagnosis of NETs is by endoscopic, endosonographic biopsy, and histopathological examination with immunohistochemistry staining for synaptophysin and chromogranin A.

#### CASE SUMMARY

We present case reports of 5 patients obtained over a period of 10 years in our center with dNETs. One patient had moderately differentiated NET and the remaining four had well-differentiated NET. Surveillance endoscopy was recommended in all the patients and is kept under regular follow-up after performing endoscopic therapy using endoscopic mucosal resection in 4 of them and one patient was advised to undergo a Whipple procedure.

#### CONCLUSION

Recently, the number of reported cases of NETs has increased due to advancements in diagnostic modalities and prevalence because of longer survival duration. The management differs based on the site, size, proliferation grade, and locally invasive pattern. They are slow-growing tumors with a good overall prognosis. The prognosis correlates with local lymph node status and metastasis.

**Key Words:** Chromogranin A; Endoscopic mucosal resection-endoscopic submucosal resection; Endoscopic submucosal dissection; Ki-67 protein; Peptide receptor radionuclide

therapy; Somatostatin receptor scintigraphy

©The Author(s) 2023. Published by Baishideng Publishing Group Inc. All rights reserved.

**Core Tip:** Neuroendocrine tumors (NETs) are a heterogeneous group of neoplasms arising from neuroendocrine cells. Non-functional NETs are mostly asymptomatic and need a high degree of clinical suspicion. Duodenal NETs represent nearly 2% of all Gastroenteropancreatic neoplasms, most of which are sporadic and non-functional. The average age of presentation is 60 years with a slight male preponderance. NETs are categorized by the World Health Organization classification, and radical surgery is the only curative therapy. Endoscopic therapy is especially validated for sub-centimetric lesions and surgical intervention is recommended for lesions above 2 cm, sporadic gastrinoma, periampullary location, and poorly differentiated d-NET.

**Citation:** Malladi UD, Chimata SK, Bhashyakarla RK, Lingampally SR, Venkannagari VR, Mohammed ZA, Vargiya RV. Duodenal neuroendocrine tumor-tertiary care centre experience: A case report. *World J Transl Med* 2023; 11(1): 1-8

**URL:** <https://www.wjgnet.com/2220-6132/full/v11/i1/1.htm>

**DOI:** <https://dx.doi.org/10.5528/wjtm.v11.i1.1>

## INTRODUCTION

Neuroendocrine tumors (NETs) are a heterogeneous group of neoplasms arising from neuroendocrine cells. They are heterogeneous in terms of clinical symptoms, location, and prognosis. Non-functional NETs are mostly asymptomatic and need a high degree of clinical suspicion. Duodenal NETs (dNETs) represent nearly 2% of all gastroenteropancreatic neoplasms, most of which are sporadic and non-functional. D-NETs are having slight male predominance, with the average age at diagnosis being 60 years. They are often small-sized lesions, with the most common functional d-NET being gastrinoma followed by somatostatinoma. NETs are categorized by the World Health Organization classification, and radical surgery is the only curative therapy. Endoscopic therapy is especially validated for sub-centimetric lesions and surgical intervention is recommended for lesions above 2 cm, sporadic gastrinoma, periampullary location, and poorly differentiated d-NET. Other therapeutic options are cytotoxic chemotherapy, somatostatin analogs, interferon alpha, and peptide receptor radionuclide therapy (PRRT) apart from symptomatic therapy[1].

## CASE PRESENTATION

### Chief complaints

Biopsies taken during endoscopy were suggestive of the lesion arising from lamina propria and muscularis propria with monomorphic cells arranged in focal nesting pattern showing stippled chromatin and eosinophilic cytoplasm with immunohistochemistry (IHC) showing synaptophysin and chromogranin positivity. Ki67 of 1% suggestive of well-differentiated NET (G1) was seen in the first four patients, while the last patient had Ki67 of 3% suggestive of moderately differentiated NET (G2). World Health Organization 2022 classification of epithelial neuroendocrine neoplasms (NENs) for gastrointestinal (GI) and pancreaticobiliary tract used to classify the d-NET is presented in [Table 1](#).

### History of present illness

We report 5 cases of d-NET, all of which are males and the age at presentation varied from 35 to 57 years. All of them were symptomatic at the presentation. Pain in the abdomen was seen in 4/5 (80%) and overt GI bleeding in 2/5 (40%) and one patient had recurrent oral aphthous ulcerations.

### History of past illness

None of the patients mentioned in [Table 2](#) had a significant past medical illness.

### Personal and family history

Neither the personal nor family history of the patients mentioned in [Table 2](#) contributed to the diagnosis and management.

### Physical examination

There were no significant/contributory findings on the general, systemic examination of the patients.

### Laboratory examinations

Lesions were found in the duodenal bulb in 5/5 patients, with one of them having the lesion extending towards the

**Table 1 World Health Organization 2022 classification of epithelial neuroendocrine neoplasms for neoplasms for gastrointestinal, and pancreaticobiliary tract**

| Neuroendocrine neoplasms                             | Classification | Diagnostic criteria   |
|--|----------------|---|
| Well differentiated neuroendocrine tumor (NET)       | NET, grade 1   | < 2 mitoses/2 mm <sup>2</sup> and/or Ki67 < 3%  |
|  | NET, grade 2   | 2-20 mitoses/2 mm <sup>2</sup> and/or Ki67 3-20%  |
|  | NET, grade 3   | > 20 mitoses/2 mm <sup>2</sup> and/or Ki67 > 20%  |
| Poorly differentiated neuroendocrine carcinoma (NEC) | Small cell NEC | > 20 mitoses/2 mm <sup>2</sup> and/or Ki67 > 20% (often > 70%), and small cell cytomorphology |
|  | Large cell NEC | > 20 mitoses/2 mm <sup>2</sup> and/or Ki67 > 20% (often > 70%), and large cell cytomorphology |

**Table 2 Synopsis of duodenal neuroendocrine tumors cases in our center**

| Age/<br>gender | Clinical<br>presentation  | UGIE   | CECT abdomen   | EUS (linear EUS probe<br>was used)  | Management                            |
|----------------|---|--|--|---|---------------------------------------|
| 57 yr,<br>male | Bloating,<br>epigastric pain for<br>2 yr, vomiting for<br>15 d                          | Two nodular<br>lesions with<br>mucosal erosions<br>in D1   | Normal   | Two small sessile nodular<br>lesions measuring 5 mm in<br>the posterior wall of D1<br>from the second layer,<br>homogenous echotexture,<br>regular margins with no<br>vascularity   | Endoscopic<br>submucosal<br>resection |
| 52 yr,<br>male | Epigastric pain for<br>15 d, melena for 1<br>d  | Polypoid lesion<br>of size 2 cm-2.5<br>cm in the lateral<br>wall of D1 with<br>superficial<br>erosions     | Lobulated, homogeneously enhancing endoluminal<br>lesion involving the D1 and D2 part of duodenum<br>measuring 4.2 cm × 3 cm, partially involving the<br>ampullary region of the duodenum with the normal<br>common bile duct, pancreas shows tiny focal discrete<br>areas of calcification with atrophy in the neck of the<br>pancreas, there is also dilatation of pancreatic duct (5<br>mm) with features suggestive of chronic pancreatitis,<br>few sub centimetric lymph nodes were noted in<br>precaval region behind the uncinate process | 5 cm × 3 cm small<br>homogenous submucosal<br>swelling arising from the<br>second layer in the D2 with<br>no definite margins and no<br>surface irregularity and no<br>vascularity, heterochoic<br>pancreas with no calculi | Whipple<br>procedure                  |
| 53 yr,<br>male | Epigastric pain for<br>3 mo   | Single sessile<br>polypoidal lesion<br>of size 0.5 cm ×<br>0.5 cm in D1 with<br>normal overlying<br>mucosa | Normal   | Single small sessile lesion<br>measuring 5mm in the<br>superior wall of D1 from the<br>second layer, homogenous<br>echotexture, regular<br>margins with no vascularity  | Endoscopic<br>submucosal<br>resection |
| 35 yr,<br>male | Heartburn,<br>epigastric pain,<br>recurrent oral<br>aphthous<br>ulcerations for 4<br>mo | 3 nodular sub<br>centimetric<br>lesions in the<br>anterior wall of<br>the D1 segment<br>of the duodenum    | Normal   | 3 small sessile lesions<br>largest measuring 8mm in<br>the anterior wall of D1<br>arising from the second<br>layer, homogenous<br>echotexture, regular<br>margins with no vascularity                                       | Endoscopic<br>submucosal<br>resection |
| 50 yr,<br>male | Melena for 4 mo   | 2 small polyps<br>with ulceration<br>in the D1<br>segment  | Normal   | 2 small sessile lesions<br>largest measuring 5 mm in<br>the anterior wall of D1 from<br>the second layer,<br>homogenous echotexture,<br>regular margins with no<br>vascularity  | Endoscopic<br>submucosal<br>resection |

EUS: Endoscopic ultrasound.

periampullary region. 2 or more lesions were found in 3/5 patients (60%). Lesion size varied from 5 mm to 25 mm among the cohort, of which 4/5 patients had sub-centimetric lesions. 4/5 patients had well-differentiated NET, whereas one patient had moderately differentiated NET.

## FINAL DIAGNOSIS

Figure 1 shows the endoscopic image of the d-NET of our case series. Figure 2 demonstrates the histopathology slides of



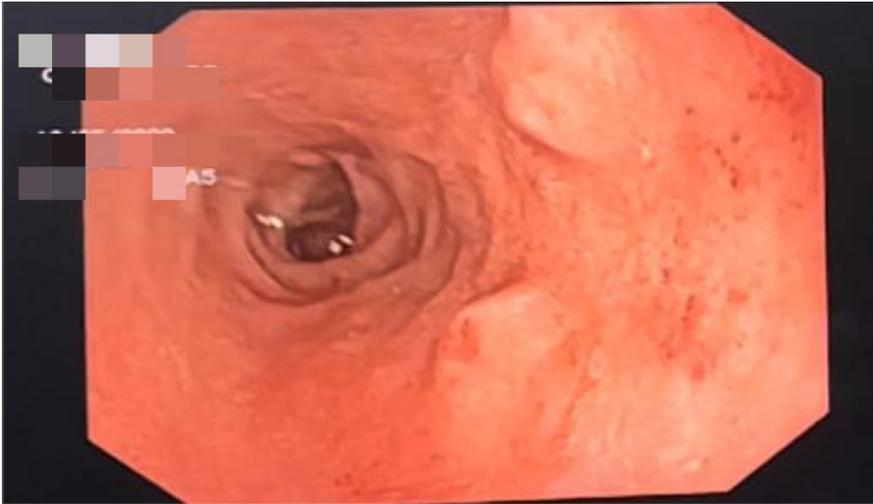

DOI: 10.5528/wjtm.v11.i1.1 Copyright ©The Author(s) 2023.

Figure 1 Upper gastrointestinal endoscopy image of a 57-year male with G1 duodenal neuroendocrine tumor.



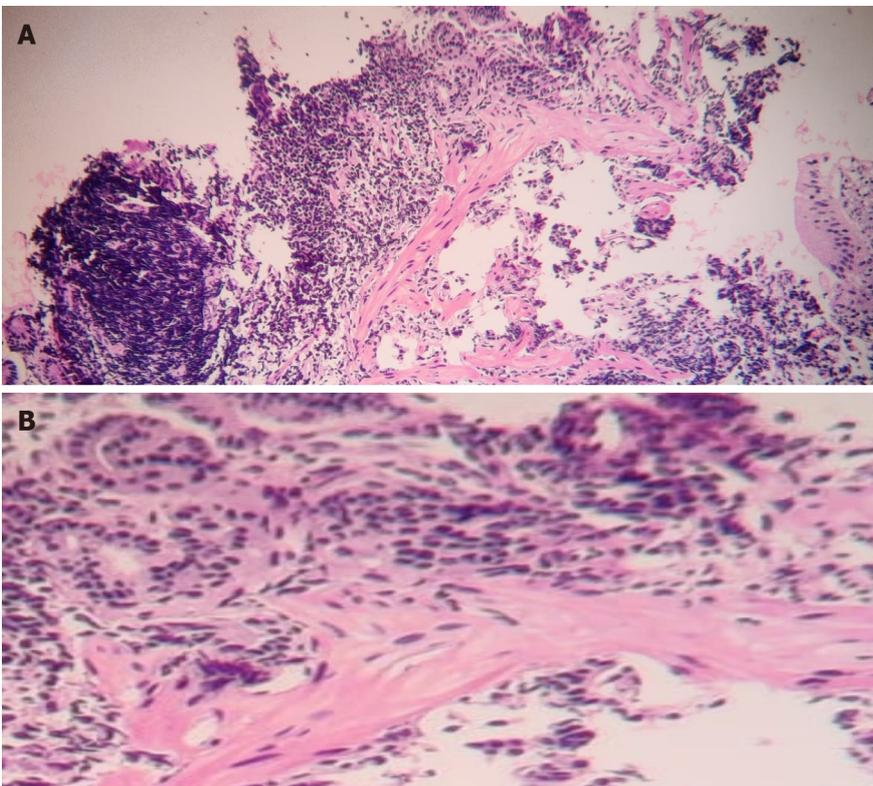

DOI: 10.5528/wjtm.v11.i1.1 Copyright ©The Author(s) 2023.

Figure 2 Haematoxylin and eosin staining in low power view of 57-year male with G1 duodenal neuroendocrine tumor. A: In low power view; B: In high power view.

the neuroendocrine tumor in hematoxylin and eosin staining whereas **Figure 3** depicts the endoscopic ultrasound (US) image. **Figure 4** also depicts the endoscopic image of the 52-year male patient with d-NET. **Figure 5** depicts the IHC stain for synaptophysin which established the diagnosis. Based on the history, examination, and laboratory findings, all the above-mentioned patients were diagnosed with a non-functional duodenal neuroendocrine tumor.

## TREATMENT

4/5 patients underwent endoscopic therapy by using endoscopic mucosal resection (EMR) and one patient was advised to undergo the Whipple procedure given the size of the lesion precluding endoscopic therapy.



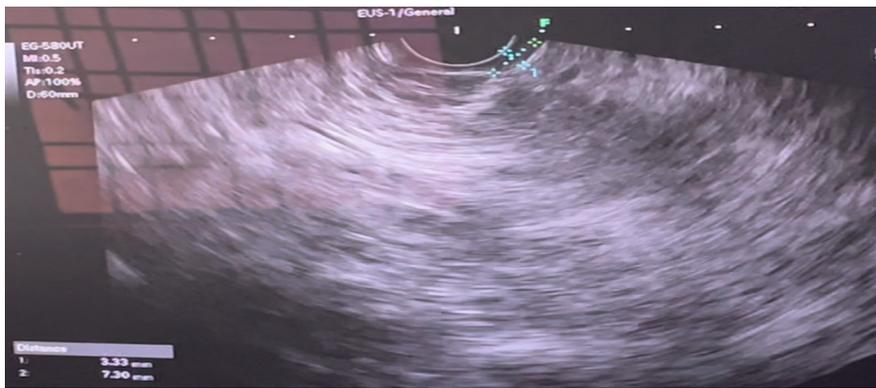

DOI: 10.5528/wjtm.v11.i1.1 Copyright ©The Author(s) 2023.

Figure 3 Endoscopic ultrasound image of 57-year male with G1 duodenal neuroendocrine tumor.



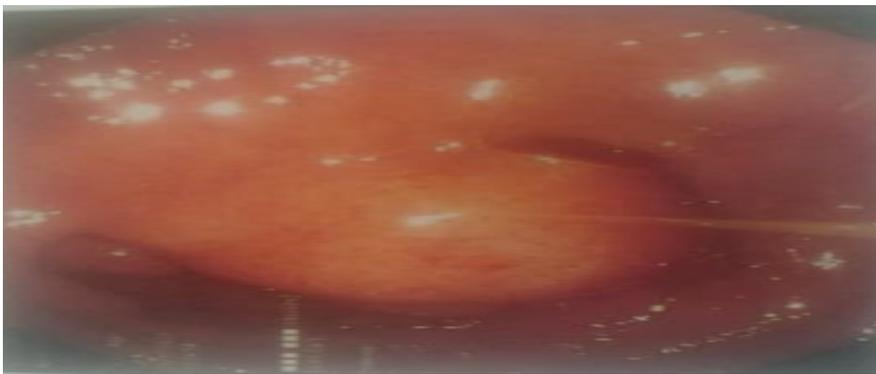

DOI: 10.5528/wjtm.v11.i1.1 Copyright ©The Author(s) 2023.

Figure 4 Upper gastrointestinal endoscopy of 52-year male with G1 duodenal neuroendocrine tumor.

## OUTCOME AND FOLLOW-UP

Patients were followed up in our center on a 3-6 moly basis or whenever they are symptomatic and patient number 2 was advised to undergo the Whipple procedure was lost to follow up.

## DISCUSSION

NET arise from the peptide neurons and neuroendocrine cells and can be functional or non-functional. NETs are seen in the GI tract (43%), lung (30), and pancreas (7%)[2]. Gastroenteropancreatic NETs (GEP-NETs) account for 0.4% to 1.8% of all GI malignancies[2].

DNETs comprise 1%-3% of primary duodenal tumors[3], 11% of small intestinal NETs, and 5%-8% of all GI-NETs. DNETs are slightly more common in males than females (1.5:1). The mean age of presentation of gastrinomas and somatostatinomas is 47 and 50 years, respectively[4]. The overall median age at diagnosis is 60-62 years[4]. The mean age at diagnosis of neuroendocrine carcinoma (NECs) patients is 66-70 years[4]. D-NETs include well-differentiated NETs, poorly differentiated NECs, and mixed neuroendocrine non-NENs.

The majority of d-NETs are found in the bulb and descending part of the duodenum, and 20% of dNETs are found in the periampullary region[5]. Non-functioning gastrin-producing NETs typically occur in the duodenal bulb, while all somatostatin-producing NETs are almost exclusive to the major and minor ampullary regions. D-NETs are often small, more than 75% are < 2 cm in size and located in mucosa or submucosa[6]; metastasis to lymph nodes is seen in 40%-60% and to the liver in 10% of cases at diagnosis[7].

Most of the d-NETs occur sporadically (75%-80%)[8]. A minority of tumors arise in genetic background, gastrinomas in multiple endocrine neoplasia type 1 (MEN-1) syndromes, and somatostatin cell tumors in type 1 neurofibromatosis. Nearly 10% of d-NETs can occur as multiple tumors, which should raise suspicion of MEN-1. It has been reported that approximately 25%-33% of patients with d-NETs and Zollinger Ellison syndrome, actually have undiagnosed MEN-1[9]. The updated World Health Organization classification (2022) of epithelial NENs for the GI and pancreaticobiliary tract is presented in Table 1.



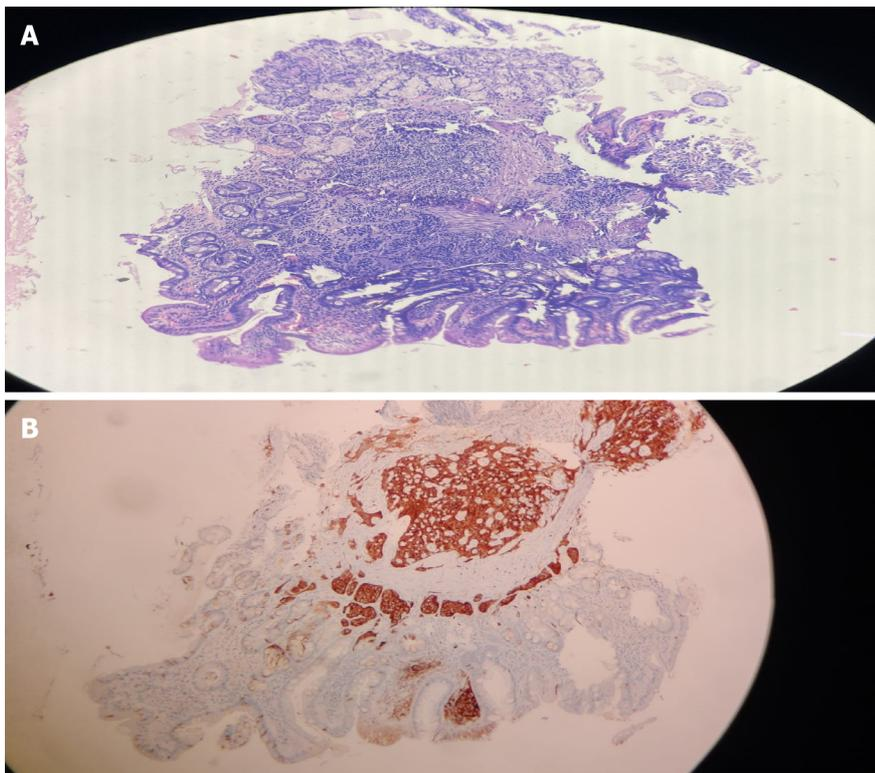

DOI: 10.5528/wjtm.v11.i1.1 Copyright ©The Author(s) 2023.

**Figure 5** Low power view of a 53-year-old male G1 duodenal neuroendocrine tumor patient. A: Haematoxylin and eosin staining; B: Immunohistochemistry staining.

The majority of d-NETs are non-functional (90%) whereas only 10% are functional tumors[10]. The most common symptoms are abdominal pain (37%), upper GI bleeding (21%), anemia (21%), and jaundice (18%)[11].

The most common functional d-NET is Gastrinoma and the second most common is somatostatinoma[5]. The most common manifestation of the somatostatinoma syndrome of GI distress, gallstones, and diabetes is the presence of pancreatic tumors or extra-pancreatic tumors that exceed 4 cm in size. Gangliocytic paragangliomas are rare[12].

Upper GI endoscopy typically shows a single small sessile pale lesion in the duodenal cap or bulb. Endoscopic US can find tumors in the submucosa and is important for determining the layer of origin of the lesion as well as the depth of the invasion and the number of lymph nodes. Computed tomography (CT) is the initial imaging study for the evaluation of a NET, though magnetic resonance imaging is considered to be superior for the detection and follow-up of both primary tumors and liver metastases[13].

The majority of GEP-NETs can be visualized using somatostatin receptor scintigraphy (SRS). 18F-deoxyglucose (FDG)-positron emission tomography (PET) has significant uptake only in poorly differentiated tumors, and it should be performed only if SRS is negative. The use of FDG PET is mandatory in all patients with G3 d-NETs and is optional for G1 and G2 tumors[14].

The pathologic diagnosis is established according to morphology and architectural pattern and IHC staining. Protocol for histopathological examination of dNETs includes procedure done to acquire the biopsy sample, tumor site, size, focality, grade of differentiation, mitotic rate, Ki67 labeling index, histologic subtype, tumor margins, and extension, lymphovascular and perineural invasion, lymph node status.

Prognosis depends on according to the tissue of origin, the grading and differentiation, the stage, the aggressiveness, the functionality, the surgical outcome, and the presence of hereditary disease. The 5-year survival rate is 80%-85% with well-differentiated d-NETs and 72% in NEC[15].

Endoscopic resection, either with EMR or endoscopic submucosal dissection, is for tumors < 10 mm confined to the submucosa with no lymph node or distant metastases. Endoscopic full-thickness resection (EFTR) was feasible and effective in the management of large (> 10 mm) duodenal subepithelial lesions and a study on 20 patients[16] it was observed that there are higher rates of R0 resection with exposed EFTR method whereas the non-exposed EFTR method has been shown to have a lesser risk of peritoneal dissemination of tumor cells and extraluminal spillage of GI content and is also technically easier, faster to perform[17].

Surgical interventions are recommended in all tumors larger than 20 mm, sporadic gastrinomas, and all periampullary dNETs, after endoscopic methods in the case of G1 or G2 dNETs with positive margins, G3 histological grading, invasion into a muscular layer or lymphovascular system. Systemic treatment of patients with NETs involves chemotherapy, interferon- $\alpha$ , everolimus, and sunitinib. Ampullary tumors are treated as a separate entity. Somatostatin analogs should be used for G1 and G2 tumors, while cisplatin and etoposide should be used for G3 dNETs[18]. Everolimus may be effective for patients with G2 dNETs. PRRT should be used for patients with positive SRS and progressive disease.

Results of immunotherapy using immune checkpoint inhibitors and the use of histone deacetylase inhibitors are promising in recent reports[19]. In ongoing clinical trials, surufatinib, a novel tyrosine kinase inhibitor targeting immune cells and angiogenesis was found to be effective in treating NETs[20].

According to the European Neuroendocrine Tumor Society[21] guidelines, when non-functional dNETs are completely removed by using endoscopic techniques, a follow-up visit, with upper GI endoscopy, US, or CT, and plasma chromogranin A (CgA) levels, should be performed at 6, 24, and 36 mo following such treatment. Surgical resection of dNETs should be followed up by CT, SRS, and CgA levels performed at 6 and 12 mo after surgery, and then annually for a minimum of 3 years. Re-evaluation of untreated patients with metastatic/inoperable dNETs should be performed at 3-6 moly intervals by CgA, CT, and/or US and SRS.

---

## CONCLUSION

DNETs are rare tumors that require a higher degree of suspicion and as they present with few, nonspecific GI symptoms, all duodenal lesions need a biopsy and IHC staining for diagnosis. D-NETs are amenable to EMR, and they need to be kept under close follow-up.

---

## FOOTNOTES

**Author contributions:** Malladi UD, Bhashyakarla RK, and Lingampally SR have contributed to case diagnosis, manuscript conceptualization, and supervision; Chimata SK has contributed to data collection and manuscript framing and editing; Venkannagari VR, Mohammed ZA, and Vargiya RV have contributed to data collection; All the authors have read and approved the final version of the manuscript.

**Informed consent statement:** Informed written consent was obtained from the patient and her parents for the publication of this report and any accompanying images.

**Conflict-of-interest statement:** All the authors report no relevant conflicts of interest for this article.

**CARE Checklist (2016) statement:** The authors have read the CARE Checklist (2016), and the manuscript was prepared and revised according to the CARE Checklist (2016).

**Open-Access:** This article is an open-access article that was selected by an in-house editor and fully peer-reviewed by external reviewers. It is distributed in accordance with the Creative Commons Attribution NonCommercial (CC BY-NC 4.0) license, which permits others to distribute, remix, adapt, build upon this work non-commercially, and license their derivative works on different terms, provided the original work is properly cited and the use is non-commercial. See: <https://creativecommons.org/licenses/by-nc/4.0/>

**Country/Territory of origin:** India

**ORCID number:** Uma Devi Malladi 0000-0001-7800-3333; Suraj Kumar Chimata 0009-0004-9261-0574.

**S-Editor:** Qu XL

**L-Editor:** A

**P-Editor:** Yuan YY

---

## REFERENCES

- 1 Rindi G, Mete O, Uccella S, Basturk O, La Rosa S, Brosens LAA, Ezzat S, de Herder WW, Klimstra DS, Papotti M, Asa SL. Overview of the 2022 WHO Classification of Neuroendocrine Neoplasms. *Endocr Pathol* 2022; **33**: 115-154 [PMID: 35294740 DOI: 10.1007/s12022-022-09708-2]
- 2 Naik DV, Valtin H. Hereditary vasopressin-resistant urinary concentrating defects in mice. *Am J Physiol* 1969; **217**: 1183-1190 [PMID: 5824320 DOI: 10.1001/jamaoncol.2017.0589]
- 3 Strinovi M, Kruljac I, Dabeli N, Nikoli M, Vrkljan M. Duodenal neuroendocrine tumors (d-NETs): challenges in diagnosis and treatment. *Endocrine oncology and metabolism* 2016; **15**: 168-173 [DOI: 10.21040/eom/2016.2.3.3]
- 4 Naji M, Hodolic M, El-Refai S, Khan S, Marzola MC, Rubello D, Al-Nahhas A. Endocrine tumors: the evolving role of positron emission tomography in diagnosis and management. *J Endocrinol Invest* 2010; **33**: 54-60 [PMID: 19820296 DOI: 10.1007/BF03346550]
- 5 Albores-Saavedra J, Hart A, Chablé-Montero F, Henson DE. Carcinoids and high-grade neuroendocrine carcinomas of the ampulla of Vater: a comparative analysis of 139 cases from the surveillance, epidemiology, and end results program—a population based study. *Arch Pathol Lab Med* 2010; **134**: 1692-1696 [PMID: 21043824 DOI: 10.5858/2009-0697-OAR.1]
- 6 Scherübl H, Jensen RT, Cadiot G, Stölzel U, Klöppel G. Neuroendocrine tumors of the small bowels are on the rise: Early aspects and management. *World J Gastrointest Endosc* 2010; **2**: 325-334 [PMID: 21160582 DOI: 10.4253/wjge.v2.i10.325]
- 7 Vanoli A, La Rosa S, Klersy C, Grillo F, Albarello L, Inzani F, Maragliano R, Manca R, Luinetti O, Milione M, Doglioni C, Rindi G, Capella C, Solcia E. Four Neuroendocrine Tumor Types and Neuroendocrine Carcinoma of the Duodenum: Analysis of 203 Cases. *Neuroendocrinology* 2017; **104**: 112-125 [PMID: 26910321 DOI: 10.1159/000444803]

- 8 **Hoffmann KM**, Furukawa M, Jensen RT. Duodenal neuroendocrine tumors: Classification, functional syndromes, diagnosis and medical treatment. *Best Pract Res Clin Gastroenterol* 2005; **19**: 675-697 [PMID: [16253893](#) DOI: [10.1016/j.bpg.2005.05.009](#)]
- 9 **Gibril F**, Schumann M, Pace A, Jensen RT. Multiple endocrine neoplasia type 1 and Zollinger-Ellison syndrome: a prospective study of 107 cases and comparison with 1009 cases from the literature. *Medicine (Baltimore)* 2004; **83**: 43-83 [PMID: [14747767](#) DOI: [10.1097/01.md.0000112297.72510.32](#)]
- 10 **Jensen RT**, Rindi G, Arnold R, Lopes JM, Brandi ML, Bechstein WO, Christ E, Taal BG, Knigge U, Ahlman H, Kwekkeboom DJ, O'Toole D. Frascati Consensus Conference; European Neuroendocrine Tumor Society. Well-differentiated Duodenal Tumour/Carcinoma (Excluding Gastrinomas). *Neuroendocrinology* 2007; **84**: 165-172 [DOI: [10.1159/000098008](#)]
- 11 **Xavier S**, Rosa B, Cotter J, Gastroenterology DO, Ave CHDA, Laboratory I, Minho UO, Gualtar CD, Institute LHS, Sciences SOH. Small bowel neuroendocrine tumors: From pathophysiology to clinical approach. *World Journal of Gastrointestinal Pathophysiology* 2016 [DOI: [10.4291/wjgp.v7.i1.117](#)]
- 12 **Okubo Y**, Yokose T, Motohashi O, Miyagi Y, Yoshioka E, Suzuki M, Washimi K, Kawachi K, Nito M, Nemoto T, Shibuya K, Kameda Y. Duodenal Rare Neuroendocrine Tumor: Clinicopathological Characteristics of Patients with Gangliocytic Paraganglioma. *Gastroenterol Res Pract* 2016; **2016**: 5257312 [PMID: [28096810](#) DOI: [10.1155/2016/5257312](#)]
- 13 **Reznek RH**. CT/MRI of neuroendocrine tumours. *Cancer Imaging* 2006; **6**: S163-S177 [PMID: [17114072](#) DOI: [10.1102/1470-7330.2006.9037](#)]
- 14 **Junik R**, Drobik P, Małkowski B, Kobus-Błachnio K. The role of positron emission tomography (PET) in diagnostics of gastroenteropancreatic neuroendocrine tumours (GEP NET). *Adv Med Sci* 2006; **51**: 66-68 [PMID: [17357280](#)]
- 15 **Man D**, Wu J, Shen Z, Zhu X. Prognosis of patients with neuroendocrine tumor: a SEER database analysis. *Cancer Manag Res* 2018; **10**: 5629-5638 [PMID: [30519109](#) DOI: [10.2147/CMAR.S174907](#)]
- 16 **Nabi Z**, Pradev I, Basha J, Reddy DN, Darishetty S. Exposed versus non-exposed endoscopic full thickness resection for duodenal sub-epithelial lesions: A tertiary care center experience. (with videos). *iGIE* 2023; **2**: 154-160 [DOI: [10.1016/j.igie.2023.04.004](#)]
- 17 **Granata A**, Martino A, Zito FP, Ligresti D, Amata M, Lombardi G, Traina M. Exposed endoscopic full-thickness resection for duodenal submucosal tumors: Current status and future perspectives. *World J Gastrointest Endosc* 2022; **14**: 77-84 [PMID: [35316982](#) DOI: [10.4253/wjge.v14.i2.77](#)]
- 18 **Pavel M**, Baudin E, Couvelard A, Krenning E, Öberg K, Steinmüller T, Anlauf M, Wiedenmann B, Salazar R; Barcelona Consensus Conference participants. ENETS Consensus Guidelines for the management of patients with liver and other distant metastases from neuroendocrine neoplasms of foregut, midgut, hindgut, and unknown primary. *Neuroendocrinology* 2012; **95**: 157-176 [PMID: [22262022](#) DOI: [10.1159/000335597](#)]
- 19 **Cives M**, Pelle' E, Quaresmini D, Rizzo FM, Tucci M, Silvestris F. The Tumor Microenvironment in Neuroendocrine Tumors: Biology and Therapeutic Implications. *Neuroendocrinology* 2019; **109**: 83-99 [PMID: [30699437](#) DOI: [10.1159/000497355](#)]
- 20 **Xu J**. Current treatments and future potential of surufatinib in neuroendocrine tumors (NETs). *Ther Adv Med Oncol* 2021; **13**: 17588359211042689 [PMID: [34484432](#) DOI: [10.1177/17588359211042689](#)]
- 21 **Delle Fave G**, O'Toole D, Sundin A, Taal B, Ferolla P, Ramage JK, Ferone D, Ito T, Weber W, Zheng-Pei Z, De Herder WW, Pascher A, Ruszniewski P; Vienna Consensus Conference participants. ENETS Consensus Guidelines Update for Gastroduodenal Neuroendocrine Neoplasms. *Neuroendocrinology* 2016; **103**: 119-124 [PMID: [26784901](#) DOI: [10.1159/000443168](#)]



Published by **Baishideng Publishing Group Inc**  
7041 Koll Center Parkway, Suite 160, Pleasanton, CA 94566, USA

**Telephone:** +1-925-3991568

**E-mail:** [bpgoffice@wjgnet.com](mailto:bpgoffice@wjgnet.com)

**Help Desk:** <https://www.f6publishing.com/helpdesk>

<https://www.wjgnet.com>

