

文章

找到约 1,030 条结果 (用时0.09秒)

  我的个人学术档案  我的图书馆

时间不限

2017以来

2016以来

2013以来

自定义范围...

按相关性排序

按日期排序

不限语言

中文网页

简体中文网页

 包括专利 包含引用 创建快讯

小提示：只搜索中文(简体)结果，可在 学术搜索设置 指定搜索语言

### Outcome after **enteroscopy** for patients with obscure GI **bleeding**: diagnostic comparison between **double-balloon endoscopy** and **videocapsule endoscopy**

D Arakawa, N Ohmiya, M Nakamura, W Honda... - *Gastrointestinal ...*, 2009 - Elsevier... Design. A **single**-center retrospective study ... 10 Angiodysplasia represents **one** of the most frequent sources of recurrent **bleeding**, even though it was endoscopically treated. ... biopsy channel of 2.2 mm (EN-450P5) or 2.8 mm (EN-450T5), a flexible overtube, and a **balloon** controller ...

☆ 99 被引用次数: 184 相关文章 所有 8 个版本

### A retrospective analysis of **emergency double-balloon enteroscopy** for **small-bowel bleeding**

K Mönkemüller, H Neumann, F Meyer, R Kuhn... - ..., 2009 - thieme-connect.com

... of epinephrine (n = 3), and use of fibrin glue (n = 1). In **one** patient with a ... First, we found that in patients investigated for **overt** obscure GIB with **emergent** DBE it is ... an impetus to prospectively evaluate the utility of a conservative, radiological, or **emergency** endoscopic approach ...

☆ 99 被引用次数: 64 相关文章 所有 5 个版本

### Long-term outcomes after **double-balloon enteroscopy** for obscure **gastrointestinal bleeding**

LB Gerson, MA Batenic, SL Newsom, A Ross... - *Clinical ...*, 2009 - Elsevier... **Double-Balloon Endoscopy** Examinations. ... our study included the low patient response rate, the **small** number of patients undergoing total **enteroscopy**, lack of ... Previous **abdominal** surgery with fixed **bowel** and large body habitus found in approximately **one** third of our patients ...

☆ 99 被引用次数: 105 相关文章 所有 10 个版本

### The role of **endoscopy** in the management of obscure GI **bleeding**

L Fisher, ML Krinsky, MA Anderson... - *Gastrointestinal ...*, 2010 - Elsevier... Deep **enteroscopy** encompasses both BAE (ie, **single** and **double balloon** systems) and spiral ... source (53/56 patients), subsequent intraoperative **endoscopy** was negative in only **one** patient ...[\[HTML\] cghjournal.org](#)

Name of journal: *World Journal of Gastroenterology*

Manuscript NO: 36029

Manuscript Type: CASE REPORT

**Emergent single-balloon enteroscopy for overt bleeding of small intestinal vascular malformation**

Chung CS *et al.* Emergent enteroscopy for obscure GI bleeding

Chen-Shuan Chung, Kuan-Chih Chen, Yueh-Hung Chou, Kuo-Hsin Chen

### Abstract

A 28-year-old man presented with anemia symptoms and intermittent tarry stool passage for three days. No stigmata of hemorrhage were identified

### Match Overview

1	Internet 17 words crawled on 19-Jul-2017 <a href="http://www.thieme-connect.com">www.thieme-connect.com</a>	1%
2	Internet 16 words crawled on 31-Aug-2017 <a href="http://uu.diva-portal.org">uu.diva-portal.org</a>	1%
3	Internet 12 words crawled on 21-Jun-2017 <a href="http://www.jscimedcentral.com">www.jscimedcentral.com</a>	1%

- 时间不限
- 2017以来
- 2016以来
- 2013以来
- 自定义范围...

- 按相关性排序
- 按日期排序

- 不限语言
- 中文网页
- 简体中文网页

- 包括专利
- 包含引用

创建快讯

小提示: 只搜索中文(简体)结果, 可在 学术搜索设置 指定搜索语言

Outcome after **enteroscopy** for patients with obscure GI **bleeding**: diagnostic comparison between double-**balloon endoscopy** and videocapsule **endoscopy**  
 D Arakawa, N Ohmiya, M Nakamura, W Honda... - *Gastrointestinal ...*, 2009 - Elsevier  
 ... Design. A **single**-center retrospective study ... 10 Angiodysplasia represents **one** of the most frequent sources of recurrent **bleeding**, even though it was endoscopically treated.... biopsy channel of 2.2 mm (EN-450P5) or 2.8 mm (EN-450T5), a flexible overtube, and a **balloon** controller ...  
 ☆ 99 被引用次数: 183 相关文章 所有 8 个版本

A retrospective analysis of **emergency double-balloon enteroscopy** for small-bowel **bleeding**  
 K Mönkemüller, H Neumann, F Meyer, R Kuhn... - ..., 2009 - thieme-connect.com  
 ... of epinephrine (n = 3), and use of fibrin glue (n = 1). In **one** patient with a ... First, we found that in patients investigated for **overt** obscure GIB with **emergent** DBE it is ... an impetus to prospectively evaluate the utility of a conservative, radiological, or **emergency** endoscopic approach ...  
 ☆ 99 被引用次数: 65 相关文章 所有 5 个版本

Long-term outcomes after double-**balloon enteroscopy** for obscure **gastrointestinal bleeding**  
 LB Gerson, MA Baticic, SL Newsom, A Ross... - *Clinical ...*, 2009 - Elsevier  
 ... Double-Balloon **Enteroscopy** Examinations ... our study included the low patient response rate, the **small** number of patients undergoing total **enteroscopy**, lack of ... Previous **abdominal** surgery with fixed **bowel** and large body habitus found in approximately **one** third of our patients ...  
 ☆ 99 被引用次数: 106 相关文章 所有 10 个版本

[HTML] cghjournal.org

The role of **endoscopy** in the management of obscure GI **bleeding**  
 L Fisher, ML Krinsky, MA Anderson... - *Gastrointestinal ...*, 2010 - Elsevier  
 ... Deep **enteroscopy** encompasses both BAE (ie, **single** and double **balloon** systems) and spiral ... source (53/56 patients), subsequent intraoperative **endoscopy** was negative in only **one** patient ... likely have angiectasias in the **small bowel** accessible with a **single** antegrade approach ...



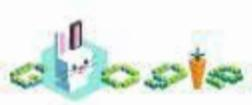

Epidermal growth factor receptor immune magnetic liposomes capture colorect



全部

图片

新闻

视频

更多

设置

工具

找到约 144,000 条结果 (用时 0.41 秒)

## [Google 学术 : Epidermal growth factor receptor immune magnetic liposomes capture colorectal circulating tumor cells with high-efficiency](#)

... targeting schemes for nanoparticle systems in cancer ... - Byrne - 被引用次数 : 1061

... nanoparticles conjugated with epidermal growth factor ... - Shevtsov - 被引用次数 : 51

... , stimuli-sensitive nanoparticulate systems for drug ... - Torchilin - 被引用次数 : 421

## [Construction of Epidermal Growth Factor Receptor Peptide Magnetic ...](#)

<https://www.ncbi.nlm.nih.gov/pubmed/27558867> ▼ [翻译此页](#)

作者 : J Ding - 2016 - [相关文章](#)

2016年8月31日 - ... of Epidermal Growth Factor Receptor Peptide Magnetic Nanovesicles with Lipid Bilayers for Enhanced Capture of Liver Cancer Circulating Tumor Cells. ... cells. EGFR peptide magnetic vesicles (EPMVs) could efficiently ...

缺少字词 : immune liposomes colorectal high

## [Construction of Epidermal Growth Factor Receptor Peptide Magnetic ...](#)

<pubs.acs.org/doi/full/10.1021/acs.analchem.6b01443> ▼ [翻译此页](#)

作者 : J Ding - 2016 - [相关文章](#)

2016年8月25日 - Highly efficient recognition and separation of circulating tumor cells (CTCs) from ... such as immune magnetic beads and magnetic liposomes. ... EPMVs with high affinity for EGFR-expressing cancer cells may be potential tools for CTC capture. .... The resulting synergistic effects led to the high CTC capture ...

## [Construction of Epidermal Growth Factor Receptor Peptide Magnetic ...](#)

<pubs.acs.org/doi/abs/10.1021/acs.analchem.6b01443> ▼ [翻译此页](#)

作者 : J Ding - 2016 - [相关文章](#)

2016年8月25日 - ... Fats, and Waxes · Physical Properties of Synthetic High Polymers · Plastics Fabrication ... EGFR peptide magnetic vesicles (EPMVs) could efficiently ... cancer showed that EPMVs could be effectively applied for CTC capture. ... Assists Circulating Tumor Cell Identification and Colorectal Cancer Diagnosis.

缺少字词 : immune liposomes

## [Nanomaterials for the Capture and Therapeutic Targeting of ...](#)

<https://link.springer.com/article/10.1007/s12195-017-0497-4> - [翻译此页](#)

作者 : Z Zhang - 2017

2017年7月20日 - Circulating tumor cells are a hallmark of cancer metastasis which accounts for ...