

World Journal of *Clinical Cases*

World J Clin Cases 2024 January 16; 12(2): 236-465



EDITORIAL

- 236 Use of artificial intelligence in the field of pain medicine
Chang MC

ORIGINAL ARTICLE**Retrospective Study**

- 240 Ultrasound blood flow characteristics changes in fetal umbilical artery thrombosis: A retrospective analysis
Hong SJ, Hong LW, He XQ, Zhong XH
- 249 Electroencephalogram findings in 10 patients with post-stroke epilepsy: A retrospective study
Wen LM, Li R, Wang YL, Kong QX, Xia M
- 256 Exploration of cardiac rehabilitation nursing for elderly patients with myocardial infarction based on individualized cardiac rehabilitation
Liu HN, Gao B
- 267 Survival benefit of concurrent chemoradiotherapy for advanced ampulla of Vater cancer
Kwon CH, Seo HI, Kim DU, Han SY, Kim S, Lee NK, Hong SB, Ahn JH, Park YM, Noh BG
- 276 Utility of plasma D-dimer for diagnosis of venous thromboembolism after hepatectomy
Miyake T, Yanagimoto H, Tsugawa D, Akita M, Asakura R, Arai K, Yoshida T, So S, Ishida J, Urade T, Nanno Y, Fukushima K, Gon H, Komatsu S, Asari S, Toyama H, Kido M, Ajiki T, Fukumoto T
- 285 Lenvatinib combined with sintilimab plus transarterial chemoembolization as first-line treatment for advanced hepatocellular carcinoma
Sun SS, Guo XD, Li WD, Chen JL

Observational Study

- 293 Timing theory integrated nursing combined behavior change integrated theory of nursing on primiparous influence
He YX, Lv Y, Lan TT, Deng F, Zhang YY
- 302 Inverse relationship between platelet Akt activity and hippocampal atrophy: A pilot case-control study in patients with diabetes mellitus
Tokuda H, Hori T, Mizutani D, Hioki T, Kojima K, Onuma T, Enomoto Y, Doi T, Matsushima-Nishiwaki R, Ogura S, Iida H, Iwama T, Sakurai T, Kozawa O

Randomized Controlled Trial

- 314 Impact of continuous care on cardiac function in patients with lung cancer complicated by coronary heart disease
Gao T, Luo JL, Guo P, Hu XW, Wei XY, Hu Y

- 322 Use of cognitive-behavioral career coaching to reduce work anxiety and depression in public employees
Otu MS, Sefotho MM

META-ANALYSIS

- 335 Efficacy and safety of Yangxue Qingnao Granules in treatment of migraine: A systematic review and meta-analysis
Zhou B, Wang GS, Yao YN, Hao T, Li HQ, Cao KG

CASE REPORT

- 346 Use of MLC901 in cerebral venous sinus thrombosis: Three case reports
Arsovska AA, Venketasubramanian N
- 354 Primary biliary cholangitis presenting with granulomatous lung disease misdiagnosed as lung cancer: A case report
Feng SL, Li JY, Dong CL
- 361 Asymptomatic low-grade appendiceal mucinous neoplasm: A case report
Yao MQ, Jiang YP, Wang YY, Mou YP, Fan JX
- 367 Surgically treating a rare and asymptomatic intraductal papillary neoplasm of the bile duct: A case report
Zhu SZ, Gao ZF, Liu XR, Wang XG, Chen F
- 374 Absence of enhancement in a lesion does not preclude primary central nervous system T-cell lymphoma: A case report
Kim CS, Choi CH, Yi KS, Kim Y, Lee J, Woo CG, Jeon YH
- 383 Mental retardation, seizures and language delay caused by new SETD1B mutations: Three case reports
Ding L, Wei LW, Li TS, Chen J
- 392 Three cancers in the renal pelvis, bladder, and colon: A case report
Chen J, Huang HY, Zhou HC, Liu LX, Kong CF, Zhou Q, Fei JM, Zhu YM, Liu H, Tang YC, Zhou CZ
- 399 Severe aconite poisoning successfully treated with veno-arterial extracorporeal membrane oxygenation: A case report
Kohara S, Kamijo Y, Kyan R, Okada I, Hasegawa E, Yamada S, Imai K, Kaizaki-Mitsumoto A, Numazawa S
- 405 Chemotherapy combined with bevacizumab for small cell lung cancer with brain metastases: A case report
Yang HY, Xia YQ, Hou YJ, Xue P, Zhu SJ, Lu DR
- 412 Diagnostic challenges and individualized treatment of cervical adenocarcinoma metastases to the breast: A case report
Akers A, Read S, Feldman J, Gooden C, English DP
- 418 Subsequent bilateral acute carpal tunnel syndrome due to tophaceous infiltration: A case report
Yeoh SC, Wu WT, Shih JT, Su WC, Yeh KT

- 425 Uniportal video-assisted thoracoscopic fissureless right upper lobe anterior segmentectomy for inflammatory myofibroblastic tumor: A case report
Ahn S, Moon Y
- 431 Hybrid treatment of varied orthodontic appliances for a patient with skeletal class II and temporomandibular joint disorders: A case report and review of literature
Lu T, Mei L, Li BC, Huang ZW, Li H
- 443 Significant improvement after sensory tricks and trunk strength training for Parkinson's disease with antecollis and camptocormia: A case report
Wang JR, Hu Y
- 451 Granulomatous mastitis in a 50-year-old male: A case report and review of literature
Cui LY, Sun CP, Li YY, Liu S
- 460 Double-chambered left ventricle with a thrombus in an asymptomatic patient: A case report
Kim N, Yang IH, Hwang HJ, Sohn IS

ABOUT COVER

Editorial Board Member of *World Journal of Clinical Cases*, Xin Ye, MD, Professor, Department of Oncology, The First Affiliated Hospital of Shandong First Medical University, Jinan 250014, Shandong Province, China.
yexintaian2020@163.com

AIMS AND SCOPE

The primary aim of *World Journal of Clinical Cases* (WJCC, *World J Clin Cases*) is to provide scholars and readers from various fields of clinical medicine with a platform to publish high-quality clinical research articles and communicate their research findings online.

WJCC mainly publishes articles reporting research results and findings obtained in the field of clinical medicine and covering a wide range of topics, including case control studies, retrospective cohort studies, retrospective studies, clinical trials studies, observational studies, prospective studies, randomized controlled trials, randomized clinical trials, systematic reviews, meta-analysis, and case reports.

INDEXING/ABSTRACTING

The WJCC is now abstracted and indexed in Science Citation Index Expanded (SCIE, also known as SciSearch®), Journal Citation Reports/Science Edition, Current Contents®/Clinical Medicine, PubMed, PubMed Central, Reference Citation Analysis, China Science and Technology Journal Database, and Superstar Journals Database. The 2023 Edition of Journal Citation Reports® cites the 2022 impact factor (IF) for WJCC as 1.1; IF without journal self cites: 1.1; 5-year IF: 1.3; Journal Citation Indicator: 0.26; Ranking: 133 among 167 journals in medicine, general and internal; and Quartile category: Q4.

RESPONSIBLE EDITORS FOR THIS ISSUE

Production Editor: *Hua-Ge Yin*; Production Department Director: *Xu Guo*; Editorial Office Director: *Jin-Lei Wang*.

NAME OF JOURNAL

World Journal of Clinical Cases

ISSN

ISSN 2307-8960 (online)

LAUNCH DATE

April 16, 2013

FREQUENCY

Thrice Monthly

EDITORS-IN-CHIEF

Bao-Gan Peng, Salim Surani, Jerzy Tadeusz Chudek, George Kontogeorgos, Maurizio Serati

EDITORIAL BOARD MEMBERS

<https://www.wjgnet.com/2307-8960/editorialboard.htm>

PUBLICATION DATE

January 16, 2024

COPYRIGHT

© 2024 Baishideng Publishing Group Inc

INSTRUCTIONS TO AUTHORS

<https://www.wjgnet.com/bpg/gerinfo/204>

GUIDELINES FOR ETHICS DOCUMENTS

<https://www.wjgnet.com/bpg/GerInfo/287>

GUIDELINES FOR NON-NATIVE SPEAKERS OF ENGLISH

<https://www.wjgnet.com/bpg/gerinfo/240>

PUBLICATION ETHICS

<https://www.wjgnet.com/bpg/GerInfo/288>

PUBLICATION MISCONDUCT

<https://www.wjgnet.com/bpg/gerinfo/208>

ARTICLE PROCESSING CHARGE

<https://www.wjgnet.com/bpg/gerinfo/242>

STEPS FOR SUBMITTING MANUSCRIPTS

<https://www.wjgnet.com/bpg/GerInfo/239>

ONLINE SUBMISSION

<https://www.f6publishing.com>



Mental retardation, seizures and language delay caused by new SETD1B mutations: Three case reports

Le Ding, Li-Wan Wei, Tai-Song Li, Jing Chen

Specialty type: Medicine, research and experimental

Provenance and peer review: Unsolicited article; Externally peer reviewed.

Peer-review model: Single blind

Peer-review report's scientific quality classification

Grade A (Excellent): 0
Grade B (Very good): B
Grade C (Good): 0
Grade D (Fair): 0
Grade E (Poor): 0

P-Reviewer: Malik S, Pakistan

Received: September 19, 2023

Peer-review started: September 19, 2023

First decision: November 20, 2023

Revised: December 1, 2023

Accepted: December 22, 2023

Article in press: December 22, 2023

Published online: January 16, 2024



Le Ding, Jing Chen, Department of Neurology, Children's Hospital of Nanjing Medical University, Nanjing 210000, Jiangsu Province, China

Li-Wan Wei, Tai-Song Li, Chigene (Beijing) Translational Medical Research Center, Co. Ltd., Beijing 101111, China

Corresponding author: Jing Chen, MD, Doctor, Department of Neurology, Children's Hospital of Nanjing Medical University, No. 72 Guangzhou Road, Gulou District, Nanjing 210000, Jiangsu Province, China. dr.chenj@njmu.edu.cn

Abstract

BACKGROUND

The *SETD1B* gene is instrumental in human intelligence and nerve development. Mutations in the *SETD1B* gene have been linked in recent studies to neurodevelopmental disorders, seizures, and language delay.

CASE SUMMARY

This study aimed to analyze the clinical manifestations and treatment of three patients suffering from mental retardation, epilepsy, and language delay resulting from a new mutation in the *SETD1B* gene. Three individuals with these symptoms were selected, and their clinical symptoms, gene test results, and treatment were analyzed. This article discusses the impact of the *SETD1B* gene mutation on patients and outlines the treatment approach. Among the three patients (two females and one male, aged 8, 4, and 1, respectively), all exhibited psychomotor retardation, attention deficit, and hyperactivity disorder, and two had epilepsy. Antiepileptic treatment with sodium tripropylprostate halted the seizures in the affected child, although mental development remained somewhat delayed. Whole exome sequencing revealed new mutations in the *SETD1B* gene for all patients, specifically with c.5473C>T (p.Arg1825trp), c.4120C>T (p.Gln1374*, 593), c.14_15insC (p.His5Hisfs*33).

CONCLUSION

Possessing the *SETD1B* gene mutation may cause mental retardation accompanied by seizures and language delay. Although the exact mechanism is not fully understood, interventions such as drug therapy, rehabilitation training, and family support can assist patients in managing their symptoms and enhancing their quality of life. Furthermore, genetic testing supplies healthcare providers with more precise diagnostic and therapeutic guidance, informs families about genetic disease risks, and contributes to understanding disease pathogenesis and

drug research and development.

Key Words: Neurodevelopmental disorder; Seizure; *SETD1B* gene; Whole-exome sequencing; New mutation; Case report

©The Author(s) 2024. Published by Baishideng Publishing Group Inc. All rights reserved.

Core Tip: This study identified three novel mutations in the *SETD1B* gene: c.5473C>T (p.Arg1825Trp), c.4120C>T (p.Gln1374*, 593), c.14_15insC (p.His5Hisfs*33). The findings suggest that these mutations may result in overall developmental delays and intellectual disabilities, thereby broadening the known phenotypic spectrum of the *SETD1B* gene. Additionally, the study highlighted the potential pathological connection between SETD1B abnormalities and neurodevelopmental retardation associated with epilepsy.

Citation: Ding L, Wei LW, Li TS, Chen J. Mental retardation, seizures and language delay caused by new SETD1B mutations: Three case reports. *World J Clin Cases* 2024; 12(2): 383-391

URL: <https://www.wjgnet.com/2307-8960/full/v12/i2/383.htm>

DOI: <https://dx.doi.org/10.12998/wjcc.v12.i2.383>

INTRODUCTION

Mental retardation with seizures and language delay (IDDSELD) (OMIM: 619000) typically manifests within the first few years of a child's life. This genetic disease, inherited in an autosomal dominant (AD) manner, is marked by general developmental delay with accompanying speech and language impairments. Several affected individuals also display behavioral anomalies, including the most common ones, like autism spectrum disorder and anxiety. Other observable characteristics could include facial abnormalities, slender fingers, and changes in skin pigmentation[1]. Scientific studies have shown that the rare variations in the coding region of *SETD1B*, along with deletions of large *SETD1B* fragments caused by copy number variations, are connected to neurodevelopmental retardation. Specifically, IDDSELD results from a heterozygous mutation of the *SETD1B* gene[2,3]. Patients with a microdeletion in *SETD1B* exhibit similar phenotypes-related symptoms, such as seizures, mental retardation, language difficulties, and bradykinesia[2-5].

CASE PRESENTATION

Chief complaints

Case 1: An 8-year-old girl was brought to the Department of Neurology at the Children's Hospital affiliated with Nanjing Medical University due to "repeated episodes of confusion" (Table 1).

Case 2: A boy aged four years and eight months presented to our department because of delays in their nervous system development (Table 1).

Case 3: A girl aged one year and one month demonstrated motor retardation, seizure, but appeared to have normal intelligence (Table 1).

History of present illness

Case 1: Currently, the mental development of child 1 is slightly lagging, her progress is slow, and she is willing to engage with others, but her concentration is inconsistent, and she displays little emotion. Her motor development is normal. The DSM-IV hyperactivity diagnostic scale scored 3 points for hyperactivity and 9 points for attention deficit, with an IQ of 52 points (Table 1).

Case 2: Child 2 could only utter single words and occasionally sought help but were reluctant to engage with others (Table 1).

Case 3: Child 3 had a history of seizures with upward rolling of the eyes, occurring 0-10 times per day. At 10 mo old, the child was able to sit up, and at 1 year old, the child started to crawl. Currently, the child can walk with support (Table 1).

History of past illness

Case 1: Child 1 was diagnosed with epilepsy, characterized by typical absence seizures, and was started on sodium valproate (VPA) antiepileptic therapy on May 22, 2017. However, the seizures continued six months into the treatment. Upon the addition of lamotrigine (LTG), seizures persisted during the drug titration phase but ceased after three months.

Case 2: Child 2 started walking independently at the age of two. He was capable of expressing his own needs and

Table 1 The result of gene detection and the main clinical phenotypes of the three children

Child No.	Child 1	Child 2	Child 3
Age	Eight years old	Four years and eight months	one year and one month
Gender	Female	Male	Female
Gene	SETD1B	SETD1B	SETD1B
Nationality, ethnic group	Chinese, Han	Chinese, Han	Chinese, Han
Exon	exon 14	exon 11	exon 1
Parental consanguinity	No	No	No
Nucleotide change	c.5473C>T	c.4120C>T	c.14_15insC
Amino acid change	p.Arg1825Trp	p.Gln1374*,593	p.His5Hisfs*33
Parental consanguinity	No	No	No
Main clinical phenotypes	Seizure, EEG abnormality, attention deficit hyperactivity disorder, delayed ability to walk, epileptic encephalopathy	Impaired social interactions, delayed speech and language development, global developmental delay, motor delay, dyskinesia	Seizure, motor delay, myoclonus, fair hair, EEG abnormality, abnormal dermatoglyphics, delayed ability to walk

EEG: Electroencephalogram.

recognizing basic facial features.

Case 3: Child 3 had a history of seizure.

Personal and family history

Case 1: The personal history of child 1 includes being the first child born full-term through an elective cesarean section G1P1 without history of labor complications or hypoxia and no family history of genetic or similar disorders. Her last recorded visit was on May 12, 2022. The parents were not blood relatives.

Case 2: Child 2 had a two-year-old brother who only occasionally speaks in single words. The parents had no family history, and were not blood relatives.

Case 3: The parents of child 3 had no family history, and were not blood relatives.

Physical examination

Case 1: Physical examination of child 1 showed a weight of 32 kg, a height of 112 cm, and a blood pressure of 95/60 mmHg. She was conscious and mentally responsive, with no abnormalities detected in the heart, lungs, or abdomen. Limb muscle tension and strength were normal.

Case 2: Child 2 exhibited unusual hand movements and a tendency to talk to themselves. His eye contact was fair, but he was non-responsive to questions.

Case 3: Child 3 was conscious, with a stable breathing pattern, soft neck, normal muscle strength and muscle tone in her limbs. Her hair was fair, and her skin striations on both lower limbs are asymmetric.

Laboratory examinations

Case 1: The nervous system examination of child 1 did not find any exceptions. Her auxiliary examinations, including tests for urine, blood, stool, liver and kidney function, and electrolytes, revealed no abnormalities.

Case 2: Child 2 slept well and had normal urinary and bowel functions.

Case 3: The laboratory test results of child 3 were all normal.

Imaging examinations

Case 1: The electroencephalogram examination of child 1 revealed abnormalities, including widespread 3 Hz spikes and slow waves, and a typical absence seizure was detected. Five video-electroencephalogram examinations during the course of her illness again showed widespread 3 Hz spike and slow waves, with a pointed slow wave distribution in the right Rolandic region (Figure 1).



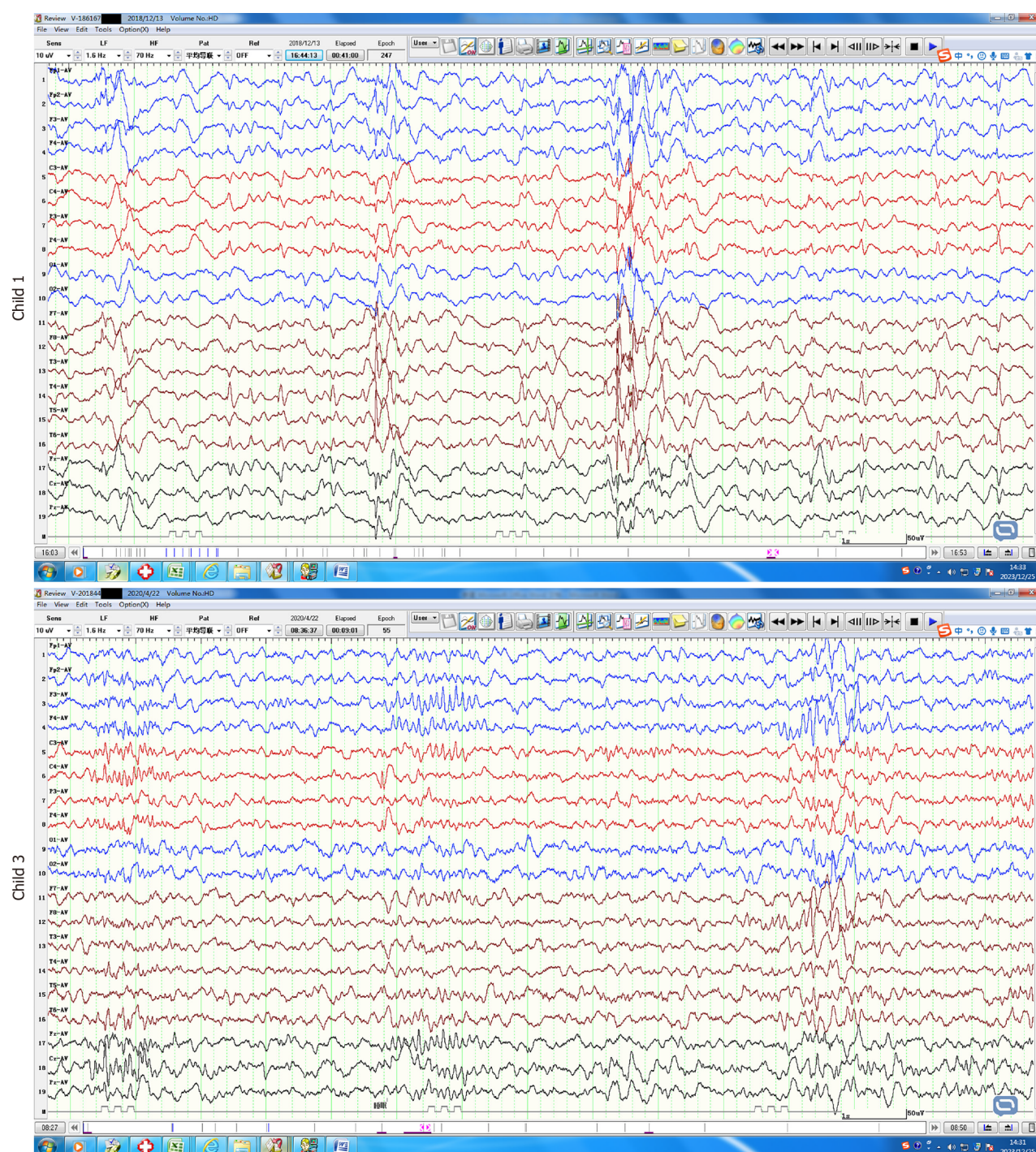

DOI: 10.12998/wjcc.v12.i2.383 Copyright ©The Author(s) 2024.

Figure 1 Video electroencephalogram findings.

Case 2: The brain magnetic resonance imaging results of child 2 showed no significant abnormalities.

Case 3: During video electroencephalogram examinations of child 3, epileptic waves were detected and myoclonic seizures were observed more than ten times (Figure 1). She was susceptible to convulsions, sometimes accompanied by a bilateral upward turn of the eyes.

Whole-exome sequencing

DNA was extracted from the peripheral blood of the patients and their parents. DNA was submitted to Chigene (Beijing) Translational Medical Research Center Co. Ltd for trio (including the proband and both parents) whole-exome sequencing. Protein-coding exome enrichment was performed using xGen Exome Research Panel v2.0 (IDT, Iowa, United States), which consists of 429826 individually synthesized and quality-controlled probes targeting 39 Mb protein-coding region (19396 genes) of the human genome, covering 51 Mb end-to-end tiled probe space. High-throughput sequencing

was performed by MGISEQ-T7 series sequencer, and not less than 99% of target sequence were sequenced. The sequencing process was performed by Chigene (Beijing) Translational Medical Research Center Co. Ltd.

Bioinformatics analysis

The Fastp software was used to perform quality control on the raw data, removing adapter sequences and low-quality reads. The Burrows-Wheeler Aligner software was used to align the sequencing sequence with the Ensemble reference genome GRCh37/hg19. Then, the GATK software was used to analyze the single nucleotide polymorphisms (SNPs) and indels. Finally, the detected SNPs and indels were filtered and screened based on sequencing depth and mutation quality to obtain high-quality and reliable mutations. In this filtering strategy, a single whole exome sequencing (WES) sample contains approximately 13.5 G-14 G of raw data, which is then filtered to produce approximately 12 G-12.5 G of clean data. The self-developed variant annotation software of Chigene company was used to annotate high-quality variants detected with major databases (such as dbSNP, 1000 Genomes, gnomAD, OMIM, HGMD, ClinVar, *etc.*). Provean, SIFT, Revel and other software were used for protein hazard prediction, while MaxEntScan, spliceAI and other software were used for splicing impact prediction. Variants that may have harmful effects on protein structure were ultimately screened out.

Gene detection

Following the signing of informed consent by the children's family members, 3 mL of peripheral venous anticoagulant was extracted from each child and their parents and sent to the Beijing Full Spectrum Medical Laboratory for WES. The results revealed that the first child had a heterozygous variant c.5473C>T in the *SETD1B* gene, leading to the conversion of arginine to tryptophan at position 1825 (p.Arg1825Trp). The second child possessed the heterozygous variant c.4120C>T, resulting in early termination at the 1374th amino acid (p.Gln1374*,593). The third child carried a heterozygous variant c.14_15insC, leading to premature termination at the fifth amino acid position (p.His5Hisfs*33).

The WES findings were confirmed by Sanger sequencing (Figure 2) and simulated using protein structure software (Figure 3). These mutations were not found in the children's parents, indicating that they were new heterozygous mutations, consistent with the pathogenesis of AD diseases. The phenotype and genotype of the proband and family members aligned with co-segregation.

None of the three mutation sites had been reported in the existing literature, nor were they included in the ClinVar and HGMD databases. The allele frequencies of the three variants detected were not recorded in dbSNP, 1000 Genomes and gnomAD databases. According to the clinical characteristics of the study subjects and the analysis of the WES test results, the disease-causing genes that can lead to similar clinical phenotypes have not mutated, thus excluding the possibility of other diseases. The parental consanguinity was not present in these cases.

The three sites were assessed according to the American Society for Medical Genetics and Genomics guidelines (201) (Figure 4). The ratings were: c.5473C>T as causative (PS2+PM1+PM2+PP2+PP3); c.4120C>T (PVS1+PM2+PM6); c.14_15insC (PVS1+PS2). All three locations were of pathogenicity grade, in line with the rules for AD inheritance with gene mutation. In conjunction with the clinical diagnosis, mental retardation with epilepsy and language delay were identified as a result of the *SETD1B* mutation.

FINAL DIAGNOSIS

The WES results showed that three patients had pathogenic mutations in the *SETD1B* gene and were diagnosed with intellectual developmental disorder with seizures and language delay (OMIM: 619000).

TREATMENT

Case 1

Child 1 is currently being treated with oral LTG 50 mg, bid + VPA 5 mL, bid.

Case 2

Treatment information for child 2 is not available.

Case 3

Child 3 is undergoing medication treatment. She takes oral sodium VPA oral solution (Depakine) twice a day, with a dosage of 6 mL each time; simultaneously, she takes oral topiramate tablets (Topamax) twice a day, with a dosage of 37.5 mg each time.

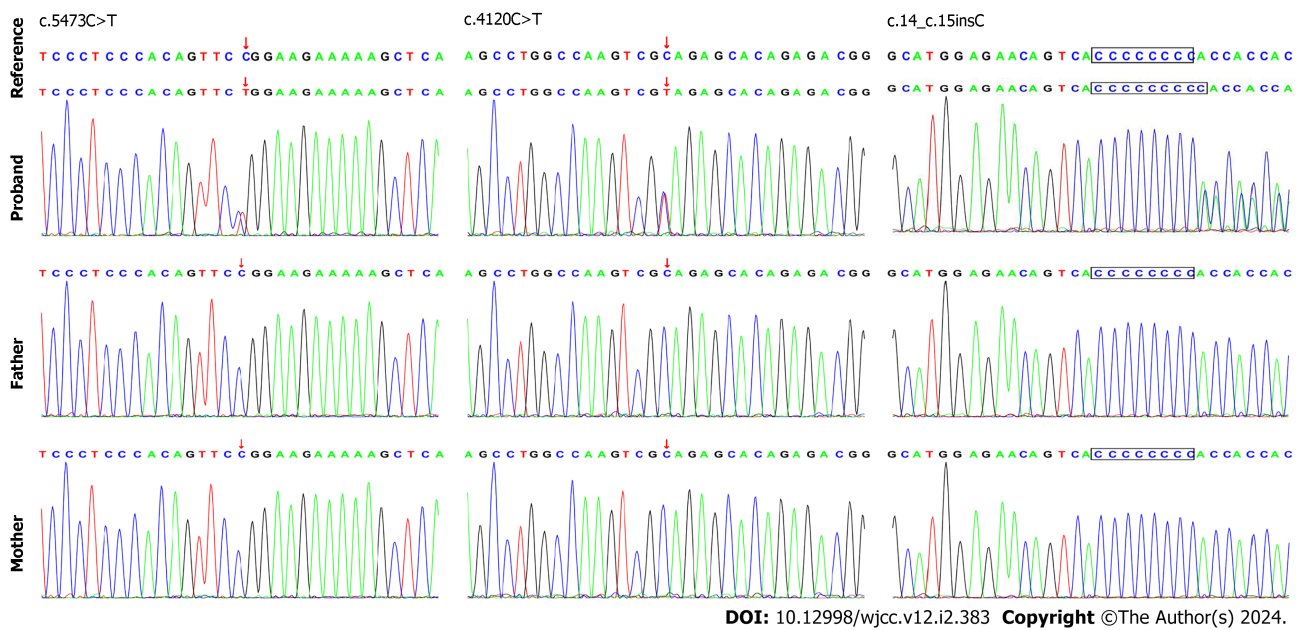

Figure 2 *SETD1B* gene mutations (red arrow).

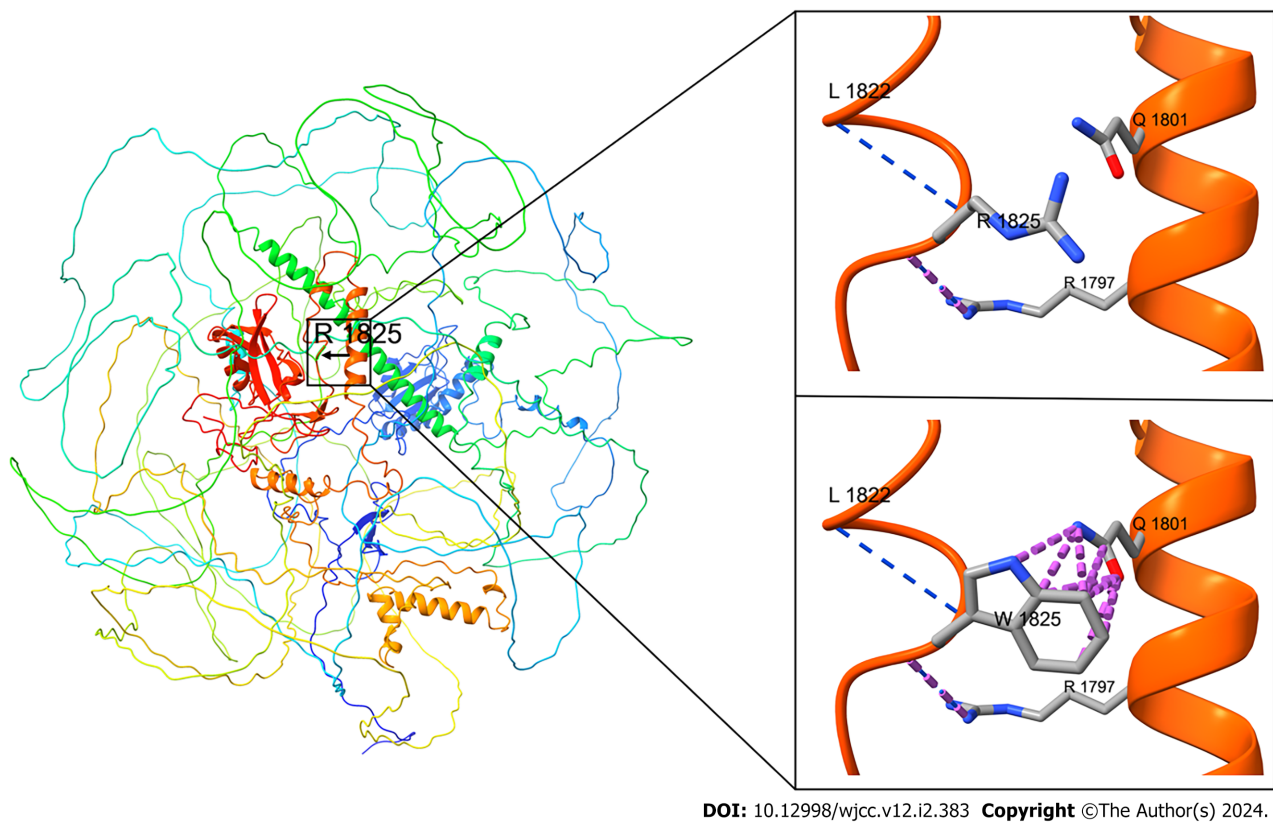

Figure 3 Three-dimensional structure diagram of SETD1B albumen. Wild-type panorama; the wild-type fragment (Arg1825) has two hydrogen bonds (blue) with Leu1822 and Arg1797, respectively. However, there is an interaction force (repulsion, purple) between the R group atom in the Trp side chain and the R group atom in the Gln1801 side chain after mutation, which is not conducive to interaction and correct protein folding, and may lead to changes in the protein conformation, thus affecting protein function, (left) upper right; mutant local map (bottom right). However, there is no hydrogen bond change before and after mutation.

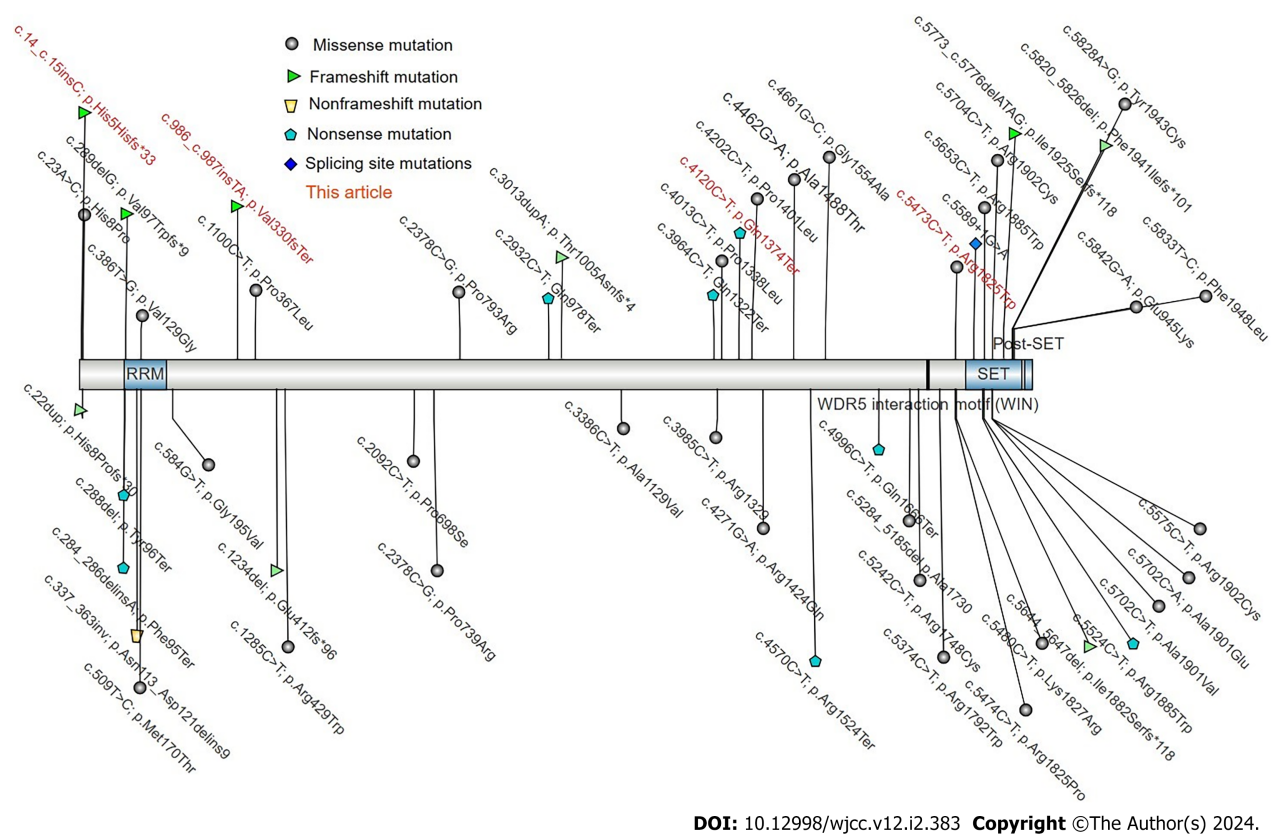

Figure 4 Mutation map of the *SETD1B* gene (large fragment deletion not shown).

Case 1

The symptoms of child 1 are well controlled and there have been no seizures.

Case 2

The information on the outcome and follow-up of child 2 is not obtained.

Case 3

Child 3 has good epilepsy control and has not had seizures for 2 years.

DISCUSSION

The *SETD1B* gene is found in the region of 12q24.31 and includes 18 exons. It encodes the SET1B protein, part of Histone methyltransferases, and features a C-terminal SET domain with an N-SET domain and a post-SET peptide on either side [2,6]. At the N-terminal, there is a tandem RNA recognition motif, which facilitates the trimethylation (H3K4me3) of the lysine site of the third histone subunit. H3K4me3 functions as a histone marker to identify gene promoters and is involved in the epigenetic regulation of gene transcription[6-8].

Methylation modification of H3K4me3 is generally linked to gene transcription activation[9]. During DNA damage, H3K4me3 at the damaged site becomes demethylated[10,11] to enhance DNA repair. Additionally, the mutation c.5473C>T (p.Arg1825Trp) of the *SETD1B* gene, in this case, is situated in the low complexity domain (LCD) of the protein, and LCD is a sequence enriched in particular amino acids, crucial for the function of transcription factors. Aberrant accumulation of low-complexity sequences is highly correlated with degenerative diseases[12].

Currently, the HGMD database contains only 20 *SETD1B* gene mutations, comprising 12 missense mutations, 1 splice site mutation, 3 frameshift mutations, 2 large fragment deletions, and 2 nonsense mutations (Figure 4).

Children 1 and 3 were diagnosed with typical absence seizures of epilepsy, displaying mental and motor development delays, slow progress, a lack of focus, and numerous minor movements, which aligns with descriptions found in the literature. Child 2 on the other hand, only exhibited generalized developmental delay, delayed motor development, and delayed speech and language development, with no seizures observed so far.

The pathogenic variation of *SETD1B* leads to a conservative phenotype encompassing intellectual disability and childhood-onset, treatment-resistant epileptic seizures[1], a finding that matches the phenotype of our patients. However, some individuals with this variation have also presented facial and ocular phenotypic abnormalities[13] in our group of patients. It is important to recognize that in certain cases documented in the literature, even without epilepsy, variations

in *SETD1B* can have a severe impact on neurodevelopment, suggesting that *SETD1B* is associated with developmental encephalopathy[14,15].

In the case of an AD pathogenic abnormality in the *SETD1B* gene, Weerts MJA documents an instance of transmission from an afflicted mother to her affected child. Thus, upon identification of the causative variant of *SETD1B* in family members showing symptoms, prenatal genetic testing becomes essential. The phenotypic traits linked to *SETD1B*-related neurodevelopmental abnormalities are not distinct, so the differential diagnosis should consider all scenarios involving intellectual developmental disorders without any other apparent symptoms. Genetic testing stands as the most effective approach in these cases.

Currently, there is no specific treatment for epilepsy connected to *SETD1B*, and all available methods are symptomatic treatments aimed at controlling epileptic seizures. In the case of child 1, seizures were effectively managed using a combination of sodium VPA and LTG. Over time, some patients may have an increased risk of cancer and other complex diseases. As a result, it is necessary to establish efficient follow-up care, and more findings from longitudinal studies are anticipated.

CONCLUSION

In conclusion, this study identified three novel mutations in the *SETD1B* gene: c.5473C>T (p.Arg1825trp), c.4120C>T (p.Gln1374*, 593), c.14_15insC (p.His5Hisfs*33). The findings suggest that these mutations may result in overall developmental delays and intellectual disabilities, thereby broadening the known phenotypic spectrum of the *SETD1B* gene. Additionally, the study highlighted the potential pathological connection between *SETD1B* abnormalities and neurodevelopmental retardation associated with epilepsy.

ACKNOWLEDGEMENTS

We are grateful to the patients and their families for participation in the study.

FOOTNOTES

Author contributions: Ding L and Wei LW contributed to manuscript writing and editing, and data collection; Li TS contributed to data analysis; Chen J contributed to conceptualization and supervision; and all authors have read and approved the final manuscript.

Supported by Key Health Science and Technology Development Project of Nanjing City, Jiangsu Province, No. ZKX19038.

Informed consent statement: Informed written consent was obtained from the patient for publication of this report and any accompanying images.

Conflict-of-interest statement: All the authors report no relevant conflicts of interest for this article.

CARE Checklist (2016) statement: The authors have read the CARE Checklist (2016), and the manuscript was prepared and revised according to the CARE Checklist (2016).

Open-Access: This article is an open-access article that was selected by an in-house editor and fully peer-reviewed by external reviewers. It is distributed in accordance with the Creative Commons Attribution NonCommercial (CC BY-NC 4.0) license, which permits others to distribute, remix, adapt, build upon this work non-commercially, and license their derivative works on different terms, provided the original work is properly cited and the use is non-commercial. See: <https://creativecommons.org/licenses/by-nc/4.0/>

Country/Territory of origin: China

ORCID number: Le Ding 0000-0002-8710-1685; Li-Wan Wei 0009-0003-5339-5464; Tai-Song Li 0009-0001-8805-4657; Jing Chen 0000-0003-3357-5444.

S-Editor: Wang JJ

L-Editor: A

P-Editor: Li X

REFERENCES

- 1 Roston A, Evans D, Gill H, McKinnon M, Isidor B, Cogné B, Mwenifumbo J, van Karnebeek C, An J, Jones SJM, Farrer M, Demos M, Connolly M, Gibson WT; CAUSES Study; EPGEN Study. SETD1B-associated neurodevelopmental disorder. *J Med Genet* 2021; **58**: 196-204 [PMID: 32546566 DOI: 10.1136/jmedgenet-2019-106756]

- 2 **Labonne JD**, Lee KH, Iwase S, Kong IK, Diamond MP, Layman LC, Kim CH, Kim HG. An atypical 12q24.31 microdeletion implicates six genes including a histone demethylase KDM2B and a histone methyltransferase SETD1B in syndromic intellectual disability. *Hum Genet* 2016; **135**: 757-771 [PMID: 27106595 DOI: 10.1007/s00439-016-1668-4]
- 3 **Palumbo O**, Palumbo P, Delvecchio M, Palladino T, Stallone R, Crisetti M, Zelante L, Carella M. Microdeletion of 12q24.31: report of a girl with intellectual disability, stereotypies, seizures and facial dysmorphisms. *Am J Med Genet A* 2015; **167A**: 438-444 [PMID: 25428890 DOI: 10.1002/ajmg.a.36872]
- 4 **Chouery E**, Choucair N, Abou Ghoch J, El Sabbagh S, Corbani S, Mégarbané A. Report on a patient with a 12q24.31 microdeletion inherited from an insulin-dependent diabetes mellitus father. *Mol Syndromol* 2013; **4**: 136-142 [PMID: 23653585 DOI: 10.1159/000346473]
- 5 **Krzyzewska IM**, Maas SM, Henneman P, Lip KVD, Venema A, Baranano K, Chassevent A, Aref-Eshghi E, van Essen AJ, Fukuda T, Ikeda H, Jacquemont M, Kim HG, Labalme A, Lewis SME, Lesca G, Madrigal I, Mahida S, Matsumoto N, Rabionet R, Rajcan-Separovic E, Qiao Y, Sadikovic B, Saitu H, Sweetser DA, Alders M, Mannens MMAM. A genome-wide DNA methylation signature for SETD1B-related syndrome. *Clin Epigenetics* 2019; **11**: 156 [PMID: 31685013 DOI: 10.1186/s13148-019-0749-3]
- 6 **Lee JH**, Tate CM, You JS, Skalnik DG. Identification and characterization of the human Set1B histone H3-Lys4 methyltransferase complex. *J Biol Chem* 2007; **282**: 13419-13428 [PMID: 17355966 DOI: 10.1074/jbc.M609809200]
- 7 **Hiraide T**, Hattori A, Ieda D, Hori I, Saitoh S, Nakashima M, Saitu H. De novo variants in SETD1B cause intellectual disability, autism spectrum disorder, and epilepsy with myoclonic absences. *Epilepsia Open* 2019; **4**: 476-481 [PMID: 31440728 DOI: 10.1002/epi4.12339]
- 8 **Shinsky SA**, Monteith KE, Viggiano S, Cosgrove MS. Biochemical reconstitution and phylogenetic comparison of human SET1 family core complexes involved in histone methylation. *J Biol Chem* 2015; **290**: 6361-6375 [PMID: 25561738 DOI: 10.1074/jbc.M114.627646]
- 9 **Xu R**, Li C, Liu X, Gao S. Insights into epigenetic patterns in mammalian early embryos. *Protein Cell* 2021; **12**: 7-28 [PMID: 32671792 DOI: 10.1007/s13238-020-00757-z]
- 10 **Gong F**, Clouaire T, Aguirrebengoa M, Legube G, Miller KM. Histone demethylase KDM5A regulates the ZMYND8-NuRD chromatin remodeler to promote DNA repair. *J Cell Biol* 2017; **216**: 1959-1974 [PMID: 28572115 DOI: 10.1083/jcb.201611135]
- 11 **Hendriks IA**, Treffers LW, Verlaan-de Vries M, Olsen JV, Vertegaal ACO. SUMO-2 Orchestrates Chromatin Modifiers in Response to DNA Damage. *Cell Rep* 2015; **10**: 1778-1791 [PMID: 25772364 DOI: 10.1016/j.celrep.2015.02.033]
- 12 **Zhou X**, Lin Y, Kato M, Mori E, Liszczak G, Sutherland L, Sysoev VO, Murray DT, Tycko R, McKnight SL. Transiently structured head domains control intermediate filament assembly. *Proc Natl Acad Sci U S A* 2021; **118** [PMID: 33593918 DOI: 10.1073/pnas.2022121118]
- 13 **Hiraide T**, Nakashima M, Yamoto K, Fukuda T, Kato M, Ikeda H, Sugie Y, Aoto K, Kaname T, Nakabayashi K, Ogata T, Matsumoto N, Saitu H. De novo variants in SETD1B are associated with intellectual disability, epilepsy and autism. *Hum Genet* 2018; **137**: 95-104 [PMID: 29322246 DOI: 10.1007/s00439-017-1863-y]
- 14 **Baple E**, Palmer R, Hennekam RC. A microdeletion at 12q24.31 can mimic beckwith-wiedemann syndrome neonatally. *Mol Syndromol* 2010; **1**: 42-45 [PMID: 20648245 DOI: 10.1159/000275671]
- 15 **Qiao Y**, Tyson C, Hrynachak M, Lopez-Rangel E, Hildebrand J, Martell S, Fawcett C, Kasmara L, Calli K, Harvard C, Liu X, Holden JJ, Lewis SM, Rajcan-Separovic E. Clinical application of 2.7M Cytogenetics array for CNV detection in subjects with idiopathic autism and/or intellectual disability. *Clin Genet* 2013; **83**: 145-154 [PMID: 22369279 DOI: 10.1111/j.1399-0004.2012.01860.x]



Published by **Baishideng Publishing Group Inc**
7041 Koll Center Parkway, Suite 160, Pleasanton, CA 94566, USA

Telephone: +1-925-3991568

E-mail: bpgoffice@wjgnet.com

Help Desk: <https://www.f6publishing.com/helpdesk>

<https://www.wjgnet.com>

