

21,600 ResultsAny time ▾

Including results for **salmonella typhi** infection-related appendicitis a case report and brief literature review.  
Do you want results only for Samonella typhi infection-related appendicitis: a case report and brief literature review?

**[PDF] Case Report: Acute Appendicitis Associated With Typhoid ...**  
[https://jpr.mazums.ac.ir/files/site1/user\\_files\\_d...](https://jpr.mazums.ac.ir/files/site1/user_files_d...)  
appendicitis as a rare complication of **Salmonella Typhi** infection. The patient was admitted to the hospital with the chief complaints of fever, abdominal pain, diarrhea, and vomiting for more than one...

**Acute Appendicitis Associated With Typhoid Fever: A Case ...**  
<https://www.semanticscholar.org/paper/Acute...>  
A brief review of relevant literature was also performed to explore more this rare cause of a common emergency surgical procedure. Conclusions In all cases with **typhoid fever** with persistent diarrhea and...

PEOPLE ALSO ASK

- Is there such a thing as non typhoidal Salmonella? ▾
- How to tell the difference between enteric fever and appendicitis? ▾
- What are the symptoms of Salmonella gastroenteritis in children? ▾
- Can a NTS infection cause acalculous cholecystitis ( AAC ) and appendicitis? ▾

Feedback

**Mixed Salmonella Infection: Case Report and Review of the ...**  
<https://academic.oup.com/jtm/article/14/2/134/1795410> •  
Mar 15, 2007 · 3 We present a case of enteric fever caused by a mixed infection with **Salmonella Typhi** and **Salmonella Paratyphi A** in a healthy woman travelling from India. **Case report.** An 81-year-old woma...  
Cited by: 14 Author: Nelun Perera, Collin Geary, Martin Wiselka, ...  
Publish Year: 2007 Estimated Reading Time: 5 mins

**Appendicitis in non-typhoidal salmonella bacteraemia ...**

Including results for **salmonella typhi infection-related appendicitis a case report**.  
Do you want results only for **Samonella typhi infection-related appendicitis: A case report**?

### Adult Infected Salmonella Complicated with Appendicitis

<https://www.jacobspublishers.com/journals/jacobs...>

Feb 23, 2018 · We are unaware of any previous reports of **Salmonella infection related** acute suppurative **appendicitis** in adult. **Case Report** The patient is a 49-year-old female who had been well without any past history until 1day prior to admission when she ...

### Mesenteric Adenitis Caused by Salmonella Typhi: A Case ...

<https://journals.iium.edu.my/kom/index.php/imjm/article/view/1684>

Apr 01, 2021 · Both mesenteric adenitis and acute **appendicitis** may present with fever and right lower quadrant pain. This presentation makes it challenging to provide a timely and accurate diagnosis to avoid unnecessary surgery. We **report a case** of an 8-year-old who was admitted with fever and right lower quadrant pain, loss of appetite, and diarrhoea. There were tenderness and rigidity in the right lower ...

**Author:** Nik Haszroel Hysham Nik Hashim, Nur... **Publish Year:** 2021

### Images of Salmonella Typhi Infection-related Appendicitis A ...

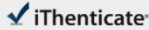
<bing.com/images>



28-Jul-2021 12:07AM

1718 words • 4 matches • 3 sources

FAQ

 iThenticate

60070\_Auto\_Edited - 副本.docx

Quotient Excluded  
Bibliography Included

3%  
0.000000

1

**Name of Journal:** *World Journal of Clinical Cases*

**Manuscript NO:** 60070

**Manuscript Type:** CASE REPORT

***Samonella typhi* infection-related appendicitis: A case report**

Zheng BH *et al.* *Samonella typhi* infection-related appendicitis

Bo-Hao Zheng, Wei-Ming Hao, Hung-Chen Lin, Guo-Guo Shang, Han Liu, Xiao-Jian Ni

Match Overview

1

**Internet** 31 words  
crawled on 28-Mar-2020  
[#publishing.blib.com.windows.net](#)

2%

2

**Internet** 14 words  
crawled on 25-Feb-2021  
[www.cureus.com](#)

1%

3

**Crossref** 12 words  
[Li-Ping Gao, Gui-Xiang Kong, Xiang Wang, Hui-Min Ma, Fei-Fei Ding, Ting-Dong Li. "Pancreatic neuroendocrine carcinoma i...](#)

1%

国内版

国际版

Samonella typhi infection-related appendicitis: A case report



ALL

IMAGES

VIDEOS

78,800 Results

Any time ▾

Including results for **salmonella typhi** infection-related appendicitis a case report.

Do you want results only for Samonella typhi infection-related appendicitis: A case report?

### Adult Infected Salmonella Complicated with Appendicitis

<https://www.jacobspublishers.com/journals/jacobs...>

Feb 23, 2018 · We are unaware of any previous reports of Salmonella infection related acute suppurative appendicitis in adult. Case Report The patient is a 49-year-old female who had been well without any past history until 1day prior to admission when she ...

### Mesenteric Adenitis Caused by Salmonella Typhi: A Case ...

<https://journals.iium.edu.my/kom/index.php/imjm/article/view/1684>

Apr 01, 2021 · Both mesenteric adenitis and acute appendicitis may present with fever and right lower quadrant pain. This presentation makes it challenging to provide a timely and accurate diagnosis to avoid unnecessary surgery. We report a case of an 8-year-old who was admitted with fever and right lower quadrant pain, loss of appetite, and diarrhoea. There were tenderness and rigidity in the right lower ...

Author: Nik Haszroel Hysham Nik Hashim, Nu... Publish Year: 2021

### Images of Salmonella Typhi Infection-related Appendicitis A ...

<bing.com/images>



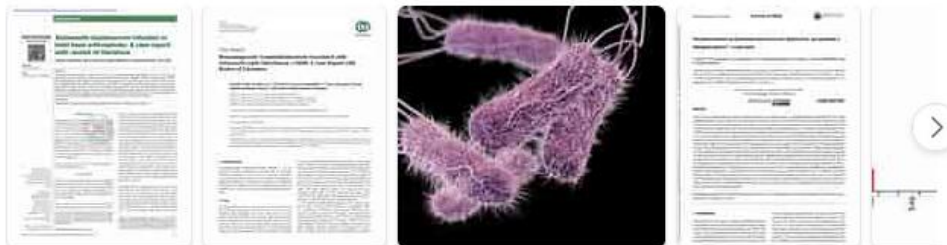

See all images >

[PDF] Mesenteric Adenitis Caused by Salmonella Typhi: A Case ...

<https://journals.iium.edu.my/kom/index.php/imjm/article/download/1684/1144/7617>