

World Journal of *Clinical Cases*

World J Clin Cases 2022 September 26; 10(27): 9550-9969



Contents

Thrice Monthly Volume 10 Number 27 September 26, 2022

OPINION REVIEW

- 9550** Psychiatric disorders and pain: The recurrence of a comorbidity
Vyshka G

REVIEW

- 9556** Cardiovascular disease and COVID-19, a deadly combination: A review about direct and indirect impact of a pandemic
Vidal-Perez R, Brandão M, Pazdernik M, Kresoja KP, Carpenito M, Maeda S, Casado-Arroyo R, Muscoli S, Pöss J, Fontes-Carvalho R, Vazquez-Rodriguez JM
- 9573** Molecular factors, diagnosis and management of gastrointestinal tract neuroendocrine tumors: An update
Pavlidis ET, Pavlidis TE

MINIREVIEWS

- 9588** Human-induced pluripotent stem cell-atrial-specific cardiomyocytes and atrial fibrillation
Leowattana W, Leowattana T, Leowattana P
- 9602** COVID-19 and the cardiovascular system-current knowledge and future perspectives
Chatzis DG, Magounaki K, Pantazopoulos I, Bhaskar SMM

ORIGINAL ARTICLE

Case Control Study

- 9611** PDCA nursing in improving quality management efficacy in endoscopic submucosal dissection
He YH, Wang F

Retrospective Study

- 9619** Impact of COVID-19 pandemic on the ocular surface
Marta A, Marques JH, Almeida D, José D, Sousa P, Barbosa I
- 9628** Anatomy and clinical application of suprascapular nerve to accessory nerve transfer
Wang JW, Zhang WB, Li F, Fang X, Yi ZQ, Xu XL, Peng X, Zhang WG
- 9641** Therapeutic effect of two methods on avulsion fracture of tibial insertion of anterior cruciate ligament
Niu HM, Wang QC, Sun RZ
- 9650** Efficacy of transcatheter arterial chemoembolization using pirarubicin-loaded microspheres combined with lobaplatin for primary liver cancer
Zhang C, Dai YH, Lian SF, Liu L, Zhao T, Wen JY

- 9657** Prognostic significance of sex determining region Y-box 2, E-cadherin, and vimentin in esophageal squamous cell carcinoma

Li C, Ma YQ

- 9670** Clinical characteristics and prognosis of orbital solitary fibrous tumor in patients from a Chinese tertiary eye hospital

Ren MY, Li J, Wu YX, Li RM, Zhang C, Liu LM, Wang JJ, Gao Y

Observational Study

- 9680** Altered heart rate variability and pulse-wave velocity after spinal cord injury

Tsou HK, Shih KC, Lin YC, Li YM, Chen HY

- 9693** Intra and extra pelvic multidisciplinary surgical approach of retroperitoneal sarcoma: Case series report

Song H, Ahn JH, Jung Y, Woo JY, Cha J, Chung YG, Lee KH

META-ANALYSIS

- 9703** Meta-analysis of gemcitabine plus nab-paclitaxel combined with targeted agents in the treatment of metastatic pancreatic cancer

Li ZH, Ma YJ, Jia ZH, Weng YY, Zhang P, Zhu SJ, Wang F

- 9714** Clinical efficacy analysis of mesenchymal stem cell therapy in patients with COVID-19: A systematic review

Cao JX, You J, Wu LH, Luo K, Wang ZX

CASE REPORT

- 9727** Treatment of gastric cancer with dermatomyositis as the initial symptom: Two case reports and review of literature

Sun XF, Gao XD, Shen KT

- 9734** Gallbladder hemorrhage—An uncommon surgical emergency: A case report

Valenti MR, Cavallaro A, Di Vita M, Zanghi A, Longo Trischitta G, Cappellani A

- 9743** Successful treatment of stage IIIB intrahepatic cholangiocarcinoma using neoadjuvant therapy with the PD-1 inhibitor camrelizumab: A case report

Zhu SG, Li HB, Dai TX, Li H, Wang GY

- 9750** Myocarditis as an extraintestinal manifestation of ulcerative colitis: A case report and review of the literature

Wang YY, Shi W, Wang J, Li Y, Tian Z, Jiao Y

- 9760** Endovascular treatment of traumatic renal artery pseudoaneurysm with a Stanford type A intramural haematoma: A case report

Kim Y, Lee JY, Lee JS, Ye JB, Kim SH, Sul YH, Yoon SY, Choi JH, Choi H

- 9768** Histiocytoid giant cellulitis-like Sweet syndrome at the site of sternal aspiration: A case report and review of literature

Zhao DW, Ni J, Sun XL

- 9776** Rare giant corneal keloid presenting 26 years after trauma: A case report
Li S, Lei J, Wang YH, Xu XL, Yang K, Jie Y
- 9783** Efficacy evaluation of True Lift®, a nonsurgical facial ligament retightening injection technique: Two case reports
Huang P, Li CW, Yan YQ
- 9790** Synchronous primary duodenal papillary adenocarcinoma and gallbladder carcinoma: A case report and review of literature
Chen J, Zhu MY, Huang YH, Zhou ZC, Shen YY, Zhou Q, Fei MJ, Kong FC
- 9798** Solitary fibrous tumor of the renal pelvis: A case report
Liu M, Zheng C, Wang J, Wang JX, He L
- 9805** Gastric metastasis presenting as submucosa tumors from renal cell carcinoma: A case report
Chen WG, Shan GD, Zhu HT, Chen LH, Xu GQ
- 9814** Laparoscopic correction of hydronephrosis caused by left paraduodenal hernia in a child with cryptorchism: A case report
Wang X, Wu Y, Guan Y
- 9821** Diagnosed corrected transposition of great arteries after cesarean section: A case report
Ichii N, Kakinuma T, Fujikawa A, Takeda M, Ohta T, Kagimoto M, Kaneko A, Izumi R, Kakinuma K, Saito K, Maeyama A, Yanagida K, Takeshima N, Ohwada M
- 9828** Misdiagnosis of an elevated lesion in the esophagus: A case report
Ma XB, Ma HY, Jia XF, Wen FF, Liu CX
- 9834** Diagnostic features and therapeutic strategies for malignant paraganglioma in a patient: A case report
Gan L, Shen XD, Ren Y, Cui HX, Zhuang ZX
- 9845** Infant with reverse-transcription polymerase chain reaction confirmed COVID-19 and normal chest computed tomography: A case report
Ji GH, Li B, Wu ZC, Wang W, Xiong H
- 9851** Pulmonary hypertension secondary to seronegative rheumatoid arthritis overlapping antisynthetase syndrome: A case report
Huang CY, Lu MJ, Tian JH, Liu DS, Wu CY
- 9859** Monitored anesthesia care for craniotomy in a patient with Eisenmenger syndrome: A case report
Ri HS, Jeon Y
- 9865** Emergency treatment and anesthesia management of internal carotid artery injury during neurosurgery: Four case reports
Wang J, Peng YM

- 9873** Resolution of herpes zoster-induced small bowel pseudo-obstruction by epidural nerve block: A case report
Lin YC, Cui XG, Wu LZ, Zhou DQ, Zhou Q
- 9879** Accidental venous port placement *via* the persistent left superior vena cava: Two case reports
Zhou RN, Ma XB, Wang L, Kang HF
- 9886** Application of digital positioning guide plates for the surgical extraction of multiple impacted supernumerary teeth: A case report and review of literature
Wang Z, Zhao SY, He WS, Yu F, Shi SJ, Xia XL, Luo XX, Xiao YH
- 9897** Iatrogenic aortic dissection during right transradial intervention in a patient with aberrant right subclavian artery: A case report
Ha K, Jang AY, Shin YH, Lee J, Seo J, Lee SI, Kang WC, Suh SY
- 9904** Pneumomediastinum and subcutaneous emphysema secondary to dental extraction: Two case reports
Ye LY, Wang LF, Gao JX
- 9911** Hemorrhagic shock due to submucosal esophageal hematoma along with mallory-weiss syndrome: A case report
Oba J, Usuda D, Tsuge S, Sakurai R, Kawai K, Matsubara S, Tanaka R, Suzuki M, Takano H, Shimoizawa S, Hotchi Y, Usami K, Tokunaga S, Osugi I, Katou R, Ito S, Mishima K, Kondo A, Mizuno K, Takami H, Komatsu T, Nomura T, Sugita M
- 9921** Concurrent severe hepatotoxicity and agranulocytosis induced by *Polygonum multiflorum*: A case report
Shao YL, Ma CM, Wu JM, Guo FC, Zhang SC
- 9929** Transient ischemic attack after mRNA-based COVID-19 vaccination during pregnancy: A case report
Chang CH, Kao SP, Ding DC
- 9936** Drug-induced lung injury caused by acetaminophen in a Japanese woman: A case report
Fujii M, Kenzaka T
- 9945** Familial mitochondrial encephalomyopathy, lactic acidosis, and stroke-like episode syndrome: Three case reports
Yang X, Fu LJ
- 9954** Renal pseudoaneurysm after rigid ureteroscopic lithotripsy: A case report
Li YH, Lin YS, Hsu CY, Ou YC, Tung MC

LETTER TO THE EDITOR

- 9961** Role of traditional Chinese medicine in the initiative practice for health
Li Y, Li SY, Zhong Y
- 9964** Impact of the COVID-19 pandemic on healthcare workers' families
Helou M, El Osta N, Husni R

- 9967 Transition beyond the acute phase of the COVID-19 pandemic: Need to address the long-term health impacts of COVID-19

Tsioutis C, Tofarides A, Spernovasilis N

ABOUT COVER

Editorial Board Member of *World Journal of Clinical Cases*, Yusuf Tutar, PhD, Chairman, Director, Full Professor, Department of Basic Pharmaceutical Sciences, Division of Biochemistry, University of Health Sciences, Istanbul 34668, Turkey. ytutar@outlook.com

AIMS AND SCOPE

The primary aim of *World Journal of Clinical Cases* (WJCC, *World J Clin Cases*) is to provide scholars and readers from various fields of clinical medicine with a platform to publish high-quality clinical research articles and communicate their research findings online.

WJCC mainly publishes articles reporting research results and findings obtained in the field of clinical medicine and covering a wide range of topics, including case control studies, retrospective cohort studies, retrospective studies, clinical trials studies, observational studies, prospective studies, randomized controlled trials, randomized clinical trials, systematic reviews, meta-analysis, and case reports.

INDEXING/ABSTRACTING

The WJCC is now abstracted and indexed in Science Citation Index Expanded (SCIE, also known as SciSearch®), Journal Citation Reports/Science Edition, Current Contents®/Clinical Medicine, PubMed, PubMed Central, Scopus, Reference Citation Analysis, China National Knowledge Infrastructure, China Science and Technology Journal Database, and Superstar Journals Database. The 2022 Edition of Journal Citation Reports® cites the 2021 impact factor (IF) for WJCC as 1.534; IF without journal self cites: 1.491; 5-year IF: 1.599; Journal Citation Indicator: 0.28; Ranking: 135 among 172 journals in medicine, general and internal; and Quartile category: Q4. The WJCC's CiteScore for 2021 is 1.2 and Scopus CiteScore rank 2021: General Medicine is 443/826.

RESPONSIBLE EDITORS FOR THIS ISSUE

Production Editor: Ying-Yi Yuan; Production Department Director: Xiang Li; Editorial Office Director: Jin-Lei Wang.

NAME OF JOURNAL

World Journal of Clinical Cases

ISSN

ISSN 2307-8960 (online)

LAUNCH DATE

April 16, 2013

FREQUENCY

Thrice Monthly

EDITORS-IN-CHIEF

Bao-Gan Peng, Jerzy Tadeusz Chudek, George Kontogeorgos, Maurizio Serati, Ja Hyeon Ku

EDITORIAL BOARD MEMBERS

<https://www.wjgnet.com/2307-8960/editorialboard.htm>

PUBLICATION DATE

September 26, 2022

COPYRIGHT

© 2022 Baishideng Publishing Group Inc

INSTRUCTIONS TO AUTHORS

<https://www.wjgnet.com/bpg/gerinfo/204>

GUIDELINES FOR ETHICS DOCUMENTS

<https://www.wjgnet.com/bpg/GerInfo/287>

GUIDELINES FOR NON-NATIVE SPEAKERS OF ENGLISH

<https://www.wjgnet.com/bpg/gerinfo/240>

PUBLICATION ETHICS

<https://www.wjgnet.com/bpg/GerInfo/288>

PUBLICATION MISCONDUCT

<https://www.wjgnet.com/bpg/gerinfo/208>

ARTICLE PROCESSING CHARGE

<https://www.wjgnet.com/bpg/gerinfo/242>

STEPS FOR SUBMITTING MANUSCRIPTS

<https://www.wjgnet.com/bpg/GerInfo/239>

ONLINE SUBMISSION

<https://www.f6publishing.com>

Retrospective Study

Therapeutic effect of two methods on avulsion fracture of tibial insertion of anterior cruciate ligament

Hai-Ming Niu, Qing-Chun Wang, Rui-Zhao Sun

Specialty type: Orthopedics**Provenance and peer review:**

Unsolicited article; Externally peer reviewed.

Peer-review model: Single blind**Peer-review report's scientific quality classification**Grade A (Excellent): 0
Grade B (Very good): B
Grade C (Good): C
Grade D (Fair): 0
Grade E (Poor): 0**P-Reviewer:** Burden AM,
Switzerland; Palacios S, Spain**Received:** May 6, 2022**Peer-review started:** May 6, 2022**First decision:** May 30, 2022**Revised:** June 11, 2022**Accepted:** August 15, 2022**Article in press:** August 15, 2022**Published online:** September 26, 2022 **Hai-Ming Niu, Qing-Chun Wang, Rui-Zhao Sun**, Department of Orthopedics, Guanyun People's Hospital, Lianyungang 222200, Jiangsu Province, China**Corresponding author:** Hai-Ming Niu, MD, Chief Physician, Department of Orthopedics, Guanyun People's Hospital, No. 2 West Ring Road, Yishan Town, Guanyun County, Lianyungang 222200, Jiangsu Province, China. nhm1978@163.com

Abstract

BACKGROUND

The tibial stop of anterior cruciate ligament (ACL) is fan-shaped and attached to the medial groove in front of the intercondylar spine, which is located between the anterior horn of the medial and lateral meniscus. The incidence of this fracture is low previously reported, which is common in children and adolescents. With the increase of sports injury and traffic injury and the deepening of understanding, it is found that the incidence of the disease is high at present.

AIM

To explore the difference between open reduction and internal fixation with small incision and high-intensity non-absorbable suture under arthroscopy in the treatment of tibial avulsion fracture of ACL.

METHODS

Seventy-six patients with tibial avulsion fracture of anterior cruciate ligament diagnosed and treated in Guanyun County People's Hospital from April 2018 to June 2020 were retrospectively analyzed. According to the surgical methods, they were divided into group A (40 cases) and group B (36 cases). Patients in group A were treated with arthroscopic high-strength non-absorbable suture, and patients in group B were treated with small incision open reduction and internal fixation. The operation time, fracture healing time, knee joint activity and functional score before and after operation, and surgical complications of the two groups were compared.

RESULTS

The operation time of group A was higher than that of group B, and the difference was statistically significant ($P < 0.05$); the fracture healing time of group A was compared with that of group B, and the difference was not statistically significant ($P > 0.05$); The knee joint function activity was compared between two groups before operation, 3 mo and 6 mo after operation, and the difference was not

statistically significant ($P > 0.05$); the knee joint function activity of group A and group B at 3 mo and 6 mo after operation was significantly higher than that before operation ($P < 0.05$); the limp, support, lock, instability, swelling, upstairs, squatting, pain and Lysholm score were compared between the two groups before and 6 mo after operation, and the difference was not statistically significant ($P > 0.05$); the scores of limp, support, lock, instability, swelling, upstairs, squatting, pain and Lysholm in group A and group B at 6 mo after operation were significantly higher than those before operation ($P > 0.05$); the surgical complication rate of group A was 2.63%, which was lower than 18.42% of group B, and the difference was statistically significant ($P > 0.05$).

CONCLUSION

Both small incision open reduction and internal fixation and arthroscopic high-strength non-absorbable sutures can achieve good results in the treatment of anterior cruciate ligament tibial avulsion fractures. The operation time of arthroscopic high-strength non-absorbable sutures is slightly longer, but the complication rate is lower.

Key Words: Small incision; Anterior cruciate ligament; Open reduction and internal fixation; Arthroscopy; Non-absorbable sutures; Anterior cruciate ligament tibial avulsion fracture

©The Author(s) 2022. Published by Baishideng Publishing Group Inc. All rights reserved.

Core Tip: Anterior cruciate ligament tibial avulsion fracture is a common type of anterior cruciate ligament injury, which has a serious impact on the quality of life and physical and mental health of patients. In this study, we compared the effect of small incision open reduction and internal fixation and arthroscopic high-strength non-absorbable suture in the treatment of tibial avulsion fracture of anterior cruciate ligament, in order to provide a basis for clinical practice.

Citation: Niu HM, Wang QC, Sun RZ. Therapeutic effect of two methods on avulsion fracture of tibial insertion of anterior cruciate ligament. *World J Clin Cases* 2022; 10(27): 9641-9649

URL: <https://www.wjgnet.com/2307-8960/full/v10/i27/9641.htm>

DOI: <https://dx.doi.org/10.12998/wjcc.v10.i27.9641>

INTRODUCTION

Anterior cruciate ligament tibial avulsion fracture is a common type of anterior cruciate ligament injury, which has a serious impact on the quality of life and physical and mental health of patients. Due to the difficulty of closed reduction in patients with tibial avulsion fracture, anterior cruciate ligament injury is often accompanied by medial meniscus rupture, and early surgical treatment is necessary[1]. The traditional treatment method is to take open reduction and internal fixation for repair, which can achieve the anatomical reconstruction effect in the reconstruction of cruciate ligament and restore the stability of patients' joints. However, it is impossible to observe the posterior horn of meniscus during the operation. Therefore, X-ray observation needs to be repeated during the operation, and some patients may damage the epiphysis during the treatment. With the popularization of arthroscopy, the intraoperative trauma to patients is smaller, but the traditional Kirschner wire fixation method has poor fixation effect, while the effect of absorbable suture on the epiphysis of patients is slight, and the fixation effect is better. However, there are different opinions on how to choose the two surgical methods in clinic[2]. Therefore, this study compared the effect of small incision open reduction and internal fixation and arthroscopic high-strength non-absorbable suture in the treatment of tibial avulsion fracture of anterior cruciate ligament, in order to provide a basis for clinical practice.

MATERIALS AND METHODS

General information

A total of 76 patients with tibial avulsion fracture of anterior cruciate ligament diagnosed and treated in Yunxian People's Hospital from April 2018 to June 2020 were selected for retrospective analysis. According to the surgical methods, they were divided into group A ($n = 40$) and group B ($n = 36$).

Inclusion criteria: (1) Patients aged 19-65 years; (2) Patients with tibial avulsion fracture of anterior cruciate ligament caused by trauma were confirmed by X-ray, computed tomography and magnetic resonance imaging after admission; (3) Patients had obvious lower limb pain on the affected side during

hospitalization and limited activity. The interval between injury and operation was within 2 wk; (4) The classification standard was type II or type III (Meyers-McKeeever standard)[3]; (5) All operations were performed by the same group of orthopedic medical staff in our hospital; and (6) The research programme receives informed consent from patients and their families. Exclusion criteria: (1) Severe osteoporosis; (2) Patients with long-term hormone therapy; (3) Cancer patients; (4) Bone tuberculosis; (5) A history of drug use or addiction; and (6) Lower limb nerve and muscle atrophy disease.

Surgical method

Group A: Patients were treated with high-intensity non-absorbable suture under arthroscopy. Patients were placed in supine position after general anesthesia satisfaction, and the articular cartilage, meniscus and anterior cruciate ligament were explored. After placement of arthroscopic instruments, the posterior medial and posterolateral approaches were established to expose the stokes fracture block of anterior cruciate ligament. After inserting probes into the lateral approach, the fracture block was pried and reset. The blood clot was cleared by planer. A 2 cm incision was performed on the lateral side of tibial nodules. The insertion locator was used to drill the bone tunnel from the lateral side of tibial nodules along the anterior cruciate ligament, and another bone tunnel was drilled under the outside of the fracture surface. The tendon line was introduced through the tunnel to pass through the joint. The knotter was used to knot at the root of the anterior cruciate ligament, and the tunnel under the fracture block was passed to the outside of the joint. The fracture block was reset by arthroscopy, and the bone bridge between the outer mouth of the tunnel was knotted at the risk of tendon tightening.

Group B: Open reduction and internal fixation with small incision was performed, and the prone position was taken when the patient was satisfied with anesthesia. A 3-4 cm incision was made in the transverse striation of the median popliteal fossa posterior to the knee. The subcutaneous tissue and fascia were separated to expose the gap between the medial head and the lateral head of the gastrocnemius muscle. The lateral head of the gastrocnemius muscle and the vascular nerve of the popliteal fossa were pulled by the hook. The medial head of the gastrocnemius muscle was pulled inward by the hook. The posterior articular capsule was exposed, and the fracture block was reset after exposure. The Kirschner wire was used to vertical fracture line for temporary fixation. X-ray confirmed that the fracture reduction was satisfactory. The hollow nail was screwed along the Kirschner wire to perform compression fixation, and the incision was sutured to end the operation.

Observation indexes and evaluation criteria

The operation time, fracture healing time, knee joint activity and functional score before and after operation, and surgical complications of the two groups were compared.

Knee joint function evaluation using Lysholm score[4], Lysholm score scale, claudication total score of 5 points, support total score of 5 points, lock total score of 15 points, instability total score of 25 points, swelling total score of 10 points, upstairs total score of 10 points, squat total score of 5 points, pain total score of 25 points, were scored according to the scale grading standard.

Statistical analysis

In this study, the measurement indexes such as operation time and fracture healing time were tested by normal distribution, which were in line with approximate normal distribution or normal distribution, and expressed as mean $\pm$ SD. The t test was used for comparison between the two groups. Non-counting data were represented by percentage, and χ^2 test was used for comparison. Professional SPSS 21.0 software for data processing, test level $\alpha = 0.05$.

RESULTS

Baseline data comparison of patients in the A and B groups

Age, height, weight, time from injury to operation, gender, affected side distribution, Meyers-McKeeever classification and tibial instability were compared between group A and group B, and the difference was not statistically significant ($P > 0.05$) (Table 1).

Comparison of operative time and fracture healing time between group A and group B

The operation time of group A was higher than that of group B, and the difference was statistically significant ($P < 0.05$). The fracture healing time of group A was compared with that of group B, and the difference was not statistically significant ($P > 0.05$) (Table 2).

Comparison of knee joint functional activity between group A and group B

The knee joint functional activity was compared between the two groups before operation, 3 mo and 6 mo after operation, and the difference was not statistically significant ($P > 0.05$). The knee joint function activity of group A and group B at 3 mo and 6 mo after operation was significantly higher than that

Table 1 Comparison of annual group data of consumers in groups A and B, *n* (%)

Basic information	Group A (<i>n</i> = 40)	Group B (<i>n</i> = 38)	<i>t</i> / χ^2 value	<i>P</i> value
Age (yr)	36.4 ± 8.5	38.4 ± 9.0	-1.009	0.316
Height (cm)	167.8 ± 4.6	167.2 ± 5.0	0.552	0.583
Weight (kg)	65.1 ± 6.8	67.4 ± 7.2	-1.451	0.151
Time from injury to surgery (d)	7.4 ± 2.1	6.9 ± 1.7	1.152	0.253
Sex			0.601	0.438
Male	24 (60.00)	26 (68.42)		
Female	16 (40.00)	12 (31.58)		
Affected side distribution			1.990	0.158
Left side	20 (50.00)	25 (65.79)		
Right	20 (50.00)	13 (34.21)		
Meyers-McKeever type			0.020	0.887
Type II	29 (72.50)	27 (71.05)		
Type III	11 (27.50)	11 (28.95)		
Tibia instability			0.690	0.406
Stage II	26 (65.00)	28 (73.68)		
Stage III	14 (35.00)	10 (26.32)		

Table 2 Comparison of operation time and fracture healing time between group A and group B (mean ± SD)

Groups	<i>n</i>	Operation time (min)	Fracture healing time (wk)
Group A	40	108.5 ± 18.4	12.5 ± 1.4
Group B	38	59.2 ± 11.7	12.8 ± 1.5
<i>t</i> value		14.037	-0.914
<i>P</i> value		0.000	0.364

before operation ($P < 0.05$) (Table 3, Figure 1).

Comparison of knee joint function score between group A and group B

The total scores of lameness, support, strangulation, instability, swelling, upstairs, squat, pain and Lysholm were compared between the two groups before and 6 mo after operation, and the difference was not statistically significant ($P > 0.05$). The scores of claudication, support, lock, instability, swelling, upstairs, squatting, pain and Lysholm in group A and group B at 6 mo after operation were significantly higher than those before operation ($P < 0.05$) (Table 4).

Comparison of surgical complication rate between group A and group B

The complication rate of group A was 2.63% lower than that of group B 18.42%, and the difference was statistically significant ($P < 0.05$) (Table 5).

Typical cases

Two typical cases of tibial avulsion fracture of the left anterior cruciate ligament of the knee were reviewed (Figure 2 and Figure 3).

DISCUSSION

Avulsion fracture of tibial insertion of anterior cruciate ligament is generally caused by trauma, which causes avulsion injury of tibial attachment of anterior cruciate ligament. Children and adolescents are the most common in clinical practice. The incidence has increased in recent years, which has a serious impact on the quality of life and physical and mental health of patients[5]. The incidence of avulsion

Table 3 Comparison of the functional range of motion of the knee joint in group A and group B (mean $\pm$ SD, $^{\circ}$)

Groups	n	Preoperative	3 mo after surgery	6 mo after surgery
Group A	40	76.9 $\pm$ 10.4	122.0 $\pm$ 18.5 ^a	138.2 $\pm$ 15.7 ^a
Group B	38	79.0 $\pm$ 9.8	119.8 $\pm$ 17.3 ^a	134.6 $\pm$ 17.4 ^a
t value		-0.917	0.542	0.960
P value		0.362	0.590	0.340

^aP < 0.05 vs this group before surgery.**Table 4 Comparison of knee function scores between group A and group B (mean $\pm$ SD, scores)**

Project	Preoperative		t value	P value	6 months after surgery		t value	P value
	Group A (n = 40)	Group B (n = 38)			Group A (n = 40)	Group B (n = 38)		
Limp	1.88 $\pm$ 0.30	1.94 $\pm$ 0.45	-0.696	0.488	3.92 $\pm$ 0.74 ^a	4.11 $\pm$ 0.80 ^a	-1.090	0.279
Support	1.90 $\pm$ 0.41	1.98 $\pm$ 0.48	-0.793	0.430	4.13 $\pm$ 0.68 ^a	4.26 $\pm$ 0.88 ^a	-0.732	0.466
Winch	5.84 $\pm$ 1.20	6.12 $\pm$ 1.32	-0.981	0.330	11.30 $\pm$ 2.57 ^a	10.93 $\pm$ 2.83 ^a	0.605	0.547
Unstable	12.67 $\pm$ 2.48	11.88 $\pm$ 2.27	1.465	0.147	20.38 $\pm$ 3.70 ^a	21.03 $\pm$ 3.58 ^a	-0.788	0.433
Swelling	4.41 $\pm$ 0.86	4.67 $\pm$ 0.90	-1.305	0.196	8.81 $\pm$ 0.89 ^a	8.48 $\pm$ 1.03 ^a	1.516	0.134
Go upstairs	3.36 $\pm$ 0.78	3.62 $\pm$ 0.85	-1.409	0.163	7.96 $\pm$ 1.14 ^a	8.21 $\pm$ 1.26 ^a	-0.920	0.361
Squat	1.67 $\pm$ 0.41	1.80 $\pm$ 0.48	-1.288	0.202	3.88 $\pm$ 1.03 ^a	4.02 $\pm$ 0.89 ^a	-0.641	0.524
Pain	13.52 $\pm$ 2.96	12.81 $\pm$ 2.56	1.130	0.262	20.86 $\pm$ 3.02 ^a	21.32 $\pm$ 3.31 ^a	-0.642	0.523
Total score	45.25 $\pm$ 7.33	44.82 $\pm$ 6.81	0.268	0.789	81.24 $\pm$ 9.25 ^a	82.36 $\pm$ 8.90 ^a	-0.544	0.588

^aP < 0.05 vs this group before surgery.**Table 5 Comparison of surgical complications, n (%)**

Groups	n	Incision infection	Loose internal fixation	Venous thrombosis of lower extremity	Complication rate
Group A	40	0	0	1	1 (2.63)
Group B	38	2	2	3	7 (18.42)
χ^2 value					5.367
P value					0.021

fracture of tibial insertion in the anterior cruciate ligament is lower than that of the belt body. Generally, violence causes excessive extension of the knee joint or excessive internal rotation and abduction of the tibia. At the same time, the strong contraction of the quadriceps femoris exceeds the maximum tension of the anterior cruciate ligament, which leads to the rupture of the anterior cruciate ligament parenchyma or the avulsion fracture of the anterior cruciate ligament[6]. The traditional treatment method is to adopt open reduction and internal fixation. However, due to the need to expose the patient's knee joint during the operation, resulting in tissue damage around the knee joint, it is easy to cause adhesion of the knee joint. It is difficult to deal with the combined meniscus and cartilage damage, which leads to painful postoperative functional exercise and slow recovery[7].

At present, with the development of minimally invasive technology, arthroscopic treatment has become a commonly used treatment method in clinical practice. In this study, the operation time of group A was higher than that of group B, indicating that arthroscopic treatment of tibial avulsion fracture of anterior cruciate ligament with high-intensity non-absorbable suture was more complicated, so the operation time was prolonged. However, there was no difference in the fracture healing time between the two groups, indicating that the two surgical methods had similar fracture healing effects. Arthroscopic surgery without incision, clear visual field under the microscope, can avoid nerve and vascular injury and have smaller trauma for patients, but the operation is relatively complex, so the operation time is prolonged. In the process of operation, it can deal with intra-articular meniscus, other

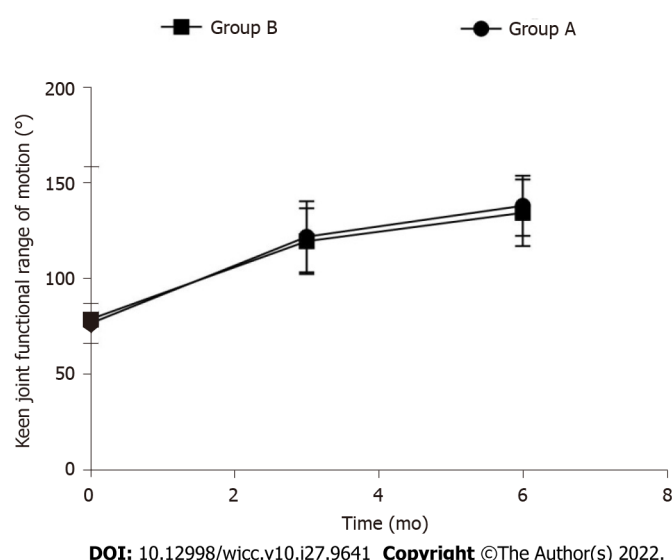

Figure 1 The change trend of knee joint functional range of patients in group A.

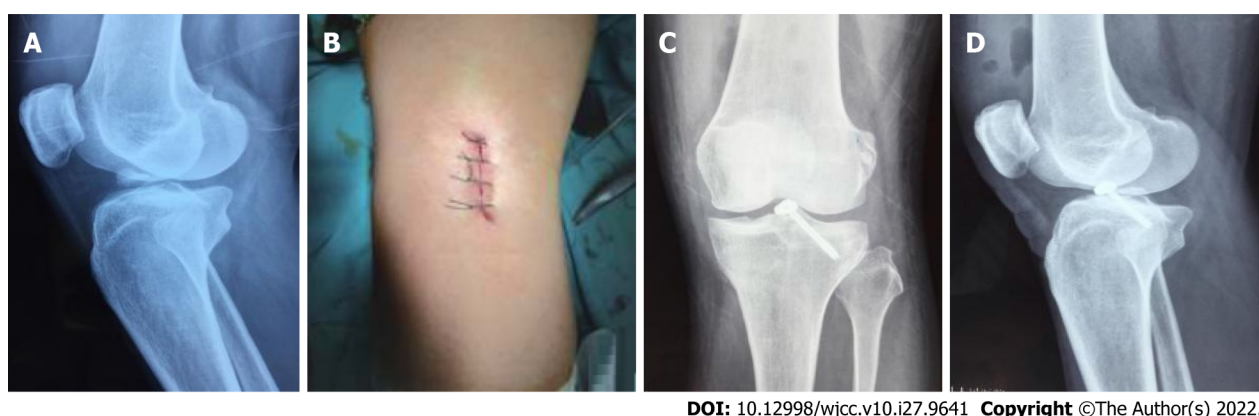

Figure 2 A 38-year-old male patient with tibial avulsion fracture of the left anterior cruciate ligament of the knee. A: The preoperative X-ray diagnosis. The patient was treated with small incision open reduction and internal fixation; B: The appearance of the postoperative incision; C: The immediate postoperative X-ray film; D: The postoperative X-ray film.

ligaments and other structural damage[8,9]. In this study, the absorbable suture operation was a soft fixation material. The suture had a certain elasticity and high mechanical strength, so it was better in line with the principle of biological fixation. The fracture fixation was strong, and the patients recovered quickly after operation, which could be recovered early[10].

This study also found that two groups of patients after 3 mo, 6 mo of knee joint function activity than before surgery were significantly increased, knee function score than before surgery were markedly increased, suggesting that the two surgical methods in improving knee joint activity and recovery of knee function in patients with similar effect[11-13]. Previous studies have confirmed that the two surgical methods have no effect on the medium-term efficacy of patients. The knee joint function recovery after suture fixation and screw fixation is ideal, and the difference between the both is not statistically significant, which is consistent with the results of this study[14,15]. In this study, the surgical complication rate of group A was 2.63%, which was lower than that of group B (18.42%), suggesting that arthroscopic high-strength non-absorbable suture in the treatment of tibial avulsion fracture of anterior cruciate ligament can reduce the incidence of surgical complications. The suture technique can adjust the direction of the suture by controlling the direction of the bone tunnel and the outlet position of the bone tunnel joint above the epiphyseal line, which helps to enhance the accuracy and stability of the reduction, and ensures the firm fixation of the bone block. And it can adjust the tension of the ligament twice to reduce the occurrence of surgical complications[16,17]. Some scholars reported that in the fixation of anterior cruciate ligament fractures, the second band-line anchor was first fixed on both sides of the central slightly deviated back of the tibial bone bed by suture technique, and the outer row of one anchor was fixed to the anterior and lateral sides of the bone bed. The position of the outer row of anchor was adjusted according to the reduction status of the fracture block. The fracture block was fixed by suture intersection 'fan type' compression to avoid the front and back ends



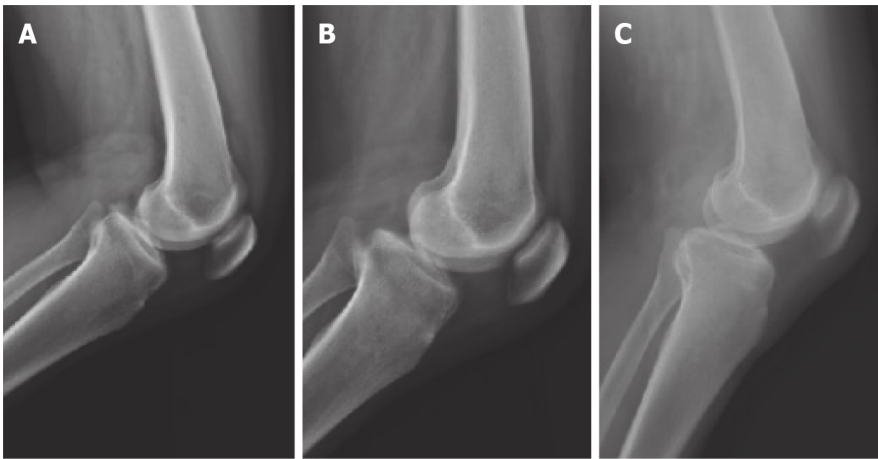

DOI: 10.12998/wjcc.v10.i27.9641 Copyright ©The Author(s) 2022.

Figure 3 A 33-year-old female patient with tibial avulsion fracture of the left anterior cruciate ligament of the knee. A: The preoperative X-ray diagnosis. The patient was treated with high-intensity non-absorbable suture under arthroscopy; B: The immediate X-ray after operation; C: The X-ray one year after operation. The fracture of the patient was completely healed.

of the fracture block[18-20].

In this study, the effects of two surgical methods on tibial avulsion fracture of anterior cruciate ligament were compared, and it was confirmed that arthroscopic non-absorbable suture surgery can significantly reduce the occurrence of surgical complications. High-strength sutures have certain elasticity, and the mechanical strength is large. The bone has micro-motion, which is in line with the current treatment principle of biological fixation. The fracture fixation is strong, indicating that the clinical operation can be reasonably selected according to the actual situation of patients. However, the number of cases included in this study is small, and there may be some bias in the selection of cases, forming a certain bias on the surgical results. Moreover, this study failed to take long-term follow-up for patients. Although both surgical methods have achieved satisfactory early clinical efficacy, large sample size and long-term follow-up are needed to provide more reliable conclusions.

CONCLUSION

To sum up, both small incision open reduction and internal fixation and arthroscopic high-intensity non-absorbable suture can achieve good results in the treatment of tibial avulsion fracture of anterior cruciate ligament. The operation time of arthroscopic high-intensity non-absorbable suture is slightly longer, but the complication rate is lower.

ARTICLE HIGHLIGHTS

Research background

With the increase of sports injury and traffic injury and the deepening of understanding, it is found that the incidence of the disease is high at present.

Research motivation

In this study, the therapeutic effect of two methods on avulsion fracture of tibial insertion of anterior cruciate ligament was investigated.

Research objectives

This study aimed to compare the difference between these two operations for the treatment of tibial avulsion fractures of the anterior cruciate ligament.

Research methods

Patients were treated with high-intensity non-absorbable suture under arthroscopy.

Research results

Both small incision open reduction and internal fixation and arthroscopic high-strength non-absorbable

sutures can achieve good results in the treatment of anterior cruciate ligament tibial avulsion fractures.

Research conclusions

The operation time of arthroscopic high-intensity non-absorbable suture is slightly longer, but the complication rate is lower.

Research perspectives

There are different opinions on how to choose between the two surgical methods in clinical practice. More studies are required in the future.

FOOTNOTES

Author contributions: Niu HM, Wang QC and Sun RZ design the experiment; Niu HM, Wang QC and Sun RZ collected the data; Wang QC and Sun RZ analysed and interpreted data, Niu HM wrote and revised the manuscript.

Institutional review board statement: This study was reviewed and approved by the Ethics Committee of Guanyun County People's Hospital.

Informed consent statement: All study participants, or their legal guardian, provided informed written consent prior to study enrollment.

Conflict-of-interest statement: The authors declare no conflict of interest.

Data sharing statement: The authors declare no additional data are available.

Open-Access: This article is an open-access article that was selected by an in-house editor and fully peer-reviewed by external reviewers. It is distributed in accordance with the Creative Commons Attribution NonCommercial (CC BY-NC 4.0) license, which permits others to distribute, remix, adapt, build upon this work non-commercially, and license their derivative works on different terms, provided the original work is properly cited and the use is non-commercial. See: <https://creativecommons.org/licenses/by-nc/4.0/>

Country/Territory of origin: China

ORCID number: Hai-Ming Niu 0000-0002-7742-5547; Qing-Chun Wang 0000-0003-4948-1629; Rui-Zhao Sun 0000-0003-1937-809X.

S-Editor: Wang JL

L-Editor: A

P-Editor: Wang JL

REFERENCES

- 1 Niu WJ, Huang LA, Zhou X, Yang YF, Liang HR, Song WJ, Liu Y, Duan WP. [Clinical effects of arthroscopy-assisted anterior cruciate ligament tibial eminence avulsion fracture compared with traditional open surgery:a Meta-analysis]. *Zhongguo Gu Shang* 2022; **35**: 292-299 [PMID: 35322623 DOI: 10.12200/j.issn.1003-0034.2022.03.018]
- 2 Lu HD, Zeng C, Dong YX, Cai DZ, Wen XY. [Treatment of tibial avulsion fracture of the posterior cruciate ligament with open reduction and steel-wire internal fixation]. *Zhongguo Gu Shang* 2011; **24**: 195-198 [PMID: 21485563]
- 3 Everhart JS, Klitzman RG. Editorial Commentary: Suspensory Fixation of Displaced Tibial Posterior Cruciate Ligament Avulsions: A Novel Application of a Familiar Technique. *Arthroscopy* 2021; **37**: 1881-1882 [PMID: 34090571 DOI: 10.1016/j.arthro.2021.03.039]
- 4 Mao X, Hong Q, You R, Lu Y, Zhao F. Research on Influencing Factors of Clinical Efficacy of Meniscus Resection Based on Logistic Regression Analysis. *Scanning* 2022; **2022**: 4606139 [PMID: 35655715 DOI: 10.1155/2022/4606139]
- 5 Gobbi A, Herman K, Grabowski R, Szwedowski D. Primary Anterior Cruciate Ligament Repair With Hyaluronic Scaffold and Autogenous Bone Marrow Aspirate Augmentation in Adolescents With Open Physes. *Arthrosc Tech* 2019; **8**: e1561-e1568 [PMID: 31890538 DOI: 10.1016/j.eats.2019.08.016]
- 6 Acebrón-Fabregat Á, Pino-Almero L, López-Lozano R, Mínguez-Rey M. [Treatment and evolution of chronic avulsion of the anterior tibial spine in the pediatric age]. *Acta Ortop Mex* 2019; **33**: 96-101 [PMID: 31480110]
- 7 Mutchamee S, Ganokroj P. Arthroscopic Transosseous Suture-bridge Fixation for Anterior Cruciate Ligament Tibial Avulsion Fractures. *Arthrosc Tech* 2020; **9**: e1607-e1611 [PMID: 33134068 DOI: 10.1016/j.eats.2020.05.005]
- 8 Leie M, Heath E, Shumborski S, Salmon L, Roe J, Pinczewski L. Midterm Outcomes of Arthroscopic Reduction and Internal Fixation of Anterior Cruciate Ligament Tibial Eminence Avulsion Fractures With K-Wire Fixation. *Arthroscopy* 2019; **35**: 1533-1544 [PMID: 30979622 DOI: 10.1016/j.arthro.2018.11.066]
- 9 Bisping L, Lenz R, Lutter C, Schenck RC, Tischer T. Hyperflexion Knee Injury with Anterior Cruciate Ligament Rupture and Avulsion Fractures of Both Posterior Meniscal Attachments: A Case Report. *JBJS Case Connect* 2020; **10**: e1900541

- [PMID: 32910586 DOI: 10.2106/JBJS.CC.19.00541]
- 10 **Albtoush OM**, Ghafel A, Al-Mnayyis A, Farah RI, Othman A, Springer F. Second Fracture Associated with Avulsion of both Anterior and Posterior Cruciate Ligaments. *Rofo* 2020; **192**: 576-578 [PMID: 31918441 DOI: 10.1055/a-1067-4806]
 - 11 **Gilmer BB**. Editorial Commentary: Anterior Cruciate Ligament Tibial Eminence Avulsion Fractures: Are They Trying to Tell Us Something? *Arthroscopy* 2019; **35**: 1545-1546 [PMID: 31054729 DOI: 10.1016/j.arthro.2019.02.007]
 - 12 **Mortazavi SMJ**, Hasani Satehi S, Vosoughi F, Rezaei Dogahe R, Besharaty S. Arthroscopic Fixation of Anterior Cruciate Ligament Avulsion Fracture Using FiberWire Suture With Suture Disc. *Arthrosc Tech* 2021; **10**: e1709-e1715 [PMID: 34336568 DOI: 10.1016/j.eats.2021.03.018]
 - 13 **Bode L**, Kühle J, Brenner AS, Freigang V, Eberbach H, Niemeyer P, Südkamp NP, Schmal H, Bode G. Patellofemoral cartilage defects are acceptable in patients undergoing high tibial osteotomy for medial osteoarthritis of the knee. *BMC Musculoskelet Disord* 2022; **23**: 489 [PMID: 35610637 DOI: 10.1186/s12891-022-05398-3]
 - 14 **Xuan Q**, Ruan Y, Cao C, Yin Z, Du J, Lv C, Fang F, Gu W. Effect of Ultrasonic Penetration with Volatile Oil of Olibanum and Chuanxiong Rhizoma on Acute Knee Synovitis Induced by Sports Training: An Open-Label Randomized Controlled Study. *Pain Res Manag* 2022; **2022**: 6806565 [PMID: 35265234 DOI: 10.1155/2022/6806565]
 - 15 **Arkader A**, Schur M, Refakis C, Capraro A, Woon R, Choi P. Unicortical Fixation is Sufficient for Surgical Treatment of Tibial Tubercle Avulsion Fractures in Children. *J Pediatr Orthop* 2019; **39**: e18-e22 [PMID: 30376496 DOI: 10.1097/BPO.0000000000001269]
 - 16 **Rammelt S**, Bartoniček J, Schepers T, Kroker L. Fixation of anterolateral distal tibial fractures: the anterior malleolus. *Oper Orthop Traumatol* 2021; **33**: 125-138 [PMID: 33751133 DOI: 10.1007/s00064-021-00703-0]
 - 17 **Zhao Z**, Deng Y, Chen Y, Bai XW. [Arthroscopic treatment of tibial avulsion fracture of posterior cruciate ligament with a knot-free anchor and Endobutton titanium plate]. *Zhongguo Gu Shang* 2021; **34**: 1136-1140 [PMID: 34965631 DOI: 10.12200/j.issn.1003-0034.2021.12.009]
 - 18 **Flatman M**, Harb Z. Bilateral anterior superior iliac spine apophysis avulsion fractures in a skeletally mature patient: case report and literature review. *Ann R Coll Surg Engl* 2021; **103**: e74-e75 [PMID: 33559547 DOI: 10.1308/rcsann.2020.7015]
 - 19 **Guven MF**, Karaismailoglu B, Kara E, Ahmet SH, Guler C, Tok O, Ozsahin MK, Aydingöz Ö. Does posterior cruciate ligament sacrifice influence dynamic balance after total knee arthroplasty? *J Orthop Surg (Hong Kong)* 2021; **29**: 23094990211061610 [PMID: 34872402 DOI: 10.1177/23094990211061610]
 - 20 **Petersen W**. Editorial Commentary: Medial and Lateral Meniscus Root Injuries Are Distinct, and Indications for Repair May Differ: Get Down to the Root of the Problem! *Arthroscopy* 2021; **37**: 2217-2219 [PMID: 34226010 DOI: 10.1016/j.arthro.2021.03.068]



Published by **Baishideng Publishing Group Inc**
7041 Koll Center Parkway, Suite 160, Pleasanton, CA 94566, USA

Telephone: +1-925-3991568

E-mail: bpgoffice@wjgnet.com

Help Desk: <https://www.f6publishing.com/helpdesk>

<https://www.wjgnet.com>

