World Journal of *Clinical Cases*

World J Clin Cases 2023 May 6; 11(13): 2855-3113





Published by Baishideng Publishing Group Inc

W J C C World Journal of Clinical Cases

Contents

Thrice Monthly Volume 11 Number 13 May 6, 2023

OPINION REVIEW

2855 Long-term implications of fetal growth restriction D'Agostin M, Di Sipio Morgia C, Vento G, Nobile S

REVIEW

- 2864 Appraisal of gastric stump carcinoma and current state of affairs Shukla A, Kalayarasan R, Gnanasekaran S, Pottakkat B
- 2874 Burden of severe infections due to carbapenem-resistant pathogens in intensive care unit Pace MC, Corrente A, Passavanti MB, Sansone P, Petrou S, Leone S, Fiore M

MINIREVIEWS

- 2890 Individualized diabetes care: Lessons from the real-world experience Khor XY, Pappachan JM, Jeeyavudeen MS
- 2903 Clinical management of dural defects: A review Dong RP, Zhang Q, Yang LL, Cheng XL, Zhao JW
- 2916 Potential impact of music interventions in managing diabetic conditions Eseadi C, Amedu AN
- 2925 Implications of obesity and adiposopathy on respiratory infections; focus on emerging challenges Lempesis IG, Georgakopoulou VE

ORIGINAL ARTICLE

Case Control Study

2934 Association of C-reactive protein and complement factor H gene polymorphisms with risk of lupus nephritis in Chinese population

Li OY, Lv JM, Liu XL, Li HY, Yu F

Retrospective Study

2945 Comparison of the application value of transvaginal ultrasound and transabdominal ultrasound in the diagnosis of ectopic pregnancy

Hu HJ, Sun J, Feng R, Yu L

Observational Study

Assessment of knowledge, cultural beliefs, and behavior regarding medication safety among residents in 2956 Harbin, China

Liu XT, Wang N, Zhu LQ, Wu YB



Contents

Thrice Monthly Volume 11 Number 13 May 6, 2023

SYSTEMATIC REVIEWS

2966 Palliative oral care in terminal cancer patients: Integrated review Silva ARP, Bodanezi AV, Chrun ES, Lisboa ML, de Camargo AR, Munhoz EA

META-ANALYSIS

2981 Effect of preoperative inspiratory muscle training on postoperative outcomes in patients undergoing cardiac surgery: A systematic review and meta-analysis

Wang J, Wang YQ, Shi J, Yu PM, Guo YQ

2992 Efficacy and safety of intravenous tranexamic acid in total shoulder arthroplasty: A meta-analysis Deng HM

CASE REPORT

- 3002 Awake laparoscopic cholecystectomy: A case report and review of literature Mazzone C, Sofia M, Sarvà I, Litrico G, Di Stefano AML, La Greca G, Latteri S
- 3010 Bilateral malignant glaucoma with bullous keratopathy: A case report Ma YB, Dang YL
- 3017 Finger compartment syndrome due to a high-pressure washer injury: A case report Choi JH, Choi SY, Hwang JH, Kim KS, Lee SY
- 3022 Primary dedifferentiated chondrosarcoma of the lung with a 4-year history of breast cancer: A case report Wen H, Gong FJ, Xi JM
- 3029 Importance of proper ventilator support and pulmonary rehabilitation in obese patients with heart failure: Two case reports

Lim EH, Park SH, Won YH

- 3038 Multiple flexor tendon ruptures due to osteochondroma of the hamate: A case report Kwon TY, Lee YK
- 3045 Fractional flow reserve measured via left internal mammary artery after coronary artery bypass grafting: Two case reports

Zhang LY, Gan YR, Wang YZ, Xie DX, Kou ZK, Kou XQ, Zhang YL, Li B, Mao R, Liang TX, Xie J, Jin JJ, Yang JM

- 3052 Uterine artery embolization combined with percutaneous microwave ablation for the treatment of prolapsed uterine submucosal leiomyoma: A case report Zhang HL, Yu SY, Cao CW, Zhu JE, Li JX, Sun LP, Xu HX
- Metachronous urothelial carcinoma in the renal pelvis, bladder, and urethra: A case report 3062 Zhang JQ, Duan Y, Wang K, Zhang XL, Jiang KH

3070 Unusual phenomenon-"polyp" arising from a diverticulum: A case report Liew JJL, Lim WS, Koh FH



Contor	World Journal of Clinical Cases	
Conter	Thrice Monthly Volume 11 Number 13 May 6, 2023	
3076	Idiopathic steno-occlusive disease with bilateral internal carotid artery occlusion: A Case Report	
	Hamed SA, Yousef HA	
3086	Solitary acral persistent papular mucinosis nodule: A case report and summary of eight Korean cases	
	Park YJ, Shin HY, Choi WK, Lee AY, Lee SH, Hong JS	
3092	Eosinophilic fasciitis difficult to differentiate from scleroderma: A case report	
	Lan TY, Wang ZH, Kong WP, Wang JP, Zhang N, Jin DE, Luo J, Tao QW, Yan ZR	
3099	Misdiagnosis of scalp angiosarcoma: A case report	
	Yan ZH, li ZL, Chen XW, Lian YW, Liu LX, Duan HY	
3105	Discrepancy among microsatellite instability detection methodologies in non-colorectal cancer: Report of 3 cases	
	Şenocak Taşçı E, Yıldız İ, Erdamar S, Özer L	



Contents

Thrice Monthly Volume 11 Number 13 May 6, 2023

ABOUT COVER

Editorial Board Member of World Journal of Clinical Cases, Jina Yun, MD, PhD, Assistant Professor, Division of Hematology-Oncology, Department of Internal Medicine, Soonchunhyang University Bucheon Hospital, Soonchunhyang University School of Medicine, Bucheon 14584, South Korea. 19983233@schmc.ac.kr

AIMS AND SCOPE

The primary aim of World Journal of Clinical Cases (WJCC, World J Clin Cases) is to provide scholars and readers from various fields of clinical medicine with a platform to publish high-quality clinical research articles and communicate their research findings online.

WJCC mainly publishes articles reporting research results and findings obtained in the field of clinical medicine and covering a wide range of topics, including case control studies, retrospective cohort studies, retrospective studies, clinical trials studies, observational studies, prospective studies, randomized controlled trials, randomized clinical trials, systematic reviews, meta-analysis, and case reports.

INDEXING/ABSTRACTING

The WJCC is now abstracted and indexed in Science Citation Index Expanded (SCIE, also known as SciSearch®), Journal Citation Reports/Science Edition, Current Contents®/Clinical Medicine, PubMed, PubMed Central, Scopus, Reference Citation Analysis, China National Knowledge Infrastructure, China Science and Technology Journal Database, and Superstar Journals Database. The 2022 Edition of Journal Citation Reports® cites the 2021 impact factor (IF) for WJCC as 1.534; IF without journal self cites: 1.491; 5-year IF: 1.599; Journal Citation Indicator: 0.28; Ranking: 135 among 172 journals in medicine, general and internal; and Quartile category: Q4. The WJCC's CiteScore for 2021 is 1.2 and Scopus CiteScore rank 2021: General Medicine is 443/826.

RESPONSIBLE EDITORS FOR THIS ISSUE

Production Editor: Si Zhao; Production Department Director: Xiang Li; Editorial Office Director: Jin-Lei Wang.

NAME OF JOURNAL World Journal of Clinical Cases	INSTRUCTIONS TO AUTHORS https://www.wjgnet.com/bpg/gerinfo/204
ISSN	GUIDELINES FOR ETHICS DOCUMENTS
ISSN 2307-8960 (online)	https://www.wjgnet.com/bpg/GerInfo/287
LAUNCH DATE	GUIDELINES FOR NON-NATIVE SPEAKERS OF ENGLISH
April 16, 2013	https://www.wjgnet.com/bpg/gerinfo/240
FREQUENCY	PUBLICATION ETHICS
Thrice Monthly	https://www.wjgnet.com/bpg/GerInfo/288
EDITORS-IN-CHIEF	PUBLICATION MISCONDUCT
Bao-Gan Peng, Jerzy Tadeusz Chudek, George Kontogeorgos, Maurizio Serati, Ja Hyeon Ku	https://www.wjgnet.com/bpg/gerinfo/208
EDITORIAL BOARD MEMBERS	ARTICLE PROCESSING CHARGE
https://www.wjgnet.com/2307-8960/editorialboard.htm	https://www.wignet.com/bpg/gerinfo/242
PUBLICATION DATE	STEPS FOR SUBMITTING MANUSCRIPTS
May 6, 2023	https://www.wignet.com/bpg/GerInfo/239
COPYRIGHT	ONLINE SUBMISSION
© 2023 Baishideng Publishing Group Inc	https://www.f6publishing.com

© 2023 Baishideng Publishing Group Inc. All rights reserved. 7041 Koll Center Parkway, Suite 160, Pleasanton, CA 94566, USA E-mail: bpgoffice@wjgnet.com https://www.wjgnet.com



W J C C World Journal of Clinical Cases

Submit a Manuscript: https://www.f6publishing.com

World J Clin Cases 2023 May 6; 11(13): 3017-3021

DOI: 10.12998/wjcc.v11.i13.3017

ISSN 2307-8960 (online)

CASE REPORT

Finger compartment syndrome due to a high-pressure washer injury: A case report

Jun Ho Choi, Seung Yeon Choi, Jae Ha Hwang, Kwang Seog Kim, Sam Yong Lee

Specialty type: Medicine, research and experimental

Provenance and peer review: Unsolicited article; Externally peer reviewed.

Peer-review model: Single blind

Peer-review report's scientific quality classification

Grade A (Excellent): A Grade B (Very good): 0 Grade C (Good): C Grade D (Fair): 0 Grade E (Poor): 0

P-Reviewer: Jamaluddin J, Malaysia; Malik S, Pakistan

Received: November 9, 2022 Peer-review started: November 9, 2022 First decision: January 30, 2023

Revised: February 3, 2023 Accepted: April 4, 2023 Article in press: April 4, 2023 Published online: May 6, 2023



Jun Ho Choi, Seung Yeon Choi, Jae Ha Hwang, Kwang Seog Kim, Sam Yong Lee, Department of Plastic and Reconstructive Surgery, Chonnam National University Hospital Chonnam National University Medical School, Gwangju 61469, South Korea

Corresponding author: Jae Ha Hwang, MD, PhD, Professor, Surgeon, Department of Plastic and Reconstructive Surgery, Chonnam National University Hospital Chonnam National University Medical School, 42 Jebong-ro, Dong-gu, Gwangju 61469, South Korea. psjhhwang@daum.net

Abstract

BACKGROUND

Although the finger compartment syndrome is not common, it compresses the neurovascular bundles in a limited space and blocks blood flow to the fingers, causing necrosis of the fingertips. Finger fasciotomy through unilateral or bilateral midline release of the finger can achieve decompression of the finger compartment. Herein, we report a case of the compartment syndrome in a finger injury caused by a high-pressure water flow which is commonly used in car washing stations.

CASE SUMMARY

A 60-year-old man injured his right middle finger while using a high-pressure washer at a car washing station. The patient complained of severe pain in his middle finger and a 0.2 cm punctured open wound on the volar side of the distal phalangeal joint of the middle finger. The fingertip was pale, numb, and characterized by severe swelling and a limited range of motion. Finger radiography showed that there was no fracture in the finger. Digital decompression was performed through finger fasciotomy by bilateral midline incision. On the second day after surgery, the color of the fingertip returned to pink, swelling was resolved, and the range of motion returned to normal. The sensation of the fingertip was completely restored, and the capillary refill test and pinprick test were positive.

CONCLUSION

The fingertip compartment syndrome can be caused by a high-pressure water flow damage to the fingers when using high-pressure washers at a car washing station. To avoid finger necrosis, rapid diagnosis of the finger compartment syndrome and appropriate digital decompression are essential to better outcome.

Key Words: Compartment syndrome; Crush injuries; Fasciotomy; Finger injuries; Case



report

©The Author(s) 2023. Published by Baishideng Publishing Group Inc. All rights reserved.

Core Tip: Though the fingertip compartment syndrome is not common, the digital decompression through finger fasciotomy with midlateral release is essential. In this case, compartment syndrome occurred in the middle finger without fracture due to a crushing injury caused by a common high-pressure washer. Fasciotomy was performed immediately. The patient was concerned about necrosis of the finger and demanded early amputation on the first day after operation. But the complete recovery was confirmed on the next day without significant complications. Therefore, we should avoid determining the recovery of finger circulation hastily and performing premature amputation of the fingertip.

Citation: Choi JH, Choi SY, Hwang JH, Kim KS, Lee SY. Finger compartment syndrome due to a high-pressure washer injury: A case report. World J Clin Cases 2023; 11(13): 3017-3021 URL: https://www.wjgnet.com/2307-8960/full/v11/i13/3017.htm DOI: https://dx.doi.org/10.12998/wjcc.v11.i13.3017

INTRODUCTION

Compartment syndrome is a pathologic condition in which blood circulation to tissues is impaired due to increased pressure in the closed osteofascial compartment[1]. High pressure in the compartment leads to increased interstitial fluid pressure, capillary bed stenosis, decreased perfusion into tissues, and cell death[1]. This causes not only severe pain and swelling, but also tissue necrosis and functional morbidity. The most common cause of compartment syndrome is trauma, and other causes include burn, muscle overuse, infection and snake bites[1,2].

In the finger, two neurovascular bundles on the radial and ulnar sides of fingers are confined by the digital cutaneous ligament, Cleland's ligament, and Grayson's ligament^[3]. Severe swelling of the finger compresses the neurovascular bundles in a limited space and blocks the blood flow of the fingers, causing necrosis of the fingertips. Although finger compartment syndrome is not common, finger fasciotomy through midlateral release of the finger can achieve decompression of the finger compartment^[2]. Here, we report a case of compartment syndrome in a finger injury caused by a highpressure water flow system commonly used at car washing stations.

CASE PRESENTATION

Chief complaints

A 60-year-old man injured his right middle finger while using a high-pressure washer at a car washing station.

History of present illness

The middle finger was penetrated by high-pressure stream from a 2 mm nozzle of a high-pressure washer. The patient complained of severe pain in his middle finger and was admitted to the emergency room four hours after the injury. There was a 0.2 cm puncture wound on the volar side of the distal phalangeal joint of the middle finger, and the fingertip was pale and numb (Figure 1A). The water flow pressure of the high-pressure washer was 140 bar.

History of past illness

The patient had a 90-pack-year smoking history without other underlying diseases.

Personal and family history

The patient had no other relevant personal and family history.

Physical examination

Severe swelling and a limited range of motion were observed. Since the middle finger showed negative results in the capillary refill test and the pinprick test, finger fasciotomy was immediately performed (Figure 1B and C).



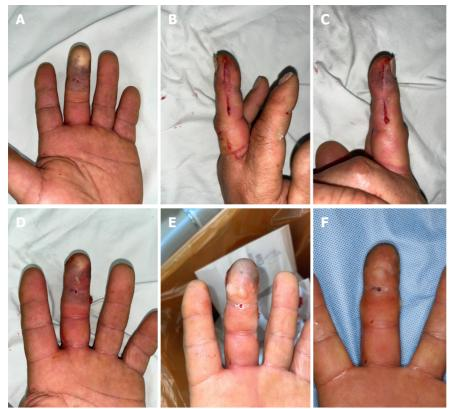

DOI: 10.12998/wjcc.v11.i13.3017 Copyright ©The Author(s) 2023.

Figure 1 Clinical course of finger compartment syndrome. A 60-year-old man was diagnosed with compartment syndrome in the right middle finger with an 0.2 cm penetrating wound on the distal phalangeal joint. A: Preoperative photograph showing the pale and tense distal phalanx in the middle finger; B and C: Finger fasciotomy on the radial and ulnar sides of the middle finger; D: Immediate postoperative photograph showing incomplete recovery of the fingertip; E: First-day postoperative photograph showing no further recovery at the middle fingertip; F: Third-day postoperative photograph showing complete recovery at the middle fingertip.

Laboratory examinations

No laboratory examinations were performed.

Imaging examinations

Finger radiography showed that there was no fracture in the finger.

FINAL DIAGNOSIS

The final diagnosis was the compartment syndrome in finger injury.

TREATMENT

Incisions were performed on both lateral midlines in the distal and middle phalanx, and digital compartment decompression was achieved. After fasciotomy, an improvement in capillary perfusion was observed in the fingertip, but without complete recovery (Figure 1D).

OUTCOME AND FOLLOW-UP

On the first day after surgery, the fingertip was still pale, swollen, and numb (Figure 1E). The capillary refill test and pinprick test were also negative and the patient requested amputation of the fingertip because he did not want the treatment period to be prolonged. However, we proposed delaying amputation for a few days because there was a possibility that the blood flow would improve after fasciotomy and the boundary of necrosis was not yet demarcated. On the second day after surgery, the color of the fingertip returned to pink, swelling was resolved, and the range of motion returned to



Baishidena® WJCC | https://www.wjgnet.com

normal. The sensation of the fingertip was completely restored. The pinprick test was positive, and the capillary refill test time was normal (i.e., within 2 s). The patient was discharged on the third day after surgery (Figure 1F). After two weeks, the patient recovered without complications, and the fasciotomy incision sites underwent wound healing by secondary intention.

DISCUSSION

Compartment syndrome is caused by increased interstitial tissue pressure due to intrinsic or extrinsic factors. This increased pressure causes progressive arteriole collapse and local tissue hypoxia. If this condition continues without appropriate treatment, it can lead to loss of function, limb, or life[2,4]. The most common cause of compartment syndrome is traumatic injury associated with crushing-type mechanisms^[2]. However, few studies have investigated acute compartment syndrome of the fingers and presented data on its prevalence^[5]. In this case, compartment syndrome occurred in the middle finger without fracture due to a crushing injury caused by a high-pressure washer.

Although the compartment pressure may be helpful for diagnosis, consensus on the threshold is still lacking. However, McQueen et al[6] reported that the difference between tissue pressure and perfusion pressure can be a useful clinical marker. Codding et al[7] recommended that the hand compartment be released when the tissue pressure is within 30 mmHg of the patient's diastolic blood pressure. The "5 P's" are often associated with compartment syndrome: Pain, paleness, paresthesia, lack of pulse, and paralysis. These 5 P's are used as a routine evaluation method as a clinical feature of compartment syndrome for diagnosis^[2]. In our case, the patient's compartment syndrome symptoms were clear, but it would have been better to check the tissue pressure to obtain objective results.

Since digital neurovascular bundles are limited by the finger skin ligaments, Cleland's ligaments, and Grayson's ligaments, excessive finger swelling can constrict the neurovascular bundles in this space[3]. Cleland's ligaments are located dorsal to the digital blood vessels and nerves, and Grayson's ligaments are located volar to these structures[8]. These ligaments provide stability to the digits, and protect the digital blood vessels and nerves. However, these ligaments need to be released when finger compartment syndrome is diagnosed.

Digital decompression is an operation to release Cleland's ligament through a midaxial incision of the phalanx^[4]. During operation, care must be taken with the skin incision to avoid iatrogenic injury to the neurovascular bundles. Ischemic damage in the muscle area can recover within 4 h, but irreversible damage remains if the interval until treatment exceeds 8 h. Therefore, for a better prognosis in treatment of compartment syndrome treatment, not delaying treatment is important [9]. In this case, fasciotomy was performed 4 h after the injury, but recovery was not clear until the first day after surgery. The patient was convinced of necrosis of the fingertip on the first day after surgery. Because the patient did not want to prolong the treatment period, he urged the medical staff to amputate the distal phalanx prematurely. However, complete recovery was observed on the second day.

The relationship between the degree of injury and recovery time has not been reported in fingertip compartment syndrome. However, in this case, proper digital decompression was performed, and complete recovery was confirmed on the second day after surgery. It would not be an appropriate judgement to hastily evaluate the recovery of finger circulation and perform premature amputation of the fingertip.

CONCLUSION

Fingertip compartment syndrome can be caused by high-pressure water flow damage to the fingers when using a high-pressure washer at a car washing station. To avoid finger necrosis, a rapid diagnosis of finger compartment syndrome and digital decompression are essential.

FOOTNOTES

Author contributions: Choi JH and Choi SY contributed to manuscript writing and data collection; Hwang JH and Kim KS contributed to editing and conceptualization; Lee SY contributed to supervision; All authors have read and approved the final manuscript.

Informed consent statement: Written informed consent was obtained from the patient for the publication of this case report.

Conflict-of-interest statement: All the authors report no relevant conflicts of interest for this article.

CARE Checklist (2016) statement: The authors have read the CARE Checklist (2016), and the manuscript was prepared and revised according to the CARE Checklist (2016).



Open-Access: This article is an open-access article that was selected by an in-house editor and fully peer-reviewed by external reviewers. It is distributed in accordance with the Creative Commons Attribution NonCommercial (CC BY-NC 4.0) license, which permits others to distribute, remix, adapt, build upon this work non-commercially, and license their derivative works on different terms, provided the original work is properly cited and the use is noncommercial. See: https://creativecommons.org/Licenses/by-nc/4.0/

Country/Territory of origin: South Korea

ORCID number: Jun Ho Choi 0000-0002-4848-517X; Seung Yeon Choi 0000-0002-7829-0875; Jae Ha Hwang 0000-0001-6992-8067; Kwang Seog Kim 0000-0002-6766-4640; Sam Yong Lee 0000-0002-3185-2519.

S-Editor: Liu GL L-Editor: A P-Editor: Liu GL

REFERENCES

- Oak NR, Abrams RA. Compartment Syndrome of the Hand. Orthop Clin North Am 2016; 47: 609-616 [PMID: 27241383 1 DOI: 10.1016/j.ocl.2016.03.006]
- Leversedge FJ, Moore TJ, Peterson BC, Seiler JG 3rd. Compartment syndrome of the upper extremity. J Hand Surg Am 2 2011; 36: 544-59; quiz 560 [PMID: 21371631 DOI: 10.1016/j.jhsa.2010.12.008]
- Zwanenburg RL, Werker PM, McGrouther DA. The anatomy and function of Cleland's ligaments. J Hand Surg Eur Vol 3 2014; **39**: 482-490 [PMID: 24305724 DOI: 10.1177/1753193413511944]
- 4 Rubinstein AJ, Ahmed IH, Vosbikian MM. Hand Compartment Syndrome. Hand Clin 2018; 34: 41-52 [PMID: 29169596 DOI: 10.1016/j.hcl.2017.09.005]
- Schwartz-Fernandes F, McDermott E, Culp J. Crush Injury-induced Finger Compartment Syndrome: A Case Report and 5 Literature Review. Cureus 2020; 12: e7509 [PMID: 32373412 DOI: 10.7759/cureus.7509]
- McQueen MM, Gaston P, Court-Brown CM. Acute compartment syndrome. Who is at risk? J Bone Joint Surg Br 2000; 82: 200-203 [PMID: 10755426]
- Codding JL, Vosbikian MM, Ilyas AM. Acute compartment syndrome of the hand. J Hand Surg Am 2015; 40: 1213-6; quiz 1216 [PMID: 25801580 DOI: 10.1016/j.jhsa.2015.01.034]
- de-Ary-Pires B, Valdez CF, Shecaira AP, de Ary-Pires R, Ary Pires-Neto M. Cleland's and Grayson's ligaments of the 8 hand: a morphometrical investigation. Clin Anat 2007; 20: 68-76 [PMID: 17080463 DOI: 10.1002/ca.20241]
- Donaldson J, Haddad B, Khan WS. The pathophysiology, diagnosis and current management of acute compartment 9 syndrome. Open Orthop J 2014; 8: 185-193 [PMID: 25067973 DOI: 10.2174/1874325001408010185]



WJCC | https://www.wjgnet.com



Published by Baishideng Publishing Group Inc 7041 Koll Center Parkway, Suite 160, Pleasanton, CA 94566, USA Telephone: +1-925-3991568 E-mail: bpgoffice@wjgnet.com Help Desk: https://www.f6publishing.com/helpdesk https://www.wjgnet.com

