

World Journal of *Clinical Cases*

World J Clin Cases 2023 June 6; 11(16): 3664-3931



Contents

Thrice Monthly Volume 11 Number 16 June 6, 2023

REVIEW

- 3664 Kikuchi-Fujimoto disease: A comprehensive review
Mahajan VK, Sharma V, Sharma N, Rani R
- 3680 Current diagnostic tools and treatment modalities for rectal prolapse
Oruc M, Erol T

MINIREVIEWS

- 3694 Application of laparoscopic surgery in gallbladder carcinoma
Wu X, Li BL, Zheng CJ
- 3706 Current research of idiopathic normal pressure hydrocephalus: Pathogenesis, diagnosis and treatment
Ishida T, Murayama T, Kobayashi S
- 3714 *Helicobacter pylori* plays a key role in gastric adenocarcinoma induced by spasmolytic polypeptide-expressing metaplasia
Li ML, Hong XX, Zhang WJ, Liang YZ, Cai TT, Xu YF, Pan HF, Kang JY, Guo SJ, Li HW
- 3725 Review of deep learning and artificial intelligence models in fetal brain magnetic resonance imaging
Vahedifard F, Adepoju JO, Supanich M, Ai HA, Liu X, Kocak M, Marathu KK, Byrd SE
- 3736 Diabetes more than retinopathy, it's effect on the anterior segment of eye
Morya AK, Ramesh PV, Kaur K, Gurnani B, Heda A, Bhatia K, Sinha A

ORIGINAL ARTICLE

Retrospective Cohort Study

- 3750 Long term outcomes of Cohen's cross trigonal reimplantation for primary vesicoureteral reflux in poorly functioning kidney
Ansari MS, Banthia R, Jain S, Kaushik VN, Danish N, Yadav P

Retrospective Study

- 3756 Dexmedetomidine-induced anesthesia in elderly patients undergoing hip replacement surgery
Li JQ, Yuan H, Wang XQ, Yang M

Observational Study

- 3765 Hypoperfusion context as a predictor of 28-d all-cause mortality in septic shock patients: A comparative observational study
Kataria S, Singh O, Juneja D, Goel A, Bhide M, Yadav D

- 3780** Psychological review of hemodialysis patients and kidney transplant recipients during the COVID-19 pandemic

Gundogmus AG, Oguz EG, Guler-Cimen S, Kocyigit Y, Dogan AE, Ayli MD

- 3791** Incidence and peri-operative risk factors for development of acute kidney injury in patients after cardiac surgery: A prospective observational study

Dimopoulos S, Zagkotsis G, Kinti C, Rouvali N, Georgopoulou M, Mavraki M, Tasouli A, Lyberopoulou E, Roussakis A, Vasileiadis I, Nanas S, Karabinis A

Randomized Controlled Trial

- 3802** Coaxial radiography guided puncture technique for percutaneous transforaminal endoscopic lumbar discectomy: A randomized control trial

Chen LP, Wen BS, Xu H, Lu Z, Yan LJ, Deng H, Fu HB, Yuan HJ, Hu PP

CASE REPORT

- 3813** Blood typing and transfusion therapy in a patient with A2 subtype acute myeloid leukemia M2: A case report

Kuang XC, Zhang SH, Cen YJ, Zhang JB, Liu YS

- 3822** Valve repair after infective endocarditis secondary to perforation caused by *Streptococcus gordonii*: A case report

Qu YF, Yang J, Wang JY, Wei B, Ye XH, Li YX, Han SL

- 3830** *Prevotella oris*-caused meningitis and spinal canal infection: A case report

Zhang WW, Ai C, Mao CT, Liu DK, Guo Y

- 3837** Severe liver trauma with complex portal and common bile duct avulsion: A case report and review of the literature

Mitricof B, Kraft A, Anton F, Barcu A, Barzan D, Haiducu C, Brasoveanu V, Popescu I, Moldovan CA, Botea F

- 3847** TACC diagnosed by transoesophageal endoscopic ultrasonography: A case report

Pu XX, Xu QW, Liu BY

- 3852** Ruptured teratoma mimicking a pelvic inflammatory disease and ovarian malignancy: A case report

Lai PH, Ding DC

- 3858** Purpura annularis telangiectodes of Majocchi: A case report

Pu YJ, Jiang HJ, Zhang L

- 3864** Giant cyst in heterotopic pregnancy: A case report

Kong YY, Chanda K, Ying XY

- 3870** High doses of dextromethorphan induced shock and convulsions in a 19-year-old female: A case report

Shimozawa S, Usuda D, Sasaki T, Tsuge S, Sakurai R, Kawai K, Matsubara S, Tanaka R, Suzuki M, Hotchi Y, Tokunaga S, Osugi I, Katou R, Ito S, Asako S, Mishima K, Kondo A, Mizuno K, Takami H, Komatsu T, Oba J, Nomura T, Sugita M

- 3877** Postpartum ovarian vein thrombosis after cesarean section and vaginal delivery: Two case reports

Zhu HD, Shen W, Wu HL, Sang X, Chen Y, Geng LS, Zhou T

- 3885** Traumatic pancreatic ductal injury treated by endoscopic stenting in a 9-year-old boy: A case report
Kwon HJ, Jung MK, Park J
- 3891** Novel mutation c.2090_2091del in neurodevelopmental-craniofacial syndrome with variable renal and cardiac abnormalities in an 18.5-mo-old boy: A case report
Li Y, Zhou Z, Xu Y, Wang ZR
- 3899** Reading impairment after neonatal hypoglycemia with parieto-temporo-occipital injury without cortical blindness: A case report
Kurahashi N, Ogaya S, Maki Y, Nonobe N, Kumai S, Hosokawa Y, Ogawa C, Yamada K, Maruyama K, Miura K, Nakamura M
- 3907** Unusual clinical presentation of oral pyogenic granuloma with severe alveolar bone loss: A case report and review of literature
Lomeli Martínez SM, Bocanegra Morando D, Mercado González AE, Gómez Sandoval JR
- 3915** Intraoperative photodynamic therapy for tracheal mass in non-small cell lung cancer: A case report
Jung HS, Kim HJ, Kim KW
- 3921** Coexistence of urinary tuberculosis and urothelial carcinoma: A case report
Tsai YC, Li CC, Chen BT, Wang CY

LETTER TO THE EDITOR

- 3929** Symmetric DWI hyperintensities in CMT1X patients after SARS-CoV-2 vaccination should not be classified as stroke-like lesions
Finsterer J

ABOUT COVER

Editorial Board Member of *World Journal of Clinical Cases*, Ashraf F Hefny, MD, MSc, Associate Professor, Surgeon, Department of Surgery, College of Medicine and Health Sciences, UAE University, Al Ain 00000, United Arab Emirates. ahefny@uaeu.ac.ae

AIMS AND SCOPE

The primary aim of *World Journal of Clinical Cases* (WJCC, *World J Clin Cases*) is to provide scholars and readers from various fields of clinical medicine with a platform to publish high-quality clinical research articles and communicate their research findings online.

WJCC mainly publishes articles reporting research results and findings obtained in the field of clinical medicine and covering a wide range of topics, including case control studies, retrospective cohort studies, retrospective studies, clinical trials studies, observational studies, prospective studies, randomized controlled trials, randomized clinical trials, systematic reviews, meta-analysis, and case reports.

INDEXING/ABSTRACTING

The WJCC is now abstracted and indexed in Science Citation Index Expanded (SCIE, also known as SciSearch®), Journal Citation Reports/Science Edition, Current Contents®/Clinical Medicine, PubMed, PubMed Central, Scopus, Reference Citation Analysis, China National Knowledge Infrastructure, China Science and Technology Journal Database, and Superstar Journals Database. The 2022 Edition of Journal Citation Reports® cites the 2021 impact factor (IF) for WJCC as 1.534; IF without journal self cites: 1.491; 5-year IF: 1.599; Journal Citation Indicator: 0.28; Ranking: 135 among 172 journals in medicine, general and internal; and Quartile category: Q4. The WJCC's CiteScore for 2021 is 1.2 and Scopus CiteScore rank 2021: General Medicine is 443/826.

RESPONSIBLE EDITORS FOR THIS ISSUE

Production Editor: Si Zhao; Production Department Director: Xu Guo; Editorial Office Director: Jin-Lei Wang.

NAME OF JOURNAL

World Journal of Clinical Cases

ISSN

ISSN 2307-8960 (online)

LAUNCH DATE

April 16, 2013

FREQUENCY

Thrice Monthly

EDITORS-IN-CHIEF

Bao-Gan Peng, Jerzy Tadeusz Chudek, George Kontogeorgos, Maurizio Serati, Ja Hyeon Ku

EDITORIAL BOARD MEMBERS

<https://www.wjgnet.com/2307-8960/editorialboard.htm>

PUBLICATION DATE

June 6, 2023

COPYRIGHT

© 2023 Baishideng Publishing Group Inc

INSTRUCTIONS TO AUTHORS

<https://www.wjgnet.com/bpg/gerinfo/204>

GUIDELINES FOR ETHICS DOCUMENTS

<https://www.wjgnet.com/bpg/GerInfo/287>

GUIDELINES FOR NON-NATIVE SPEAKERS OF ENGLISH

<https://www.wjgnet.com/bpg/gerinfo/240>

PUBLICATION ETHICS

<https://www.wjgnet.com/bpg/GerInfo/288>

PUBLICATION MISCONDUCT

<https://www.wjgnet.com/bpg/gerinfo/208>

ARTICLE PROCESSING CHARGE

<https://www.wjgnet.com/bpg/gerinfo/242>

STEPS FOR SUBMITTING MANUSCRIPTS

<https://www.wjgnet.com/bpg/GerInfo/239>

ONLINE SUBMISSION

<https://www.f6publishing.com>



Diabetes more than retinopathy, it's effect on the anterior segment of eye

Arvind Kumar Morya, Prasanna Venkatesh Ramesh, Kirandeep Kaur, Bharat Gurnani, Aarti Heda, Karan Bhatia, Aprajita Sinha

Specialty type: Ophthalmology

Provenance and peer review:

Invited article; Externally peer reviewed.

Peer-review model: Single blind

Peer-review report's scientific quality classification

Grade A (Excellent): 0

Grade B (Very good): 0

Grade C (Good): C, C

Grade D (Fair): D

Grade E (Poor): 0

P-Reviewer: Emran TB, Bangladesh; He Z, China

Received: March 23, 2023

Peer-review started: March 23, 2023

First decision: April 11, 2023

Revised: April 25, 2023

Accepted: May 6, 2023

Article in press: May 6, 2023

Published online: June 6, 2023



Arvind Kumar Morya, Department of Ophthalmology, All India Institute of Medical Sciences, Hyderabad 508126, Telangana, India

Prasanna Venkatesh Ramesh, Glaucoma and Research, Mahathma Eye Hospital Private Limited, Tennur, Trichy 620001, Tamil Nadu, India

Kirandeep Kaur, Pediatric Ophthalmology and Strabismus, Sadguru Netra Chikitsalaya, Sadguru Seva Sangh Trust, Janaki-Kund, Chitrakoot 485334, Madhya Pradesh, India

Bharat Gurnani, Cornea and Refractive Services, Sadguru Netra Chikitsalaya, Sadguru Seva Sangh Trust, Janaki-Kund, Chitrakoot 485334, Madhya Pradesh, India

Aarti Heda, Department of Ophthalmology, National Institute of Ophthalmology, Pune 411000, Maharashtra, India

Karan Bhatia, Department of Ophthalmology, Manaktala Eye and Maternity Home, Meerut 250001, Uttar Pradesh, India

Aprajita Sinha, Department of Ophthalmology, Worcestershire Acute Hospital, Worcestershire 01601, United Kingdom

Corresponding author: Arvind Kumar Morya, MBBS, MNAMS, MS, Additional Professor, Department of Ophthalmology, All India Institute of Medical Sciences, 110 Arya Nagar, Sardhana Road, Hyderabad 508126, Telangana, India. bulbul.morya@gmail.com

Abstract

Diabetes mellitus (DM) is one of the chronic metabolic noncommunicable diseases that has attained worldwide epidemics. It threatens healthy life around the globe, with mild-to-severe secondary complications and leads to significant illness including nephropathy, neuropathy, retinopathy, and macrovascular abnormalities including peripheral vasculopathy, and ischaemic heart disease. Research into diabetic retinopathy (DR), which affects one-third of persons with diabetes, has made considerable strides in recent years. In addition, it can lead to several anterior segment complications such as glaucoma, cataract, cornea, conjunctiva, lacrimal glands and other ocular surface diseases. Uncontrolled DM also caused gradual damage to corneal nerves and epithelial cells, which raises the likelihood of anterior segment diseases including corneal ulcers, dry eye disease, and chronic epithelial abnormalities. Although DR and other associated ocular complications

are well-known, the complexity of its aetiology and diagnosis makes therapeutic intervention challenging. Strict glycaemic control, early detection and regular screening, and meticulous management is the key to halting the progression of the disease. In this review manuscript, we aim to provide an in-depth understanding of the broad spectrum of diabetic complications in the anterior segment of the ocular tissues and illustrate the progression of diabetes and its pathophysiology, epidemiology, and prospective therapeutic targets. This first such review article will highlight the role of diagnosing and treating patients with a plethora of anterior segment diseases associated with diabetes, which are often neglected.

Key Words: Diabetes; Ocular surface; Cataract; Glaucoma; Lens; Uvea

©The Author(s) 2023. Published by Baishideng Publishing Group Inc. All rights reserved.

Core Tip: Most of the review articles and meta-analysis on diabetes and ocular science are focused on diabetic retinopathy and posterior segment only. To the best of our knowledge, this is the first such review article on the effect of diabetes on the anterior segment of the eye. It gives a detailed insight into the intricate pathophysiology of the adverse effect of diabetes on the eye-appendages, cornea, lens and uvea of the eye.

Citation: Morya AK, Ramesh PV, Kaur K, Gurnani B, Heda A, Bhatia K, Sinha A. Diabetes more than retinopathy, it's effect on the anterior segment of eye. *World J Clin Cases* 2023; 11(16): 3736-3749

URL: <https://www.wjgnet.com/2307-8960/full/v11/i16/3736.htm>

DOI: <https://dx.doi.org/10.12998/wjcc.v11.i16.3736>

INTRODUCTION

Diabetes mellitus (DM) is characterized by chronic hyperglycemia secondary to lack of or diminished efficacy of endogenous insulin and causes significant morbidity and mortality in multiple systems of the body. It is no longer a disease of affluent or industrialized nations. It has the highest prevalence among the populations of developing countries and in migrant and minority communities in industrialized countries. Diabetic eye disease is becoming a problem in developed and developing countries due to longer life expectancy and a sedentary lifestyle. In the eye, manifestations are found in almost every parts including orbit, lids, anterior and posterior segments. Most previous authors have concentrated on diabetic retinopathy (DR), but this disease can affect virtually every part of the eye and sometimes can significantly affect vision. Primary eye care workers and other professionals can easily examine the anterior segment of the eye for features of DM if trained to do so.

Orbital and lid features include boils, chalazia, xanthelasma, cranial nerve palsies (seventh, sixth, third, and fourth), and cellulitis. Conjunctival features include tortuous and dilated vessels commonly found in the inferior bulbar region, pinguecula, and pterygia. Tortuosity and dilatation of veins are part of the microvascular abnormalities found in diabetes. Recent advances in ocular surface imaging techniques have enabled the study of microstructural effects of DM on the ocular surface, which include tear film, cornea and conjunctiva. Identifying the microstructural abnormalities related to DM with routine slit lamp examination is difficult. *In vivo* confocal microscopy (IVCM) has recently become the standard cornea assessment tool. It is being used to detect and monitor the progress of DM and its complications. This instrument has been shown to produce precise and accurate results. The spectrum of abnormalities associated with ocular surface complications includes epithelial fragility, punctate keratopathy, persistent epithelial defects and decreased corneal sensitivity. The corneal endothelium is also shown to be affected in long-standing diabetic patients. Increased corneal endothelial pleomorphism and polymegathism are observed in these patients.

Diabetes also influences lens transparency and pharmacological pupil dilatation. A cataract occurring in diabetic patients can be due to diabetes itself or to accelerated senile cataract, in which case the cataract occurs earlier than normal. As with retinopathy, the duration and control of the diabetes are important factors in cataract development and management. Changes in the eye's refractive state may indicate the onset of diabetes. These may be myopia or hypermetropia. Myopia may be due to an increase in the thickness and curvature of the crystalline lens. Cranial nerve palsies are common in DM, with the facial nerve (seventh) being the most commonly affected, followed by the abducens, oculomotor, and trochlear. The association between DM and glaucoma in the literature is equivocal. Some researchers have not found an association, whereas others in Australia found the prevalence of open-angle glaucoma greater in people with diabetes than in the normal population. Iris atrophy, ectropion uvea, and rubeosis iridis are also seen in diabetic patients. This manuscript will throw light on

understanding the disease process of diabetes affecting the anterior segment of the eye as well as its pathology and treatment options.

METHODOLOGY

We collected highly cited articles in PubMed, Scopus database, Google Scholar, Web of Science, Cochrane Library, and Embase database on Diabetes effect on the anterior segment of the eye published between the year 1984 to 2022. We diligently used *Reference Citation Analysis (RCA)* for searching the keywords and articles were ranked based on the "Impact Index Per Article". The latest highlighted articles were selected for review. Only articles published in English were considered and the rest were rejected.

DISCUSSION

Effect of diabetes on eyelid

The eyelid is the anterior most part of both eyes, comprising structures like the upper and lower tarsal conjunctiva, meibomian gland, punctum, and lashes. Eyelid's function involves blinking mechanism, protection of both eyes, maintaining ocular surface health, tear/oxygen supply, *etc.*

DM is a systemic disease that mainly affects microcirculation and can affect the ocular surface integrity through a different mechanism. It is the most complicated disease to manage systematically and from an ophthalmology point of view, as many pathologies are related to it, including regular eyelid inflammatory abnormalities[1,2].

Regarding meibomian gland function in diabetics, there is a significant rise in lipid layer thickness in people with diabetes compared to non-diabetics, and there is also meibomian gland dysfunction present in diabetics, most severely in an asymptomatic diabetic population who needed dry eye treatment[3]. Xanthelasma is a yellowish plaque, benign lesion present on superonasal parts of the upper eyelid, usually bilateral in occurrence can also be triggered by systemic diseases such as diabetes, thyroid, *etc* [4]. Most common eyelid infection with diabetes is warts, poliosis, chalazion and recurrent episodes of styes[1]. There is evidence that the blinking mechanism and rate are significant in diabetic populations having higher blinking rates. Diabetes is one of the well-known causes of excessive blinking (blinking eye syndrome)[5]. However, some studies reported a decrease in the blinking rate in people with diabetes but with an increase in the inter-linking interval[6].

Conjunctiva

Acute bacterial infection is the most common complication of DM. Microvascular abnormalities due to long-standing diabetes will predispose the conjunctiva to infections. Conjunctival angiopathy includes increased microvessel dilation, increased tortuosity and leakage of conjunctival capillaries. These changes mimic vessel changes observed in the retina.

Macro vessel dilation associated with diabetes may result in vessel engorgement and straightening, especially among those with longer disease durations. Increased tortuosity associated with diabetes among conjunctival capillaries mirrors established vessel changes observed in the retina. Conjunctival angiopathy associated with diabetes may contribute to susceptibility to anterior eye disease among patients with diabetes.

Precorneal tear film

Patients with long-standing diabetes typically complain of dry eye symptoms such as burning and foreign body sensations. In more severe cases, diabetic neurotrophic keratopathy occurs. The stability, secretion and lipid layer quality of tear film are reduced in diabetes due to decreased trophic effect of trigeminal sensory nerves on the cornea. The tear fluid in diabetic patients contains higher glucose concentrations due to conjunctival angiopathy and vessel leakage. It decreases the corneal epithelium's wound healing capacity and damages the microvascular supply to lacrimal glands, leading to reduced lacrimation.

Decreased tear film stability is the typical manifestation in people with diabetes. It is found to be due to a reduced number of goblet cell densities, which are the main source of tear film mucins that protect the cornea and maintain a stable precorneal tear film. Trigeminal nerve dysfunction also disrupts lacrimal gland function and decreases basal tear production. Schirmer test used to assess the function of the lacrimal gland, shows lower tear production in diabetic patients. The corneal limbus is a narrow band of tissue that encircles the cornea. Under physiological conditions, corneal limbal epithelial stem cells give rise to progeny, differentiating into mature corneal epithelium during their radial migration towards the centre.

The tear film is the primary interface between the ocular surface and the external environment and plays a pivotal role in maintaining the morphological and functional integrity of the cornea. In addition,

the lacrimal glands, lacrimal drainage system, and interconnecting innervation work together as the lacrimal function unit (LFU). DM is also associated with film abnormality and LFU insufficiency, which can deteriorate corneal components. Owing to abnormal tear dynamics, diabetic patients are more prone to suffer from dry eye syndrome (DES). DES is ubiquitous in diabetic patients, especially those with Dr. DES is a potential visual impairment syndrome that can lead to superficial punctate keratopathy, secondary bacterial infection, and even perforation. The decrease in lacrimal gland secretory function is the cardinal problem in DES.

Many mechanisms, notably chronic inflammation and peripheral neuropathy, contribute to the onset and progression of the tear film abnormality in diabetic patients in DES. Chronic hyperglycemia is the primary causative mechanism underlying the pathogenesis of tear film abnormality. In addition, there was a significant elevation of inflammation or pre-inflammation markers in the tears and conjunctiva of diabetic patients, such as interleukin (IL)-1 α , IL-1 β , IL-6, and tumor necrosis factor- α . As previously stated, matrix metalloproteinases (MMP) are an essential mediator of inflammation in diabetes and contribute to tissue impairment. It was reported that elevated MMP-9 was significantly correlated with ocular surface inflammation. In addition, the level of substance P was considerably lower in the tears of diabetic patients. A recent study showed that increasing metallic elements in patients with DM's tears might indicate ocular damage. In addition, oxidative stress in the diabetic rat model leads to pathological alteration of the lacrimal gland acinar cells. An experimental study demonstrated that overexpression of SIRT1 in the diabetic dry eye model was evident for the DES oxidative stress mechanism.

Furthermore, chronic hyperglycemia may eventually lead to tearing film hyperosmolarity. Exposure of corneal structures, including the corneal epithelium and corneal limbus, to tear film hyperosmolarity leads to a cascade of inflammatory reactions. Additionally, the elevated volume of the tear film of patients with DM may be attributed to tear film instability and rapid evaporation of the tear, which leads to tear secretion in a reflex action. Usually, the secretion of tears in patients with DM is reduced. Furthermore, tear film instability and hyperosmolarity play significant roles in the vicious cycle of diabetic tear film abnormality.

Lacrimal nerve fibres play a pivotal role in the maintenance of tear production and integrity of the LFU. Diabetic neuropathy may compromise the innervation of the LFU. Moreover, impairment of the LFU sensory nerve may also inhibit tear secretion associated with the reduced corneal sensitivity threshold. Interestingly, using IVCN, the number of corneal sub-basal nerves was significantly correlated with Schirmer test values. Such a phenomenon may indirectly reveal alterations in the corneal innervations in DES patients with diabetes. Furthermore, exposure to high glucose levels is deleterious for human meibomian gland epithelial cells and may help explain the importance of hyperglycemia for LFU in patients with DM.

General manifestations of diabetes in the cornea

Uncontrolled diabetes or diabetic alteration can cause clinically significant changes in the cornea[7]. The corneal changes seen are epithelial defect, fragile epithelium, recurrent corneal erosion syndrome, superficial punctate keratitis, increased corneal thickness, corneal infiltrate, oedema, delayed corneal healing, and reduced corneal sensation leading to neuropathy[8]. Another common corneal change seen in people with diabetes is dry eye syndrome. Diabetic corneal neuropathy is characterized by decreased corneal sensitivity, reduced sub-basal nerve fibre and branch density, tortuous and thickened stromal nerves and slow nerve regeneration after any traumatic injury[9].

DIABETIC KERATOPATHY

Epithelial abnormalities

The corneal epithelial changes secondary to diabetes are often labelled as diabetic keratopathy. Common epithelium changes are epithelial defect, fragility, recurrent corneal erosions, superficial punctate keratitis, delayed wound healing, and corneal ulceration[8] (Figure 1A and B).

Uncontrolled diabetes (especially type 2 DM) has been linked to diabetic keratopathy, and the changes are seen more often in females. The presence of diabetic keratopathy is an alarm sign for occult peripheral neuropathy and should alert the physician. Neurotrophic keratopathy has also been reported but is comparatively a rare complication (Figure 1C and D).

Uncontrolled diabetes also causes structural and functional alternation in the epithelium, which may not be directly linked to neuropathy. As per previous studies, hyperglycemia has a direct impact on corneal epithelial cells and also on cultured corneal epithelial cells reducing cell adhesions and slowing down the healing process[10].

Corneal nerve changes

The first findings on decreased corneal sensitivity in diabetics were reported in 1970. Since then, with continued understanding and growing research, it is now well documented that corneal sensations are reduced in diabetic patients, and the severity may increase with age. Reduction in sensations is related



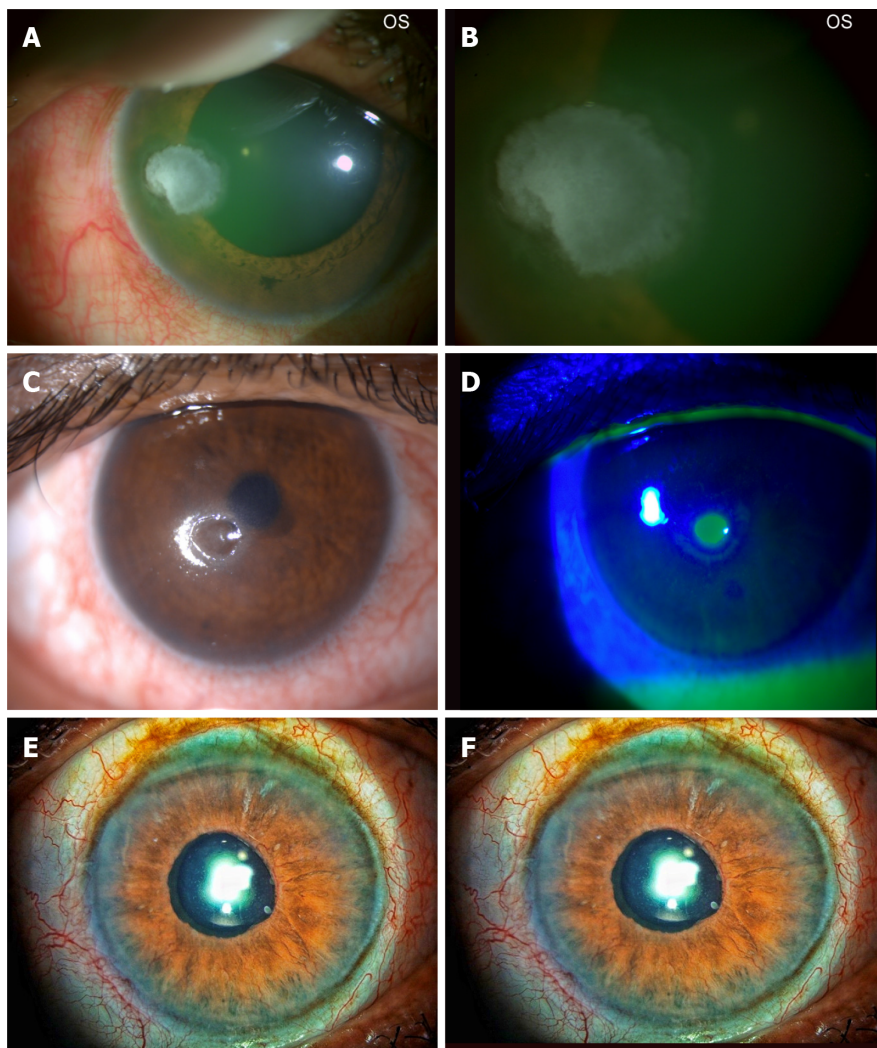

DOI: 10.12998/wjcc.v11.i16.3736 Copyright ©The Author(s) 2023.

Figure 1 Diabetic keratopathy. A and B: Fungal corneal ulcer in a diabetic patient; C: Slit lamp image of neurotrophic keratopathy in a diabetic patient; D: Stain positive neurotrophic keratitis in a diabetic patient; E and F: Neovascular glaucoma with neovascularization of iris in a diabetic patient.

to abnormalities of corneal nerve structure and function in diabetes[11]. *In vivo* IVCN performed in diabetic cornea reveals structural alterations in nerve fibre density, branch density, length of fibres, tortuosity nerves, and thickened nerves. It has been noted that these changes deteriorate after pan retinal photocoagulation (PRP) in proliferative DR (PDR). In most diabetics, the maximum reduction in nerve fibre density is seen in the sub-basal nerve plexus adjacent to the corneal epithelium indicating a close correlation between diabetic keratopathy and corneal neuropathy. Once the sub-basal nerve plexus is damaged due to injury, regeneration occurs slower in the diabetic cornea than non-diabetic one[12]. In mice models, sub-basal nerve alterations are associated with alteration in dendritic cells that play a crucial role in neurotrophic functions. As per the literature review, corneal neuropathy can manifest early in diabetes, even before the onset of DR. In some rat models, the corneal nerve damage was noted in obese and non-diabetics, indicating the onset of hyperglycemia[13].

Stromal changes

There is only limited literature available on corneal stromal changes in diabetics. In patients with non-insulin-dependent DM, the corneal stroma reveals abnormal bundles of collagen fibrils of varying thickness[14]. It has also been noticed that in diabetic corneas, there is an accumulation of advanced glycation end products (AGES) which may lead to collagen cross-linking and increase central corneal thickness. In mice and rat models, AGES accumulation changes type 4 collagen expression, altered cell adhesion, and increased keratocyte apoptosis. Stromal oedema has also been reported in diabetic corneas. The stromal nerves also appear thickened and tortuous. The levels of MMPs, MMP-3 and MMP-10, were also found to be elevated in corneal stroma of diabetics but not in keratoconus patients [15].

Corneal endothelial abnormalities

Previous studies have intricately studied the endothelial cell count, function, and morphology in diabetic patients. It has been noted that endothelial cell show increased pleomorphism and polymegathism in people with diabetes. Few studies have indicated normal endothelial cell morphology, whereas other recent analyses have quoted reduced endothelial cell count in the cornea of patients with IDDM and NIDDM[16]. Studies on endothelial function also found that oedema was reduced compared to non-diabetic corneas. Compared to other complications of diabetes, corneal endothelial diabetics are a relatively small number. Moreover, there is a high risk of endothelial compromise following corneal surgery[17].

Biomechanical abnormalities

Biomechanical alterations in the cornea result in increased central thickness, altered basement membrane composition, structural changes in the stromal collagen, and accumulation of age-related glycation products that may result in corneal collagen crosslinking[18]. Biomechanical changes have been studied with the help of an ocular response analyzer by measuring corneal resistance factor, which is a measure of corneal elasticity and resistance offered by the cornea (CRF), and corneal hysteresis (CH), which is a measure of viscoelastic property and strength of the cornea. The studies have also reported an increase in corneal thickness with diabetes. The CH and CRF have been reported variably by the studies[19].

Surgical problems

Structural and functional alteration in diabetic cornea predisposes the cornea to an increased risk of surgical complications; even with the best surgical techniques available, the major keratorefractive complications, non-resolving vitreous haemorrhage, and after PRP occur in diabetics. In a few previous reports, diabetic keratopathy has been reported after ocular surgery[20]. In some cases which require epithelial scraping for better intraoperative visualization, in diabetics, the healing is delayed. The sub-basal nerve plexus is damaged and hence grows slower than usual. The damage to epithelial cells and sub-basal nerve plexus cause slow wound healing and reduction in corneal sensations postoperatively. The autologous serum has been tried in diabetic corneas to accelerate wound healing. Cataract surgery causes increased corneal thickness and more loss of endothelial cells in people with diabetes than non-diabetics. It has been seen that the incidence of corneal oedema is higher after phacoemulsification in people with diabetes than non-diabetics, and these patients are also at higher risk for Descemet's membrane keratoplasty[21].

Treatment options

Patients with DR and neuropathy usually remain symptomatic. A large number of drugs have been tried, but they are still in the experimental stage. Some of the experimental drugs in the diabetic cornea are summarized below (Table 1).

DRUGS FOR THE MANAGEMENT OF DIABETIC-CORNEA

Laser in situ keratomileusis

Uncontrolled diabetes is a contraindication for refractive surgery. Phototherapeutic keratectomy, Laser *in situ* keratomileusis (LASIK), and small incision lenticule extraction are riskier and have unfavourable outcomes in diabetics because they can result in recurrent corneal erosions, non-healing epithelial defect, corneal ulcer, epithelial down growth, poor wound healing and increased risk of infections. A previous report quoted an increased risk of DR in LASIK. Hence, it is better to attempt LASIK in non-diabetics having no DR. Few Ophthalmologists prefer non-touching diabetics patients for refractive surgery at all[22].

Contact lens

Diabetic patients using contact lenses are at risk for dry eyes, corneal erosion, neovascularization, and microbial keratitis. Hb1Ac levels are a good indicator of precise diabetic control, and most ophthalmologists take a cut off of 7 for prescribing contact lenses. Daily disposable contact lenses are the best ones for diabetic corneas. Vision can also fluctuate due to changing refractive errors in people with diabetes. Hence, contact lenses should be prescribed only when fasting and postprandial levels are under control [23].

Table 1 Drugs for the management of diabetic-cornea

No.	Drug	Indication
1	Topical thymosin β 4	Non-healing epithelial defect
2	Topical autologous serum	Promote corneal wound healing
3	Topical CT-112	Reduction in corneal barrier effect
4	Topical insulin	Quicker reepithelization after epithelial scraping for vitreoretinal surgeries
5	Topical insulin	Prevent sub-basal nerve plexus loss
6	Topical insulin	Promote wound healing
7	Topical ranirestat	Promote wound healing, control the expression of MMP-10 and integrin α 3 expression
8	Injection IGF-1	Prevention of stem cell loss and improve sub-basal nerve plexus density
9	Topical naltrexone	Normalize corneal epithelial wound healing, tear film, and corneal sensations
10	Nateglinide and glibenclamide	Inhibit descemet membrane changes
11	Ciliary neurotrophic factor	Improve epithelial stem cells, increase nerve density and promote epithelial healing
12	Topical nerve growth factor	Reduced apoptosis and inflammation
13	IL-1 antagonists	Reduced apoptosis, faster wound healing, sensory stimulation, improved Akt signaling
14	Substance P	Improved wound healing, reinnervation, and reactivation of EGFR/ Akt signaling

MMP: Matrix metalloproteinases; IGF-1: Insulin-like growth factor-1; EGFR: Epidermal growth factor receptor; IL-1: Interleukin-1.

LENS

Refraction

Chronic hyperglycemia has been linked with myopic refraction, but as sugar levels are under control, the refraction becomes less myopic or more hyperopic. Some researchers have suggested that acute changes in plasma glucose for a month or two will result in hyperopia. In contrast, some have mentioned myopia or hyperopia will occur when plasma glucose increases or decreases. Hence, the exact refractive changes in a diabetic eye have not yet been established, and the mechanism remains to be elucidated[24].

CATARACT

Biochemical mechanism for cataracts in diabetes

Three different mechanisms have been implicated in the pathogenesis of cataracts in diabetics. These include the polyol pathway, osmotic and oxidative stress, and autoimmunity. In the polyol pathway, the enzyme aldol reductase catalyzes the reduction of glucose into sorbitol which is the primary mechanism in cataract development[25]. The extra sorbitol accumulation causes the hyperosmotic effect, resulting in the degeneration of hydropic lens fibres and cataract formation. Osmotic stress causes rapid swelling of the cortical lens fibres, which is a significant factor in the rapid development of cataracts, especially in type 1 DM patients. Osmotic stress accumulates sorbitol in the endoplasmic reticulum (ER), the leading site of protein synthesis and forms free radicals. Fluctuating glucose levels also initiate ER stress, producing reactive oxygen species and causing oxidative damage to lens fibres. Elevated glucose in aqueous, AGEs, elevated hydrogen peroxide, free radicals from nitrogen peroxide, and superoxide radicals are other mechanisms that cause damage to the lens fibres and lead to cataract formation. Another mechanism linked with bilateral type 1 cataract development is the autoimmune mechanism [26]. Autoantibodies are present in the blood within three months of treatment, which correlates with cataract development. Senile and snowflake cataracts are common forms linked with DM, especially type 1 cataracts. Posterior Subcapsular Cortical Cataract has also been linked to diabetes. Elevated Hb1Ac has been linked with cortical and nuclear cataracts. As per previous studies, the duration of diabetes has been associated with cortical cataracts[27].

Cataract incidence in diabetics

It has been well proven that cataract incidence is higher and occurs at an earlier age in diabetics compared to non-diabetics. The reported incidence is four times higher in diabetics before age 65. In patients above 65, the incidence is twice that of non-diabetics. The major risk factors for cataract

development are more prolonged duration of diabetes and poor metabolic control. Strict metabolic control can reverse snowflake cataracts in young diabetics. The Beaver Dam Study showed the increased incidence and progression of cortical and posterior subcapsular cataracts in DM patients. Increased nuclear and cortical cataract incidence was reported with elevated glycated haemoglobin levels[28]. The incidence of cataract surgery is also higher in diabetics. The Wisconsin Epidemiologic Study of DR reported that 8.3% of type 1 diabetics and 24.9% of type 2 diabetics had an incidence of diabetes. The other risk factors related to diabetes are age, DR severity, proteinuria, type 2 DM, and the use of insulin. The Blue Mountain Study assessed the relationship between nuclear, cortical, and posterior subcapsular cataracts and DM. The Barbados Eye Study evaluated the association between DM and lens changes and found that a history of DM was related to all the changes, especially at a young age[29].

Pre-operative consideration and timing of surgery

Counselling is crucial in cataract surgery in diabetic patients. Excellent glycaemic control is mandatory, and no evidence of any infection. If the refractive error is changing, it should be documented. Changes in topography during uncontrolled DM can lead to errors in intraocular lens (IOL) power calculation. Complete anterior and posterior segment examination, best corrected visual acuity, relative afferent pupillary defect, neovascularization of iris (NVI), tonometry, dilated fundus, and gonioscopy is mandatory. In selected cases, fundus fluorescein angiography, ocular coherence tomography, and a B scan will be needed. An experienced surgeon should attempt surgery. A thorough evaluation by a retina surgeon is a must. PRP[30] is required in patients with PDR because of rapid progression after cataract surgery, and in cases with dense cataracts can be performed after cataract surgery. Some cases require combined surgery in the form of cataract, vitrectomy, and endolaser for tractional retinal detachment.

Moreover, maculopathy should be controlled pre-operatively to prevent deterioration of macular oedema (ME). The cataract surgery approach in diabetic patients is changing worldwide. The majority of surgeons now prefer early surgery in diabetic patients. As per previous studies, ME is the leading cause of poor visual outcomes in these patients. Hence, cataract surgery was preferred at a visual acuity of 6/30 to 6/36. The cataract patient may wish to postpone surgery if there is severe DR or PDR. Early surgery offers a good chance for PRP and treatment for Diabetic ME[31].

Cataract surgery and intraocular lens

Phacoemulsification has good outcomes in diabetic patients as it yields better results compared to manual small incision cataract surgery and extracapsular cataract extraction (ECCE). A common sequela in diabetic patients is anterior capsular phimosis. The capsulorhexis size should be larger but smaller than the optic to prevent anterior capsular phimosis, posterior capsular opacification, and movement of the lens in the sulcus. A larger diameter IOL is also important as it helps diagnose and treat peripheral retinal pathologies. Retinopathy can progress in patients with DR. The duration of diabetes and cataract complexity are primary reasons for retinopathy progression. Pupillary dilatation will be poor due to reduced parasympathetic supply and elevated prostaglandin levels. Pupil dilatation is poor. Hence, pupillary expansion devices, such as iris hooks, B-HEX pupil dilators, *etc.*, are required. Amsler's sign with bleeding in the anterior chamber can be seen during the surgery in patients having NVI. DM causes changes in corneal stem cells, epithelial cells, and endothelial cells. This results in epithelial defects post-surgery, which heal slowly. Endothelial cell loss is higher in diabetic corneas as compared to non-diabetics; hence routine specular microscopy is recommended[31].

Choice of IOL

IOL implantation is imperative in patients with DR as it helps visualise and treat patients with Non-PDR and PDR. Posterior capsular opacification (PCO) is another challenge after cataract extraction. The onset and severity of PCO are accelerated in DM patients compared to non-diabetics. Square edge IOL inhibits lens epithelial cell proliferation and therefore prevents PCO formation. The biocompatibility of three different types of IOL has been studied to assess the rate of PCO formation. Hydrophilic IOL has good capsular biocompatibility but causes more anterior chamber flare. They have a low tendency for silicon oil adhesion, meaning they are the IOL of choice for diabetic patients. Silicon IOL is contraindicated in patients who have undergone vitreoretinal surgery[32]. Hydrophilic IOLs can experience opacification in patients with PDR, as elevated serum phosphorus levels combined with aqueous humor of diabetics result in opacification. Progressive IOL calcification has been reported for hydrophilic IOLs in diabetic patients. Multifocal and accommodative IOLs should be avoided in people with diabetes as they pose difficulty because of the optics of these lenses. Moreover, ME may cause visual dissatisfaction for these patients with pre-existing maculopathy. The IOL should be implanted in the capsular bag as sulcus fixated, iris claw and angle fixated ones cause iritis, NVI, and increased risk of Cystoid ME.

Postoperative complications in retinopathy patients

Diabetics are at increased risk for PCO, diabetic ME or cystoid ME, and progression of retinopathy. Few of the previous studies have quoted a high incidence of PCO in diabetics; others have shown fewer cases of PCO in diabetics, irrespective of retinopathy, over two years[33]. Hayashi *et al*[34] reported that

PCO rates were more in diabetics after 18 mo post cataract surgery, although the rates were comparable after the first 12 mo of the surgery. The severity of retinopathy didn't reveal any impact on the development of PCO. Diabetic ME, cystoid ME or Irvin Gas syndrome, and pseudophakic ME cause reduced vision in diabetics. Various angiogenic factors have been implicated, which aggravate maculopathy. Increased macular thickness has been documented on OCT in eyes without retinopathy as compared to non-diabetics. The risk factor for DR progression is male sex, disease duration, and poor DM control. Progression of retinopathy is more with ECCE and intra capsular cataract extraction as compared to phacoemulsification.

Endophthalmitis

Endophthalmitis is a grave complication post cataract surgery in diabetics. It progresses faster in diabetics, and diabetics are more prone to irreversible visual sequelae. This has been linked to changes in immune and inflammatory factors that intervene with wound healing and local adnexal ocular bacterial flora[35].

Diabetes, glaucoma and uvea

Glaucoma is the leading cause of worldwide irreversible blindness, as defined by best-corrected central visual acuity of less than 3/60 or a visual field of less than 10° in the better-seeing eye, characterized by pathognomonic optic nerve changes which result in progressive visual field loss over the period of time [36]. Association between diabetes and glaucoma has always been in debate, and there is an increase in the evidence to suggest that diabetic patients have a greater risk for glaucoma as well.

Epidemiology

A meta-analysis by Zhao *et al*[37] which included 47 studies, reported a pooled relative risk of glaucoma of 1.48 in patients with diabetes compared to those without diabetes. Duration of diabetes has a direct impact on the risk for glaucoma. Diabetic patients had a pooled average increase in intra ocular pressure (IOP) of 0.09 mmHg for every 10 mg/dL increase in fasting glucose. Goldacre and colleagues found that the rate ratio for glaucoma among patients admitted for diabetes was substantially increased at 2.47 compared to the reference cohort[38].

Pathophysiology

Though the pathophysiology of glaucoma is not entirely understood, diabetes and glaucoma appear to share some common risk factors. The pathophysiologic similarities with studies also report that diabetes and elevated fasting glucose levels are associated with elevated IOP. Diabetes and hyperglycaemia are related to the glycation of lipids and abnormalities in lipid metabolism. This, in turn, increases oxidative stress and promotes cellular apoptosis the same mechanism by which retinal ganglion cell loss occurs in glaucoma. Vascular dysregulation has been described in both diabetic eye disease and glaucoma. Upregulation of nitric oxide, a potent vasodilator, has been reported in both conditions[39-42]. Protein kinase-C (PKC) plays a role in the pathophysiology of DR. At the same time, there is evidence to suggest that elevated PKC may be associated with abnormalities of matrix metalloprotease in the trabecular meshwork that causes impaired aqueous outflow and ultimately elevated IOP[43,44]. Dysfunction of the glial cells is also evidenced to contribute to neuroinflammatory pathways of apoptosis in both diabetes and glaucoma. It has also been proven that alterations in connective tissue remodeling due to diabetes may affect both the lamina cribrosa and the trabecular meshwork, thereby potentially increasing susceptibility to glaucoma through biomechanical changes at the optic nerve and impairment of aqueous humour outflow affecting IOP homeostasis[45].

Alterations in neurotrophic factor expression, such as insulin-like growth factor and neurotrophin-3, are also seen in the presence of elevated IOP, the primary risk factor for glaucomatous optic neuropathy [46]. Retrospective cohort of diabetic patients with open-angle glaucoma reported that metformin, a first-line agent used to treat insulin resistance in type 2 diabetes, is associated with a decreased risk of developing open-angle glaucoma even after accounting for variations in glycaemic control[47].

Risk factors

Risk factors common for diabetes and glaucoma can be listed as follows: Dyslipidaemia; hypertension; vascular dysregulation; and hypoxia. Other risk factors for glaucoma: Age over 40; family history of glaucoma; race-African, hispanic, or Asian heritage; high IOP; and thin cornea.

Clinical implications and treatment strategies

Glaucoma is called the silent killer of the eye as the affected individuals are not symptomatic, especially in the early stage of the disease. So, an opportunistic, case-finding approach to glaucoma screening may be of value in a high-risk population. This highlights the implications of the purported significant glaucoma risk associated with diabetes. Glaucoma that can be diagnosed commonly can be primary or secondary. Primary glaucoma can be primary open-angle or closed-angle glaucoma. Secondary glaucoma, especially neovascular glaucoma (NVG), is common in advanced diabetic eye disease (Figure 1E and F).

Ischaemia leads to neovascularization of the iris and neovascularization of the angle or both, ultimately leading to a rise in IOP due to various mechanisms leading to optic nerve damage. The formation of a fibrovascular membrane can be seen histologically in these eyes. This membrane initially obstructs the aqueous outflow through the trabecular meshwork, resulting in open-angle glaucoma. At this stage, pharmacological management of the elevated IOP is possible. PRP of the underlying DR is essential. As the disease progresses, the proliferating myofibroblasts of the fibrovascular membrane contract, leading to ectropion uveae, peripheral anterior synechiae and, ultimately, total synechial angle-closure. The resultant secondary glaucoma is often refractory to pharmacological management and requires surgical intervention.

Medical management

Aqueous suppressants can be of great help in reducing raised IOP. Anticholinergics should be avoided as they can increase inflammation and worsen synechial closure. Prostaglandins are relatively contraindicated in these eyes since they can increase inflammation, and the presence of synechiae limits the flow of aqueous *via* the uveoscleral pathway. Topical corticosteroids can be used for inflammation in a controlled manner. Cycloplegic agents can be used to relieve the ciliary spasm and to control the pain. Topical glycerine may help to clear corneal edema, facilitating accurate diagnosis and delivery of PRP when required. Osmotic agents may provide acute but transient lowering of IOP by reducing vitreous volume. Anti-vascular endothelial growth factor (VEGF) agents can be used as an additional measure.

SURGICAL MANAGEMENT

Trabeculectomy

Trabeculectomy has limited success in the setting of NVG. It is usually complicated by intraoperative bleeding and the progression of the fibrovascular membrane postoperatively. By reducing active NVI and neovascularization of the angle, PRP treatment may decrease intra- and post-operative complications. The use of antimetabolites may improve the outcome. Tsai and colleagues reported a success rate of approximately 30 percent at five years with the help of 5-fluorouracil during trabeculectomy in cases with NVG[48].

Glaucoma drainage device

Aqueous drainage implants have been experimented with in NVG since last many decades with variable success. Success rate with glaucoma drainage device (GDD) also decreases, as with glaucoma filtration surgery, over time. No significant differences have been noted among the various types of implants. Mermoud and co-workers used Molteno implants in 60 eyes with NVG. They reported a success rate of 62 percent at one year but only 10 percent at five years[49]. Sidoti and colleagues reported a success rate of nearly 80 percent at one year but only 56 percent at 18 mo using Baerveldt implants in 36 eyes[50].

Cyclodestruction

Cyclodestructive procedures using either Nd: YAG or diode lasers have been used to destroy the ciliary body to reduce aqueous humor production. This method can reduce IOP with fewer complications, but the long-term success rate and treatment protocol are not well established.

Alcohol Injection/enucleation

These treatment options are reserved for the eyes that are not responding to the conventional treatment options. Despite exhaustive measures to lower IOP, most eyes have a poor visual outcome.

Diabetes and mucormycosis

Mucormycosis, previously known as Zygomycosis, is a severe but rare fungal pathology caused by a group of moulds known as Mucormycetes. Commonly found in our environment, the common route of infection is inhalation, ingestion and traumatic inoculation. The disease is rare among the healthy population. Predisposing factors are immunocompromised conditions such as HIV/AIDS patients, organ transplant patients, cancer patients, stem cell transplant patients, also uncontrolled diabetes.

DM creates an ideal environment for Mucorales as they often exhibit impaired innate and adaptive immunity increasing the susceptibility to any infection, particularly mucormycosis. In a study by Corzo-León *et al*[51], which was a retrospective study corresponding to the clinical presentation of 181 patients of diabetes with mucormycosis, 159 (88%) cases had a sinus infection, 5% had a skin infection, 4% with pulmonary presentation and 2% had disseminated with the intra-abdominal presentation[51]. In a study by Bhansali *et al*[52], which was a retrospective, non-comparative, interventional analysis of a cohort of 23 men and 12 with a mean (SD) age of 47.3 years were studied, five patients had type 1 diabetes, and 29 had type 2 diabetes. Nine patients had Rhino-orbital-cerebral mucormycosis as the first clinical manifestation of diabetes. This study reported the ophthalmic symptoms and signs as follows: External

ophthalmoplegia (89%), proptosis (83%), visual loss (80%), chemosis (74%), and eyelid gangrene (14%). The study concluded that in patients with diabetes and rhino-orbito-cerebral mucormycosis was the presenting feature in one-fourth of patients[52].

A case reported by Bavikar *et al*[53], a 38-year-old female, presented with complaints of headache, fever, inability to open right eyelid and seizures. The microbiologist confirmed the growth of the micromycetes from the nasal swabs[53]. In the case of a patient diagnosed with diabetes and contracting mucormycosis, a rapidly corrected underlying metabolic derangement is the most important criterion for considering the conservation of the orbit, even in the presence of total ophthalmoplegia and central retinal artery obstruction.

Snaith *et al*[54] documented the first hematogenous cerebral spread in rhino-orbital-mucormycosis in a patient presenting with diabetic ketoacidosis (DKA) and sinusitis. The patient had a history of recurrent DKA, Foot ulcers with osteomyelitis, retinopathy and albuminuria. A right orbital exenteration and maxillary sinus debridement were performed.

Innovations in screening and treatment protocols

Despite the recommendation for an annual eye exam in DM patients as an innovative, inexpensive way to avoid blindness, screening is ineffectively carried out and unable to meet the rising demand from the expanding population of newly diagnosed DM patients[55]. The introduction of advanced digital technologies, including artificial intelligence (AI), and telehealth technology has created new opportunities in screening, diagnosis, and management of DM-related ocular complications. Novel hybrid telemedicine systems have been well introduced to allow a wider range of DM-related eye screening. It carries diagnostic sets including a combination of mobile ultra-field mounted cameras on vehicles in vans[56-58]. Recently, two technologies for community-based teleophthalmology DR screening were successfully deployed in India: The MII RetCam and the Remidio Fundus on Phone[59, 60].

The use of deep learning techniques in AI, in particular, has increased in large data management and automated image-recognition tasks, which is beneficial for the early diagnosis of DR and other ocular problems associated with DM[61-63].

The use of remote monitoring technology has increased throughout the COVID-19 pandemic and has been recognized as an efficient way to provide timely pathology identification and appropriate management for patients with DM-related ocular disorders outside of hospitals and clinics[64,65].

Recently, a brand-new anti-VEGF therapy was introduced to treat diabetic ME. Conbercept (Chengdu Kanghong Biotech, Sichuan Province, China) is a recombinant human VEGF receptor-Fc fusion protein that efficiently treats ME. It has a considerably stronger affinity to VEGF than bevacizumab and ranibizumab and inhibits VEGF-A/B/C isoforms and PGF[66].

Though there is more controversy in treating DM-related ocular complications effectively, new technologies and treatment strategies have been evolving to enhance the treatment protocol and screening concept.

CONCLUSION

DM not only led to major posterior segment abnormalities but also lead to various anterior segment abnormalities involving conjunctiva, cornea, lens and iris. Anterior segment abnormalities associated with systemic uncontrolled DM abnormalities like reduced tear secretion and unstable tear film, decreased sub-basal nerve plexus density and corneal sensitivity, lens abnormalities, and other problems can occur before the clinical evidence of any major ocular diseases such as DR, NVG, *etc.*, with DM. To predict DM problems earlier, these characteristics have the potential to be employed as non-invasive biomarkers for starting the treatment of DM[67].

Although many treatment modalities for treating and preventing anterior segment disorders linked to DM have been developed, more research is still required to create more effective treatment plans. A proper guideline for screening ocular surface pathologies resulting from uncontrolled DM should also be developed and established. For the best management of DM, it is crucial that patients and healthcare professionals, particularly diabetologists, ophthalmologists, and paramedical personnel, have a better awareness of the effects of DM on the anterior portion of the eye.

FOOTNOTES

Author contributions: Morya AK and Venktash P contributed equally to writing and editing the manuscript; Kaur K and Gurnani B downloaded the relevant articles from the RCA system and other Pubmed and Embase databases; Heda A, Sinha A, and Bhatia K contributed to writing a few sub-speciality sections and provided original images and tables.

Conflict-of-interest statement: There are no conflicts of interest to report.

Open-Access: This article is an open-access article that was selected by an in-house editor and fully peer-reviewed by external reviewers. It is distributed in accordance with the Creative Commons Attribution NonCommercial (CC BY-NC 4.0) license, which permits others to distribute, remix, adapt, build upon this work non-commercially, and license their derivative works on different terms, provided the original work is properly cited and the use is non-commercial. See: <https://creativecommons.org/licenses/by-nc/4.0/>

Country/Territory of origin: India

ORCID number: Arvind Kumar Morya 0000-0003-0462-119X; Prasanna Venkatesh Ramesh 0000-0002-6105-8666; Bharat Gurnani 0000-0003-0848-5172; Aarti Heda 0000-0002-5252-6800.

S-Editor: Chen YL

L-Editor: A

P-Editor: Zhao S

REFERENCES

- Adeoti C, Isawumi M, Ashaye A, Olomola B. The anterior segment of the eye in diabetes. *Clin Ophthalmol* 2012; **6**: 667-671 [PMID: 22654491 DOI: 10.2147/OPHTH.S27313]
- Ozdemir M, Buyukbese MA, Cetinkaya A, Ozdemir G. Risk factors for ocular surface disorders in patients with diabetes mellitus. *Diabetes Res Clin Pract* 2003; **59**: 195-199 [PMID: 12590016 DOI: 10.1016/s0168-8227(02)00244-9]
- Lin X, Xu B, Zheng Y, Coursey TG, Zhao Y, Li J, Fu Y, Chen X, Zhao YE. Meibomian Gland Dysfunction in Type 2 Diabetic Patients. *J Ophthalmol* 2017; **2017**: 3047867 [PMID: 28593054 DOI: 10.1155/2017/3047867]
- Nair PA, Singhal R. Xanthelasma palpebrarum - a brief review. *Clin Cosmet Investig Dermatol* 2018; **11**: 1-5 [PMID: 29296091 DOI: 10.2147/CCID.S130116]
- Eissa IM, Khalil NM, El-Gendy HA. A Controlled Study on the Correlation between Tear Film Volume and Tear Film Stability in Diabetic Patients. *J Ophthalmol* 2016; **2016**: 5465272 [PMID: 27034823 DOI: 10.1155/2016/5465272]
- Inoue K, Okugawa K, Amano S, Oshika T, Takamura E, Egami F, Umizu G, Aikawa K, Kato S. Blinking and superficial punctate keratopathy in patients with diabetes mellitus. *Eye (Lond)* 2005; **19**: 418-421 [PMID: 15286669 DOI: 10.1038/sj.eye.6701497]
- Shih KC, Lam KS, Tong L. A systematic review on the impact of diabetes mellitus on the ocular surface. *Nutr Diabetes* 2017; **7**: e251 [PMID: 28319106 DOI: 10.1038/ndt.2017.4]
- Vieira-Potter VJ, Karamichos D, Lee DJ. Ocular Complications of Diabetes and Therapeutic Approaches. *Biomed Res Int* 2016; **2016**: 3801570 [PMID: 27119078 DOI: 10.1155/2016/3801570]
- Beckman KA. Characterization of dry eye disease in diabetic patients versus nondiabetic patients. *Cornea* 2014; **33**: 851-854 [PMID: 24915011 DOI: 10.1097/ICO.0000000000000163]
- Tomomatsu T, Takamura Y, Kubo E, Akagi Y. Aldose reductase inhibitor counteracts the attenuated adhesion of human corneal epithelial cells induced by high glucose through modulation of MMP-10 expression. *Diabetes Res Clin Pract* 2009; **86**: 16-23 [PMID: 19682763 DOI: 10.1016/j.diabres.2009.07.007]
- Tavakoli M, Kallinikos PA, Efron N, Boulton AJ, Malik RA. Corneal sensitivity is reduced and relates to the severity of neuropathy in patients with diabetes. *Diabetes Care* 2007; **30**: 1895-1897 [PMID: 17372147 DOI: 10.2337/dc07-0175]
- Gao N, Yan C, Lee P, Sun H, Yu FS. Dendritic cell dysfunction and diabetic sensory neuropathy in the cornea. *J Clin Invest* 2016; **126**: 1998-2011 [PMID: 27064280 DOI: 10.1172/JCI85097]
- Cruzat A, Qazi Y, Hamrah P. In Vivo Confocal Microscopy of Corneal Nerves in Health and Disease. *Ocul Surf* 2017; **15**: 15-47 [PMID: 27771327 DOI: 10.1016/j.jtos.2016.09.004]
- Zou C, Wang S, Huang F, Zhang YA. Advanced glycation end products and ultrastructural changes in corneas of long-term streptozotocin-induced diabetic monkeys. *Cornea* 2012; **31**: 1455-1459 [PMID: 22695699 DOI: 10.1097/ICO.0b013e3182490907]
- Saghizadeh M, Brown DJ, Castellon R, Chwa M, Huang GH, Ljubimova JY, Rosenberg S, Spirin KS, Stolitenko RB, Adachi W, Kinoshita S, Murphy G, Windsor LJ, Kenney MC, Ljubimov AV. Overexpression of matrix metalloproteinase-10 and matrix metalloproteinase-3 in human diabetic corneas: a possible mechanism of basement membrane and integrin alterations. *Am J Pathol* 2001; **158**: 723-734 [PMID: 11159210 DOI: 10.1016/S0002-9440(10)64015-1]
- Matsuda M, Ohguro N, Ishimoto I, Fukuda M. Relationship of corneal endothelial morphology to diabetic retinopathy, duration of diabetes and glycemic control. *Jpn J Ophthalmol* 1990; **34**: 53-56 [PMID: 2362374]
- Larsson LI, Bourne WM, Pach JM, Brubaker RF. Structure and function of the corneal endothelium in diabetes mellitus type I and type II. *Arch Ophthalmol* 1996; **114**: 9-14 [PMID: 8540858 DOI: 10.1001/archophth.1996.01100130007001]
- Rehany U, Ishii Y, Lahav M, Rumelt S. Ultrastructural changes in corneas of diabetic patients: an electron-microscopy study. *Cornea* 2000; **19**: 534-538 [PMID: 10928773 DOI: 10.1097/00003226-200007000-00026]
- Scheler A, Spoerl E, Boehm AG. Effect of diabetes mellitus on corneal biomechanics and measurement of intraocular pressure. *Acta Ophthalmol* 2012; **90**: e447-e451 [PMID: 22691299 DOI: 10.1111/j.1755-3768.2012.02437.x]
- Foulks GN, Thoft RA, Perry HD, Tolentino FI. Factors related to corneal epithelial complications after closed vitrectomy in diabetics. *Arch Ophthalmol* 1979; **97**: 1076-1078 [PMID: 444136 DOI: 10.1001/archophth.1979.01020010530002]
- Greiner MA, Rixen JJ, Wagoner MD, Schmidt GA, Stoeger CG, Straiko MD, Zimmerman MB, Kitzmann AS, Goins KM. Diabetes mellitus increases risk of unsuccessful graft preparation in Descemet membrane endothelial keratoplasty: a multicenter study. *Cornea* 2014; **33**: 1129-1133 [PMID: 25222000 DOI: 10.1097/ICO.0000000000000262]

- 22 Spadea L, Paroli MP. Laser refractive surgery in diabetic patients: a review of the literature. *Clin Ophthalmol* 2012; **6**: 1775-1783 [PMID: 23152656 DOI: 10.2147/OPTH.S37384]
- 23 Bussan KA, Robertson DM. Contact lens wear and the diabetic corneal epithelium: A happy or disastrous marriage? *J Diabetes Complications* 2019; **33**: 75-83 [PMID: 30391097 DOI: 10.1016/j.jdiacomp.2018.09.015]
- 24 Li HY, Luo GC, Guo J, Liang Z. Effects of glycemic control on refraction in diabetic patients. *Int J Ophthalmol* 2010; **3**: 158-160 [PMID: 22553542 DOI: 10.3980/j.issn.2222-3959.2010.02.15]
- 25 Kador PF, Wyman M, Oates PJ. Aldose reductase, ocular diabetic complications and the development of topical Kinostat®. *Prog Retin Eye Res* 2016; **54**: 1-29 [PMID: 27102270 DOI: 10.1016/j.preteyeres.2016.04.006]
- 26 Klein BE, Klein R, Wang Q, Moss SE. Older-onset diabetes and lens opacities. The Beaver Dam Eye Study. *Ophthalmic Epidemiol* 1995; **2**: 49-55 [PMID: 7585233 DOI: 10.3109/09286589509071451]
- 27 Klein BE, Klein R, Moss SE. Incidence of cataract surgery in the Wisconsin Epidemiologic Study of Diabetic Retinopathy. *Am J Ophthalmol* 1995; **119**: 295-300 [PMID: 7872389 DOI: 10.1016/s0002-9394(14)71170-5]
- 28 Nielsen NV, Vinding T. The prevalence of cataract in insulin-dependent and non-insulin-dependent diabetes mellitus. *Acta Ophthalmol (Copenh)* 1984; **62**: 595-602 [PMID: 6385608 DOI: 10.1111/j.1755-3768.1984.tb03972.x]
- 29 Javadi MA, Zarei-Ghanavati S. Cataracts in diabetic patients: a review article. *J Ophthalmic Vis Res* 2008; **3**: 52-65 [PMID: 23479523]
- 30 Sonmez B, Bozkurt B, Atmaca A, Irkeç M, Orhan M, Aslan U. Effect of glycemic control on refractive changes in diabetic patients with hyperglycemia. *Cornea* 2005; **24**: 531-537 [PMID: 15968156 DOI: 10.1097/01.icc.0000151545.00489.12]
- 31 Yoon KC, Im SK, Seo MS. Changes of tear film and ocular surface in diabetes mellitus. *Korean J Ophthalmol* 2004; **18**: 168-174 [PMID: 15635831 DOI: 10.3341/kjo.2004.18.2.168]
- 32 Kim CJ, Choi SK. Analysis of aqueous humor calcium and phosphate from cataract eyes with and without diabetes mellitus. *Korean J Ophthalmol* 2007; **21**: 90-94 [PMID: 17592239 DOI: 10.3341/kjo.2007.21.2.90]
- 33 Nishi O, Nishi K, Osakabe Y. Effect of intraocular lenses on preventing posterior capsule opacification: design versus material. *J Cataract Refract Surg* 2004; **30**: 2170-2176 [PMID: 15474832 DOI: 10.1016/j.jcrs.2004.05.022]
- 34 Hayashi Y, Kato S, Fukushima H, Numaga J, Kaiya T, Tamaki Y, Oshika T. Relationship between anterior capsule contraction and posterior capsule opacification after cataract surgery in patients with diabetes mellitus. *J Cataract Refract Surg* 2004; **30**: 1517-1520 [PMID: 15210231 DOI: 10.1016/j.jcrs.2003.11.045]
- 35 El-Mollayess GM, Saadeh JS, Salti HI. Exogenous endophthalmitis in diabetic patients: a systemic review. *ISRN Ophthalmol* 2012; **2012**: 456209 [PMID: 24555128 DOI: 10.5402/2012/456209]
- 36 Tham YC, Li X, Wong TY, Quigley HA, Aung T, Cheng CY. Global prevalence of glaucoma and projections of glaucoma burden through 2040: a systematic review and meta-analysis. *Ophthalmology* 2014; **121**: 2081-2090 [PMID: 24974815 DOI: 10.1016/j.ophtha.2014.05.013]
- 37 Zhao D, Cho J, Kim MH, Friedman DS, Guallar E. Diabetes, fasting glucose, and the risk of glaucoma: a meta-analysis. *Ophthalmology* 2015; **122**: 72-78 [PMID: 25283061 DOI: 10.1016/j.ophtha.2014.07.051]
- 38 Goldacre MJ, Wotton CJ, Keenan TD. Risk of selected eye diseases in people admitted to hospital for hypertension or diabetes mellitus: record linkage studies. *Br J Ophthalmol* 2012; **96**: 872-876 [PMID: 22493039 DOI: 10.1136/bjophthalmol-2012-301519]
- 39 Toda N, Nakanishi-Toda M. Nitric oxide, ocular blood flow, glaucoma, and diabetic retinopathy. *Prog Retin Eye Res* 2007; **26**: 205-238 [PMID: 17337232 DOI: 10.1016/j.preteyeres.2007.01.004]
- 40 Zheng L, Kern TS. Role of nitric oxide, superoxide, peroxynitrite and PARP in diabetic retinopathy. *Front Biosci (Landmark Ed)* 2009; **14**: 3974-3987 [PMID: 19273327 DOI: 10.2741/3505]
- 41 Cavet ME, Vittitow JL, Impagnatiello F, Ongini E, Bastia E. Nitric oxide (NO): an emerging target for the treatment of glaucoma. *Invest Ophthalmol Vis Sci* 2014; **55**: 5005-5015 [PMID: 25125670 DOI: 10.1167/iovs.14-14515]
- 42 Husain S, Abdul Y, Singh S, Ahmad A, Husain M. Regulation of nitric oxide production by δ -opioid receptors during glaucomatous injury. *PLoS One* 2014; **9**: e110397 [PMID: 25329670 DOI: 10.1371/journal.pone.0110397]
- 43 Pacher P, Beckman JS, Liaudet L. Nitric oxide and peroxynitrite in health and disease. *Physiol Rev* 2007; **87**: 315-424 [PMID: 17237348 DOI: 10.1152/physrev.00029.2006]
- 44 Alexander JP, Acott TS. Involvement of protein kinase C in TNF α regulation of trabecular matrix metalloproteinases and TIMPs. *Invest Ophthalmol Vis Sci* 2001; **42**: 2831-2838 [PMID: 11687525]
- 45 Wong VH, Bui BV, Vingrys AJ. Clinical and experimental links between diabetes and glaucoma. *Clin Exp Optom* 2011; **94**: 4-23 [PMID: 21091536 DOI: 10.1111/j.1444-0938.2010.00546.x]
- 46 Rudzinski M, Wong TP, Saragovi HU. Changes in retinal expression of neurotrophins and neurotrophin receptors induced by ocular hypertension. *J Neurobiol* 2004; **58**: 341-354 [PMID: 14750147 DOI: 10.1002/neu.10293]
- 47 Lin HC, Stein JD, Nan B, Childers D, Newman-Casey PA, Thompson DA, Richards JE. Association of Geroprotective Effects of Metformin and Risk of Open-Angle Glaucoma in Persons With Diabetes Mellitus. *JAMA Ophthalmol* 2015; **133**: 915-923 [PMID: 26022641 DOI: 10.1001/jamaophthalmol.2015.1440]
- 48 Tsai JC, Feuer WJ, Parrish RK 2nd, Grajewski AL. 5-Fluorouracil filtering surgery and neovascular glaucoma. Long-term follow-up of the original pilot study. *Ophthalmology* 1995; **102**: 887-92; discussion 892 [PMID: 7777295 DOI: 10.1016/s0161-6420(95)30938-4]
- 49 Mermoud A, Salmon JF, Alexander P, Straker C, Murray AD, Molteno tube implantation for neovascular glaucoma. Long-term results and factors influencing the outcome. *Ophthalmology* 1993; **100**: 897-902 [PMID: 8510903 DOI: 10.1016/S0161-6420(93)31557-5]
- 50 Sidoti PA, Dunphy TR, Baerveldt G, LaBree L, Minckler DS, Lee PP, Heuer DK. Experience with the Baerveldt glaucoma implant in treating neovascular glaucoma. *Ophthalmology* 1995; **102**: 1107-1118 [PMID: 9121760 DOI: 10.1016/s0161-6420(95)30904-9]
- 51 Corzo-León DE, Chora-Hernández LD, Rodríguez-Zulueta AP, Walsh TJ. Diabetes mellitus as the major risk factor for mucormycosis in Mexico: Epidemiology, diagnosis, and outcomes of reported cases. *Med Mycol* 2018; **56**: 29-43 [PMID: 28431008 DOI: 10.1093/mmy/myx017]

- 52 **Bhansali A**, Bhadada S, Sharma A, Suresh V, Gupta A, Singh P, Chakarbarti A, Dash RJ. Presentation and outcome of rhino-orbital-cerebral mucormycosis in patients with diabetes. *Postgrad Med J* 2004; **80**: 670-674 [PMID: [15537854](#) DOI: [10.1136/pgmj.2003.016030](#)]
- 53 **Bavikar P**, Mehta V. Rhino-Orbital-Cerebral Mucormycosis: A Fatal Complication of Uncontrolled Diabetes Mellitus. *Cureus* 2017; **9**: e1841 [PMID: [29348987](#) DOI: [10.7759/cureus.1841](#)]
- 54 **Snaith J**, Burns K, Kok J, Chen S, Cheung NW. A case of rhino-orbital mucormycosis in diabetes with haematogenous cerebral spread. *Med Mycol Case Rep* 2016; **13**: 22-24 [PMID: [27766196](#) DOI: [10.1016/j.mmcr.2016.10.002](#)]
- 55 **Li JO**, Liu H, Ting DSJ, Jeon S, Chan RVP, Kim JE, Sim DA, Thomas PBM, Lin H, Chen Y, Sakamoto T, Loewenstein A, Lam DSC, Pasquale LR, Wong TY, Lam LA, Ting DSW. Digital technology, tele-medicine and artificial intelligence in ophthalmology: A global perspective. *Prog Retin Eye Res* 2021; **82**: 100900 [PMID: [32898686](#) DOI: [10.1016/j.preteyeres.2020.100900](#)]
- 56 **Afshar AR**, Oldenburg CE, Stewart JM. A Novel Hybrid Fixed and Mobile Ultra-Widefield Imaging Program for Diabetic Teleretinopathy Screening. *Ophthalmol Retina* 2019; **3**: 576-579 [PMID: [31076334](#) DOI: [10.1016/j.oret.2019.03.007](#)]
- 57 **Rajalakshmi R**, Prathiba V, Arulmalar S, Usha M. Review of retinal cameras for global coverage of diabetic retinopathy screening. *Eye (Lond)* 2021; **35**: 162-172 [PMID: [33168977](#) DOI: [10.1038/s41433-020-01262-7](#)]
- 58 **Karakaya M**, Hacisoftaoglu RE. Comparison of smartphone-based retinal imaging systems for diabetic retinopathy detection using deep learning. *BMC Bioinformatics* 2020; **21**: 259 [PMID: [32631221](#) DOI: [10.1186/s12859-020-03587-2](#)]
- 59 **Kaur R**, Singh H, Samra S, Kumar N, Parachuri N, Sharma R, Bandello F, Loewenstein A, Bilong Y, Hafeez Faridi M, Sharma A. MII RetCam assisted smartphone-based fundus imaging (MSFI)-A boon for paediatric retinal imaging. *Eye (Lond)* 2020; **34**: 1307-1309 [PMID: [32107464](#) DOI: [10.1038/s41433-020-0822-3](#)]
- 60 **Natarajan S**, Jain A, Krishnan R, Rogye A, Sivaprasad S. Diagnostic Accuracy of Community-Based Diabetic Retinopathy Screening With an Offline Artificial Intelligence System on a Smartphone. *JAMA Ophthalmol* 2019; **137**: 1182-1188 [PMID: [31393538](#) DOI: [10.1001/jamaophthalmol.2019.2923](#)]
- 61 **Schmidt-Erfurth U**, Sadeghipour A, Gerendas BS, Waldstein SM, Bogunović H. Artificial intelligence in retina. *Prog Retin Eye Res* 2018; **67**: 1-29 [PMID: [30076935](#) DOI: [10.1016/j.preteyeres.2018.07.004](#)]
- 62 **Abramoff MD**, Lavin PT, Birch M, Shah N, Folk JC. Pivotal trial of an autonomous AI-based diagnostic system for detection of diabetic retinopathy in primary care offices. *NPJ Digit Med* 2018; **1**: 39 [PMID: [31304320](#) DOI: [10.1038/s41746-018-0040-6](#)]
- 63 **Ramesh PV**, Ramesh SV, Subramanian T, Ray P, Devadas AK, Ansar SM. Customised artificial intelligence toolbox for detecting diabetic retinopathy with confocal truecolor fundus images using object detection methods. *TNOA J Ophthalmic Sci Res* 2023; **61**: 57-66 [DOI: [10.4103/tjosr.tjosr_83_22](#)]
- 64 **Keenan TDL**, Goldstein M, Goldenberg D, Zur D, Shulman S, Loewenstein A. Prospective, Longitudinal Pilot Study: Daily Self-Imaging with Patient-Operated Home OCT in Neovascular Age-Related Macular Degeneration. *Ophthalmol Sci* 2021; **1**: 100034 [PMID: [36249303](#) DOI: [10.1016/j.xops.2021.100034](#)]
- 65 **Maloca P**, Hasler PW, Barthelmes D, Arnold P, Matthias M, Scholl HPN, Gerding H, Garweg J, Heeren T, Balaskas K, de Carvalho JER, Egan C, Tufail A, Zweifel SA. Safety and Feasibility of a Novel Sparse Optical Coherence Tomography Device for Patient-Delivered Retina Home Monitoring. *Transl Vis Sci Technol* 2018; **7**: 8 [PMID: [30050725](#) DOI: [10.1167/tvst.7.4.8](#)]
- 66 **White NH**, Sun W, Cleary PA, Tamborlane WV, Danis RP, Hainsworth DP, Davis MD; DCCT-EDIC Research Group. Effect of prior intensive therapy in type 1 diabetes on 10-year progression of retinopathy in the DCCT/EDIC: comparison of adults and adolescents. *Diabetes* 2010; **59**: 1244-1253 [PMID: [20150283](#) DOI: [10.2337/db09-1216](#)]
- 67 **Ford JA**, Lois N, Royle P, Clar C, Shyangdan D, Waugh N. Current treatments in diabetic macular oedema: systematic review and meta-analysis. *BMJ Open* 2013; **3** [PMID: [23457327](#) DOI: [10.1136/bmjopen-2012-002269](#)]



Published by **Baishideng Publishing Group Inc**
7041 Koll Center Parkway, Suite 160, Pleasanton, CA 94566, USA

Telephone: +1-925-3991568

E-mail: bpgoffice@wjgnet.com

Help Desk: <https://www.f6publishing.com/helpdesk>

<https://www.wjgnet.com>

