World Journal of Clinical Cases

World J Clin Cases 2023 February 6; 11(4): 719-978





Contents

Thrice Monthly Volume 11 Number 4 February 6, 2023

MINIREVIEWS

719 Development and refinement of diagnostic and therapeutic strategies for managing patients with cardiogenic stroke: An arduous journey

Fan ZX, Liu RX, Liu GZ

725 Portal vein aneurysm-etiology, multimodal imaging and current management

Kurtcehajic A, Zerem E, Alibegovic E, Kunosic S, Hujdurovic A, Fejzic JA

ORIGINAL ARTICLE

Clinical and Translational Research

738 CD93 serves as a potential biomarker of gastric cancer and correlates with the tumor microenvironment Li Z, Zhang XJ, Sun CY, Fei H, Li ZF, Zhao DB

Retrospective Study

756 Chest computed tomography findings of the Omicron variants of SARS-CoV-2 with different cycle threshold values

Ying WF, Chen Q, Jiang ZK, Hao DG, Zhang Y, Han Q

Major depressive disorders in patients with inflammatory bowel disease and rheumatoid arthritis 764

Haider MB, Basida B, Kaur J

780 Selective laser trabeculoplasty as adjunctive treatment for open-angle glaucoma vs following incisional glaucoma surgery in Chinese eyes

Zhu J, Guo J

788 Efficacy of transvaginal ultrasound-guided local injections of absolute ethanol for ectopic pregnancies with intrauterine implantation sites

Kakinuma T, Kakinuma K, Matsuda Y, Yanagida K, Ohwada M, Kaijima H

Clinical Trials Study

797 Efficacy of incremental loads of cow's milk as a treatment for lactose malabsorption in Japan

Hasegawa M, Okada K, Nagata S, Sugihara S

Observational Study

Transdiagnostic considerations of mental health for the post-COVID era: Lessons from the first surge of 809 the pandemic

Goldstein Ferber S, Shoval G, Rossi R, Trezza V, Di Lorenzo G, Zalsman G, Weller A, Mann JJ

821 Effect of patient COVID-19 vaccine hesitancy on hospital care team perceptions

Caspi I, Freund O, Pines O, Elkana O, Ablin JN, Bornstein G



Contents

Thrice Monthly Volume 11 Number 4 February 6, 2023

Randomized Clinical Trial

830 Improvement of inflammatory response and gastrointestinal function in perioperative of cholelithiasis by Modified Xiao-Cheng-Qi decoction

Sun BF, Zhang F, Chen QP, Wei Q, Zhu WT, Ji HB, Zhang XY

CASE REPORT

- 844 Metagenomic next-generation sequencing for pleural effusions induced by viral pleurisy: A case report Liu XP, Mao CX, Wang GS, Zhang MZ
- 852 Clostridium perfringens gas gangrene caused by closed abdominal injury: A case report and review of the literature

Li HY, Wang ZX, Wang JC, Zhang XD

- 859 Is lymphatic invasion of microrectal neuroendocrine tumors an incidental event?: A case report Ran JX, Xu LB, Chen WW, Yang HY, Weng Y, Peng YM
- 866 Pneumocystis jirovecii diagnosed by next-generation sequencing of bronchoscopic alveolar lavage fluid: A case report and review of literature

Cheng QW, Shen HL, Dong ZH, Zhang QQ, Wang YF, Yan J, Wang YS, Zhang NG

- 874 Identification of 1q21.1 microduplication in a family: A case report Huang TT, Xu HF, Wang SY, Lin WX, Tung YH, Khan KU, Zhang HH, Guo H, Zheng G, Zhang G
- 883 Double pigtail catheter reduction for seriously displaced intravenous infusion port catheter: A case report Liu Y, Du DM
- 888 Thyroid storm in a pregnant woman with COVID-19 infection: A case report and review of literatures Kim HE, Yang J, Park JE, Baek JC, Jo HC
- 896 Computed tomography diagnosed left ovarian venous thrombophlebitis after vaginal delivery: A case report

Wang JJ, Hui CC, Ji YD, Xu W

903 Preoperative 3D reconstruction and fluorescent indocyanine green for laparoscopic duodenum preserving pancreatic head resection: A case report

Li XL, Gong LS

909 Unusual presentation of systemic lupus erythematosus as hemophagocytic lymphohistiocytosis in a female patient: A case report

Peng LY, Liu JB, Zuo HJ, Shen GF

918 Polyarteritis nodosa presenting as leg pain with resolution of positron emission tomography-images: A case report

Kang JH, Kim J

922 Easily misdiagnosed complex Klippel-Trenaunay syndrome: A case report Li LL, Xie R, Li FQ, Huang C, Tuo BG, Wu HC

П

World Journal of Clinical Cases

Contents

Thrice Monthly Volume 11 Number 4 February 6, 2023

- 931 Benign lymphoepithelial cyst of parotid gland without human immunodeficiency virus infection: A case
 - Liao Y, Li YJ, Hu XW, Wen R, Wang P
- 938 Epithelioid trophoblastic tumor of the lower uterine segment and cervical canal: A case report Yuan LQ, Hao T, Pan GY, Guo H, Li DP, Liu NF
- Treatment of portosystemic shunt-borne hepatic encephalopathy in a 97-year-old woman using balloon-945 occluded retrograde transvenous obliteration: A case report
 - Nishi A, Kenzaka T, Sogi M, Nakaminato S, Suzuki T
- 952 Development of Henoch-Schoenlein purpura in a child with idiopathic hypereosinophilia syndrome with multiple thrombotic onset: A case report
 - Xu YY, Huang XB, Wang YG, Zheng LY, Li M, Dai Y, Zhao S
- 962 Three cases of jejunal tumors detected by standard upper gastrointestinal endoscopy: A case series Lee J, Kim S, Kim D, Lee S, Ryu K
- 972 Omental infarction diagnosed by computed tomography, missed with ultrasonography: A case report Hwang JK, Cho YJ, Kang BS, Min KW, Cho YS, Kim YJ, Lee KS

Contents

Thrice Monthly Volume 11 Number 4 February 6, 2023

ABOUT COVER

Editorial Board Member of World Journal of Clinical Cases, Sahand Samieirad, DDS, MS, MSc, Associate Professor, Oral and Maxillofacial Surgery Department, Mashhad Dental School, Mashhad University of Medical Sciences, Mashhad 9178613111, Iran. samieerads@mums.ac.ir

AIMS AND SCOPE

The primary aim of World Journal of Clinical Cases (WJCC, World J Clin Cases) is to provide scholars and readers from various fields of clinical medicine with a platform to publish high-quality clinical research articles and communicate their research findings online.

WJCC mainly publishes articles reporting research results and findings obtained in the field of clinical medicine and covering a wide range of topics, including case control studies, retrospective cohort studies, retrospective studies, clinical trials studies, observational studies, prospective studies, randomized controlled trials, randomized clinical trials, systematic reviews, meta-analysis, and case reports.

INDEXING/ABSTRACTING

The WICC is now abstracted and indexed in Science Citation Index Expanded (SCIE, also known as SciSearch®), Journal Citation Reports/Science Edition, Current Contents®/Clinical Medicine, PubMed, PubMed Central, Scopus, Reference Citation Analysis, China National Knowledge Infrastructure, China Science and Technology Journal Database, and Superstar Journals Database. The 2022 Edition of Journal Citation Reports® cites the 2021 impact factor (IF) for WJCC as 1.534; IF without journal self cites: 1.491; 5-year IF: 1.599; Journal Citation Indicator: 0.28; Ranking: 135 among 172 journals in medicine, general and internal; and Quartile category: Q4. The WJCC's CiteScore for 2021 is 1.2 and Scopus CiteScore rank 2021: General Medicine is 443/826.

RESPONSIBLE EDITORS FOR THIS ISSUE

Production Editor: Si Zhao; Production Department Director: Xu Guo; Editorial Office Director: Jin-Lei Wang.

NAME OF JOURNAL

World Journal of Clinical Cases

ISSN 2307-8960 (online)

LAUNCH DATE

April 16, 2013

FREQUENCY

Thrice Monthly

EDITORS-IN-CHIEF

Bao-Gan Peng, Jerzy Tadeusz Chudek, George Kontogeorgos, Maurizio Serati, Ja Hveon Ku

EDITORIAL BOARD MEMBERS

https://www.wjgnet.com/2307-8960/editorialboard.htm

PUBLICATION DATE

February 6, 2023

COPYRIGHT

© 2023 Baishideng Publishing Group Inc

INSTRUCTIONS TO AUTHORS

https://www.wjgnet.com/bpg/gerinfo/204

GUIDELINES FOR ETHICS DOCUMENTS

https://www.wignet.com/bpg/GerInfo/287

GUIDELINES FOR NON-NATIVE SPEAKERS OF ENGLISH

https://www.wjgnet.com/bpg/gerinfo/240

PUBLICATION ETHICS

https://www.wjgnet.com/bpg/GerInfo/288

PUBLICATION MISCONDUCT

https://www.wignet.com/bpg/gerinfo/208

ARTICLE PROCESSING CHARGE

https://www.wignet.com/bpg/gerinfo/242

STEPS FOR SUBMITTING MANUSCRIPTS

https://www.wjgnet.com/bpg/GerInfo/239

ONLINE SUBMISSION

https://www.f6publishing.com

© 2023 Baishideng Publishing Group Inc. All rights reserved. 7041 Koll Center Parkway, Suite 160, Pleasanton, CA 94566, USA E-mail: bpgoffice@wjgnet.com https://www.wjgnet.com

ΙX



WJCC https://www.wjgnet.com



Submit a Manuscript: https://www.f6publishing.com

World J Clin Cases 2023 February 6; 11(4): 972-978

DOI: 10.12998/wjcc.v11.i4.972

ISSN 2307-8960 (online)

CASE REPORT

Omental infarction diagnosed by computed tomography, missed with ultrasonography: A case report

Jae Kyoon Hwang, Yu Jeong Cho, Bo Seung Kang, Kyueng-Whan Min, Young Seo Cho, Yong Joo Kim, Kyung Suk Lee

Specialty type: Medicine, research and experimental

Provenance and peer review:

Unsolicited article; Externally peer reviewed.

Peer-review model: Single blind

Peer-review report's scientific quality classification

Grade A (Excellent): 0 Grade B (Very good): B, B, B Grade C (Good): C, C, C, C Grade D (Fair): 0 Grade E (Poor): 0

P-Reviewer: Gao C, China; Yang L, China; Yao J, China; Fan L, China

Received: December 7, 2022 Peer-review started: December 7,

First decision: December 19, 2022 Revised: December 28, 2022 Accepted: January 12, 2023 Article in press: January 12, 2023

Published online: February 6, 2023

Jae Kyoon Hwang, Kyung Suk Lee, Department of Pediatrics, Hanyang University Guri Hospital, Hanyang University College of Medicine, Guri-si 11923, Gyeonggi-do, South Korea

Yu Jeong Cho, Department of Surgery, Hanyang University Guri Hospital, Hanyang University College of Medicine, Guri-si 11923, Gyeonggi-do, South Korea

Bo Seung Kang, Department of Emergency Medicine, Hanyang University Guri Hospital, Hanyang University College of Medicine, Guri-si 11923, Gyeonggi-do, South Korea

Kyueng-Whan Min, Department of Pathology, Hanyang University Guri Hospital, Hanyang University College of Medicine, Guri-si 11923, Gyeonggi-do, South Korea

Young Seo Cho, Department of Radiology, Hanyang University Guri Hospital, Hanyang University College of Medicine, Guri-si 11923, Gyeonggi-do, South Korea

Yong Joo Kim, Department of Pediatrics, Hanyang University Hospital, Hanyang University College of Medicine, Seoul 04763, South Korea

Corresponding author: Kyung Suk Lee, MD, PhD, Associate Professor, Department of Pediatrics, Hanyang University Guri Hospital, Hanyang University College of Medicine, 153 Gyeongchun-ro, Guri-si 11923, Gyeonggi-do, South Korea. lksallergy@gmail.com

Abstract

BACKGROUND

Omental infarction (OI) is a surgical abdominal disease that is not common in adults and is very rare in children. Similar to various acute abdominal pain diseases including appendicitis, diagnosis was previously achieved by diagnostic laparotomy but more recently, ultrasonography or computed tomography (CT) examination has been used.

CASE SUMMARY

A 6-year-old healthy boy with no specific medical history visited the emergency room with right lower abdominal pain. He underwent abdominal ultrasonography by a radiologist to rule out acute appendicitis. He was discharged with no significant sonographic finding and symptom relief. However, the symptoms persisted for 2 more days and an outpatient visit was made. An outpatient abdominal CT was used to make a diagnosis of OI. After laparoscopic operation, his symptoms resolved.

CONCLUSION

In children's acute abdominal pain, imaging studies should be performed for appendicitis and OI.

Key Words: Omental infarction; Children; Ultrasonography; Computed tomography; Case report

©The Author(s) 2023. Published by Baishideng Publishing Group Inc. All rights reserved.

Core Tip: We report the case of a 6-year-old boy with omental infarction (OI) diagnosed by computed tomography (CT) and missed by ultrasonography. The patient who complained of right abdominal pain underwent a laboratory test and ultrasound examination in the emergency room. However, there were no specific findings, so he was discharged. However, the abdominal pain persisted, so a CT scan was performed at the outpatient clinic. Then, OI was diagnosed, and he underwent laparoscopic operation and was discharged after hospitalization. Even if there are no specific findings by ultrasonography, CT examination should be carefully considered.

Citation: Hwang JK, Cho YJ, Kang BS, Min KW, Cho YS, Kim YJ, Lee KS. Omental infarction diagnosed by computed tomography, missed with ultrasonography: A case report. World J Clin Cases 2023; 11(4): 972-978

URL: https://www.wjgnet.com/2307-8960/full/v11/i4/972.htm

DOI: https://dx.doi.org/10.12998/wjcc.v11.i4.972

INTRODUCTION

Omental infarction (OI) is a rare disease of acute abdominal pain in children[1]. Abdominal pain is a common cause of emergency department visits and appendicitis is the most common cause of abdomen surgery in children[2]. OI was reported in about 0.1% to 0.5% of children undergoing surgery for appendicitis[3]. Therefore, it is common for many doctors to initially suspect OI as appendicitis or other diseases, and many cases have been diagnosed intraoperatively[2]. Currently, because of advances in imaging technologies, the number of cases diagnosed by abdominal ultrasound and computed tomography (CT), rather than surgery, is increasing [3-5]. Although abdominal ultrasound and CT have high accuracy, CT has higher sensitivity for OI diagnosis[6].

This case was suspected of appendicitis in the emergency department, and an ultrasound examination was performed, but no singularity was found. The patient was discharged but diagnosed by an outpatient CT scan two days later.

CASE PRESENTATION

Chief complaints

A 6-year-old healthy boy with no specific medical history visited the emergency room with right lower abdominal pain that started two days before the visit.

History of present illness

The day before the visit, he received a prescription from the local clinic, but there was no improvement, so he went to the emergency room.

History of past illness

A history of abdominal pain was not presented.

Personal and family history

No family history of abdominal disease.

Physical examination

The patient's height and weight were 115 cm and 29 kg, respectively. His vital signs in the emergency room were as follows: Body temperature, 37 °C; heart rate, 110 beats/min; and respiratory rate, 22 breaths/min. Tenderness of the right lower quadrant (RLQ) was observed, but rebound tenderness, muscle guarding, and rigid abdomen were not observed.

Laboratory examinations

Not performed, because radiological findings were not significantly abnormal and the patient's symptoms were relieved.

Imaging examinations

Abdominal X-ray examination was performed, and gaseous distension was observed (Figure 1A and B). Abdominal ultrasound was performed after being referred to a radiologist to rule out acute appendicitis. Ultrasonography showed the appendix had collapsed and tenderness was not present. In addition, there was no significant wall thickening or tenderness in the scanned bowel loop, and no abnormal fluid collection or enlarged lymph node was seen in the abdominal cavity. There were no abnormal findings on ultrasonography.

Initial diagnosis

Gastrointestinal disease; abdominal pain, right lower quadrant.

Initial treatment

The symptoms improved spontaneously and the patient was discharged.

Clinical course

The patient visited the pediatric outpatient department two days later due to aggravated abdominal pain. At the visit, he had a limp, severe pain around the periumbilical area, no fever, and no symptoms such as nausea, vomiting, or anorexia. On physical examination, tenderness of the RLQ remained. A glycerin enema was performed under the suspicion of fecal impaction on initial X-ray, but there were no feces and no palpable stool by digital rectal examination. An additional physical examination showed rebound tenderness and a laboratory exam was performed. Inflammatory findings were as follows: white blood cell (WBC) 13200/mm³, absolute neutrophil count (ANC) 9540/mm³, erythrocyte sedimentation rate 40 mm/hr, and C-reactive protein (CRP) 1.2 mg/dL, but no electrolyte imbalance was observed. The calculated pediatric appendicitis score was 7, which was likely appendicitis, and contrast enhanced abdomen CT scan was examined. The appendix was collapsed, and no evidence of acute appendicitis was found. Abdominal CT scan showed approximately $4\ \mathrm{cm}$ of fat lobule below the umbilical ligament of the liver left lobe. A hyperdense halo and surrounding fat stranding were detected in the periphery of the fat lobule. The vessel of the upper portion inside the fat lobule showed a whirling sign. These abdominal CT findings were consistent with OI, and surgery was performed on the same day in consultation with the pediatric surgeon.

FINAL DIAGNOSIS

The final diagnosis was OI.

TREATMENT

The patient underwent laparoscopic surgery (Figure 2) and OI was confirmed by histological examination (Figure 3).

OUTCOME AND FOLLOW-UP

After laparoscopic surgery, the patient's pain improved and he was discharged at POD 5 without any complications.

DISCUSSION

An OI usually affects only one part of the omentum and is commonly seen on the right side[7]. Therefore, it is often necessary to differentiate OI from appendicitis because the side of the abdominal pain is similar[2]. The cause of OI was unclear. Explanations might include abnormal arterial supply to the omentum, torsion around the omental pedicle, or venous torsion usually involving the right epiploic vessels[1,8]. There are several risk factors for OI such as obesity, trauma, coughing, and overeating and such factors can cause thrombosis or infarction[8]. The patient reported that he had recently gained weight rapidly and was obese with a Body Mass Index of 21.9 kg/m² (99.5 percentile).

974

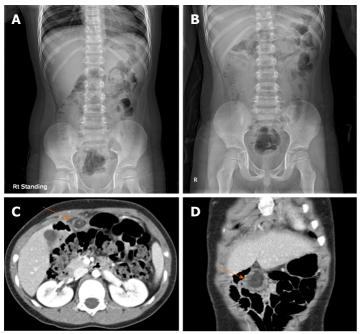

DOI: 10.12998/wjcc.v11.i4.972 **Copyright** ©The Author(s) 2023.

Figure 1 Radiologic study. A and B: Simple abdomen; C and D: Computed tomography. On erect (A) and supine (B) plain radiography, feces and gas are found inside the large bowel, and no other specific findings are shown. Axial (C) and coronal (D) scan of abdominal computed tomography show a fat lobule below the umbilical ligament of the liver left lobe. A hyperdense halo and surrounding fat stranding are in the periphery of the fat lobule (arrow). The vessel of the upper portion inside the fat lobule shows a whirling sign.

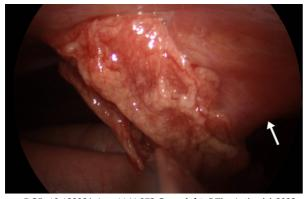

DOI: 10.12998/wjcc.v11.i4.972 **Copyright** ©The Author(s) 2023.

Figure 2 Intraoperative photography demonstrating an infarcted omentum adherent to the anterior abdominal wall. The white arrow shows the falciform ligament.

OI occurs in approximately 0.1% to 0.5% of children evaluated for acute appendicitis[3]. The male to female ratio is usually 2:1[9]. OI was reported in 15% of children and 85% of adults, so it is very rare in children and very difficult to diagnose at first examination[10]. Abdominal pain is common in children and most are non-surgical diseases such as constipation and enteritis. Appendicitis is the most common pediatric surgical abdominal disease in children, and it accounts for 20%-30% of children's colic[11,12]. Other surgical abdominal diseases of children are intussusception, Meckel's diverticulum, and so on. Intussusception mainly occurs from 6 mo to 2 years old, and Meckel's diverticulum represents an intestinal obstruction and/or painless gastrointestinal hemorrhage[11,13]. In our patient, considering his age and symptoms, the likelihood of intussusception and Meckel's diverticulum was low, and appendicitis was evaluated. When the patient visited the emergency room, small bowel and appendix ultrasonography were performed by an expert radiologist. The patient, who had no significant abnormal findings by ultrasonography, was discharged.

When he came to the outpatient clinic two days later, an enema was administered first because constipation was suspected by simple abdomen X-ray examination. Because there were no abnormal findings by enema and rectal examination, it was necessary to differentiate other abdominal diseases. Therefore, we performed a laboratory study. Then, we calculated the pediatric appendicitis score as 7

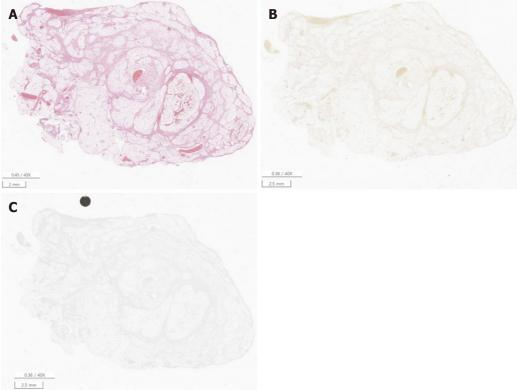

DOI: 10.12998/wjcc.v11.i4.972 Copyright ©The Author(s) 2023.

Figure 3 Representative microscopic features. A: Omentum is consistent with a hemorrhagic infarction [Hematoxylin & Eosin staining (HE), original magnification × 40]; B: Microorganisms were not identified by Gram staining (HE, original magnification × 40); C: The Ki-67 proliferative index was 5% (HE, original magnification × 40).

points (likely appendicitis), so it was necessary to differentiate other abdominal diseases by CT[14,15]. Previous studies revealed that leukocytosis and fever are minor symptoms of OI[6]. A previous study compared OI and acute appendicitis in children and suggested that OI should be considered in patients with lower right abdominal pain with a neutrophil fraction < 77% [16]. The results showed that WBCs $(11928 \pm 1042 \text{ and } 16207 \pm 857; P \text{ value } 0.024)$, neutrophils $(8080 \pm 832 \text{ and } 14057 \pm 781; P \text{ value } 0.001)$, and CRP (3.349 \pm 1.155 and 9.082 \pm 1.659 mg/dL; P value 0.008) were significantly different between OI and acute appendicitis[16]. These findings were consistent with our case. Our patient had leukocytosis (WBC > 10000) and neutrophilia (ANC > 7500). In children and adolescents, ultrasonography is preferred over CT because of the risk of exposure to radiation[3]. On ultrasonography, OI shows increased echogenicity of noncompressible omental fat in a painful area [17,18]. In children, OI is difficult to diagnose via ultrasound when communication or symptoms are unclear. In this case, the patient was considered to have a negative ultrasound finding because the symptom was unclear and the presentation of abdominal pain was not localized. Clinically, OI is difficult to distinguish from acute appendicitis and often misdiagnosed as acute appendicitis, leading to surgery [19]. Although abdominal ultrasonography is a safe diagnostic method, CT is the gold standard for the diagnosis of OI due to its high specificity and sensitivity [3,20]. Therefore, CT may be considered if acute appendicitis is not clearly ruled out or if abdominal pain persists even after acute appendicitis is excluded. The CT findings of acute appendicitis, which is the most common cause requiring surgery for RLQ pain, include a distended appendix with a diameter of more than 6 mm, wall thickening of more than 3 mm, and secondary inflammatory periappendiceal chances. The sensitivity and specificity of CT for the diagnosis of acute appendicitis are within the range of 94%-98% [21]. However, because children are vulnerable to radiation, the same dose of radiation is more harmful to them than to adults. The abdominal CT scan was examined with a tube voltage of 100 kVp, and the dose length product was 166 mGycm, which was much lesser than the abdominal CT dose for adults. Nevertheless, additional efforts should be devoted to reducing the radiation dose as much as possible in the abdominal CT examination for children. Ultrasonography is more useful for follow-up to check whether OI has resolved after conservative treatment without radiation exposure[3].

As for OI treatment, it has not yet been precisely determined whether surgical or conservative treatment is better[6]. Some recommend conservative treatment because OI is a self-limiting disease that occurs over 10 to 15 days, whereas others insist on surgical treatment for quick recovery and prevention of a secondary abscess[22,23]. This patient complained of severe pain, and with the consent of his parents, the OI was treated with surgery.

CONCLUSION

In conclusion, if a case has right abdominal pain and no specific findings on ultrasonography, a CT examination should be carefully considered if symptoms do not improve by follow-up or other diseases are suspected. However, because there is a risk of radiation exposure, its implementation should be minimized.

FOOTNOTES

Author contributions: Lee KS, Hwang JK, Cho YJ, Kang BS, Min YH and Kim YJ planned and designed the study; Lee KS, Hwang JK, Cho YJ, Min YH and Cho YS wrote the main manuscript text and prepared the figures; Kang BS, Cho YS and Kim YJ supervised this manuscript; Lee KS, Hwang JK, Cho YJ, Kang BS, Min YH, Cho YS and Kim YJ revised the manuscript.

Informed consent statement: We obtained parental consent for this case report.

Conflict-of-interest statement: All authors declare no conflict of interests for this article.

CARE Checklist (2016) statement: The authors have read the CARE Checklist (2016), and the manuscript was prepared and revised according to the CARE Checklist (2016).

Open-Access: This article is an open-access article that was selected by an in-house editor and fully peer-reviewed by external reviewers. It is distributed in accordance with the Creative Commons Attribution NonCommercial (CC BY-NC 4.0) license, which permits others to distribute, remix, adapt, build upon this work non-commercially, and license their derivative works on different terms, provided the original work is properly cited and the use is noncommercial. See: https://creativecommons.org/Licenses/by-nc/4.0/

Country/Territory of origin: South Korea

ORCID number: Jae Kyoon Hwang 0000-0003-0312-567X; Yu Jeong Cho 0000-0001-6823-2746; Bo Seung Kang 0000-0002-0792-0198; Kyueng-Whan Min 0000-0002-4757-9211; Young Seo Cho 0000-0003-4034-7271; Yong Joo Kim 0000-0002-2654-5397; Kyung Suk Lee 0000-0002-6300-1348.

S-Editor: Wang LL L-Editor: A P-Editor: Wang LL

REFERENCES

- Arigliani M, Dolcemascolo V, Nocerino A, Pasqual E, Avellini C, Cogo P. A Rare Cause of Acute Abdomen: Omental Infarction. J Pediatr 2016; 176: 216-216.e1 [PMID: 27289499 DOI: 10.1016/j.jpeds.2016.05.034]
- Di Nardo G, Di Serafino M, Gaglione G, Mercogliano C, Masoni L, Villa MP, Parisi P, Ziparo C, Vassallo F, Evangelisti M, Vallone G, Esposito F. Omental Infarction: An Underrecognized Cause of Right-Sided Acute Abdominal Pain in Children. Pediatr Emerg Care 2021; 37: e1555-e1559 [PMID: 33170567 DOI: 10.1097/PEC.00000000000002114]
- 3 Kozlowski M, Piotrowska O, Giżewska-Kacprzak K. Omental Infarction in a Child-Conservative Management as an Effective and Safe Strategy in Diagnosis and Treatment. Int J Environ Res Public Health 2021; 18 [PMID: 34360347 DOI: 10.3390/ijerph18158057]
- 4 Tonerini M, Calcagni F, Lorenzi S, Scalise P, Grigolini A, Bemi P. Omental infarction and its mimics: imaging features of acute abdominal conditions presenting with fat stranding greater than the degree of bowel wall thickening. Emerg Radiol 2015; 22: 431-436 [PMID: 25725796 DOI: 10.1007/s10140-015-1302-0]
- McCusker R, Gent R, Goh DW. Diagnosis and management of omental infarction in children: Our 10 year experience with ultrasound. J Pediatr Surg 2018; 53: 1360-1364 [PMID: 29550035 DOI: 10.1016/j.jpedsurg.2018.02.047]
- Rimon A, Daneman A, Gerstle JT, Ratnapalan S. Omental infarction in children. J Pediatr 2009; 155: 427-431.e1 [PMID: 19540514 DOI: 10.1016/j.jpeds.2009.03.039]
- van Breda Vriesman AC, de Mol van Otterloo AJ, Puylaert JB. Epiploic appendagitis and omental infarction. Eur J Surg 2001; **167**: 723-727 [PMID: 11775722 DOI: 10.1080/11024150152707680]
- Bachar GN, Shafir G, Postnikov V, Belenky A, Benjaminov O. Sonographic diagnosis of right segmental omental infarction. J Clin Ultrasound 2005; 33: 76-79 [PMID: 15674838 DOI: 10.1002/jcu.20091]
- Coulier B. Segmental omental infarction in childhood: a typical case diagnosed by CT allowing successful conservative treatment. Pediatr Radiol 2006; 36: 141-143 [PMID: 16328324 DOI: 10.1007/s00247-005-0025-x]
- Esposito F, Ferrara D, Schillirò ML, Grillo A, Diplomatico M, Tomà P. "Tethered Fat Sign": The Sonographic Sign of Omental Infarction. Ultrasound Med Biol 2020; 46: 1105-1110 [PMID: 32035686 DOI: 10.1016/j.ultrasmedbio.2020.01.003]
- Nguyen PN, Petchers A, Choksi S, Edwards MJ. Common Conditions II: Acute Appendicitis, Intussusception, and Gastrointestinal Bleeding. Surg Clin North Am 2022; 102: 797-808 [PMID: 36209746 DOI: 10.1016/j.suc.2022.07.010]



- 12 Patterson KN, Deans KJ, Minneci PC. Shared decision-making in pediatric surgery: An overview of its application for the treatment of uncomplicated appendicitis. J Pediatr Surg 2022 [PMID: 36379750 DOI: 10.1016/j.jpedsurg.2022.10.009]
- Hansen CC, Søreide K. Systematic review of epidemiology, presentation, and management of Meckel's diverticulum in the 21st century. Medicine (Baltimore) 2018; 97: e12154 [PMID: 30170459 DOI: 10.1097/MD.0000000000012154]
- Goldman RD, Carter S, Stephens D, Antoon R, Mounstephen W, Langer JC. Prospective validation of the pediatric appendicitis score. J Pediatr 2008; 153: 278-282 [PMID: 18534219 DOI: 10.1016/j.jpeds.2008.01.033]
- Samuel M. Pediatric appendicitis score. *J Pediatr Surg* 2002; **37**: 877-881 [PMID: 12037754 DOI: 10.1053/jpsu.2002.32893]
- 16 Yang YL, Huang YH, Tiao MM, Tang KS, Huang FC, Lee SY. Comparison of clinical characteristics and neutrophil values in omental infarction and acute appendicitis in children. Pediatr Neonatol 2010; 51: 155-159 [PMID: 20675239 DOI: 10.1016/S1875-9572(10)60029-0]
- Grattan-Smith JD, Blews DE, Brand T. Omental infarction in pediatric patients: sonographic and CT findings. AJR Am J Roentgenol 2002; 178: 1537-1539 [PMID: 12034634 DOI: 10.2214/ajr.178.6.1781537]
- Schlesinger AE, Dorfman SR, Braverman RM. Sonographic appearance of omental infarction in children. Pediatr Radiol 1999; **29**: 598-601 [PMID: 10415186 DOI: 10.1007/s002470050657]
- Lim S, Hong HS, Kim YT, Lee HK, Lee MH. Computed Tomography and Ultrasound of Omental Infarction in Children: Differential Diagnoses of Right Lower Quadrant Pain. J Korean Soc Radiol 2013; 68: 431-437 [DOI: 10.3348/jksr.2013.68.5.431]
- Bianchi F, Leganés Villanueva C, Brun Lozano N, Goruppi I, Boronat Guerrero S. Epiploic Appendagitis and Omental Infarction as Rare Causes of Acute Abdominal Pain in Children. Pediatr Rep 2021; 13: 76-85 [PMID: 33562670 DOI: 10.3390/pediatric13010010]
- Moteki T, Horikoshi H. New CT criterion for acute appendicitis: maximum depth of intraluminal appendiceal fluid. AJR Am J Roentgenol 2007; 188: 1313-1319 [PMID: 17449776 DOI: 10.2214/AJR.06.1180]
- 22 Balthazar EJ, Lefkowitz RA. Left-sided omental infarction with associated omental abscess: CT diagnosis. J Comput Assist Tomogr 1993; 17: 379-381 [PMID: 8491897 DOI: 10.1097/00004728-199305000-00007]
- 23 Loh MH, Chui HC, Yap TL, Sundfor A, Tan CE. Omental infarction--a mimicker of acute appendicitis in children. J Pediatr Surg 2005; **40**: 1224-1226 [PMID: 16080922 DOI: 10.1016/j.jpedsurg.2005.05.002]



Published by Baishideng Publishing Group Inc

7041 Koll Center Parkway, Suite 160, Pleasanton, CA 94566, USA

Telephone: +1-925-3991568

E-mail: bpgoffice@wjgnet.com

Help Desk: https://www.f6publishing.com/helpdesk

https://www.wjgnet.com

