

World Journal of *Clinical Cases*

World J Clin Cases 2023 February 16; 11(5): 979-1223



Contents

Thrice Monthly Volume 11 Number 5 February 16, 2023

MINIREVIEWS

- 979 Non-clostridium difficile induced pseudomembranous colitis
Jagirdhar GSK, Surani S
- 989 Pleural effusion in critically ill patients and intensive care setting
Bediwy AS, Al-Biltagi M, Saeed NK, Bediwy HA, Elbeltagi R

ORIGINAL ARTICLE

Retrospective Study

- 1000 Investigation of litigation in trauma orthopaedic surgery
Salimi M, Heidari MB, Ravandi Z, Mosalamiaghili S, Mirghaderi P, Jafari Kafiabadi M, Biglari F, Salimi A, Sabaghzadeh Irani A, Khabiri SS
- 1009 Type 2 diabetes mellitus characteristics affect hepatocellular carcinoma development in chronic hepatitis B patients with cirrhosis
Li MY, Li TT, Li KJ, Zhou C
- 1019 Relationship between glycemic variability and cognitive function in lacune patients with type 2 diabetes
Meng QZ, Wang Y, Li B, Xi Z, Wang M, Xiu JQ, Yang XP
- 1031 COVID-19-related cardiomyopathy: Can dual-energy computed tomography be a diagnostic tool?
Aydin F, Kantarci M, Aydin S, Karavaş E, Ceyhan G, Ogul H, Şahin ÇE, Eren S

Observational Study

- 1040 Multiple regression analysis of risk factors related to radiation pneumonitis
Shi LL, Yang JH, Yao HF
- 1049 Right hemicolectomy combined with duodenum-jejunum Roux-en-Y anastomosis for hepatic colon carcinoma invading the duodenum: A single-center case series
Liu PG, Feng PF, Chen XF
- 1058 Analysis of the value and safety of thyroid-stimulating hormone in the clinical efficacy of patients with thyroid cancer
Liang JJ, Feng WJ, Li R, Xu RT, Liang YL

CASE REPORT

- 1068 Effect of liver transplantation with primary hyperoxaluria type 1: Five case reports and review of literature
Wang XY, Zeng ZG, Zhu ZJ, Wei L, Qu W, Liu Y, Tan YL, Wang J, Zhang HM, Shi W, Sun LY
- 1077 Diagnosis of an intermediate case of maple syrup urine disease: A case report
Lin YT, Cai YN, Ting TH, Liu L, Zeng CH, Su L, Peng MZ, Li XZ

- 1086** Angioimmunoblastic T-cell lymphoma induced hemophagocytic lymphohistiocytosis and disseminated intravascular coagulopathy: A case report
Jiang M, Wan JH, Tu Y, Shen Y, Kong FC, Zhang ZL
- 1094** Giant myxofibrosarcoma of the esophagus treated by endoscopic submucosal dissection: A case report
Wang XS, Zhao CG, Wang HM, Wang XY
- 1099** Novel gene mutation in maturity-onset diabetes of the young: A case report
Zhang N, Zhao H, Li C, Zhang FZ
- 1106** Orthodontic-surgical treatment for severe skeletal class II malocclusion with vertical maxillary excess and four premolars extraction: A case report
Zhou YW, Wang YY, He ZF, Lu MX, Li GF, Li H
- 1115** Envafolelimab combined with chemotherapy in the treatment of combined small cell lung cancer: A case report
Liu MH, Li YX, Liu Z
- 1122** Thyrotoxicosis in patients with a history of Graves' disease after SARS-CoV-2 vaccination (adenovirus vector vaccine): Two case reports
Yan BC, Luo RR
- 1129** Administration of modified Gegen Qinlian decoction for hemorrhagic chronic radiation proctitis: A case report and review of literature
Liu SY, Hu LL, Wang SJ, Liao ZL
- 1137** Surgical resection of a giant thymolipoma causing respiratory failure: A case report
Gong LH, Wang WX, Zhou Y, Yang DS, Zhang BH, Wu J
- 1144** Successful treatment of granulomatosis with polyangiitis using tocilizumab combined with glucocorticoids: A case report
Tang PF, Xu LC, Hong WT, Shi HY
- 1152** Langerhans cell histiocytosis misdiagnosed as thyroid malignancy: A case report
Shi JJ, Peng Y, Zhang Y, Zhou L, Pan G
- 1158** Combined treatment of refractory benign stricture after esophageal endoscopic mucosal dissection: A case report
Pu WF, Zhang T, Du ZH
- 1165** Bladder preservation in complicated invasive urothelial carcinoma following treatment with cisplatin/gemcitabine plus tislelizumab: A case report
Yang R, Chen JX, Luo SH, Chen TT, Chen LW, Huang B
- 1175** *Nocardia cyriacigeorgica* infection in a patient with repeated fever and CD4⁺ T cell deficiency: A case report
Hong X, Ji YQ, Chen MY, Gou XY, Ge YM

- 1182** Closed loop ileus caused by a defect in the broad ligament: A case report
Zucal I, Nebiker CA
- 1188** Early postsurgical lethal outcome due to splenic littoral cell angioma: A case report
Jia F, Lin H, Li YL, Zhang JL, Tang L, Lu PT, Wang YQ, Cui YF, Yang XH, Lu ZY
- 1198** Combinations of nerve blocks in surgery for post COVID-19 pulmonary sequelae patient: A case report and review of literature
Jin Y, Lee S, Kim D, Hur J, Eom W
- 1206** Incidental right atrial mass in a patient with secondary pancreatic cancer: A case report and review of literature
Fioretti AM, Leopizzi T, La Forgia D, Scicchitano P, Oreste D, Fanizzi A, Massafra R, Oliva S
- 1217** Difficult airway due to cervical haemorrhage caused by spontaneous rupture of a parathyroid adenoma: A case report
Han YZ, Zhou Y, Peng Y, Zeng J, Zhao YQ, Gao XR, Zeng H, Guo XY, Li ZQ

ABOUT COVER

Editorial Board Member of *World Journal of Clinical Cases*, Tian-Biao Zhou, MD, PhD, Chief Doctor, Professor, Department of Nephrology, Second Affiliated Hospital, Shantou University Medical College, Shantou 515041, Guangdong Province, China. zhoutb@aliyun.com

AIMS AND SCOPE

The primary aim of *World Journal of Clinical Cases* (WJCC, *World J Clin Cases*) is to provide scholars and readers from various fields of clinical medicine with a platform to publish high-quality clinical research articles and communicate their research findings online.

WJCC mainly publishes articles reporting research results and findings obtained in the field of clinical medicine and covering a wide range of topics, including case control studies, retrospective cohort studies, retrospective studies, clinical trials studies, observational studies, prospective studies, randomized controlled trials, randomized clinical trials, systematic reviews, meta-analysis, and case reports.

INDEXING/ABSTRACTING

The WJCC is now abstracted and indexed in Science Citation Index Expanded (SCIE, also known as SciSearch®), Journal Citation Reports/Science Edition, Current Contents®/Clinical Medicine, PubMed, PubMed Central, Scopus, Reference Citation Analysis, China National Knowledge Infrastructure, China Science and Technology Journal Database, and Superstar Journals Database. The 2022 Edition of Journal Citation Reports® cites the 2021 impact factor (IF) for WJCC as 1.534; IF without journal self cites: 1.491; 5-year IF: 1.599; Journal Citation Indicator: 0.28; Ranking: 135 among 172 journals in medicine, general and internal; and Quartile category: Q4. The WJCC's CiteScore for 2021 is 1.2 and Scopus CiteScore rank 2021: General Medicine is 443/826.

RESPONSIBLE EDITORS FOR THIS ISSUE

Production Editor: Hua-Ge Yin; Production Department Director: Xiang Li; Editorial Office Director: Jin-Lei Wang.

NAME OF JOURNAL

World Journal of Clinical Cases

ISSN

ISSN 2307-8960 (online)

LAUNCH DATE

April 16, 2013

FREQUENCY

Thrice Monthly

EDITORS-IN-CHIEF

Bao-Gan Peng, Jerzy Tadeusz Chudek, George Kontogeorgos, Maurizio Serati, Ja Hyeon Ku

EDITORIAL BOARD MEMBERS

<https://www.wjgnet.com/2307-8960/editorialboard.htm>

PUBLICATION DATE

February 16, 2023

COPYRIGHT

© 2023 Baishideng Publishing Group Inc

INSTRUCTIONS TO AUTHORS

<https://www.wjgnet.com/bpg/gerinfo/204>

GUIDELINES FOR ETHICS DOCUMENTS

<https://www.wjgnet.com/bpg/GerInfo/287>

GUIDELINES FOR NON-NATIVE SPEAKERS OF ENGLISH

<https://www.wjgnet.com/bpg/gerinfo/240>

PUBLICATION ETHICS

<https://www.wjgnet.com/bpg/GerInfo/288>

PUBLICATION MISCONDUCT

<https://www.wjgnet.com/bpg/gerinfo/208>

ARTICLE PROCESSING CHARGE

<https://www.wjgnet.com/bpg/gerinfo/242>

STEPS FOR SUBMITTING MANUSCRIPTS

<https://www.wjgnet.com/bpg/GerInfo/239>

ONLINE SUBMISSION

<https://www.f6publishing.com>



Early postsurgical lethal outcome due to splenic littoral cell angioma: A case report

Fan Jia, Han Lin, Yi-Long Li, Jin-Ling Zhang, Liang Tang, Peng-Tian Lu, Yu-Qing Wang, Yi-Feng Cui, Xiu-Hua Yang, Zhao-Yang Lu

Specialty type: Surgery

Provenance and peer review:

Unsolicited article; Externally peer reviewed.

Peer-review model: Single blind

Peer-review report's scientific quality classification

Grade A (Excellent): 0
Grade B (Very good): B
Grade C (Good): C
Grade D (Fair): D
Grade E (Poor): E

P-Reviewer: Cioffi U, Italy; Shen TC, Taiwan; Vyshka G, Albania

Received: November 14, 2022

Peer-review started: November 14, 2022

First decision: November 30, 2022

Revised: December 9, 2022

Accepted: January 16, 2023

Article in press: January 16, 2023

Published online: February 16, 2023



Fan Jia, Xiu-Hua Yang, Department of Abdominal Ultrasound, First Affiliated Hospital of Harbin Medical University, Harbin 150001, Heilongjiang Province, China

Han Lin, Yi-Feng Cui, Zhao-Yang Lu, Department of Hepatic Surgery, Key Laboratory of Hepatosplenic Surgery, Ministry of Education, The First Affiliated Hospital of Harbin Medical University, Harbin 150001, Heilongjiang Province, China

Yi-Long Li, Department of Pancreatic and Biliary Surgery, Key Laboratory of Hepatosplenic Surgery, Ministry of Education, The First Affiliated Hospital of Harbin Medical University, Harbin 150001, Heilongjiang Province, China

Jin-Ling Zhang, Liang Tang, Department of Radiology and Nuclear Medicine, The First Affiliated Hospital of Harbin Medical University, Harbin 150001, Heilongjiang Province, China

Peng-Tian Lu, Department of Pathology, The First Affiliated Hospital of Harbin Medical University, Harbin 150001, Heilongjiang Province, China

Yu-Qing Wang, Department of Hematopathology, First Affiliated Hospital of Harbin Medical University, Harbin 150001, Heilongjiang Province, China

Corresponding author: Xiu-Hua Yang, MD, PhD, Chief Physician, Professor, Department of Abdominal Ultrasound, First Affiliated Hospital of Harbin Medical University, No. 23 Youzheng Road, Nangang District, Harbin 150001, Heilongjiang Province, China.

yangxiuhua@hrbmu.edu.cn

Abstract

BACKGROUND

Littoral cell angioma (LCA) is a rare benign vascular tumor of the spleen. Given its rarity, standard diagnostic and therapeutic recommendations have yet to be developed for reported cases. Splenectomy is the only method of obtaining a pathological diagnosis and providing treatment to obtain a favorable prognosis.

CASE SUMMARY

A 33-year-old female presented with abdominal pain for one month. Computed tomography and ultrasound revealed splenomegaly with multiple lesions and two accessory spleens. The patient underwent laparoscopic total splenectomy and accessory splenectomy, and splenic LCA was confirmed by pathology. Four

months after surgery, the patient presented with acute liver failure, was readmitted, rapidly progressed to multiple organ dysfunction syndrome and died.

CONCLUSION

Preoperative diagnosis of LCA is challenging. We systematically reviewed online databases to identify the relevant literature and found a close relationship between malignancy and immunodysregulation. When a patient suffers from both splenic tumors and malignancy or immune-related disease, LCA is possible. Due to potential malignancy, total splenectomy (including accessory spleen) and regular follow-up after surgery are recommended. If LCA is diagnosed after surgery, a comprehensive postoperative examination is needed.

Key Words: Littoral cell angioma; Imaging features; Malignancy; Immunodysregulation; Treatment; Case report

©The Author(s) 2023. Published by Baishideng Publishing Group Inc. All rights reserved.

Core Tip: Littoral cell angioma (LCA) is a rare benign vascular tumor of the spleen. No standard diagnostic and therapeutic recommendations are available. We report a patient with LCA and without comorbidities who died of multiple organ dysfunction syndrome 4 mo after surgery, which is extremely rare. Systematic analysis of relevant cases in the PubMed, Embase, Web of Science and the Cochrane Library databases revealed that LCA has a close relationship with malignancy and immunodysregulation. The possibility of LCA should not be overlooked when a patient presents with splenic tumors and malignancy or immune-related disease. Considering its potential malignant behavior, total splenectomy (including accessory spleen) and regular follow-up after surgery are recommended.

Citation: Jia F, Lin H, Li YL, Zhang JL, Tang L, Lu PT, Wang YQ, Cui YF, Yang XH, Lu ZY. Early postsurgical lethal outcome due to splenic littoral cell angioma: A case report. *World J Clin Cases* 2023; 11(5): 1188-1197

URL: <https://www.wjgnet.com/2307-8960/full/v11/i5/1188.htm>

DOI: <https://dx.doi.org/10.12998/wjcc.v11.i5.1188>

INTRODUCTION

Littoral cell angioma (LCA) is a very rare benign nonhematological vascular neoplasm of the spleen that originates from the cells lining the splenic red pulp sinuses[1]. Only approximately 300 cases have been published since LCA was first described in 1991 by Falk *et al*[2]. Standard diagnostic and therapeutic recommendations are not available to date. As imaging examination is insufficient for diagnosing LCA, splenectomy remains the only method of obtaining a pathological diagnosis and providing treatment to achieve a favorable prognosis. However, we describe an LCA patient without obvious preoperative comorbidities who died of multiple organ dysfunction syndrome (MODS) four months after splenectomy, which is extremely rare.

CASE PRESENTATION

Chief complaints

A 33-year-old female complained of abdominal pain in the left upper quadrant and discomfort without any obvious cause for 1 mo prior.

History of present illness

The pain presented as intermittent dull pain. Occasionally, she felt abdominal distention and experienced acid regurgitation without nausea, vomiting, fever, jaundice, diarrhea, or constipation. Other complaints included poor sleep and loss of appetite. There was no change in weight or bowel habits.

History of past illness

The patient reported that she had no history of past illness.

Personal and family history

The patient reported no family history of malignant tumors.

Physical examination

Physical examination revealed an enlarged spleen with an irregular edge and tough quality; the inferior margin of the spleen extended to 4 cm below the left costal margin.

Laboratory examinations

Laboratory findings included a low red blood cell count ($3.4 \times 10^{12}/L$) and low hemoglobin level (93 g/L), which suggested anemia, without evidence of thrombocytopenia (platelet count: $9.7 \times 10^{10}/L$) and hypersplenism. Other blood tests, including those for tumor markers, liver and renal function, and coagulation, were within normal limits.

Imaging examinations

Imaging examination showed splenomegaly with an irregular shape. Computed tomography (CT) showed that the density of the spleen was uneven. The lesions exhibited hypodensity (31 HU), isodensity (40 HU) or hyperdensity (55 HU). Contrast-enhanced CT (CECT) revealed that the degree of enhancement ranged from moderate to high (100-150 HU), gradually decreased in the venous or delayed phase (100-120 HU), and was nearly equal to the splenic parenchyma (78 HU) around the lesions (80-90 HU) in the delayed phase. There were also some lesions with no obvious enhancement (Figure 1).

Ultrasound (US) showed multiple hyperechoic lesions with unclear boundaries. Some were integrated, and some were heterogeneous. The largest lesion was 5.4 cm $\times$ 5.0 cm, protruding to the outside of the spleen. Two accessory spleens were displayed, and the diameter of the larger accessory spleen was 1.1 cm. The features of the lesions varied on contrast-enhanced US (CEUS) (Figure 2).

Given the negative results of cervical, axillary, inguinal and abdominal lymph node ultrasounds and the bone marrow biopsy, no typical sign of hematologic malignancy was observed.

TREATMENT AND FINAL DIAGNOSIS

As malignant disease could not be excluded, laparoscopic total splenectomy and accessory splenectomy were performed for diagnosis and treatment. The whole operation time was 3.5 h, and the blood loss was 50 mL.

Pathological examination confirmed splenic LCA. Grossly, the spleen measured 17 cm $\times$ 13 cm $\times$ 7 cm. A longitudinal section exhibited multiple brownish-red nodules, and the texture was soft. Microscopically, the lesions were in the red pulp of the spleen and consisted of multiple vascular cavities. The normal structures of the splenic parenchyma among the lesions could not be detected in the hematoxylin and eosin (HE)-stained section, and almost all the tissue was invaded by tumor cells. Immunohistochemical analysis confirmed benign LCA, with the cells positive for the endothelial markers factor VIII (FVIII), CD31, CD34, ETS-related gene and the histiocytic markers CD68 and CD21. The Ki-67 Labeling index was no more than 20%, and the cells were negative for cytokeratin (Figure 3).

OUTCOME AND FOLLOW-UP

Red blood cell counts and hemoglobin levels were within normal limits 6 d after the surgery. The patient was discharged on the 8th d and underwent regular follow-up after the surgery.

After 4 mo, the patient was readmitted to the hospital with systemic edema and jaundice. The patient was diagnosed with acute liver failure (ALF). Multiple examinations failed to detect atypical results. In addition, the clinicians were unable to acquire pathological results of the liver tissue because of the poor condition of the patient, which made it more difficult to acquire a definite diagnosis and carry out effective etiological treatment. During the course of the disease, the patient suffered from hypocalcemia and hypokalemia. Calcium gluconate and potassium chloride were given to correct the ionic disorders. Blood gas analysis was performed to determine whether there was acid-base imbalance. Given the coagulation dysfunction, the patient was supplemented with plasma. Hypoproteinemia was treated with supplemental albumin. To treat ALF, liver-protecting and chologogic drugs were administered. For pulmonary infection and respiratory failure, spectrum antibiotic treatment and oxygen support treatment were given. Although multiple treatments were administered, the patient's condition deteriorated rapidly, and she developed renal insufficiency and respiratory failure; ultimately, she died of MODS. Laboratory examination results and disease progression are shown in detail in Figure 4.



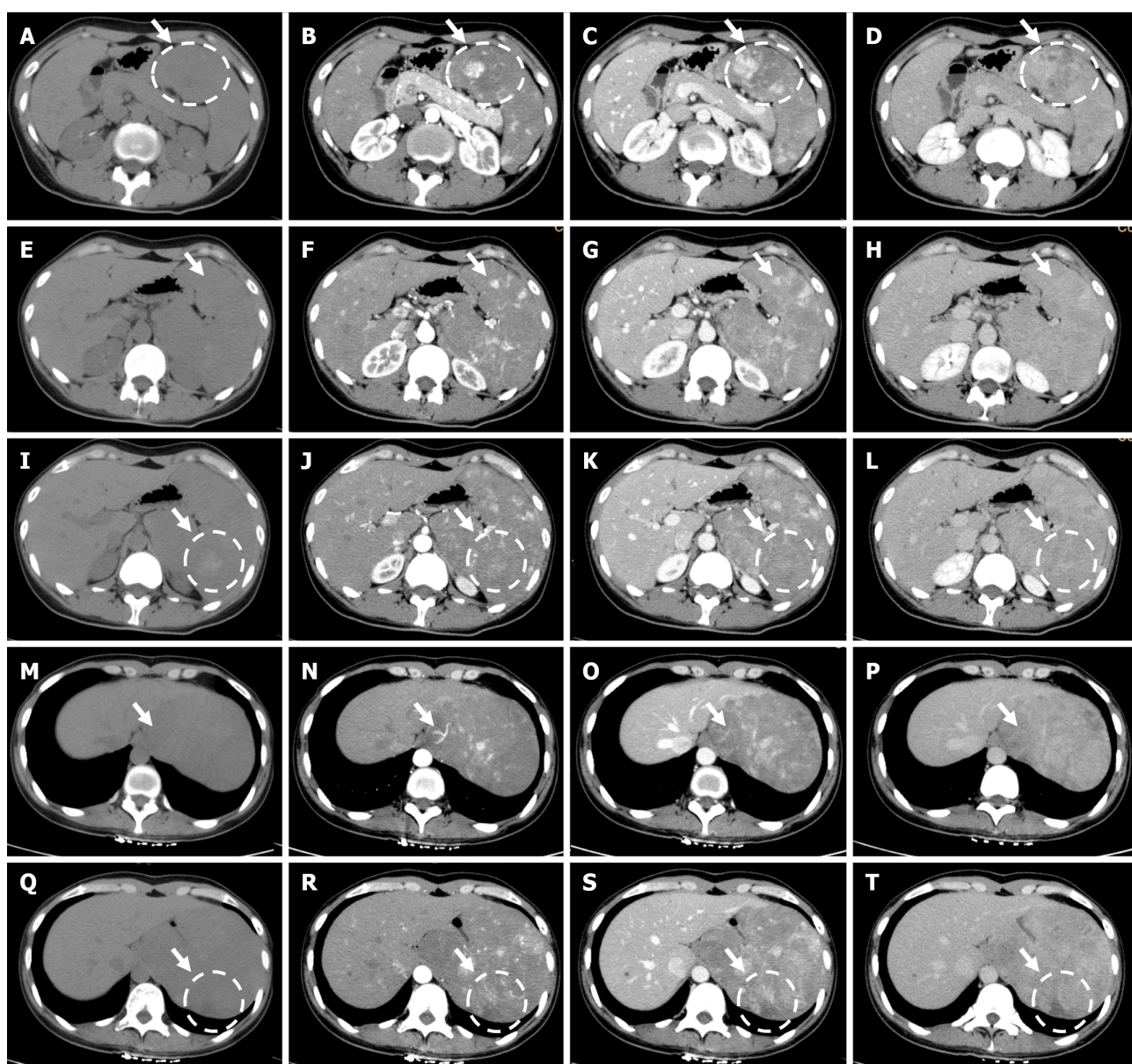

DOI: 10.12998/wjcc.v11.i5.1188 Copyright ©The Author(s) 2023.

Figure 1 Computed tomography. A-D: Larger lesions with hypo/iso-density were patchy or nodular enhanced from the peripheral part of the lesions, gradually centripetally full-filled in the venous or delayed phase with decreased degree of enhancement, finally presented with iso-enhancement, and central part of the lesion presented with no enhancement; E-H: Smaller lesions with hypo/iso-density were fully enhanced in the arterial or venous phase presenting hyper-enhancement, then gradually decreased and became iso-enhancement in the delayed phase; I-L: Some lesions showed hyper-density and presented with no obvious enhancement; M-P: Branches of the splenic arteries extending into the larger lesion; Q-T: A peripheral wedge shaped hypo-density area in the spleen showed no obvious enhancement (white arrow).

DISCUSSION

LCA is a rare benign vascular tumor of the spleen. To obtain a better understanding of LCA, we systematically searched the PubMed, Embase, Web of Science and Cochrane Library databases for relevant data between 1991 and November 1st, 2022. The search terms for benign tumors included “littoral cell angioma” [MeSH Terms] OR “littoral cell angioma” [All Fields]. Other relevant records were also retrieved, including conference abstracts, references of the eligible studies and clinical trials that mentioned LCA. Two reviewers (Fan Jia and Han Lin) independently screened the literature according to the inclusion and exclusion criteria and extracted relevant data from the articles. Disagreements were resolved by consensus; if consensus was not achieved, then a third author (Yi-Long Li) provided an assessment of eligibility.

We included 167 studies containing 319 cases of LCA. According to our review, LCA usually occurs in middle-aged adults (range of age at onset: 28 d to 86 years)[3,4], with no obvious sex differences. The lesions may be solitary or multiple, and the diameters range from 0.1 cm to 21.0 cm[5,6]. Symptoms and signs are usually not specific and include splenomegaly, abdominal pain, thrombocytopenia, anemia,



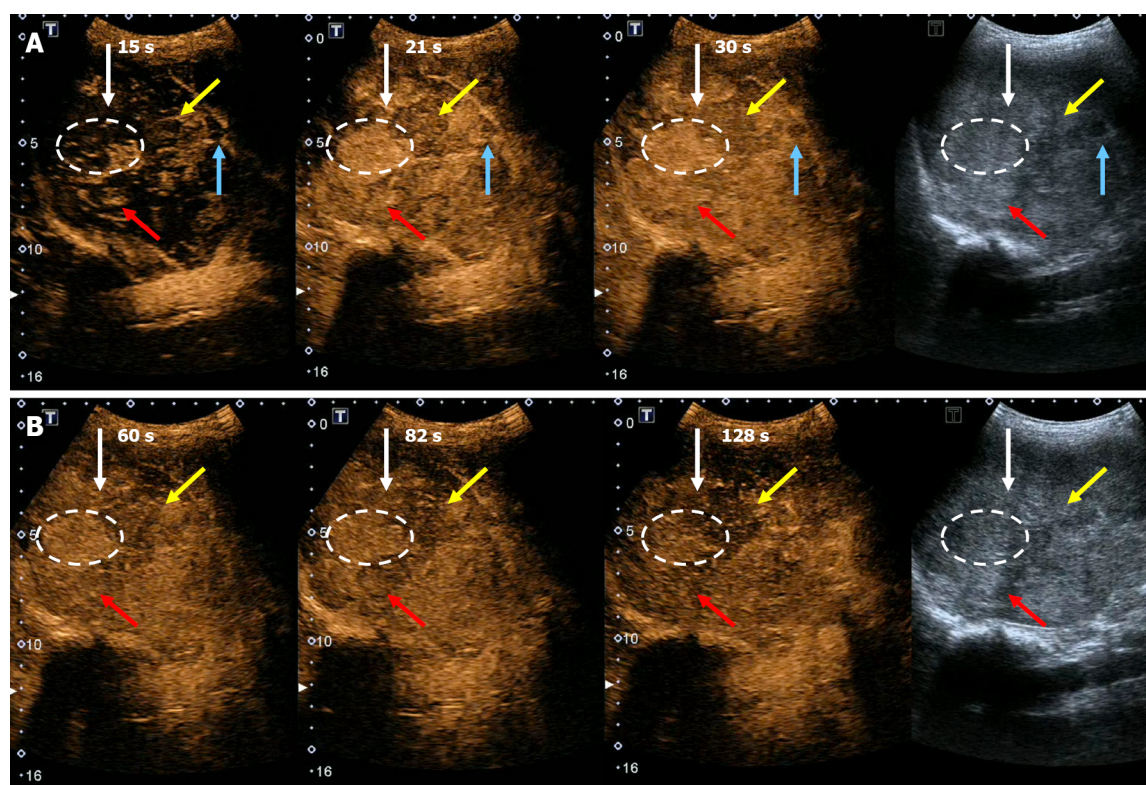

DOI: 10.12998/wjcc.v11.i5.1188 Copyright ©The Author(s) 2023.

Figure 2 Contrast-enhanced ultrasound. A and B: White arrow: Contrast-enhanced ultrasound showed some larger lesions, especially hyper-echoic part of the lesion, presented with nodular enhancement in the early arterial phase, then quickly became full-filly enhancement, then gradually decreased in the venous phase with slightly hyper-enhancement; red arrow: Some small hyper-echogenic lesions presented with nodular or completely enhancement in the arterial phase, then fast decreased to iso-enhancement, or just slowly slightly decreased and still presented with hyper-enhancement in the venous phase; blue arrow: Some small lesions with hypo-echoic presented with hypo-enhancement; and yellow arrow: One heterogeneous lesion, with slight posterior acoustic shadow, presented with iso-enhancement during the process.

fatigue, and fever.

Some patients are asymptomatic; in such patients, LCA is usually detected by routine physical examination or incidentally. LCA can be easily misdiagnosed as hemangioma or (sometimes) as hamartoma before surgery. The CECT imaging features of our case presented characteristics similar to hemangioma, which was why the lesions were misdiagnosed at the local hospital. Thus, when a patient presents with several of the following features, the possibility of LCA should not be overlooked: splenomegaly, hypersplenism, multiple lesions, hypodensity in CT and hypo/hyperenhancement in CECT, and hypo/isoechoic in US as well as specific magnetic resonance imaging features (*i.e.*, low signals in T1-weighted images, high signals in T2-weighted images and diffusion-weighted images (DWI), and/or sign of “freckles”). Splenic infarction may occur[7,8], especially when hemangioma is highly suspected because of an absence of typical features.

LCA is closely related to malignancy (78/319 cases) (hematological malignancy, gastrointestinal cancer, genitourinary cancer, and endocrine cancer as well as immunodysregulation (47/319 cases) (viral hepatitis, liver cirrhosis[9], Crohn’s disease, and immune thrombocytopenia, *etc.*), and has the potential for recurrence and malignant transformation.

During postoperative follow-up, some LCA cases showed potential malignancy. One case had recurrence of LCA in the accessory spleen 7 years later[10]. Two cases had hepatic recurrence and metastases of LCA after 8 and 10 years[3,11]. A patient who was diagnosed with LCA after splenectomy died of multiple metastases of littoral cell hemangioendothelioma (LCHE) 4 years later[12]. One patient had both LCA and primary splenic angiosarcoma (PSAS) cells in the same lesion[13].

Eleven (3.6%) patients, including our patient, died after splenectomy; details are listed in Table 1. No case was similar to ours. In our case, a young woman without obvious preoperative comorbidities died of MODS 4 mo after surgery, emphasizing the complexity and potential lethality of LCA and the importance of regular postoperative follow-up. Unfortunately, due to the local customs and beliefs of the patient’s family members, autopsy results could not be obtained, and the cause of MODS was unknown.

Clinicians from different departments convened to analyze the diagnostic experience and discuss the possible causes of MODS. Based on the clinical characteristics, disease progression (Figure 4) and the results of the literature review, the possibility of lymphoma was proposed.

Table 1 Information about dead patients

Ref.	Age (yr)	Gender (M/F)	Weight (g)	Length (cm)	Number (S/M)	Diameter (cm)	Splenomegaly (Yes/No)	Died after splenectomy	Cause of death	The details of the dead patient
Falk <i>et al</i> [2], 1991	42	F	145	NA	NA	NA	No	3 yr	Disseminated lymphoma	The patient suffered from malignant lymphoma, and died of disseminated lymphoma 3 yr after splenectomy
Falk <i>et al</i> [2], 1991	77	M	2404	NA	M	18	Yes	2 wk	NA	The patient's splenic lesion were discovered incidentally during surgical repair of a dissecting aneurysm, and died 2 wk after splenectomy
Priego <i>et al</i> [26], 2008	83	F	NA	NA	M	NA	Yes	2 d	Great stress of operation	The patient suffered from myelodysplastic syndrome, and died 2 d after splenectomy because of the great stress of operation
Hansen <i>et al</i> [27], 2010	67	M	213	14	S	2.1	Yes	6 mo	Advanced liver failure, additional renal failure	The patient suffered from colon carcinoma, hepatocellular carcinoma and LCA, simultaneously. Hemicolectomy and splenectomy were performed first, and partial hepatectomy was performed 6 mo later. The patient died of advanced liver failure and additional renal failure a few weeks after surgery
Kranzfelder <i>et al</i> [13], 2012	62	M	110	NA	M	NA	No	8 mo	NA	Splenectomy was performed because of rupture of the spleen, and the pathology was LCA and PSAS. The patient died 8 mo after splenectomy
Peckova <i>et al</i> [3], 2016	62	F	310	19	M	1	Yes	6 yr	NA	The patient suffered from endometrioid endometrial adenocarcinoma and died of unknown cause 6 yr after splenectomy
Peckova <i>et al</i> [3], 2016	83	M	200	14	M	1.2	Yes	NA	Multiple myeloma	The patient was performed renal resection because of renal cell carcinoma in 2005, and splenectomy because of LCA in 2006, and was diagnosed as multiple myeloma in 2011, adenocarcinoma of ascending colon (the time was unclear). The patient died of multiple myeloma
No authors listed[28], 2017	NA	NA	NA	NA	NA	NA	NA	NA	Recurrence of malignant tumors	Two patients died of recurrence of malignant tumors (1 patient with gastric diffuse large B-cell lymphoma, 1 patient with ovarian serous cancer) after splenectomy
Takayoshi <i>et al</i> [11], 2018	61	F	NA	NA	S	NA	NA	10 yr	Hemorrhagic cerebral infarction	After 10 yr of splenectomy, the patient suffered from metastatic LCA recurrence and multiple liver metastases, and died of hemorrhagic cerebral infarction
Our patient	33	F	NA	17	M	5.4	Yes	4 mo	MODS	The patient died of MODS after 4 mo after splenectomy without any obvious evidence of comorbidities

M/F: Male/female; S/M: Single/multiple; NA: Not available; LCA: Littoral cell angioma; PSAS: Primary splenic angiosarcoma; MODS: Multiple organ dysfunction syndrome.

Common causes of ALF are viral infection (especially hepatitis virus), drugs, toxins, bacteria and parasites, other liver diseases (such as autoimmune liver disease), biliary diseases, metabolic disorders and circulatory failure. However, given the results of the examination, none of them could explain the patient's condition. Hepatic invasion of malignancies can also lead to ALF, which is an independent predictive factor for 30-d mortality[14]. Considering that no typical images were observed, solid tumors could be excluded. However, hematologic malignancies cannot be ignored, especially lymphoma. Hepatic infiltration of tumor cells can be observed in 15%-22% of hematological malignancies[15], rarely leading to significant liver dysfunction[16-20], which usually occurs in the terminal stage of the disease [16,17,21,22] and is closely related to high mortality (67%-100%)[16]. Although rare, some case reports



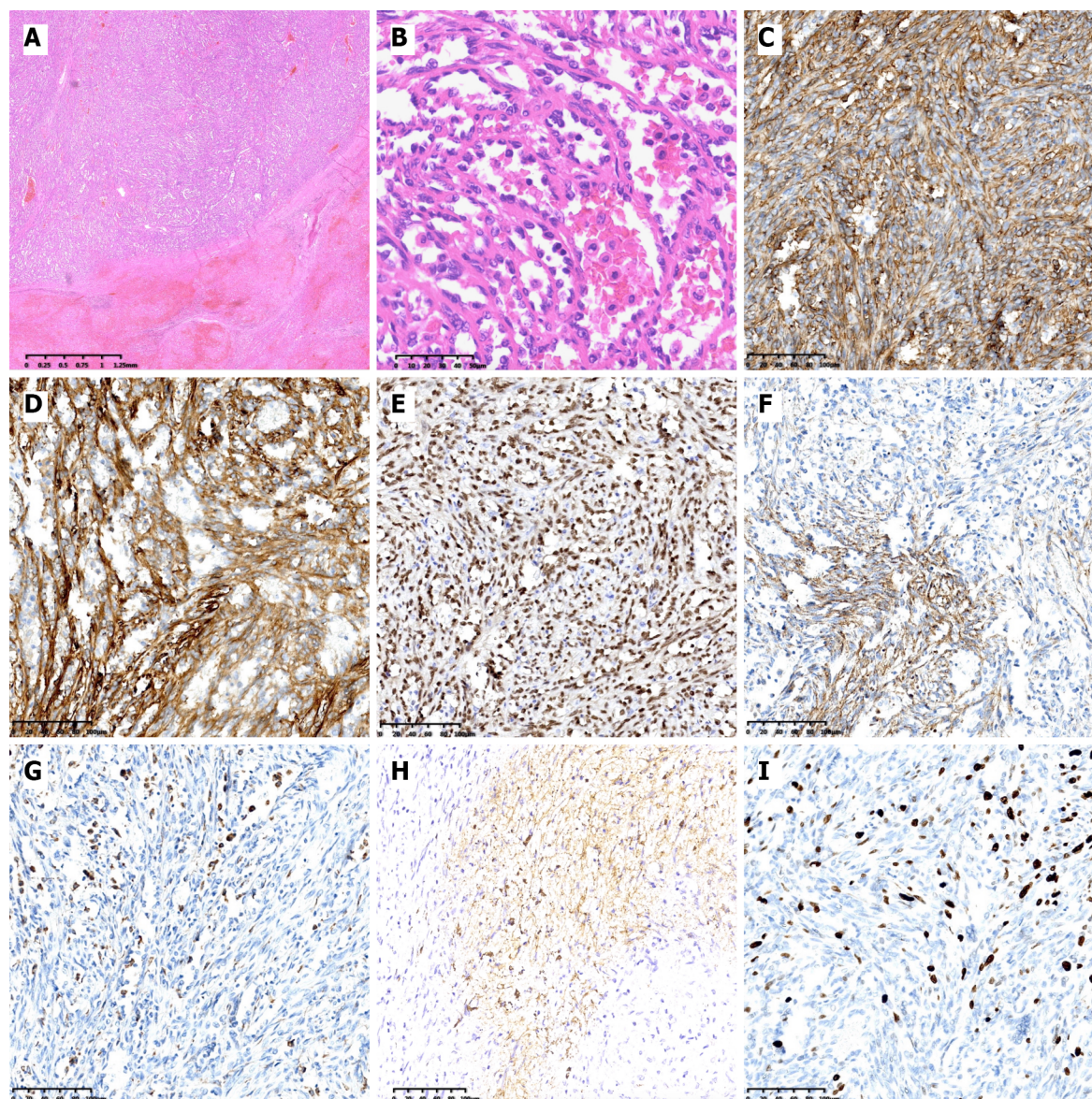

DOI: 10.12998/wjcc.v11.i5.1188 Copyright ©The Author(s) 2023.

Figure 3 Pathological examination. A: The lesion was located in the splenic red pulp, nearly all the surrounding tissues were invaded by the tumor cells (H&E magnification $\times 20$); B: The lesion consists of a large amount of variably sized sinusoids with anastomosing vascular channels lined by relatively plump round to columnar histiocytic-endothelial littoral cells, some cells with small nucleus with deep chromatin, some columnar cells with large nucleus with vacuolated chromatin, some exfoliated into the expanded sinusoids (H&E magnification $\times 400$); C-F: Immunohistochemical staining confirming endothelial differentiation with CD31, CD34, ERG, and FVIII (magnification $\times 200$); G and H: Immunohistochemical staining confirming histiocytic differentiation with CD68 and CD21 (magnification $\times 200$); I: Ki-67 labeling index was no more than 20% (magnification $\times 200$).

have described this course of disease. Liver biopsy was not acquired because of serious coagulopathy, but given the positive bone marrow biopsy and expected clinical features (ALF, hepatomegaly, and elevated lactate dehydrogenase), lymphoma should be highly suspected[15-18,23]; among malignancies, it has a high rate of cooccurrence with LCA.

Our patient had fever, decreased blood cells and fibrinogen, and increased sCD25 (Figure 4). Thus, four of the eight diagnostic criteria[24] for hemophagocytic lymphohistiocytosis (HLH) were met. Not all symptoms are displayed at the early stage, and many diseases can lead to HLH, including malignancies (leukemia, lymphoma, and other solid tumors), infections and rheumatoid disorders[24]. HLH should be highly suspected. Combined with the analysis in the previous paragraph and negative results of the bone marrow biopsy, the possibility of lymphoma was proposed again.

In our experience, if the patient is diagnosed with ALF after splenectomy without other obvious causes, lymphoma should be considered, and liver biopsy should be performed as soon as possible for early diagnosis and etiological treatment if the patient's situation allows. If LCA is diagnosed after surgery, standard postoperative long-term follow-ups should be strictly observed[25].

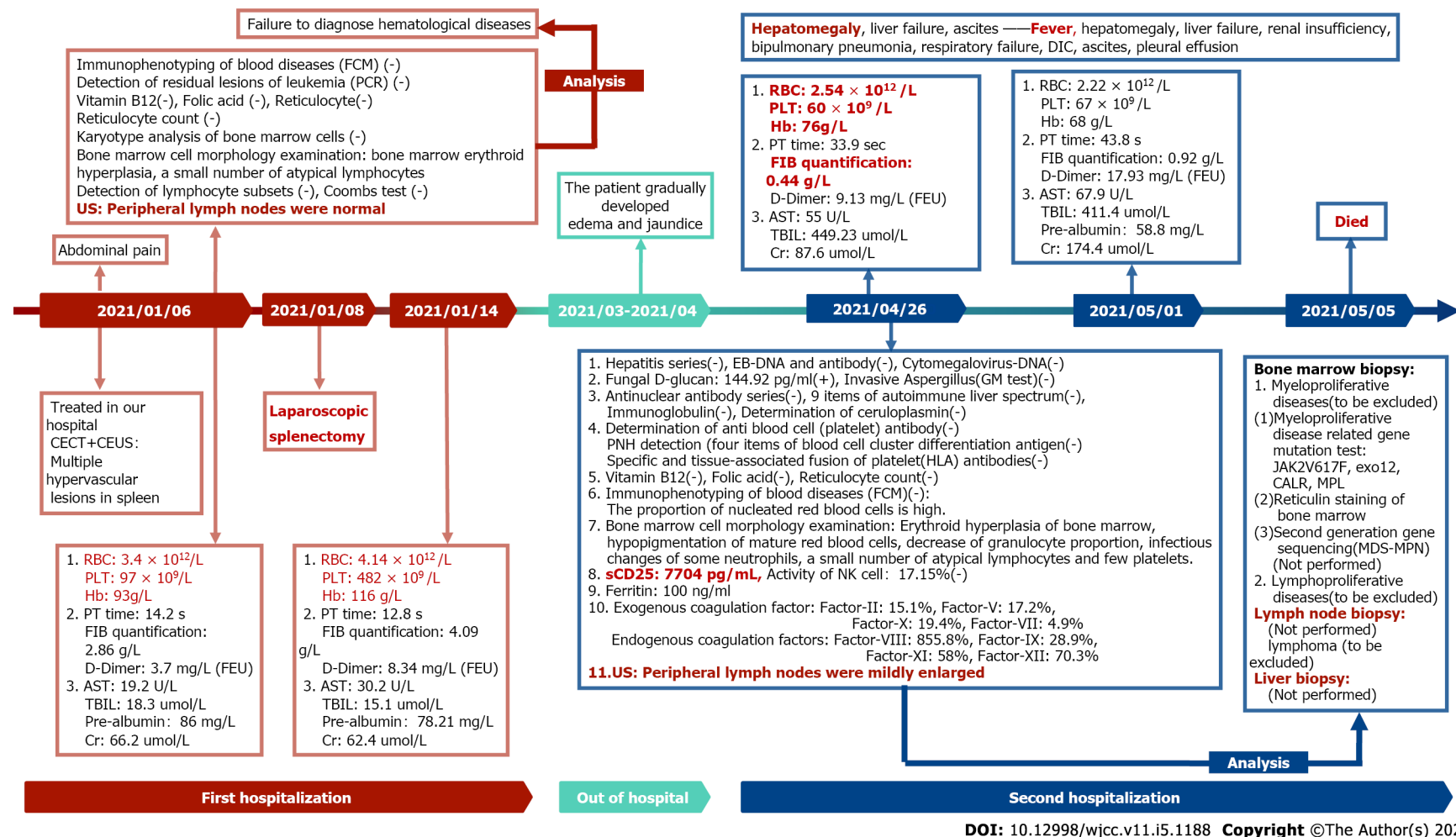

Figure 4 Results of the laboratory examinations and disease progression of the patient. FCM: Fluorescence confocal microscopy; PCR: Polymerase chain reaction; CEUS: Contrast-enhanced ultrasound; CECT: Contrast-enhanced computed tomography; AST: aspartate aminotransferase; RBC: Red blood cell; PLT: Platelet; Cr: Creatinine; Hb: Hemoglobin; TBIL: Total bilirubin; FIB: Fibrinogen.

CONCLUSION

These recommendations are based on the disease characteristics of the patient and a literature review; thus, more studies are needed. Although we cannot provide clear diagnostic criteria for LCA because its imaging features are similar to those of other splenic tumors, when a patient suffers from both splenic

tumors and malignant or immune-related diseases, LCA should be considered given the close relationship of LCA with malignancy and immunodysregulation. In view of the potential recurrence and malignant transformation of LCA, the recommended treatment is total splenectomy (including the accessory spleen). If LCA is diagnosed after surgery, a comprehensive postoperative examination is needed. In addition, standard postoperative long-term monitoring should be strictly observed.

FOOTNOTES

Author contributions: Jia F and Lin H two authors contributed equally to this work, contributed to data extraction, analysis and interpretation, reviewed literature, manuscript writing and editing; Li YL, Zhang JL, Tang L, Lu PT, Wang YQ, and Cui YF provided technical support and professional advice and contributed to manuscript writing and editing; Yang XH and Lu ZY supervised the project until its completion and contributed equally to this work; all authors contributed to the interpretation of the results; all authors have read and approved the final manuscript.

Supported by the National Natural Science Foundation of China, No. 81972230; Hubei Technological Innovation Special Fund (CN), No. CXPJHH11800004-004, No. CXPJHH122002-063, and No. CXPJHH122002-092; University Nursing Program for Young Scholar with Creative Talents in Heilongjiang Province, No. UNPYSCT-2017064; Postdoctoral Foundation of Hei Long Jiang Province, No. LBH-Z20196 and No. LBH-Z20178; China Postdoctoral Science Foundation, No. 2021MD703835; Wu Jie-Ping Medical Foundation, No. 320.6750.2021-23-22; Open Fund of Key Laboratory of Hepatosplenic Surgery, Ministry of Education, Harbin, China, No. GPKF202204; Excellent Youth Science Fund of the First Hospital of Harbin Medical University, No. 2021Y01; and Scientific Foundation of the First Affiliated Hospital of Harbin Medical University, No. 2021B03.

Informed consent statement: Informed written consent was obtained from the patient's family member for publication of this report and any accompanying images.

Conflict-of-interest statement: The authors declare that they have no conflict of interest to disclose.

CARE Checklist (2016) statement: The authors have read the CARE Checklist (2016), and the manuscript was prepared and revised according to the CARE Checklist (2016).

Open-Access: This article is an open-access article that was selected by an in-house editor and fully peer-reviewed by external reviewers. It is distributed in accordance with the Creative Commons Attribution NonCommercial (CC BY-NC 4.0) license, which permits others to distribute, remix, adapt, build upon this work non-commercially, and license their derivative works on different terms, provided the original work is properly cited and the use is non-commercial. See: <https://creativecommons.org/licenses/by-nc/4.0/>

Country/Territory of origin: China

ORCID number: Fan Jia 0000-0003-0867-0431; Xiu-Hua Yang 0000-0002-4546-8243.

S-Editor: Chen YL

L-Editor: A

P-Editor: Chen YL

REFERENCES

- 1 **Opatrný V**, Treska V, Waloschek T, Molacek J. Littoral cell angioma of the spleen: A case report. *SAGE Open Med Case Rep* 2020; **8**: 2050313X20959874 [PMID: 33088569 DOI: 10.1177/2050313X20959874]
- 2 **Falk S**, Stutte HJ, Frizzera G. Littoral cell angioma. A novel splenic vascular lesion demonstrating histiocytic differentiation. *Am J Surg Pathol* 1991; **15**: 1023-1033 [PMID: 1928554]
- 3 **Peckova K**, Michal M, Hadravsky L, Suster S, Damjanov I, Miesbauerova M, Kazakov DV, Vernerova Z. Littoral cell angioma of the spleen: a study of 25 cases with confirmation of frequent association with visceral malignancies. *Histopathology* 2016; **69**: 762-774 [PMID: 27374010 DOI: 10.1111/his.13026]
- 4 **Gakenheimer-Smith L**, Mohlman J, VandenHeuvel K, Jackson WD, Thomsen W, Stevenson A, Cipriano F. A Novel Presentation of Littoral Cell Angioma and Lymphatic Malformations in a Neonate. *Pediatrics* 2018; **141**: S520-S525 [PMID: 29610184 DOI: 10.1542/peds.2017-2782]
- 5 **Truong V**, Finch R, Martin B, Buzacott K, Singh M, Patel B. Littoral cell angioma of spleen. *ANZ J Surg* 2019; **89**: E158-E159 [PMID: 29024432 DOI: 10.1111/ans.14193]
- 6 **Veillon DM**, Williams RB, Sardenga LJ, Harrison GK, Cotelingam JD. 'Little' littoral cell angioma of the spleen. *Am J Surg Pathol* 2000; **24**: 306-307 [PMID: 10680900 DOI: 10.1097/00000478-200002000-00023]
- 7 **Ozer N**, Sozutek A. Littoral Cell Angioma of the Spleen presenting with Thrombocytosis and Splenic Infarct. *J Coll Physicians Surg Pak* 2021; **31**: 986-988 [PMID: 34320721 DOI: 10.29271/jcpsp.2021.08.986]
- 8 **Du J**, Shen Q, Yin H, Zhou X, Wu B. Littoral cell angioma of the spleen: report of three cases and literature review. *Int J*

- Clin Exp Pathol* 2015; **8**: 8516-8520 [PMID: [26339427](#)]
- 9 **Kim HG**, Park IS, Lee JI, Jeong S, Lee JW, Kwon KS, Lee DH, Kim PS, Kim HG, Shin YW, Kim YS, Ahn IS, Lee KY. Littoral cell angioma (LCA) associated with liver cirrhosis. *Yonsei Med J* 2005; **46**: 184-188 [PMID: [15744827](#) DOI: [10.3349/ymj.2005.46.1.184](#)]
 - 10 **Venkatanarasimha N**, Hall S, Suresh P, Williams MP. Littoral cell angioma in a splenunculus: a case report. *Br J Radiol* 2011; **84**: e11-e13 [PMID: [21172957](#) DOI: [10.1259/bjr/60430925](#)]
 - 11 **Takayoshi K**, Doi G, Tsuruta N, Yoshihiro N, Nio K, Tsuchihashi K, Ariyama H, Odawara J, Shimoda S, Kohashi K, Oda Y, Itoh S, Harimoto N, Maehara Y, Kusaba H, Akashi K, Baba E. Successful chemotherapeutic treatment for metastatic littoral cell angioma: A case report. *Medicine (Baltimore)* 2018; **97**: e0378 [PMID: [29642193](#) DOI: [10.1097/MD.00000000000010378](#)]
 - 12 **Fernandez S**, Cook GW, Arber DA. Metastasizing splenic littoral cell hemangioendothelioma. *Am J Surg Pathol* 2006; **30**: 1036-1040 [PMID: [16861977](#) DOI: [10.1097/00000478-200608000-00016](#)]
 - 13 **Kranzfelder M**, Bauer M, Richter T, Rudelius M, Huth M, Wagner P, Friess H, Stadler J. Littoral cell angioma and angiosarcoma of the spleen: report of two cases in siblings and review of the literature. *J Gastrointest Surg* 2012; **16**: 863-867 [PMID: [22068970](#) DOI: [10.1007/s11605-011-1773-6](#)]
 - 14 **Thanapirom K**, Treeprasertsuk S, Soonthornworasiri N, Poovorawan K, Chaiteerakij R, Komolmit P, Phaowasadi K, Pinzani M. The incidence, etiologies, outcomes, and predictors of mortality of acute liver failure in Thailand: a population-base study. *BMC Gastroenterol* 2019; **19**: 18 [PMID: [30691414](#) DOI: [10.1186/s12876-019-0935-y](#)]
 - 15 **Morali GA**, Rozenmann E, Ashkenazi J, Munter G, Braverman DZ. Acute liver failure as the sole manifestation of relapsing non-Hodgkin's lymphoma. *Eur J Gastroenterol Hepatol* 2001; **13**: 1241-1243 [PMID: [11711783](#) DOI: [10.1097/00042737-200110000-00019](#)]
 - 16 **Williams MO**, Akhondi H, Khan O. Primary Hepatic Follicular Lymphoma Presenting as Sub-acute Liver Failure: A Case Report and Review of the Literature. *Clin Pathol* 2019; **12**: 2632010X19829261 [PMID: [31211289](#) DOI: [10.1177/2632010X19829261](#)]
 - 17 **Shibata J**, Kurahashi S, Naito T, Sugiura I. Diffuse large B cell lymphoma primarily presenting as acute liver failure in a surviving patient. *J Community Hosp Intern Med Perspect* 2019; **9**: 135-139 [PMID: [31044044](#) DOI: [10.1080/20009666.2019.1583535](#)]
 - 18 **Lettieri CJ**, Berg BW. Clinical features of non-Hodgkins lymphoma presenting with acute liver failure: a report of five cases and review of published experience. *Am J Gastroenterol* 2003; **98**: 1641-1646 [PMID: [12873593](#) DOI: [10.1111/j.1572-0241.2003.07536.x](#)]
 - 19 **Saló J**, Nomdedeu B, Bruguera M, Ordi J, Ginès P, Castells A, Vilella A, Rodés J. Acute liver failure due to non-Hodgkin's lymphoma. *Am J Gastroenterol* 1993; **88**: 774-776 [PMID: [8480749](#)]
 - 20 **Ghosh P**, Fox IJ, Rader AM, Sorrell MF. Fulminant hepatic failure as the initial manifestation of non-Hodgkins lymphoma. *Am J Gastroenterol* 1995; **90**: 2207-2209 [PMID: [8540518](#)]
 - 21 **Rowbotham D**, Wendon J, Williams R. Acute liver failure secondary to hepatic infiltration: a single centre experience of 18 cases. *Gut* 1998; **42**: 576-580 [PMID: [9616324](#) DOI: [10.1136/gut.42.4.576](#)]
 - 22 **Colby TV**, LaBrecque DR. Lymphoreticular malignancy presenting as fulminant hepatic disease. *Gastroenterology* 1982; **82**: 339-345 [PMID: [7054034](#)]
 - 23 **Thompson DR**, Faust TW, Stone MJ, Polter DE. Hepatic failure as the presenting manifestation of malignant lymphoma. *Clin Lymphoma* 2001; **2**: 123-128 [PMID: [11707855](#) DOI: [10.3816/clm.2001.n.018](#)]
 - 24 **Henter JI**, Horne A, Aricó M, Egeler RM, Filipovich AH, Imashuku S, Ladisch S, McClain K, Webb D, Winiarski J, Janka G. HLH-2004: Diagnostic and therapeutic guidelines for hemophagocytic lymphohistiocytosis. *Pediatr Blood Cancer* 2007; **48**: 124-131 [PMID: [16937360](#) DOI: [10.1002/pbc.21039](#)]
 - 25 **Arcuri PP**, Taglianetti S, Vavalà B, Battaglia C, Laganà D, Manti F. Incidental littoral cell angioma of the spleen: cross-sectional imaging findings and review of the literature. *Radiol Case Rep* 2022; **17**: 3545-3550 [PMID: [35923330](#) DOI: [10.1016/j.radcr.2022.06.063](#)]
 - 26 **Priego P**, Rodríguez Velasco G, Griffith PS, Fresneda V. Littoral cell angioma of the spleen. *Clin Transl Oncol* 2008; **10**: 61-63 [PMID: [18208795](#) DOI: [10.1007/s12094-008-0155-3](#)]
 - 27 **Hansen T**, Habekost M, Flieger D, Kirkpatrick CJ. [Littoral cell angioma of the spleen. Association with colon and hepatocellular carcinoma]. *Pathologe* 2010; **31**: 290-292 [PMID: [20349061](#) DOI: [10.1007/s00292-010-1281-6](#)]
 - 28 [13 cases of littoral cell angioma in spleens]. *Beijing Da Xue Xue Bao Yi Xue Ban* 2017; **49**: 495-500 [PMID: [28628153](#)]



Published by **Baishideng Publishing Group Inc**
7041 Koll Center Parkway, Suite 160, Pleasanton, CA 94566, USA

Telephone: +1-925-3991568

E-mail: bpgoffice@wjgnet.com

Help Desk: <https://www.f6publishing.com/helpdesk>

<https://www.wjgnet.com>

