

World Journal of *Clinical Cases*

World J Clin Cases 2024 January 16; 12(2): 236-465



EDITORIAL

- 236 Use of artificial intelligence in the field of pain medicine
Chang MC

ORIGINAL ARTICLE**Retrospective Study**

- 240 Ultrasound blood flow characteristics changes in fetal umbilical artery thrombosis: A retrospective analysis
Hong SJ, Hong LW, He XQ, Zhong XH
- 249 Electroencephalogram findings in 10 patients with post-stroke epilepsy: A retrospective study
Wen LM, Li R, Wang YL, Kong QX, Xia M
- 256 Exploration of cardiac rehabilitation nursing for elderly patients with myocardial infarction based on individualized cardiac rehabilitation
Liu HN, Gao B
- 267 Survival benefit of concurrent chemoradiotherapy for advanced ampulla of Vater cancer
Kwon CH, Seo HI, Kim DU, Han SY, Kim S, Lee NK, Hong SB, Ahn JH, Park YM, Noh BG
- 276 Utility of plasma D-dimer for diagnosis of venous thromboembolism after hepatectomy
Miyake T, Yanagimoto H, Tsugawa D, Akita M, Asakura R, Arai K, Yoshida T, So S, Ishida J, Urade T, Nanno Y, Fukushima K, Gon H, Komatsu S, Asari S, Toyama H, Kido M, Ajiki T, Fukumoto T
- 285 Lenvatinib combined with sintilimab plus transarterial chemoembolization as first-line treatment for advanced hepatocellular carcinoma
Sun SS, Guo XD, Li WD, Chen JL

Observational Study

- 293 Timing theory integrated nursing combined behavior change integrated theory of nursing on primiparous influence
He YX, Lv Y, Lan TT, Deng F, Zhang YY
- 302 Inverse relationship between platelet Akt activity and hippocampal atrophy: A pilot case-control study in patients with diabetes mellitus
Tokuda H, Hori T, Mizutani D, Hioki T, Kojima K, Onuma T, Enomoto Y, Doi T, Matsushima-Nishiwaki R, Ogura S, Iida H, Iwama T, Sakurai T, Kozawa O

Randomized Controlled Trial

- 314 Impact of continuous care on cardiac function in patients with lung cancer complicated by coronary heart disease
Gao T, Luo JL, Guo P, Hu XW, Wei XY, Hu Y

- 322 Use of cognitive-behavioral career coaching to reduce work anxiety and depression in public employees
Otu MS, Sefotho MM

META-ANALYSIS

- 335 Efficacy and safety of Yangxue Qingnao Granules in treatment of migraine: A systematic review and meta-analysis
Zhou B, Wang GS, Yao YN, Hao T, Li HQ, Cao KG

CASE REPORT

- 346 Use of MLC901 in cerebral venous sinus thrombosis: Three case reports
Arsovska AA, Venketasubramanian N
- 354 Primary biliary cholangitis presenting with granulomatous lung disease misdiagnosed as lung cancer: A case report
Feng SL, Li JY, Dong CL
- 361 Asymptomatic low-grade appendiceal mucinous neoplasm: A case report
Yao MQ, Jiang YP, Wang YY, Mou YP, Fan JX
- 367 Surgically treating a rare and asymptomatic intraductal papillary neoplasm of the bile duct: A case report
Zhu SZ, Gao ZF, Liu XR, Wang XG, Chen F
- 374 Absence of enhancement in a lesion does not preclude primary central nervous system T-cell lymphoma: A case report
Kim CS, Choi CH, Yi KS, Kim Y, Lee J, Woo CG, Jeon YH
- 383 Mental retardation, seizures and language delay caused by new SETD1B mutations: Three case reports
Ding L, Wei LW, Li TS, Chen J
- 392 Three cancers in the renal pelvis, bladder, and colon: A case report
Chen J, Huang HY, Zhou HC, Liu LX, Kong CF, Zhou Q, Fei JM, Zhu YM, Liu H, Tang YC, Zhou CZ
- 399 Severe aconite poisoning successfully treated with veno-arterial extracorporeal membrane oxygenation: A case report
Kohara S, Kamijo Y, Kyan R, Okada I, Hasegawa E, Yamada S, Imai K, Kaizaki-Mitsumoto A, Numazawa S
- 405 Chemotherapy combined with bevacizumab for small cell lung cancer with brain metastases: A case report
Yang HY, Xia YQ, Hou YJ, Xue P, Zhu SJ, Lu DR
- 412 Diagnostic challenges and individualized treatment of cervical adenocarcinoma metastases to the breast: A case report
Akers A, Read S, Feldman J, Gooden C, English DP
- 418 Subsequent bilateral acute carpal tunnel syndrome due to tophaceous infiltration: A case report
Yeoh SC, Wu WT, Shih JT, Su WC, Yeh KT

- 425 Uniportal video-assisted thoracoscopic fissureless right upper lobe anterior segmentectomy for inflammatory myofibroblastic tumor: A case report
Ahn S, Moon Y
- 431 Hybrid treatment of varied orthodontic appliances for a patient with skeletal class II and temporomandibular joint disorders: A case report and review of literature
Lu T, Mei L, Li BC, Huang ZW, Li H
- 443 Significant improvement after sensory tricks and trunk strength training for Parkinson's disease with antecollis and camptocormia: A case report
Wang JR, Hu Y
- 451 Granulomatous mastitis in a 50-year-old male: A case report and review of literature
Cui LY, Sun CP, Li YY, Liu S
- 460 Double-chambered left ventricle with a thrombus in an asymptomatic patient: A case report
Kim N, Yang IH, Hwang HJ, Sohn IS

ABOUT COVER

Editorial Board Member of *World Journal of Clinical Cases*, Xin Ye, MD, Professor, Department of Oncology, The First Affiliated Hospital of Shandong First Medical University, Jinan 250014, Shandong Province, China.
yexintaian2020@163.com

AIMS AND SCOPE

The primary aim of *World Journal of Clinical Cases* (WJCC, *World J Clin Cases*) is to provide scholars and readers from various fields of clinical medicine with a platform to publish high-quality clinical research articles and communicate their research findings online.

WJCC mainly publishes articles reporting research results and findings obtained in the field of clinical medicine and covering a wide range of topics, including case control studies, retrospective cohort studies, retrospective studies, clinical trials studies, observational studies, prospective studies, randomized controlled trials, randomized clinical trials, systematic reviews, meta-analysis, and case reports.

INDEXING/ABSTRACTING

The WJCC is now abstracted and indexed in Science Citation Index Expanded (SCIE, also known as SciSearch®), Journal Citation Reports/Science Edition, Current Contents®/Clinical Medicine, PubMed, PubMed Central, Reference Citation Analysis, China Science and Technology Journal Database, and Superstar Journals Database. The 2023 Edition of Journal Citation Reports® cites the 2022 impact factor (IF) for WJCC as 1.1; IF without journal self cites: 1.1; 5-year IF: 1.3; Journal Citation Indicator: 0.26; Ranking: 133 among 167 journals in medicine, general and internal; and Quartile category: Q4.

RESPONSIBLE EDITORS FOR THIS ISSUE

Production Editor: *Hua-Ge Yin*; Production Department Director: *Xu Guo*; Editorial Office Director: *Jin-Lei Wang*.

NAME OF JOURNAL

World Journal of Clinical Cases

ISSN

ISSN 2307-8960 (online)

LAUNCH DATE

April 16, 2013

FREQUENCY

Thrice Monthly

EDITORS-IN-CHIEF

Bao-Gan Peng, Salim Surani, Jerzy Tadeusz Chudek, George Kontogeorgos, Maurizio Serati

EDITORIAL BOARD MEMBERS

<https://www.wjgnet.com/2307-8960/editorialboard.htm>

PUBLICATION DATE

January 16, 2024

COPYRIGHT

© 2024 Baishideng Publishing Group Inc

INSTRUCTIONS TO AUTHORS

<https://www.wjgnet.com/bpg/gerinfo/204>

GUIDELINES FOR ETHICS DOCUMENTS

<https://www.wjgnet.com/bpg/GerInfo/287>

GUIDELINES FOR NON-NATIVE SPEAKERS OF ENGLISH

<https://www.wjgnet.com/bpg/gerinfo/240>

PUBLICATION ETHICS

<https://www.wjgnet.com/bpg/GerInfo/288>

PUBLICATION MISCONDUCT

<https://www.wjgnet.com/bpg/gerinfo/208>

ARTICLE PROCESSING CHARGE

<https://www.wjgnet.com/bpg/gerinfo/242>

STEPS FOR SUBMITTING MANUSCRIPTS

<https://www.wjgnet.com/bpg/GerInfo/239>

ONLINE SUBMISSION

<https://www.f6publishing.com>



Chemotherapy combined with bevacizumab for small cell lung cancer with brain metastases: A case report

Hong-Yu Yang, Yu-Qing Xia, Yu-Jia Hou, Peng Xue, Shi-Jie Zhu, Dian-Rong Lu

Specialty type: Medicine, research and experimental

Provenance and peer review: Unsolicited article; Externally peer reviewed.

Peer-review model: Single blind

Peer-review report's scientific quality classification

Grade A (Excellent): 0
Grade B (Very good): B
Grade C (Good): 0
Grade D (Fair): 0
Grade E (Poor): 0

P-Reviewer: Kong PZ, China

Received: September 29, 2023

Peer-review started: September 29, 2023

First decision: December 18, 2023

Revised: December 18, 2023

Accepted: December 26, 2023

Article in press: December 26, 2023

Published online: January 16, 2024



Hong-Yu Yang, Yu-Jia Hou, Peng Xue, Shi-Jie Zhu, Dian-Rong Lu, Department of Oncology, Wangjing Hospital, China Academy of Chinese Medical Sciences, Beijing 100102, China

Hong-Yu Yang, Department of Oncology, Tianjin University of Chinese Medicine, Tianjin 300000, China

Yu-Qing Xia, Department of Electrothermal Acupuncture, Wangjing Hospital, China Academy of Chinese Medical Sciences, Beijing 100102, China

Yu-Qing Xia, Department of Acupuncture and Moxibustion, Sihui Hospital of Traditional Chinese Medicine, Beijing 100102, China

Corresponding author: Dian-Rong Lu, Doctor, PhD, Chief Physician, Professor, Department of Oncology, Wangjing Hospital, China Academy of Chinese Medical Sciences, No. 6 Huajiaji Street, Chaoyang District, Beijing 100102, China. ludianrong@aliyun.com

Abstract

BACKGROUND

Small cell lung cancer (SCLC) is a common and aggressive subtype of lung cancer. It is characterized by rapid growth and a high mortality rate. Approximately 10% of patients with SCLC present with brain metastases at the time of diagnosis, which is associated with a median survival of 5 mo. This study aimed to summarize the effect of bevacizumab on the progression-free survival (PFS) and overall survival of patients with brain metastasis of SCLC.

CASE SUMMARY

A 62-year-old man was referred to our hospital in February 2023 because of dizziness and numbness of the right lower extremity without headache or fever for more than four weeks. The patient was diagnosed with limited-stage SCLC. He received 8 cycles of chemotherapy combined with maintenance bevacizumab therapy and achieved a PFS of over 7 mo.

CONCLUSION

The combination of bevacizumab and irinotecan effectively alleviated brain metastasis in SCLC and prolonged PFS.

Key Words: Small cell lung cancer; Bevacizumab; Brain metastasis; Antineoplastic agents; Target therapies; Immunotherapy; Radiotherapy; Case report

Core Tip: Small cell lung cancer (SCLC) accounts for approximately 13%-15% of all lung cancer patients. A five-year survival rate of less than 7 percent makes it one of the deadliest cancers. Compared to Non-Small Cell Lung Carcinoma, SCLC has a faster doubling time in the early stages and is more likely to spread widely. Therefore, 60%-70% of SCLC is diagnosed as extensive stage at initial diagnosis. SCLC cells also show a high tendency of metastasis to the central nervous system, and 10% of patients have brain metastasis at the first visit. Here, we report a patient with extensive stage-small cell lung cancer (ES-SCLC) and brain metastases who received four lines of treatment. We used bevacizumab in combination with irinotecan as a post-fourth-line therapy in an elderly man and achieved a significant partial response.

Citation: Yang HY, Xia YQ, Hou YJ, Xue P, Zhu SJ, Lu DR. Chemotherapy combined with bevacizumab for small cell lung cancer with brain metastases: A case report. *World J Clin Cases* 2024; 12(2): 405-411

URL: <https://www.wjgnet.com/2307-8960/full/v12/i2/405.htm>

DOI: <https://dx.doi.org/10.12998/wjcc.v12.i2.405>

INTRODUCTION

Small cell lung cancer (SCLC) accounts for 13%-15% of all lung cancer patients. A five-year survival rate of less than 7 percent makes it one of the deadliest cancers[1,2]. Compared to Non-Small Cell Lung Carcinoma (NSCLC), SCLC has a faster doubling time in the early stages and is more likely to spread widely. Therefore, 60%-70% of SCLC is diagnosed as extensive stage at initial diagnosis. Due to the high tendency for SCLC to metastasize to the central nervous system (CNS), 10% of patients have brain metastases on their first visit, which bodes poorly for their prognosis[3]. Here, we report a patient with extensive stage-small cell lung cancer (ES-SCLC) and brain metastases who received four lines of treatment. We used bevacizumab in combination with irinotecan as a post-fourth-line therapy in an elderly man and achieved a significant partial response.

CASE PRESENTATION

Chief complaints

Dizziness for more than four weeks.

History of present illness

Dizziness and numbness of the right lower extremity without headache or fever.

History of past illness

The patient was diagnosed with limited-stage SCLC at Peking University Cancer Hospital on August 1, 2020. With a clear diagnosis, immediately administer four cycles of carboplatin plus etoposide combined with duvalizumab. After chemotherapy, the patient's primary tumor was partially reduced in size, and a total of 30 radiotherapy sessions were administered to the primary lung cancer lesion in the right hilar region. The tumor was significantly reduced in size after chemotherapy and radiotherapy. Subsequently, the patient continued to receive preventive cranial irradiation to prevent brain metastasis. In December 2021, the patient received 12 cycles of immune maintenance therapy until lesion recurrence. The patient underwent the original chemotherapy regimen again for four cycles at Peking University Cancer Hospital from early December 2021 to February 2022, followed by eight rounds of stereotactic radiation therapy for recurrent lesions in March 2022, achieving complete remission. However, brain metastases were found, as was the case with stereotactic radiation therapy. Unfortunately, in July 2022, a new metastatic lesion was found in the right lung, and the patient received treatment with anlotinib, a novel, orally administered multi-targeting tyrosine kinase inhibitor with the main effects of anti-angiogenesis. At the end of October 2022, a brain magnetic resonance imaging (MRI) showed that the brain tumor had shrunk to 4 mm × 2 mm. On January 18, 2023, a brain MRI revealed that the tumor was 10 times larger. Immediately, anlotinib[4] was discontinued, and the patient underwent two cycles of chemotherapy with paclitaxel-albumin.

Personal and family history

He denied family history of genetic disease, history of chronic disease, history of cancer, *etc.*

Physical examination

A detailed general examination of the patient was performed and no obvious positive signs were found.

Laboratory examinations

The pro-gastrin-releasing peptide (Pro-GRP) (2023-01-01): 1161 (pg/mL).

Imaging examinations

On February 22, 2023, an MRI examination of the head revealed a metastatic tumor in the left temporal lobe, which was larger than previously noted. The tumor was a carcinoma of the right upper lung (Figure 1A and B).

FINAL DIAGNOSIS

SCLC with brain metastases.

TREATMENT

On March 2, 2023, the patient visited our hospital for treatment, and we comprehensively assessed the physical fitness, age, body surface area (weight, 60 kg; height, 168 cm; body surface area 1.67 m²), and previous treatments (Figure 2). Accordingly, the patient started chemotherapy comprising irinotecan (120 mg, intravenous infusion on days 1 and 8) combined with bevacizumab (5 mg/kg, intravenous infusion on day 1), which was repeated every 3 wk. After the second cycle of chemotherapy, dizziness and headache disappeared, and lower limb mobility improved further. The Pro-GRP (pg/mL) serum concentration immediately declined following the initiation of therapy (Figure 3), and a head MRI in other hospitals showed that the intracranial metastases were smaller than before (Figure 1C and D). Notably, the patient had almost no bone marrow suppression or diarrhea; therefore, chemotherapy was initiated on the 8th day of the 8th cycle as maintenance therapy.

OUTCOME AND FOLLOW-UP

Fortunately, the head MRI showed no significant change in the intracranial tumor compared with the previous examination in June 2023 (Figure 1E and F). The patient has had progression-free survival (PFS) for over 7 mo, and we will continue to follow up with the patient and strictly review the changes in their condition.

DISCUSSION

Patients with ES-SCLC survive only about 1 year, and about 10% of them are diagnosed with brain metastases at the first visit. Patients with brain metastases survive less than 5 mo. Currently, chemotherapy remains an effective combination treatment for patients with SCLC and brain metastases. A review of the literature by Chen *et al*[5] found that the response rate of brain metastases from SCLC to various chemotherapies ranged from 22% to 85%, with median survival of patients ranging from 3 to 9 mo. However, chemotherapy drugs cannot damage cancer cells in the CNS owing to their inability of chemotherapy drugs to pass through the blood-brain and blood-tumor barriers, which may be the reason for the high mortality of patients with SCLC with brain metastasis[6]. Our patient was treated with fifth-line irinotecan and bevacizumab, which was well tolerated and showed significant responses, particularly regarding brain metastases. This represents a significant improvement in quality of life and extends PFS beyond 7 mo.

Irinotecan for SCLC

Currently, an increasing number of clinical trials have shown that irinotecan plus cisplatin or carboplatin is effective for patients with ES-SCLC, not only with prolonged survival, but also with fewer toxic side effects and good patient tolerability. Small cell carcinomas are sensitive to chemotherapy. Chemotherapy with etoposide plus cisplatin or carboplatin (EP/EC) or irinotecan plus cisplatin or carboplatin (IP/IC) remains the current standard of care. However, most patients relapse within weeks or months of treatment, and survival is only about 10 mo[7].

Initially, the IP protocol showed some advantages in clinical trials. A multicenter, randomized phase 3 study in Japan compared the efficacy of the IP regimen to the EP regimen in patients with ES-SCLC. The study was stopped early due to significant differences in outcomes between the two groups at the interim analysis. The results showed that among these 154 patients, median survival was 12.8 mo in the IP group compared to 9.4 mo in the EP group ($P = 0.002$), and 2-year survival was 19.5% in the IP group compared to 5.2% in the EP group. The experiment proves that the IP regimen can prolong life better than the EP regimen[7]. Therefore, in this trial, irinotecan in combination with Cisplatin performed well and was a more attractive option for patients with ES-SCLC.

Hermes *et al*[8] conducted a study comparing IC with oral EC. Patients with SCLC were randomly assigned to receive IC or EC. Of the 209 patients included in the analysis, median survival was 8.5 mo for IC and 7.1 mo for EC. One-year survival was 34% in the IC arm and 24% in the EC arm. The incidence of grade 3 or 4 diarrhea was higher in the IC group. The trial concluded that IC Prolongs Survival in Patients with Small Cell Carcinoma. These two clinical trials demonstrated the efficacy of irinotecan plus cisplatin or carboplatin.



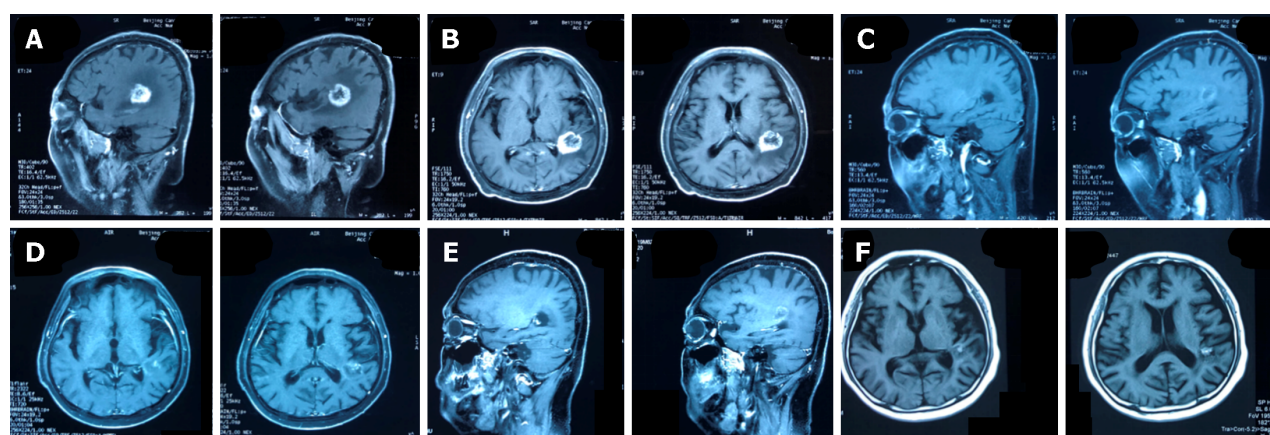

DOI: 10.12998/wjcc.v12.i2.405 Copyright ©The Author(s) 2024.

Figure 1 On February 22, 2023, the patient's magnetic resonance imaging showed large metastatic lesions in the left temporal lobe and the upper lobe of the right lung. In June 2023, the patient came to our hospital to receive two cycles of irinotecan and bevacizumab, and the magnetic resonance imaging (MRI) of the head examined in other hospitals showed a significant shrinkage of intracranial metastases compared to the previous one. In August 2023, the intracranial metastases were again slightly reduced. A and B: Brain MRI examination T1 weighted image in sagittal plane and cross section showing two lumps in the brain parenchyma, February 22, 2023; C and D: Head MRI examination T1 weighted image showing intracranial metastases significantly response was seen clinically after 6 chemotherapy in the corresponding position, June, 2023; E and F: The intracranial metastasis was again slightly reduced, late August, 2023.



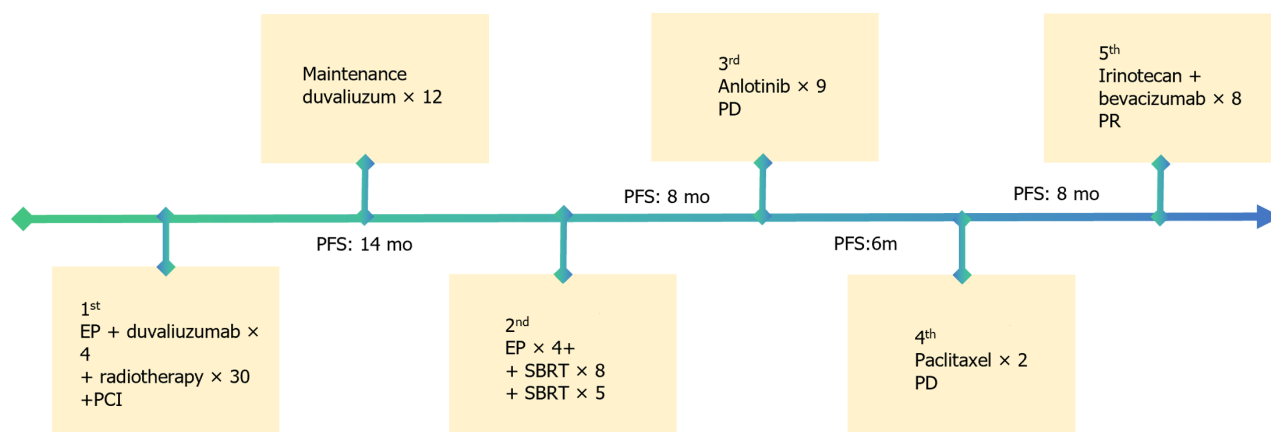

DOI: 10.12998/wjcc.v12.i2.405 Copyright ©The Author(s) 2024.

Figure 2 Patient's treatment history. PD: Progressive disease; PR: Partial response; SBRT: Stereotactic body radiotherapy; PCI: Preventive cranial irradiation; EP: Etoposide plus cisplatin; PFS: Progression-free survival.

Bevacizumab for SCLC

Angiogenesis is an important process in tumorigenesis and progression. Inhibition of angiogenesis has been proven to be an effective strategy in the treatment of several kinds of tumors. Vascular endothelial growth factor (VEGF) is the most important angiogenic protein and is overexpressed in SCLC[9]. As a result, VEGF is elevated in most tumors, including lung cancer. The increased expression of VEGF in SCLC, which means an increased number of new blood vessels, may be one of the reasons for the poor prognosis of SCLC[10,11]. Bevacizumab, the first antiangiogenic drug approved by the United States Food and Drug Administration, is a humanized monoclonal antibody to VEGF. It can bind to VEGF-A isoforms to prevent the interaction between VEGF-A and VEGFR, thereby inhibiting the activation of the VEGF signaling pathway that promotes angiogenesis. Bevacizumab blocks blood vessel growth and promotes the delivery of cytotoxic chemotherapy[10,12-16]. Although bevacizumab monotherapy for SCLC has not shown a significant increase in survival in clinical trials, several studies have shown that bevacizumab in combination with chemotherapy can achieve good results.

A single-arm phase II study enrolled 72 patients with ES-SCLC who received IP in combination with bevacizumab. The results showed higher PFS and overall survival (OS) times compared to results with the same chemotherapy regimen without bevacizumab in the United States: an overall response rate of 75% and a PFS of 7.0 mo, medium OS was 11.6 mo [17].

Another multicenter phase II study of bevacizumab plus IP in previously untreated patients with ES-SCLC showed a median OS of 12.1 mo; 1- and 2-year OS rates were 51% and 14%, respectively. This study shows that IP in combination with bevacizumab can provide better results than chemotherapy alone[18].

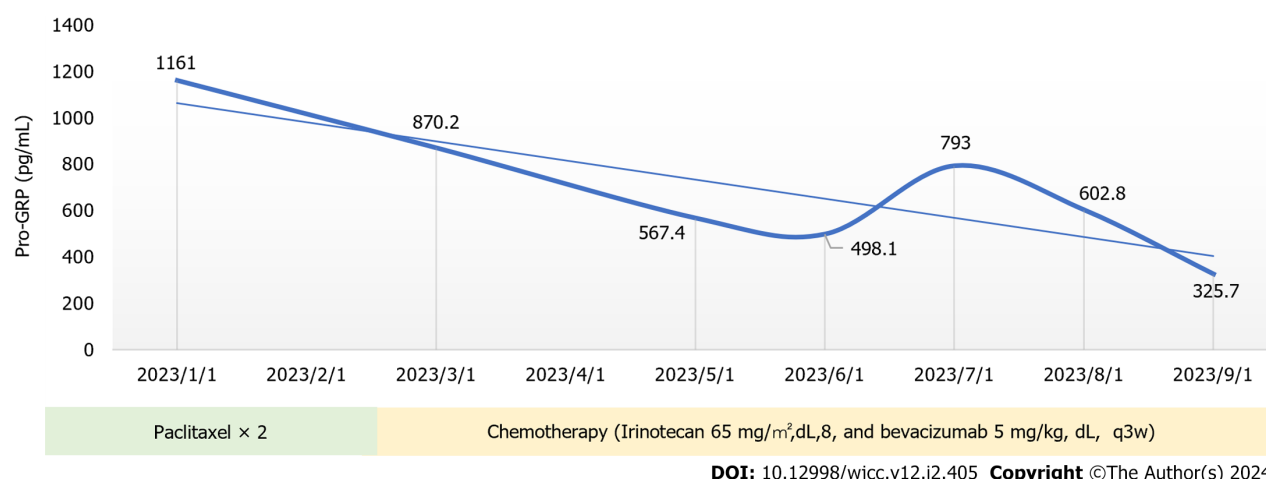

Figure 3 Changes in pro-gastrin-releasing peptide. Pro-GRP: Pro-gastrin-releasing peptide.

A randomized phase II-III study of bevacizumab plus EP in patients with ES-SCLC who had not received antitumor therapy evaluated the efficacy and safety of bevacizumab after induction chemotherapy. The 74 patients were randomly assigned to the EP group and the EP plus bevacizumab group. At the end of the fourth cycle, there was no significant difference between the two groups. Therefore, combination therapy with bevacizumab after chemotherapy does not improve the prognosis of patients with ES-SCLC[19].

In addition, bevacizumab is safe in brain metastases and is approved for the treatment of nonsquamous NSCLC[20,21]. All of the above experiments are demonstrated the efficacy of bevacizumab in combination with chemotherapy.

Chemotherapy for brain metastases of SCLC

Although studies using systemic chemotherapy have shown improved response and survival rates in patients with SCLC, most of these studies did not conduct a separate subgroup analysis of patients with brain metastases or the number of enrolled patients with brain metastasis was relatively small. most of these studies did not conduct a separate subgroup analysis of patients with brain metastases or the number of enrolled patients with brain metastasis was relatively small. Chen *et al*[5] reviewed 8 articles analyzing the effects of chemotherapy on brain metastasis and included 14 patients treated in their study and found that the response of brain metastases ranged from 22% to 85%. Multiple clinical studies have demonstrated that the blood-brain barrier (BBB) is often disrupted by brain metastasis, making it permeable to anticancer drugs. Additionally, contemporary anticancer drugs, such as irinotecan, carboplatin, and bevacizumab, have been shown to penetrate the BBB more effectively and exhibit greater anticancer activity[22].

CONCLUSION

Currently, chemotherapy remains the standard of care for first- and second-line treatment of SCLC. The above experiments proved that IP regimen may have better therapeutic effect on ES-SCLC. There is also a benefit of combining bevacizumab with chemotherapy. In this case, the combination of irinotecan and bevacizumab, with maintenance treatment, achieved a PFS of over 7 mo. The patient tolerated the treatment well, suggesting that irinotecan combined with bevacizumab may be a promising treatment for brain metastases of SCLC. However, there are few large randomized controlled trials of small-cell carcinoma combined with brain metastases, and each patient has a different tolerability profile. In the clinical setting, systematic evaluation of patients is needed to determine the most appropriate treatment, further clinical trials are needed to confirm its efficacy.

FOOTNOTES

Author contributions: Yang HY drafted the manuscript; Xia YQ and Hou YJ reviewed the literature and participated in drafting the manuscript; Xue P and Zhu SJ and Lu DR revised the manuscript for important intellectual content; All authors have approved the final manuscript.

Supported by Yu-Qing Xia Famous Old Chinese Medicine Heritage Workshop of “3+3” Project of Traditional Chinese Medicine Heritage in Beijing, Jing Zhong Yi Ke Zi (2021), No. 73; National Natural Science Foundation of China, No. 81973640; Nursery Program of Wangjing Hospital, Chinese Academy of Traditional Chinese Medicine, No. WJYY-YJKT-2022-05; China Academy of Traditional Chinese Medicine Wangjing Hospital High-Level Chinese Medicine Hospital Construction Project Chinese Medicine Clinical Evidence-Based Research: The Evidence-Based Research of Electrothermal Acupuncture for Relieving Cancer-Related Fatigue in Patients With Malignant Tumor, No. WYYY-XZKT-2023-20.

Informed consent statement: The patient signed an informed consent form before receiving treatment and agreed to publish the case.

Conflict-of-interest statement: All the authors report no relevant conflicts of interest for this article.

CARE Checklist (2016) statement: The authors have read CARE Checklist (2016), and the manuscript was prepared and revised according to CARE Checklist (2016).

Open-Access: This article is an open-access article that was selected by an in-house editor and fully peer-reviewed by external reviewers. It is distributed in accordance with the Creative Commons Attribution NonCommercial (CC BY-NC 4.0) license, which permits others to distribute, remix, adapt, build upon this work non-commercially, and license their derivative works on different terms, provided the original work is properly cited and the use is non-commercial. See: <https://creativecommons.org/Licenses/by-nc/4.0/>

Country/Territory of origin: China

ORCID number: Hong-Yu Yang 0009-0007-3913-4451; Dian-Rong Lu 0009-0005-4964-256X.

S-Editor: Li L

L-Editor: A

P-Editor: Chen YX

REFERENCES

- 1 **Gazdar AF**, Bunn PA, Minna JD. Small-cell lung cancer: what we know, what we need to know and the path forward. *Nat Rev Cancer* 2017; **17**: 725-737 [PMID: 29077690 DOI: 10.1038/nrc.2017.87]
- 2 **Siegel RL**, Miller KD, Fuchs HE, Jemal A. Cancer statistics, 2022. *CA Cancer J Clin* 2022; **72**: 7-33 [PMID: 35020204 DOI: 10.3322/caac.21708]
- 3 **Lukas RV**, Gondi V, Kamson DO, Kumthekar P, Salgia R. State-of-the-art considerations in small cell lung cancer brain metastases. *Oncotarget* 2017; **8**: 71223-71233 [PMID: 29050358 DOI: 10.18632/oncotarget.19333]
- 4 **Cheng Y**, Wang Q, Li K, Shi J, Wu L, Han B, Chen G, He J, Wang J, Qin H, Li X. Anlotinib for patients with small cell lung cancer and baseline liver metastases: A post hoc analysis of the ALTER 1202 trial. *Cancer Med* 2022; **11**: 1081-1087 [PMID: 34939373 DOI: 10.1002/cam4.4507]
- 5 **Chen G**, Huynh M, Chen A, Fehrenbacher L, Gandara D, Lau D. Chemotherapy for brain metastases in small-cell lung cancer. *Clin Lung Cancer* 2008; **9**: 35-38 [PMID: 18282356 DOI: 10.3816/CLC.2008.n.006]
- 6 **Zhu Y**, Cui Y, Zheng X, Zhao Y, Sun G. Small-cell lung cancer brain metastasis: From molecular mechanisms to diagnosis and treatment. *Biochim Biophys Acta Mol Basis Dis* 2022; **1868**: 166557 [PMID: 36162624 DOI: 10.1016/j.bbdis.2022.166557]
- 7 **Noda K**, Nishiwaki Y, Kawahara M, Negoro S, Sugiura T, Yokoyama A, Fukuoka M, Mori K, Watanabe K, Tamura T, Yamamoto S, Saijo N; Japan Clinical Oncology Group. Irinotecan plus cisplatin compared with etoposide plus cisplatin for extensive small-cell lung cancer. *N Engl J Med* 2002; **346**: 85-91 [PMID: 11784874 DOI: 10.1056/NEJMoa003034]
- 8 **Hermes A**, Bergman B, Bremnes R, Ek L, Fluge S, Sederholm C, Sundström S, Thøning L, Vilsvik J, Aasebø U, Sørensen S. Irinotecan plus carboplatin versus oral etoposide plus carboplatin in extensive small-cell lung cancer: a randomized phase III trial. *J Clin Oncol* 2008; **26**: 4261-4267 [PMID: 18779613 DOI: 10.1200/JCO.2007.15.7545]
- 9 **Ferrara N**, Gerber HP, LeCouter J. The biology of VEGF and its receptors. *Nat Med* 2003; **9**: 669-676 [PMID: 12778165 DOI: 10.1038/nm0603-669]
- 10 **Lucchi M**, Mussi A, Fontanini G, Faviana P, Ribecchini A, Angeletti CA. Small cell lung carcinoma (SCLC): the angiogenic phenomenon. *Eur J Cardiothorac Surg* 2002; **21**: 1105-1110 [PMID: 12048093 DOI: 10.1016/S1010-7940(02)00112-4]
- 11 **Stefanou D**, Batistatou A, Arkoumani E, Ntzani E, Agnantis NJ. Expression of vascular endothelial growth factor (VEGF) and association with microvessel density in small-cell and non-small-cell lung carcinomas. *Histol Histopathol* 2004; **19**: 37-42 [PMID: 14702169 DOI: 10.14670/HH-19.37]
- 12 **Sandler A**, Gray R, Perry MC, Brahmer J, Schiller JH, Dowlati A, Lilienbaum R, Johnson DH. Paclitaxel-carboplatin alone or with bevacizumab for non-small-cell lung cancer. *N Engl J Med* 2006; **355**: 2542-2550 [PMID: 17167137 DOI: 10.1056/NEJMoa061884]
- 13 **Cremolini C**, Loupakis F, Antoniotti C, Lupi C, Sensi E, Lonardi S, Mezi S, Tomasello G, Ronzoni M, Zaniboni A, Tonini G, Carlomagno C, Allegri G, Chiara S, D'Amico M, Granetto C, Cazzaniga M, Boni L, Fontanini G, Falcone A. FOLFOXIRI plus bevacizumab versus FOLFIRI plus bevacizumab as first-line treatment of patients with metastatic colorectal cancer: updated overall survival and molecular subgroup analyses of the open-label, phase 3 TRIBE study. *Lancet Oncol* 2015; **16**: 1306-1315 [PMID: 26338525 DOI: 10.1016/S1470-2045(15)00122-9]
- 14 **Ruan G**, Ye L, Liu G, An J, Sehoul J, Sun P. The role of bevacizumab in targeted vascular endothelial growth factor therapy for epithelial ovarian cancer: an updated systematic review and meta-analysis. *Onco Targets Ther* 2018; **11**: 521-528 [PMID: 29416352 DOI: 10.2147/OTT.S155581]
- 15 **Horn L**, Bernardo P, Sandler A, Wagner H, Levitan N, Levitt ML, Johnson DH. A phase II study of paclitaxel + etoposide + cisplatin + concurrent radiation therapy for previously untreated limited stage small cell lung cancer (E2596): a trial of the Eastern Cooperative Oncology Group. *J Thorac Oncol* 2009; **4**: 527-533 [PMID: 19240650 DOI: 10.1097/JTO.0b013e31819c7daf]
- 16 **Spigel DR**, Townley PM, Waterhouse DM, Fang L, Adiguzel I, Huang JE, Karlin DA, Faoro L, Scappaticci FA, Socinski MA. Randomized phase II study of bevacizumab in combination with chemotherapy in previously untreated extensive-stage small-cell lung cancer: results from the SALUTE trial. *J Clin Oncol* 2011; **29**: 2215-2222 [PMID: 21502556 DOI: 10.1200/JCO.2010.29.3423]
- 17 **Ready NE**, Dudek AZ, Pang HH, Hodgson LD, Graziano SL, Green MR, Vokes EE. Cisplatin, irinotecan, and bevacizumab for untreated extensive-stage small-cell lung cancer: CALGB 30306, a phase II study. *J Clin Oncol* 2011; **29**: 4436-4441 [PMID: 21969504 DOI: 10.1200/JCO.2010.29.3423]

- 10.1200/JCO.2011.35.6923]
- 18 **Spigel DR**, Greco FA, Zubkus JD, Murphy PB, Saez RA, Farley C, Yardley DA, Burris HA 3rd, Hainsworth JD. Phase II trial of irinotecan, carboplatin, and bevacizumab in the treatment of patients with extensive-stage small-cell lung cancer. *J Thorac Oncol* 2009; **4**: 1555-1560 [PMID: 19875975 DOI: 10.1097/JTO.0b013e3181bbc540]
- 19 **Pujol JL**, Lavole A, Quoix E, Molinier O, Souquet PJ, Barlesi F, Le Caer H, Moro-Sibilot D, Fournel P, Oster JP, Chatellain P, Barre P, Jeannin G, Mourlanette P, Derollez M, Herman D, Renault A, Dayen C, Lamy PJ, Langlais A, Morin F, Zalcman G; French Cooperative Thoracic Intergroup (IFCT). Randomized phase II-III study of bevacizumab in combination with chemotherapy in previously untreated extensive small-cell lung cancer: results from the IFCT-0802 trial†. *Ann Oncol* 2015; **26**: 908-914 [PMID: 25688059 DOI: 10.1093/annonc/mdv065]
- 20 **Tiseo M**, Boni L, Ambrosio F, Camerini A, Baldini E, Cinieri S, Brighenti M, Zanelli F, Defraia E, Chiari R, Dazzi C, Tibaldi C, Turolla GM, D'Alessandro V, Zilembo N, Trolese AR, Grossi F, Riccardi F, Ardizzoni A. Italian, Multicenter, Phase III, Randomized Study of Cisplatin Plus Etoposide With or Without Bevacizumab as First-Line Treatment in Extensive-Disease Small-Cell Lung Cancer: The GOIRC-AIFA FARM6PMFJM Trial. *J Clin Oncol* 2017; **35**: 1281-1287 [PMID: 28135143 DOI: 10.1200/JCO.2016.69.4844]
- 21 **Zustovich F**, Ferro A, Lombardi G, Farina P, Zagonel V. Bevacizumab-Based Therapy for Patients with Brain Metastases from Non-Small-Cell Lung Cancer: Preliminary Results. *Chemotherapy* 2014; **60**: 294-299 [PMID: 25999127 DOI: 10.1159/000376605]
- 22 **Gerstner ER**, Fine RL. Increased permeability of the blood-brain barrier to chemotherapy in metastatic brain tumors: establishing a treatment paradigm. *J Clin Oncol* 2007; **25**: 2306-2312 [PMID: 17538177 DOI: 10.1200/JCO.2006.10.0677]



Published by **Baishideng Publishing Group Inc**
7041 Koll Center Parkway, Suite 160, Pleasanton, CA 94566, USA

Telephone: +1-925-3991568

E-mail: bpgoffice@wjgnet.com

Help Desk: <https://www.f6publishing.com/helpdesk>

<https://www.wjgnet.com>

