

World Journal of *Clinical Cases*

World J Clin Cases 2024 March 26; 12(9): 1549-1713



Contents

Thrice Monthly Volume 12 Number 9 March 26, 2024

EDITORIAL

- 1549 Multidisciplinary approach toward enhanced recovery after surgery for total knee arthroplasty improves outcomes

Nag DS, Swain A, Sahu S, Sahoo A, Wadhwa G

- 1555 Using clinical cases to guide healthcare

Colwill M, Baillie S, Pollok R, Poullis A

ORIGINAL ARTICLE

Retrospective Study

- 1560 Analysis of the causes of primary revision after unicompartmental knee arthroplasty: A case series

Zhao JL, Jin X, Huang HT, Yang WY, Li JH, Luo MH, Liu J, Pan JK

- 1569 Efficacy and safety of minimally invasive laparoscopic surgery under general anesthesia for ovarian cancer

Qin X, Chen C, Liu Y, Hua XH, Li JY, Liang MJ, Wu F

- 1578 Factors influencing Frey syndrome after parotidectomy with acellular dermal matrix

Chai XD, Jiang H, Tang LL, Zhang J, Yue LF

Clinical Trials Study

- 1585 Allogeneic mesenchymal stem cells may be a viable treatment modality in cerebral palsy

Boyalı O, Kabatas S, Civelek E, Özdemir O, Bahar-Ozdemir Y, Kaplan N, Savrunlu EC, Karaöz E

Observational Study

- 1597 Clinical characteristics of acute non-varicose upper gastrointestinal bleeding and the effect of endoscopic hemostasis

Wang XJ, Shi YP, Wang L, Li YN, Xu LJ, Zhang Y, Han S

Clinical and Translational Research

- 1606 Construction of the underlying circRNA-miRNA-mRNA regulatory network and a new diagnostic model in ulcerative colitis by bioinformatics analysis

Yuan YY, Wu H, Chen QY, Fan H, Shuai B

- 1622 Exploring the autophagy-related pathogenesis of active ulcerative colitis

Gong ZZ, Li T, Yan H, Xu MH, Lian Y, Yang YX, Wei W, Liu T

CASE REPORT

- 1634 Low-molecular-weight heparin and preeclampsia — does the sword cut both ways? Three case reports and review of literature

Shan D, Li T, Tan X, Hu YY

- 1644** Pulmonary alveolar proteinosis induced by X-linked agammaglobulinemia: A case report
Zhang T, Li M, Tan L, Li X
- 1649** Gradient inflammation in the pancreatic stump after pancreaticoduodenectomy: Two case reports and review of literature
Wang TG, Tian L, Zhang XL, Zhang L, Zhao XL, Kong DS
- 1660** Low interleukin-10 level indicates a good prognosis in *Salmonella enterica* serovar typhimurium-induced pediatric hemophagocytic lymphohistiocytosis: A case report
Chen YY, Xu XZ, Xu XJ
- 1669** Multi-systemic melioidosis in a patient with type 2 diabetes in non-endemic areas: A case report and review of literature
Ni HY, Zhang Y, Huang DH, Zhou F
- 1677** Endoscopic ultrasound-guided tissue sampling induced pancreatic duct leak resolved by the placement of a pancreatic stent: A case report
Kim KH, Park CH, Cho E, Lee Y
- 1685** Upadacitinib for refractory ulcerative colitis with primary nonresponse to infliximab and vedolizumab: A case report
Xu X, Jiang JW, Lu BY, Li XX
- 1691** Exogenous insulin autoimmune syndrome: A case report and review of literature
Xu LL, Chen JX, Cheng JP, Luo N
- 1698** Unexplained fetal tachycardia: A case report
Wang H, Duan RZ, Bai XJ, Zhang BT, Wang J, Song WX
- 1704** Challenging anticoagulation therapy for multiple primary malignant tumors combined with thrombosis: A case report and review of literature
Chen JX, Xu LL, Cheng JP, Xu XH

LETTER TO THE EDITOR

- 1712** Epinephrine also acts on beta cells and insulin secretion
Zabulienė L, Ilias I

ABOUT COVER

Peer Reviewer of *World Journal of Clinical Cases*, Luca Mezzetto, MD, Surgeon, Department of Vascular Surgery, University Hospital of Verona, Verona 37126, Italy. luca.mezzetto@aovr.veneto.it

AIMS AND SCOPE

The primary aim of *World Journal of Clinical Cases* (WJCC, *World J Clin Cases*) is to provide scholars and readers from various fields of clinical medicine with a platform to publish high-quality clinical research articles and communicate their research findings online.

WJCC mainly publishes articles reporting research results and findings obtained in the field of clinical medicine and covering a wide range of topics, including case control studies, retrospective cohort studies, retrospective studies, clinical trials studies, observational studies, prospective studies, randomized controlled trials, randomized clinical trials, systematic reviews, meta-analysis, and case reports.

INDEXING/ABSTRACTING

The WJCC is now abstracted and indexed in Science Citation Index Expanded (SCIE, also known as SciSearch®), Journal Citation Reports/Science Edition, Current Contents®/Clinical Medicine, PubMed, PubMed Central, Reference Citation Analysis, China Science and Technology Journal Database, and Superstar Journals Database. The 2023 Edition of Journal Citation Reports® cites the 2022 impact factor (IF) for WJCC as 1.1; IF without journal self cites: 1.1; 5-year IF: 1.3; Journal Citation Indicator: 0.26; Ranking: 133 among 167 journals in medicine, general and internal; and Quartile category: Q4.

RESPONSIBLE EDITORS FOR THIS ISSUE

Production Editor: Zi-Hang Xu, Production Department Director: Xiang Li, Cover Editor: Jin-Lai Wang.

NAME OF JOURNAL

World Journal of Clinical Cases

ISSN

ISSN 2307-8960 (online)

LAUNCH DATE

April 16, 2013

FREQUENCY

Thrice Monthly

EDITORS-IN-CHIEF

Bao-Gan Peng, Salim Surani, Jerzy Tadeusz Chudek, George Kontogeorgos, Maurizio Serati

EDITORIAL BOARD MEMBERS

<https://www.wjgnet.com/2307-8960/editorialboard.htm>

PUBLICATION DATE

March 26, 2024

COPYRIGHT

© 2024 Baishideng Publishing Group Inc

INSTRUCTIONS TO AUTHORS

<https://www.wjgnet.com/bpg/gerinfo/204>

GUIDELINES FOR ETHICS DOCUMENTS

<https://www.wjgnet.com/bpg/GerInfo/287>

GUIDELINES FOR NON-NATIVE SPEAKERS OF ENGLISH

<https://www.wjgnet.com/bpg/gerinfo/240>

PUBLICATION ETHICS

<https://www.wjgnet.com/bpg/GerInfo/288>

PUBLICATION MISCONDUCT

<https://www.wjgnet.com/bpg/gerinfo/208>

ARTICLE PROCESSING CHARGE

<https://www.wjgnet.com/bpg/gerinfo/242>

STEPS FOR SUBMITTING MANUSCRIPTS

<https://www.wjgnet.com/bpg/GerInfo/239>

ONLINE SUBMISSION

<https://www.f6publishing.com>



Multi-systemic melioidosis in a patient with type 2 diabetes in non-endemic areas: A case report and review of literature

Huan-Yu Ni, Ying Zhang, Dong-Hai Huang, Feng Zhou

Specialty type: Infectious diseases

Provenance and peer review:

Unsolicited article; Externally peer reviewed.

Peer-review model: Single blind

Peer-review report's scientific quality classification

Grade A (Excellent): 0

Grade B (Very good): B

Grade C (Good): 0

Grade D (Fair): D, D

Grade E (Poor): 0

P-Reviewer: Ebrahimifar M, Iran; Mandal P, India

Received: November 8, 2023

Peer-review started: November 8, 2023

First decision: December 12, 2023

Revised: January 5, 2024

Accepted: February 25, 2024

Article in press: February 25, 2024

Published online: March 26, 2024



Huan-Yu Ni, Feng Zhou, Department of Endocrinology, Puren Hospital, Wuhan University of Science and Technology, Wuhan 430080, Hubei Province, China

Huan-Yu Ni, School of Medicine, Wuhan University of Science and Technology, Wuhan 430080, Hubei Province, China

Ying Zhang, Department of Critical Care Medicine, Zhongnan Hospital of Wuhan University, Wuhan 430071, Hubei Province, China

Dong-Hai Huang, Department of Rheumatology and Immunology, Puren Hospital, Wuhan University of Science and Technology, Wuhan 430080, Hubei Province, China

Corresponding author: Feng Zhou, MD, Doctor, Department of Endocrinology, Puren Hospital, Wuhan University of Science and Technology, No. 1 Benxi Road, Qianshan District, Wuhan 430080, Hubei Province, China. przhoufeng@sina.com

Abstract

BACKGROUND

Melioidosis, an infectious disease caused by *Burkholderia pseudomallei* (*B. pseudomallei*), occurs endemically in Southeast Asia and Northern Australia and is a serious opportunistic infection associated with a high mortality rate.

CASE SUMMARY

A 58-year-old woman presented with scattered erythema on the skin of her limbs, followed by fever and seizures. *B. pseudomallei* was isolated successively from the patient's urine, blood, and pus. Magnetic resonance imaging showed abscess formation involving the right forehead and the right frontal region. Subsequently, abscess resection and drainage were performed. The patient showed no signs of relapse after 4 months of follow-up visits post-treatment.

CONCLUSION

We present here a unique case of multi-systemic melioidosis that occurs in non-endemic regions in a patient who had no recent travel history. Hence, it is critical to enhance awareness of melioidosis in non-endemic regions.

Key Words: Melioidosis; *Burkholderia pseudomallei*; Endemic; Diabetes; Case report

©The Author(s) 2024. Published by Baishideng Publishing Group Inc. All rights reserved.

Core Tip: This case describes a patient with no history of travel to melioidosis-endemic areas, who accidentally contracted *Burkholderia pseudomallei* (*B. pseudomallei*) due to trauma caused by a fall in a non-endemic area, leading to a multi-system melioidosis. This case is beneficial in enhancing the understanding of melioidosis, and suggests that *B. pseudomallei* could emerge in other non-endemic regions with climate change.

Citation: Ni HY, Zhang Y, Huang DH, Zhou F. Multi-systemic melioidosis in a patient with type 2 diabetes in non-endemic areas: A case report and review of literature. *World J Clin Cases* 2024; 12(9): 1669-1676

URL: <https://www.wjgnet.com/2307-8960/full/v12/i9/1669.htm>

DOI: <https://dx.doi.org/10.12998/wjcc.v12.i9.1669>

INTRODUCTION

Melioidosis is an endemic disease caused by *Burkholderia pseudomallei* (*B. pseudomallei*), which is mainly in tropical and sub-tropical areas, such as Southeast Asia, Northern Australia, and India, and is extremely rare in temperate regions[1-3]. *B. pseudomallei* is an environmental saprophyte found in soil, surface water, and groundwater[4]. Humans are likely infected through contaminated scratches and abrasions or the occasional aspiration of fresh water. Infections typically occur in the epidemic areas; sporadic cases are very rare, and melioidosis reported in other areas is essentially from imported cases of travelers or immigrants[5]. The most significant risk factors of melioidosis include diabetes, excessive alcohol use, chronic lung disease, chronic renal disease, thalassemia, immunosuppressive therapy, and cancer[6,7]. Melioidosis has been dubbed “the Great Imitator” given the absence of specific clinical features. Clinical and laboratory diagnoses of melioidosis are challenging[7,8]. Although melioidosis is a serious opportunistic infection, the mortality rate is very high [7,9,10]. Timely diagnosis and treatment are key to reducing the mortality rate.

Herein, we report the clinical details of a patient with multi-systemic melioidosis caused by *B. pseudomallei* in Wuhan, Hubei Province of China, which is a non-endemic region.

CASE PRESENTATION

Chief complaints

The patient was admitted due to a 6-d history of fever.

History of present illness

Twenty days after the incident, the patient experienced painful erythematous swelling of the bilateral lesser thenar and erythema on her limbs (Figure 1). She was diagnosed with undifferentiated connective tissue disease because of limb skin erythema, left knee joint pain, and positive Sjogren’s syndrome antigen B antibody. She began taking 30 mg prednisone daily for treatment. About 3 wk after prednisone therapy, the patient presented with chills, fever, headaches, frequent mic-turition, and other uncomfortable symptoms, with the highest temperature reaching 39.2 °C. Despite oral antibiotic therapy with 0.5 g amoxicillin (Amoxil) three times daily, the fever and headache did not subside.

History of past illness

She has had type 2 diabetes for more than 5 years, with no chronic kidney dysfunction or blood system diseases, among other conditions.

Physical examination

Upon examination, the patient was afebrile (body temperature: 36.5 °C), but generally unwell. The patient had a small erythematous patch with tenderness on the right forehead. Pathological examination revealed a frontal lobe abscess of brain (Figure 2). She was hemodynamically stable, and the results of her respiratory and cardiovascular examinations were perfectly normal. Her abdomen was soft, with no hepatosplenomegaly. She had scattered skin rashes on her limbs. The result of her neurological examination was normal.

Laboratory examinations

Blood biochemistry revealed elevated C-reactive protein (CRP) and erythrocyte sedimentation rate and normal white cell count and neutrophils. However, the red and white blood cell counts were positive in urine sediment analysis (Table 1).

Imaging examinations

Head computed tomography (CT) measurements were normal (Figure 3A). Brain magnetic resonance imaging (MRI) showed a T2-weighted-fluid-attenuated inversion recovery (Figure 3B) signal that was slightly hyperintense, involving the right frontal region with a 7.6 mm × 33 mm strip, suggesting subdural hematoma. The right frontal skin showed swelling (Figure 3C). A second brain MRI was performed 1 wk after the first one and showed that the subdural hema-

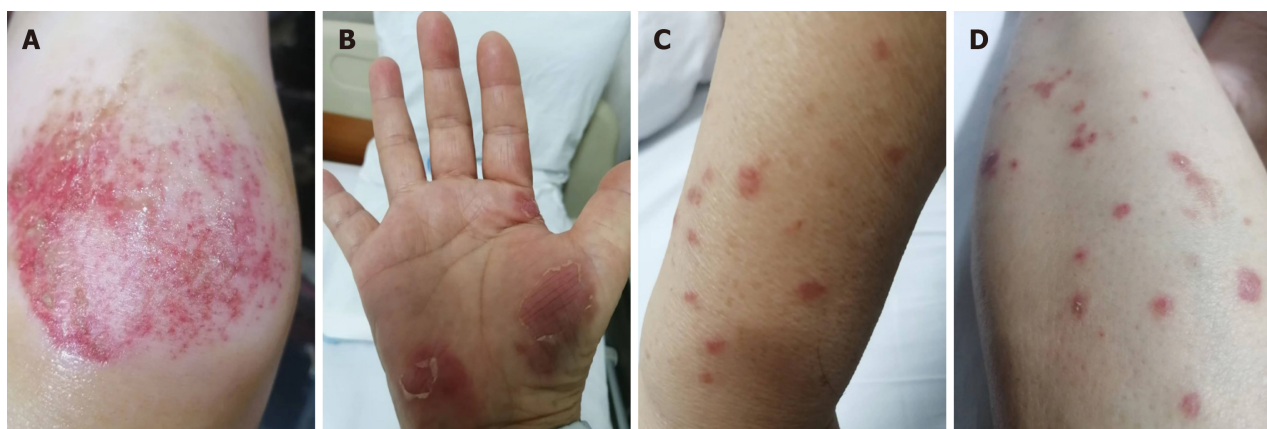

Figure 1 The patient developed dry asymmetric lesions on her limbs. A: Knee joint; B: Bilateral lesser thenar; C and D: Limbs.

toma and subcutaneous swelling at the right frontal region worsened (Figure 3).

FINAL DIAGNOSIS

Multi-systemic melioidosis; type 2 diabetes.

TREATMENT

Blood and urine cultures were performed on the 2nd day of admission. On the 3rd day of admission, the patient presented with sudden loss of consciousness and generalized seizure for a few seconds. The patient was diagnosed with epileptic seizure and treated with diazepam. On the 5th day of admission, blood and urine cultures revealed a gram-negative bacillus, *B. pseudomallei*, which is sensitive to ceftazidime, levofloxacin, cotrimoxazole, and meropenem. Ceftazidime (2 g every 8 h) was given according to the drug sensitivity test. The patient's fever resolved, and the rashes gradually subsided after therapy. After 1 wk of ceftazidime treatment, the patient again developed high fever (highest recorded temperature: 39.0 °C). Ceftazidime was discontinued and replaced with meropenem. The patient was treated with incision and drainage of the subcutaneous abscess in the right frontal region (Figure 4).

OUTCOME AND FOLLOW-UP

The patient showed no signs of relapse at the 4-month follow-up visit.

DISCUSSION

Melioidosis is regarded endemic to Southeast Asia and Northern Australia. In China, melioidosis often occurs in the southern areas, namely Hainan, Guangdong, Guangxi, and Fujian[11], and is very rare in other parts of China. Most of the sporadic cases reported in other parts of China are of patients with a travel history of endemic melioidosis. Although it is an endemic disease, melioidosis is a life-threatening disease caused by *B. pseudomallei*. Our patient presented multi-systemic involvement including the skin and soft tissue, genitourinary system, and central nervous system (CNS).

Cutaneous melioidosis (CM) has rarely been described compared with other systemic melioidosis[12]. CM may be a primary cutaneous infection or a disseminated secondary skin infection[13]. The common presentations of CM include ulcers, skin abscesses, single pustules, crusted erythematous lesions, and dry asymmetric erythematous flat lesions[13, 14]. CM is often misdiagnosed as other diseases in non-endemic areas, because the skin manifestations and histologic results of CM are non-specific[15,16]. The dry asymmetric erythematous flat lesions in this patient were considered the main evidence for the diagnosis of undifferentiated tissue disease. The risk factors of melioidosis includes diabetes mellitus, excessive alcohol consumption, liver disease, chronic lung disease, chronic kidney disease, and steroid use[5,7,17-19]. Melioidosis patients with known diabetes have poor diabetic control and show a stunted *B. pseudomallei*-specific cellular response during acute illness compared with those without diabetes[20]. Uncontrolled blood sugar and steroid therapy are also important risk factors for the spread of melioidosis[19]. This patient showed typical melioidosis skin lesions such as painful erythematous swelling of the bilateral lesser thenar and erythema on the limbs, but the patient's condition was aggravated by misdiagnosis, diabetes, and steroid therapy.

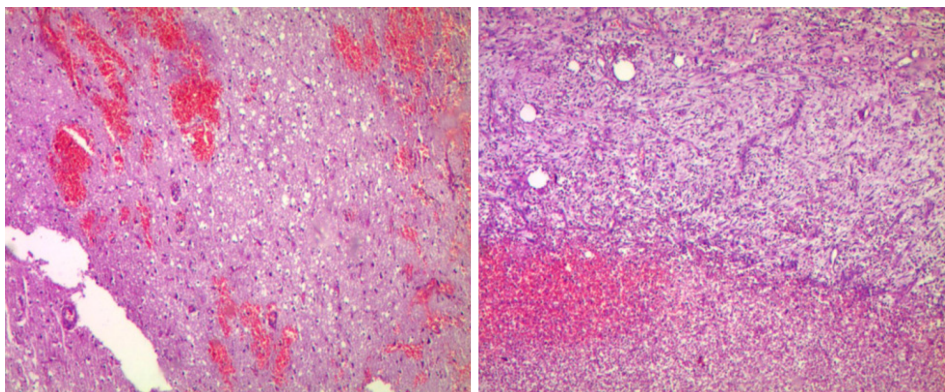

Figure 2 Pathological results of the patient's frontal lobe brain abscess.

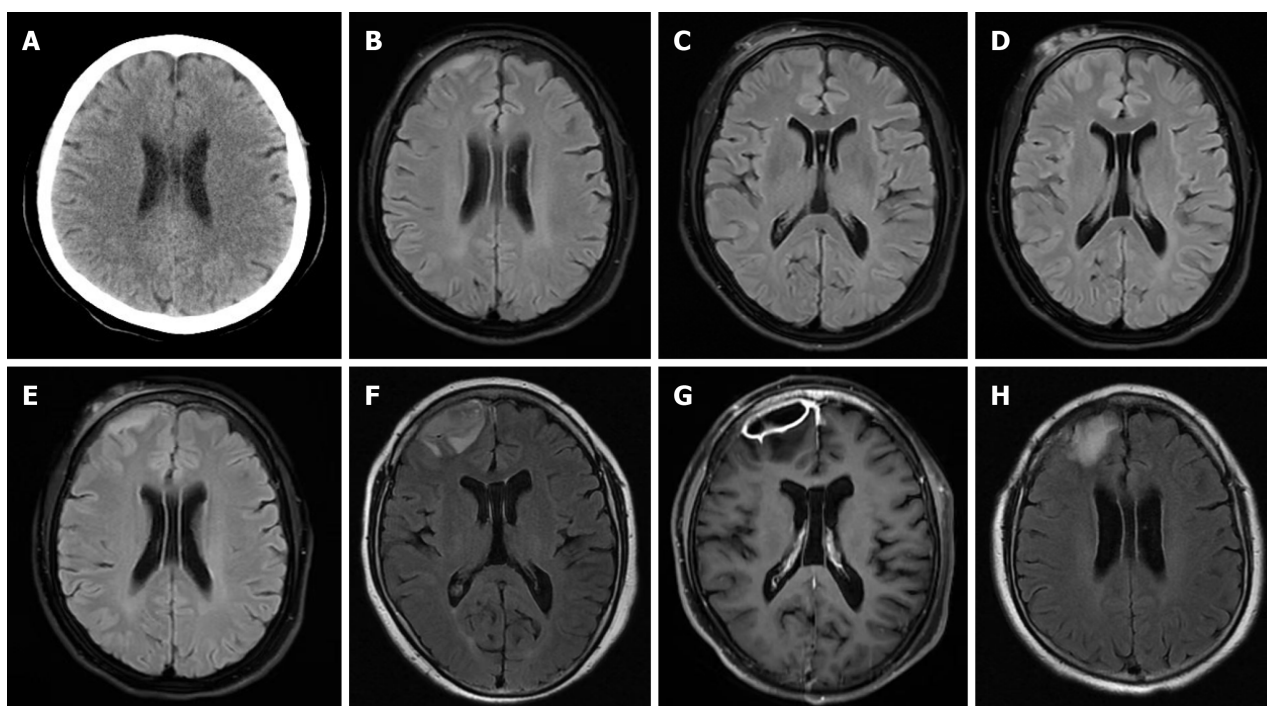

Figure 3 The patient presented radiographic features of neurological melioidosis. A: Head computed tomography measurements were normal; B: Brain magnetic resonance imaging (MRI) suggesting subdural hematoma; C: The right frontal skin showed swelling; D and E: A second brain MRI showed that the subdural hematoma and subcutaneous swelling at the right frontal region worsened; F: The third brain MRI showed an exacerbation of the subdural lesion in the right frontal lobe, with unclear demarcation between the lesion and the right frontal lobe, suggesting an intracranial infection; G: Enhanced MRI indicated the formation of a subdural abscess in the right frontal lobe; H: Two months post-surgery for an intracranial abscess, brain MRI showed gliosis at the surgical excision site.

Genitourinary melioidosis is common, accounting for 3.2%-14% of all melioidosis cases[7,21]. Genitourinary melioidosis occurs more frequently in male patients with complications such as prostatitis, prostatic abscess, renal abscess, epididymo-orchitis, and sepsis[7,22]. The clinical manifestations are mainly urinary frequency, dysuria, urinary retention, and swelling of the scrotum[22,23], and some patients may present septic shock[24]. Many white and red blood cells can be observed in urine[25]. Genitourinary melioidosis can be ruled out if the patient has no urinary symptoms or a negative urine test[26]. This patient also presented with urinary frequency and white and red blood cells in the urinalysis.

Neurological melioidosis is rare but has a high mortality rate[27,28]. In a patient series of 540 melioidosis, neuro-melioidosis accounts for only 3%-5%, but accounts for 21% of mortalities[7]. The neurological manifestations of melioidosis often include meningoencephalitis, myelitis, and spinal epidural abscess but rarely brain abscess[29,30]. Although the radiographic features of neurological melioidosis are not specific, CNS imaging is essential for locating lesions and identifying those that can be treated with surgery or biopsy so that appropriate treatment can be initiated in a timely manner[31,32]. In this case, head CT presented no abnormalities, and cerebral hemorrhage was misdiagnosed on head MRI. However, the subsequent head MRI revealed the progression of melioidosis and recorded the evolution of the patient's intracranial abscess. MRI is more sensitive for diagnosing neurological melioidosis than CT[33]. Therefore, serial head MRI is one of the important methods of diagnosing neurological melioidosis.

Table 1 Laboratory test results of the patient

Laboratory parameters	Day 1	Day 10	Day 21	Day 30	Day 38	Normal range
WBC ($\times 10^9/L$)	6.96	4.52	4.15	6.73	4.05	3.5-9.5
Neutrophils ($\times 10^9/L$)	4.81	2.88	1.51	3.69	2.88	1.8-6.3
RBC ($\times 10^{12}/L$)	4.21	3.28	3.55	4.21	3.28	3.8-5.1
Platelets ($\times 10^9/L$)	183.0	178.0	274.0	290.0	178.0	125-350
Alanine aminotransferase (U/L)	56.7	135.7	40.3	16.5	25.1	7-40
Aspartate aminotransferase (U/L)	22.1	138	21.1	18.5	56.0	13-35
Total protein (g/L)	69.4	70.5	71.8	78.8	64.8	65-85
Albumin (g/L)	36.1	35.1	36.0	36.6	39.0	40-55
Globulin (g/L)	33.3	35.2	35.8	35.8	25.8	20-40
Total bilirubin ($\mu\text{mol/L}$)	9.70	8.35	7.88	12.86	5.7	0-21
DBIL ($\mu\text{mol/L}$)	3.90	3.94	2.80	3.76	3.0	0-8
Blood urea nitrogen (mmol/L)	8.53	3.20	5.73	4.75	1.68	2.6-7.5
Creatinine ($\mu\text{mol/L}$)	57.8	63.4	54.4	71	55.7	41-73
Fasting blood glucose (mmol/L)	9.5	4.8	7.6	7.2	7.9	3.7-6.1
Creatine kinase (U/L)	16	-	-	30	-	40-200
Creatine kinase-MB (ng/mL)	1.0	-	-	1.6	-	0-5
Potassium (mmol/L)	3.66	5.11	4.2	4.58	4.23	3.5-5.3
Sodium (mmol/L)	131.2	137.5	130.3	136.2	138.6	137-147
Chloride (mmol/L)	94.3	97.9	93.3	102.0	105.	99-110
Calcium (mmol/L)	2.09	2.33	2.29	2.43	2.20	2.11-2.52
CRP (mg/L)	85.460	128.9	45.67	3.46	-	0-3
ESR (mm/h)	41	60	71	19	-	0-20
Hemoglobin A1c (%)	10.90		-	-	-	3-6.5
Urine WBC (cell/ μL)	Positive	Negative	-	Negative	-	-
Urine RBC (cell/ μL)	Positive	Negative	-	Negative	-	-

CRP: C-reactive protein; DBIL: Direct bilirubin; ESR: Erythrocyte sedimentation rate; RBC: Red blood cell; WBC: White blood cell.

The isolation of *B. pseudomallei* from clinical specimens is the gold standard for the diagnosis of melioidosis. However, *B. pseudomallei* can be easily thought of as a contaminant or confused with other bacteria[5], resulting in the misdiagnosis or delayed diagnosis of melioidosis. Blood cultures are the most important, but the positive rate of *B. pseudomallei* is only 50%-70% in blood culture[34,35]. In one series, only 29% of the brain tissue or 19% of the cerebrospinal fluid (CSF) samples were culture-positive[29]. *B. pseudomallei* was isolated from the samples of this patient's blood, urine, and right frontal subcutaneous abscesses, but not from CSF and intracranial abscess samples.

The laboratory markers associated with poor prognosis include leucopenia (especially lymphopenia), a normal or only slightly raised CRP, raised transaminases, bilirubin, urea, and creatinine, hypoglycemia, and acidosis[36,37]. CRP estimations may be helpful in ascertaining active infection in patients with low serum levels of specific immunoglobulin M antibody[38]; however, a normal level of CRP cannot be used to exclude acute, chronic, or relapsed melioidosis in febrile patients in endemic regions[39]. In this case, the level of CRP gradually decreased with the improvement of the patient's disease, and no serious increase in transaminases, bilirubin, and creatinine was noted. Because melioidosis is a serious threat to patients' health, the patient should immediately begin treatment instead of waiting until the culture results. The treatment of melioidosis consists of an intensive phase of at least 10-14 d of intravenous administration of ceftazidime, meropenem, or imipenem, followed by oral eradication therapy, usually with trimethoprim-sulfamethoxazole for 3-6 months[40,41]. Attention should also be paid to the risks of long-term antibiotic treatment. *B. pseudomallei* is resistant to penicillin, ampicillin, first-generation and second-generation cephalosporins, gentamicin, tobramycin, streptomycin, macrolides, and polymyxins[42,43]. Thus, no therapeutic effect was noted when the patient first took amoxicillin. This patient was initially given ceftazidime according to the susceptibility testing upon admission, which was switched to meropenem because of fever during treatment with ceftazidime. The failure of ceftazidime treatment may be related to suppression of the immune system by steroid therapy and poor blood glucose control. Festic *et al*[44] showed that

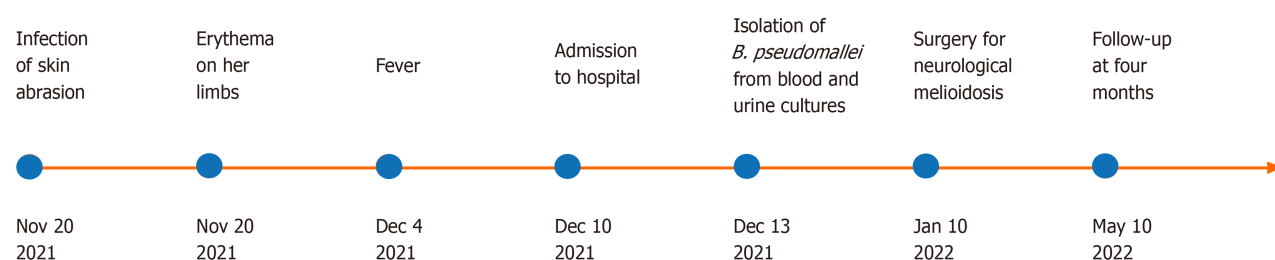

Figure 4 Timeline of the case.

glucocorticosteroids impact biofilm formation and antibiotic tolerance. Physicians who are unfamiliar with the treatment of melioidosis should follow the course of treatment recommended by the guidelines[45,46]. Although antibiotics are preferred for the treatment of multiple intracranial abscesses in melioidosis[47]. Adjunctive abscess drainage was performed in 58% cases. After treatment, 37% patients with CNS melioidosis recovered completely or nearly completely, 31% had moderate neurological improvement, while 13% did not recover and suffered neurological disability[48]. In our patient, the intracranial abscess gradually increased during the course of antibiotic treatment, so intracranial abscess drainage was performed, resulting in no further adverse neurological prognosis.

CONCLUSION

We present here a rare case of multi-systemic melioidosis in a female patient without a travel history in a non-endemic area. In this case, cutaneous and genitourinary melioidosis infection as well as intracranial melioidosis infection occurred. For melioidosis with poor response to antibiotics, the aggravation of infection leads to intracranial abscess for which abscess excision and drainage are an effective measure. We believe that this report will help improve the traditional understanding of melioidosis among the medical staff in non-endemic areas and provide an account of the clinical experience for the diagnosis and treatment of multi-systemic melioidosis.

ACKNOWLEDGEMENTS

We are grateful to the patient for graciously providing consent to share her case in this publication. Additionally, we extend our heartfelt thanks to neurosurgeon Dr. Pan Derui for his invaluable contribution to the manuscript of this article.

FOOTNOTES

Co-first authors: Huan-Yu Ni and Ying Zhang.

Author contributions: Ni HY, Zhang Y, Huang DH, and Zhou F have conducted many works in treatment and post-operative follow-up; Ni HY and Zhang Y sorted out all of the materials and wrote the manuscript; Zhou F and Huang DH revised the manuscript. Ni HY and Zhang Y contributed equally to this work as co-first authors; All authors approved the final version of the manuscript.

Informed consent statement: The patient provided written informed consent to participate in this study.

Conflict-of-interest statement: The authors have no conflicts of interests to declare.

CARE Checklist (2016) statement: The authors have read the CARE Checklist (2016), and the manuscript was prepared and revised according to the CARE Checklist (2016).

Open-Access: This article is an open-access article that was selected by an in-house editor and fully peer-reviewed by external reviewers. It is distributed in accordance with the Creative Commons Attribution NonCommercial (CC BY-NC 4.0) license, which permits others to distribute, remix, adapt, build upon this work non-commercially, and license their derivative works on different terms, provided the original work is properly cited and the use is non-commercial. See: <https://creativecommons.org/licenses/by-nc/4.0/>

Country/Territory of origin: China

ORCID number: Ying Zhang 0000-0003-1422-3558; Feng Zhou 0000-0001-7678-556X.

S-Editor: Zhang H

L-Editor: Filipodia

P-Editor: Xu ZH

REFERENCES

- 1 Currie BJ, Dance DA, Cheng AC. The global distribution of *Burkholderia pseudomallei* and melioidosis: an update. *Trans R Soc Trop Med Hyg* 2008; **102** Suppl 1: S1-S4 [PMID: 19121666 DOI: 10.1016/S0035-9203(08)70002-6]
- 2 Limmathurotsakul D, Golding N, Dance DA, Messina JP, Pigott DM, Moyes CL, Rolim DB, Bertherat E, Day NP, Peacock SJ, Hay SI. Predicted global distribution of *Burkholderia pseudomallei* and burden of melioidosis. *Nat Microbiol* 2016; **1** [PMID: 26877885 DOI: 10.1038/nmicrobiol.2015.8]
- 3 Yang S. Melioidosis research in China. *Acta Trop* 2000; **77**: 157-165 [PMID: 11080506 DOI: 10.1016/S0001-706X(00)00139-X]
- 4 Gassiep I, Armstrong M, Norton R. Human Melioidosis. *Clin Microbiol Rev* 2020; **33** [PMID: 32161067 DOI: 10.1128/CMR.00006-19]
- 5 Wiersinga WJ, Virk HS, Torres AG, Currie BJ, Peacock SJ, Dance DAB, Limmathurotsakul D. Melioidosis. *Nat Rev Dis Primers* 2018; **4**: 17107 [PMID: 29388572 DOI: 10.1038/nrdp.2017.107]
- 6 Malczewski AB, Oman KM, Norton RE, Ketheesan N. Clinical presentation of melioidosis in Queensland, Australia. *Trans R Soc Trop Med Hyg* 2005; **99**: 856-860 [PMID: 16111729 DOI: 10.1016/j.trstmh.2005.06.015]
- 7 Currie BJ, Ward L, Cheng AC. The epidemiology and clinical spectrum of melioidosis: 540 cases from the 20 year Darwin prospective study. *PLoS Negl Trop Dis* 2010; **4**: e900 [PMID: 21152057 DOI: 10.1371/journal.pntd.0000900]
- 8 Currie BJ, Fisher DA, Howard DM, Burrow JN, Lo D, Selva-Nayagam S, Anstey NM, Huffam SE, Snelling PL, Marks PJ, Stephens DP, Lum GD, Jacups SP, Krause VL. Endemic melioidosis in tropical northern Australia: a 10-year prospective study and review of the literature. *Clin Infect Dis* 2000; **31**: 981-986 [PMID: 11049780 DOI: 10.1086/318116]
- 9 Dance D. Treatment and prophylaxis of melioidosis. *Int J Antimicrob Agents* 2014; **43**: 310-318 [PMID: 24613038 DOI: 10.1016/j.ijantimicag.2014.01.005]
- 10 Carlson P, Seppänen M. Melioidosis presenting as urinary tract infection in a previously healthy tourist. *Scand J Infect Dis* 2000; **32**: 92-93 [PMID: 10716086 DOI: 10.1080/00365540050164308]
- 11 Zheng X, Xia Q, Xia L, Li W. Endemic Melioidosis in Southern China: Past and Present. *Trop Med Infect Dis* 2019; **4** [PMID: 30823573 DOI: 10.3390/tropicalmed4010039]
- 12 Cheng AC, Currie BJ. Melioidosis: epidemiology, pathophysiology, and management. *Clin Microbiol Rev* 2005; **18**: 383-416 [PMID: 15831829 DOI: 10.1128/CMR.18.2.383-416.2005]
- 13 Gibney KB, Cheng AC, Currie BJ. Cutaneous melioidosis in the tropical top end of Australia: a prospective study and review of the literature. *Clin Infect Dis* 2008; **47**: 603-609 [PMID: 18643756 DOI: 10.1086/590931]
- 14 Kuijpers SC, Klouwens M, de Jong KH, Langeslag JCP, Kuipers S, Reubsact FAG, van Leeuwen EMM, de Bree GJ, Hovius JW, Grobusch MP. Primary cutaneous melioidosis acquired in Nepal - Case report and literature review. *Travel Med Infect Dis* 2021; **42**: 102080 [PMID: 33933687 DOI: 10.1016/j.tmaid.2021.102080]
- 15 Ngauy V, Lemeshev Y, Sadkowski L, Crawford G. Cutaneous melioidosis in a man who was taken as a prisoner of war by the Japanese during World War II. *J Clin Microbiol* 2005; **43**: 970-972 [PMID: 15695721 DOI: 10.1128/JCM.43.2.970-972.2005]
- 16 Thng TG, Seow CS, Tan HH, Yosipovitch G. A case of nonfatal cutaneous melioidosis. *Cutis* 2003; **72**: 310-312 [PMID: 14604083]
- 17 Wang YS, Wong CH, Kurup A. Cutaneous melioidosis and necrotizing fasciitis caused by *Burkholderia pseudomallei*. *Emerg Infect Dis* 2003; **9**: 1484-1485 [PMID: 14725266 DOI: 10.3201/eid0911.030370]
- 18 Deris ZZ, Hasan H, Siti Suraiya MN. Clinical characteristics and outcomes of bacteraemic melioidosis in a teaching hospital in a northeastern state of Malaysia: a five-year review. *J Infect Dev Ctries* 2010; **4**: 430-435 [PMID: 20818090 DOI: 10.3855/jidc.491]
- 19 So SY, Chau PY, Leung YK, Lam WK, Yu DY. Successful treatment of melioidosis caused by a multiresistant strain in an immunocompromised host with third generation cephalosporins. *Am Rev Respir Dis* 1983; **127**: 650-654 [PMID: 6342484 DOI: 10.1164/arrd.1983.127.5.650]
- 20 Jenjaroen K, Chumseng S, Sumonwiriya M, Ariyaprasert P, Chantratita N, Sunyakumthorn P, Hongsuwan M, Wuthiekanun V, Fletcher HA, Teparukkul P, Limmathurotsakul D, Day NP, Dunachie SJ. T-Cell Responses Are Associated with Survival in Acute Melioidosis Patients. *PLoS Negl Trop Dis* 2015; **9**: e0004152 [PMID: 26495852 DOI: 10.1371/journal.pntd.0004152]
- 21 Zueter A, Yean CY, Abumarzouq M, Rahman ZA, Deris ZZ, Harun A. The epidemiology and clinical spectrum of melioidosis in a teaching hospital in a North-Eastern state of Malaysia: a fifteen-year review. *BMC Infect Dis* 2016; **16**: 333 [PMID: 27423906 DOI: 10.1186/s12879-016-1583-2]
- 22 Chong Vh VH, Sharif F, Bickle I. Urogenital melioidosis: a review of clinical presentations, characteristic and outcomes. *Med J Malaysia* 2014; **69**: 257-260 [PMID: 25934955]
- 23 Morse LP, Moller CC, Harvey E, Ward L, Cheng AC, Carson PJ, Currie BJ. Prostatic abscess due to *Burkholderia pseudomallei*: 81 cases from a 19-year prospective melioidosis study. *J Urol* 2009; **182**: 542-7; discussion 547 [PMID: 19524969 DOI: 10.1016/j.juro.2009.04.010]
- 24 Koshy M, Sadanshiv P, Sathyendra S. Genitourinary melioidosis: a descriptive study. *Trop Doct* 2019; **49**: 104-107 [PMID: 30558480 DOI: 10.1177/0049475518817416]
- 25 Rahim MA, Samad T, Ananna MA, Ul Haque WMM. Genitourinary melioidosis in a Bangladeshi farmer with IgA nephropathy complicated by steroid-induced diabetes mellitus. *Saudi J Kidney Dis Transpl* 2018; **29**: 709-713 [PMID: 29970750 DOI: 10.4103/1319-2442.235205]
- 26 Kozłowska J, Smith S, Roberts J, Pridgeon S, Hanson J. Prostatic Abscess due to *Burkholderia pseudomallei*: Facilitating Diagnosis to Optimize Management. *Am J Trop Med Hyg* 2018; **98**: 227-230 [PMID: 29141724 DOI: 10.4269/ajtmh.17-0633]
- 27 Khiangte HL, Robinson Vimala L, Veeraraghavan B, Yesudhasan BL, Karuppusami R. Can the imaging manifestations of melioidosis prognosticate the clinical outcome? A 6-year retrospective study. *Insights Imaging* 2019; **10**: 17 [PMID: 30758675 DOI: 10.1186/s13244-019-0708-8]
- 28 Hsu CC, Singh D, Kwan G, Deuble M, Aquilina C, Korah I, Norton R. Neuromelioidosis: Craniospinal MRI Findings in *Burkholderia pseudomallei* Infection. *J Neuroimaging* 2016; **26**: 75-82 [PMID: 26256582 DOI: 10.1111/jon.12282]
- 29 Deuble M, Aquilina C, Norton R. Neurologic melioidosis. *Am J Trop Med Hyg* 2013; **89**: 535-539 [PMID: 23836574 DOI: 10.4269/ajtmh.12-0559]
- 30 Muthusamy KA, Waran V, Puthuchear SD. Spectra of central nervous system melioidosis. *J Clin Neurosci* 2007; **14**: 1213-1215 [PMID: 17964168 DOI: 10.1016/j.jocn.2006.03.022]
- 31 Mannam P, Arvind VH, Koshy M, Varghese GM, Alexander M, Elizabeth SM. Neuromelioidosis: A Single-Center Experience with Emphasis on Imaging. *Indian J Radiol Imaging* 2021; **31**: 57-64 [PMID: 34316112 DOI: 10.1055/s-0041-1729125]

- 32 **Hadano Y.** Imported melioidosis in Japan: a review of cases. *Infect Drug Resist* 2018; **11**: 163-168 [PMID: [29416361](#) DOI: [10.2147/IDR.S154696](#)]
- 33 **Lim KS, Chong VH.** Radiological manifestations of melioidosis. *Clin Radiol* 2010; **65**: 66-72 [PMID: [20103424](#) DOI: [10.1016/j.crad.2009.08.008](#)]
- 34 **Wongwandee M, Linasmita P.** Central nervous system melioidosis: A systematic review of individual participant data of case reports and case series. *PLoS Negl Trop Dis* 2019; **13**: e0007320 [PMID: [31022232](#) DOI: [10.1371/journal.pntd.0007320](#)]
- 35 **Limmathurtsakul D, Jamsen K, Arayawichanont A, Simpson JA, White LJ, Lee SJ, Wuthiekanun V, Chantratita N, Cheng A, Day NP, Verzilli C, Peacock SJ.** Defining the true sensitivity of culture for the diagnosis of melioidosis using Bayesian latent class models. *PLoS One* 2010; **5**: e12485 [PMID: [20830194](#) DOI: [10.1371/journal.pone.0012485](#)]
- 36 **Mukhopadhyay C, Chawla K, Vandana KE, Krishna S, Saravu K.** Pulmonary melioidosis in febrile neutropenia: the rare and deadly duet. *Trop Doct* 2010; **40**: 165-166 [PMID: [20478984](#) DOI: [10.1258/td.2010.090461](#)]
- 37 **Gulati U, Nanduri AC, Juneja P, Kaufman D, Elrod MG, Kolton CB, Gee JE, Garafalo K, Blaney DD.** Case Report: A Fatal Case of Latent Melioidosis Activated by COVID-19. *Am J Trop Med Hyg* 2022; **106**: 1170-1172 [PMID: [35114640](#) DOI: [10.4269/ajtmh.21-0689](#)]
- 38 **Ashdown LR.** Serial serum C-reactive protein levels as an aid to the management of melioidosis. *Am J Trop Med Hyg* 1992; **46**: 151-157 [PMID: [1371652](#) DOI: [10.4269/ajtmh.1992.46.151](#)]
- 39 **Cheng AC, O'Brien M, Jacups SP, Anstey NM, Currie BJ.** C-reactive protein in the diagnosis of melioidosis. *Am J Trop Med Hyg* 2004; **70**: 580-582 [PMID: [15155996](#)]
- 40 **Wiersinga WJ, Currie BJ, Peacock SJ.** Melioidosis. *N Engl J Med* 2012; **367**: 1035-1044 [PMID: [22970946](#) DOI: [10.1056/NEJMra1204699](#)]
- 41 **Lipsitz R, Garges S, Aurigemma R, Baccam P, Blaney DD, Cheng AC, Currie BJ, Dance D, Gee JE, Larsen J, Limmathurtsakul D, Morrow MG, Norton R, O'Mara E, Peacock SJ, Pesik N, Rogers LP, Schweizer HP, Steinmetz I, Tan G, Tan P, Wiersinga WJ, Wuthiekanun V, Smith TL.** Workshop on treatment of and postexposure prophylaxis for Burkholderia pseudomallei and B. mallei Infection, 2010. *Emerg Infect Dis* 2012; **18**: e2 [PMID: [23171644](#) DOI: [10.3201/eid1812.120638](#)]
- 42 **Rhodes KA, Schweizer HP.** Antibiotic resistance in Burkholderia species. *Drug Resist Updat* 2016; **28**: 82-90 [PMID: [27620956](#) DOI: [10.1016/j.drug.2016.07.003](#)]
- 43 **Bugrysheva JV, Sue D, Gee JE, Elrod MG, Hoffmaster AR, Randall LB, Chirakul S, Tuanyok A, Schweizer HP, Weigel LM.** Antibiotic Resistance Markers in Burkholderia pseudomallei Strain Bp1651 Identified by Genome Sequence Analysis. *Antimicrob Agents Chemother* 2017; **61** [PMID: [28396541](#) DOI: [10.1128/AAC.00010-17](#)]
- 44 **Festic E, Scanlon PD.** Incident pneumonia and mortality in patients with chronic obstructive pulmonary disease. A double effect of inhaled corticosteroids? *Am J Respir Crit Care Med* 2015; **191**: 141-148 [PMID: [25409118](#) DOI: [10.1164/rccm.201409-1654PP](#)]
- 45 **Sullivan RP, Marshall CS, Anstey NM, Ward L, Currie BJ.** 2020 Review and revision of the 2015 Darwin melioidosis treatment guideline; paradigm drift not shift. *PLoS Negl Trop Dis* 2020; **14**: e0008659 [PMID: [32986699](#) DOI: [10.1371/journal.pntd.0008659](#)]
- 46 **Becattini S, Taur Y, Pamer EG.** Antibiotic-Induced Changes in the Intestinal Microbiota and Disease. *Trends Mol Med* 2016; **22**: 458-478 [PMID: [27178527](#) DOI: [10.1016/j.molmed.2016.04.003](#)]
- 47 **Muthina RA, Koppa NK, Bethasaida Manuel M, Bommu AN, Anapalli SR, Boju SL, Rapur R, Vishnubotla SK.** Cerebral abscess and calvarial osteomyelitis caused by Burkholderia pseudomallei in a renal transplant recipient. *Transpl Infect Dis* 2021; **23**: e13530 [PMID: [33248011](#) DOI: [10.1111/tid.13530](#)]
- 48 **Hesstvedt L, Reikvam DH, Dunlop O.** Neurological melioidosis in Norway presenting with a cerebral abscess. *IDCases* 2015; **2**: 16-18 [PMID: [26793441](#) DOI: [10.1016/j.idcr.2014.11.001](#)]



Published by **Baishideng Publishing Group Inc**
7041 Koll Center Parkway, Suite 160, Pleasanton, CA 94566, USA

Telephone: +1-925-3991568

E-mail: office@baishideng.com

Help Desk: <https://www.f6publishing.com/helpdesk>

<https://www.wjgnet.com>

