

# World Journal of *Clinical Cases*

*World J Clin Cases* 2020 November 26; 8(22): 5496-5834





## Contents

Semimonthly Volume 8 Number 22 November 26, 2020

### EDITORIAL

- 5496** Is Dynesys dynamic stabilization system superior to posterior lumbar fusion in the treatment of lumbar degenerative diseases?  
*Peng BG, Gao CH*

### MINIREVIEWS

- 5501** COVID-19: A review of what radiologists need to know  
*Tang L, Wang Y, Zhang Y, Zhang XY, Zeng XC, Song B*
- 5513** Holistic care model of time-sharing management for severe and critical COVID-19 patients  
*Yang B, Gao Y, Kang K, Li J, Wang L, Wang H, Bi Y, Dai QQ, Zhao MY, Yu KJ*

### ORIGINAL ARTICLE

#### Case Control Study

- 5518** Bioequivalence of two esomeprazole magnesium enteric-coated formulations in healthy Chinese subjects  
*Liu ZZ, Ren Q, Zhou YN, Yang HM*
- 5529** Osteoprotegerin, interleukin and hepatocyte growth factor for prediction of diabetes and hypertension in the third trimester of pregnancy  
*Huang SJ, Wang HW, Wu HF, Wei QY, Luo S, Xu L, Guan HQ*

#### Retrospective Study

- 5535** High serum lactate dehydrogenase and dyspnea: Positive predictors of adverse outcome in critical COVID-19 patients in Yichang  
*Lv XT, Zhu YP, Cheng AG, Jin YX, Ding HB, Wang CY, Zhang SY, Chen GP, Chen QQ, Liu QC*
- 5547** Risk factors analysis of prognosis of adult acute severe myocarditis  
*Zhang Q, Zhao R*
- 5555** Sonographic features of umbilical vein recanalization for a Rex shunt on cavernous transformation of portal vein in children  
*Zhang YQ, Wang Q, Wu M, Li Y, Wei XL, Zhang FX, Li Y, Shao GR, Xiao J*

#### Clinical Trials Study

- 5564** Gemcitabine plus concurrent irreversible electroporation *vs* gemcitabine alone for locally advanced pancreatic cancer  
*Ma YY, Leng Y, Xing YL, Li HM, Chen JB, Niu LZ*



**Observational Study**

- 5576** No significant association between dipeptidyl peptidase-4 inhibitors and adverse outcomes of COVID-19  
*Zhou JH, Wu B, Wang WX, Lei F, Cheng X, Qin JJ, Cai JJ, Zhang X, Zhou F, Liu YM, Li HM, Zhu LH, She Z, Zhang X, Yang J, Li HL*

**META-ANALYSIS**

- 5589** Interobserver agreement for contrast-enhanced ultrasound of liver imaging reporting and data system: A systematic review and meta-analysis  
*Li J, Chen M, Wang ZJ, Li SG, Jiang M, Shi L, Cao CL, Sang T, Cui XW, Dietrich CF*

**CASE REPORT**

- 5603** CLAG-M chemotherapy followed by umbilical cord blood stem cell transplantation for primary refractory acute myeloid leukaemia in a child: A case report  
*Huang J, Yang XY, Rong LC, Xue Y, Zhu J, Fang YJ*
- 5611** Multiple schwannomas with pseudoglandular element synchronously occurring under the tongue: A case report  
*Chen YL, He DQ, Yang HX, Dou Y*
- 5618** Primary myelofibrosis with concurrent *CALR* and *MPL* mutations: A case report  
*Zhou FP, Wang CC, Du HP, Cao SB, Zhang J*
- 5625** Endometrial stromal sarcoma extending to the pulmonary artery: A rare case report  
*Fan JK, Tang GC, Yang H*
- 5632** Malignant acanthosis nigricans with Leser-Trélat sign and tripe palms: A case report  
*Wang N, Yu PJ, Liu ZL, Zhu SM, Zhang CW*
- 5639** Gastric plexiform fibromyxoma: A case report  
*Pei JY, Tan B, Liu P, Cao GH, Wang ZS, Qu LL*
- 5645** Rectoseminal vesicle fistula after radical surgery for rectal cancer: Four case reports and a literature review  
*Xia ZX, Cong JC, Zhang H*
- 5657** Azacitidine decreases reactive oxygen species production in peripheral white blood cells: A case report  
*Hasunuma H, Shimizu N, Yokota H, Tatsuno I*
- 5663** Oral granuloma in a pediatric patient with chronic graft-versus-host disease: A case report  
*Uesugi A, Tsushima F, Kodama M, Kuroshima T, Sakurai J, Harada H*
- 5670** Intrahepatic biliary cystadenoma: A case report  
*Xu RM, Li XR, Liu LH, Zheng WQ, Zhou H, Wang XC*
- 5678** Gene diagnosis of infantile neurofibromatosis type I: A case report  
*Li MZ, Yuan L, Zhuo ZQ*



- 5684** Localized amyloidosis affecting the lacrimal sac managed by endoscopic surgery: A case report  
*Song X, Yang J, Lai Y, Zhou J, Wang J, Sun X, Wang D*
- 5690** Endoscopic resection of benign esophageal schwannoma: Three case reports and review of literature  
*Li B, Wang X, Zou WL, Yu SX, Chen Y, Xu HW*
- 5701** Bouveret syndrome masquerading as a gastric mass-unmasked with endoscopic luminal laser lithotripsy: A case report  
*Parvataneni S, Khara HS, Diehl DL*
- 5707** Nonhypertensive male with multiple paragangliomas of the heart and neck: A case report  
*Wang Q, Huang ZY, Ge JB, Shu XH*
- 5715** Completed atrioventricular block induced by atrial septal defect occluder unfolding: A case report  
*He C, Zhou Y, Tang SS, Luo LH, Feng K*
- 5722** Clinical characteristics of adult-type annular pancreas: A case report  
*Yi D, Ding XB, Dong SS, Shao C, Zhao LJ*
- 5729** Port-site metastasis of unsuspected gallbladder carcinoma with ossification after laparoscopic cholecystectomy: A case report  
*Gao KJ, Yan ZL, Yu Y, Guo LQ, Hang C, Yang JB, Zhang MC*
- 5737** Gonadal dysgenesis in Turner syndrome with Y-chromosome mosaicism: Two case reports  
*Leng XF, Lei K, Li Y, Tian F, Yao Q, Zheng QM, Chen ZH*
- 5744** Gastric mixed adenoma-neuroendocrine tumor: A case report  
*Kohno S, Aoki H, Kato M, Ogawa M, Yoshida K*
- 5751** Sebaceous lymphadenocarcinoma of the parotid gland: A case report  
*Hao FY, Wang YL, Li SM, Xue LF*
- 5758** Misdiagnosis of ligamentoid fibromatosis of the small mesenteric: A case report  
*Xu K, Zhao Q, Liu J, Zhou D, Chen YL, Zhu X, Su M, Huang K, Du W, Zhao H*
- 5765** Intraoperative care of elderly patients with COVID-19 undergoing double lung transplantation: Two case reports  
*Wu Q, Wang Y, Chen HQ, Pan H*
- 5773** Amelioration of cognitive impairment following growth hormone replacement therapy: A case report and review of literature  
*Liu JT, Su PH*
- 5781** Early colon cancer with enteropathy-associated T-cell lymphoma involving the whole gastrointestinal tract: A case report  
*Zhang MY, Min CC, Fu WW, Liu H, Yin XY, Zhang CP, Tian ZB, Li XY*



- 5790** Bleeding of two lumbar arteries caused by one puncture following percutaneous nephrolithotomy: A case report  
*Liu Q, Yang C, Lin K, Yang D*
- 5795** Hemorrhagic fever with renal syndrome complicated with aortic dissection: A case report  
*Qiu FQ, Li CC, Zhou JY*
- 5802** Robot-assisted laparoscopic pyeloureterostomy for ureteropelvic junction rupture sustained in a traffic accident: A case report  
*Kim SH, Kim WB, Kim JH, Lee SW*
- 5809** Large leiomyoma of lower esophagus diagnosed by endoscopic ultrasonography-fine needle aspiration: A case report  
*Rao M, Meng QQ, Gao PJ*
- 5816** Endoscopic reduction of colocolonic intussusception due to metastatic malignant melanoma: A case report  
*Kasuga K, Sakamoto T, Takamaru H, Sekiguchi M, Yamada M, Yamazaki N, Hashimoto T, Uraoka T, Saito Y*
- 5821** Usefulness of ultrasonography to assess the response to steroidal therapy for the rare case of type 2b immunoglobulin G4-related sclerosing cholangitis without pancreatitis: A case report  
*Tanaka Y, Kamimura K, Nakamura R, Ohkoshi-Yamada M, Koseki Y, Mizusawa T, Ikarashi S, Hayashi K, Sato H, Sakamaki A, Yokoyama J, Terai S*

**LETTER TO THE EDITOR**

- 5831** Is positivity for hepatitis C virus antibody predictive of lower risk of death in COVID-19 patients with cirrhosis?  
*Mangia A, Cenderello G, Verucchi G, Ciancio A, Fontana A, Piazzolla V, Minerva N, Squillante MM, Copetti M*



**ABOUT COVER**

Peer-reviewer of *World Journal of Clinical Cases*, Dr. Galiatsatos Aristidis is an Associate Professor, Department of Biomedical Sciences, Division of Dental Technology, University of West Attica. After graduating from the Faculty of Dentistry of University of Thessaloniki in 1988, he completed his PhD in the Dental Prosthodontics Department of Athens University in 1996. From 1988 to 2005, he continued his professional training in the University of Athens as a Research Fellow in Prosthodontics. During the 1998-1999 academic year, he was hired as a paid research scientist in the same subject area. In 2009, he rose to Assistant and then Associate Professor in the University of West Attica. From September 2019, he has served as Director of the Division of Dental Technology. (L-Editor: Filipodia)

**AIMS AND SCOPE**

The primary aim of *World Journal of Clinical Cases* (*WJCC*, *World J Clin Cases*) is to provide scholars and readers from various fields of clinical medicine with a platform to publish high-quality clinical research articles and communicate their research findings online.

*WJCC* mainly publishes articles reporting research results and findings obtained in the field of clinical medicine and covering a wide range of topics, including case control studies, retrospective cohort studies, retrospective studies, clinical trials studies, observational studies, prospective studies, randomized controlled trials, randomized clinical trials, systematic reviews, meta-analysis, and case reports.

**INDEXING/ABSTRACTING**

The *WJCC* is now indexed in Science Citation Index Expanded (also known as SciSearch®), Journal Citation Reports/Science Edition, PubMed, and PubMed Central. The 2020 Edition of Journal Citation Reports® cites the 2019 impact factor (IF) for *WJCC* as 1.013; IF without journal self cites: 0.991; Ranking: 120 among 165 journals in medicine, general and internal; and Quartile category: Q3.

**RESPONSIBLE EDITORS FOR THIS ISSUE**

Production Editor: Ji-Hong Liu; Production Department Director: Xiang Li; Editorial Office Director: Jin-Lai Wang.

**NAME OF JOURNAL**

*World Journal of Clinical Cases*

**ISSN**

ISSN 2307-8960 (online)

**LAUNCH DATE**

April 16, 2013

**FREQUENCY**

Semimonthly

**EDITORS-IN-CHIEF**

Dennis A Bloomfield, Sandro Vento, Bao-gan Peng

**EDITORIAL BOARD MEMBERS**

<https://www.wjgnet.com/2307-8960/editorialboard.htm>

**PUBLICATION DATE**

November 26, 2020

**COPYRIGHT**

© 2020 Baishideng Publishing Group Inc

**INSTRUCTIONS TO AUTHORS**

<https://www.wjgnet.com/bpg/gerinfo/204>

**GUIDELINES FOR ETHICS DOCUMENTS**

<https://www.wjgnet.com/bpg/GerInfo/287>

**GUIDELINES FOR NON-NATIVE SPEAKERS OF ENGLISH**

<https://www.wjgnet.com/bpg/gerinfo/240>

**PUBLICATION ETHICS**

<https://www.wjgnet.com/bpg/GerInfo/288>

**PUBLICATION MISCONDUCT**

<https://www.wjgnet.com/bpg/gerinfo/208>

**ARTICLE PROCESSING CHARGE**

<https://www.wjgnet.com/bpg/gerinfo/242>

**STEPS FOR SUBMITTING MANUSCRIPTS**

<https://www.wjgnet.com/bpg/GerInfo/239>

**ONLINE SUBMISSION**

<https://www.f6publishing.com>





## Oral granuloma in a pediatric patient with chronic graft-versus-host disease: A case report

Atsushi Uesugi, Fumihiko Tsushima, Makoto Kodama, Takeshi Kuroshima, Jinkyō Sakurai, Hiroyuki Harada

**ORCID number:** Atsushi Uesugi 0000-0002-0496-8591; Fumihiko Tsushima 0000-0002-1919-746X; Makoto Kodama 0000-0002-4969-8249; Takeshi Kuroshima 0000-0003-0861-9599; Jinkyō Sakurai 0000-0002-0271-8142; Hiroyuki Harada 0000-0002-8078-0195.

**Author contributions:** Atsushi U, Kuroshima T, and Tsushima F were the patient's oral and maxillofacial surgeons, reviewed the literature, and contributed to manuscript drafting; Sakurai J and Harada H were the patient's oral and maxillofacial surgeons, reviewed the literature, and drafted the manuscript; Kodama M performed pathological analysis, reviewed the literature, and drafted the manuscript. All authors issued final approval for the version to be submitted.

**Informed consent statement:** The authors got informed consent from the patient's family.

**Conflict-of-interest statement:** The authors declare that they have no conflict of interest.

**CARE Checklist (2016) statement:** The authors have read the CARE Checklist (2016) and have prepared and revised the manuscript according to the CARE Checklist (2016).

**Atsushi Uesugi, Fumihiko Tsushima, Takeshi Kuroshima, Jinkyō Sakurai, Hiroyuki Harada,** Oral and Maxillofacial Surgery, Tokyo Medical and Dental University, Tokyo 113-8549, Japan

**Makoto Kodama,** Human Pathology, Tokyo Medical and Dental University, Tokyo 113-8510, Japan

**Corresponding author:** Atsushi Uesugi, DDS, PhD, Medical Assistant, Oral and Maxillofacial Surgery, Tokyo Medical and Dental University, 1-5-45 Yushima, Bunkyo-ku, Tokyo 113-8549, Japan. [uesugi.atsushi@tokushima-u.ac.jp](mailto:uesugi.atsushi@tokushima-u.ac.jp)

### Abstract

#### BACKGROUND

Oral mucositis is often observed with graft-versus-host disease (GVHD); however, the occurrence of oral granuloma is rare. The rapid increase in granulomatous lesions should be distinguished from malignant tumors in patients with GVHD because malignant diseases can develop in those patients. This case is the youngest pediatric patient with granuloma associated with GVHD.

#### CASE SUMMARY

The patient was a 1-year and 5-mo-old girl who presented to our department for the management of oral nodules. At the age of 5 mo, she was diagnosed with primary immunodeficiency disease, cord blood transplant was performed at 11 mo and bone marrow transplant at 1 year of age. After transplantation, GVHD and oral mucositis developed, and tacrolimus was administered. Interestingly, nodules appeared on the lower lip and buccal mucosa, which spontaneously disappeared. Then, a new nodule appeared on the left lateral border of the tongue. Resection was performed and the histopathological diagnosis was granuloma. The origin of these nodules were considered to be the fibroblasts activated under inflammation caused by GVHD because the calcineurin inhibitor tacrolimus acted on their proliferation.

#### CONCLUSION

It is very important to distinguish oral granulomatous lesions from malignancies if GVHD is present at the base and if immunosuppressive agents and steroids are being administered.

**Key Words:** Oral granuloma; Graft-versus-host disease; Bone marrow transplantation; Primary immunodeficiency disease; Tacrolimus; Case report



**Open-Access:** This article is an open-access article that was selected by an in-house editor and fully peer-reviewed by external reviewers. It is distributed in accordance with the Creative Commons Attribution NonCommercial (CC BY-NC 4.0) license, which permits others to distribute, remix, adapt, build upon this work non-commercially, and license their derivative works on different terms, provided the original work is properly cited and the use is non-commercial. See: <http://creativecommons.org/licenses/by-nc/4.0/>

**Manuscript source:** Unsolicited manuscript

**Specialty type:** Medicine, research and experimental

**Country/Territory of origin:** Japan

**Peer-review report's scientific quality classification**

Grade A (Excellent): A  
Grade B (Very good): B  
Grade C (Good): 0  
Grade D (Fair): 0  
Grade E (Poor): 0

**Received:** June 9, 2020

**Peer-review started:** June 9, 2020

**First decision:** September 24, 2020

**Revised:** October 4, 2020

**Accepted:** October 26, 2020

**Article in press:** October 26, 2020

**Published online:** November 26, 2020

**P-Reviewer:** Gong N

**S-Editor:** Zhang L

**L-Editor:** A

**P-Editor:** Liu JH



©The Author(s) 2020. Published by Baishideng Publishing Group Inc. All rights reserved.

**Core Tip:** Oral mucositis is often observed with graft-versus-host disease (GVHD); however, the presence of oral granuloma is rare. This case is the youngest pediatric patient with granuloma associated with GVHD. At the age of 5 mo, she was diagnosed with primary immunodeficiency disease. After transplantation, she developed GVHD and oral mucositis. Notably, nodules appeared on the lip and buccal mucosa, which spontaneously disappeared. Then, a new nodule appeared on the tongue. Histopathological diagnosis was granuloma. It is important to distinguish rapidly grown granulomatous nodules from malignant tumors.

**Citation:** Uesugi A, Tsushima F, Kodama M, Kuroshima T, Sakurai J, Harada H. Oral granuloma in a pediatric patient with chronic graft-versus-host disease: A case report. *World J Clin Cases* 2020; 8(22): 5663-5669

**URL:** <https://www.wjgnet.com/2307-8960/full/v8/i22/5663.htm>

**DOI:** <https://dx.doi.org/10.12998/wjcc.v8.i22.5663>

## INTRODUCTION

Although hematopoietic stem cell transplantation can be used to treat and prevent complications caused by primary immunodeficiency disease (PID), graft-versus-host disease (GVHD) can complicate recovery. Oral lesions are frequently observed in association with GVHD, typical findings include lichen planus-like mucosal changes, damage to the salivary glands, and trismus due to sclerosis. However, the occurrence of oral granuloma with GVHD is rare. Here, we report the case of a pediatric patient who developed GVHD after bone marrow transplantation (BMT) for PID and subsequently developed granuloma in the oral mucosa.

## CASE PRESENTATION

### Chief complaints

A 1-year and 5-mo-old girl presented to our department for the management of oral nodules.

### History of present illness

At 5 mo of age, the patient was diagnosed with PID upon sustaining a severe respiratory syncytial virus infection. At 11 mo of age, she received umbilical cord blood transplant but developed hemophagocytic syndrome, and the transplant failed to engraft. At 1 year of age, BMT was performed using the bone marrow from her HLA semi-matched father. In preparation for receiving BMT, she received fludarabine ( $\times 3$  d), melphalan ( $\times 1$  d), anti-thymocyte globulin ( $\times 2$  d), and etoposide ( $\times 2$  d) beginning at 3 d prior to the scheduled procedure). In an effort to prevent GVHD, tacrolimus (FK506) was administered at 1 d prior to the procedure followed by methylprednisolone for 1 d and methotrexate for 4 d (on days 1, 3, 6, and 11) after BMT. Nonetheless, acute GVHD with oral mucositis developed on day 21; she was treated with additional FK506 and prednisolone. At 44 d after BMT, GVHD and oral mucositis had resolved somewhat. However, at day 64, a nodule transiently appeared in the lower lip mucosa; another nodule appeared in the buccal mucosa. The patient at 1 year and 5 mo of age was referred to our department for ongoing care.

### Physical examination

On presentation, the patient had bleeding oral mucositis in the lip and buccal regions. There were no findings suggestive of lichen planus. Pedunculated nodules 8 mm  $\times$  5 mm in size and 2 mm  $\times$  2 mm in size were identified in the lower lip mucosa. The left buccal mucosa was grayish-white in color, with several easily bleeding nodules (Figure 1). The platelet count on this first visit was below the normal limits at  $5 \times 10^4$  / $\mu$ L. However, 1 mo after the first visit, all lesions spontaneously reduced (Figure 2). After 1 mo, GVHD recurred with oral mucositis. Her condition improved in response





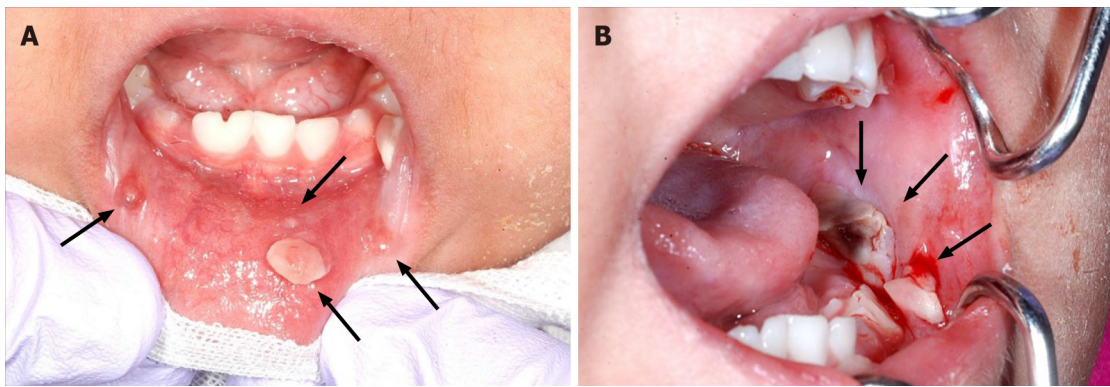

**Figure 1 Oral mucositis of the lip and buccal region.** There were no findings suggesting lichen planus. A: A pedunculated nodule 8 mm × 5 mm in size and a sessile nodule 2 mm × 2 mm in size in the lower lip mucosa (arrow); B: The left buccal mucosa was grayish-white with a bleeding nodule (arrow).



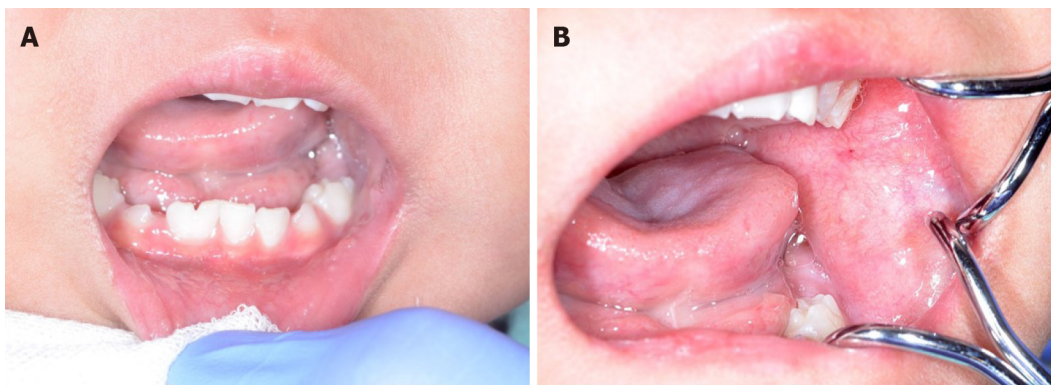

**Figure 2 One month after the first visit, all lesions spontaneously reduced.** A and B: Oral nodules in the lower lip mucosa had disappeared 1 mo after the first visit.

to elevated doses of both FK506 and prednisolone; however, GVHD-related gastrointestinal symptoms, mainly diarrhea and bloody stool, still persisted. Approximately 1 mo later, a nodule was detected on the left border of her tongue. Upon return to our department, an elastic soft, pedunculated nodule 12 mm × 10 mm in size was found on the left tongue border; this was diagnosed as a benign tumor (Figure 3). As her platelet count had sufficiently recovered (to  $18.5 \times 10^4/\mu\text{L}$ ), the nodule was resected under general anesthesia. The procedure included 3-mm margins and excision into the muscle layer.

#### Pathological examination

The tumor pathology was notable for granulation tissue consisting of capillaries and fibroblasts accompanied by moderate infiltration with inflammatory cells, including neutrophils. No malignancy was reported nor were there any inclusion bodies suggestive of cytomegalovirus (CMV) infection (Figure 4). A deoxyribonucleic acid test to detect CMV was performed on the excised tissue, but the results were negative.

### FINAL DIAGNOSIS

The final diagnosis of the presented case was granuloma of the tongue caused by calcineurin inhibitor used for the treatment of oral GVHD.

### TREATMENT

After the excision, follow-up was performed without additional treatment.





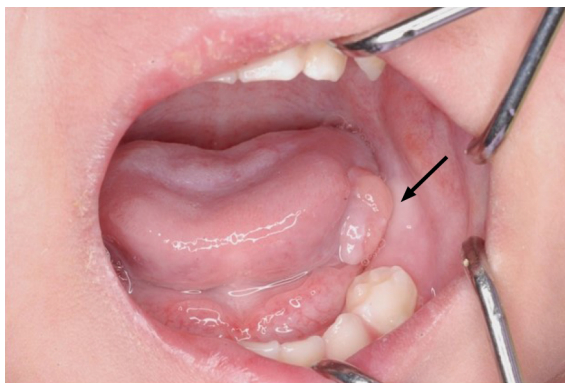

**Figure 3** An elastic, soft, pedunculated nodule 12 mm in diameter was detected on the left tongue margin (arrow).



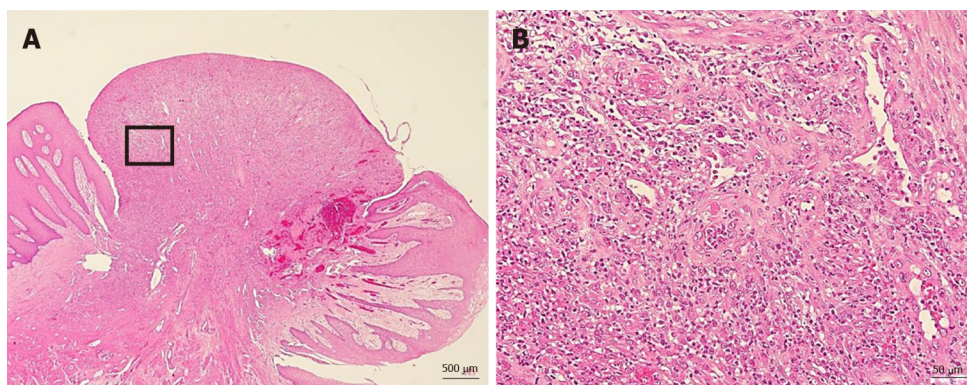

**Figure 4** No malignancy was reported nor were there any inclusion bodies suggestive of cytomegalovirus infection. A: Histological examination of the excised tongue nodule showing granulation tissue with capillaries and fibroblasts (Hematoxylin-eosin stain × 20, bar = 500 μm); B: Moderate infiltration with inflammatory cells, notably neutrophils. There was no malignancy or inclusion bodies suggestive of cytomegalovirus infection (Hematoxylin-eosin, × 200, bar = 50 μm).

## OUTCOME AND FOLLOW-UP

There was no recurrence of the lesion up to 1 year and 5 mo after the excision (Figure 5). However, the patient subsequently died due to an infection associated with PID.

## DISCUSSION

GVHD associated with hematopoietic stem cell transplantation can be classified as acute or chronic. In this patient, GVHD developed 21 d after BMT and as such was diagnosed as acute GVHD. After several rounds of gastrointestinal symptoms, the diagnosis transitioned to chronic GVHD.

Typical oral lesions associated with GVHD include mucosal lichenoid changes, damage to the salivary glands, and trismus secondary to sclerosis<sup>[1]</sup>. In this patient, oral mucositis mainly comprised granulomatous nodules.

Woo *et al*<sup>[2]</sup> reported on non-gingival soft tissue granulomatous lesions in patients who developed GVHD after BMT. The features are as follows: (1) A non-gingival soft tissue nodule that exhibits rapid growth, raising malignancy concerns; (2) The presence of a certain degree of oral chronic GVHD in the tissues around the nodule; and (3) The presence of a certain degree of systemic GVHD, for which the patient was being treated with cyclosporin A (CsA)<sup>[2]</sup>.

Among the explanations for these observations, when oral mucositis is caused by GVHD, the fibroblasts of the oral mucosa are activated, and lesions can result from the actions of CsA, which has a proliferative impact on fibroblasts<sup>[2,3]</sup>.

In the present case, granulomatous nodules were detected in the non-gingival oral mucosa within a short time after the onset of GVHD. Initially, nodules were identified on the lower lip and left buccal mucosa; however, they spontaneously disappeared.





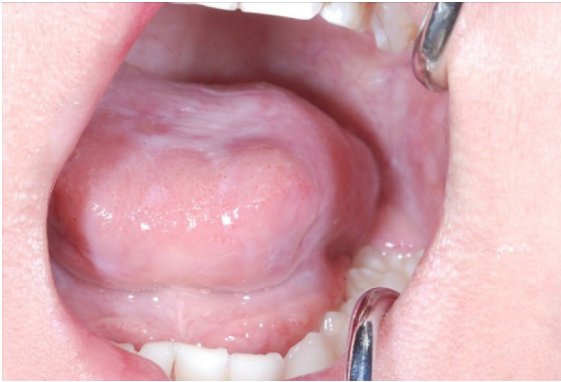

**Figure 5** We observed no recurrence of the lesion at 1 year and 5 mo after the procedure.

Later, a nodule emerged at the left tongue border and was surgically removed. Prior to the appearance of these nodules, exacerbation of oral GVHD was observed.

In this case, FK506 was administered in an attempt to prevent and later treat GVHD instead of CsA. FK506 is a calcineurin inhibitor with a similar mechanism of action as CsA. CsA promotes fibroblast proliferation and collagen and glycosaminoglycan synthesis and likewise suppresses their degradation, resulting in connective tissue growth<sup>[4]</sup>.

To our knowledge, 15 cases of transplant-related calcineurin inhibitor-induced oral inflammatory nodules with chronic and oral GVHD have been reported<sup>[5-7]</sup> (Table 1). The age at transplant was between 11 mo and 50 years, and the present case was the youngest. There were 12 cases where CsA was used as a calcineurin inhibitor and 3 cases where FK506 was used.

On the other hand, Terasawa *et al*<sup>[8]</sup> reported the case of a patient with GVHD with a nodule on the lower lip associated with CMV infection. In this case, we examined the nodule that tested negative for CMV. However, it is possible that CMV was involved in generating the earlier lesions that spontaneously disappeared. In Table 1, only four cases, including our case, checked for CMV. Therefore, it is necessary to consider CMV infection when examining the presence of granulomatous nodules with GVHD.

Based on our findings, our conclusion is that the tongue granuloma reported in this patient is most likely the result of fibroblast activation during recovery from oral GVHD exacerbated by the proliferative actions of the calcineurin inhibitor FK506.

Patients with GVHD have a high risk of developing secondary tumors typically within 5 to 10 years following BMT<sup>[9]</sup>. Furthermore, immunosuppressive agents and steroids administered prophylactically are also risk factors of secondary cancers. Therefore, it is necessary to follow-up with patients who develop GVHD to detect any malignancies as early as possible.

## CONCLUSION

We experienced a rare case of granuloma on the tongue of a pediatric patient with GVHD. The differential diseases include malignant tumor and CMV infection. However, these diseases do not have unique clinical features and can only be differentiated *via* histopathological examination and quantitative deoxyribonucleic acid testing of the diseased tissue. In particular, if GVHD is present at the base and if immunosuppressive agents and steroids are being administered, it is extremely important to distinguish it from malignant tumors.



**Table 1 Cases of transplant-related calcineurin inhibitor-induced oral inflammatory nodules with chronic and oral graft-versus-host disease**

Year	Ref.	Age at transplant	Sex	Primary disease	ChronicGVHD	Oral GVHD	Calcineurininhibitor	Location	Treatment	Malignancy	CMV
1994	Lee <i>et al</i> <sup>[3]</sup>	19	M	AML	O	O	CsA	Buccal mucosa	Excision	No	Negative
1994	Lee <i>et al</i> <sup>[3]</sup>	45	M	CLL	O	O	CsA	Buccal mucosa	Excision	No	Negative
1994	Woo <i>et al</i> <sup>[2]</sup>	36	F	AML	O	O	CsA	Buccal mucosa, lower lip	Excision	No	Negative
1996	Woo <i>et al</i> <sup>[2]</sup>	27	F	CML	O	O	CsA	Buccal mucosa	Excision	No	Not stated
1996	Woo <i>et al</i> <sup>[2]</sup>	31	M	AML	O	O	CsA	Tongue	Excision	No	Not stated
1996	Woo <i>et al</i> <sup>[2]</sup>	50	F	Myelodysplasia	O	O	CsA	Buccal mucosa	Excision	No	Not stated
1996	Woo <i>et al</i> <sup>[2]</sup>	29	F	AML	O	O	CsA	Buccal mucosa	Excision	No	Not stated
1996	Woo <i>et al</i> <sup>[2]</sup>	33	F	CML	O	O	CsA	Tongue	Excision	No	Not stated
1996	Woo <i>et al</i> <sup>[2]</sup>	34	M	AML	O	O	CsA	Tongue	Excision	No	Not stated
2007	Al-Mohaya <i>et al</i> <sup>[5]</sup>	8	M	ALL	O	O	CsA	Tongue	Excision	No	Not stated
2007	Al-Mohaya <i>et al</i> <sup>[5]</sup>	3	M	PNP deficiency	O	O	FK506	Tongue	Excision	No	Not stated
2009	Suh <i>et al</i> <sup>[6]</sup>	46	M	Multiple myeloma	O	O	CsA	Tongue	Excision	No	Not stated
2016	Cheney-Peters <i>et al</i> <sup>[7]</sup>	9 and 11	M	Fanconi anemia	O	O	FK506	Tongue	Excision	No	Not stated
2016	Cheney-Peters <i>et al</i> <sup>[7]</sup>	19	M	Hodgkin's disease	O	O	CsA	Buccal mucosa	Excision	No	Not stated
2020	Present case	11 mo and 1	F	PID	O	O	FK506	Buccal mucosa, lower lip, tongue	Natural disappearance or excision	No	Negative

GVHD: Graft-versus-host disease; CMV: Cytomegalovirus; AML: Acute myelocytic leukemia; CLL: Chronic lymphocytic leukemia; CML: Chronic myelogenous leukemia; ALL: Acute lymphocytic leukemia; PNP: Purine nucleoside phosphorylase; PID: Primary immunodeficiency disease; CsA: Cyclosporine A; FK506: Tacrolimus.

## ACKNOWLEDGEMENTS

The authors would like to thank Dr. Mari Tanaka from the Department of Pediatrics, Tokyo Medical and Dental University, for her kind of this case.

## REFERENCES

- 1 **Filipovich AH**, Weisdorf D, Pavletic S, Socie G, Wingard JR, Lee SJ, Martin P, Chien J, Przepiorka D, Couriel D, Cowen EW, Dinndorf P, Farrell A, Hartzman R, Henslee-Downey J, Jacobsohn D, McDonald G, Mittleman B, Rizzo JD, Robinson M, Schubert M, Schultz K, Shulman H, Turner M, Vogelsang G, Flowers ME. National Institutes of Health consensus development project on criteria for clinical trials in chronic graft-versus-host disease: I. Diagnosis and staging working group report. *Biol Blood Marrow Transplant* 2005; **11**: 945-956 [PMID: 16338616 DOI: 10.1016/j.bbmt.2005.09.004]



- 2 **Woo SB**, Allen CM, Orden A, Porter D, Antin JH. Non-gingival soft tissue growths after allogeneic marrow transplantation. *Bone Marrow Transplant* 1996; **17**: 1127-1132 [PMID: [8807125](#)]
- 3 **Lee L**, Miller PA, Maxymiw WG, Messner HA, Rotstein LE. Intraoral pyogenic granuloma after allogeneic bone marrow transplant. Report of three cases. *Oral Surg Oral Med Oral Pathol* 1994; **78**: 607-610 [PMID: [7838468](#) DOI: [10.1016/0030-4220\(94\)90173-2](#)]
- 4 **Arora PD**, Silvestri L, Ganss B, Sodek J, McCulloch CA. Mechanism of cyclosporin-induced inhibition of intracellular collagen degradation. *J Biol Chem* 2001; **276**: 14100-14109 [PMID: [11278659](#) DOI: [10.1074/jbc.M010298200](#)]
- 5 **Al-Mohaya M**, Treister N, Al-Khadra O, Lehmann L, Padwa B, Woo SB. Calcineurin inhibitor-associated oral inflammatory polyps after transplantation. *J Oral Pathol Med* 2007; **36**: 570-574 [PMID: [17850443](#) DOI: [10.1111/j.1600-0714.2007.00557.x](#)]
- 6 **Suh JD**, Blackwell KE, Nabili V. Graft-versus-host disease of the tongue. *Otolaryngol Head Neck Surg* 2009; **140**: 272-273 [PMID: [19201305](#) DOI: [10.1016/j.otohns.2008.10.015](#)]
- 7 **Cheney-Peters D**, Lund TC. Oral Pyogenic Granuloma after Bone Marrow Transplant in the Pediatric/Adolescent Population: Report of 5 Cases. *J Pediatr Hematol Oncol* 2016; **38**: 570-573 [PMID: [27271813](#) DOI: [10.1097/MPH.0000000000000593](#)]
- 8 **Terasawa F**, Shirozu T, Moon M, Tatematsu T, Kouketsu A, Ishibashi K, Maeda M, Kaetsu A. Intraoral pseudotumor of lower lip mucosa due to cytomegalovirus infection after bone marrow transplantation in a leukemia patient: A case report. *J Oral Maxillofac Surg Med Pathol* 2013; **25**: 167-170 [DOI: [10.1016/j.ajoms.2012.12.004](#)]
- 9 **Demarosi F**, Soligo D, Lodi G, Moneghini L, Sardella A, Carrassi A. Squamous cell carcinoma of the oral cavity associated with graft vs host disease: report of a case and review of the literature. *Oral Surg Oral Med Oral Pathol Oral Radiol Endod* 2005; **100**: 63-69 [PMID: [15953918](#) DOI: [10.1016/j.tripleo.2004.12.008](#)]





Published by **Baishideng Publishing Group Inc**  
7041 Koll Center Parkway, Suite 160, Pleasanton, CA 94566, USA

**Telephone:** +1-925-3991568

**E-mail:** [bpgoffice@wjgnet.com](mailto:bpgoffice@wjgnet.com)

**Help Desk:** <https://www.f6publishing.com/helpdesk>

<https://www.wjgnet.com>

