World Journal of *Clinical Cases*

World J Clin Cases 2021 January 6; 9(1): 1-290





Published by Baishideng Publishing Group Inc

W J C C World Journal of Clinical Cases

Contents

Thrice Monthly Volume 9 Number 1 January 6, 2021

OPINION REVIEW

1 Necessary problems in re-emergence of COVID-19 Chen S, Ren LZ, Ouyang HS, Liu S, Zhang LY

REVIEW

8 COVID-19: An overview and a clinical update Krishnan A, Hamilton JP, Alqahtani SA, Woreta TA

ORIGINAL ARTICLE

Retrospective Cohort Study

24 Log odds of positive lymph nodes is a better prognostic factor for oesophageal signet ring cell carcinoma than N stage

Wang F, Gao SG, Xue Q, Tan FW, Gao YS, Mao YS, Wang DL, Zhao J, Li Y, Yu XY, Cheng H, Zhao CG, Mu JW

- 36 Modified procedure for prolapse and hemorrhoids: Lower recurrence, higher satisfaction Chen YY, Cheng YF, Wang QP, Ye B, Huang CJ, Zhou CJ, Cai M, Ye YK, Liu CB
- 47 Angiotensin converting enzymes inhibitors or angiotensin receptor blockers should be continued in COVID-19 patients with hypertension

Tian C, Li N, Bai Y, Xiao H, Li S, Ge QG, Shen N, Ma QB

Retrospective Study

61 Massively prolapsed intervertebral disc herniation with interlaminar endoscopic spine system Delta endoscope: A case series

Meng SW, Peng C, Zhou CL, Tao H, Wang C, Zhu K, Song MX, Ma XX

- 71 Primary lung cancer with radioiodine avidity: A thyroid cancer cohort study Lu YL, Chen ST, Ho TY, Chan WH, Wong RJ, Hsueh C, Lin SF
- 81 Is traumatic meniscal lesion associated with acute fracture morphology changes of tibia plateau? A series of arthroscopic analysis of 67 patients

Chen YD, Chen SX, Liu HG, Zhao XS, Ou WH, Li HX, Huang HX

Observational Study

91 Role of relaxin in diastasis of the pubic symphysis peripartum

Wang Y, Li YQ, Tian MR, Wang N, Zheng ZC

SYSTEMATIC REVIEWS

102 Chinese medicine formulas for nonalcoholic fatty liver disease: Overview of systematic reviews Dai L, Zhou WJ, Zhong LLD, Tang XD, Ji G



Contents

World Journal of Clinical Cases

Thrice Monthly Volume 9 Number 1 January 6, 2021

118 Comparative profile for COVID-19 cases from China and North America: Clinical symptoms, comorbidities and disease biomarkers

Badawi A, Vasileva D

META-ANALYSIS

133 Polymerase chain reaction-based tests for detecting Helicobacter pylori clarithromycin resistance in stool samples: A meta-analysis

Gong RJ, Xu CX, Li H, Liu XM

CASE REPORT

148 Surgery-first for a patient with mild hemifacial microsomia: A case report and review of literature Song JY, Yang H, He X, Gao S, Wu GM, Hu M, Zhang Y

163 Late-onset non-islet cell tumor hypoglycemia: A case report

> Matsumoto S, Yamada E, Nakajima Y, Yamaguchi N, Okamura T, Yajima T, Yoshino S, Horiguchi K, Ishida E, Yoshikawa M, Nagaoka J, Sekiguchi S, Sue M, Okada S, Fukuda I, Shirabe K, Yamada M

- 170 Risk of group aggregative behavior during COVID-19 outbreak: A case report Zuo H, Hu ZB, Zhu F
- 175 Low-grade fibromyxoid sarcoma of the liver: A case report Dugalic V, Ignjatovic II, Kovac JD, Ilic N, Sopta J, Ostojic SR, Vasin D, Bogdanovic MD, Dumic I, Milovanovic T
- 183 Treatment of Stanford type A aortic dissection with triple pre-fenestration, reduced diameter, and threedimensional-printing techniques: A case report

Zhang M, Tong YH, Liu C, Li XQ, Liu CJ, Liu Z

- 190 Hyperprolactinemia due to pituitary metastasis: A case report Liu CY, Wang YB, Zhu HQ, You JL, Liu Z, Zhang XF
- 197 Pulmonary thromboembolism after distal ulna and radius fractures surgery: A case report and a literature review

Lv B, Xue F, Shen YC, Hu FB, Pan MM

204 Myeloid neoplasm with eosinophilia and rearrangement of platelet-derived growth factor receptor beta gene in children: Two case reports

Wang SC, Yang WY

- 211 Sclerosing angiomatoid nodular transformation of the spleen: A case report and literature review Li SX, Fan YH, Wu H, Lv GY
- 218 Late recurrence of papillary thyroid cancer from needle tract implantation after core needle biopsy: A case report

Kim YH, Choi IH, Lee JE, Kim Z, Han SW, Hur SM, Lee J



Conto	World Journal of Clinical Case	
Contents Thrice Monthly Volume 9 Number 1 January 6, 20		
224	Atypical adult-onset Still's disease with an initial and sole manifestation of liver injury: A case report and review of literature	
	Yu F, Qin SY, Zhou CY, Zhao L, Xu Y, Jia EN, Wang JB	
232	Type A aortic dissection developed after type B dissection with the presentation of shoulder pain: A case report	
	Yin XB, Wang XK, Xu S, He CY	
236	Hemosuccus pancreaticus caused by gastroduodenal artery pseudoaneurysm associated with chronic pancreatitis: A case report and review of literature	
	Cui HY, Jiang CH, Dong J, Wen Y, Chen YW	
245	Endoscopic treatment for acute appendicitis with coexistent acute pancreatitis: Two case reports	
	Du ZQ, Ding WJ, Wang F, Zhou XR, Chen TM	
252	Residual tumor and central lymph node metastasis after thermal ablation of papillary thyroid carcinoma: A case report and review of literature	
	Hua Y, Yang JW, He L, Xu H, Huo HZ, Zhu CF	
262	Endoscopic salvage treatment of histoacryl after stent application on the anastomotic leak after gastrectomy: A case report	
	Kim HS, Kim Y, Han JH	
267	Immunosuppressant treatment for IgG4-related sclerosing cholangitis: A case report <i>Kim JS, Choi WH, Lee KA, Kim HS</i>	
274	Intraparenchymal hemorrhage after surgical decompression of an epencephalon arachnoid cyst: A case report	
	Wang XJ	
278	Krukenberg tumor with concomitant ipsilateral hydronephrosis and spermatic cord metastasis in a man: A case report	
	Tsao SH, Chuang CK	
284	Simultaneous bilateral acromial base fractures after staged reverse total shoulder arthroplasty: A case report	
	Kim DH, Kim BS, Cho CH	



Contents

Thrice Monthly Volume 9 Number 1 January 6, 2021

ABOUT COVER

Editorial Board Member of World Journal of Clinical Cases, Dr. Antonio Corvino is a PhD in the Motor Science and Wellness Department of University of Naples "Parthenope". After obtaining his MD degree from the School of Medicine, Second University of Naples (2008), he completed a residency in Radiology at the University of Naples Federico II (2014). Following post-graduate training at the Catholic University of Rome, yielding a second level Master's degree in "Internal Ultrasound Diagnostic and Echo-Guided Therapies" (2015), he served on the directive board of Young Directive of Italian Society of Ultrasound in Medicine and Biology (2016-2018). His ongoing research interests involve ultrasound and ultrasound contrast media in abdominal and non-abdominal applications, mainly in gastrointestinal, hepatic, vascular, and musculoskeletal imaging. (L-Editor: Filipodia)

AIMS AND SCOPE

The primary aim of World Journal of Clinical Cases (WJCC, World J Clin Cases) is to provide scholars and readers from various fields of clinical medicine with a platform to publish high-quality clinical research articles and communicate their research findings online.

WJCC mainly publishes articles reporting research results and findings obtained in the field of clinical medicine and covering a wide range of topics, including case control studies, retrospective cohort studies, retrospective studies, clinical trials studies, observational studies, prospective studies, randomized controlled trials, randomized clinical trials, systematic reviews, meta-analysis, and case reports.

INDEXING/ABSTRACTING

The WJCC is now indexed in Science Citation Index Expanded (also known as SciSearch®), Journal Citation Reports/Science Edition, PubMed, and PubMed Central. The 2020 Edition of Journal Citation Reports® cites the 2019 impact factor (IF) for WJCC as 1.013; IF without journal self cites: 0.991; Ranking: 120 among 165 journals in medicine, general and internal; and Quartile category: Q3.

RESPONSIBLE EDITORS FOR THIS ISSUE

Production Editor: Yan-Xia Xing; Production Department Director: Yun-Xiaojian Wu; Editorial Office Director: Jin-Lei Wang.

NAME OF JOURNAL World Journal of Clinical Cases	INSTRUCTIONS TO AUTHORS https://www.wignet.com/bpg/gerinfo/204
ISSN	GUIDELINES FOR ETHICS DOCUMENTS
ISSN 2307-8960 (online)	https://www.wjgnet.com/bpg/GerInfo/287
LAUNCH DATE	GUIDELINES FOR NON-NATIVE SPEAKERS OF ENGLISH
April 16, 2013	https://www.wjgnet.com/bpg/gerinfo/240
FREQUENCY	PUBLICATION ETHICS
Thrice Monthly	https://www.wjgnet.com/bpg/GerInfo/288
EDITORS-IN-CHIEF	PUBLICATION MISCONDUCT
Dennis A Bloomfield, Sandro Vento, Bao-gan Peng	https://www.wignet.com/bpg/gerinfo/208
EDITORIAL BOARD MEMBERS	ARTICLE PROCESSING CHARGE
https://www.wjgnet.com/2307-8960/editorialboard.htm	https://www.wignet.com/bpg/gerinfo/242
PUBLICATION DATE	STEPS FOR SUBMITTING MANUSCRIPTS
January 6, 2021	https://www.wjgnet.com/bpg/GerInfo/239
COPYRIGHT	ONLINE SUBMISSION
© 2021 Baishideng Publishing Group Inc	https://www.f6publishing.com

© 2021 Baishideng Publishing Group Inc. All rights reserved. 7041 Koll Center Parkway, Suite 160, Pleasanton, CA 94566, USA E-mail: bpgoffice@wjgnet.com https://www.wjgnet.com



W J C C World Journal of Clinical Cases

Submit a Manuscript: https://www.f6publishing.com

World J Clin Cases 2021 January 6; 9(1): 218-223

DOI: 10.12998/wjcc.v9.i1.218

ISSN 2307-8960 (online)

CASE REPORT

Late recurrence of papillary thyroid cancer from needle tract implantation after core needle biopsy: A case report

Yon-Hee Kim, In-Ho Choi, Jong-Eun Lee, Zisun Kim, Sun-Wook Han, Sung-Mo Hur, Jihyoun Lee

ORCID number: Yon-Hee Kim 0000-0001-6276-7459; In-Ho Choi 0000-0002-1551-6849; Jong-Eun Lee 0000-0003-2938-4960; Zi-Sun Kim 0000-0002-1413-2800; Sun-Wook Han 0000-0002-0671-1212; Sung-Mo Hur 0000-0001-8547-5635; Ji-Hyoun Lee 0000-0003-0041-8717.

Author contributions: Lee J and Kim YH designed research; Lee JH, Kim YH, Choi IH, Lee JE, Kim Z, Han SW, and Hur SM performed research, analyzed data, and wrote the paper; all authors have read and approve the final manuscript.

Informed consent statement:

Approval from the institutional review board was obtained (IRB No. 2020-05-007) for this case review regarding to waiver of informed consent from the patient.

Conflict-of-interest statement: All authors have no potential conflicts of interest to disclose.

CARE Checklist (2016) statement: This case report was revised according to the CARE checklist.

Open-Access: This article is an open-access article that was selected by an in-house editor and fully peer-reviewed by external reviewers. It is distributed in accordance with the Creative Commons Attribution NonCommercial (CC BY-NC 4.0)

Yon-Hee Kim, In-Ho Choi, Department of Pathology, Soonchunhyang University Seoul Hospital, Seoul 04401, South Korea

Jong-Eun Lee, Sun-Wook Han, Department of Surgery, Soonchunhyang University Cheonan Hospital, Cheonan 31151, South Korea

Zisun Kim, Sung-Mo Hur, Department of Surgery, Soonchunhyang University Bucheon Hospital, Buchoen 14584, South Korea

Jihyoun Lee, Department of Surgery, Soonchunhyang University Seoul Hospital, Seoul 04401, South Korea

Corresponding author: Jihyoun Lee, MD, PhD, Associate Professor, Department of Surgery, Soonchunhyang University Seoul Hospital, 59, Daesagwan Road, Yongsan-gu, Seoul 04401, South Korea. lhthof@gmail.com

Abstract

BACKGROUND

Papillary thyroid cancer (PTC) has good prognosis so that the local recurrence or distant metastasis can occur later on the lifetime follow up. In this study, we report recurrence of PTC in subcutaneous area combined with lymph node metastasis. A suspicion of needle tract implantation after core needle biopsy was found.

CASE SUMMARY

A 66-year-old female patients who underwent right thyroid lobectomy for PTC complained of palpable nodule on anterior neck area. The location of the palpable nodule was not associated with her postoperative scar. After excision of the skin tumor, it was diagnosed as recurrence of PTC. Furthermore, results of subsequent imaging showed lymph node metastasis on her right cervical area. According to the previous medical records, the patient received core needle biopsy through the neck of the patient midline and hematoma was noted after the procedure. The time interval from the first diagnosis to local recurrence or metastasis to the skin and lymph nodes was ten years. As treatment, the patient underwent lymph node dissection in the right and completion thyroidectomy for radioisotope treatment.

CONCLUSION

Needle tract implantation can occur after core needle biopsy. Further studies are needed to compare core-needle biopsy and fine-needle aspiration.



license, which permits others to distribute, remix, adapt, build upon this work non-commercially, and license their derivative works on different terms, provided the original work is properly cited and the use is non-commercial. See: htt p://creativecommons.org/License s/by-nc/4.0/

Manuscript source: Unsolicited manuscript

Specialty type: Oncology

Country/Territory of origin: South Korea

Peer-review report's scientific quality classification

Grade A (Excellent): 0 Grade B (Very good): 0 Grade C (Good): C, C, C Grade D (Fair): 0 Grade E (Poor): 0

Received: July 28, 2020 Peer-review started: July 28, 2020 First decision: November 3, 2020 Revised: November 5, 2020 Accepted: November 21, 2020 Article in press: November 21, 2020 Published online: January 6, 2021

P-Reviewer: Casella C, Handra-Luca A, Munoz M S-Editor: Zhang H L-Editor: A P-Editor: Li JH



Key Words: Thyroid cancer; Papillary; Neoplasm seeding; Biopsy; Large-core needle; Neoplasm recurrence; Local; Case report; Image-guided biopsy

©The Author(s) 2021. Published by Baishideng Publishing Group Inc. All rights reserved.

Core Tip: Local recurrence of papillary thyroid cancer can occur in the late period. Clinicians should pay attention to needle tract implantation related core needle biopsy.

Citation: Kim YH, Choi IH, Lee JE, Kim Z, Han SW, Hur SM, Lee J. Late recurrence of papillary thyroid cancer from needle tract implantation after core needle biopsy: A case report. World J Clin Cases 2021; 9(1): 218-223

URL: https://www.wjgnet.com/2307-8960/full/v9/i1/218.htm DOI: https://dx.doi.org/10.12998/wjcc.v9.i1.218

INTRODUCTION

Papillary thyroid carcinoma (PTC) has good prognosis and the survivals have been assessed as 10 years, which is exceeding 90%. Smaller tumors can be incidentally found by ultrasound before evident symptoms emerged, PTCs less than 1 cm has excellent prognosis. The recurrence rate are higher in young age but the outcome is better than the older patients^[1]. It has been known that the most common site of distant metastasis is lung, followed by bones and multiple organ involvement^[2].

Fine needle aspiration cytology (FNAC) is widely used for the diagnosis of PTC. It is considered safe and effective due to the low chance of fatal complications. Needle tract implantation (NTI) from FNAC was reported in less than 0.2% of the cases^[3]. However, NTI from core needle biopsy (CNB) has not yet been investigated. In a retrospective analysis of 11745 PTC patients, 9.1% of NTI patients showed local recurrence, while 40.9% had distant metastasis during follow-up^[4].

The authors found late skin recurrence combined with lymph node metastasis of PTC, presumably from NTI after CNB.

CASE PRESENTATION

Chief complaints

A 66-year-old female patient with the chief complaint of an anterior neck mass sought consult from our surgical department.

History of present illness

The mass was located midline to the right side. It was first noticed a few months ago. She claimed that it rapidly grew one month prior to consultation.

She had a 4-cm scar from her previous right thyroid lobectomy ten years ago. At her initial visit for the thyroidectomy, an irregular ill-defined mixed hypoechogenic nodule with internal calcification was found on the mid pole of the right thyroid (Figure 1A). FNAC along with CNB using a 20-gauge Franseen needle was performed at the time of diagnosis, there found a hematoma after procedure (Figure 1B). A pathologic report revealed an 8-mm papillary carcinoma with focal extension to perithyroidal soft tissue without resection margin involvement and lymph nodal metastasis. The patient was lost to follow-up for 115 months until she noted a soft tissue mass on anterior neck.

History of past illness

She was taking medication for hypertension and hyperlipidemia few years ago, except that there were no other diseases diagnosed.

Personal and family history

She did not have any other family members that have thyroid cancer, or other type of cancers.



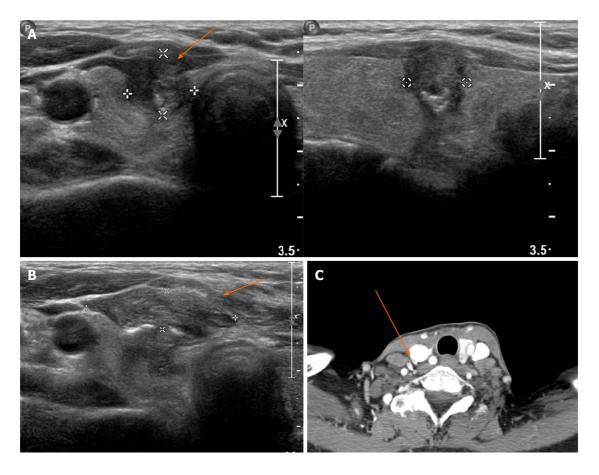

Figure 1 Radiologic images of initial diagnosis of papillary thyroid cancer. A: Tumor located in right middle lobe of the thyroid; B: Postprocedural hematoma after core needle biopsy through isthmus observed by ultrasonography; C: Presents computed tomography of enlarged lymph node at level IV, performed after excisional biopsy of skin tumor.

Physical examination

The 1.4 cm \times 0.65 cm nodule was palpated 5 mm away from previous operative scar. The nodule was not, in any way or form, connected to the previous scar. The mass was located subcutaneously, slightly movable, and tense. Excisional biopsy without FNAC or CNB was performed under local anesthesia with an elliptical excision using previous scar. After excision, the mass was revealed to be a papillary carcinoma on soft tissue. Her previous medical records were reviewed.

Laboratory examinations

On the laboratory test before the second surgery, thyroid hormone test including TSH, free T4, T3 were within normal range. Serum thyroglobulin level was 13.8 ng/mL (3.5-77 ng/mL), and the antibody to thyroglobulin was 11.9 IU/mL (0-115 IU/mL).

Imaging examinations

Additional imaging studies were preformed to find out another metastatic lesion. A suspicious metastatic lymph node measured 5 mm on level IV was observed on the right cervical area through ultrasound and computed tomography imaging (Figure 1C). Furthermore, FNAC confirmed the presence of a metastatic lymph node. Thyroglobulin level were greater than 500 ng/mL in the aspirate.

FINAL DIAGNOSIS

During the gross examination for excisional biopsy of skin and soft tissue, the specimen reveals a round light yellow to brown solid soft mass without necrosis in the superficial subcutaneous layer, measuring 1.4 cm × 1.0cm, Figure 2A. On microscopic examination, it shows a relatively well defined round solid mass in subcutaenous. It reveals neither lymph nodal architecture nor residual thyroid tissue in the submitted specimen, Figure 2B. The mass is composed of multiple papillary architecture showing



WJCC | https://www.wjgnet.com

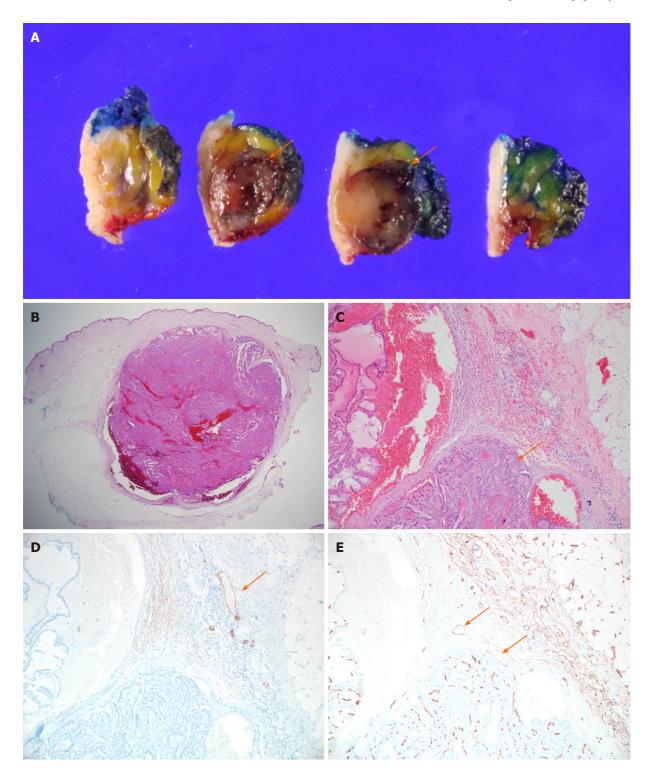

Figure 2 Macroscopic finding and microscopic images of recurrent papillary thyroid carcinoma in soft tissue. A: Shows a round light yellow to brown solid soft mass showing focal hemorrhage without necrosis in the superficial subcutaneous layer, measuring 1.4 cm × 1.0 cm; B: Shows a relatively well defined round solid mass in subcutaneous layer in low power field examination. No lymph nodal tissue or residual thyroid tissue was found in the submitted specimen [hematoxylin-eosin (H&E), × 12.5]; C: The mass shows multiple papillary architecture showing nuclear enlargement, nuclear groove and inclusion which is shown in typical papillary thyroid carcinoma (H&E, × 100); D and E: Neither lymphovascular nor perineural invasion was observed in tumor (D2-40, × 100 and CD34, × 100, respectively).

nuclear enlargement, nuclear groove and inclusion which is shown in typical papillary thyroid carcinoma, Figure 2C. The tumor reveals neither lymphatic nor perineural invasion using histologic features. And the results of immunohistochemical stainings, Figure 2D and E. Using the deeper cut section, the tumor reveals no lymph node architecture.

Completion thyroidectomy with modified radical neck dissection on the right cervical lymph node was performed. There were no further malignant findings on the



Baisbideng® WJCC https://www.wjgnet.com

remnant thyroid tissue. Lymph node metastasis was found in 3 out of 19 nodes. The maximal size of lymph node metastasis is 1.2 mm without extranodal soft tissue extension. There were no immediate surgical complications. Due to the patient's clinical history and pathologic findings on the excisional biopsy (Figure 2), the anterior neck mass was suspected to be a local recurrence of her initial tumor, rather than metastasis to the skin.

TREATMENT

Radioisotope treatment was provided after surgery (100 mCi).

OUTCOME AND FOLLOW-UP

After the radioisotope treatment, serum thyroglobulin level maintained less than 0.1 ng/mL after 10 mo after surgery.

DISCUSSION

We found a late recurrence of subcutaneous NTI after needle biopsy in PTC patients combined with lymph node metastasis. No significant findings suggested whether the nodule was NTI or metastasis. Cutaneous or intramuscular metastasis of thyroid cancer is rare^[5]. Therefore, the direction of biopsy needle tract, seedings in linear fashion, seedings not accompanied by lymphoid or neurovascular tissue, and its presence away from the initial surgical incision, led us to a diagnosis of NTI, rather than soft tissue metastasis. NTI may be a manifestation of an underlying disease, particularly lymph node metastasis as presented in this case.

CNB has applied to thyroid nodule evaluation because of some inconclusive results from FNAC. Its routine use is not recommended by several guidelines because of limited evidence so far^[6,7]. CNB use is accepted as complementary modality after FNAC, compared to repeated FNAC. Pain, hematoma, edema, hoarseness, and infection are common complications of CNB. It can be safely performed by an expert and under ultrasonography guidance.

The cumulative incidence of NTI after FNAC of PTC was reportedly 0.1% after five years and 0.3% after ten years^[4]. The time interval between FNAC and NTI in PTC was reported to range from six months to seven years^[8]. In this case, our patient exhibited symptoms at a relatively later time period of almost 10 years (115 mo). NTI can occur in any type of cancer, but it has been accepted as the benefit overrides the harm^[9,10]. One of the factors related to NTI reported in other cancer types is needle diameter, suggesting that a similar pattern can occur during CNB in the thyroid. Although, it has not been established in any form of thyroid cancer.

Evaluation of 26 NTI patients showed that old age, lymph node metastasis, and extrathyroidal extension were related to NTI^[11]. In this case, the patient was above 55 years old and had aggressive feature of extrathyroidal extension. For FNAC, there are a few tips from experts to avoid NTI such as removing negative pressure during needle withdrawal, removing sternothyroid muscle during thyroidectomy, or using ultrasound guidance to prevent seeding on the posterior part of thyroid^[8]. Currently, there is no evidence to avoid NTI in CNB.

We found a post-biopsy hematoma due to CNB. The incidence of hematoma was found to be greater in CNB than in FNAC^[12], regardless of the nodule size, nodule composition, malignancy suspicion by ultrasound, or vascularity. There is no direct evidence that post-biopsy hematoma is related to NTI. Rather, a hypothesis that hematoma can prevent the healing of the needle tract suggests its action as a pool for disseminating tumor cells into the surrounding tissue.

The role of CNB can be less effective in other differentiated thyroid carcinomas^[13,14]. In this case, although NTI may act as a clue to diagnose the patient with lymph node metastasis, using the FNAC and CNB simultaneously on initial diagnosis should be refrained when the ultrasound results shows a nodule highly suspicious for PTC.

Zaisbideng® WJCC | https://www.wjgnet.com

CONCLUSION

To directly compare the occurrence of NTI between FNAC and CNB, a larger population and a longer observation time is required. A late recurrence of PTC in a CNB site suggests that clinicians must carefully choose diagnostic method for PTC patients. Furthermore, signs of post-biopsy hematoma in NTI should be more thoroughly investigated in the future.

REFERENCES

- Gilliland FD, Hunt WC, Morris DM, Key CR. Prognostic factors for thyroid carcinoma. A 1 population-based study of 15,698 cases from the Surveillance, Epidemiology and End Results (SEER) program 1973-1991. Cancer 1997; 79: 564-573 [PMID: 9028369 DOI: 10.1002/(sici)1097-0142(19970201)79:3<564::aid-cncr20>3.0.co;2-0]
- Ruegemer JJ, Hay ID, Bergstralh EJ, Ryan JJ, Offord KP, Gorman CA. Distant metastases in differentiated thyroid carcinoma: a multivariate analysis of prognostic variables. J Clin Endocrinol Metab 1988; 67: 501-508 [PMID: 3410936 DOI: 10.1210/jcem-67-3-501]
- Ito Y, Tomoda C, Uruno T, Takamura Y, Miya A, Kobayashi K, Matsuzuka F, Kuma K, Miyauchi A. 3 Needle tract implantation of papillary thyroid carcinoma after fine-needle aspiration biopsy. World J Surg 2005; 29: 1544-1549 [PMID: 16311845 DOI: 10.1007/s00268-005-0086-x]
- Hayashi T, Hirokawa M, Higuchi M, Kudo T, Ito Y, Miyauchi A. Needle Tract Implantation Following Fine-Needle Aspiration of Thyroid Cancer. World J Surg 2020; 44: 378-384 [PMID: 31515571 DOI: 10.1007/s00268-019-05161-1]
- 5 Alwaheeb S, Ghazarian D, Boerner SL, Asa SL. Cutaneous manifestations of thyroid cancer: a report of four cases and review of the literature. J Clin Pathol 2004; 57: 435-438 [PMID: 15047753 DOI: 10.1136/jcp.2003.012922]
- 6 Haugen BR, Alexander EK, Bible KC, Doherty GM, Mandel SJ, Nikiforov YE, Pacini F, Randolph GW, Sawka AM, Schlumberger M, Schuff KG, Sherman SI, Sosa JA, Steward DL, Tuttle RM, Wartofsky L. 2015 American Thyroid Association Management Guidelines for Adult Patients with Thyroid Nodules and Differentiated Thyroid Cancer: The American Thyroid Association Guidelines Task Force on Thyroid Nodules and Differentiated Thyroid Cancer. Thyroid 2016; 26: 1-133 [PMID: 26462967 DOI: 10.1089/thy.2015.0020]
- Na DG, Baek JH, Jung SL, Kim JH, Sung JY, Kim KS, Lee JH, Shin JH, Choi YJ, Ha EJ, Lim HK, 7 Kim SJ, Hahn SY, Lee KH, Choi YJ, Youn I, Kim YJ, Ahn HS, Ryu JH, Baek SM, Sim JS, Jung CK, Lee JH; Korean Society of Thyroid Radiology (KSThR) and Korean Society of Radiology. Core Needle Biopsy of the Thyroid: 2016 Consensus Statement and Recommendations from Korean Society of Thyroid Radiology. Korean J Radiol 2017; 18: 217-237 [PMID: 28096731 DOI: 10.3348/kjr.2017.18.1.217
- Polyzos SA, Anastasilakis AD. A systematic review of cases reporting needle tract seeding following 8 thyroid fine needle biopsy. World J Surg 2010; 34: 844-851 [PMID: 20049437 DOI: 10.1007/s00268-009-0362-2]
- Gobien RP. Aspiration biopsy of the solitary thyroid nodule. Radiol Clin North Am 1979; 17: 543-554 [PMID: 531197]
- 10 Hales MS, Hsu FS. Needle tract implantation of papillary carcinoma of the thyroid following aspiration biopsy. Acta Cytol 1990; 34: 801-804 [PMID: 2256415]
- Ito Y, Hirokawa M, Higashiyama T, Takamura Y, Kobayashi K, Miya A, Miyauchi A. Clinical 11 significance and prognostic impact of subcutaneous or intrastrap muscular recurrence of papillary thyroid carcinoma. J Thyroid Res 2012; 2012: 819797 [PMID: 21845228 DOI: 10.1155/2012/819797
- Chae IH, Kim EK, Moon HJ, Yoon JH, Park VY, Kwak JY. Ultrasound-guided fine needle aspiration 12 versus core needle biopsy: comparison of post-biopsy hematoma rates and risk factors. Endocrine 2017; **57**: 108-114 [PMID: 28508192 DOI: 10.1007/s12020-017-1319-0]
- Renshaw AA, Pinnar N. Comparison of thyroid fine-needle aspiration and core needle biopsy. Am J 13 Clin Pathol 2007; 128: 370-374 [PMID: 17709309 DOI: 10.1309/07TL3V58337TXHMC]
- 14 Yeon JS, Baek JH, Lim HK, Ha EJ, Kim JK, Song DE, Kim TY, Lee JH. Thyroid nodules with initially nondiagnostic cytologic results: the role of core-needle biopsy. Radiology 2013; 268: 274-280 [PMID: 23525204 DOI: 10.1148/radiol.13122247]

WJCC | https://www.wjgnet.com



Published by Baishideng Publishing Group Inc 7041 Koll Center Parkway, Suite 160, Pleasanton, CA 94566, USA Telephone: +1-925-3991568 E-mail: bpgoffice@wjgnet.com Help Desk: https://www.f6publishing.com/helpdesk https://www.wjgnet.com

