# World Journal of *Clinical Cases*

World J Clin Cases 2021 April 6; 9(10): 2160-2418





Published by Baishideng Publishing Group Inc

W J C C World Journal of Clinical Cases

# Contents

# Thrice Monthly Volume 9 Number 10 April 6, 2021

# **MINIREVIEWS**

2160 Tertiary peritonitis: A disease that should not be ignored Marques HS, Araújo GRL, da Silva FAF, de Brito BB, Versiani PVD, Caires JS, Milet TC, de Melo FF

## 2170 SARS-CoV-2, surgeons and surgical masks

Khalil MI, Banik GR, Mansoor S, Alqahtani AS, Rashid H

# **ORIGINAL ARTICLE**

# **Case Control Study**

2181 Iguratimod promotes transformation of mononuclear macrophages in elderly patients with rheumatoid arthritis by nuclear factor-KB pathway

Liu S, Song LP, Li RB, Feng LH, Zhu H

# **Retrospective Study**

2192 Factors associated with overall survival in early gastric cancer patients who underwent additional surgery after endoscopic submucosal dissection

Zheng Z, Bu FD, Chen H, Yin J, Xu R, Cai J, Zhang J, Yao HW, Zhang ZT

- 2205 Epidemiological and clinical characteristics of 65 hospitalized patients with COVID-19 in Liaoning, China Zhang W, Ban Y, Wu YH, Liu JY, Li XH, Wu H, Li H, Chen R, Yu XX, Zheng R
- 2218 Comprehensive clinicopathologic characteristics of intraabdominal neurogenic tumors: Single institution experience

Simsek C, Uner M, Ozkara F, Akman O, Akyol A, Kav T, Sokmensuer C, Gedikoglu G

2228 Distribution and drug resistance of pathogens in burn patients in China from 2006 to 2019 Chen H, Yang L, Cheng L, Hu XH, Shen YM

# **Observational Study**

2238 Impact of simethicone on bowel cleansing during colonoscopy in Chinese patients Zhang H, Liu J, Ma SL, Huang ML, Fan Y, Song M, Yang J, Zhang XX, Song QL, Gong J, Huang PX, Zhang H

# **Prospective Study**

Effect of suspension training on neuromuscular function, postural control, and knee kinematics in anterior 2247 cruciate ligament reconstruction patients

Huang DD, Chen LH, Yu Z, Chen QJ, Lai JN, Li HH, Liu G

# **CASE REPORT**

2259 Turner syndrome with positive SRY gene and non-classical congenital adrenal hyperplasia: A case report He MN, Zhao SC, Li JM, Tong LL, Fan XZ, Xue YM, Lin XH, Cao Y



<ul> <li>Mechanical thrombectomy for acute occlusion of the posterior inferior cerebellar artery: A case report <i>Zhang HB, Wang P, Wang Y, Wang JH, Li Z, Li R</i></li> <li>Bilateral retrocorneal hyaline scrolls secondary to asymptomatic congenital syphilis: A case report <i>Jin YQ. Hu YP. Dai Q. Wu SQ</i></li> <li>Recurrent undifferentiated embryonal sarcoma of the liver in adult patient treated by pembrolizumab: case report <i>Yu XH, Huang J, Ge NJ, Yang YF, Zhao JY</i></li> <li>Adult onset type 2 familial hemophagocytic lymphohistiocytosis with <i>PRF1</i> c.65delC/c.163C&gt;T compoun heterozygous mutations: A case report <i>Liu XY, Nie YB, Chen XJ, Gao XH, Zhai LJ, Min FL</i></li> <li>Salvage of vascular graft infections <i>via</i> vacuum sealing drainage and rectus femoris muscle flat transposition: A case report <i>Zhang P, Tao FL, Li QH, Zhou DS, Liu FX</i></li> <li>Innovative chest wall reconstruction with a locking plate and cement spacer after radical resection chondrosarcoma in the sternum: A case report <i>Lin CW, Ho TY, Yeh CW, Chen HT, Chiang IP, Fong YC</i></li> <li>Changes in sleep parameters following biomimetic oral appliance therapy: A case report <i>Singh GD, Kherani S</i></li> <li>Bone remodeling in sigmoid sinus diverticulum after stenting for transverse sinus stenosis in pulsati timuitus: A case report <i>Qiu XY, Zhao PF, Ding HY, Li XS, Lv H, Yang ZH, Gong SS, Jin L, Wang ZC</i></li> <li>Prolonged use of bedaquiline in two patients with pulmonary extensively drug-resistant tuberculosis: Tv case reports <i>Gao JT, Xie L, Ma LP, Shu W, Zhang LJ, Ning YJ, Xie SH, Liu YH, Gao MQ</i></li> <li>Low-grade mucinous appendiceal neoplasm mimicking an ovarian lesion: A case report and review literature <i>Barges AL, Reis-de-Carvalho C, Chordo M, Pereira H, Djokovic D</i></li> </ul>		World Journal of Clinical Cases
<ul> <li><i>Zhung HB, Wang P, Wang Y, Wang JH, Li Z, Li R</i></li> <li>2274 Bilateral retrocorneal hyaline scrolls secondary to asymptomatic congenital syphilis: A case report <i>Jin YQ, Hu YP, Dai Q, Wu SQ</i></li> <li>2281 Recurrent undifferentiated embryonal sarcoma of the liver in adult patient treated by pembrolizumab: case report <i>Yu XH, Huang J, Ge NJ, Yang YF, Zhao JY</i></li> <li>2289 Adult onset type 2 familial hemophagocytic lymphohistiocytosis with <i>PRF1</i> c.65delC/c.163C&gt;T compoun heterozygous mutations: A case report <i>Liu XY, Nie YB, Chen XJ, Gao XH, Zhai LJ, Min FL</i></li> <li>2296 Salvage of vascular graft infections <i>via</i> vacuum sealing drainage and rectus femoris muscle flit <i>Zhang P, Tao FL, Li QH, Zhou DS, Liu FX</i></li> <li>2302 Innovative chest wall reconstruction with a locking plate and cement spacer after radical resection chondrosarcoma in the sternum: A case report <i>Lin CW, Ho TY, Yeh CW, Chen HT, Chiang IP, Fong YC</i></li> <li>2310 Changes in sleep parameters following biomimetic oral appliance therapy: A case report <i>Singh GD, Kherani S</i></li> <li>2300 Bone remodeling in sigmoid sinus diverticulum after stenting for transverse sinus stenosis in pulsati funtitus: A case report <i>Qiu XY, Zhao PF, Ding HY, Li XS, Lv H, Yang ZH, Gong SS, Jin L, Wang ZC</i></li> <li>2316 Prolonged use of bedaquiline in two patients with pulmonary extensively drug-resistant tuberculosis: Tv case reports <i>Gao JT, Xie J, Ma LP, Shu W, Zhang LJ, Ning YJ, Xie SH, Liu YH, Gao MQ</i></li> <li>2334 Low-grade mucinous appendiceal neoplasm mimicking an ovarian lesion: A case report and review literature <i>Borges AL, Reis-de-Carvalho C, Chordo M, Pereira H, Djokovic D</i></li> <li>2344 Granulomatosis with polyangiitis presenting as high fever with diffuse alveolar hemorrhage and oth media: A case report</li> </ul>	Conter	its Thrice Monthly Volume 9 Number 10 April 6, 2021
<ul> <li>2274 Bilateral retrocorneal hyaline scrolls secondary to asymptomatic congenital syphilis: A case report <i>Jin YQ. Hu YP. Dai Q. Wu SQ</i></li> <li>2281 Recurrent undifferentiated embryonal sarcoma of the liver in adult patient treated by pembrolizumab: case report <i>Yu XH, Huang J. Ge NJ, Yang YF, Zhao JY</i></li> <li>2289 Adult onset type 2 familial hemophagocytic lymphohistiocytosis with <i>PRF1</i> c.65delC/c.163C&gt;T compour heterozygous mutations: A case report <i>Liu XY, Nie YB, Chen XJ, Gao XH, Zhai LJ, Min FL</i></li> <li>2296 Salvage of vascular graft infections <i>via</i> vacuum sealing drainage and rectus femoris muscle flat maposition: A case report <i>Zhang P, Tao FL, Li QH, Zhou DS, Liu FX</i></li> <li>2302 Innovative chest wall reconstruction with a locking plate and cement spacer after radical resection chondrosarcoma in the sternum: A case report <i>Lin CW, Ho TY, Yeh CW, Chen HT, Chiang IP, Fong YC</i></li> <li>2312 Changes in sleep parameters following biomimetic oral appliance therapy: A case report <i>Singh GD, Kherani S</i></li> <li>2320 Bone remodeling in sigmoid sinus diverticulum after stenting for transverse sinus stenosis in pulsati funtitus: A case report <i>Qiu XY, Zhao PF, Ding HY, Li XS, Lv H, Yang ZH, Gong SS, Jin L, Wang ZC</i></li> <li>2336 Prolonged use of bedaquiline in two patients with pulmonary extensively drug-resistant tuberculosis: Tv case reports <i>Gao JT, Xie L, Ma LP, Shu W, Zhang LJ, Ning YJ, Xie SH, Liu YH, Gao MQ</i></li> <li>2334 Low-grade mucinous appendiceal neoplasm mimicking an ovarian lesion: A case report and review literature <i>Borges AL, Reis-de-Carvalho C, Chorão M, Pereira H, Djokovic D</i></li> <li>2344 Granulomatosis with polyangiitis presenting as high fever with diffuse alveolar hemorrhage and otim media: A case report</li> </ul>	2268	Mechanical thrombectomy for acute occlusion of the posterior inferior cerebellar artery: A case report
<ul> <li>Jin YQ, Hu YP, Dai Q, Wu SQ</li> <li>2281 Recurrent undifferentiated embryonal sarcoma of the liver in adult patient treated by pembrolizumab: case report</li> <li>Yu XH, Huang J, Ge NJ, Yang YF, Zhao JY</li> <li>2289 Adult onset type 2 familial hemophagocytic lymphohistiocytosis with <i>PRF1</i> c.65delC/c.163C&gt;T compound heterozygous mutations: A case report</li> <li>Liu XY, Nie YB, Chen XJ, Gao XH, Zhai LJ, Min FL</li> <li>2296 Salvage of vascular graft infections via vacuum sealing drainage and rectus femoris muscle flattransposition: A case report</li> <li>Zhang P, Tao FL, Li QH, Zhou DS, Liu FX</li> <li>2302 Innovative chest wall reconstruction with a locking plate and cement spacer after radical resection chondrosarcoma in the sternum: A case report</li> <li>Lin CW, Ho TY, Yeh CW, Chen HT, Chiang IP, Fong YC</li> <li>2312 Changes in sleep parameters following biomimetic oral appliance therapy: A case report <i>Singh GD, Kherani S</i></li> <li>2320 Bone remodeling in sigmoid sinus diverticulum after stenting for transverse sinus stenosis in pulsati tinnitus: A case report <i>Qiu XY, Zhao PF, Ding HY, Li XS, Lv H, Yang ZH, Gong SS, Jin L, Wang ZC</i></li> <li>2326 Prolonged use of bedaquiline in two patients with pulmonary extensively drug-resistant tuberculosis: Tv case reports <i>Gao JT, Xie L, Ma LP, Shu W, Zhang LJ, Ning YJ, Xie SH, Liu YH, Gao MQ</i></li> <li>2334 Low-grade mucinous appendiceal neoplasm mimicking an ovarian lesion: A case report and review literature <i>Borges AL, Reis-de-Carvalho C, Chorão M, Pereira H, Djokovic D</i></li> <li>2344 Granulomatosis with polyangiitis presenting as high fever with diffuse alveolar hemorrhage and ottimedia: A case report</li> </ul>		Zhang HB, Wang P, Wang Y, Wang JH, Li Z, Li R
<ul> <li>2281 Recurrent undifferentiated embryonal sarcoma of the liver in adult patient treated by pembrolizumab: case report <i>Yu XII, Huang J, Ge NJ, Yang YF, Zhao JY</i></li> <li>2289 Adult onset type 2 familial hemophagocytic lymphohistiocytosis with <i>PRF1</i> c.65delC/c.163C&gt;T compound heterozygous mutations: A case report <i>Liu XY, Nie YB, Chen XJ, Gao XH, Zhai LJ, Min FL</i></li> <li>2296 Salvage of vascular graft infections <i>via</i> vacuum sealing drainage and rectus femoris muscle flat transposition: A case report <i>Zhang P, Tao FL, Li QH, Zhou DS, Liu FX</i></li> <li>2302 Innovative chest wall reconstruction with a locking plate and cement spacer after radical resection chondrosarcoma in the sternum: A case report <i>Lin CW, Ho TY, Yeh CW, Chen HT, Chiang IP, Fong YC</i></li> <li>2312 Changes in sleep parameters following biomimetic oral appliance therapy: A case report <i>Singh GD, Kherani S</i></li> <li>2320 Bone remodeling in sigmoid sinus diverticulum after stenting for transverse sinus stenosis in pulsati tinnitus: A case report <i>Qiu XY, Zhao PF, Ding HY, Li XS, Lv H, Yang ZH, Gong SS, Jin L, Wang ZC</i></li> <li>2326 Prolonged use of bedaquiline in two patients with pulmonary extensively drug-resistant tuberculosis: Tv case reports <i>Gao JT, Xie L, Ma LP, Shu W, Zhang LJ, Ning YJ, Xie SH, Liu YH, Gao MQ</i></li> <li>2334 Low-grade mucinous appendiceal neoplasm mimicking an ovarian lesion: A case report and review literature <i>Borges AL, Reis-de-Carvalho C, Chorão M, Pereira H, Djokovic D</i></li> <li>2344 Granulomatosis with polyangiitis presenting as high fever with diffuse alveolar hemorrhage and oth media: A case report</li> </ul>	2274	Bilateral retrocorneal hyaline scrolls secondary to asymptomatic congenital syphilis: A case report
<ul> <li>case report Yu XH, Huang J, Ge NJ, Yang YF, Zhao JY</li> <li>2289 Adult onset type 2 familial hemophagocytic lymphohistiocytosis with <i>PRF1</i> c.65delC/c.163C&gt;T compoun heterozygous mutations: A case report <i>Liu XY, Nie YB, Chen XJ, Gao XH, Zhai LJ, Min FL</i></li> <li>2296 Salvage of vascular graft infections <i>via</i> vacuum sealing drainage and rectus femoris muscle flat transposition: A case report <i>Zhang P, Tao FL, Li QH, Zhou DS, Liu FX</i></li> <li>2302 Innovative chest wall reconstruction with a locking plate and cement spacer after radical resection chondrosarcoma in the sternum: A case report <i>Lin CW, Ho TY, Yeh CW, Chen HT, Chiang IP, Fong YC</i></li> <li>2310 Changes in sleep parameters following biomimetic oral appliance therapy: A case report <i>Singh GD, Kherani S</i></li> <li>2320 Bone remodeling in sigmoid sinus diverticulum after stenting for transverse sinus stenosis in pulsati tinnitus: A case report <i>Qiu XY, Zhao PF, Ding HY, Li XS, Lv H, Yang ZH, Gong SS, Jin L, Wang ZC</i></li> <li>2326 Prolonged use of bedaquiline in two patients with pulmonary extensively drug-resistant tuberculosis: Tw case reports <i>Gao JT, Xie L, Ma LP, Shu W, Zhang LJ, Ning YJ, Xie SH, Liu YH, Gao MQ</i></li> <li>2334 Low-grade mucinous appendiceal neoplasm mimicking an ovarian lesion: A case report and review literature <i>Borges AL, Reis-de-Carvalho C, Chorão M, Pereira H, Djokovic D</i></li> <li>2344 Granulomatosis with polyangiitis presenting as high fever with diffuse alveolar hemorrhage and oth media: A case report</li> </ul>		Jin YQ, Hu YP, Dai Q, Wu SQ
<ul> <li>Adult onset type 2 familial hemophagocytic lymphohisticytosis with <i>PRF1</i> c.65delC/c.163C&gt;T compour heterozygous mutations: A case report <i>Liu XY, Nie YB, Chen XJ, Gao XH, Zhai LJ, Min FL</i></li> <li>Salvage of vascular graft infections <i>via</i> vacuum sealing drainage and rectus femoris muscle flat transposition: A case report <i>Zhang P, Tao FL, Li QH, Zhou DS, Liu FX</i></li> <li>Innovative chest wall reconstruction with a locking plate and cement spacer after radical resection chondrosarcoma in the sternum: A case report <i>Lin CW, Ho TY, Yeh CW, Chen HT, Chiang IP, Fong YC</i></li> <li>Changes in sleep parameters following biomimetic oral appliance therapy: A case report <i>Singh GD, Kherani S</i></li> <li>Bone remodeling in sigmoid sinus diverticulum after stenting for transverse sinus stenosis in pulsati tinnitus: A case report <i>Qiu XY, Zhao PF, Ding HY, Li XS, Lv H, Yang ZH, Gong SS, Jin L, Wang ZC</i></li> <li>Prolonged use of bedaquiline in two patients with pulmonary extensively drug-resistant tuberculosis: Tv case reports <i>Gao JT, Xie L, Ma LP, Shu W, Zhang LJ, Ning YJ, Xie SH, Liu YH, Gao MQ</i></li> <li>Low-grade mucinous appendiceal neoplasm mimicking an ovarian lesion: A case report and review literature <i>Borges AL, Reis-de-Carvalho C, Chorão M, Pereira H, Djokovic D</i></li> <li>Granulomatosis with polyangiitis presenting as high fever with diffuse alveolar hemorrhage and otil media: A case report</li> </ul>	2281	Recurrent undifferentiated embryonal sarcoma of the liver in adult patient treated by pembrolizumab: A case report
<ul> <li>heterozygous mutations: A case report Liu XY, Nie YB, Chen XJ, Gao XH, Zhai LJ, Min FL</li> <li>Salvage of vascular graft infections via vacuum sealing drainage and rectus femoris muscle flattansposition: A case report Zhang P, Tao FL, Li QH, Zhou DS, Liu FX</li> <li>Innovative chest wall reconstruction with a locking plate and cement spacer after radical resection chondrosarcoma in the sternum: A case report Lin CW, Ho TY, Yeh CW, Chen HT, Chiang IP, Fong YC</li> <li>Changes in sleep parameters following biomimetic oral appliance therapy: A case report Singh GD, Kherani S</li> <li>Bone remodeling in sigmoid sinus diverticulum after stenting for transverse sinus stenosis in pulsati tinnitus: A case report Qiu XY, Zhao PF, Ding HY, Li XS, Lv H, Yang ZH, Gong SS, Jin L, Wang ZC</li> <li>Prolonged use of bedaquiline in two patients with pulmonary extensively drug-resistant tuberculosis: Tw case reports Gao JT, Xie L, Ma LP, Shu W, Zhang LJ, Ning YJ, Xie SH, Liu YH, Gao MQ</li> <li>Low-grade mucinous appendiceal neoplasm mimicking an ovarian lesion: A case report and review literature Borges AL, Reis-de-Carvalho C, Chorão M, Pereira H, Djokovic D</li> <li>Granulomatosis with polyangiitis presenting as high fever with diffuse alveolar hemorrhage and otil media: A case report</li> </ul>		Yu XH, Huang J, Ge NJ, Yang YF, Zhao JY
<ul> <li>2296 Salvage of vascular graft infections <i>via</i> vacuum sealing drainage and rectus femoris muscle flatransposition: A case report <i>Zhang P, Tao FL, Li QH, Zhou DS, Liu FX</i></li> <li>2302 Innovative chest wall reconstruction with a locking plate and cement spacer after radical resection chondrosarcoma in the sternum: A case report <i>Lin CW, Ho TY, Yeh CW, Chen HT, Chiang IP, Fong YC</i></li> <li>2312 Changes in sleep parameters following biomimetic oral appliance therapy: A case report <i>Singh GD, Kherani S</i></li> <li>2320 Bone remodeling in sigmoid sinus diverticulum after stenting for transverse sinus stenosis in pulsati tinnitus: A case report <i>Qiu XY, Zhao PF, Ding HY, Li XS, Lv H, Yang ZH, Gong SS, Jin L, Wang ZC</i></li> <li>2326 Prolonged use of bedaquiline in two patients with pulmonary extensively drug-resistant tuberculosis: Tv case reports <i>Gao JT, Xie L, Ma LP, Shu W, Zhang LJ, Ning YJ, Xie SH, Liu YH, Gao MQ</i></li> <li>2334 Low-grade mucinous appendiceal neoplasm mimicking an ovarian lesion: A case report and review literature <i>Borges AL, Reis-de-Carvalho C, Chorão M, Pereira H, Djokovic D</i></li> <li>2344 Granulomatosis with polyangiitis presenting as high fever with diffuse alveolar hemorrhage and otil media: A case report</li> </ul>	2289	Adult onset type 2 familial hemophagocytic lymphohistiocytosis with <i>PRF1</i> c.65delC/c.163C>T compound heterozygous mutations: A case report
<ul> <li>transposition: A case report <i>Zhang P, Tao FL, Li QH, Zhou DS, Liu FX</i></li> <li>2302 Innovative chest wall reconstruction with a locking plate and cement spacer after radical resection chondrosarcoma in the sternum: A case report <i>Lin CW, Ho TY, Yeh CW, Chen HT, Chiang IP, Fong YC</i></li> <li>2312 Changes in sleep parameters following biomimetic oral appliance therapy: A case report <i>Singh GD, Kherani S</i></li> <li>2320 Bone remodeling in sigmoid sinus diverticulum after stenting for transverse sinus stenosis in pulsati tinnitus: A case report <i>Qiu XY, Zhao PF, Ding HY, Li XS, Lv H, Yang ZH, Gong SS, Jin L, Wang ZC</i></li> <li>2326 Prolonged use of bedaquiline in two patients with pulmonary extensively drug-resistant tuberculosis: Tv case reports <i>Gao JT, Xie L, Ma LP, Shu W, Zhang LJ, Ning YJ, Xie SH, Liu YH, Gao MQ</i></li> <li>2334 Low-grade mucinous appendiceal neoplasm mimicking an ovarian lesion: A case report and review literature <i>Borges AL, Reis-de-Carvalho C, Chorão M, Pereira H, Djokovic D</i></li> <li>2344 Granulomatosis with polyangiitis presenting as high fever with diffuse alveolar hemorrhage and oth media: A case report</li> </ul>		Liu XY, Nie YB, Chen XJ, Gao XH, Zhai LJ, Min FL
<ul> <li>2302 Innovative chest wall reconstruction with a locking plate and cement spacer after radical resection chondrosarcoma in the sternum: A case report Lin CW, Ho TY, Yeh CW, Chen HT, Chiang IP, Fong YC</li> <li>2312 Changes in sleep parameters following biomimetic oral appliance therapy: A case report Singh GD, Kherani S</li> <li>2300 Bone remodeling in sigmoid sinus diverticulum after stenting for transverse sinus stenosis in pulsati tinnitus: A case report Qiu XY, Zhao PF, Ding HY, Li XS, Lv H, Yang ZH, Gong SS, Jin L, Wang ZC</li> <li>2326 Prolonged use of bedaquiline in two patients with pulmonary extensively drug-resistant tuberculosis: Tw case reports Gao JT, Xie L, Ma LP, Shu W, Zhang LJ, Ning YJ, Xie SH, Liu YH, Gao MQ</li> <li>2334 Low-grade mucinous appendiceal neoplasm mimicking an ovarian lesion: A case report and review literature Borges AL, Reis-de-Carvalho C, Chorão M, Pereira H, Djokovic D</li> <li>2344 Granulomatosis with polyangiitis presenting as high fever with diffuse alveolar hemorrhage and other media: A case report</li> </ul>	2296	Salvage of vascular graft infections <i>via</i> vacuum sealing drainage and rectus femoris muscle flap transposition: A case report
<ul> <li>chondrosarcoma in the sternum: A case report</li> <li><i>Lin CW, Ho TY, Yeh CW, Chen HT, Chiang IP, Fong YC</i></li> <li>2312 Changes in sleep parameters following biomimetic oral appliance therapy: A case report</li> <li><i>Singh GD, Kherani S</i></li> <li>2320 Bone remodeling in sigmoid sinus diverticulum after stenting for transverse sinus stenosis in pulsati tinnitus: A case report</li> <li><i>Qiu XY, Zhao PF, Ding HY, Li XS, Lv H, Yang ZH, Gong SS, Jin L, Wang ZC</i></li> <li>2326 Prolonged use of bedaquiline in two patients with pulmonary extensively drug-resistant tuberculosis: Tv case reports</li> <li><i>Gao JT, Xie L, Ma LP, Shu W, Zhang LJ, Ning YJ, Xie SH, Liu YH, Gao MQ</i></li> <li>2334 Low-grade mucinous appendiceal neoplasm mimicking an ovarian lesion: A case report and review literature</li> <li><i>Borges AL, Reis-de-Carvalho C, Chorão M, Pereira H, Djokovic D</i></li> <li>2344 Granulomatosis with polyangiitis presenting as high fever with diffuse alveolar hemorrhage and othmedia: A case report</li> </ul>		Zhang P, Tao FL, Li QH, Zhou DS, Liu FX
<ul> <li>2312 Changes in sleep parameters following biomimetic oral appliance therapy: A case report <i>Singh GD, Kherani S</i></li> <li>2320 Bone remodeling in sigmoid sinus diverticulum after stenting for transverse sinus stenosis in pulsati tinnitus: A case report <i>Qiu XY, Zhao PF, Ding HY, Li XS, Lv H, Yang ZH, Gong SS, Jin L, Wang ZC</i></li> <li>2326 Prolonged use of bedaquiline in two patients with pulmonary extensively drug-resistant tuberculosis: Tw case reports <i>Gao JT, Xie L, Ma LP, Shu W, Zhang LJ, Ning YJ, Xie SH, Liu YH, Gao MQ</i></li> <li>2334 Low-grade mucinous appendiceal neoplasm mimicking an ovarian lesion: A case report and review literature <i>Borges AL, Reis-de-Carvalho C, Chorão M, Pereira H, Djokovic D</i></li> <li>2344 Granulomatosis with polyangiitis presenting as high fever with diffuse alveolar hemorrhage and othmedia: A case report</li> </ul>	2302	Innovative chest wall reconstruction with a locking plate and cement spacer after radical resection of chondrosarcoma in the sternum: A case report
<ul> <li>Singh GD, Kherani S</li> <li>2320 Bone remodeling in sigmoid sinus diverticulum after stenting for transverse sinus stenosis in pulsati tinnitus: A case report <ul> <li><i>Qiu XY, Zhao PF, Ding HY, Li XS, Lv H, Yang ZH, Gong SS, Jin L, Wang ZC</i></li> </ul> </li> <li>2326 Prolonged use of bedaquiline in two patients with pulmonary extensively drug-resistant tuberculosis: Tw case reports <ul> <li><i>Gao JT, Xie L, Ma LP, Shu W, Zhang LJ, Ning YJ, Xie SH, Liu YH, Gao MQ</i></li> </ul> </li> <li>2334 Low-grade mucinous appendiceal neoplasm mimicking an ovarian lesion: A case report and review literature <ul> <li><i>Borges AL, Reis-de-Carvalho C, Chorão M, Pereira H, Djokovic D</i></li> </ul> </li> <li>2344 Granulomatosis with polyangiitis presenting as high fever with diffuse alveolar hemorrhage and otil media: A case report</li> </ul>		Lin CW, Ho TY, Yeh CW, Chen HT, Chiang IP, Fong YC
<ul> <li>2320 Bone remodeling in sigmoid sinus diverticulum after stenting for transverse sinus stenosis in pulsati tinnitus: A case report <i>Qiu XY, Zhao PF, Ding HY, Li XS, Lv H, Yang ZH, Gong SS, Jin L, Wang ZC</i></li> <li>2326 Prolonged use of bedaquiline in two patients with pulmonary extensively drug-resistant tuberculosis: Tv case reports <i>Gao JT, Xie L, Ma LP, Shu W, Zhang LJ, Ning YJ, Xie SH, Liu YH, Gao MQ</i></li> <li>2334 Low-grade mucinous appendiceal neoplasm mimicking an ovarian lesion: A case report and review literature <i>Borges AL, Reis-de-Carvalho C, Chorão M, Pereira H, Djokovic D</i></li> <li>2344 Granulomatosis with polyangiitis presenting as high fever with diffuse alveolar hemorrhage and other media: A case report</li> </ul>	2312	Changes in sleep parameters following biomimetic oral appliance therapy: A case report
<ul> <li>tinnitus: A case report</li> <li><i>Qiu XY, Zhao PF, Ding HY, Li XS, Lv H, Yang ZH, Gong SS, Jin L, Wang ZC</i></li> <li>2326 Prolonged use of bedaquiline in two patients with pulmonary extensively drug-resistant tuberculosis: Tw case reports</li> <li><i>Gao JT, Xie L, Ma LP, Shu W, Zhang LJ, Ning YJ, Xie SH, Liu YH, Gao MQ</i></li> <li>2334 Low-grade mucinous appendiceal neoplasm mimicking an ovarian lesion: A case report and review literature</li> <li><i>Borges AL, Reis-de-Carvalho C, Chorão M, Pereira H, Djokovic D</i></li> <li>2344 Granulomatosis with polyangiitis presenting as high fever with diffuse alveolar hemorrhage and other media: A case report</li> </ul>		Singh GD, Kherani S
<ul> <li>2326 Prolonged use of bedaquiline in two patients with pulmonary extensively drug-resistant tuberculosis: Tw case reports <i>Gao JT, Xie L, Ma LP, Shu W, Zhang LJ, Ning YJ, Xie SH, Liu YH, Gao MQ</i></li> <li>2334 Low-grade mucinous appendiceal neoplasm mimicking an ovarian lesion: A case report and review literature <i>Borges AL, Reis-de-Carvalho C, Chorão M, Pereira H, Djokovic D</i></li> <li>2344 Granulomatosis with polyangiitis presenting as high fever with diffuse alveolar hemorrhage and other media: A case report</li> </ul>	2320	Bone remodeling in sigmoid sinus diverticulum after stenting for transverse sinus stenosis in pulsatile tinnitus: A case report
<ul> <li>case reports <ul> <li><i>Gao JT, Xie L, Ma LP, Shu W, Zhang LJ, Ning YJ, Xie SH, Liu YH, Gao MQ</i></li> </ul> </li> <li>2334 Low-grade mucinous appendiceal neoplasm mimicking an ovarian lesion: A case report and review literature <ul> <li><i>Borges AL, Reis-de-Carvalho C, Chorão M, Pereira H, Djokovic D</i></li> </ul> </li> <li>2344 Granulomatosis with polyangiitis presenting as high fever with diffuse alveolar hemorrhage and other media: A case report</li> </ul>		Qiu XY, Zhao PF, Ding HY, Li XS, Lv H, Yang ZH, Gong SS, Jin L, Wang ZC
<ul> <li>2334 Low-grade mucinous appendiceal neoplasm mimicking an ovarian lesion: A case report and review literature <i>Borges AL, Reis-de-Carvalho C, Chorão M, Pereira H, Djokovic D</i></li> <li>2344 Granulomatosis with polyangiitis presenting as high fever with diffuse alveolar hemorrhage and other media: A case report</li> </ul>	2326	Prolonged use of bedaquiline in two patients with pulmonary extensively drug-resistant tuberculosis: Two case reports
<ul> <li>literature</li> <li>Borges AL, Reis-de-Carvalho C, Chorão M, Pereira H, Djokovic D</li> <li>2344 Granulomatosis with polyangiitis presenting as high fever with diffuse alveolar hemorrhage and other media: A case report</li> </ul>		Gao JT, Xie L, Ma LP, Shu W, Zhang LJ, Ning YJ, Xie SH, Liu YH, Gao MQ
2344 Granulomatosis with polyangiitis presenting as high fever with diffuse alveolar hemorrhage and othe media: A case report	2334	Low-grade mucinous appendiceal neoplasm mimicking an ovarian lesion: A case report and review of literature
media: A case report		Borges AL, Reis-de-Carvalho C, Chorão M, Pereira H, Djokovic D
Li XJ, Yang L, Yan XF, Zhan CT, Liu JH	2344	Granulomatosis with polyangiitis presenting as high fever with diffuse alveolar hemorrhage and otitis media: A case report
		Li XJ, Yang L, Yan XF, Zhan CT, Liu JH
2352 Primary intramedullary melanoma of lumbar spinal cord: A case report	2352	Primary intramedullary melanoma of lumbar spinal cord: A case report
Sun LD, Chu X, Xu L, Fan XZ, Qian Y, Zuo DM		Sun LD, Chu X, Xu L, Fan XZ, Qian Y, Zuo DM
2357 Proliferative glomerulonephritis with monoclonal immunoglobulin G deposits in a young woman: A ca report	2357	Proliferative glomerulonephritis with monoclonal immunoglobulin G deposits in a young woman: A case report
Xu ZG, Li WL, Wang X, Zhang SY, Zhang YW, Wei X, Li CD, Zeng P, Luan SD		Xu ZG, Li WL, Wang X, Zhang SY, Zhang YW, Wei X, Li CD, Zeng P, Luan SD



World Journal of Clinical Cases
Thrice Monthly Volume 9 Number 10 April 6, 2021
Nocardia cyriacigeorgica infection in a patient with pulmonary sequestration: A case report
Lin J, Wu XM, Peng MF
Long-term control of melanoma brain metastases with co-occurring intracranial infection and involuntary drug reduction during COVID-19 pandemic: A case report
Wang Y, Lian B, Cui CL
Solitary bone plasmacytoma of the upper cervical spine: A case report
Li RJ, Li XF, Jiang WM
Two-stage transcrestal sinus floor elevation-insight into replantation: Six case reports
Lin ZZ, Xu DQ, Ye ZY, Wang GG, Ding X
Programmed cell death protein-1 inhibitor combined with chimeric antigen receptor T cells in the treatment of relapsed refractory non-Hodgkin lymphoma: A case report
Niu ZY, Sun L, Wen SP, Song ZR, Xing L, Wang Y, Li JQ, Zhang XJ, Wang FX
Pancreatic cancer secondary to intraductal papillary mucinous neoplasm with collision between gastric cancer and B-cell lymphoma: A case report
Ma YH, Yamaguchi T, Yasumura T, Kuno T, Kobayashi S, Yoshida T, Ishida T, Ishida Y, Takaoka S, Fan JL, Enomoto N
Acquired haemophilia in patients with malignant disease: A case report
Krašek V, Kotnik A, Zavrtanik H, Klen J, Zver S



# Contents

Thrice Monthly Volume 9 Number 10 April 6, 2021

# **ABOUT COVER**

Editorial Board Member of World Journal of Clinical Cases, Deb Sanjay Nag, Senior Consultant, Department of Anaesthesiology, Tata Main Hospital, C-Road (West), Bistupur, Jamshedpur 831 001, India. ds.nag@tatasteel.com

# **AIMS AND SCOPE**

The primary aim of World Journal of Clinical Cases (WJCC, World J Clin Cases) is to provide scholars and readers from various fields of clinical medicine with a platform to publish high-quality clinical research articles and communicate their research findings online.

WJCC mainly publishes articles reporting research results and findings obtained in the field of clinical medicine and covering a wide range of topics, including case control studies, retrospective cohort studies, retrospective studies, clinical trials studies, observational studies, prospective studies, randomized controlled trials, randomized clinical trials, systematic reviews, meta-analysis, and case reports.

# **INDEXING/ABSTRACTING**

The WJCC is now indexed in Science Citation Index Expanded (also known as SciSearch®), Journal Citation Reports/Science Edition, Scopus, PubMed, and PubMed Central. The 2020 Edition of Journal Citation Reports® cites the 2019 impact factor (IF) for WJCC as 1.013; IF without journal self cites: 0.991; Ranking: 120 among 165 journals in medicine, general and internal; and Quartile category: Q3. The WJCC's CiteScore for 2019 is 0.3 and Scopus CiteScore rank 2019: General Medicine is 394/529.

# **RESPONSIBLE EDITORS FOR THIS ISSUE**

Production Editor: Yan-Xia Xing, Production Department Director: Yun-Xiaojian Wu; Editorial Office Director: Jin-Lei Wang.

NAME OF JOURNAL	INSTRUCTIONS TO AUTHORS
World Journal of Clinical Cases	https://www.wjgnet.com/bpg/gerinfo/204
<b>ISSN</b>	GUIDELINES FOR ETHICS DOCUMENTS
ISSN 2307-8960 (online)	https://www.wjgnet.com/bpg/GerInfo/287
LAUNCH DATE	GUIDELINES FOR NON-NATIVE SPEAKERS OF ENGLISH
April 16, 2013	https://www.wjgnet.com/bpg/gerinfo/240
FREQUENCY Thrice Monthly	PUBLICATION ETHICS https://www.wjgnet.com/bpg/GerInfo/288
<b>EDITORS-IN-CHIEF</b>	PUBLICATION MISCONDUCT
Dennis A Bloomfield, Sandro Vento, Bao-Gan Peng	https://www.wjgnet.com/bpg/gerinfo/208
EDITORIAL BOARD MEMBERS	ARTICLE PROCESSING CHARGE
https://www.wjgnet.com/2307-8960/editorialboard.htm	https://www.wjgnet.com/bpg/gerinfo/242
PUBLICATION DATE	STEPS FOR SUBMITTING MANUSCRIPTS
April 6, 2021	https://www.wjgnet.com/bpg/GerInfo/239
<b>COPYRIGHT</b>	ONLINE SUBMISSION
© 2021 Baishideng Publishing Group Inc	https://www.f6publishing.com

© 2021 Baishideng Publishing Group Inc. All rights reserved. 7041 Koll Center Parkway, Suite 160, Pleasanton, CA 94566, USA E-mail: bpgoffice@wjgnet.com https://www.wjgnet.com



World Journal of Clinical Cases

Submit a Manuscript: https://www.f6publishing.com

World J Clin Cases 2021 April 6; 9(10): 2247-2258

DOI: 10.12998/wjcc.v9.i10.2247

**Prospective Study** 

ISSN 2307-8960 (online)

ORIGINAL ARTICLE

# Effect of suspension training on neuromuscular function, postural control, and knee kinematics in anterior cruciate ligament reconstruction patients

Dong-Dong Huang, Liang-Hua Chen, Zhe Yu, Quan-Jun Chen, Jie-Nuan Lai, Hai-Hong Li, Gang Liu

**ORCID number:** Dong-Dong Huang 0000-0003-3010-8162; Liang-Hua Chen 0000-0002-9709-4044; Zhe Yu 0000-0002-5190-8428; Quan-Jun Chen 0000-0002-6065-6680; Jie-Nuan Lai 0000-0003-0028-4448; Hai-Hong Li 0000-0002-3212-3158; Gang Liu 0000-0002-6426-3155.

# Author contributions: Liu G

conceived the study and edited the manuscript; Yu Z, Chen QJ, and Lai JN performed the exercise training, conducted assessment before and after the intervention, and collected all outcome data; Huang DD and Chen LH analyzed the results and prepared and edited the manuscript.

# Institutional review board

statement: The study was reviewed and approved by the institutional review board of the Third Affiliated Hospital of Southern Medical University.

Clinical trial registration statement: This clinical trial was registered on clinicaltrials.gov (ID: ChiCTR1900024073). Details can be found at http://www.chictr.org.cn /showproj.aspx?proj=37626.

Informed consent statement: All study participants provided written consent prior to study

Dong-Dong Huang, Liang-Hua Chen, Zhe Yu, Quan-Jun Chen, Jie-Nuan Lai, Hai-Hong Li, Department of Rehabilitation Medicine, The Third Affiliated Hospital of Southern Medical University, Guangzhou 510630, Guangdong Province, China

Gang Liu, Department of Rehabilitation Medicine, Nanfang Hospital, Southern Medical University, Guangzhou 510515, Guangdong Province, China

Corresponding author: Gang Liu, PhD, Professor, Department of Rehabilitation Medicine, Nanfang Hospital, Southern Medical University, No. 1838 Guangzhou Dadao North, Guangzhou 510515, Guangdong Province, China. lg2781@smu.edu.cn

# Abstract

# BACKGROUND

Suspension training (SET) is a method of neuromuscular training that enables the body to carry out active training under unstable support through a suspension therapy system. However, there have been few reports in the literature on the application of SET to anterior cruciate ligament reconstruction (ACLR) patients. It is not clear what aspects of the patient's function are improved after SET.

# AIM

To investigate the effect of SET on the neuromuscular function, postural control, and knee kinematics of patients after ACLR surgery.

# **METHODS**

Forty participants were randomized to an SET group or a control group. The SET group subjects participated in a SET protocol over 6 wk. The control group subjects participated in a traditional training protocol over 6 wk. Isokinetic muscle strength of the quadriceps and hamstrings, static and dynamic posture stability test, and relative translation of the injured knee were assessed before and after training.

# RESULTS

The relative peak torque of the quadriceps and hamstrings in both groups increased significantly (P < 0.001), and the SET group increased by a higher percentage than those in the control group (quadriceps: P = 0.004; hamstrings: P =0.011). After training, both groups showed significant improvements in static and



# enrollment.

Conflict-of-interest statement: We have no conflicts of interest to report.

Data sharing statement: The

datasets used or analyzed during the study are available from the corresponding author on reasonable request.

CONSORT 2010 statement: The authors have read the CONSORT 2010 Statement, and the manuscript was prepared and revised according to the CONSORT 2010 Statement.

Open-Access: This article is an open-access article that was selected by an in-house editor and fully peer-reviewed by external reviewers. It is distributed in accordance with the Creative Commons Attribution NonCommercial (CC BY-NC 4.0) license, which permits others to distribute, remix, adapt, build upon this work non-commercially, and license their derivative works on different terms, provided the original work is properly cited and the use is non-commercial. See: htt p://creativecommons.org/License s/by-nc/4.0/

Manuscript source: Unsolicited manuscript

Specialty type: Medicine, research and experimental

Country/Territory of origin: China

# Peer-review report's scientific quality classification

Grade A (Excellent): 0 Grade B (Very good): 0 Grade C (Good): C, C Grade D (Fair): D Grade E (Poor): 0

Received: October 21, 2020 Peer-review started: October 21, 2020

First decision: December 3, 2020 Revised: December 14, 2020 Accepted: January 27, 2021 Article in press: January 27, 2021 Published online: April 6, 2021

P-Reviewer: Biondi A, Hashimoto

dynamic posture stability (P < 0.01), and the SET group had a greater change than the control group (P < 0.05). No significant improvement on the relative translation of the injured knee was observed after training in either group (P > 0.05).

# **CONCLUSION**

Our findings show that SET promotes great responses in quadriceps and hamstring muscle strength and balance function in ACLR patients.

Key Words: Anterior cruciate ligament reconstruction; Suspension training; Neuromuscular function; Postural control; Knee kinematics; Rehabilitation

©The Author(s) 2021. Published by Baishideng Publishing Group Inc. All rights reserved.

**Core Tip:** In our study, suspension training (SET) was applied to anterior cruciate ligament reconstruction (ACLR) post-rehabilitation as a new sports training method. First, this study provides the first evidence for the feasibility of SET in ACLR rehabilitation. Second, this study presents a detailed and ACLR-targeted SET program. Further, we demonstrated the effect of the SET on neuromuscular function, postural control, and knee kinematics in ACLR patients.

Citation: Huang DD, Chen LH, Yu Z, Chen QJ, Lai JN, Li HH, Liu G. Effect of suspension training on neuromuscular function, postural control, and knee kinematics in anterior cruciate ligament reconstruction patients. World J Clin Cases 2021; 9(10): 2247-2258 URL: https://www.wjgnet.com/2307-8960/full/v9/i10/2247.htm

# DOI: https://dx.doi.org/10.12998/wjcc.v9.i10.2247

# INTRODUCTION

Anterior cruciate ligament (ACL) rupture is common during sports and activities<sup>[1]</sup>. ACL reconstruction (ACLR) is a frequent surgical procedure to restore functional joint stability after an ACL injury<sup>[1,2]</sup>. After ACLR surgery, the strength of the patient's injured limb is significantly reduced due to muscular atrophy and articular muscle inhibition<sup>[3,4]</sup>, which increases the risk of re-injury of the knee joint and accelerates the degeneration of articular cartilage, leading to the development of osteoarthritis<sup>[5-8]</sup>. Common physical therapy for ACLR patients includes instruction, bracing, cryotherapy, joint mobility training, muscle strength training, gait reeducation, and neuromuscular training<sup>[9,10]</sup>. Neuromuscular training is an important part of current ACLR rehabilitation<sup>[9]</sup>. Studies have shown that neuromuscular training can improve muscle strength, correct abnormal biomechanics, and enhance lower limb neuromuscular control, thus reducing the incidence of re-injury in ACLR patients<sup>[11-13]</sup>. Myer *et al*<sup>[14]</sup> showed that a progressive, end-stage regressive neuromuscular training program could improve lower limb muscle strength and correct the abnormal distribution of plantar pressure in ACLR athletes. Kibele et al<sup>[15]</sup> reported that neuromuscular training resulted in a significantly greater increase in knee stability by using a balance ball. However, Cooper et al<sup>[16]</sup> found that neuromuscular training with a balance board/Swiss ball did not significantly improve the muscle strength and balance function of ACLR patients. Therefore, different neuromuscular training techniques or different design schemes may lead to different rehabilitation effects.

Suspension training (SET) is a method of neuromuscular training that enables the body to carry out active training under unstable support through a suspension therapy system<sup>[17]</sup>. The training mode includes muscle relaxation training, joint motion training, traction, joint stability training, sensory and motor coordination training, and muscle potential energy training<sup>[18]</sup>. The personalized schemes of SET could be designed according to the different functional levels and functional requirements<sup>[19]</sup>. Moreover, this method has been widely used in the field of sports and rehabilitation because of its simpler operation and cheaper training equipment<sup>[19,20]</sup>. Studies have shown that adding SET to the rehabilitation program of healthy athletes can significantly improve quadriceps muscle strength<sup>[21]</sup>. In the field of rehabilitation, SET is mainly applied to



Ν S-Editor: Gao CC L-Editor: Wang TQ P-Editor: Liu JH



bone and joint diseases, sports injuries, nerve injuries, etc.<sup>[20,22]</sup>. However, there have been few reports in the literature on the application of SET to the postoperative rehabilitation of ACLR patients.

Therefore, the primary purpose of the study was to determine the effect of SET on neuromuscular function, postural control, and knee kinematics in ACLR patients.

# MATERIALS AND METHODS

# Participants

A total of 40 patients were initially included in this study, and all underwent unilateral ACLR for the first time with a healthy opposite leg and volunteered to participate in a 6-wk intervention program after finishing 6-mo standard early rehabilitation. The inclusion criteria were: (1) Age 18 to 45 years; (2) ACL injuries diagnosed by arthroscopy or magnetic resonance examination; and (3) ACLR operation performed by the same experienced joint surgeon using a semitendinosus or gracilis tendon graft. The exclusion criteria were: (1) Previous injury or operation on the injured knee; (2) Joint injury that might influence the rehabilitation; (3) History of central or peripheral neurological impairment; and (4) Concomitant with any cardiac, pulmonary, or metabolic conditions. All admitted subjects provided informed consent in accordance with the Declaration of Helsinki<sup>[23]</sup>. All protocols were approved by the institutional review board.

# Setting

All the patients were mainly recruited from the rehabilitation clinic and sports medicine clinic of the hospital. The rehabilitation treatment of the patients was completed in the rehabilitation center, and the evaluation was performed in the motor function assessment center.

# Experimental design

This is a single-center, prospective, randomized, controlled clinical trial that followed the CONSORT guidelines. The sample size was based on the expected number of ACLR patients in the facility and previous pilot studies. Patients who met the criteria were randomized to an SET group or a control group according to a computergenerated form that was kept in a sealed, opaque envelope. A designated physician outside the team administered randomization. The primary investigators in charge of outpatient service were responsible for the recruitment, qualification, and allocation of patients. All data were analyzed by an experienced therapist who was blinded to the group information.

The SET group subjects participated in a SET training protocol over 6 wk, which included SET (twice weekly) and routine home rehabilitation (non-SET days). The control group subjects participated in a traditional training protocol over 6 wk, which included daily routine home rehabilitation (the supplement included detailed home rehabilitation program; Supplementary Table 1). Three patients later were excluded from the study for not complying with the course of rehabilitation. Consequently, 37 patients completed all protocol and testing sessions and were included in the data analysis (Figure 1).

# SET

The SET group performed the SET program twice a week for 6 consecutive weeks. Four sets of 10-repetition maximum were performed for each exercise, with 1-2 min of rest between sets. A dedicated system of adjustable slings was used throughout the study with inelastic ropes (Figure 2). All treatments were performed by three designated therapists who strictly followed the designed program when implementing the patients' training program.

Affected side position: The patient was placed in the lateral position on the affected side with leaning on one elbow. With the anchor point of the suspension rope located on the superior border of the affected patella, the patient was supposed to place the affected leg on the adjusted suspension rope and press hard on the rope until the shoulder, hip, and leg were in line. The healthy leg was abducted to maximal joint angle and held for 2 s before returning to the starting position without being in contact with the sling ropes.

Healthy side position: The patient was placed in the lateral position on the healthy



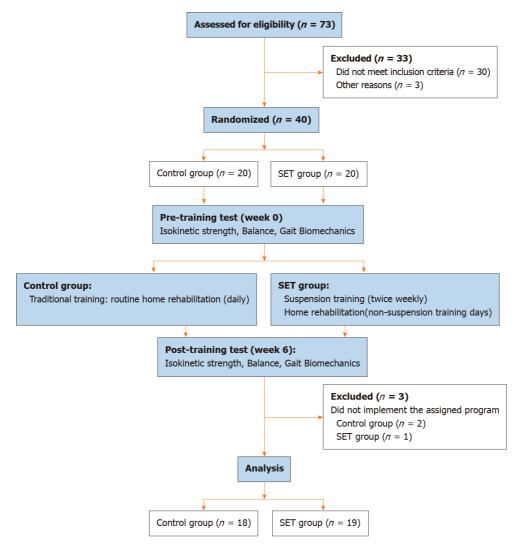

Figure 1 CONSORT flow diagram. SET: Suspension training.

side with leaning on one elbow. With the anchor point of the suspension rope located on the superior border of the affected patella, the patient was supposed to place the affected leg on the adjusted suspension rope and press hard on the rope until the shoulder, hip, and leg were in line. The healthy leg was abducted to maximal joint angle and held for 2 s before returning to the starting position.

**Supine position:** The patient was placed in the supine position. (1) He/she was supposed to keep his/her hands across the chest and place the affected leg on the rope with the anchor point of the suspension rope located on the popliteal fossa of the leg. And then, the affected leg was pressed hard down on the rope and the healthy leg was abducted to 45° joint angle and held for 2 s before returning to the starting position; and (2) The patient was supposed to hang both legs on the two ropes and place arms in contact with the floor. And then, he/she contracted the trunk and both knees and held the position for 2 s before returning to the starting position.

**Prone position:** The patient was placed in the prone position with leaning on their elbows. (1) He/she was supposed to place the affected leg on the rope with the anchor point of the suspension rope located on the superior border of the affected patella. And then, the affected leg was pressed hard down on the rope to lift the upper body, hips, and knees. The healthy leg was abducted to 45° joint angle and held the position for 2 s before returning to the starting position; and (2) The patient was supposed to place both legs on the two ropes. And then, they contracted their trunk and both knees and held the position for 2 s before returning to the starting to the starting position.

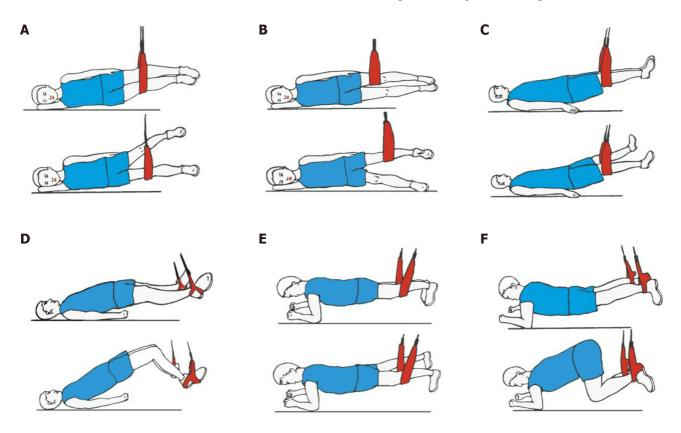

Figure 2 Suspension training program.

# Isokinetic muscle strength test

The patients should perform regular warm-up exercises (10 min) on a bicycle dynamometer before the test. Muscle strength was evaluated using the concentric protocol module of IsoMed 2000 (D&R Ferstl). Before the formal test, the patients performed five repetitions of leg flexion and extension exercises to adjust to the test pattern. After a 2-min rest, the patients were asked to perform 10 repetitions with maximum effort at an angular velocity of 60°/s between 10° and 90° of knee flexion for both legs separately. The test of the uninjured leg was performed first and a rest for 5 min was given before another test mode. The symmetry index refers to the ratio index of the scaled peak moment on the injured side and the non-injured side.

# Balance stability test

The balance was assessed by using a stabilometer platform (Tecnobody, PK 254, Italy). Two different test modes were performed, static posture stability test (level 12, stable platform) and dynamic posture stability test (level 4, unstable platform). The measurement of static postural stability involves the swing area of the center of gravity (Area). The higher score the Area index, the worse the static posture stability<sup>[24,25]</sup>. The measurement of dynamic stability includes the multi-axis mean trajectory difference (average trace error, ATE). The smaller the mean trajectory error, the better the proprioceptive sensitivity of the subjects<sup>[26,27]</sup>. Each participant was given three successful tests for each test mode.

# Gait biomechanics test

Kinematic data of both knees were recorded and analyzed with a portable infrared optoelectronic motion capture system (Opti-Knee; Shanghai Innomotion Inc.). Before the test, each subject was required to walk on a test treadmill at a speed of 3 km/h to adjust to the test pattern. The gait cycle and the movement of the knee joint were tracked and recorded with a double-ended stereoscopic infrared camera and highspeed camera. Each participant was given three successful tests for each limb.

# Data storage and analysis

All data were statistically analyzed using IBM SPSS Statistics Version 24.0 (IBM Corp, Chicago, IL, United States). The data are expressed as the mean ± SD with 95% confidence intervals. Independent-samples *t*-test and Fisher's exact test were used to



compare the baseline characteristics between the SET and control groups. The normal distribution of data was assessed using the Shapiro-Wilks test (P > 0.05), and homogeneity of variance (where appropriate) was tested by Levene's test (P > 0.05). Differences between and within groups were performed. An independent-samples *t*test was used to compare isokinetic muscle strength, balance function data, and gait biomechanics data between groups. A paired-samples *t*-test was used to compare isokinetic muscle strength, balance function data, and gait biomechanics data before and after rehabilitation.

# RESULTS

For reasons unrelated to the study, three participants did not complete the study protocol, and only 37 patients completed the full rehabilitation program (SET group: n = 19, Control group: n = 18). There was no significant difference in any of the anthropometric variables between the two groups (Table 1). No adverse events occurred.

In terms of isometric muscle strength test, after 6 wk of training, the relative peak torque of the quadriceps and hamstrings in the injured leg of both groups increased significantly (P < 0.001) (Figure 3), and the relative peak torque of the quadriceps and hamstrings in the injured leg of the SET group increased by a higher percentage than those in the control group (P = 0.004 and P = 0.011). There was no significant difference between the SET group and the control group in the increased percentage of the relative peak torque of the uninjured leg (Figure 4A). The symmetry index of the quadriceps femoris in both groups was significantly higher than that before training (SET: P = 0.001, Control: P = 0.034). In the SET group, the hamstring symmetry index of the operative leg increased significantly (P < 0.001), while the hamstring symmetry index of the control group did not change significantly (P = 0.063) (Figure 4B).

In the balance stability test, significant decline of Area and ATE were observed in both groups (P < 0.001), and the SET group had a significantly greater decrease than the control group (P < 0.05) (Table 2). In the gait biomechanics test, there was no significant difference in relative translation of the injured knee in either group after training (P > 0.05) (Table 3).

# DISCUSSION

This study is the first to examine the effect of SET in the ACLR rehabilitation program. The main findings of this clinical study are as follows: (1) SET resulted in a significant increase in quadriceps and hamstring muscle strength and strength symmetry; (2) SET resulted in greater improvements in the balance stability of the lower limbs; and (3) SET had a limited effect on the injured knee kinematics.

# Muscle strength

The functioning of quadriceps and hamstring muscles is a critical factor in the patients' ability to prevent reinjury after ACLR surgery<sup>[1,28]</sup>. Consequently, it is of great importance to regain quadriceps and hamstring strength after surgery. Similar to previous studies, we found that our patients did not fully regain the muscle strength of their reconstructed leg despite a 6-mo intensive rehabilitation program<sup>[29]</sup>. The main causes of muscle weakness include poor neuromuscular control and substantial muscle atrophy, which are also major risk factors for the postoperative reinjury of the knee joint<sup>[28]</sup>.

SET is a special kind of neuromuscular training, and previous studies have shown that neuromuscular training can improve strength<sup>[21]</sup>. Therefore, adding SET to an athletes' rehabilitation program can significantly enhance the power of the quadriceps<sup>[30]</sup>. Furthermore, the application of SET to patients after knee arthroplasty can achieve a better rehabilitation effect<sup>[22]</sup>. In this study, SET was applied to the postoperative rehabilitation of ACLR patients. After SET, the relative peak torque of the quadriceps and hamstrings in the injured leg of the SET group showed greater improvements than before. The SET group demonstrated a more significant percentage of change in isokinetic torques of the injured leg than the control group. It can be speculated that the use of SET training resulted in a significant improvement in quadriceps and hamstring strength. Meanwhile, compared with conventional training, SET can more quickly improve muscle strength and shorten the development period

Table 1 Subject demographics					
	Group				
	Control ( <i>n</i> = 18)	SET ( <i>n</i> = 19)	P value		
Mean age	$28.0 \pm 6.9$	$28.5\pm5.8$	0.82		
Gender (male/female)	14/4	16/3	0.69		
Body mass index (kg/m <sup>2</sup> )	$22.07 \pm 2.59$	$23.78 \pm 3.34$	0.15		

SET: Suspension training.

Table 2 Results of balance stability test before and after training							
	Control			SET			
Measurement	Pre	Post	P value	Pre	Post	P value	
Swing area (mm <sup>2</sup> )	313.56 ± 74.26 (276.63 to 350.49)	293.22 ± 69.31 (258.75 to 327.69)	< 0.01	375.63 ± 188.58 (284.74 to 466.52)	318.05 ± 154.29 <sup>a</sup> (243.69 to 392.42)	< 0.01	
ATE-injured (%)	36.56 ± 7.85(32.65 to 40.46)	30.56 ± 7.24 (26.96 to 34.15)	< 0.01	39.11 ± 12.81 (32.93 to 45.28)	$26.42 \pm 6.20^{\circ}$ (23.43 to 29.41)	< 0.01	
ATE-uninjured (%)	30.72 ± 7.49(27.0 to 34.45)	26.44 ± 6.28 (23.32 to 29.57)	< 0.01	33.05 ± 8.64 (28.89 to 37.22)	24.79 ± 4.88 <sup>b</sup> (22.44 to 27.14)	< 0.01	

 $^{a}P < 0.05$ 

 $^{b}P < 0.01.$ 

<sup>c</sup>P < 0.001. vs control group. Area: The swing area of the center of gravity; ATE: Average trace error; SET: Suspension training.

Table 3 Results of gait biomechanics test before and after training							
Magaziramant	Control			SET			
Measurement	Pre	Post	P value	Pre	Post	P value	
Relative translation (mm)							
Anterior-posterior	1.21 ± 0.44 (0.99 to 1.43)	1.09 ± 0.28 (0.95 to 1.23)	0.32	1.30 ± 0.51 (1.05 to 1.55)	1.38 ± 0.43 (1.17 to 1.59)	0.55	
Internal-external	1.23 ± 0.48 (0.99 to 1.47)	1.17 ± 0.4 (0.97 to 1.37)	0.58	1.28 ± 0.49 (1.04 to 1.52)	1.44 ± 0.6 (1.15 to 1.73)	0.29	
Proximal-distal	0.81 ± 0.38 (0.62 to 1.0)	0.82 ± 0.31 (0.67 to 0.97)	0.75	0.74 ± 0.23 (0.63 to 0.85)	0.72 ± 0.23 (0.61 to 0.83)	0.75	

SET: Suspension training.

of rehabilitation.

In this study, SET obtained reliable results in improving the symmetry of the lower limb strength in ACLR patients. Since the training program focuses on the rehabilitation of the injured leg, there was no difference in the increased percentage of the uninjured knee strength between the two groups. In the design of the SET program, open kinetic chain exercises and closed kinetic chain exercises were combined. The movements (A, B, C, and E) follow the same pattern as the open chain movement of the healthy leg and the closed chain movement of the injured limb. Previous studies have confirmed that the rehabilitation program for ACLR patients can obtain a greater improvement of the rehabilitation effect after the combination of the open kinetic chain and closed kinetic chain<sup>[31]</sup>. The strength of the quadriceps muscle is a critical factor for the stability of knee joints in patients after ACLR surgery<sup>[4,28]</sup>. SET could be targeted to activate the weak chain of the muscle of the lower limb<sup>[32,33]</sup>. A report has confirmed that both close-chain and open chain movements under SET can greatly activate the quadriceps femoris<sup>[21]</sup>. Due to severe muscle atrophy after ACLR surgery, muscle asymmetry is considered a risk factor for secondary knee injury<sup>[3]</sup>. The quadriceps index and hamstring index can well reflect the symmetry of the strength between the injured side and the contralateral side. A

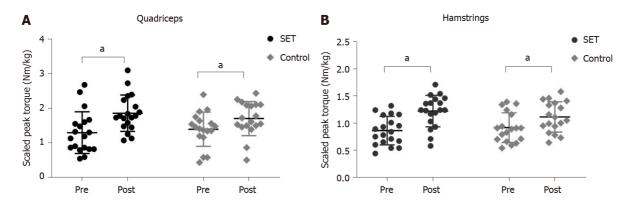

Figure 3 Scaled peak torgue of the quadriceps and hamstrings of the injured leg. \*P < 0.05 indicates a significant difference between pre-training and post-training. SET: Suspension training.

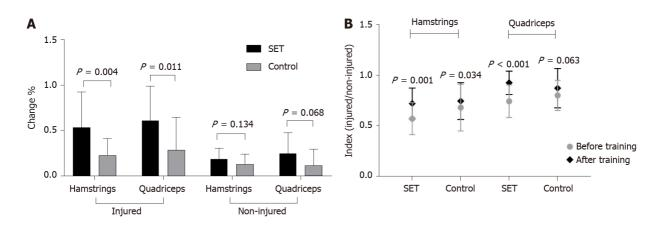

Figure 4 Percent change and symmetry index of the scaled peak torque. A: Percent change of the scaled peak torque pre- to post-training; B: Comparison the scaled peak torque between the injured side and the non-injured side. SET: Suspension training.

larger index is associated with a better symmetry of bilateral strength<sup>[28]</sup>. In our study, we found that the quadriceps and hamstrings peak torque of the injured side recovered to "75%" and "57%" of the contralateral side before training in the SET group. After training, the injured side's quadriceps and hamstring indexes were "93%" and "72%", respectively, which were significantly improved compared with the control group. It can be speculated that SET has a more significant effect on the improvement of the double lower limb strength symmetry. This finding suggests that adding SET to the rehabilitation process could effectively improve the muscle strength and symmetry of the lower limbs, which helps to reduce the risk of re-injury of the reconstructed ACL in ACLR patients.

# Balance stability

After 6 wk of training, static balance and dynamic balance were improved in both groups, and the SET group had a greater improvement than the control group. This result was expected given that the balance stability of the lower limbs is significantly related to the ability of neuromuscular control. What's more, dynamic balance stability is not only related to the local stabilizing muscles around the joint but is also affected by the stability and coordination of the other muscles of the body<sup>[34]</sup>.

Studies have proven that training with an unstable plane results in the high internal contraction of muscles and overloading if the instability difficulty of this plane is moderate, providing an effective training environment for muscles<sup>[14,15,35]</sup>. However, most of the recommended core training modes only work in one or two motion planes<sup>[12]</sup>. The key of SET is motion control. By providing a three-dimensional unstable training environment, the subjects were required to perceive the position of the body in three-dimensional space to maintain the stability of the position. The instability of the training plane is higher, and the core muscles of the patient can bear more exercise load during the training<sup>[32]</sup>. SET can promote the coordinated contraction of the trunk, hip, and knee, recruit more muscle groups, and activate local stable muscle groups during the coordinated contraction of the overall muscles, which is helpful to improve



the dynamic balance function of the lower limbs<sup>[33]</sup>. It can be inferred that the application of SET to ACLR patients can not only effectively activate the strong contraction of the trunk and lower limb muscles and improve the neuromuscular control ability but also promote the strength growth of local muscles around the knee joint<sup>[36]</sup>, thus enhancing the postural control of ACLR patients.

# Knee kinematics

In the present study, we discuss the injured knee kinematics by performing a calculation of the relative motion of the tibial femur joint. However, there was no significant improvement in both groups after training. The relative displacement of the knee joint on the coronal plane mainly reflects the varus and valgus of the joint. Moderate rotation of the tibia occurs during a normal gait cycle, while anteriorposterior and proximal-distal relative translation reflects the track of the tibial femur joint in the sagittal plane<sup>[37]</sup>. The relative motion of the tibial femur joint was affected by soft tissue and muscle around the knee. In this study, muscle strength around the knee joint was increased equably after training, which avoided the significant kinematic changes of the knee joint due to the imbalance of the strength. It is known that factors affecting the motor function of the lower limbs include the coordinated movement of multiple joints and muscles, and changes in the hip and ankle joints will also affect the walking pattern<sup>[38]</sup>. In addition, ACLR patients experienced a long period of knee braking in the early postoperative period, resulting in error motor adaptation<sup>[39]</sup>. It can be speculated that short-term training has a very limited impact on unilateral joint movement. Future studies will be needed to design a long-term, systematic SET program and explore its impact on the biomechanical changes of the hip and ankle joints of ACLR patients.

# CONCLUSION

In conclusion, SET promotes great responses in quadriceps and hamstring muscle strength and balance control in ACLR patients. More importantly, the SET program designed for ACLR patients is worthy of clinical promotion, and it also has reference value for the design of SET programs for other orthopedic postoperative patients.

# ARTICLE HIGHLIGHTS

# Research background

Suspension training (SET), a method of neuromuscular training that enables the body to carry out active training under unstable support through a suspension therapy system, has been widely used in the field of sports and rehabilitation. However, there have been few reports in the literature on the application of SET to the postoperative rehabilitation of anterior cruciate ligament reconstruction (ACLR) patients.

# Research motivation

We hope to explore the effect of SET on neuromuscular function, postural control, and knee kinematics in ACLR patients.

# Research objectives

To compare the clinical efficacy between SET protocol and traditional training protocol in ACLR patients.

# Research methods

Forty participants were randomized to an SET group or a control group. The SET group subjects participated in a SET protocol over 6 wk. The control group subjects participated in a traditional training protocol over 6 wk. Isokinetic muscle strength of the quadriceps and hamstrings, static and dynamic posture stability test, and relative translation of injured knee were assessed before and after training.

# Research results

A total of 37 patients were included in the final analysis (SET group, n = 19; control group, n = 18). The relative peak torque of the quadriceps and hamstrings in both groups increased significantly (P < 0.001), and the SET group increased by a higher



percentage than those in the control group (quadriceps: P = 0.004, hamstrings: P =0.011). After training, both groups showed significant improvements in static and dynamic posture stability (P < 0.01), and the SET group had a greater change than the control group (P < 0.05). No significant improvement on the relative translation of injured knee was observed after training in both groups (P > 0.05).

# Research conclusions

SET can improve the postoperative rehabilitation effect of ACLR patients and is worthy of clinical promotion.

# Research perspectives

We only focused on the effect of SET on the injured knee. Thus, further studies should be performed to explore its biomechanical impact on the hip and ankle joints of ACLR patients and provide more evidence for the clinical application of SET.

# REFERENCES

- 1 Hewett TE, Di Stasi SL, Myer GD. Current concepts for injury prevention in athletes after anterior cruciate ligament reconstruction. Am J Sports Med 2013; 41: 216-224 [PMID: 23041233 DOI: 10.1177/0363546512459638
- Musahl V, Becker R, Fu FH, Karlsson J. New trends in ACL research. Knee Surg Sports Traumatol 2 Arthrosc 2011; 19 Suppl 1: S1-S3 [PMID: 21946981 DOI: 10.1007/s00167-011-1688-5]
- Thomas AC, Wojtys EM, Brandon C, Palmieri-Smith RM. Muscle atrophy contributes to quadriceps 3 weakness after anterior cruciate ligament reconstruction. J Sci Med Sport 2016; 19: 7-11 [PMID: 25683732 DOI: 10.1016/j.jsams.2014.12.009]
- 4 Perraton L, Clark R, Crossley K, Pua YH, Whitehead T, Morris H, Telianidis S, Bryant A. Impaired voluntary quadriceps force control following anterior cruciate ligament reconstruction: relationship with knee function. Knee Surg Sports Traumatol Arthrosc 2017; 25: 1424-1431 [PMID: 26745965 DOI: 10.1007/s00167-015-3937-5]
- Andriacchi TP, Dyrby CO. Interactions between kinematics and loading during walking for the normal and ACL deficient knee. J Biomech 2005; 38: 293-298 [PMID: 15598456 DOI: 10.1016/j.jbiomech.2004.02.010]
- Paterno MV, Schmitt LC, Ford KR, Rauh MJ, Myer GD, Huang B, Hewett TE. Biomechanical 6 measures during landing and postural stability predict second anterior cruciate ligament injury after anterior cruciate ligament reconstruction and return to sport. Am J Sports Med 2010; 38: 1968-1978 [PMID: 20702858 DOI: 10.1177/0363546510376053]
- 7 Chaudhari AM, Briant PL, Bevill SL, Koo S, Andriacchi TP. Knee kinematics, cartilage morphology, and osteoarthritis after ACL injury. Med Sci Sports Exerc 2008; 40: 215-222 [PMID: 18202582 DOI: 10.1249/mss.0b013e31815cbb0e]
- Legnani C, Peretti GM, Del Re M, Borgo E, Ventura A. Return to sports and re-rupture rate following anterior cruciate ligament reconstruction in amateur sportsman: long-term outcomes. J Sports Med Phys Fitness 2019; 59: 1902-1907 [PMID: 31215201 DOI: 10.23736/S0022-4707.19.09678-6]
- van Grinsven S, van Cingel RE, Holla CJ, van Loon CJ. Evidence-based rehabilitation following anterior cruciate ligament reconstruction. Knee Surg Sports Traumatol Arthrosc 2010; 18: 1128-1144 [PMID: 20069277 DOI: 10.1007/s00167-009-1027-2]
- 10 Przybylak K, Sibiński M, Domżalski M, Kwapisz A, Momaya AM, Zielińska M. Supervised physiotherapy leads to a better return to physical activity after anterior cruciate ligament reconstruction. J Sports Med Phys Fitness 2019; 59: 1551-1557 [PMID: 30543272 DOI: 10.23736/S0022-4707.18.08692-9]
- 11 Liu-Ambrose T, Taunton JE, MacIntyre D, McConkey P, Khan KM. The effects of proprioceptive or strength training on the neuromuscular function of the ACL reconstructed knee: a randomized clinical trial. Scand J Med Sci Sports 2003; 13: 115-123 [PMID: 12641643 DOI: 10.1034/j.1600-0838.2003.02113.x]
- 12 Junker D, Stöggl T. The Training Effects of Foam Rolling on Core Strength Endurance, Balance, Muscle Performance and Range of Motion: A Randomized Controlled Trial. J Sports Sci Med 2019; 18: 229-238 [PMID: 31191092]
- 13 Nagelli C, Wordeman S, Di Stasi S, Hoffman J, Marulli T, Hewett TE. Biomechanical Deficits at the Hip in Athletes With ACL Reconstruction Are Ameliorated With Neuromuscular Training. Am J Sports Med 2018; 46: 2772-2779 [PMID: 30074811 DOI: 10.1177/0363546518787505]
- Myer GD, Paterno MV, Ford KR, Hewett TE. Neuromuscular training techniques to target deficits 14 before return to sport after anterior cruciate ligament reconstruction. J Strength Cond Res 2008; 22: 987-1014 [PMID: 18438211 DOI: 10.1519/JSC.0b013e31816a86cd]
- 15 Kibele A, Behm DG. Seven weeks of instability and traditional resistance training effects on strength, balance and functional performance. J Strength Cond Res 2009; 23: 2443-2450 [PMID: 19952576 DOI: 10.1519/JSC.0b013e3181bf0489]



- Cooper RL, Taylor NF, Feller JA. A randomised controlled trial of proprioceptive and balance 16 training after surgical reconstruction of the anterior cruciate ligament. Res Sports Med 2005; 13: 217-230 [PMID: 16392537 DOI: 10.1080/15438620500222547]
- 17 Fontana TL, Richardson CA, Stanton WR. The effect of weight-bearing exercise with low frequency, whole body vibration on lumbosacral proprioception: a pilot study on normal subjects. Aust J Physiother 2005; 51: 259-263 [PMID: 16321133 DOI: 10.1016/s0004-9514(05)70007-6]
- 18 Liu G. Foundation and clinical application of suspension therapy. Guangzhou: Sun Yat-Sen University Press; 2014: 19-36
- Linek P, Saulicz E, Myśliwiec A, Wójtowicz M, Wolny T. The Effect of Specific Sling Exercises on 19 the Functional Movement Screen Score in Adolescent Volleyball Players: A Preliminary Study. J Hum Kinet 2016; 54: 83-90 [PMID: 28031760 DOI: 10.1515/hukin-2016-0037]
- 20 Kim JH, Kim YE, Bae SH, Kim KY. The effect of the neurac sling exercise on postural balance adjustment and muscular response patterns in chronic low back pain patients. J Phys Ther Sci 2013; 25: 1015-1019 [PMID: 24259906 DOI: 10.1589/jpts.25.1015]
- Chang WD, Huang WS, Lee CL, Lin HY, Lai PT. Effects of open and closed kinetic chains of sling 21 exercise therapy on the muscle activity of the vastus medialis oblique and vastus lateralis. J Phys Ther Sci 2014; 26: 1363-1366 [PMID: 25276016 DOI: 10.1589/jpts.26.1363]
- 22 Mau-Moeller A, Behrens M, Finze S, Bruhn S, Bader R, Mittelmeier W. The effect of continuous passive motion and sling exercise training on clinical and functional outcomes following total knee arthroplasty: a randomized active-controlled clinical study. Health Qual Life Outcomes 2014; 12: 68 [PMID: 24886619 DOI: 10.1186/1477-7525-12-68]
- World Medical Association Inc. . Declaration of Helsinki. Ethical principles for medical research 23 involving human subjects. J Indian Med Assoc 2009; 107: 403-405 [PMID: 19886379]
- Tjernström F, Björklund M, Malmström EM. Romberg ratio in quiet stance posturography--Test to 24 retest reliability. Gait Posture 2015; 42: 27-31 [PMID: 25891528 DOI: 10.1016/j.gaitpost.2014.12.007]
- 25 Paillard T, Noé F. Techniques and Methods for Testing the Postural Function in Healthy and Pathological Subjects. Biomed Res Int 2015; 2015: 891390 [PMID: 26640800 DOI: 10.1155/2015/891390
- **Pinsault N.** Vuillerme N. Test-retest reliability of centre of foot pressure measures to assess postural 26 control during unperturbed stance. Med Eng Phys 2009; 31: 276-286 [PMID: 18835738 DOI: 10.1016/j.medengphy.2008.08.003]
- 27 Taglietti M, Dela Bela LF, Dias JM, Pelegrinelli ARM, Nogueira JF, Batista Júnior JP, Carvalho RGDS, McVeigh JG, Facci LM, Moura FA, Cardoso JR, Postural Sway, Balance Confidence, and Fear of Falling in Women With Knee Osteoarthritis in Comparison to Matched Controls. PMR 2017; 9: 774-780 [PMID: 27876656 DOI: 10.1016/j.pmrj.2016.11.003]
- Shi H, Huang H, Ren S, Yu Y, Liang Z, Wang Q, Hu X, Ao Y. The relationship between quadriceps 28 strength asymmetry and knee biomechanics asymmetry during walking in individuals with anterior cruciate ligament reconstruction. Gait Posture 2019; 73: 74-79 [PMID: 31302335 DOI: 10.1016/j.gaitpost.2019.07.151
- Machado F, Debieux P, Kaleka CC, Astur D, Peccin MS, Cohen M. Knee isokinetic performance 29 following anterior cruciate ligament reconstruction: patellar tendon versus hamstrings graft. Phys Sportsmed 2018; 46: 30-35 [PMID: 29287523 DOI: 10.1080/00913847.2018.1418592]
- Saeterbakken AH, van den Tillaar R, Seiler S. Effect of core stability training on throwing velocity 30 in female handball players. J Strength Cond Res 2011; 25: 712-718 [PMID: 20581697 DOI: 10.1519/JSC.0b013e3181cc227e]
- 31 Tagesson S, Oberg B, Good L, Kvist J. A comprehensive rehabilitation program with quadriceps strengthening in closed versus open kinetic chain exercise in patients with anterior cruciate ligament deficiency: a randomized clinical trial evaluating dynamic tibial translation and muscle function. Am J Sports Med 2008; 36: 298-307 [PMID: 17940146 DOI: 10.1177/0363546507307867]
- Li X, Liu H, Lin KY, Miao P, Zhang BF, Lu SW, Li L, Wang CH. Effects of Different Sling Settings 32 on Electromyographic Activities of Selected Trunk Muscles: A Preliminary Research. Biomed Res Int 2020; 2020: 2945952 [PMID: 31998786 DOI: 10.1155/2020/2945952]
- Kim JJ. An analysis on muscle tone and stiffness during sling exercise on static prone position. J 33 Phys Ther Sci 2016; 28: 3440-3443 [PMID: 28174469 DOI: 10.1589/jpts.28.3440]
- 34 Palmer TB, Farrow AC, Palmer BM, Relationships between hamstring morphological characteristics and postural balance in elderly men. J Musculoskelet Neuronal Interact 2020; 20: 88-93 [PMID: 32131372]
- Vitale JA, La Torre A, Banfi G, Bonato M. Effects of an 8-Week Body-Weight Neuromuscular 35 Training on Dynamic Balance and Vertical Jump Performances in Elite Junior Skiing Athletes: A Randomized Controlled Trial. J Strength Cond Res 2018; 32: 911-920 [PMID: 29401197 DOI: 10.1519/JSC.000000000002478
- Kim GY, Kin SH. Effects of Push-ups Plus Sling Exercise on Muscle Activation and Cross-sectional 36 Area of the Multifidus Muscle in Patients with Low Back Pain. J Phys Ther Sci 2013; 25: 1575-1578 [PMID: 24409023 DOI: 10.1589/jpts.25.1575]
- Yao ZL, Wang SB, Zhang Y, Huang WH, Shen HY, Ma LM, Huang HY, Xia H. Clinical 37 Significance of a Novel Knee Joint Stability Assessment System for Evaluating Anterior Cruciate Ligament Deficient Knees. Orthop Surg 2016; 8: 75-80 [PMID: 27028384 DOI: 10.1111/os.12225]
- 38 Davis K, Williams JL, Sanford BA, Zucker-Levin A. Assessing lower extremity coordination and



coordination variability in individuals with anterior cruciate ligament reconstruction during walking. Gait Posture 2019; 67: 154-159 [PMID: 30340128 DOI: 10.1016/j.gaitpost.2018.10.010]

39 Webster KE, Wittwer JE, O'Brien J, Feller JA. Gait patterns after anterior cruciate ligament reconstruction are related to graft type. Am J Sports Med 2005; 33: 247-254 [PMID: 15701611 DOI: 10.1177/0363546504266483]





# Published by Baishideng Publishing Group Inc 7041 Koll Center Parkway, Suite 160, Pleasanton, CA 94566, USA Telephone: +1-925-3991568 E-mail: bpgoffice@wjgnet.com Help Desk: https://www.f6publishing.com/helpdesk https://www.wjgnet.com

