World Journal of Clinical Cases

World J Clin Cases 2021 October 6; 9(28): 8280-8626





Contents

Thrice Monthly Volume 9 Number 28 October 6, 2021

REVIEW

8280 Transmission of severe acute respiratory syndrome coronavirus 2 via fecal-oral: Current knowledge

Silva FAFD, de Brito BB, Santos MLC, Marques HS, da Silva Júnior RT, de Carvalho LS, de Sousa Cruz S, Rocha GR, Santos GLC, de Souza KC, Maciel RGA, Lopes DS, Silva NOE, Oliveira MV, de Melo FF

8295 Nutrition, nutritional deficiencies, and schizophrenia: An association worthy of constant reassessment

Onaolapo OJ, Onaolapo AY

MINIREVIEWS

8312 Grounded theory qualitative approach from Foucault's ethical perspective: Deconstruction of patient selfdetermination in the clinical setting

Molina-Mula J

Diabetes mellitus and COVID-19: Understanding the association in light of current evidence 8327

Sen S, Chakraborty R, Kalita P, Pathak MP

ORIGINAL ARTICLE

Case Control Study

8340 Pregnancy complications effect on the nickel content in maternal blood, placenta blood and umbilical cord blood during pregnancy

Ding AL, Hu H, Xu FP, Liu LY, Peng J, Dong XD

Retrospective Study

8349 Clinical observation of Kuntai capsule combined with Fenmotong in treatment of decline of ovarian reserve function

Lin XM, Chen M, Wang QL, Ye XM, Chen HF

8358 Short-term effect and long-term prognosis of neuroendoscopic minimally invasive surgery for hypertensive int-racerebral hemorrhage

Wei JH, Tian YN, Zhang YZ, Wang XJ, Guo H, Mao JH

8366 Ultrasonographic assessment of cardiac function and disease severity in coronary heart disease

Zhang JF, Du YH, Hu HY, Han XQ

8374 COVID-19 among African Americans and Hispanics: Does gastrointestinal symptoms impact the outcome?

Ashktorab H, Folake A, Pizuorno A, Oskrochi G, Oppong-Twene P, Tamanna N, Mehdipour Dalivand M, Umeh LN, Moon ES, Kone AM, Banson A, Federman C, Ramos E, Awoyemi EO, Wonni BJ, Otto E, Maskalo G, Velez AO, Rankine S, Thrift C, Ekwunazu C, Scholes D, Chirumamilla LG, Ibrahim ME, Mitchell B, Ross J, Curtis J, Kim R, Gilliard C, Mathew J, Laiyemo A, Kibreab A, Lee E, Sherif Z, Shokrani B, Aduli F, Brim H

World Journal of Clinical Cases

Contents

Thrice Monthly Volume 9 Number 28 October 6, 2021

Observational Study

8388 Validated tool for early prediction of intensive care unit admission in COVID-19 patients

Huang HF, Liu Y, Li JX, Dong H, Gao S, Huang ZY, Fu SZ, Yang LY, Lu HZ, Xia LY, Cao S, Gao Y, Yu XX

8404 Comparison of the impact of endoscopic retrograde cholangiopancreatography between pre-COVID-19 and current COVID-19 outbreaks in South Korea: Retrospective survey

Kim KH. Kim SB

Randomized Controlled Trial

8413 Effect of family caregiver nursing education on patients with rheumatoid arthritis and its impact factors: A randomized controlled trial

Li J, Zhang Y, Kang YJ, Ma N

SYSTEMATIC REVIEWS

8425 Dealing with hepatic artery traumas: A clinical literature review

Dilek ON, Atay A

8441 Clinical considerations for critically ill COVID-19 cancer patients: A systematic review

Ramasamy C, Mishra AK, John KJ, Lal A

CASE REPORT

8453 Atypical granular cell tumor of the urinary bladder: A case report

Wei MZ, Yan ZJ, Jiang JH, Jia XL

8461 Hepatocyte nuclear factor 1B mutation in a Chinese family with renal cysts and diabetes syndrome: A case report

Xiao TL, Zhang J, Liu L, Zhang B

8470 Ultrasound features of primary non-Hodgkin's lymphoma of the palatine tonsil: A case report

Jiang R, Zhang HM, Wang LY, Pian LP, Cui XW

8476 Percutaneous drainage in the treatment of intrahepatic pancreatic pseudocyst with Budd-Chiari syndrome:

A case report

Zhu G, Peng YS, Fang C, Yang XL, Li B

8482 Postmenopausal women with hyperandrogenemia: Three case reports

Zhu XD, Zhou LY, Jiang J, Jiang TA

8492 Extremely high titer of hepatitis B surface antigen antibodies in a primary hepatocellular carcinoma

II

patient: A case report

Han JJ, Chen Y, Nan YC, Yang YL

8498 Surgical treatment of liver metastasis with uveal melanoma: A case report

Kim YH, Choi NK

Contents

Thrice Monthly Volume 9 Number 28 October 6, 2021

8504 Intermittent appearance of right coronary fistula and collateral circulation: A case report Long WJ, Huang X, Lu YH, Huang HM, Li GW, Wang X, He ZL 8509 Synchronous concomitant pancreatic acinar cell carcin and gastric adenocarcinoma: A case report and review of literature Fang T, Liang TT, Wang YZ, Wu HT, Liu SH, Wang C 8518 Spontaneous resolution of gallbladder hematoma in blunt traumatic injury: A case report Jang H, Park CH, Park Y, Jeong E, Lee N, Kim J, Jo Y Rupture of ovarian endometriotic cyst complicated with endometriosis: A case report 8524 Wang L, Jiang YJ 8531 Rotarex mechanical thrombectomy in renal artery thrombosis: A case report Li WR, Liu MY, Chen XM, Zhang ZW 8537 Necrotizing fasciitis of cryptoglandular infection treated with multiple incisions and thread-dragging therapy: A case report Tao XC, Hu DC, Yin LX, Wang C, Lu JG 8545 Endoscopic joint capsule and articular process excision to treat lumbar facet joint syndrome: A case report Yuan HJ, Wang CY, Wang YF 8552 Spinocerebellar ataxia type 3 with dopamine-responsive dystonia: A case report Zhang XL, Li XB, Cheng FF, Liu SL, Ni WC, Tang FF, Wang QG, Wang XQ 8557 Disseminated soft tissue diffuse large B-cell lymphoma involving multiple abdominal wall muscles: A case Lee CH, Jeon SY, Yhim HY, Kwak JY 8563 Genetic characteristics of a patient with multiple primary cancers: A case report Ouyang WW, Li QY, Yang WG, Su SF, Wu LJ, Yang Y, Lu B 8571 Hypereosinophilia with cerebral venous sinus thrombosis and intracerebral hemorrhage: A case report and review of the literature Song XH, Xu T, Zhao GH 8579 Itraconazole therapy for infant hemangioma: Two case reports Liu Z, Lv S, Wang S, Qu SM, Zhang GY, Lin YT, Yang L, Li FQ

8595 Pneumocystis jirovecii and Legionella pneumophila coinfection in a patient with diffuse large B-cell lymphoma: A case report

One-stage total hip arthroplasty for advanced hip tuberculosis combined with developmental dysplasia of

Wu WH, Hui TC, Wu QQ, Xu CA, Zhou ZW, Wang SH, Zheng W, Yin QQ, Li X, Pan HY

the hip: A case report

Zhu RT, Shen LP, Chen LL, Jin G, Jiang HT

World Journal of Clinical Cases

Contents

Thrice Monthly Volume 9 Number 28 October 6, 2021

8602	Delayed massive cerebral infarction after perioperative period of anterior cervical discectomy and fusion:
	A case report

Jia F, Du CC, Liu XG

Cortical bone trajectory fixation in cemented vertebrae in lumbar degenerative disease: A case report 8609 Chen MM, Jia P, Tang H

8616 Primary intramedullary melanocytoma presenting with lower limbs, defecation, and erectile dysfunction: A case report and review of the literature

Liu ZQ, Liu C, Fu JX, He YQ, Wang Y, Huang TX

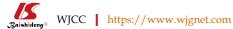

Contents

Thrice Monthly Volume 9 Number 28 October 6, 2021

ABOUT COVER

Editorial Board Member of World Journal of Clinical Cases, Domenico De Berardis, MD, PhD, Adjunct Professor, Chief Doctor, NHS, Department of Mental Health, Teramo 64100, Italy. domenico.deberardis@aslteramo.it

AIMS AND SCOPE

The primary aim of World Journal of Clinical Cases (WJCC, World J Clin Cases) is to provide scholars and readers from various fields of clinical medicine with a platform to publish high-quality clinical research articles and communicate their research findings online.

WJCC mainly publishes articles reporting research results and findings obtained in the field of clinical medicine and covering a wide range of topics, including case control studies, retrospective cohort studies, retrospective studies, clinical trials studies, observational studies, prospective studies, randomized controlled trials, randomized clinical trials, systematic reviews, meta-analysis, and case reports.

INDEXING/ABSTRACTING

The WJCC is now indexed in Science Citation Index Expanded (also known as SciSearch®), Journal Citation Reports/Science Edition, Scopus, PubMed, and PubMed Central. The 2021 Edition of Journal Citation Reports® cites the 2020 impact factor (IF) for WJCC as 1.337; IF without journal self cites: 1.301; 5-year IF: 1.742; Journal Citation Indicator: 0.33; Ranking: 119 among 169 journals in medicine, general and internal; and Quartile category: Q3. The WJCC's CiteScore for 2020 is 0.8 and Scopus CiteScore rank 2020: General Medicine is 493/793.

RESPONSIBLE EDITORS FOR THIS ISSUE

Production Editor: Yan-Xia Xing, Production Department Director: Yu-Jie Ma; Editorial Office Director: Jin-Lei Wang.

NAME OF JOURNAL

World Journal of Clinical Cases

ISSN 2307-8960 (online)

LAUNCH DATE

April 16, 2013

FREQUENCY

Thrice Monthly

EDITORS-IN-CHIEF

Dennis A Bloomfield, Sandro Vento, Bao-Gan Peng

EDITORIAL BOARD MEMBERS

https://www.wjgnet.com/2307-8960/editorialboard.htm

PUBLICATION DATE

October 6, 2021

COPYRIGHT

© 2021 Baishideng Publishing Group Inc

INSTRUCTIONS TO AUTHORS

https://www.wjgnet.com/bpg/gerinfo/204

GUIDELINES FOR ETHICS DOCUMENTS

https://www.wjgnet.com/bpg/GerInfo/287

GUIDELINES FOR NON-NATIVE SPEAKERS OF ENGLISH

https://www.wjgnet.com/bpg/gerinfo/240

PUBLICATION ETHICS

https://www.wjgnet.com/bpg/GerInfo/288

PUBLICATION MISCONDUCT

https://www.wjgnet.com/bpg/gerinfo/208

ARTICLE PROCESSING CHARGE

https://www.wignet.com/bpg/gerinfo/242

STEPS FOR SUBMITTING MANUSCRIPTS

https://www.wjgnet.com/bpg/GerInfo/239

ONLINE SUBMISSION

https://www.f6publishing.com

© 2021 Baishideng Publishing Group Inc. All rights reserved. 7041 Koll Center Parkway, Suite 160, Pleasanton, CA 94566, USA E-mail: bpgoffice@wjgnet.com https://www.wjgnet.com

Submit a Manuscript: https://www.f6publishing.com

World J Clin Cases 2021 October 6; 9(28): 8579-8586

DOI: 10.12998/wjcc.v9.i28.8579

ISSN 2307-8960 (online)

CASE REPORT

Itraconazole therapy for infant hemangioma: Two case reports

Zhe Liu, Sha Lv, Shuang Wang, Sheng-Ming Qu, Gui-Yun Zhang, Yi-Tong Lin, Lei Yang, Fu-Qiu Li

ORCID number: Zhe Liu 0000-0003-1634-6615; Sha Lv 0000-0003-1988-5972; Shuang Wang 0000-0002-8346-8789; Sheng-Ming Qu 0000-0001-7569-1836; Gui-Yun Zhang 0000-0003-3059-0964; Yi-Tong Lin 0000-0003-3578-6720; Lei Yang 0000-0002-7399-1904; Fu-Qiu Li 0000-0002-2175-5782.

Author contributions: Li FO

provided the case; Liu Z was a major contributor in writing the manuscript; Lv S, Wang S and Qu SM consulted the infants' parents about other treatment methods; Zhang GY and Lin YT reviewed the relevant literature on itraconazole in the treatment of hemangioma; Lin YT provided daily nursing advice to the infants' parents; All authors have read and approve the final manuscript.

Informed consent statement:

Written informed consent was obtained from the patients' parents for the publication of this case report.

Conflict-of-interest statement: The authors declared no potential conflicts of interest concerning the research, authorship, and/or publication of this article.

CARE Checklist (2016) statement:

The authors have read the CARE Checklist (2016), and the manuscript was prepared and revised according to the CARE Checklist (2016).

Zhe Liu, Sha Lv, Shuang Wang, Sheng-Ming Qu, Gui-Yun Zhang, Yi-Tong Lin, Lei Yang, Fu-Qiu Li, Department of Dermatology, The Second Hospital of Jilin University, Changchun 130041, Jilin Province, China

Corresponding author: Fu-Qiu Li, MD, Chief Doctor, Professor, Department of Dermatology, The Second Hospital of Jilin University, No. 218 Ziqiang Road, Nanguan District, Changchun 130041, Jilin Province, China. lifuqiu1234@126.com

Abstract

BACKGROUND

Infantile hemangiomas (IHs) are the most common childhood benign tumors, showing distinctive progression characteristics and outcomes. Due to the high demand for aesthetics among parents of IH babies, early intervention is critical in some cases. β-Adrenergic blockers and corticosteroids are first-line medications for IHs, while itraconazole, an antifungal medicine, has shown positive results in recent years.

CASE SUMMARY

In the present study, itraconazole was applied to treat two IH cases. The therapeutic course lasted 80-90 d, during which the visible lesion faded by more than 90%. Moreover, no obvious side effects were reported, and the compliance of the baby and parents was desirable.

CONCLUSION

Although these outcomes further support itraconazole as an effective therapeutic choice for IHs, large-scale clinical and basic studies are still warranted to improve further treatment.

Key Words: Infant; Hemangiomas; Therapeutics; Itraconazole; Oral; Case report

©The Author(s) 2021. Published by Baishideng Publishing Group Inc. All rights reserved.

Core Tip: Infantile hemangiomas (IHs) stand as the most common vascular tumors in infants, mainly due to the disorder of vascular architecture and aberrant proliferation of endothelial cells. Early intervention is critical for restraining lesion growth, reducing the risk of complications, and mitigating psychosocial stress. In the two IH cases listed in the study, oral administration of itraconazole, which was dissolved in milk for 80-90 d, yielded satisfying outcomes, including fading of lesions by more than 90%, few side Open-Access: This article is an open-access article that was selected by an in-house editor and fully peer-reviewed by external reviewers. It is distributed in accordance with the Creative Commons Attribution NonCommercial (CC BY-NC 4.0) license, which permits others to distribute, remix, adapt, build upon this work non-commercially, and license their derivative works on different terms, provided the original work is properly cited and the use is non-commercial. See: htt p://creativecommons.org/License s/by-nc/4.0/

Manuscript source: Unsolicited manuscript

Specialty type: Medicine, research and experimental

Country/Territory of origin: China

Peer-review report's scientific quality classification

Grade A (Excellent): 0 Grade B (Very good): 0 Grade C (Good): C, C, C Grade D (Fair): 0 Grade E (Poor): 0

Received: May 19, 2021 Peer-review started: May 19, 2021 First decision: June 15, 2021 Revised: July 5, 2021 Accepted: July 19, 2021 Article in press: July 19, 2021 Published online: October 6, 2021

P-Reviewer: Chiba T, Kaur M,

Syahputra DA S-Editor: Fan JR L-Editor: Filipodia P-Editor: Wang LYT



effects, and desirable compliance of the baby's parents. Overall, itraconazole has been demonstrated being an effective therapeutic choice for IHs.

Citation: Liu Z, Lv S, Wang S, Qu SM, Zhang GY, Lin YT, Yang L, Li FQ. Itraconazole therapy for infant hemangioma: Two case reports. World J Clin Cases 2021; 9(28): 8579-8586

URL: https://www.wjgnet.com/2307-8960/full/v9/i28/8579.htm

DOI: https://dx.doi.org/10.12998/wjcc.v9.i28.8579

INTRODUCTION

Infantile hemangiomas (IHs), the most common vascular tumors in infants, are caused by disorder of vascular architecture and aberrant proliferation of endothelial cells[1]. Several retrospective and prospective studies reported 1%-3% incidence of IHs among infants, 2.6%-9.9% incidence in older children, and up to 22%-30% incidence in preterm infants weighing less than 1 kg[2]. The initial onset of IHs usually appears before 4 wk of age with complete growth by 5 mo. For most IH cases, the involution begins at 12 mo and finalizes by age 4[2]. Although a large portion of IHs tend to fade spontaneously without structural or aesthetics challenges, some are accompanied by vital complications or residual disfigurement[3]. In such cases, early intervention is critical for restraining the lesion growth, reducing the risk of complications, and mitigating psychosocial stress[4].

IH intervention approaches involve medications and laser treatments, while surgery is required for patients who fail to respond to pharmacotherapy [2,3]. Orally administrated propranolol or topical applied timolol, as β-adrenergic blockers, have shown clear efficacy on the superficial IHs[5]. While systemic corticosteroids are the typical first-line therapy for IHs, their distinct adverse effects limit their application in clinic [6]. Other medications, including vincristine, interferon- α , and imiquimod, are also commonly used but result in remarkable complications[2,3].

Itraconazole is an antifungal medication to treat infections caused by fungus in the lungs, mouth, throat, toenails, and fingernails in adults[7]. However, complications associated with this medicine include heart failure, liver, and kidney disease [8]. A recent study has suggested that the treatment of IH with 5 mg/kg per day itraconazole (oral) induced a substantial alleviation of lesions[9]. The underlying reasons for the success are related to angiogenesis inhibition and depressed cellular proliferation[10]. Despite this evidence, further research is still required to confirm the contribution of itraconazole. Therefore, we describe two cases in which infants presenting IHs were treated by itraconazole for 80-90 d and exhibited satisfying results without any noticeable complications. In both cases, the infants and parents showed promising compliance to the therapeutic approaches.

CASE PRESENTATION

Chief complaints

Case 1: A 4-mo-old baby presented slightly raised soft reddish-purple patches on the right hand at birth.

Case 2: A 6-mo-old baby visited the hospital for a bright red raised soft patch on the surface of the right ala nasi (Figure 1).

History of present illness

Case 1: Within 3 mo, the lesion grew rapidly in size and thickness, showing no fading tendency. The lesions were limited to the right palm and dorsum and exhibited a reddish-purple color, well-defined boundary, and nodular shape with slight lobulation (Figure 2).

Case 2: The lesion appeared 1 mo after birth and rapidly enlarged in size and thickness within 5 mo, showing no fading tendency. The patient had received radionuclide application therapy in another hospital 2 mo prior, which flattened the lesion slightly, but the response lasted only half a month. The lesion relapsed and thickened quickly,

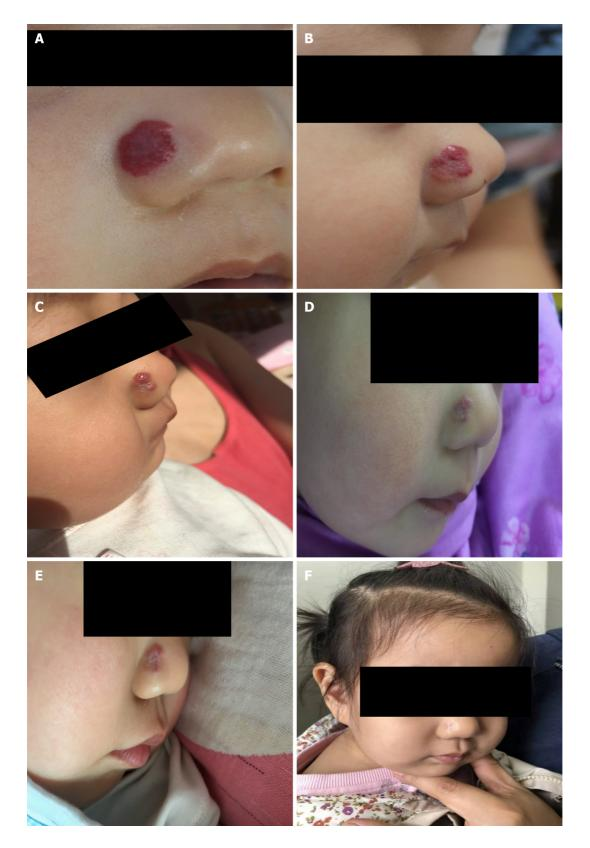

Figure 1 The manifestations of infantile hemangioma affecting right ala nasi in case 2 on first visit, day 30, 60, 80, 90, and 1 year after itraconazole treatment. A: First visit; B: 30 d; C: 60 d; D: 80 d; E: 90 d; F: 1 year.

8581

displaying a bright-red strawberry shape and clear boundary that faded upon pressing, thus was diagnosed as infantile strawberry hemangioma. The lesion extended into the nasal cavity causing vascular malformation on nasal mucosa.

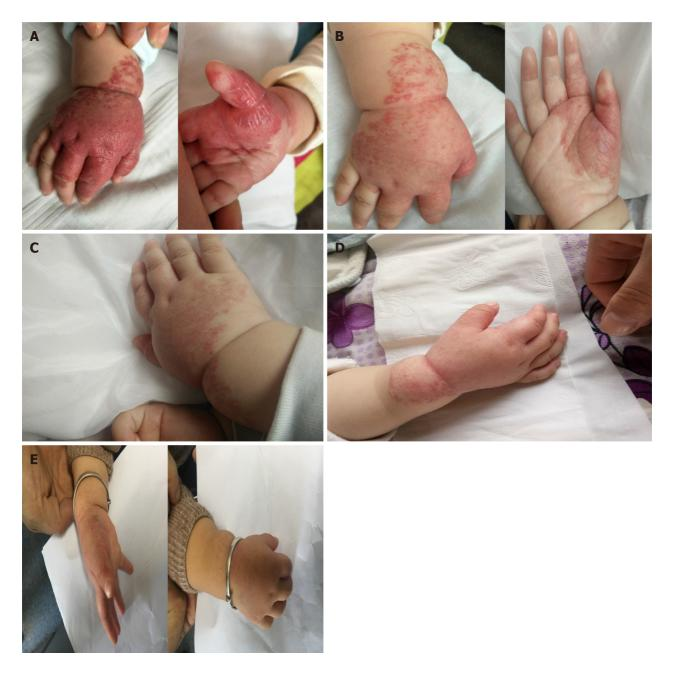

Figure 2 The manifestations of infantile hemangiomas affecting the right hand in case 1 on first visit, day 43, 80, 124, and 1 year after itraconazole treatment. A: First visit; B: 43 d; C: 80 d; D: 124 d; E: 1 year.

History of past illness

Case 1: The patient showed a clear previous medical history.

Case 2: The previous medical history of the patient was clear.

Personal and family history

Case 1: The baby's parents reported no special personal and family medical history.

Case 2: No special personal and family medical history was reported.

Physical examination

Case 1: The baby weighed 5 kg, and the physical examination revealed no abnormal signs.

Case 2: The baby weighed 7.9 kg, and the physical examination found no abnormality.

Laboratory examinations

Liver function was normal, and no other vital organs were involved.

Imaging examinations

Case 1: None of the imaging examinations revealed anomaly.

Case 2: All the imaging examinations were normal.

FINAL DIAGNOSIS

Case 1: All the clinical features supported the diagnosis of infantile cavernous hemangioma.

Case 2: The clinical features of this patient supported the diagnosis of IH.

TREATMENT

Case 1: With the written informed consent obtained from the baby's parents, oral itraconazole (5 mg/kg/d, Janssen Pharmaceutical Co. Ltd) was chosen as the only treatment. The medicine (2000 mg itraconazole dissolved in milk) was fed to the baby for 80 d.

Case 2: After obtaining the written informed consent from the baby's parents, oral itraconazole (5 mg/kg/d, Janssen Pharmaceutical Co. Ltd) was chosen as the only treatment. One of two equal parts of the 100-mg itraconazole capsule was dissolved in 5 mL of milk, which was fed to the baby once a day. The treatment included 39.5 mg/d itraconazole and lasted for 90 d, thus a total of 3600 mg itraconazole was administered to the baby.

OUTCOME AND FOLLOW-UP

Case 1: The follow-up examinations were performed on day 43, 80, 124, and 1 year after the treatment began. No biochemical anomaly was found, and normal liver function was maintained. The patient showed fine compliance. On day 43, the lesions were less raised with a slightly faded color, narrowed size, and emergence of cracks, invagination, and ruffle on the surface (Figure 2). On day 80, the size and color of lesions were reduced further (Figure 2), therefore itraconazole administration was halted. The follow-up examination at month 4 revealed flattened lesions with light pink fibrous and adipose tissues and substantially lessened vascular structures (Figure 1). At the 1-year follow-up, only a trace of light pink fibrous and adipose tissues as well as vascular structures were left (Figure 1).

Case 2: The follow-up examinations were assigned on day 30, 60, 80, and 90. The biochemical indices and liver function remained normal, and the parents did not report any discomfort of the baby. Upon visual observation on day 30, the lesion was flattened with reduced size and color, and invagination appeared on the surface of the lesion, which indicated clear fading tendency (Figure 1). The color B type ultrasonography detected a smaller vascular malformation inside the nasal cavity. After day 90, the baby's parents decided by themselves to stop the medication and no longer visit the hospital. One year later, a photo of the baby revealed only a small light-pink scar at the original site of the IH (Figure 1).

DISCUSSION

IH is the most common benign tumor in children with distinctive progress and outcomes. Specifically, they can grow quickly in the early infancy, then fade slowly but spontaneously grow in the following years, which is characteristic of the most uncomplicated IHs. However, if IHs are present on risky sites, such as the eye, lip, nose, cheek, or central nervous system, early intervention becomes a necessity[1]. Darrow et al[2] proved that the most remarkable growth of IHs occurs 5.5 and 6.5 wk

after the onset of the disease, much sooner than previous predictions. This report also recommends early intervention before this time frame to prevent the irreversible anatomic deformation or complications[2]. While systemic corticosteroids have been the first-line option for IH therapy, propranolol was found effective in 2008[11] and demonstrated higher safety and efficacy than corticosteroids in later studies.

In 2015, Ran et al[9] reported 6 IH cases in which oral itraconazole was used as the only treatment[9]. A favorable outcome was achieved as the lesions faded by 80%-100% after 2-9 wk of itraconazole treatment (5 mg/kg/d), although minor digestive symptoms, such as diarrhea, appeared. Later, the same team reported positive results of a giant tufted angioma, which faded within 3 mo of oral itraconazole treatment [12]. The liver function and blood test were normal during the treatment, and conditions continued to improve 6 mo after withdrawal of the medicine. Moreover, Li et al[13] selected specimens of 5 IHs cases and 11 capillary malformations to perform an adenosine triphosphate sensitivity assay to detect the growth inhibition activity of propranolol, rapamycin, sildenafil, and itraconazole[13]. They found that itraconazole exhibited clear inhibition on the cellular proliferation of both IHs and capillary malformations[13]. Bessar et al[14] investigated the efficacy of propranolol and itraconazole on IHs by observing the variation of serum angiopoietin-2. They reported that oral itraconazole is a promising alternative to propranolol with shorter treatment duration and higher safety[14]. We chose itraconazole for the 2 cases considering its superiority compared to propranolol, less side effects, reliance on electrocardiogram monitoring, and therapeutic capability on cardiovascular diseases[15,16]. Both the patients were satisfied with the treatment. Nonetheless, because only a few dermatologists are aware of the benefits of itraconazole to date, in the present study, the effect of itraconazole was further observed in two babies with IHs.

Patients of the two cases exhibited lesions on exposed sites. A large and rapidly growing lesion on the right hand with no fading tendency was reported in case 1. In case 2, the lesion was presented on the ala nasi, affecting the nasal cavity and creating an apparent vascular deformation. Both cases met the need for early intervention; thus, the parents of case 1 chose itraconazole as the only treatment, and the case 2 parents selected radionuclide application therapy before oral itraconazole. Currently, the 90Sr and 32P radionuclides are the most frequently used for IHs, which emit β-rays upon decay[17]. IH tissues are more sensitive to radioactive rays than the surrounding normal tissues, whereby the ionization induces swelling and necrosis of vascular endothelial cells and the subsequent occlusion and atrophy of vascular lumen. The 90Sr applicator is used often in clinic for superficial IHs since β-rays possess a 3-mm penetrating power and, thus, cannot reach deep lesions[18]. Besides, the radionuclide application therapy brings about several complications, such as skin atrophy, pigmentation or depigmentation, and scarring[17]. In case 2, the negative response to radionuclide application suggests that the lesion is located in deeper tissues, therefore the residue scan of this case could be a complication of radioactive treatment.

As for the preparation of medicine, lipophilic itraconazole is almost completely insoluble in water[19], so its bioavailability would be reduced by 40% with fasting[20]. A previous study implied that milk as a medium can improve the dissolving velocity and solubility of itraconazole[21]. Therefore, we used milk as the delivery medium in these 2 cases, during which neither baby showed any obvious adverse effect.

For more than 30 years, itraconazole has been widely acknowledged as a safe and effective treatment in clinic to treat fungal infections of infants and children[22,23]. The United States Food and Drug Administration has approved itraconazole as an inhibitor of the hedgehog pathway to treat cancers, such as basal cell carcinoma[24]. Compared to other triazole antifungal medications, itraconazole retains the endothelium in the G1 phase of the cell cycle[25] and restrains the angiogenesis through the vascular endothelial-derived growth factor signal pathway [26]. A recent study indicated that itraconazole can reduce the platelet-derived growth factor content to suppress the activation of platelet-derived growth factor-β and downstream effectors, including phosphatidylinositol-3-kiase, Akt, 4E binding protein 1, and p70S6K[27]. This discovery partly explains the therapeutic effect of itraconazole on the growth and survival of IHs cells.

CONCLUSION

In both cases, satisfying outcomes were achieved after the patients received oral administration of itraconazole, which further demonstrated the remarkable efficacy of this medication on IHs. Since there was no need for the patients and their parents to

stay in the hospital, the compliance of parents could be ensured. Considering its low price and minor side effects, itraconazole stands as a promising new therapeutic approach for IHs. Nevertheless, high-quality large-scale multicenter clinical studies and a further comparative study between itraconazole and propranolol are still needed to confirm its efficacy. In addition, considering the younger age of IH patients and the long therapeutic course of itraconazole (daily oral administration for more than 3 mo), other adverse effects, including bone growth inhibition, should be closely observed for a longer duration. Overall, more clinical and basic research regarding the effect of itraconazole on IHs are warranted.

REFERENCES

- Satterfield KR, Chambers CB. Current treatment and management of infantile hemangiomas. Surv Ophthalmol 2019; 64: 608-618 [PMID: 30772366 DOI: 10.1016/j.survophthal.2019.02.005]
- Darrow DH, Greene AK, Mancini AJ, Nopper AJ; Section on Dermatology, Section on Otolaryngology-Head and Neck Surgery, and Section on Plastic Surgery, Diagnosis and Management of Infantile Hemangioma. Pediatrics 2015; 136: e1060-1104 [PMID: 26416931 DOI: 10.1542/peds.2015-2485]
- 3 Fei Q, Lin Y, Chen X. Treatments for infantile Hemangioma: A systematic review and network metaanalysis. EClinicalMedicine 2020; 26: 100506 [PMID: 33089121 DOI: 10.1016/j.eclinm.2020.100506]
- Tiemann L, Hein S. Infantile Hemangioma: A Review of Current Pharmacotherapy Treatment and Practice Pearls. J Pediatr Pharmacol Ther 2020; 25: 586-599 [PMID: 33041713 DOI: 10.5863/1551-6776-25.7.5861
- 5 Marqueling AL, Oza V, Frieden IJ, Puttgen KB. Propranolol and infantile hemangiomas four years later: a systematic review. Pediatr Dermatol 2013; 30: 182-191 [PMID: 23405852 DOI: 10.1111/pde.12089]
- Cheng CE, Friedlander SF. Infantile hemangiomas, complications and treatments. Semin Cutan Med Surg 2016; 35: 108-116 [PMID: 27607318 DOI: 10.12788/j.sder.2016.050]
- Clark NM, Grim SA, Lynch JP, 3rd. Posaconazole: Use in the Prophylaxis and Treatment of Fungal Infections. Semin Respir Crit Care Med 2015; 36: 767-785 [PMID: 26398542 DOI: 10.1055/s-0035-1562902
- Kurn H, Wadhwa R. Itraconazole. 2021 May 10. In: StatPearls [Internet]. Treasure Island (FL): StatPearls Publishing; 2021 Jan-. [PMID: 32491797]
- Ran Y, Chen S, Dai Y, Kang D, Lama J, Ran X, Zhuang K. Successful treatment of oral itraconazole for infantile hemangiomas: a case series. J Dermatol 2015; 42: 202-206 [PMID: 25512128 DOI: 10.1111/1346-8138.12724]
- Tsai YC, Tsai TF. Itraconazole in the Treatment of Nonfungal Cutaneous Diseases: A Review. Dermatol Ther (Heidelb) 2019; 9: 271-280 [PMID: 31041664 DOI: 10.1007/s13555-019-0299-9]
- Léauté-Labrèze C, Dumas de la Roque E, Hubiche T, Boralevi F, Thambo JB, Taïeb A. Propranolol for severe hemangiomas of infancy. N Engl J Med 2008; 358: 2649-2651 [PMID: 18550886 DOI: 10.1056/NEJMc0708819]
- 12 Wu W, Shi J, Li Z, Li D, Dou S, Pradhan S, Ran X, Ran Y. Oral itraconazole for the treatment of giant tufted angioma with hair loss arising during pregnancy: A case report. J Dermatol 2020; 47: e35-e36 [PMID: 31729054 DOI: 10.1111/1346-8138.15144]
- 13 Li L, Yang B, Wei L, Zhang B, Han XF, Xu ZG, Ma L. Application of the adenosine triphosphate sensitivity assay in infantile vascular anomalies. BMC Pediatr 2020; 20: 78 [PMID: 32075603 DOI: 10.1186/s12887-020-1974-9]
- Bessar H, Kandil AH, Nasr NM, Khattab F. Itraconazole Versus Propranolol: Therapeutic and Pharmacologic Effect On Serum Angiopoietin-2 In Patients With Infantile Hemangioma. JDermatolog Treat 2019; 1-25 [PMID: 31668109 DOI: 10.1080/09546634.2019.1687822]
- Ji Y, Chen S, Xiang B, Yang Y, Qiu L. Safety and tolerance of propranolol in neonates with severe infantile hemangiomas: a prospective study. Sci Rep 2017; 7: 1503 [PMID: 28473717 DOI: 10.1038/s41598-017-01321-21
- Chen S, Sun KY, Feng XW, Ran X, Lama J, Ran YP. Efficacy and safety of itraconazole use in infants. World J Pediatr 2016; 12: 399-407 [PMID: 27286691 DOI: 10.1007/s12519-016-0034-x]
- Bruscino N, Bonan P, Cannarozzo G, Moretti S, Lotti T, Campolmi P. Laser use in infantile hemangiomas, when and how. Dermatol Ther 2012; 25: 314-321 [PMID: 22950558 DOI: 10.1111/j.1529-8019.2012.01466.x]
- 18 Grzesik P, Wu JK. Current perspectives on the optimal management of infantile hemangioma. Pediatric Health Med Ther 2017; 8: 107-116 [PMID: 29388636 DOI: 10.2147/PHMT.S115528]
- Binder B, Richtig E, Weger W, Ginter-Hanselmayer G. Tinea capitis in early infancy treated with itraconazole: a pilot study. J Eur Acad Dermatol Venereol 2009; 23: 1161-1163 [PMID: 19453785 DOI: 10.1111/j.1468-3083.2009.03271.x]
- Feola D, Rapp RP. Effect of food intake on the bioavailability of itraconazole. Clin Infect Dis 1997; 20 25: 344-345 [PMID: 9332549 DOI: 10.1086/516921]
- Ghazal HS, Dyas AM, Ford JL, Hutcheon GA. In vitro evaluation of the dissolution behaviour of

- itraconazole in bio-relevant media. Int J Pharm 2009; 366: 117-123 [PMID: 18832020 DOI: 10.1016/j.ijpharm.2008.09.003]
- Cauwenbergh G, De Doncker P, Stoops K, De Dier AM, Goyvaerts H, Schuermans V. Itraconazole in the treatment of human mycoses: review of three years of clinical experience. Rev Infect Dis 1987; 9 Suppl 1: S146-S152 [PMID: 3027842 DOI: 10.1093/clinids/9.supplement_1.s146]
- Grant SM, Clissold SP. Itraconazole. A review of its pharmacodynamic and pharmacokinetic properties, and therapeutic use in superficial and systemic mycoses. Drugs 1989; 37: 310-344 [PMID: 2540949 DOI: 10.2165/00003495-198937030-00003]
- Wei X, Liu W, Wang JQ, Tang Z. "Hedgehog pathway": a potential target of itraconazole in the treatment of cancer. *J Cancer Res Clin Oncol* 2020; **146**: 297-304 [PMID: 31960187 DOI: 10.1007/s00432-019-03117-5]
- 25 Chong CR, Xu J, Lu J, Bhat S, Sullivan DJ Jr, Liu JO. Inhibition of angiogenesis by the antifungal drug itraconazole. ACS Chem Biol 2007; 2: 263-270 [PMID: 17432820 DOI: 10.1021/cb600362d]
- Aftab BT, Dobromilskaya I, Liu JO, Rudin CM. Itraconazole inhibits angiogenesis and tumor growth in non-small cell lung cancer. Cancer Res 2011; 71: 6764-6772 [PMID: 21896639 DOI: 10.1158/0008-5472.CAN-11-0691]
- Chen S, Zhuang K, Sun K, Yang Q, Ran X, Xu X, Mu C, Zheng B, Lu Y, Zeng J, Dai Y, Pradhan S, Ran Y. Itraconazole Induces Regression of Infantile Hemangioma via Downregulation of the Platelet-Derived Growth Factor-D/PI3K/Akt/mTOR Pathway. J Invest Dermatol 2019; 139: 1574-1582 [PMID: 30690033 DOI: 10.1016/j.jid.2018.12.028]



Published by Baishideng Publishing Group Inc

7041 Koll Center Parkway, Suite 160, Pleasanton, CA 94566, USA

Telephone: +1-925-3991568

E-mail: bpgoffice@wjgnet.com

Help Desk: https://www.f6publishing.com/helpdesk

https://www.wjgnet.com

