World J Clin Cases 2021 November 16; 9(32): 9699-10051





Contents

Thrice Monthly Volume 9 Number 32 November 16, 2021

REVIEW

9699 Emerging role of long noncoding RNAs in recurrent hepatocellular carcinoma

Fang Y, Yang Y, Li N, Zhang XL, Huang HF

MINIREVIEWS

9711 Current treatment strategies for patients with only peritoneal cytology positive stage IV gastric cancer

Bausys A, Gricius Z, Aniukstyte L, Luksta M, Bickaite K, Bausys R, Strupas K

ORIGINAL ARTICLE

Case Control Study

9722 Botulinum toxin associated with fissurectomy and anoplasty for hypertonic chronic anal fissure: A casecontrol study

D'Orazio B, Geraci G, Famà F, Terranova G, Di Vita G

9731 Correlation between circulating endothelial cell level and acute respiratory distress syndrome in postoperative patients

Peng M, Yan QH, Gao Y, Zhang Z, Zhang Y, Wang YF, Wu HN

Retrospective Study

9741 Effects of early rehabilitation in improvement of paediatric burnt hands function

Zhou YQ, Zhou JY, Luo GX, Tan JL

9752 Intracortical screw insertion plus limited open reduction in treating type 31A3 irreducible intertrochanteric fractures in the elderly

Huang XW, Hong GQ, Zuo Q, Chen Q

9762 Treatment effects and periodontal status of chronic periodontitis after routine Er:YAG laser-assisted therapy

Gao YZ, Li Y, Chen SS, Feng B, Wang H, Wang Q

9770 Risk factors for occult metastasis detected by inflammation-based prognostic scores and tumor markers in biliary tract cancer

Hashimoto Y, Ajiki T, Yanagimoto H, Tsugawa D, Shinozaki K, Toyama H, Kido M, Fukumoto T

9783 Scapular bone grafting with allograft pin fixation for repair of bony Bankart lesions: A biomechanical study

Lu M, Li HP, Liu YJ, Shen XZ, Gao F, Hu B, Liu YF

High-resolution computed tomography findings independently predict epidermal growth factor receptor 9792 mutation status in ground-glass nodular lung adenocarcinoma

Zhu P, Xu XJ, Zhang MM, Fan SF



Contents

Thrice Monthly Volume 9 Number 32 November 16, 2021

9804 Colorectal cancer patients in a tertiary hospital in Indonesia: Prevalence of the younger population and associated factors

Makmun D, Simadibrata M, Abdullah M, Syam AF, Shatri H, Fauzi A, Renaldi K, Maulahela H, Utari AP, Pribadi RR, Muzellina VN, Nursyirwan SA

9815 Association between Helicobacter pylori infection and food-specific immunoglobulin G in Southwest China

Liu Y, Shuai P, Liu YP, Li DY

9825 Systemic immune inflammation index, ratio of lymphocytes to monocytes, lactate dehydrogenase and prognosis of diffuse large B-cell lymphoma patients

Wu XB, Hou SL, Liu H

Clinical Trials Study

9835 Evaluating the efficacy of endoscopic sphincterotomy on biliary-type sphincter of Oddi dysfunction: A retrospective clinical trial

Ren LK, Cai ZY, Ran X, Yang NH, Li XZ, Liu H, Wu CW, Zeng WY, Han M

Observational Study

9847 Management of pouch related symptoms in patients who underwent ileal pouch anal anastomosis surgery for adenomatous polyposis

Gilad O, Rosner G, Brazowski E, Kariv R, Gluck N, Strul H

9857 Presepsin as a biomarker for risk stratification for acute cholangitis in emergency department: A singlecenter study

Zhang HY, Lu ZQ, Wang GX, Xie MR, Li CS

Prospective Study

9869 Efficacy of Yiqi Jianpi anti-cancer prescription combined with chemotherapy in patients with colorectal cancer after operation

Li Z, Yin DF, Wang W, Zhang XW, Zhou LJ, Yang J

META-ANALYSIS

Arthroplasty vs proximal femoral nails for unstable intertrochanteric femoral fractures in elderly patients: 9878 a systematic review and meta-analysis

Chen WH, Guo WX, Gao SH, Wei QS, Li ZQ, He W

CASE REPORT

9889 Synchronous multiple primary malignancies of the esophagus, stomach, and jejunum: A case report

Li Y, Ye LS, Hu B

9896 Idiopathic acute superior mesenteric venous thrombosis after renal transplantation: A case report

Zhang P, Li XJ, Guo RM, Hu KP, Xu SL, Liu B, Wang QL

9903 Next-generation sequencing technology for diagnosis and efficacy evaluation of a patient with visceral

П

leishmaniasis: A case report

Lin ZN, Sun YC, Wang JP, Lai YL, Sheng LX

Contents

Thrice Monthly Volume 9 Number 32 November 16, 2021

	•
9911	Cerebral air embolism complicating transbronchial lung biopsy: A case report
	Herout V, Brat K, Richter S, Cundrle Jr I
9917	Isolated synchronous Virchow lymph node metastasis of sigmoid cancer: A case report
	Yang JQ, Shang L, Li LP, Jing HY, Dong KD, Jiao J, Ye CS, Ren HC, Xu QF, Huang P, Liu J
9926	Clinical presentation and management of drug-induced gingival overgrowth: A case series
	Fang L, Tan BC
0025	
9935	Adult with mass burnt lime aspiration: A case report and literature review Li YY, Hou H.L. Dai R. Tan W. Zhao HW.
	Li XY, Hou HJ, Dai B, Tan W, Zhao HW
9942	Massive hemothorax due to intercostal arterial bleeding after percutaneous catheter removal in a multiple-trauma patient: A case report
	Park C, Lee J
9948	Hemolymphangioma with multiple hemangiomas in liver of elderly woman with history of gynecological malignancy: A case report
	Wang M, Liu HF, Zhang YZZ, Zou ZQ, Wu ZQ
9954	Rare location and drainage pattern of right pulmonary veins and aberrant right upper lobe bronchial branch: A case report
	Wang FQ, Zhang R, Zhang HL, Mo YH, Zheng Y, Qiu GH, Wang Y
9960	Respiratory failure after scoliosis correction surgery in patients with Prader-Willi syndrome: Two case reports
	Yoon JY, Park SH, Won YH
9970	Computed tomography-guided chemical renal sympathetic nerve modulation in the treatment of resistant hypertension: A case report
	Luo G, Zhu JJ, Yao M, Xie KY
9977	Large focal nodular hyperplasia is unresponsive to arterial embolization: A case report
	Ren H, Gao YJ, Ma XM, Zhou ST
9982	Fine-needle aspiration cytology of an intrathyroidal nodule diagnosed as squamous cell carcinoma: A case report
	Yu JY, Zhang Y, Wang Z
9990	Extensive abdominal lymphangiomatosis involving the small bowel mesentery: A case report
	Alhasan AS, Daqqaq TS
0007	Castrointestinal symptoms as the first sign of chronic granulomatous disease in a popular A case granular
9997	Gastrointestinal symptoms as the first sign of chronic granulomatous disease in a neonate: A case report Meng EY, Wang ZM, Lei B, Shang LH
10006	Screw penetration of the iliopsoas muscle causing late-onset pain after total hip arthroplasty: A case report
	Park HS, Lee SH, Cho HM, Choi HB, Jo S

III

Contents

Thrice Monthly Volume 9 Number 32 November 16, 2021

10013 Uretero-lumbar artery fistula: A case report

Chen JJ, Wang J, Zheng QG, Sun ZH, Li JC, Xu ZL, Huang XJ

10018 Rare mutation in MKRN3 in two twin sisters with central precocious puberty: Two case reports

Jiang LQ, Zhou YQ, Yuan K, Zhu JF, Fang YL, Wang CL

Primary mucosal-associated lymphoid tissue extranodal marginal zone lymphoma of the bladder from an 10024

imaging perspective: A case report

Jiang ZZ, Zheng YY, Hou CL, Liu XT

10033 Focal intramural hematoma as a potential pitfall for iatrogenic aortic dissection during subclavian artery

stenting: A case report

Zhang Y, Wang JW, Jin G, Liang B, Li X, Yang YT, Zhan QL

10040 Ventricular tachycardia originating from the His bundle: A case report

Zhang LY, Dong SJ, Yu HJ, Chu YJ

10046 Posthepatectomy jaundice induced by paroxysmal nocturnal hemoglobinuria: A case report

Liang HY, Xie XD, Jing GX, Wang M, Yu Y, Cui JF

ΙX

Contents

Thrice Monthly Volume 9 Number 32 November 16, 2021

ABOUT COVER

Editorial Board Member of World Journal of Clinical Cases, Jalaj Garg, FACC, MD, Academic Research, Assistant Professor, Division of Cardiology, Medical College of Wisconsin, Milwaukee, WI 53226, United States. garg.jalaj@yahoo.com

AIMS AND SCOPE

The primary aim of World Journal of Clinical Cases (WJCC, World J Clin Cases) is to provide scholars and readers from various fields of clinical medicine with a platform to publish high-quality clinical research articles and communicate their research findings online.

WJCC mainly publishes articles reporting research results and findings obtained in the field of clinical medicine and covering a wide range of topics, including case control studies, retrospective cohort studies, retrospective studies, clinical trials studies, observational studies, prospective studies, randomized controlled trials, randomized clinical trials, systematic reviews, meta-analysis, and case reports.

INDEXING/ABSTRACTING

The WJCC is now indexed in Science Citation Index Expanded (also known as SciSearch®), Journal Citation Reports/Science Edition, Scopus, PubMed, and PubMed Central. The 2021 Edition of Journal Citation Reports® cites the 2020 impact factor (IF) for WJCC as 1.337; IF without journal self cites: 1.301; 5-year IF: 1.742; Journal Citation Indicator: 0.33; Ranking: 119 among 169 journals in medicine, general and internal; and Quartile category: Q3. The WJCC's CiteScore for 2020 is 0.8 and Scopus CiteScore rank 2020: General Medicine is 493/793.

RESPONSIBLE EDITORS FOR THIS ISSUE

Production Editor: Jia-Hui Li; Production Department Director: Yu-Jie Ma; Editorial Office Director: Jin-Lei Wang.

NAME OF JOURNAL

World Journal of Clinical Cases

ISSN

ISSN 2307-8960 (online)

LAUNCH DATE

April 16, 2013

FREOUENCY

Thrice Monthly

EDITORS-IN-CHIEF

Dennis A Bloomfield, Sandro Vento, Bao-Gan Peng

EDITORIAL BOARD MEMBERS

https://www.wignet.com/2307-8960/editorialboard.htm

PUBLICATION DATE

November 16, 2021

COPYRIGHT

© 2021 Baishideng Publishing Group Inc

INSTRUCTIONS TO AUTHORS

https://www.wjgnet.com/bpg/gerinfo/204

GUIDELINES FOR ETHICS DOCUMENTS

https://www.wjgnet.com/bpg/GerInfo/287

GUIDELINES FOR NON-NATIVE SPEAKERS OF ENGLISH

https://www.wjgnet.com/bpg/gerinfo/240

PUBLICATION ETHICS

https://www.wjgnet.com/bpg/GerInfo/288

PUBLICATION MISCONDUCT

https://www.wjgnet.com/bpg/gerinfo/208

ARTICLE PROCESSING CHARGE

https://www.wjgnet.com/bpg/gerinfo/242

STEPS FOR SUBMITTING MANUSCRIPTS

https://www.wjgnet.com/bpg/GerInfo/239

ONLINE SUBMISSION

https://www.f6publishing.com

© 2021 Baishideng Publishing Group Inc. All rights reserved. 7041 Koll Center Parkway, Suite 160, Pleasanton, CA 94566, USA E-mail: bpgoffice@wjgnet.com https://www.wjgnet.com



Submit a Manuscript: https://www.f6publishing.com

World J Clin Cases 2021 November 16; 9(32): 10040-10045

DOI: 10.12998/wjcc.v9.i32.10040

ISSN 2307-8960 (online)

CASE REPORT

Ventricular tachycardia originating from the His bundle: A case report

Lu-Yao Zhang, Shu-Juan Dong, Hai-Jia Yu, Ying-Jie Chu

ORCID number: Lu-Yao Zhang 0000-0001-7851-2805; Shu-Juan Dong 0000-0003-1067-5194; Hai-Jia Yu 0000-0002-3654-7652; Ying-Jie Chu 0000-0003-3537-4793.

Author contributions: Zhang LY performed the study, collected data, and drafted the manuscript; Dong SJ, Yu HJ and Chu YJ collected data, performed literature searches and interpreted the data; Chu YJ made critical revisions to the manuscript; all the authors have read and approved the version of the article presented for publication.

Informed consent statement:

Written informed consent was obtained from the patient for the publication of this case report and the accompanying images.

Conflict-of-interest statement: The authors have no conflicts of interests to disclose.

CARE Checklist (2016) statement:

The authors have read the CARE Checklist (2016), and the manuscript was prepared and revised according to the CARE Checklist (2016).

Open-Access: This article is an open-access article that was selected by an in-house editor and fully peer-reviewed by external reviewers. It is distributed in

Lu-Yao Zhang, Shu-Juan Dong, Ying-Jie Chu, Department of Cardiology, Zhengzhou University People's Hospital, Zhengzhou 450003, Henan Province, China

Hai-Jia Yu, Department of Emergency, Zhengzhou University People's Hospital, Zhengzhou 450003, Henan Province, China

Corresponding author: Ying-Jie Chu, MD, PhD, Chief Doctor, Professor, Department of Cardiology, Zhengzhou University People's Hospital, No. 7 Weiwu Road, Jinshui District, Zhengzhou 450003, Henan Province, China. chuyingjie59@163.com

Abstract

BACKGROUND

Ventricular tachycardia (VT) commonly occurs among patients with heart failure and can even cause sudden cardiac death. VT originating from the His bundle branch has been rarely reported. We present the case of a patient with VT from the His bundle branch.

CASE SUMMARY

A 58-year-old female complained of paroxysmal palpitations and dizziness for approximately 6 mo. She had a history of fatty liver and cholecystitis, and carotid atherosclerosis could not be excluded from the ultrasound results. An evaluation of the electrocardiogram obtained after admission showed spontaneous conversion between two different morphologies. The possible electrophysiologic mechanism suggested that the dual-source VT originated from the same source, the His bundle branch. Finally, the His bundle branch was ablated, and a dualchamber pacemaker was inserted into the patient's heart. No further VT occurred during the 3-year follow-up after hospital discharge.

CONCLUSION

The diagnosis of VT originating from the His bundle is rare and difficult to establish. The results of this study showed VT originating from the His bundle based on a careful evaluation of the electrocardiogram, and the diagnosis was confirmed by an intracardiac electrophysiologic examination.

Key Words: Electrocardiogram; His bundle; Ventricular tachycardia; Case report

©The Author(s) 2021. Published by Baishideng Publishing Group Inc. All rights reserved.



WJCC https://www.wjgnet.com

accordance with the Creative Commons Attribution NonCommercial (CC BY-NC 4.0) license, which permits others to distribute, remix, adapt, build upon this work non-commercially, and license their derivative works on different terms, provided the original work is properly cited and the use is non-commercial. See: htt p://creativecommons.org/License s/by-nc/4.0/

Specialty type: Medicine, research and experimental

Country/Territory of origin: China

Peer-review report's scientific quality classification

Grade A (Excellent): 0 Grade B (Very good): B Grade C (Good): 0 Grade D (Fair): 0 Grade E (Poor): 0

Received: July 6, 2021 Peer-review started: July 6, 2021 First decision: July 26, 2021 Revised: August 16, 2021 Accepted: September 19, 2021 Article in press: September 19, 2021 Published online: November 16, 2021

P-Reviewer: Oley MH S-Editor: Fan JR L-Editor: A P-Editor: Liu JH



Core Tip: This case report involves ventricular tachycardia originating from the His bundle, which is very rare. The diagnosis of the originating site was based on a careful electrocardiogram analysis and physician clinical experience. This case report provides a reference for the clinical diagnosis of such cases.

Citation: Zhang LY, Dong SJ, Yu HJ, Chu YJ. Ventricular tachycardia originating from the His bundle: A case report. World J Clin Cases 2021; 9(32): 10040-10045

URL: https://www.wjgnet.com/2307-8960/full/v9/i32/10040.htm

DOI: https://dx.doi.org/10.12998/wjcc.v9.i32.10040

INTRODUCTION

Heart failure is major cause of human mortality and is commonly caused by ventricular tachycardia (VT), a tachyarrhythmia[1]. The most feared consequence of VT is sudden cardiac death[2]. It is very important that cardiac surgeons recognize and manage VT promptly[3]. VT frequently originates from the right ventricular outflow tracts, the left ventricular outflow tracts, and the paravalvular aortic cusps. Less common sites of origin for VT include the His-Purkinje network and the cardiac crux [3-5]. The His-Purkinje system, however, is a very rare site of VT origination [6-8]. We report a case of VT originating from the His bundle and the underlying electrophysiologic mechanism. This case report may provide a reference for the clinical diagnosis of such special cases.

CASE PRESENTATION

Chief complaints

A 58-year-old woman was admitted to the Cardiovascular Department on September 24, 2017 for paroxysmal palpitations, chest tightness, and dizziness of approximately 6 mo duration without a history of syncope or structural heart disease.

History of present illness

Fatty liver, a rough gallbladder wall, and plaque formation in the left internal carotid artery were demonstrated by ultrasonography, which suggested liver disease, cholecystitis, and carotid atherosclerosis. The left ventricle was slightly enlarged, and the pulmonary artery was widened. The cardiac examination revealed mild mitral regurgitation. The ejection fraction was normal. Chest computed tomography (CT) showed a few old lesions in the middle lobe of the right lung and small nodules in the lower lobe of the right lung. A possible "drop effect" was noted in the lower lobe of the left lung. Thickening of the pleura was present bilaterally. Mediastinal lymphadenopathy was also detected. Double-phase angiography of the left atrium pulmonary vein showed no abnormalities. The patient was not treated for any of these findings before the current hospitalization because no imaging studies had ever been performed on the patient.

History of past illness

The patient denied cigarette smoking and consumption of alcohol. She had a history of hypertension for 20 years, for which the highest recorded blood pressure was 220/110 mmHg; she was treated with valsartan and amlodipine. The blood pressure was wellcontrolled.

Personal and family history

The patient denied family history.

Physical examination

A physical examination was performed once on the patient after hospitalization. The patient had shortness of breath with a respiratory rate of 30 per min. Auscultation of both lungs was significant for thick breath sounds without dry rales, wet rales, or a pleural friction rub. Percussion of the heart was normal. Palpation of the apex beat was normal with a heart rate of 179 per min, and the rhythm was irregular. No heart murmur was heard in each valve auscultation area, and there was no pericardial friction rub. There was no edema in the lower limbs.

Laboratory examinations

All laboratory tests were normal, including liver and kidney function, electrolytes, myocardial enzymes, a routine hemogram, thyroid function, glycosylated hemoglobin level, and coagulation profile. Blood test results suggest dyslipidemia and cardiac insufficiency, as follows: Triglycerides, 1.99 mmol/L (0-1.7 mmol/L); and pro-BNP, 2506 ng/L (133-900 ng/L).

Imaging examinations

An electrocardiogram (ECG) obtained within 10 min after admission showed VT. After intravenous administration of amiodarone (0.15 g), the VT converted to a sinus rhythm, and the patient's symptoms of discomfort were gradually relieved. The patient was transferred to the Cardiology Department for radiofrequency ablation. Before ablation, a preoperative transesophageal electrophysiologic examination was performed. Figure 1 shows the ECG induced by S1S1 200 bpm atrial pacing during the transesophageal electrophysiologic examination. Atrioventricular separation was observed in the EB lead, confirming VT. Transesophageal ventricular pacing with S1S1 graded incremental stimulation showed a normal shape and time limit for the QRS downloaded from S1. VT induced by S1S1 200 bpm stimulation showed patterns for blocks of the right bundle branch and left anterior branch. The ventricular rate was 187 bpm, and the atrial rate was 98 bpm. The dysrhythmia then changed to another form of VT. Lead VI showed an rS pattern. RS moved to leads V3, I, and II. The lead aVL main wave was upward. The lead III and the aVF main wave were downward. The ventricular rate was 202 bpm, and the atrial frequency was 98 bpm. The two forms of tachycardia alternated. After being captured by a sinus heartbeat, sustained VT recurred spontaneously. The ECG indicated normal sinus node function and accelerated conduction in the atrioventricular node, and persistent dual-source VT was diagnosed by physicians in the ECG department. It was concluded that there were two different kinds of tachycardia, as shown in Figure 1 that could convert to each other spontaneously. The first form of VT was identified as a right-bundle-branch block, for which the morphology indicated the left posterior branch was much more likely to be blocked than the left anterior branch, and this prompted that VT originated from the left anterior branch. Whereas, the second form of VT had a left-bundle-branch-block morphology, similar to sinus rhythm, which prompted that VT originated from the septum of the right bundle branch. From the perspective of monism, the anatomical closeness of the origins of the two forms of VT suggested a single origin. Indeed, it was more likely that VT originated from the His bundle branch, which needed to be confirmed by a cardiac electrophysiologic examination.

FINAL DIAGNOSIS

The final diagnosis was VT originating from the His bundle branch in this case.

TREATMENT

During hospitalization, the patient was given aspirin (100 mg qd) and atorvastatin (10 mg qn) to reduce cardiac preload and other cardiovascular risk factors as carotid plaque and elevated blood lipids were found during the hospital stay. Furosemide (20 mg qd) and spironolactone (20 mg qd) were administered to facilitate urine excretion, reduce cardiac preload and improve cardiac function. Irbesartan hydrochlorothiazide (1 tablet qd) was administered to lower the patient's blood pressure. As the preoperative ECG indicated the His bundle as a potential origin of VT, the surgeon had a preoperative discussion with the patient and her family members. The patient and her family members were informed that if the patient had repeated episodes of VT during the operation, ablation would be ineffective, and the His bundle might need to be ablated, which would cause a third-degree atrioventricular block. A conduction block would thus require permanent pacemaker implantation at the same time. The patient and her family members agreed to the treatment strategy. During catheter ablation, VT recurred, and we mapped the earliest excitation of the ventricle near the

10042

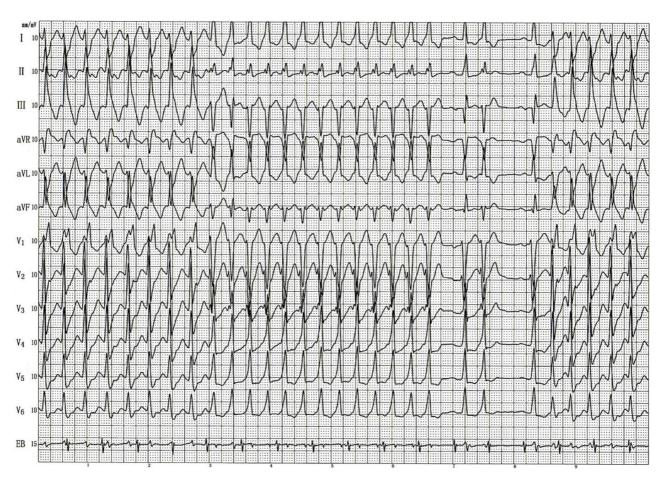

Figure 1 12-lead electrocardiogram obtained during a transesophageal electrophysiological study. For the first several beats, the electrocardiogram pattern corresponded to a right-bundle-branch block and left-posterior-branch block, with a rate of 187 bpm. The pattern subsequently spontaneously changed to another form with a rate of 202 bpm, showing rS in lead V1, positive QRS polarity in leads I, II and aVL and negative QRS polarity in leads II, III and aVF. A few seconds later, sinus rhythm appeared and captured the His bundle potential. The next atrial premature contraction with a long interval induced a subsequent episode of ventricular tachycardia, similar to the first several beats. The ventricular potential was always matched with the His potential but was not related to the atrial potential; that is, the AA and VV intervals were constant.

His bundle branch, which confirmed the preoperative diagnosis. To avoid injuring the His bundle branch, an area near the His bundle branch was ablated, but the VT did not terminate and became severe with hemodynamic instability. We had another discussion with the patient's relatives, who agreed to ablation of the His bundle branch and implantation of a pacemaker. When the ablated catheter was inserted and made contact with the His bundle, the VT terminated temporarily, and when the His bundle branch was ablated, the VT stopped, and the change in the heart rhythm indicated a complete atrioventricular block. Eventually, a dual-chamber pacemaker was inserted into the patient's heart. The patient recovered uneventfully after discharge, and no further episodes of VT occurred. After 1 wk of continued treatment with the above medications, the patient was discharged.

OUTCOME AND FOLLOW-UP

After being discharged from the hospital, the patient continued oral administration of atorvastatin (10 mg qn), furosemide (20 mg qd), spironolactone (20 mg qd), and irbesartan hydrochlorothiazide (1 tablet qd) to address her comorbidities of carotid plaque, elevated blood lipids and hypertension. The pacemaker program did not record VT. Color Doppler ultrasound results showed that the wall motion of the left ventricle was uncoordinated, the left ventricle was large, a decreased EF value of the left ventricle, and decreased relaxation function of the left ventricle.

Sixteen months after discharge, the patient came to see a physician in our hospital due to cardiac insufficiency. A chest CT showed bilateral pneumonia, mild pulmonary edema, changes after cardiac pacemaker implantation, an increased heart shadow, coronary calcifications, and pericardial effusion. Ultrasound results showed mixed

resolution of the thyroid bilaterally and a fatty liver. Laboratory tests showed normal liver and kidney function, electrolytes, blood lipids, thyroid function, and glycosylated hemoglobin. Pro-BNP was 2750 ng/L. No VT was observed upon review of Holter monitoring for 24 h. The patient gradually improved after being treated with diuretics.

DISCUSSION

The prevalence of VT from the His bundle branch is not known. Previous reports have confirmed that VT from the His bundle is rare and that the His bundle plays a very important role in the mechanism underlying this form of VT[6-8]. In this case report, no history of syncope or structural heart disease was reported, but paroxysmal palpitations and dizziness occurred, which were exceptional. After diagnosis, the cause for VT from the His bundle was not apparent. Fatty liver is a potential cause of VT. A previous study showed that fatty liver is independently related to an increased risk of prevalent VT[9]. The formation of plaque in the left internal carotid artery may have added to hemodynamic instability, which may be closely related to VT[10]. Hypertension in our patient raises the likelihood for VT to occur, as reported in another study[11].

The atria and ventricles play important roles in atrioventricular node re-entry tachycardia and atrioventricular re-entry tachycardia [12]. The ECG of our patient showed that the atria and ventricles were separated, which excluded supra VT. The loop for bundle branch re-entry VT is the macroreentry of the His-Purkinje system, which involves the His bundle, both bundle branches, and the ventricular myocardium in the circuit[13]. Wide QRS complex tachycardia with atrioventricular separation and the His bundle potential (H) before the ventricular wave (V) suggests bundle branch re-entrant VT[14]. Most cases of bundle branch re-entrant VT are of the left-bundle-branch-block type, with the right-bundle-branch-block type being a persistent monomorphic VT[14]. The ECG of our patient showed two tachycardia patterns but not persistent monomorphic VT. The first pattern of tachycardia pattern showed a right-bundle-branch block. Careful observation showed the morphology was considerably more consistent with a block of the left posterior branch than the left anterior branch. The second tachycardia pattern showed a left-bundle-branch-block morphology. The most important electrophysiologic feature of the proximal VT of the His-Purkinje system is that the His bundle potential is the earliest event during tachycardia. The right-bundle-branch potential, the left-anterior-branch potential, and the left-posterior-branch potential are all conducted away from the His bundle but do not form a re-entrant loop[15]. The ECG excluded bundle-branch re-entrant VT. Dualsource ventricular velocities correspond to ventricular velocities with two different origins. The two VT patterns for our patient converted to each other spontaneously and were polymorphic. Thus, origination from the same site was considered. When the His bundle branch was ablated, the VT stopped, and the change in the heart rhythm indicated a complete atrioventricular block. The characteristics of the ECG showed that VT originated from the His bundle branch, which was a very special case.

The interval between the His bundle potential (H) and the ventricular wave (V) is the most important electrophysiologic feature for diagnosing proximal VT of the His-Purkinje system. The HV interval is approximately 0 ms for typical bundle-branch reentrant VT and approximately 30 ms for the proximal ventricular velocity of the His-Purkinje system. The longer the HV interval is, the further the site is from the His bundle, whereas the shorter the HV interval is, the closer the site is to the His bundle. A portion of the intraoperative electrophysiologic examination data was lost, making it difficult to clearly identify the HV interval. This uncertainty was the limitation of this study.

Radiofrequency ablation of VT from the His bundle is commonly applied and has been effective in previous cases[16]. Pacemaker implantation has been found to improve patient health and quality of life in other studies[17,18]. The VT in the current patient was from the His bundle; thus, pacemaker implantation was chosen for treatment. In the follow-up after discharge, VT did not recur, which indicated that the treatment was appropriate. Pacemaker implantation has been reported to cause atrial fibrillation during a 7-8-year follow-up[18]. The follow-up evaluation of the patient 16 mo after discharge showed changes after cardiac pacemaker implantation with an increased heart shadow, coronary calcifications, and pericardial effusion. Pacemaker implantation caused heart failure in the patient. In subsequent years, we continued to follow this patient to ensure her health.

CONCLUSION

In summary, the diagnosis of VT originating from the His bundle is difficult to establish. The ECG of this form of VT needs to be studied carefully to make a correct diagnosis. This case report provides valuable experience to facilitate a clinical diagnosis; however, neither a clinical examination nor imaging studies can clearly confirm the cause of VT from the His bundle. Therefore, the diagnosis of this form of VT warrants further research. Pacemaker implantation has disadvantages, and disease progression should be followed for a considerably long time after implantation.

REFERENCES

- Alvarez CK, Cronin E, Baker WL, Kluger J. Heart failure as a substrate and trigger for ventricular tachycardia. J Interv Card Electrophysiol 2019; 56: 229-247 [PMID: 31598875 DOI: 10.1007/s10840-019-00623-x1
- Markman TM, Nazarian S. Treatment of ventricular arrhythmias: What's New? Trends Cardiovasc Med 2019; 29: 249-261 [PMID: 30268648 DOI: 10.1016/j.tcm.2018.09.014]
- AlMahameed ST, Ziv O. Ventricular Arrhythmias. Med Clin North Am 2019; 103: 881-895 [PMID: 31378332 DOI: 10.1016/j.mcna.2019.05.008]
- 4 Park KM, Kim YH, Marchlinski FE. Using the surface electrocardiogram to localize the origin of idiopathic ventricular tachycardia. Pacing Clin Electrophysiol 2012; 35: 1516-1527 [PMID: 22897344 DOI: 10.1111/j.1540-8159.2012.03488.x]
- Lerman BB. Mechanism, diagnosis, and treatment of outflow tract tachycardia. Nat Rev Cardiol 2015; 12: 597-608 [PMID: 26283265 DOI: 10.1038/nrcardio.2015.121]
- He BJ, Boyden P, Scheinman M. Ventricular arrhythmias involving the His-Purkinje system in the structurally abnormal heart. Pacing Clin Electrophysiol 2018; 41: 1051-1059 [PMID: 30084120 DOI: 10.1111/pace.134651
- Padanilam BJ, Ahmed AS, Clark BA, Gilge JL, Patel PJ, Prystowsky EN, Steinberg LA. Differentiating Atrioventricular Reentry Tachycardia and Atrioventricular Node Reentry Tachycardia Using Premature His Bundle Complexes. Circ Arrhythm Electrophysiol 2020; 13: e007796 [PMID: 31934781 DOI: 10.1161/CIRCEP.119.007796]
- Phlips T, Ramchurn H, De Roy L. Reverse BBRVT in a structurally normal heart. Acta Cardiol 2012; 67: 603-607 [PMID: 23252015 DOI: 10.1080/ac.67.5.2174139]
- Mantovani A, Rigamonti A, Bonapace S, Bolzan B, Pernigo M, Morani G, Franceschini L, Bergamini C, Bertolini L, Valbusa F, Rigolon R, Pichiri I, Zoppini G, Bonora E, Violi F, Targher G. Nonalcoholic Fatty Liver Disease Is Associated With Ventricular Arrhythmias in Patients With Type 2 Diabetes Referred for Clinically Indicated 24-Hour Holter Monitoring. Diabetes Care 2016; 39: 1416-1423 [PMID: 27222503 DOI: 10.2337/dc16-0091]
- Giacomino BD, Giudici MC. Carotid Dissection Complicated by Polymorphic Ventricular Tachycardia. J Stroke Cerebrovasc Dis 2017; 26: e99-e101 [PMID: 28392116 DOI: 10.1016/j.jstrokecerebrovasdis.2016.12.020]
- Afzal MR, Savona S, Mohamed O, Mohamed-Osman A, Kalbfleisch SJ. Hypertension and Arrhythmias. Heart Fail Clin 2019; 15: 543-550 [PMID: 31472889 DOI: 10.1016/j.hfc.2019.06.011]
- Elbatran AI, Zarif JK, Tawfik M. Anterograde His bundle activation during right ventricular overdrive pacing in supraventricular tachycardia. Pacing Clin Electrophysiol 2019; 42: 1374-1382 [PMID: 31407805 DOI: 10.1111/pace.13779]
- Balasundaram R, Rao HB, Kalavakolanu S, Narasimhan C. Catheter ablation of bundle branch reentrant ventricular tachycardia. *Heart Rhythm* 2008; **5**: S68-S72 [PMID: 18456206 DOI: 10.1016/j.hrthm.2008.02.036
- Chen H, Shi L, Yang B, Ju W, Zhang F, Yang G, Gu K, Li M, Cao K, Ouyang F, Chen M. Electrophysiological Characteristics of Bundle Branch Reentry Ventricular Tachycardia in Patients Without Structural Heart Disease. Circ Arrhythm Electrophysiol 2018; 11: e006049 [PMID: 29986947 DOI: 10.1161/CIRCEP.117.006049]
- 15 Hayashi M, Kobayashi Y, Iwasaki YK, Morita N, Miyauchi Y, Kato T, Takano T. Novel mechanism of postinfarction ventricular tachycardia originating in surviving left posterior Purkinje fibers. Heart Rhythm 2006; 3: 908-918 [PMID: 16876739 DOI: 10.1016/j.hrthm.2006.04.019]
- Futyma P, Ciąpała K, Sander J, Głuszczyk R, Futyma M, Kułakowski P. Bipolar Radiofrequency Ablation of Ventricular Arrhythmias Originating in the Vicinity of His Bundle. Circ Arrhythm Electrophysiol 2020; 13: e008165 [PMID: 32063033 DOI: 10.1161/CIRCEP.119.008165]
- Dębski M, Maniecka-Bryła I, Dziankowska-Zaborszczyk E, Ulman M, Ząbek A, Boczar K, Haberka K, Kuniewicz M, Lelakowski J, Małecka B. Years of life lost as a measure of premature death among dualchamber pacemaker recipients from Małopolska Province. Kardiol Pol 2019; 77: 683-687 [PMID: 31113926 DOI: 10.33963/KP.14839]
- Hesselson AB, Parsonnet V, Bernstein AD, Bonavita GJ. Deleterious effects of long-term singlechamber ventricular pacing in patients with sick sinus syndrome: the hidden benefits of dual-chamber pacing. J Am Coll Cardiol 1992; 19: 1542-1549 [PMID: 1593051 DOI: 10.1016/0735-1097(92)90616-u]



Published by Baishideng Publishing Group Inc

7041 Koll Center Parkway, Suite 160, Pleasanton, CA 94566, USA

Telephone: +1-925-3991568

E-mail: bpgoffice@wjgnet.com

Help Desk: https://www.f6publishing.com/helpdesk

https://www.wjgnet.com

