

Online Submissions: http://www.wjgnet.com/1007-9327office wjg@wjgnet.com doi:10.3748/wjg.v17.i42.4725 World J Gastroenterol 2011 November 14; 17(42): 4725-4728 ISSN 1007-9327 (print) ISSN 2219-2840 (online) © 2011 Baishideng. All rights reserved.

BRIEF ARTICLE

Comparison of laparoscopic vs open liver lobectomy (segmentectomy) for hepatocellular carcinoma

Ben-Shun Hu, Ke Chen, Hua-Min Tan, Xiang-Ming Ding, Jing-Wang Tan

Ben-Shun Hu, Ke Chen, Xiang-Ming Ding, Jing-Wang Tan, Hepato-bilio-pancreatic Surgery Department, Northern Jiangsu People's Hospital, Yangzhou 225001, Jiangsu Province, China Hua-Min Tan, General Surgery Department, Fuzhou General Hospital of Nanjing Military Command, Fuzhou 350000, Fujian Province, China

Author contributions: Tan JW and Hu BS proposed the study; Hu BS and Tan JW wrote the first draft of the manuscript; Chen K, Tan HM and Ding XM analyzed the data; All authors contributed to the design and interpretation of the study and further drafts; Tan JW acquired the funding for these studies.

Correspondence to: Jing-Wang Tan, Chief Physician, Hepato-bilio-pancreatic Surgery Department, Northern Jiangsu People's Hospital, No. 98, Nantong West Rd, Yangzhou 225001, Jiangsu Province, China. tanjingwang02@yahoo.com.cn Telephone: +86-514-8737004 Fax: +86-514-8737004 Received: April 7, 2011 Revised: June 9, 2011 Accepted: June 16, 2011

Published online: November 14, 2011

Abstract

AIM: To investigate the effects of laparoscopic hepatectomy for the treatment of hepatocellular carcinoma (HCC).

METHODS: From 2006 to January 2011, laparoscopic hepatectomies were performed on 30 cases of HCC at Northern Jiangsu People's Hospital. During this same time period, 30 patients elected to undergo conventional open hepatectomy over laparoscopic hepatectomy at the time of informed consent. The degree of invasiveness and outcomes of laparoscopic hepatectomy compared to open hepatectomy for HCC were evaluated.

RESULTS: Both groups presented with similar blood loss amounts, operating times and complications. Patients in the laparoscopic hepatectomy group started walking and eating significantly earlier than those in the open hepatectomy group, and these more rapid

recoveries allowed for shorter hospitalizations. There were no significant differences between procedures in survival rate.

CONCLUSION: Laparoscopic hepatectomy is beneficial for patient quality of life if the indications are appropriately based on preoperative liver function and the location and size of the HCC.

© 2011 Baishideng. All rights reserved.

Key words: Laparoscopy; Hepatocellular carcinoma; Liver resection; Liver lobectomy

Peer reviewers: Ioannis Kanellos, Professor, 4th Surgical Department, Aristotle University of Thessaloniki, Antheon 1, Panorama, Thessaloniki 55236, Greece; Venkatesh Shanmugam, MBBS, MS (Gen Surg), Dip NB (Gen Surg), FRCS (Glasg), MD, Specialist Registrar (Trent Deanery), Royal Derby Hospital, Uttoxeter Road, Derby, DE22 3NE, United Kingdom

Hu BS, Chen K, Tan HM, Ding XM, Tan JW. Comparison of laparoscopic *vs* open liver lobectomy (segmentectomy) for hepatocellular carcinoma. *World J Gastroenterol* 2011; 17(42): 4725-4728 Available from: URL: http://www.wjgnet. com/1007-9327/full/v17/i42/4725.htm DOI: http://dx.doi. org/10.3748/wjg.v17.i42.4725

INTRODUCTION

Laparoscopic resection of liver tumors was first reported in 1993^[1]. It was initially adopted to treat peripheral, benign tumors that were amenable to non-anatomical wedge resection. The relatively slow development of laparoscopic liver resection compared to other subspecialties of laparoscopic surgery can be attributed to several reasons. First, some technical maneuvers that are frequently applied in open liver resection, such as organ mobilization, control of vascular inflow, and hanging



WJG www.wjgnet.com

maneuvers, are difficult to reproduce in the laparoscopic setting. Difficulty in controlling hemorrhage, especially when profuse bleeding arises from the inferior vena cava or occurs deep in the liver parenchyma, is another major concern. Risk of gas embolism secondary to pneumoperitoneum can lead to dire consequences. In addition, increased risks of postoperative bile leakage and bleeding and uncertain long-term oncological outcomes concomitant with the resection of malignant tumors are obstacles that have undermined the development of laparoscopic hepatectomy^[2].

With advancements in surgical instruments and increasing experience in laparoscopic treatment for benign liver diseases, there has been a growing interest in its application for hepatocellular carcinoma (HCC). We have actively performed laparoscopic hepatectomies for hepatic tumors, particularly for HCCs, since 2000. Recent experience has persuaded us that there are great potential benefits of laparoscopic hepatectomy; however, few reports exist regarding the usefulness, morbidity, and mortality of laparoscopic hepatectomy for HCC^[5]. In this study, we addressed the indications, evaluated the degree of invasiveness, and analyzed the outcomes of laparoscopic hepatectomy for HCC based on our 5 years of experience.

MATERIALS AND METHODS

Patients

From 2006 to January 2011, laparoscopic hepatectomies were performed on 30 cases of HCC: 29 Child class A and one Child class B. Hepatitis B and hepatitis C viruses were positively noted in 24 and three cases, respectively. Twenty-three patients had chronic hepatitis, and 25 had liver cirrhosis. The localization of HCC by Couinaud's classification was as follows: segment I, eight patients; segments II and III, ten patients; segment IV, four patients; segment V, six patients; and segment VI, two patients.

During this same time period, 30 patients elected to undergo conventional open hepatectomy over laparoscopic hepatectomy at the time of informed consent. Twenty-eight cases (left lateral segmentectomy, 10; partial hepatectomy, 20) were retrospectively selected by the same criteria: the tumor was solid, was located in the left lateral or lower segment, and was < 10 cm in size. All operations were performed by the authors. The patients undergoing laparoscopic hepatectomy were compared to patients who underwent open hepatectomy with respect to operation time, blood loss, and blood chemistry. For statistical analysis, Student's *t* test, Kaplan-Meier method (for survival rates), and log-rank test were used. P < 0.05was considered statistically significant.

Surgical procedure

The technique of laparoscopic hepatectomy has been described elsewhere^[4]. Briefly, patients received general anesthesia according to the same protocol. Each patient's

Table 1	Clinicopathological	features
---------	---------------------	----------

	L-Hr	O-Hr	P value
Age (yr)	46 ± 12	48 ± 15	NS
Sex (male:female)	20:10	19:11	NS
Tumor size (cm)	6.7 ± 3.1	8.7 ± 2.3	NS
Tumor site			
Left lobe of liver	26	16	NS
Right lobe of liver	4	14	
Child			
А	29	24	NS
В	1	6	
T-Bil (mmol/L)	13.4 ± 6.3	14.8 ± 6.8	NS
ALT (IU/L)	37.6 ± 4.3	39.3 ± 7.2	NS

L-Hr: Laparoscopic hepatectomy; O-Hr: Open hepatectomy; T-Bil: Total bilirubin; ALT: Alanine aminotransferase; NS: Not significant.

position and trocar placement were determined based on the location of the tumor. Laparoscopic hepatectomies were performed with the four- or five-trocar technique. Exploration of the extent of the tumor and its relationship with the vascular anatomy and other tumors in the liver was performed using intraoperative ultrasonography. In laparoscopic hepatectomy, there is the possibility of a CO2 embolism by pneumoperitoneum during transection of the liver parenchyma and vessels^[5]. Therefore, the pneumoperitoneum was shifted using abdominal wall lifting, particularly during liver parenchymal transection. The line of the intended liver parenchymal transection was marked on the liver surface using diathermy or microwaves. After the liver was punctured using a microwave scalpel along the line of the transection, it was irradiated with microwaves (average power 75 W) for a 30-s interval. Ultrasonic dissection of the liver was performed using an ultrasonic surgical system. The branched vessels were clipped and transected. In recent cases, laparoscopic coagulating shears were actively employed, and an endoscopic linear stapler was applied for liver transection if the tumor was pedunculated. In addition, the use of an endolinear stapler allowed surgeons to achieve rapid dissection and transection of Glisson's sheath and the hepatic veins in a left lateral segmentectomy. The resected liver was maneuvered into a plastic bag. Extraction of the undivided specimen was performed in all patients through the slightly enlarged trocar incision, which enabled histological review.

RESULTS

Demographic data of the clinicopathological features in the open and laparoscopic hepatectomy groups are shown in Table 1. There were no differences in any of the preoperative background variables between the two groups, including tumor size.

All laparoscopic hepatectomies were successful, and there were no notable differences in operating times compared with open hepatectomy (Table 2). Postoperatively, the peak values of total bilirubin and alanine aminotransferase did not differ significantly between



Table 2 Clinicopathological features						
	L-Hr	O-Hr	P value			
Operation time (min)	180 ± 45	170 ± 32	> 0.05			
Blood loss (g)	520 ± 30	480 ± 46	> 0.05			
Tumor size (cm)	6.7 ± 3.1	8.7 ± 2.3	> 0.05			
POD1 T-Bil (mmol/L)	27.8 ± 5.3	29.4 ± 4.6	> 0.05			
POD1 ALT (IU/L)	359 ± 70	461 ± 68	> 0.05			
Drain off (POD)	5.4 ± 1.2	6.6 ± 1.7	< 0.05			
Ambulation (POD)	2.3 ± 2.5	5.7 ± 3.2	< 0.01			
Oral intake (POD)	2.2 ± 1.4	5.5 ± 1.6	< 0.05			
Hospital stay	13 ± 2.1	20 ± 3.2	< 0.01			
Postoperative complication	4 (13.3%)	3 (10%)	> 0.05			
Incision infection	0	1				
Subphrenic dropsy	1	2				
Bile leakage	3	0				
Liver failure	0	0				
Postoperative bleeding	0	0				

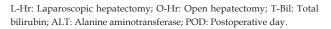

the two groups. The patients started walking and eating significantly earlier in the laparoscopic hepatectomy group, and recovered more rapidly, which consequently allowed for shorter hospitalization. The laparoscopic hepatectomy group had a 13.3% complication rate, and the open hepatectomy group had a complication rate of 10%. However, this difference did not reach statistical significance (Table 2). Three patients in the laparoscopic hepatectomy group suffered bile leakage from the transected liver surface and recovered after drainage for 3 d. There were no hospital deaths in either group.

No recurrences related to laparoscopy, such as peritoneal dissemination and port-site recurrences, were observed. There were no significant differences in the survival rates between procedures, although more clinical cases and longer follow-up periods are needed to reach definitive conclusions. The 5-year survival rates for open and laparoscopic hepatectomy groups were 53.3% and 50%, respectively (Figure 1, P > 0.05).

DISCUSSION

Laparoscopic surgery for liver resection is a highly specialized field because the liver has unique anatomical features that present technical obstacles for surgery, such as difficulties in the control of bleeding and the potential for bile leakage from the intrahepatic vessels. However, important technological developments and improved endoscopic procedures have been established. Equipment modifications, such as intraoperative ultrasonography, ultrasonic dissection, microwave coagulators, and argon beam coagulators, and the introduction of endoscopic linear staplers and laparoscopic coagulation shears have been recognized for their efficacy in liver surgery. These advances have led to a higher frequency of laparoscopic partial hepatectomies performed in recent years. There have been reports of laparoscopic right and left lobectomy^[6-9]. The future direction of laparoscopic liver resection is the use of surgical robotic systems^[1,10,11]. Liver

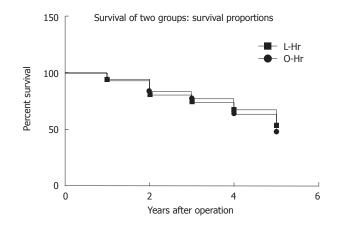

Figure 1 Prognosis (survival rate). L-Hr: Laparoscopic hepatectomy; O-Hr: Open hepatectomy. L-Hr vs O-Hr, *P* > 0.05.

resection with the use of the Da Vinci robotic system has been reported^[5]. The potential advantages of using robots include the visualization of high-quality 3D images and tremor filtering. The EndoWrist robotic instrument is even able to perform a 360-degree range of motion. However, the advantages of employing robotic systems must be balanced with the high cost of surgery, lack of training schemes, and difficulty of conversion to open surgery. Nonetheless, the use of surgical robots is expected to become more common in the treatment of both benign and malignant liver tumors in the foreseeable future.

The treatment of HCC and, more specifically, the indications for hepatectomy, are very limited. Nonsurgical ablation therapy, an alternative method to surgery, has been advocated by some because it yields improved quality of life, which has subsequently provoked controversy over curability^[12]. However, the Liver Cancer Study Group of Japan has reported that patients who underwent hepatic resection had a higher survival rate than a nonsurgical treatment group, even for smallsized HCCs^[13]. Under these circumstances, laparoscopic hepatectomy represents an intermediate option between ablation therapy and conventional hepatectomy; ablation therapy is less invasive than surgical resection, but laparoscopic hepatectomy is superior in its ability to resect the tumor completely and in allowing optimal pathological evaluation from the resected specimen. Although laparoscopic surgery is less invasive than standard hepatectomy, laparoscopic hepatectomy is inferior to open hepatectomy in terms of anatomical resection. Laparoscopic systematic resection is currently contraindicated because of its technical difficulties, except in the case of left lateral segmentectomy. A recent report has demonstrated the safety associated with more limited blood loss for laparoscopic left lateral segmentectomies in a casecontrol study^[14]

Laparoscopic liver resection is a safe and feasible treatment option for HCC, even in cirrhotic liver^[15]. However, converting to a new surgical method does not mean that the old surgical method was a failure. With advances in surgical techniques and instruments, laparoscopic liver



resection has been performed more frequently, even for tumors in difficult anatomical locations. Nonetheless, oncological clearance should not be jeopardized in exchange for the postoperative benefits of laparoscopic surgery. Laparoscopic liver resection offers advantages over open resection in terms of ambulation, oral intake and hospital stay. These more rapid recoveries allow for shorter hospitalization, which is reflected in reduced cost and better patient quality of life. The equivalent 5-year survival rates that are observed with laparoscopy promote this approach as a promising avenue of research for the resection of HCCs; however, further evaluation is required.

COMMENTS

Background

With the development of laparoscopic instruments and parenchymal transection devices and an improved understanding of the vascular anatomy of the liver, it is now widely accepted that laparoscopy will be used increasingly in liver surgery.

Research frontiers

The underlying intent of laparoscopic surgery for hepatocellular carcinoma is to provide curative resection while minimizing complications. In this study, the authors demonstrated that laparoscopic hepatectomy avoids some of the disadvantages of open hepatectomy and is beneficial for quality of life, as a minimally invasive procedure. There were no significant differences in the survival rates between procedures.

Innovations and breakthroughs

This paper describes a retrospective evaluation of a cohort of patients who underwent laparoscopic hepatectomy at a single center. A good clinical outcome depended on the reasonable choice of indication, suitable parenchymal transection devices, and sufficient experience in hepatic resection and laparoscopy.

Applications

Laparoscopic hepatectomy can be performed in selected patients.

Peer review

This is a comparative observational study on laparoscopic liver resection for cancer. Its publication seems important in a time of intense and controversial discussion about the use of laparoscopy for liver cancer.

REFERENCES

- Nguyen KT, Gamblin TC, Geller DA. World review of laparoscopic liver resection-2,804 patients. *Ann Surg* 2009; 250: 831-841
- 2 **Constant DL**, Slakey DP, Campeau RJ, Dunne JB. Laparoscopic nonanatomic hepatic resection employing the LigaS-

ure device. JSLS 2005; 9: 35-38

- 3 **Piskun G**, Kozik D, Rajpal S, Shaftan G, Fogler R. Comparison of laparoscopic, open, and converted appendectomy for perforated appendicitis. *Surg Endosc* 2001; **15**: 660-662
- 4 Zhang L, Chen YJ, Shang CZ, Zhang HW, Huang ZJ. Total laparoscopic liver resection in 78 patients. World J Gastroenterol 2009; 15: 5727-5731
- 5 **Takagi S**. Hepatic and portal vein blood flow during carbon dioxide pneumoperitoneum for laparoscopic hepatectomy. *Surg Endosc* 1998; **12**: 427-431
- 6 Hüscher CG, Lirici MM, Chiodini S. Laparoscopic liver resections. Semin Laparosc Surg 1998; 5: 204-210
- 7 Cherqui D, Husson E, Hammoud R, Malassagne B, Stéphan F, Bensaid S, Rotman N, Fagniez PL. Laparoscopic liver resections: a feasibility study in 30 patients. *Ann Surg* 2000; 232: 753-762
- 8 **Descottes B**, Lachachi F, Sodji M, Valleix D, Durand-Fontanier S, Pech de Laclause B, Grousseau D. Early experience with laparoscopic approach for solid liver tumors: initial 16 cases. *Ann Surg* 2000; **232**: 641-645
- 9 Gigot JF, Glineur D, Santiago Azagra J, Goergen M, Ceuterick M, Morino M, Etienne J, Marescaux J, Mutter D, van Krunckelsven L, Descottes B, Valleix D, Lachachi F, Bertrand C, Mansvelt B, Hubens G, Saey JP, Schockmel R. Laparoscopic liver resection for malignant liver tumors: preliminary results of a multicenter European study. *Ann Surg* 2002; 236: 90-97
- 10 **Gagner M,** Rheault M, Dubuc J. Laparoscopic partial hepatectomy for liver tumour. *Surg Endosc* 1992; **6**: 99
- 11 Dupuychaffray JP, Liebaert MP, Baste JC, Desgranges P, Cherqui D, Mavier P. [Cryptogenic cirrhosis and membranous obstruction of the retrohepatic inferior vena cava]. *Gastroenterol Clin Biol* 2004; 28: 920-921
- 12 Shiina S, Teratani T, Obi S, Hamamura K, Koike Y, Omata M. Nonsurgical treatment of hepatocellular carcinoma: from percutaneous ethanol injection therapy and percutaneous microwave coagulation therapy to radiofrequency ablation. *Oncology* 2002; **62** Suppl 1: 64-68
- 13 Arii S, Yamaoka Y, Futagawa S, Inoue K, Kobayashi K, Kojiro M, Makuuchi M, Nakamura Y, Okita K, Yamada R. Results of surgical and nonsurgical treatment for small-sized hepatocellular carcinomas: a retrospective and nationwide survey in Japan. The Liver Cancer Study Group of Japan. *Hepatology* 2000; **32**: 1224-1229
- 14 **Lesurtel M**, Cherqui D, Laurent A, Tayar C, Fagniez PL. Laparoscopic versus open left lateral hepatic lobectomy: a case-control study. *J Am Coll Surg* 2003; **196**: 236-242
- 15 Laurent A, Cherqui D, Lesurtel M, Brunetti F, Tayar C, Fagniez PL. Laparoscopic liver resection for subcapsular hepatocellular carcinoma complicating chronic liver disease. *Arch Surg* 2003; 138: 763-769; discussion 769

S- Editor Tian L L- Editor Kerr C E- Editor Zhang DN

